UC Irvine

Western Journal of Emergency Medicine: Integrating Emergency Care with Population Health

Title

Ultrasound Detection of Patellar Fracture and Evaluation of the Knee Extensor Mechanism in the Emergency Department

Permalink

https://escholarship.org/uc/item/1tk8t7jx

Journal

Western Journal of Emergency Medicine: Integrating Emergency Care with Population Health, 17(6)

ISSN

1936-900X

Authors

Carter, Kiersten Nesper, Arica Gharahbaghian, Laleh <u>et al.</u>

Publication Date

2016

DOI

10.5811/westjem.2016.8.31051

Supplemental Material

https://escholarship.org/uc/item/1tk8t7jx#supplemental

Copyright Information

Copyright 2016 by the author(s). This work is made available under the terms of a Creative Commons Attribution License, available at <u>https://creativecommons.org/licenses/by/4.0/</u>

Peer reviewed

Ultrasound Detection of Patellar Fracture and Evaluation of the Knee Extensor Mechanism in the Emergency Department

Kiersten Carter, MD*[†] Arica Nesper, MD, MAS*[†] Laleh Gharahbaghian, MD* Phillips Perera, MD* *Stanford University School of Medicine, Department of Emergency Medicine, Stanford, California *Stanford/Kaiser- Emergency Medicine Residency Program, Department of Emergency Medicine, Santa Clara, California

Section Editor: Rick A. McPheeters, DO Submission history: Submitted May 29, 2016; Revision received July 28, 2016; Accepted August 5, 2016 Electronically published September 29, 2016 Full text available through open access at http://escholarship.org/uc/uciem_westjem DOI: 10.5811/westjem.2016.8.31051

Traumatic injuries to the knee are common in emergency medicine. Bedside ultrasound (US) has benefits in the rapid initial detection of injuries to the patella. In addition, US can also quickly detect injuries to the entire knee extensor mechanism, including the quadriceps tendon and inferior patellar ligament, which may be difficult to diagnose with plain radiographs. While magnetic resonance imaging remains the gold standard for diagnostic evaluation of the knee extensor mechanism, this can be difficult to obtain from the emergency department. Clinicians caring for patients with orthopedic injuries of the knee would benefit from incorporating bedside musculoskeletal US into their clinical skills set. [West J Emerg Med. 2016;17(6)814-16.]

A 39-year-old male was brought into the emergency department (ED) after a washing machine fell onto his right knee. On physical examination, the patient had severe tenderness to palpation over the right knee. There was a significant amount of soft tissue swelling around the knee, a palpable joint effusion, and active right knee extension was markedly decreased. A bedside ultrasound (US) was performed using a 10-MHz linear transducer (FUJIFILM SonoSite Ultrasound) and showed severe cortical disruption of the patella, with associated hematoma on long-axis view (figure, video). The quadriceps tendon and patellar ligament, both critical structures for active knee extension, were found to be intact. A comminuted patellar fracture was confirmed on plain radiography, and intact quadriceps tendon and patellar ligament (also termed patellar tendon, but referred in this article as ligament) noted intra-operatively.

Previous literature describes the use of bedside musculoskeletal ultrasound (MSK US) to detect fractures. MSK US can be used for the diagnosis of long bone fractures, as well as to identify those fractures that may be difficult to identify on plain radiography. These include fractures of the sternum, ribs, scaphoid and metacarpals (and patella).¹⁻³ MSK US is also very helpful in the evaluation for fracture in austere locations, or in practice environments with limited resources.⁴ Furthermore, MSK US can be particularly helpful in evaluating injuries to the entire extensor mechanism of the knee, especially when severe pain limits the physical examination.^{5,6 7,8} US can potentially shorten the time to diagnosis and appropriate treatment of significant knee injuries, when compared with traditional methods.⁹

The high-frequency linear transducer is used for this MSK US application. A fracture is identified when there is a disruption in the normal continuous bright (hyperechoic) interface between the bone and soft tissue. Identification of a hypoechoic (dark) collection, suggestive of a hematoma, can also guide the clinician to the site of cortical disruption.¹⁰ In acute knee trauma, MSK US has been shown to have increased sensitivity, 94% versus 84%, over plain radiography in the diagnosis of fractures.⁵

To further assess the knee extensor mechanism using US, the probe is positioned in the long-axis configuration, cephalad to the superior pole of the patella and directly over the quadriceps tendon. It is then moved sequentially caudal over the patella down to the patellar ligament, allowing detailed assessment of these structures (see video).¹¹

This case demonstrates the utility of bedside MSK US in the timely evaluation and management of patella fracture, and in assessment for associated knee ligamentous and tendon injuries. While magnetic resonance imaging has traditionally been the reference imaging standard for knee tendon and ligament injuries, US also has a high sensitivity for the diagnosis of these injuries.¹² Therefore, MSK US is an increasingly important diagnostic modality for all healthcare providers who initially care for patients with acute knee injuries.

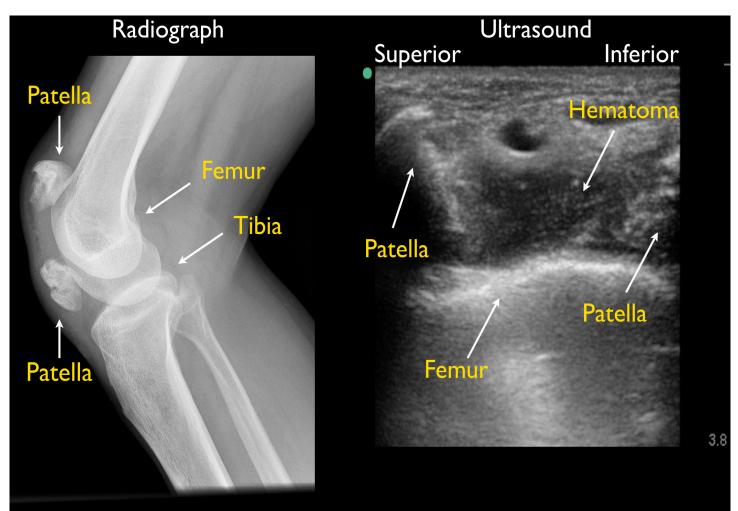

Figure. Patient's knee radiograph and ultrasound.

Video. Ultrasound diagnosis of patellar fracture and evaluation of the extensor tendon mechanism of the knee. Insall-Salvati calculation of the relative distances of the patella and patellar ligament and the normal alignment of these structures is referenced in the video. ¹³

Address for Correspondence: Phillips Perera, MD, Stanford University Medical Center, Department of Emergency Medicine, 300 Pasteur Dr, Stanford, CA 94305. Email: pperera1@mac.com.

Conflicts of Interest: By the *West*JEM article submission agreement, all authors are required to disclose all affiliations, funding sources and financial or management relationships that could be perceived as potential sources of bias. The authors disclosed none.

Copyright: © 2016 Carter et al. This is an open access article distributed in accordance with the terms of the Creative Commons Attribution (<u>CC BY 4.0</u>) License. See: <u>http://creativecommons.org/licenses/by/4.0/</u>

REFERENCES

- Duman Attila O, Yesilaras M, Yilmaz Kilic T, et al. The accuracy of bedside ultrasonography as a diagnostic tool for fractures in the Ankle and Foot. *Academ Emerg Med.* 2014;21:1058-61.
- 2. Turk F, Bekir Kurt A, Saglam A. Evaluation by ultrasound of traumatic rib fractures missed by radiography. *Emerg Radiol.* 2010;17:473-7.
- Kozacki N, Oghuzan Ay M, Akcinimen M, et al. The effectiveness of bedside point-of-care ultrasonography in the diagnosis and management of metacarpal fractures. *Am Journ of Emerg Med*. 2015;33:1468-72.
- Sippel S, Muruganandan K, Levin A, et al. Review article: Use of ultrasound in the developing world. *Int J Emerg Med.* 2011;4:72.
- Bonnefoy O, Diris B, Moinard M, et al. Acute knee trauma: role of ultrasound. *Eur Radiol*. 2006;16:2542-8.
- 6. Grobbelaar N and Bouffard JA. Sonography of the knee, a pictorial review. *Sem Ultrasound CT MRI.* 2000;21:231-74.
- LaRocco BG, Zlupko G, Sierzenski R. Ultrasound Diagnosis of Quadriceps Tendon Rupture. *J Emerg Med*. 2008;35(3):293-5.
- 8. Phillips K and Costantino, T. Diagnosis of Patellar Tendon Rupture by

Emergency Ultrasound. J Emerg Med. 2014;47(2):204-6.

- Wu TS, Roque PJ, Green, J, et al. Bedside Ultrasound Evaluation of Tendon Injuries. *Am J Emerg Med*. 2012;30:1617-21.
- 10. Wilkerson RG and Stone MB. Ultrasound identification of patella fracture. *Wilderness Environ Med.* 2009;20:92-3.
- 11. Razek, A, Fouda, N, Elmetawaley N, et al. Sonography of the knee

joint. J Ultrasound. 2009;12:53-60.

- Khan Z, Faruqui Z, Obgyunbiyi O, et al. Ultrasound assessment of internal derangement of the knee. *Acta Orthop Belg.* 2006;72(1):72-6.
- 13. Insall, John, Salvati, Eduardo. Patella Position in the Normal Knee Joint. *Radiology.* 1971;101:101-4.