UC Irvine

Western Journal of Emergency Medicine: Integrating Emergency Care with Population Health

Title

Images in Emergency Medicine : Aortic Dissection

Permalink

https://escholarship.org/uc/item/5th3b0v8

Journal

Western Journal of Emergency Medicine: Integrating Emergency Care with Population Health, 9(1)

ISSN

1936-900X

Authors

Stanley, BA, Kristi A. Herbert, MD, Mel

Publication Date

2008

Copyright Information

Copyright 2008 by the author(s). All rights reserved unless otherwise indicated. Contact the author(s) for any necessary permissions. Learn more at <u>https://escholarship.org/terms</u>

Peer reviewed

Images in Emergency Medicine : Aortic Dissection

Kristi A. Stanley, BA Mel Herbert, MD Keck School of Medicine of the University of Southern California Medical Center

Submission history: Submitted July 17, 2007; Accepted August 10, 2007. Reprints available through open access at www.westjem.org [*West*JEM. 2008;9:52-53.]

A 42-year-old patient presented with chest pain and shortness of breath. The pain was atypical for cardiac disease, started suddenly, occurred at rest and was nonradiating. Initial vital signs were normal and although the patient was in mild distress, the physical examination was normal. A Wells score was calculated and the patient was found to be in the moderate risk group for pulmonary embolism. A computed tomography pulmonary angiogram (CTPA) was performed (Figure 1).

The aortic flap seen (arrow) was unexpected but diagnostic. The patient was treated with beta-blockade and nitroprusside in the emergency room and went emergently to the operating room where the Stanford A aortic dissection was successfully repaired.

Aortic dissection is a relatively rare cause of chest pain but comes with high morbidity and mortality. Caused by stress on the aortic wall, the most common cause is longstanding systemic hypertension. Multiple indicators of dissection may be present during the physical exam, most characteristically the description of a "tearing" pain that radiates to the back. Other classic findings include a pulse deficit (25-30%), neurologic findings (5-17%), or a history of syncope (8-13%). While most patients are hypertensive, the presence of hypotension should raise the concern that the dissection may extend backwards into the pericardium.

Classic findings on chest x-ray include mediastinal widening, obliteration of the aortic knob, right-sided deviation of a nasogastric tube, depression of the left mainstream bronchus, or a small left-sided pleural effusion. In the stable patient, contrast CT scanning will show the extent of the dissection and pericardial and pleural effusions. However, CT scan does not precisely localize intimal tears, reliably demonstrate side branch involvement, or define aortic regurgitation. In the unstable patient, bedside transesophageal echocardiography (TEE) is used to find proximal aortic dissections and assesses for aortic insufficiency, pericardial effusions, and myocardial infarction. However, TEE requires an experienced operator and does not allow for evaluation of the entire descending aorta or side branch arteries.

Treatment of aortic dissection is dependent on the

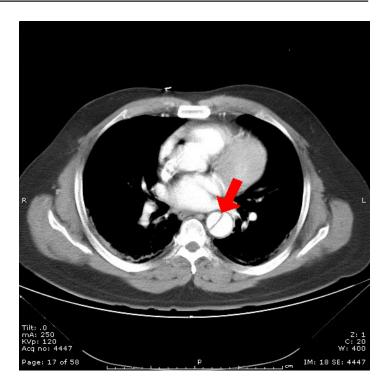

anatomy of the dissection, and two classification schemes are used. The Stanford classification labels the dissection as "A" if the ascending aorta is involved or "B" if the descending aorta is involved. The DeBakey classification system assigns labels of I for involvement of both the ascending and descending aorta, II for ascending aorta involvement, or III for descending aorta involvement. Treatment begins with controlling blood pressure with short acting, titratable medications. β blockade is used to decrease the stress the systolic pulse places on the aorta, and nitroprusside can be used to control hypertension. In the case of ascending aortic dissection, surgical replacement of the dissected segment is necessary. During this procedure, aortic insufficiency and coronary insufficiency can be corrected as well. In the case of a descending aortic dissection, treatment utilizes intensive blood pressure control but may become surgical should uncontrollable hypertension, rupture, or involvement of a major aortic branch with subsequent end-organ

ischemia occur. Another option for treating descending aortic dissections is stent-graft therapy, which provides an alternative that has been shown to be safer than surgery.

Address for correspondence: Lorien Hatch Department of Emergency Medicine, LAC+USC Medical Center, Unit #1, Room 1011, 1200 N. State St., Los Angeles, CA 90033 Email: Ihatch@usc.edu

REFERENCES

- Haro LH, Krajicek M, Lobl JK. Challenges, controversies, and advances in aortic catastrophes. *Emerg Med Clin N Am.* 2005; 23:1159-1177.
- Nienaber CA, Eagle KA. Aortic dissection: new frontiers in diagnosis and management: Part I: from etiology to diagnostic strategies. *Circulation*. 2004; 109:E24.