UC Irvine UC Irvine Previously Published Works

Title

Desmoplakin mutation underlying autosomal dominant arrhythmogenic cardiomyopathy, palmoplantar keratoderma, and curly hair.

Permalink https://escholarship.org/uc/item/00s2p0m9

Authors

Kincaid, Colin Horton, Luke Cheung, Brian <u>et al.</u>

Publication Date

2023-06-01

DOI

10.1016/j.jdcr.2023.03.018

Peer reviewed

Desmoplakin mutation underlying autosomal dominant arrhythmogenic cardiomyopathy, palmoplantar keratoderma, and curly hair

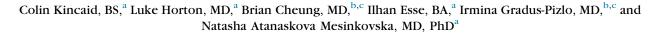

Key words: arrhythmogenic cardiomyopathy; cardiocutaneous syndrome; cardiomyopathy; Carvajal syndrome; desmoplakin; desmosome.

INTRODUCTION

Cardiocutaneous syndromes, characterized by a triad of cardiomyopathy, palmoplantar keratoderma (PPK), and woolly hair, have been linked to desmosomal gene mutations.¹ Carvajal syndrome represents one such disorder that is classically caused by autosomal recessive (AR) mutations in the desmosomal component, desmoplakin (DSP). The associated cardiac symptoms can manifest early in life and, if unrecognized, may lead to sudden cardiac death.² Here, we present a rare case of an autosomal dominant (AD) variant of Carvajal syndrome in a family in which subtle cutaneous features serve as warning signs of impending cardiac complications.

CASE REPORT

A 37-year-old man presented to his cardiologist with chest pain and palpitations. Seventeen years prior, he underwent placement of a preventative implantable cardioverter-defibrillator because of a family history significant for several generations of cardiomyopathy, ventricular arrhythmias, and/or sudden cardiac death (Fig 1). Despite his family history, the initial genetic testing results for familial cardiomyopathy in 2010 were nonrevealing. He remained asymptomatic since the placement of the implantable cardioverter-defibrillator, with a stable ejection fraction and ventricle size on annual transthoracic echocardiograms. The patient gave consent for their photographs and medical information to be published in print and online and with the

Abbreviations used:

autosomal dominant AD: autosomal recessive AR: DSP: desmoplakin palmoplantar keratoderma PPK:

understanding that this information may be publicly available.

Cardiac stress testing revealed nonsustained ventricular tachycardia (Fig 2) which prompted repeat genetic testing, this time revealing a heterozygous frameshift mutation (exon 19, c.2652_2653del, p. Gln884.HisfsX9) in the DSP gene. This mutation resulted in a premature stop codon in the N-terminal head domain of DSP, which, in the setting of arrhythmogenic cardiomyopathy, was suggestive of an AD variant of Carvajal syndrome. The same mutation was identified in 7 other family members (Fig 1), including his 1- and 3-year-old daughters.

As a part of the family workup for the cardiocutaneous syndrome, dermatology was involved in their clinical care. A clinical examination of his scalp revealed a closely shaved head of tightly coiled hair (Fig 3, A), which he endorsed had been present since birth (Fig 3, B), long before any cardiac symptoms. Additionally, he had diffuse hyperkeratotic plaques with fissures involving his palmar and plantar surfaces bilaterally (Fig 3, C). He confirmed that other family members with a history of cardiac disease had similar hair and skin findings. On

From the Department of Dermatology, University of California Irvine, Irvine, California^a; Department of Cardiology, University of California Irvine, Irvine, California^b; and Susan Samueli Integrative Health Institute, University of California, Irvine, California.^c

Funding sources: None.

IRB approval status: Not applicable.

Correspondence to: Natasha Atanaskova Mesinkovska, MD, PhD, Department of Dermatology, University of California Irvine,

Hewitt Hall Building, 843 Health Sciences Road, Room 1001, Irvine, CA 92697. E-mail: natashadermatology@gmail.com. JAAD Case Reports 2023;36:56-9.

²³⁵²⁻⁵¹²⁶

^{© 2023} by the American Academy of Dermatology, Inc. Published by Elsevier, Inc. This is an open access article under the CC BY license (http://creativecommons.org/licenses/by/4.0/).

https://doi.org/10.1016/j.jdcr.2023.03.018

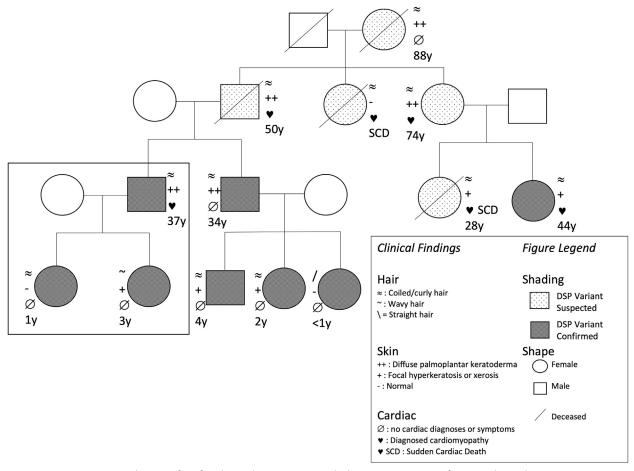

Fig 1. Pedigree of a family with an autosomal dominant variant of Carvajal syndrome. Desmoplakin variant confirmed using genetic testing. *DSP*, Desmoplakin; *SCD*, sudden cardiac death.

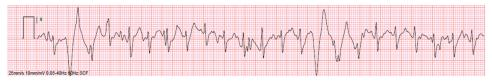

Fig 2. Cardiac stress test demonstrating nonsustained run of ventricular tachycardia.

examination, his 3-year-old daughter had focal hyperkeratotic plaques bilaterally involving the plantar surfaces of her feet (Fig 4, A). She had fine, wavy-tocurly, blonde hair rather than the woolly hair of her father's (Fig 4, B). His daughter is currently being followed by pediatric cardiology and has no cardiac abnormalities to date.

DISCUSSION

Since first being described in 1996, Carvajal syndrome has primarily been reported as an AR cardiocutaneous disorder, although rare AD cases have more recently been reported.^{1,3-5} The pathogenesis involves mutations in the *DSP* gene which encodes the most abundant desmosomal protein, desmoplakin.² Desmoplakin plays an important role in maintaining tissue integrity by adhering neighboring cells through interactions with intermediate filaments such as desmin and keratin.³ The abundant distribution of DSP in the heart and epidermis underlies the cardiocutaneous phenotype, classically manifesting as a triad of striate PPK, woolly hair, and cardiomyopathy. Variations of this phenotype, with additional clinical features such as dental abnormalities and leukonychia, support a degree of phenotypic heterogeneity across DSP variants.^{6,7} Recent reports of AD variants have given rise to inconsistent nomenclature, with cases reported as either an AD variant of Carvajal

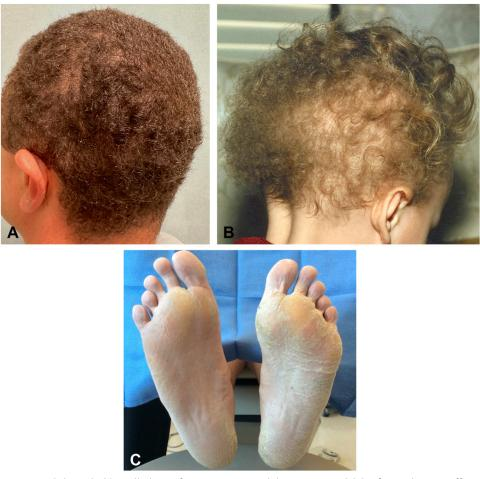

Fig 3. Tightly coiled/woolly hair of patients at ages (**A**) 37 years and (**B**) 16 months. **C**, Diffuse hyperkeratotic plantar plaques with bilateral fissuring.

syndrome^{6,7} or a distinct entity with arrhythmogenic cardiomyopathy and Carvajal-like features.^{1,3,5}

The characteristic cutaneous features are typically the earliest clinical signs, with woolly hair usually present at birth and PPK appearing later in adolescence.² The cardiac phenotype and age at presentation appear to depend on the variant. The most common cardiac feature of the recessive variant is dilated cardiomyopathy, which often presents as heart failure or ventricular arrhythmia during early childhood.² The dominant variant is more associated with arrhythmogenic cardiomyopathy that presents during adulthood,¹ although cardiac symptoms have been reported at as young as 10 years of age.⁷ In our patient's family, those with cardiac involvement first experienced symptoms between 28 and 37 years of age. The associated cardiac features include inverted T-waves, nonsustained ventricular tachycardia on stress testing, ventricular dilation on echocardiography, and fibrofatty infiltration of the epicardium on cardiac magnetic resonance

imaging.^{1,2} If unrecognized, cardiac symptoms may progress to sudden cardiac death due to lethal arrhythmia, highlighting the need for early identification and intervention.

Although the patient's 3-year-old daughter carries the same mutation, her cutaneous findings do not perfectly align with the abovementioned classical triad, reflecting phenotypic differences among the variants of Carvajal syndrome.^{1,5} A recent study of 6 families with AD variant DSP mutations demonstrated a less pronounced phenotype compared with the classical AR variants.¹ The affected individuals had curly or wavy hair (rather than woolly) and hyperkeratosis ranging from focal to diffuse plantar plaques. Interestingly, nearly all patients with AD mutations had curly hair, whereas family members without these mutations had noncurly hair, suggesting that curls may help identify affected individuals.¹ Another study of 14 heterozygous probands and their family members reported a highly penetrant phenotype of curly hair and PPK with variable severity,

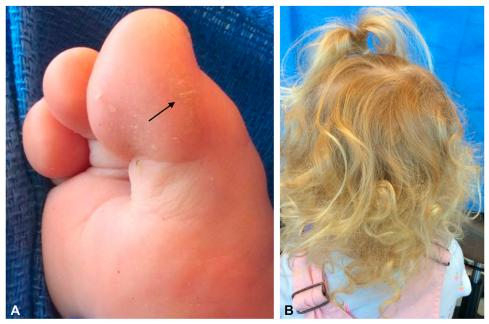

Fig 4. A, Small, focal hyperkeratotic plaque on the lateral aspect of the first toe of the daughter (*black arrow*). **B**, Fine, curly hair of the daughter.

whereas only 60% had a cardiac phenotype.⁵ However, the severity of cutaneous disease was not predictive of the presence nor severity of cardiac disease.⁵ This suggests that although the daughter did not have striking cutaneous findings, she still remains at risk of developing cardiomyopathy.

Given that cutaneous findings precede cardiac symptoms, it is important to recognize the constellation of curly/woolly hair and PPK as a possible connection to cardiac abnormalities. Because these findings may be subtle, cardiocutaneous syndromes should not be ruled out when classical severe features are not appreciated, especially in the presence of a family history of cardiomyopathy or sudden cardiac death. Genetic testing and referral to cardiology in any extended family members demonstrating similar cutaneous phenotypes, regardless of severity, should be considered.

Conflicts of interest

None disclosed.

REFERENCES

- 1. Maruthappu T, Posafalvi A, Castelletti S, et al. Loss-of-function desmoplakin I and II mutations underlie dominant arrhythmogenic cardiomyopathy with a hair and skin phenotype. *Br J Dermatol*. 2019;180(5):1114-1122.
- Sun Q, Wine Lee L, Hall EK, Choate KA, Elder RW. Hair and skin predict cardiomyopathies: Carvajal and erythrokeratodermia cardiomyopathy syndromes. *Pediatr Dermatol*. 2021;38(1):31-38.
- Boyden LM, Kam CY, Hernández-Martín A, et al. Dominant de novo DSP mutations cause erythrokeratodermia-cardiomyopathy syndrome. Hum Mol Genet. 2016;25(2):348-357.
- Yermakovich D, Sivitskaya L, Vaikhanskaya T, Danilenko N, Motuk I. Novel desmoplakin mutations in familial Carvajal syndrome. *Acta Myol.* 2018;37(4):263-266.
- Hylind R, Beauséjour-Ladouceur V, Plovanich ME, et al. Cardiocutaneous features of autosomal dominant desmoplakin-associated arrhythmogenic cardiomyopathy. *Circ Genom Precis Med.* 2020;13(6):e003081.
- Finsterer J, Stöllberger C, Wollmann E, Dertinger S, Laccone F. Autosomal dominant Carvajal plus syndrome due to the novel desmoplakin mutation c.1678A > T (p.Ile560Phe) c.1678A > T (p.Ile560Phe). *Mol Genet Metab Rep.* 2016;8:1-3.
- Boulé S, Fressart V, Laux D, et al. Expanding the phenotype associated with a desmoplakin dominant mutation: Carvajal/-Naxos syndrome associated with leukonychia and oligodontia. *Int J Cardiol.* 2012;161(1):50-52.