UCSF UC San Francisco Previously Published Works

Title

Assessment of blood-brain barrier penetration of miltefosine used to treat a fatal case of granulomatous amebic encephalitis possibly caused by an unusual Balamuthia mandrillaris strain

Permalink

https://escholarship.org/uc/item/07w5g0r0

Journal Parasitology Research, 114(12)

ISSN

0932-0113

Authors

Roy, Sharon L Atkins, Jane T Gennuso, Rosemaria <u>et al.</u>

Publication Date

2015-12-01

DOI

10.1007/s00436-015-4684-8

Peer reviewed



HHS Public Access

Author manuscript *Parasitol Res.* Author manuscript; available in PMC 2016 December 01.

Published in final edited form as: *Parasitol Res.* 2015 December ; 114(12): 4431–4439. doi:10.1007/s00436-015-4684-8.

Assessment of blood-brain barrier penetration of miltefosine used to treat a fatal case of granulomatous amebic encephalitis possibly caused by an unusual *Balamuthia mandrillaris* strain

Sharon L. Roy^{1,*}, Jane T. Atkins², Rosemaria Gennuso², Danny Kofos², Rama R. Sriram¹, Thomas P.C. Dorlo^{3,4}, Teresa Hayes⁵, Yvonne Qvarnstrom⁶, Zuzana Kucerova¹, B. Joseph Guglielmo⁷, and Govinda S. Visvesvara¹

¹Division of Foodborne, Waterborne and Environmental Diseases, National Center for Emerging and Zoonotic Infectious Diseases, Centers for Disease Control and Prevention, Atlanta, GA 30329, USA ²Methodist Children's Hospital, San Antonio, TX, 78229 USA ³Department of Pharmacy and Pharmacology, Slotervaart Hospital – The Netherlands Cancer Institute, 1066 EC, Amsterdam, The Netherlands ⁴Utrecht Institute for Pharmaceutical Sciences, Utrecht University, PO Box 80082, Utrecht, the Netherlands ⁵Department of Pathology, Methodist Hospital, San Antonio, TX, 78229 USA ⁶Division of Parasitic Diseases and Malaria, Center for Global Health, Centers for Disease Control and Prevention, Atlanta, GA 30329, USA ⁷School of Pharmacy, Department of Clinical Pharmacy, University of California, San Francisco, CA 94143, USA

Abstract

Balamuthia mandrillaris, a free-living ameba, causes rare but frequently fatal granulomatous amebic encephalitis (GAE). Few patients have survived after receiving experimental drug combinations, with or without brain lesion excisions. Some GAE survivors have been treated with a multi-drug regimen including miltefosine, an investigational anti-leishmanial agent with *in vitro* amebacidal activity. Miltefosine dosing for GAE has been based on leishmaniasis dosing because no data exist in humans concerning its pharmacologic distribution in the central nervous system. We describe results of limited cerebrospinal fluid (CSF) and serum drug level testing performed during clinical management of a child with fatal GAE who was treated with a multiple drug regimen including miltefosine. Brain biopsy specimens, CSF, and sera were tested for *B. mandrillaris* using multiple techniques, including culture, real-time polymerase chain reaction, immunohistochemical techniques, and serology. CSF and serum miltefosine levels were determined using a liquid chromatography method coupled to tandem mass spectrometry. The CSF miltefosine concentration on hospital admission Day 12 was 0.4 µg/mL. The serum miltefosine concentration on Day 37, about 80 hours post-miltefosine treatment, was 15.3 µg/mL. These are the first results confirming some blood-brain barrier penetration by miltefosine in a

Conflict of Interest

Disclaimer

^{*}Please address correspondence to: Sharon L. Roy, str2@cdc.gov; Ph. 404-718-4698; Fax 404-728-8040.

The authors declare that they have no conflicts of interest.

The findings and conclusions in this report are those of the authors and do not necessarily represent the official position of the Centers for Disease Control and Prevention.

human, although with low-level CSF accumulation. Further evaluation of brain parenchyma penetration is required to determine optimal miltefosine dosing for *Balamuthia* GAE, balanced with the drug's toxicity profile. Additionally, the *Balamuthia* isolate was evaluated by real-time PCR, demonstrating genetic variability in18S rRNA sequences and possibly signaling the first identification of multiple *Balamuthia* strains with varying pathogenicities.

Keywords

Balamuthia; granulomatous; encephalitis; miltefosine

Introduction

Balamuthia mandrillaris, a free-living ameba, has been isolated from soil (Schuster et al. 2003; Dunnebacke et al. 2004; Niyyati et al. 2009) and its DNA has been identified in dust by polymerase chain reaction (PCR) (Ahmad et al. 2011). It may also be present in water, having been identified in dogs in contact with stagnant water (Foreman et al. 2004; Finnin et al. 2007). In the United States, the most common disease caused by *Balamuthia* infections is granulomatous amebic encephalitis (GAE), which in a minority of cases is preceded by or concurrent with the development of *Balamuthia*-induced skin lesions (CDC unpublished data). It is likely transmitted by inhalation of airborne cysts or by direct contamination through broken skin. Once *Balamuthia* enters the body, it is believed to spread hematogenously into the central nervous system (CNS) by breaching the blood-brain barrier (Visvesvara et al. 2011; Schuster et al. 2009; Reed et al. 1997). GAE occurs in both immunocompetent and immunocompromised persons of all ages, although *Balamuthia* GAE does appear to be more common among persons of Hispanic ethnicity (Visvesvara et al. 2009, Schuster et al. 2004).

GAE is usually a chronic disease with a prodromal period apparently lasting for several weeks to months. Initial signs and symptoms can include headache, neck stiffness, photophobia, vomiting, personality changes, and tonic-clonic seizures (Visvesvara et al. 2011). More than 200 GAE cases have been reported worldwide (Visvesvara et al. 2011; Schuster et al. 2009). Timely GAE diagnosis is difficult, particularly because of nonspecific symptoms mimicking other types of encephalitis and lack of physician awareness of this disease. Therefore, other cases have likely occurred that were either undiagnosed or misdiagnosed.

Most GAE cases are fatal. Diagnosis is usually made by histochemical methods on biopsied brain tissue obtained late in the clinical course or at autopsy (Visvesvara et al. 2011). Nevertheless, a few patients have survived after biopsies (with or without complete excision of brain lesions) and subsequent treatment with experimental combinations of drugs, including pentamidine isethionate, fluconazole, flucytosine (5-fluorocytosine), sulfadiazine, and a macrolide (azithromycin or clarithromycin) (Deetz et al. 2003; Jung et al. 2004; Bravo et al. 2011; Cary et al. 2010). Miltefosine, an anti-protozoal drug used to treat visceral and cutaneous leishmaniasis, has also shown promise in treating GAE in combination with other anti-amebic drugs (Bravo et al. 2011; Martínez et al. 2010; Centers for Disease Control and

Prevention 2010). Miltefosine, a drug approved by the U.S. Food and Drug Administration (FDA) for the treatment of leishmaniasis (Food and Drug Administration 2015), is not sold in the United States but is available from the Centers for Disease Control and Prevention (CDC) for the treatment of free-living amebae infections under an expanded-access investigational new drug protocol in effect with the FDA (Centers for Disease Control and Prevention 2013). However, appropriate miltefosine dosing for GAE treatment has not been established and currently follows dosing regimens recommended for leishmaniasis treatment, which do not account for blood-brain barrier penetration or brain parenchyma accumulation because leishmaniasis is only rarely associated with neurologic pathology (Petersen and Greenlee 2011). Although miltefosine CNS penetration has been demonstrated in rats (Marschner et al. 1992), no data on CNS distribution in humans exists to guide GAE dosing decisions.

We present a case report of a child with fatal *Balamuthia* GAE and the first data from drug level testing performed in the course of clinical management that demonstrate blood-brain barrier penetration of miltefosine in a human.

Case report

An 11-year-old Texas boy of Hispanic ethnicity was hospitalized one August with a 3-week history of intermittent nausea, vomiting, progressive lethargy, clumsiness, and right-sided weakness resulting in a fall the day before admission. In retrospect, his parents noted neurologic changes dating back to April when he developed altered penmanship and problems reading and conversing; additionally, his grades slipped during the last 9 weeks of the school year and he experienced intermittent vomiting throughout most of the summer. The patient never complained of headaches or visual changes. His past medical history was otherwise unremarkable. He reportedly liked to dig in soil looking for artifacts, like arrowheads.

On admission Day 1, magnetic resonance imaging (MRI) of the brain revealed a nonspecific multifocal process predominantly involving the left cerebral hemisphere in the temporal and frontal lobes with severe edema and mass effect resulting in a midline shift (Figure 1). A tumor was suspected so a brain biopsy was performed on Day 2 and an extra-ventricular drain (EVD) was placed to monitor intracranial pressure post-operatively. Hematoxylin and eosin (H&E)-stained tissue sections showed amebic trophozoites and GAE was diagnosed; the patient was given anti-amebic chemotherapy beginning on Day 3. Table 1 summarizes the patient's multi-drug regimen by hospital day. Indirect immunofluorescence testing (IFA) and real-time PCR performed at CDC later identified the amebae as *Balamuthia mandrillaris*. The patient also had an elevated anti-*Balamuthia* serum titer initially 1:64, considered positive for *Balamuthia* exposure (Schuster et al. 2006b), but rising to 1:256 later in the course of illness.

During the week following hospitalization, the patient became febrile and had increased nausea and vomiting. On Day 5, he had a right-sided focal seizure and received anticonvulsant drugs. On Day 6, he developed twitching in his hands and feet; an electroencephalogram showed no focal seizure activity. He also developed a mild right

hemiparesis and was more lethargic but still arousable, alert, and oriented. Miltefosine was started on Day 7. On Day 8, a repeat MRI revealed a diminished mass effect and midline shift with a mild reduction in lesion enhancement but with extensive areas of edema remaining and an acute left putamen lacunar infarct. His clinical condition remained fairly stable for several days and his right-sided weakness and twitching remained unchanged. However, by Day 20, he had newly developed double vision and another MRI that day showed a new lesion in the left temporal occipital white matter, although he had reduced edema and a resolution of the previous midline shift. Approximately 3 weeks postadmission, his mental and neurologic status worsened significantly and he developed pancreatitis, renal impairment, myoglobinurea, and diarrhea. A MRI brain scan on Day 26 showed multiple new foci in the white matter. By Day 32, he had complete right hemiparesis, could say only a few words and follow simple commands, had lost his gag reflex, and had developed aspiration pneumonia. Miltefosine was discontinued on Day 34 (see Table 1). He received a tracheostomy about 5.5 weeks post-admission but never regained full alertness after post-operative sedation was lifted. Follow-up MRIs revealed progressing multifocal lesions in the right temporal/parietal lobe, left parietal lobe/thalamus, posterior fossa, and cerebellum. He was placed in palliative care on Day 49 and by Day 54 showed very little spontaneous respiratory effort. He was pronounced dead 61 days postadmission.

Materials and methods

Several specimens were sent to CDC for further testing, including brain tissue removed at biopsy and autopsy, and cerebrospinal fluid (CSF) and sera obtained during the clinical course. CSF and a portion of fresh brain tissue (macerated) were separately inoculated into human lung fibroblast (HLF) monolayers. The HLF cell cultures were sub-cultured periodically and amebae were harvested and stored at -80° C. The amebae stored at -80° C were thawed and disrupted and the resulting protein antigens were subjected to SDS-PAGE (Kucerova et al. 2011). Separated proteins were silver stained and compared with protein profiles of other isolates (Kucerova et al. 2011). Real-time PCR (Qvarnstrom et al. 2006) was performed on DNA from brain tissue, CSF and cultured amebae, extracted using the DNeasy tissue and blood kit (QIAGEN). Mitochondrial and nuclear small subunit ribosomal genes were amplified and sequenced as previously described (Booton et al. 2003a; Booton et al. 2003b). The mitochondrial gene (16S rRNA) was amplified twice and Sanger sequenced in both directions, resulting in 2- to 6-fold sequencing coverage at all positions. The PCR product from the nuclear gene (18S rRNA) was cloned as described elsewhere since it could not be sequenced directly due to overlapping peaks in the chromatograms (Qvarnstrom 2013). Two clones were sequenced with at least 4-fold coverage at all positions; the two clones differed in just two positions towards the end of the gene. Consensus DNA sequences from the 18S and the 16S rRNA genes were deposited in GenBank with accession numbers JX524850 and JX524851, respectively. Formalin-fixed tissues from brain, optic nerve, lungs, liver, pancreas, and spleen were embedded in paraffin and sectioned. Sections were either stained with H&E or reacted with rabbit anti-Balamuthia antiserum (IFA) as described previously (Visvesvara et al. 1990) and examined using an Olympus BX-60 microscope. Anti-Acanthamoeba serum served as a negative control because anti-

Balamuthia antibodies do not cross react with anti-Acanthamoeba antibodies (Kucerova et al. 2011; Huang et al. 1999; Kiderlen et al. 2009). As with brain tissue, CSF was also cultured (Visvesvara et al. 1990; Visvesvara et al. 1993) and tested by real-time PCR. Multiple serum samples were tested for anti-Balamuthia antibodies by IFA (Schuster et al. 2006b). Miltefosine levels in CSF and serum samples were analyzed by a validated liquid chromatography method coupled to tandem mass spectrometry (LC-MS/MS) with slight adaptations (Dorlo et al. 2008a). These samples were diluted (1:20) in blank human sodium EDTA plasma (Bioreclamation Inc., Hicksville, NY, USA) and further processed as previously described (Dorlo et al. 2008a). Samples were quantified based on a calibration line (4-2000 ng/mL) in human plasma. After sample preparation with phenyl-based solid phase extraction (SPE) and chromatographic separation on a Gemini C_{18} column (150 mm \times 4.6 mm, 5 µm) using 10mM NH₄OH in methanol: water (95:5, v/v) as a mobile phase, samples were analyzed employing an API365 triple quadrupole mass spectrometer (Sciex, Thornhill, ON, Canada). Accuracy and precision were within ±15% deviation on all concentration levels and the lower limit of quantitation (in plasma) was 4 ng/mL (Dorlo et al. 2008a).

Results

Balamuthia began to be noticeable within one week in the HLF cell cultures inoculated with CSF and brain tissue. Amebae consumed, multiplied, and destroyed the HLF monolayer initially within two weeks and thereafter within three days on new platings, depending upon the numbers of amebae inoculated. Amebae converted to cysts when all of the monolayer was consumed. Both trophozoites and cysts of the isolate, designated as CDC:V630, were considerably smaller than the index *Balamuthia* organism originally isolated from a baboon brain (Visvesvara et al. 1990). However, they were morphologically similar to this index organism and other isolates of *Balamuthia*. Silver-stained protein profiles of cultured amebae revealed a complex pattern and produced major bands ranging from 200 to 10 kDa, but were more or less similar to that of the index isolate (Visvesvara et al. 1990).

Brain tissue and CSF from the patient, as well as the CDC:V630 culture, tested positive for *B. mandrillaris* in a real-time PCR assay developed to detect pathogenic free-living amebae in clinical specimens. On further molecular examination of the CDC:V630 culture, the mitochondrial small subunit ribosomal gene (16S rRNA) fragment was 1,075 base pairs in length and exhibited 98.6%–99.5% sequence similarity to corresponding sequences from other isolates of *B. mandrillaris*, with the highest similarity score to the V451 strain isolated previously (Booton et al. 2003a). This degree of variation is within the range previously found among *B. mandrillaris* 16S rRNA genes (Booton et al. 2003a). However, the nuclear small subunit ribosomal gene (18S rRNA) showed sequence divergence from existing sequences in the GenBank database (http://www.ncbi.nlm.nih.gov/genbank/index.html); the V630 isolate differed in 20 out of 1,969 nucleotide positions (including 11 transitions, 4 transversions, and 5 indels) from the other *B. mandrillaris* isolates in GenBank (Figure 2).

On microscopic examination of H&E-stained sections, the brain and optic nerve appeared necrotic and amebae characterized by single nuclei were seen interspersed with degraded tissue (Figure 3a). Intense necrotic inflammation was evident with large numbers of

lymphocytes and polymorphonuclear leukocytes. Abundant amebae were seen in the necrotic optic nerve. Cysts were not evident in the tissue sections. The tissue sections examined by IFA reacted intensely with the rabbit anti-*B. mandrillaris* serum and produced fluorescence (Figure 3b). Negative reaction was seen with the rabbit anti-*Acanthamoeba* serum. Sections of the lung stained with H&E showed inflammation but amebae were not readily seen. However, the anti-*Balamuthia*-treated lung sections revealed a couple of foci of intense fluorescence and closer examination revealed a few glowing amebae (Figure 3c–d). All other tissue sections were negative for amebae.

The patient's serum samples produced high IFA titers for *Balamuthia* (from 1:64 to 1:256). Serum titers for anti-*Balamuthia* antibodies range from none to about 1:32 in patients without *Balamuthia* GAE and a titer of 1:64 or higher is considered a positive immune response (Schuster et al. 2006b).

Mass spectrometry analyses of miltefosine concentrations in the CSF and serum are summarized in Table 2. From Days 7–34, the patient received 50 mg miltefosine per nasogastric tube (NG) twice daily, corresponding to 2.65 mg/kg/day. On Day 12, miltefosine was first detected on analysis of ventricular CSF collected in the external bag of the EVD placed on Day 2 following the brain biopsy. The EVD was removed on admission Day 12 and thereafter no further CSF/ventricular fluid samples were available for testing. The only serum sample was tested for miltefosine on Day 37, about 80 hours after termination of miltefosine treatment when the patient had developed acute renal insufficiency (creatinine 4.2 mg/dL, BUN 87 mg/dL) and pancreatitis, presumed to be due to pentamidine.

Discussion

B. mandrillaris is the only known species of the genus *Balamuthia* (Visvesvara et al. 2011). In our patient, the nuclear small subunit ribosomal gene (18S rRNA) of his isolate (CDC:V630) showed quite a few sequence divergences from existing sequences in GenBank. This was unexpected since all previously determined 18S rRNA sequences from *B. mandrillaris* have been 100% identical, indicating that there is more DNA sequence divergence within the *Balamuthia* genus than previously thought and that the 16S rRNA gene may not be the best locus to explore that variability. Furthermore, this isolate was considerably smaller in size compared to other *B. mandrillaris* with varying pathogenicities, which could help explain the elevated anti-*Balamuthia* antibody levels observed in some asymptomatic but presumably exposed individuals in Africa and Australia (Huang et al. 1999; Kiderlen et al. 2009).

When *Balamuthia* exposure results in GAE, it is generally fatal. Many drug combinations have been administered to *Balamuthia* GAE patients but few have recovered (Deetz et al. 2003; Jung et al. 2004; Bravo et al. 2011; Cary et al. 2010; Martínez et al. 2010; Centers for Disease Control and Prevention 2010) and effective treatment has not yet been established. Our patient was treated with corticosteroids and multiple antimicrobials. One of the antimicrobials given to our patient was miltefosine. Miltefosine is an orally administered alkylphosphocholine compound that was originally developed as an anti-cancer drug (Eibl

and Unger 1990). However, for infectious diseases, it has mainly been used as an antiprotozoal drug and the World Health Organization (WHO) lists miltefosine in its essential medicines formulary as an anti-leishmaniasis medicine (World Health Organization, 2015). Miltefosine is currently approved for treatment of leishmaniasis in the United States by FDA (U.S. Food and Drug Administration, 2015). Recently, miltefosine has not only shown good *in vitro* activity against free-living amebae but has also appeared promising in treating patients with *Balamuthia* GAE, in combination with other drugs (Bravo et al., 2011; Martínez et al. 2010; Centers for Disease Control and Prevention 2010). Our patient received 53 doses of miltefosine (50 mg BID) over 26.5 days (Days 7–34). After an initial stabilization of symptoms, miltefosine was discontinued 27 days prior to death due to progression of neurologic deterioration, development of multiple organ dysfunction due to presumed drug toxicities, and uncertainty of the contributing role of miltefosine to these toxicities. At the time, no information was available in the literature about CNS penetration of oral miltefosine to guide drug dosing during his clinical course. Drug level testing on available CSF and serum samples was therefore performed.

The presence of miltefosine in our patient's CSF 5 days after initiation of miltefosine treatment indicated penetration of miltefosine through the blood-brain barrier, although disruption of the barrier due to Balamuthia infection could not be excluded. Moderate brain tissue penetration of miltefosine was previously demonstrated in rats (Marschner et al. 1992) but has never been evaluated in humans and was not evaluated directly in our patient. However, some conclusions can still be suggested with our limited CSF and serum samples. Our patient's serum level approximately 80 hours after miltefosine discontinuation was 15.3 µg/mL. Taking into account the known miltefosine initial elimination half-life of approximately 7 days (Dorlo et al. 2008b; Dorlo et al. 2012b), the extrapolated steady-state serum concentration at the time of miltefosine discontinuation would have approximated 21.3 µg/mL. The *in vitro* minimum amebacidal concentration (MAC) of miltefosine for some *Balamuthia* isolates has been shown to be 16.3 μ g/mL (40 μ M), with variation in sensitivity between strains (Schuster et al. 2006a). Although this value might not be comparable between labs due to the use of different assay methodologies and is likely difficult to extrapolate to the in vivo situation, in particular because of the use of protein-rich culture media (Schuster and Visvesvara 1996), the approximated serum miltefosine level at the time of discontinuation exceeded this MAC. However, this MAC value must be interpreted with caution. Miltefosine is 95% protein-bound (Dorlo et al. 2008b, Dorlo et al. 2012a). Consequently, only 5% of the total serum concentration represents free drug. If the pharmacodynamics of anti-amebic agents is similar to antibacterial agents, then only the free drug fraction would be expected to be pharmacologically active. The original in vitro MAC experiments used protein-rich culture media (Schuster and Visvesvara 1996) but did not account for the effects of potential protein binding in the MAC calculations. Therefore, the MAC represents the total miltefosine concentration, not the free miltefosine concentration, and cannot be used as a basis of comparison for the latter. Penetration of miltefosine from serum into CSF and brain parenchymal tissue is of additional and particular importance. The miltefosine CSF level in our patient on Day 12 after 9 doses (50 mg per dose) of the drug over 5 days was $0.4 \mu g/mL$, a level much less than that expected to be efficacious in the treatment of *Balamuthia* infection. Assuming that the serum concentration was between 10–

 $20 \,\mu\text{g/mL}$ on Day 12, given the 7-day half-life and the fact that steady state of the drug had not yet been reached, this suggests only 2-4% passage across the blood-brain-barrier. Further, depending upon the concentration of protein in CSF, the free drug level was likely substantially less than the total drug level achieved in CSF. While these results may suggest that miltefosine would not be effective in the treatment of meningitis (measured CSF levels), miltefosine might still be effective in treating encephalitis (unmeasured brain parenchymal levels) since the primary infection site for *Balamuthia* is brain parenchyma, not the meninges. There is precedence for other agents that pass poorly into CSF, such as macrolides, penetrating well into brain parenchyma (Nau et al. 2010; Jaruratanasirikul et al. 1996). Despite our patient's measured drug levels, miltefosine has shown promise in treating other patients with *Balamuthia* GAE, in combination with other drugs (Bravo et al., 2011; Martínez et al. 2010; Centers for Disease Control and Prevention 2010). It is possible that the observed success of miltefosine in reported GAE cases may be due to superior penetration into brain parenchyma when compared to CSF. Moreover, in addition to its direct amebacidal effects, previously demonstrated miltefosine immunomodulatory effects may also play a role (Wadhone et al. 2009).

Conclusion

Balamuthia GAE, while rare, continues to have devastating outcomes and high mortality. Even with rapid diagnosis and interventional therapy, our case was fatal. The ameba isolated and cultured from this patient differed in size and ribosomal DNA sequences from previously identified *B. mandrillaris* isolates, suggesting there may be multiple strains of *B. mandrillaris* that may affect pathogenicity and drug resistance. Further investigation of *Balamuthia* through strain typing and genome sequencing should be considered.

CSF drug level testing performed during clinical management of a child with fatal *Balamuthia* GAE demonstrated for the first time that miltefosine, an anti-leishmanial agent with *in vitro* amebacidal activity, penetrates the blood-brain barrier to a limited extent in a human. Although miltefosine might hold promise as an adjunct to the current experimental drug cocktail now used to treat *Balamuthia* GAE, more research is needed to find the most effective doses and optimal drug combination. Given our patient's death after receiving 2.65 mg/kg/day of miltefosine and considering that pediatric patients need a higher mg/kg dosage compared to adults to achieve a similar level of miltefosine exposure (Dorlo et al. 2012b), a higher daily miltefosine dosage might be considered in future *Balamuthia* GAE cases if the apparent moderate gastrointestinal and moderate liver toxicity caused by this drug can be controlled.

References

- Ahmad AF, Andrews PW, Kilvington S. Development of a nested PCR for environmental detection of the pathogenic free-living amoeba *Balamuthia mandrillaris*. J Eukaryot Microbiol. 2011; 58:269– 271.10.1111/j.1550-7408.2011.00541.x [PubMed: 21435080]
- Booton GC, Carmichael JR, Visvesvara GS, Byers TJ, Fuerst P. Genotyping of *Balamuthia mandrillaris* based on nuclear 18S and mitochondrial 16S rRNA genes. Am J Trop Med Hyg. 2003a; 68:65–69. [PubMed: 12556151]

- Booton GC, Carmichael JR, Visvesvara GS, Byers TJ, Fuerst PA. Identification of *Balamuthia mandrillaris* by PCR assay using the mitochondrial 16S rRNA gene as a target. J Clin Microbiol. 2003b; 41:453–455. [PubMed: 12517892]
- Bravo FG, Alvarez PJ, Gotuzzo E. *Balamuthia mandrillaris* infection of the skin and central nervous system: an emerging disease of concern to many specialties in medicine. Curr Opin Infect Dis. 2011; 24:112–117.10.1097/QCO.0b013e3283428d1e [PubMed: 21192259]
- Cary LC, Maul E, Potter C, Wong P, Nelson PT, Given C 2nd, Robertson W Jr. Balamuthia mandrillaris meningoencephalitis: survival of a pediatric patient. Pediatrics. 2010; 125:e699– 703.10.1542/peds.2009-1797 [PubMed: 20123772]
- Centers for Disease Control and Prevention. *Balamuthia mandrillaris* transmitted through organ transplantation—Mississippi, 2009. MMWR Morb Mortal Wkly Rep. 2010; 59:1165–1170. [PubMed: 20847719]
- Centers for Disease Control and Prevention. Investigational drug available directly from CDC for the treatment of infections with free-living amebae. MMWR Morb Mortal Wkly Rep. 2013; 62:666. [PubMed: 23965830]
- Deetz TR, Sawyer MH, Billman G, Schuster FL, Visvesvara GS. Successful treatment of *Balamuthia* amoebic encephalitis: presentation of two cases. Clin Infect Dis. 2003; 37:1304–1312. [PubMed: 14583863]
- Dorlo TP, Balasegaram M, Beijnen JH, de Vries PJ. Miltefosine: a review of its pharmacology and therapeutic efficacy in the treatment of leishmaniasis. J Antimicrob Chemother. 2012a; 67:2576– 2597.10.1093/jac/dks275 [PubMed: 22833634]
- Dorlo TPC, Hillebrand MJX, Rosing H, Eggelte TA, de Vries PJ, Beijnen JH. Development and validation of a quantitative assay for the measurement of miltefosine in human plasma by liquid chromatography-tandem mass spectrometry. J Chromatogr B Analyt Technol Biomed Life Sci. 2008a; 865:55–62.10.1016/j.jchromb.2008.02.005
- Dorlo TP, Huitema AD, Beijnen JH, de Vries PJ. Optimal dosing of miltefosine in children and adults with visceral leishmaniasis. Antimicrob Agents Chemother. 2012b; 56:3864–3872.10.1128/AAC. 00292-12 [PubMed: 22585212]
- Dorlo TP, van Thiel PP, Huitema AD, Keizer RJ, de Vries HJ, Beijnen JH, de Vries PJ. Pharmacokinetics of miltefosine in Old World cutaneous leishmaniasis patients. Antimicrob Agents Chemother. 2008b; 52:2855–2860.10.1128/AAC.00014-08 [PubMed: 18519729]
- Dunnebacke TH, Schuster FL, Yagi S, Booton GC. *Balamuthia mandrillaris* from soil samples. Microbiology. 2004; 150:2837–2842. [PubMed: 15347743]
- Eibl H, Unger C. Hexadecylphosphocholine: a new and selective antitumor drug. Cancer Treat Rev. 1990; 17:233–242. [PubMed: 2272038]
- Finnin PJ, Visvesvara GS, Campbell BE, Fry DR, Gasser RB. Multifocal *Balamuthia mandrillaris* infection in a dog in Australia. Parasitol Res. 2007; 100:423–426. [PubMed: 17033842]
- Food and Drug Administration. [Accessed 01 July 2015] Impavido/Miltefosine—Label and Approval History. Drugs@FDA. 2015. http://www.accessdata.fda.gov/scripts/cder/drugsatfda/index.cfm? fuseaction=Search.Label_ApprovalHistory#apphist
- Foreman O, Sykes J, Ball L, Yang N, De Cock H. Disseminated infection with *Balamuthia mandrillaris* in a dog. Vet Pathol. 2004; 41:506–510. [PubMed: 15347823]
- Huang ZH, Ferrante A, Carter RF. Serum antibodies to *Balamuthia mandrillaris*, a free-living amoeba recently demonstrated to cause granulomatous amoebic encephalitis. J Infect Dis. 1999; 179:1305– 1208. [PubMed: 10191243]
- Jaruratanasirikul S, Hortiwakul R, Tantisarasart T, Phuenpathom N, Tussanasunthornwong S. Distribution of azithromycin into brain tissue, cerebrospinal fluid, and aqueous humor of the eye. Antimicrob Agents Chemother. 1996; 40:825–826. [PubMed: 8851625]
- Jung S, Schelper RL, Visvesvara GS, Chang HT. *Balamuthia mandrillaris* meningoencephalitis in an immunocompetent patient: an unusual clinical course and a favorable outcome. Arch Pathol Lab Med. 2004; 128:466–468. [PubMed: 15043486]
- Kiderlen AF, Radam E, Tata PS. Assessment of *Balamuthia mandrillaris*-specific serum antibody by flow cytometry. Parasitol Res. 2009; 104:663–670.10.1007/s00436-008-1243-6 [PubMed: 19039606]

- Kucerova Z, Sriram R, Wilkins PP, Visvesvara GS. Identification of antigenic targets for immunodetection of *Balamuthia mandrillaris*. Clin Vaccine Immunol. 2011; 18:1297– 1301.10.1128/CVI.05082-11 [PubMed: 21653740]
- Marschner M, Kötting J, Eibl H, Unger C. Distribution of hexadecylphosphocholine and octadecylmethyl-glycero-3-phosphocholine in rat tissues during steady-state treatment. Cancer Chemother Pharmacol. 1992; 31:18–22. [PubMed: 1458555]
- Martínez DY, Seas C, Bravo C, Legua P, Ramos C, Cabello AM, Gotuzzo E. Successful treatment of *Balamuthia mandrillaris* amoebic infection with extensive neurological and cutaneous involvement. Clin Infect Dis. 2010; 51:e7–11.10.1086/653609 [PubMed: 20550438]
- Nau R, Sörgel F, Eiffert H. Penetration of drugs through the blood-cerebrospinal fluid/blood-brain barrier for treatment of central nervous system infections. Clin Microbiol Rev. 2010; 23:858– 883.10.1128/CMR.00007-10 [PubMed: 20930076]
- Niyyati M, Lorenzo-Morales J, Rezaeian M, Martin-Navarro CM, Haghi AM, Maciver SK, Valladares B. Isolation of *Balamuthia mandrillaris* from urban dust, free of known infectious involvement. Parasitol Res. 2009; 106:279–281.10.1007/s00436-009-1592-9 [PubMed: 19685076]
- Petersen CA, Greenlee MHW. Neurologic manifestations of *Leishmania* spp. infection. J Neuroparasitology. 2011; 210.4303/jnp/N110401
- Qvarnstrom Y, Nerad TA, Visvesvara GS. Characterization of a new pathogenic Acanthamoeba species, A. byersi n. sp., isolated from a human with fatal amoebic encephalitis. J Eukaryot Microbiol. 2013; 60:626–633.10.1111/jeu.12069 [PubMed: 23879685]
- Qvarnstrom Y, Visvesvara GS, Sriram R, da Silva AJ. Multiplex real-time PCR assay for simultaneous detection of Acanthamoeba spp., Balamuthia mandrillaris, and Naegleria fowleri. J Clin Microbiol. 2006; 44:3589–3595. [PubMed: 17021087]
- Reed RP, Cooke-Yarborough CM, Jaquiery AL, Grimwood K, Kemp AS, Su JC, Forsyth JRL. Fatal granulomatous amoebic encephalitis caused by *Balamuthia mandrillaris*. Med J Aust. 1997; 167:82–84. [PubMed: 9251693]
- Schuster FL, Dunnebacke TH, Booton GC, Yagi S, Kohlmeier CK, Glaser C, Vugia D, Bakardjiev A, Azimi P, Maddux-Gonzalez M, Visvesvara GS. Environmental isolation of *Balamuthia mandrillaris* associated with a case of amebic encephalitis. J Clin Microbiol. 2003; 41:3175–3180. [PubMed: 12843060]
- Schuster FL, Glaser C, Honarmand S, Maguire JH, Visvesvara GS. *Balamuthia* amebic encephalitis risk, Hispanic Americans. Emerg Infect Dis. 2004; 10:1510–1512. [PubMed: 15503402]
- Schuster FL, Guglielmo BJ, Visvesvara GS. In-vitro activity of miltefosine and voriconazole on clinical isolates of free-living amoebas: *Balamuthia mandrillaris, Acanthamoeba* spp., and *Naegleria fowleri*. J Eukaryot Microbiol. 2006a; 53:121–126. [PubMed: 16579814]
- Schuster FL, Honarmand S, Visvesvara GS, Glaser CA. Detection of antibodies against free-living amoebae *Balamuthia mandrillaris* and *Acanthamoeba* species in a population of patients with encephalitis. Clin Infect Dis. 2006b; 42:1260–1265. [PubMed: 16586385]
- Schuster FL, Visvesvara GS. Axenic growth and drug sensitivity studies of *Balamuthia mandrillaris*, an agent of amebic meningoencephalitis in humans and other animals. J Clin Microbiol. 1996; 34:385–388. [PubMed: 8789020]
- Schuster FL, Yagi S, Gavali S, Michelson D, Raghavan R, Blomquist I, Glastonbury C, Boll en AW, Scharnhorst D, Reed SL, Kuriyama S, Visvesvara GS, Glaser CA. Under the radar: *Balamuthia* amebic encephalitis. Clin Infect Dis. 2009; 7:879–887.10.1086/597260 [PubMed: 19236272]
- U.S. Food and Drug Administration. [Accessed 27 March 2015] Impavido (Miltefosine). Drugs@FDA —FDA Approved Drug Products. 2014. http://www.accessdata.fda.gov/scripts/cder/drugsatfda/ index.cfm?fuseaction=Search.DrugDetails
- Visvesvara GS, Martinez AJ, Schuster FL, Leitch GJ, Wallace SV, Sawyer TK, Anderson M. Leptomyxid ameba, a new agent of amebic meningoencephalitis in humans and animals. J Clin Microbiol. 1990; 28:2750–2756. [PubMed: 2280005]
- Visvesvara, GS.; Roy, S.; Maguire, JH. Pathogenic and opportunistic free-living amebae: Acanthamoeba spp., Balamuthia mandrillaris, Naegleria fowleri, and Sappinia pedata. In: Guerrant, RL.; Walker, DH.; Weller, PF., editors. Tropical infectious diseases—principles,

pathogens, & practice. 3. Elsevier; Churchill Livingstone, Philadelphia: 2011. p. 707-713.p. 707-713.

- Visvesvara GS, Schuster FL, Martinez AJ. Balamuthia mandrillaris, N. G., N. Sp., agent of amebic meningoencephalitis in humans and animals. J Eukaryot Microbiol. 1993; 40:504–514. [PubMed: 8330028]
- Wadhone P, Maiti M, Agarwal R, Kamat V, Martin S, Saha B. Miltefosine promotes IFN-gammadominated anti-leishmanial immune response. J Immunol. 2009; 182:7146–7154.10.4049/ jimmunol.0803859 [PubMed: 19454711]
- World Health Organization. Miltefosine (Inclusion)—Adults and Children. 18th Expert Committee on the Selection and Use of Essential Medicines; World Health Organization; 2011. http://www.who.int/selection_medicines/committees/expert/18/applications/miltefosine/en/

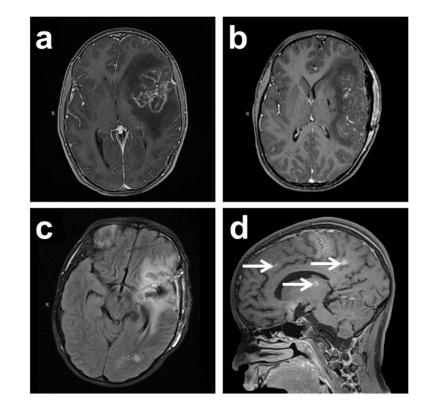

Fig. 1.

Magnetic resonance imaging (MRI) of the brain during the patient's clinical course. (a). Initial MRI on admission Day 1 revealed a nonspecific multifocal lesion involving the left frontal temporal lobe with surrounding edema and midline shift. (b). MRI on Day 8 revealed postoperative changes with diminished mass effect and midline shift. (c). MRI on Day 20 (flair axial image) revealed a new lesion in left temporo-occipital white matter (arrow) and further reduction in edema with resolution of midline shift. (d). MRI on Day 26 (T1 sagittal image) revealed numerous new foci throughout the brain (arrows)

								Nucl	eotide	e Posit	tion ir	n Align	ment							
Strain (GenBank #)	116	245	295	302	666	767	772	776	792	795	1025	1143	1160	1341	1477	1481	1500	1533	1818	1872
V039 (AF477019)	т	-	С	т	т	т	т	С	Α	А	С	С	G	т	G	G	С	т	С	С
V188 (AF477020)	т	-	С	т	т	т	т	С	Α	А	С	С	G	т	G	G	С	т	С	С
V433 (AF477021)	т	-	С	т	т	т	т	С	А	А	С	С	G	т	G	G	С	т	С	С
V451 (AF477022)	т	-	С	т	т	т	т	С	А	А	С	С	G	т	G	G	С	т	С	С
V630 (JX524850)	-	G	G	С	С	С	С	-	G	G	т	т	т	G	Α	Α	т	-	G	-

Fig. 2.

Variable positions in the 18S rRNA gene sequences from *Balamuthia mandrillaris* isolates available in GenBank as of 2013. The alignment was made with ClustalW using Geneious v7.1.5. A dash (-) indicate an insertion/deletion. Total length of alignment was 1,973 base pairs. The isolate from the patient described in this report was designated as CDC:V630

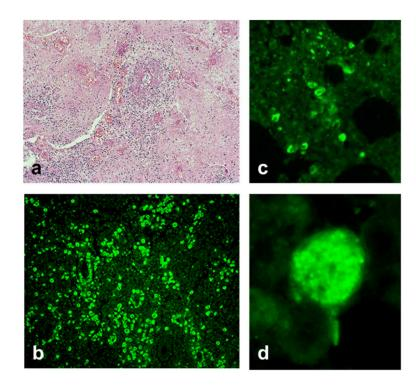

Fig. 3.

Hematoxylin and eosin (H&E) or indirect immunofluorescence (IFA) staining of tissue sections. (a) A section of brain stained with H&E—*Balamuthia* amebae are seen interspersed within the tissue at magnification X 100. (b) A similar section of brain reacted with anti-*Balamuthia mandrillaris* serum in the IFA test at magnification X 100. (c) IFA reactivity of *Balamuthia* amebae in a section of lung at magnification X 100 indicating dissemination of amebae into the lung. (d) A high power (magnification X 1,000) view of an ameba in the lung by IFA staining

Table 1

Drugs administered to a patient with *Balamuthia mandrillaris* granulomatous amebic encephalitis, United States, 2010

Drug	Initiation Date (Hospital Admission Day)	Duration	Dose	Comments			
Dexamethasone	Day 1 25 days		4mg IV every 6 hours, slowly tapered	Anti-inflammatory drug for cerebral edema			
Fosphenytioin	Day 1	4 days	100 mg IV every 12 hours	Anticonvulsant drug			
Liposomal amphotericin B Day 2		3 days	380 mg IV daily (10 mg/kg/day)	Anti-amebic drug; first administered at initial suspicion of GAE, discontinued in favor of more specific anti- <i>Balamuthia</i> therapy			
Azithromycin	Day 3	58 days 750 mg IV daily		Anti-amebic drug			
Fluconazole	Day 3		400 mg IV daily	Anti-amebic drug adjusted for renal insufficiency			
5-fluorocytosine (5FC)	Day 3	58 days	1000 to 1425 mg per nasogastric tube (NG) every 6 hours	Anti-amebic drug adjusted based on levels			
Pentamidine	entamidine Day 3		160 mg IV daily	Anti-amebic drug discontinued due to pancreatitis and electrolyte problems			
Sulfadiazine	fadiazine Day 3		500 mg PO and NG every 6 hours	Anti-amebic drug			
Levetiracetam	Day 5	12 days	400mg IV every 12 hours	Anticonvulsant drug			
Miltefosine	Day 7	26.5 days	50 mg NG twice daily (2.65 mg/kg/day)	Anti-amebic drug discontinued prior to death due to progression of neurologic deterioration, development of multiple organ dysfunction due to presumed drug toxicities, and uncertainty of the contributing role of miltefosine to these toxicities			
Phenobarbital	Phenobarbital Day 14		55 to 110 mg IV every 12 hours	Anticonvulsant drug			
Valproate	Day 20	4 days	500 mg IV every 12 hours	Anticonvulsant drug			
Lorazapam	Day 21	23 days	1.0–2.5 mg IV every 8 hrs, with additional doses as required	Anticonvulsant drug			
Metronidazole	onidazole Day 22 39		370 mg IV every 6 hours	Anti-amebic drug for a new brain lesion discovered on MRI on Day 20			
Thioridazine	Thioridazine Day 26		15 mg NG twice daily	Anti-psychotic drug and might also have anti-amebic activity			
Methylprednisolone	Day 47	14 days	20 mg IV every 6 hours	Anti-inflammatory drug for cerebral edema			

Table 2

Miltefosine levels in the cerebrospinal fluid and serum of a patient with *Balamuthia mandrillaris* granulomatous amebic encephalitis, United States, 2010

Specimen Type	Collection Date (Hospital Admission Day)	Days After Initiation of Miltefosine Treatment ^a	Miltefosine Concentration (µg/mL) ^b
CSF	Day 6	-1	0 (<lod) <sup="">C</lod)>
CSF	Day 6	-1	0 (<lod) <sup="">C</lod)>
CSF	Day 12	5	0.4
Serum	Day 37	30 (about 80 hours after last dose)	15.3 d

 a First dose of miltefosine (50 mg twice daily) administered on Day 7 and last dose administered on Day 34.

^bAnalyzed on API365 LC-MS/MS equipment; dilution of CSF and sample pretreatment using phenyl-based solid phase reaction.

^cLOD = Limit of detection; not determined for miltefosine in CSF but is probably below 20 ng/mL.

 d At this time, patient had developed acute renal insufficiency (creatinine 4.2 mg/dL, BUN 87 mg/dL) and pancreatitis presumed to be due to pentamidine.