UC Irvine

Clinical Practice and Cases in Emergency Medicine

Title

Spinal Epidural Abscess Complicated by Meningitis, Sepsis and Thrombocytopenia in a Patient Lacking Traditional Risk Factors

Permalink

https://escholarship.org/uc/item/0b50c7ms

Journal

Clinical Practice and Cases in Emergency Medicine, 1(2)

Authors

Spano, Christian Ward, Michael Zagelbaum, Nicole

Publication Date

2017

DOI

10.5811/cpcem.2016.12.33001

Copyright Information

Copyright 2017 by the author(s). This work is made available under the terms of a Creative Commons Attribution License, available at https://creativecommons.org/licenses/by/4.0/

Peer reviewed

Spinal Epidural Abscess Complicated by Meningitis, Sepsis and Thrombocytopenia in a Patient Lacking Traditional Risk Factors

Christian Spano, MD* Michael Ward, DO† Nicole Zagelbaum, DO† *Orange Regional Medical Center, Department of Emergency Medicine, Middletown, New York

[†]Touro College of Osteopathic Medicine, Middletown, New York

Section Editor: Rick A. McPheeters, DO

Submission history: Submitted October 28, 2016; Revision received December 13, 2016; Accepted December 19, 2016

Electronically published March 15, 2017

Full text available through open access at http://escholarship.org/uc/uciem_cpcem

DOI: 10.5811/cpcem.2016.12.33001

Spinal epidural abscess is a rare diagnosis with a classic triad of fever, spinal pain and neurologic deficits. Only a small proportion of patients have all three findings, making the diagnosis challenging. Here we present a case of cervical and thoracic spinal epidural abscess complicated by meningitis, sepsis and thrombocytopenia in a patient lacking traditional risk factors. The patient was initially treated non-operatively secondary to thrombocytopenia but subsequently required transfer to a tertiary care facility for surgical drainage after clinical deterioration. This case report highlights the need for a high index of suspicion and low threshold for imaging when considering this rare but potentially deadly condition. [Clin Pract Cases Emerg Med. 2017;1(2):115–117.]

INTRODUCTION

Epidural abscesses remains a diagnosis of concern among emergency physicians, as they often present with nonspecific symptoms that can quickly progress to permanent disability and death if not identified and treated early. Predisposing risk factors include a history of intravenous (IV) drug use, immunodeficiency, skin and soft tissue infections, trauma, and degenerative joint disease. Iatrogenic causes have been identified to be a result of procedures including neurostimulation, epidural injections, and catheterization. Although the diagnosis remains rare, the number of confirmed cases has doubled over the past two decades from one of every 20,000 admissions to one of every 10,000. Explanations for the dramatic rise include better detection via magnetic resonance imaging (MRI) and increased use of invasive spinal instrumentation, as well as increasing IV drug use. 67

The most common presenting symptoms include back pain and fever, which progress to focal neurologic deficits and bowel/urine incontinence. Existing case reports have outlined rare presenting symptoms including abdominal pain, anterior chest pain, and cauda equina syndrome highlighting the frequent delay in diagnosis. Here we present a case of a healthy white male lacking traditional risk factors who presented to our community emergency department (ED)

with a chief complaint of shortness of breath who was found to have a cervical and thoracic spinal epidural abscess that was complicated by meningitis, sepsis and thrombocytopenia, thwarting immediate surgical decompression.

CASE REPORT

The patient was a 65-year-old healthy, white, married, non-drinking, non-smoking educated male who presented to our ED complaining of generalized illness and shortness of breath. He reported experiencing generalized fatigue with rapid breathing over the prior 2 - 3 days but denied any cough, lower extremity edema, rashes or chest pain. He reported feeling "feverish" but did not take his temperature during the course of his illness. Although the patient didn't initially complain of neck or back pain, review of systems revealed mild neck discomfort with bilateral hand paresthesias, but the patient quickly dismissed these symptoms as related to chronic neck pain exacerbated by increased physical activity over the prior one week. He also reported a mild headache. The patient's son reported that he appeared to be confused at times over the preceding week. The patient denied any previous medical history and his surgical history was only significant for a transmetatarsal amputation one-year prior for a traumatic foot injury. The patient denied any history of IV drug use.

Vital signs of note included a rectal temperature of 100.4, oxygen saturation of 94% on room air, a heart rate of 110 beats per minute and a respiratory rate of 22 respirations per minute. His lungs were clear to auscultation and he did not have any cardiac murmurs. Skin exam revealed a chronic-appearing draining sinus at the site of a previous transmetatarsal amputation of the right foot. There was no surrounding cellulitis or purulent drainage from the wound, which was draining serous fluid at time of exam. His strength and reflexes were normal, but sensation to light touch was decreased along the C5 and C6 dermatome bilaterally. Neck exam revealed nuchal rigidity. There was no midline bony tenderness on the cervical, thoracic or lumbar spine.

Initial ED laboratory evaluation was significant for leukocytosis of 20.7 10³/uL with 80% neutrophils and 12% bands, and thrombocytopenia of 71 10³/uL. The patient's basic metabolic profile was unremarkable with a glucose of 126 mg/dl. Given the patient's fever, nuchal rigidity and reported confusion by family members, meningitis remained high on the differential diagnosis. A lumbar puncture was performed in the ED, which yielded cloudy cerebral spinal fluid (Image 1b) with a glucose of 10 mg/dL, white blood cell count of 1670 cells/uL and red blood cell count of 78 cells/uL. Cerebrospinal fluid microscopy revealed many polymorphonuclear leukocytes (Image 1a) but the Gram stain was reported to be negative. A computed tomography of the brain was performed prior to lumbar puncture, which was negative. The patient was placed on broad spectrum antibiotics and admitted to the intensive care unit.

Although the patient lacked any classic risk factors for epidural abscess, an emergent MRI of the cervical and thoracic spine was ordered from the ED due to the patient's decreased bilateral upper extremity sensation, which couldn't be explained by meningitis alone. The MRI revealed an 8 cm epidural abscess involving C2 through C6 (Image 2).

Vancomycin and piperacillin/tazobactam were administered in the ED. An emergent consult was placed

to neurosurgery but surgery was deferred secondary to thrombocytopenia. Blood and urine cultures on day two grew methicillin-sensitive *Staphylococcus aureus*. The serous fluid draining from the patient's chronic foot wound was never Gram stained or cultured.

Over the subsequent 48 hours after admission, the patient's leukocytosis and thrombocytopenia worsened and a follow-up MRI revealed an extension of the abscess to 12 cm. Clinically, the patient began to have alternating episodes of apnea and tachypnea. As a result of the patient's deteriorating condition, he was transferred to a tertiary care facility for planned surgical drainage.

DISCUSSION

Our patient presented to a community ED complaining only of generalized illness and rapid breathing, which was likely the result of the patient's sepsis with systemic inflammatory response syndrome at the time of presentation. Upon further evaluation, the patient was found to have clinical and laboratory signs of meningitis. The patient's neurologic complaints elicited on review of systems and mild decreased upper extremity sensation on exam were confounded by his history of chronic neck pain and almost dismissed, but they prompted an MRI in the ED confirming the diagnosis of cervical and thoracic spinal epidural abscess. Our patient was not an IV drug user and was previously healthy and lacking traditional risk factors for this relatively rare diagnosis. He did, however, have a chronically draining wound at a previous transmetatarsal amputation site that we presume was the source of the patient's bacteremia, causing hematogenous seeding to the epidural space.

CONCLUSION

Given the rarity of spinal epidural abscesses, medical professionals rely on retrospective case series and case reports as the basis for the scientific literature on this topic. Symptoms are often atypical and the diagnosis of spinal

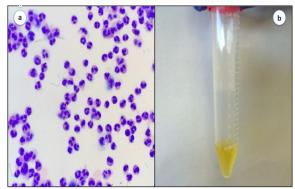

Image 1. a) Slide of CSF demonstrating many polymorphonuclear leukocytes; b) CSF of patient showing xanthochromia. *CSF*, cerebrospinal fluid

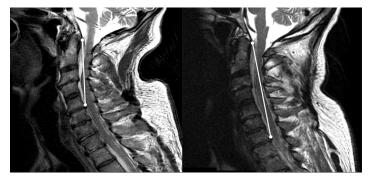

Image 2. Left: C spine sagittal T2 weighted image taken on day of presentation with lesion from C2-C5. Right: C spine sagittal T2 weighted image 3 days post-admission with larger lesion now from C2-C7.

epidural abscess is often delayed. Our case highlights the need for emergency physicians to have a high index of suspicion and a low threshold for imaging to evaluate for spinal epidural abscesses even in patients lacking traditional risk factors and without classic presentations, as a missed or delayed diagnosis can have devastating consequences.

Address for Correspondence: Christian Spano, MD, Orange Regional Medical Center, 707 East Main Street, Middletown, NY 10940. Email: cspano@ormg.org.

Conflicts of Interest: By the CPC-EM article submission agreement, all authors are required to disclose all affiliations, funding sources and financial or management relationships that could be perceived as potential sources of bias. The authors disclosed none.

Copyright: © 2017 Spano. This is an open access article distributed in accordance with the terms of the Creative Commons Attribution (<u>CC BY 4.0</u>) License. See: http://creativecommons.org/licenses/by/4.0/

REFERENCES

- Reihsaus E, Waldbaur H, Seeling W. Spinal epidural abscess: a meta-analysis of 915 patients. Neurosurg Rev. 2000;23:175–204.
- 2. Darouiche RO. Spinal epidural abscess. N Engl J Med.

- 2006;355:2012-20.
- McKernan N, Anderson J. (379) Delayed presentation of an epidural abscess with resultant meningitis following an uneventful neurostimulator trial; a case report. *The Journal of Pain*. 2015;16(4):S70.
- Noh SH, Heo DH. Whole cerebrospinal axis infection after lumbar epidural injection: a case report. *European Spine Journal*. 2015;24(4):525-8.
- Van Rappard JRM, Tolenaar JL, Smits AB, et al. Spinal epidural abscess and meningitis following short-term epidural catheterisation for postoperative analgaesia. *BMJ Case Reports*. 2015: bcr2015210867.
- Arko L 4th, Quach E, Nguyen V, et al. Medical and surgical management of spinal epidural abscess: A systematic review. Neurosurg Focus. 2014;37(2):E4.
- Schoenfeld AJ, Wahlquist TC. Mortality, complication risk, and total charges after the treatment of epidural abscess. Spine J. 2015;15(2):249–55.
- Shweikeh F, Saeed K, Bukavina L, et al. An institutional series and contemporary review of bacterial spinal epidural abscess: current status and future directions. *Neurosurg Focus*. 2014;37(2):E9.
- Liou JH, Su YJ. Unusual cervical spine epidural abscess. Am J Emerg Med. 2015;33(10):1543.e1-2.
- Bremer AA, Darouiche RO. Spinal epidural abscess presenting as intra-abdominal pathology: a case report and literature review. J Emerg Med. 2004;26(1):51-6.
- Agarwal N, Shah J, Hansberry DR, et al. Presentation of cauda equina syndrome due to an intradural extramedullary abscess: a case report. *The Spine Journal*. 2015;14:e1-6.