

UC Irvine

UC Irvine Previously Published Works

Title

Measurement of A β Amyloid Plaques and Tau Protein in Postmortem Human Alzheimer's Disease Brain by Autoradiography Using [18F]Flotaza, [125I]IBETA, [124/125I]IPPI and Immunohistochemistry Analysis Using QuPath

Permalink

<https://escholarship.org/uc/item/0s29v8x6>

Journal

Biomedicines, 11(4)

ISSN

2227-9059

Authors

Mondal, Rommani
Sandhu, Yasmin K
Kamalia, Vallabhi M
[et al.](#)

Publication Date

2023

DOI

10.3390/biomedicines11041033

Copyright Information

This work is made available under the terms of a Creative Commons Attribution License, available at <https://creativecommons.org/licenses/by/4.0/>

Peer reviewed



Article

Measurement of A β Amyloid Plaques and Tau Protein in Postmortem Human Alzheimer's Disease Brain by Autoradiography Using [^{18}F]Flotaza, [^{125}I]IBETA, [$^{124/125}\text{I}$]IPPI and Immunohistochemistry Analysis Using QuPath

Rommani Mondal [†], Yasmin K. Sandhu [†], Vallabhi M. Kamalia, Brooke A. Delaney, Amina U. Syed, Grace A. H. Nguyen, Taylor R. Moran, Roz R. Limpengco, Christopher Liang and Jogeshwar Mukherjee *

Preclinical Imaging, Department of Radiological Sciences, University of California-Irvine, Irvine, CA 92697, USA

* Correspondence: j.mukherjee@uci.edu; Tel.: +(949)-824-2018; Fax: +(949)-824-2344

[†] These authors contributed equally to this work.

Abstract: High-resolution scans of immunohistochemical (IHC) stains of Alzheimer's disease (AD) brain slices and radioligand autoradiography both provide information about the distribution of A β plaques and Tau, the two common proteinopathies in AD. Accurate assessment of the amount and regional location of A β plaques and Tau is essential to understand the progression of AD pathology. Our goal was to develop a quantitative method for the analysis of IHC–autoradiography images. Postmortem anterior cingulate (AC) and corpus callosum (CC) from AD and control (CN) subjects were IHC stained with anti-A β for A β plaques and autoradiography with [^{18}F]flotaza and [^{125}I]IBETA for A β plaques. For Tau, [^{124}I]IPPI, a new radiotracer, was synthesized and evaluated in the AD brain. For Tau imaging, brain slices were IHC stained with anti-Tau and autoradiography using [^{125}I]IPPI and [^{124}I]IPPI. Annotations for A β plaques and Tau using QuPath for training and pixel classifiers were generated to measure the percent of the area of A β plaques and Tau in each slice. The binding of [^{124}I]IPPI was observed in all AD brains with an AC/CC ratio > 10. Selectivity to Tau was shown by blocking [^{124}I]IPPI with MK-6240. Percent positivity for A β plaques was 4–15%, and for Tau, it was 1.3 to 35%. All IHC A β plaque-positive subjects showed [^{18}F]flotaza and [^{125}I]IBETA binding with a positive linear correlation ($r^2 > 0.45$). Tau-positive subjects showed [$^{124/125}\text{I}$]IPPI binding with a stronger positive linear correlation ($r^2 > 0.80$). This quantitative IHC–autoradiography approach provides an accurate measurement of A β plaques and Tau within and across subjects.

Keywords: [^{18}F]Flotaza; [^{125}I]IPPI; [^{124}I]IPPI; [^{125}I]IBETA; Alzheimer's disease; A β amyloid plaques; tau; neurofibrillary tangles; QuPath; PET imaging; autoradiography



Citation: Mondal, R.; Sandhu, Y.K.; Kamalia, V.M.; Delaney, B.A.; Syed, A.U.; Nguyen, G.A.H.; Moran, T.R.; Limpengco, R.R.; Liang, C.; Mukherjee, J. Measurement of A β Amyloid Plaques and Tau Protein in Postmortem Human Alzheimer's Disease Brain by Autoradiography Using [^{18}F]Flotaza, [^{125}I]IBETA, [$^{124/125}\text{I}$]IPPI and Immunohistochemistry Analysis Using QuPath. *Biomedicines* **2023**, *11*, 1033. <https://doi.org/10.3390/biomedicines11041033>

Academic Editor: Shaker A. Mousa

Received: 14 February 2023

Revised: 22 March 2023

Accepted: 23 March 2023

Published: 27 March 2023



Copyright: © 2023 by the authors. Licensee MDPI, Basel, Switzerland. This article is an open access article distributed under the terms and conditions of the Creative Commons Attribution (CC BY) license (<https://creativecommons.org/licenses/by/4.0/>).

1. Introduction

Alzheimer's disease (AD) is characterized by the accumulation of A β plaques and neurofibrillary tangles (NFT) of Tau protein in the brain [1]. Postmortem human brain studies are an important step toward understanding the role of biomarkers in disease progression, the interrelationships between different biomarkers and regional biomarker differences in different parts of the brain. Immunohistochemical (IHC) studies have been used to evaluate levels of A β plaques and NFT [2]. High-resolution scans of IHC stains of AD brain slices and radioligand binding to A β plaques and Tau both give us information about the detailed tissue distribution of these two neuropathologies. Accurate assessment of the amount and regional location of A β plaques and Tau is essential to understand AD progression and may provide additional insights for in vivo PET imaging [3–5].

Although a visual inspection of autoradiography and IHC images at first glance provides information about the localization of A β plaques and Tau, a quantitative/semi-quantitative approach for comparison of the two techniques is essential. Several approaches

have been reported for measuring A β plaque load and Tau load using IHC brain sections of AD [6]. These include measuring the intensity of staining and measuring A β plaque load as a percent of A β plaque positivity [7]. Digital analysis for quantification of A β plaques has been reported for neuropathological assessment as a rapid and automated method of analysis of multiple samples [8]. In radioligand autoradiographic studies, the use of IHC stains has been qualitative to confirm the presence of A β plaques or Tau in corresponding regions of the brain specimens [9–14]. However, a quantitative/semi-quantitative comparison of the binding of radioligand with IHC is necessary in order to validate the measurements. Toward understanding the pathological effects of the accumulation of A β plaques and Tau on the various neurotransmitter receptor systems [15], it is vital that an accurate, quantitative assessment of A β plaques and Tau using radioligand-IHC is available.

Imaging agents for both A β plaques and NFT are currently being used in human PET studies to understand the timeline of the two proteinopathies in the aging brain of AD subjects [3]. We have reported the use of [^{18}F]flotaza [10] and [^{125}I]IBETA [11] for imaging A β plaques and [^{125}I]IPPI for imaging Tau [9]. Our previous work on [^{18}F]flotaza, [^{125}I]IBETA and [^{125}I]IPPI involved quantitation of the autoradiographic images using the Optiquant Imaging System. This allowed for the quantitative measurement of radiotracer binding in terms of digital light units/mm² (DLU/mm²) in different brain sections and regional differences within brain slices and across different subjects. The measured amount of radiotracer binding was interpreted as the amount of A β plaque load for [^{18}F]flotaza [10] and [^{125}I]IBETA [11] and the amount of Tau for [^{125}I]IPPI [9]. These measures were qualitatively compared with IHC staining for anti-A β and anti-Tau for regions of high and low binding. These comparisons of the binding of the radiotracers were made across different subjects. A more quantitative correlation of [^{18}F]flotaza and [^{125}I]IBETA for imaging A β plaques and [^{125}I]IPPI for Tau with anti-A β and anti-Tau IHC is now desired. This will allow a more accurate analysis of the binding of the radioligand to the various forms of A β plaques (neuritic, cored or diffused [16,17]) as well as the different forms of Tau [18,19].

Thus, our goal was to quantitatively assess IHC images of A β plaques and Tau using the digital pathology image analysis software QuPath [20] and correlate them with radioligand autoradiography. Figure 1 describes the steps involved in the approach. Using QuPath, A β plaque load was computed as %A β positivity=area of A β plaques in the region of interest/total area of the region of interest. Similarly, Tau load was computed as %Tau positivity=area of Tau in the region of interest/total area of the region of interest. Quantitative information of [^{18}F]flotaza and [^{125}I]IBETA were then correlated with %A β positivity, and [^{125}I]IPPI was correlated with %Tau positivity in each subject. The quantitative measures of IHC and radioligand binding of A β plaques could then be compared with Tau in order to ascertain correlations between the two proteinopathies. The anterior cingulate cortex has been shown to be afflicted with both A β plaques and Tau in the AD brain [21]. Our previous radioligand studies have confirmed the accumulation of [^{18}F]flotaza [10], [^{125}I]IBETA [11] and [^{125}I]IPPI [9] in this brain region. Since iodine-124 is a useful PET radionuclide with the added advantage of a longer half-life compared to other PET radioisotopes such as carbon-11 and fluorine-18 [11,13], we have now prepared [^{124}I]IPPI as a PET radiotracer analog of [^{125}I]IPPI. Here, we report the radiosynthesis and in vitro evaluation of [^{124}I]IPPI and quantitative correlation of [^{18}F]flotaza, [^{125}I]IBETA and [$^{124}/^{125}\text{I}$]IPPI radioligand binding with IHC in the anterior cingulate cortex of six well-characterized, cognitively normal control subjects (CN) and six AD subjects.

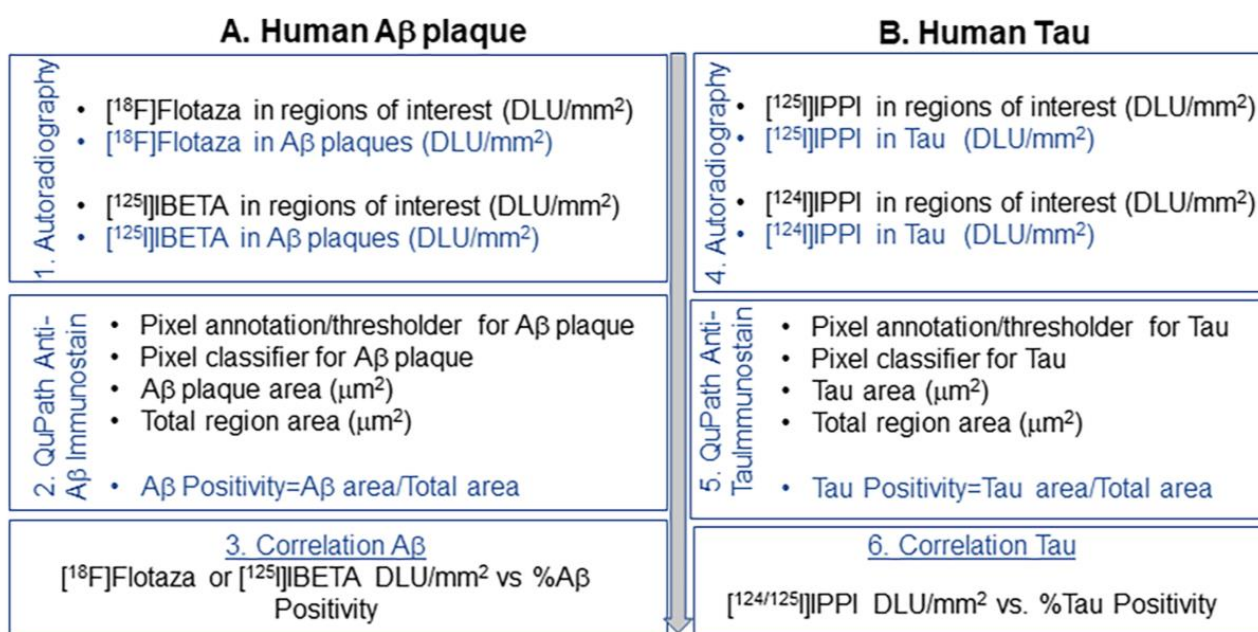

Figure 1. Sequence of steps followed for image analysis of (A). A β plaques and (B). Tau: (1). [^{18}F]Flotaza and [^{125}I]IBETA autoradiography were used to measure A β plaques in digital light units, DLU/mm 2 in brain sections; (2). IHC analysis using QuPath measures A β positivity per region of interest; (3). Quantitative correlation of [^{18}F]flotaza and [^{125}I]IBETA per mm 2 with A β positivity per region of interest; (4). [$^{124/125}\text{I}$]IPPI autoradiography measured for Tau in DLU/mm 2 in brain sections; (5). IHC analysis using QuPath measures Tau positivity per region of interest; (6). Correlation of [$^{124/125}\text{I}$]IPPI per mm 2 with Tau positivity per region of interest.

2. Materials and Methods

2.1. General Methods

Fluorine-18 labeled [^{18}F]Flotaza [10], [^{125}I]IBETA [11] and iodine-125 labeled [^{125}I]IPPI [9] were prepared as reported previously. Capintec CRC-15R dose calibrator and Capintec Caprac-R well-counter (Florham Park, NJ, USA) were used for radioactivity measurements. Thin layer chromatography of radioligands was scanned on an AR-2000 imaging scanner (Eckart and Ziegler, Berlin, Germany). Cyclone phosphor autoradiographic imaging system (Perkin Elmer Inc, Shelton, CT, USA) and Optiquant Imaging System software were used for analysis. Immunostaining of brain sections was carried out by UCI Pathology core services. QuPath (version QuPath—0.2.3) was used for quantitative analysis of scanned brain slices.

2.2. Radiosynthesis of [^{124}I]IPPI

Using sodium iodide, [^{124}I]NaI (3D Imaging LLC, Little Rock, AR, USA), [^{124}I]IPPI was prepared by electrophilic substitution of the tributyltin derivative (Figure 2) using our previously reported radioiodination methods [11,13]. Tributyltin azaindole derivative (Figure 2A, [9], 0.1 mL of 1 mg/0.2 mL of ethanol), 21 MBq [^{124}I]NaI and 0.1 mL of 1N HCl were taken in a vial followed by the addition of 0.1 mL H $_2$ O $_2$ (3%). The mixture reacted at room temperature for 30 min and was terminated by the addition of sodium bisulfite. The crude [^{124}I]IPPI was purified by HPLC on a semi-preparative column (60% acetonitrile:40% 0.1% triethylamine). Retention time of [^{124}I]IPPI was 13 min, with no significant levels of UV peaks with the product (Figure 2B). The collected fraction of [^{124}I]IPPI was found to be >95% pure by Radio TLC. Specific activity was estimated to be >500 TBq/mmol.

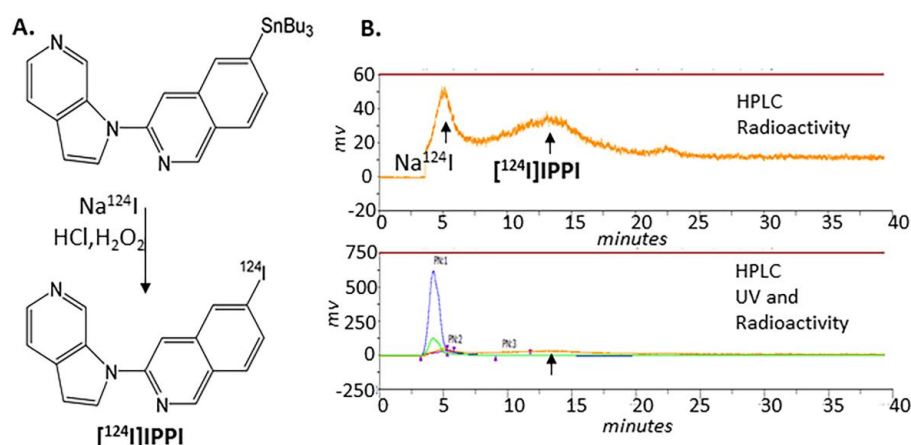

Figure 2. Radiosynthesis scheme of $[^{124}\text{I}]$ IPPI. (A). Tributyltin precursor was reacted with sodium $[^{124}\text{I}]$ iodide to give $[^{124}\text{I}]$ IPPI. (B). Reaction mixture was purified on reverse-phase HPLC, and pure $[^{124}\text{I}]$ IPPI product was collected at retention time between 10 and 15 min (top panel shows radioactivity profile, and bottom panel shows accompanying UV profile).

2.3. Molecular Models

The binding of the radiotracers to A β plaques and Tau was assessed using published cryo-electron microscopy models of A β 1–42 and Tau. We used Chimera software with Autodock Vina for interactive visualization and analysis of molecular structures [9]. Autodock Vina provides binding site identification and binding conformation-free energies in ligand–protein integration [22].

The cryo-electron microscopy (cryo-EM) fibril structure of A β [23] was used for assessing binding of flotaza and IBETA. Previous studies have evaluated structure of A β 1-42 fibril using small molecule binding [24,25]. The molecular structures (mol2 files) of flotaza and IBETA were built using the ChemDraw software (Ithacus software, Inc), and a blind docking with chosen grid box was selected to perform molecular docking. The grid box dimensions were chosen so that the surface sites in the A β amyloid fibril were captured (Figure 3). The clusters corresponding to binding energies (represented by Kcal/mol) with the lowest negative scores were used.

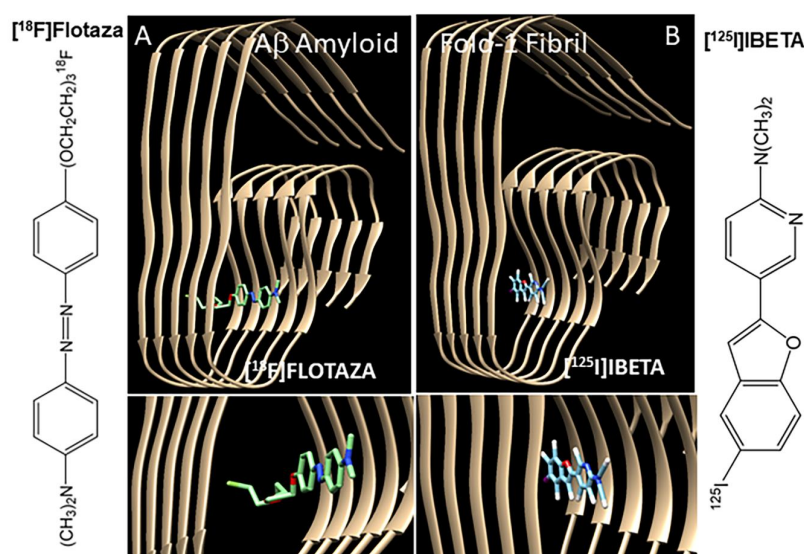

Figure 3. A β fibril model with flotaza and IBETA: Chimera–Autodock Vina models of A β amyloid fold-1 fibril showing flotaza (A) and IBETA (B) binding sites. Preferred binding sites of $[^{18}\text{F}]$ flotaza (A) and $[^{125}\text{I}]$ IBETA (B) to the A β fibril were similar. The measured binding energy of $[^{18}\text{F}]$ flotaza was -8.7 kcal/mol, and for $[^{125}\text{I}]$ IBETA, it was -11.5 kcal/mol.

Cryo-EM three-dimension (3D) paired helical filament (PHF) structure of Tau fibril was used to perform molecular prediction on the Tau fibril (Figure 4). Blind docking of IPPI was performed at four different binding sites, as previously reported [9,26].

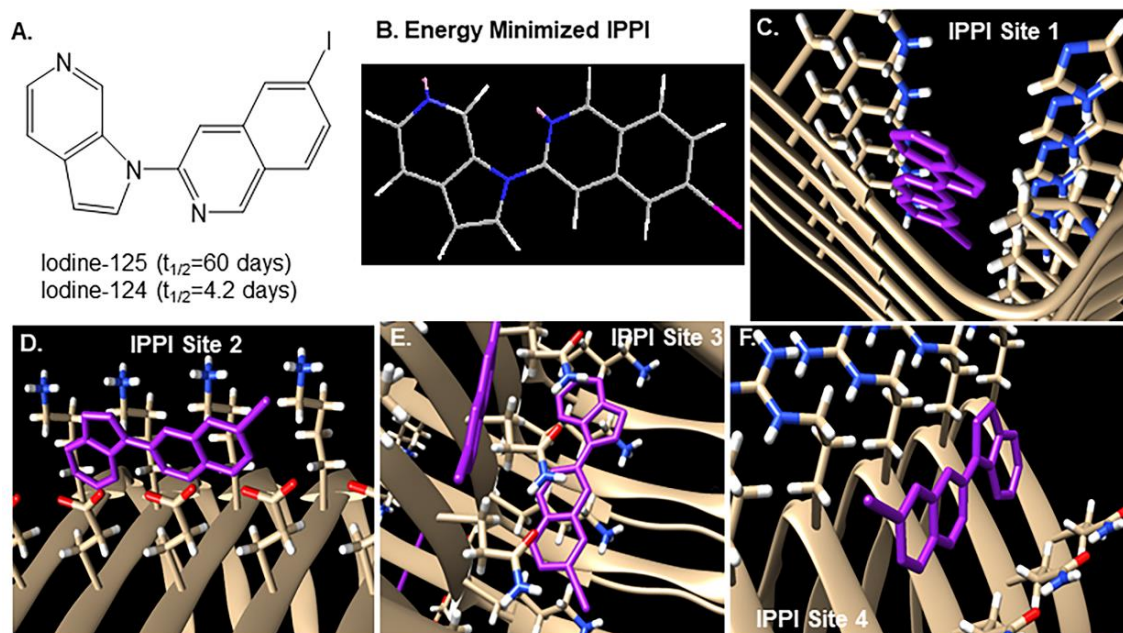

Figure 4. Tau model with IPPI: (A). Chemical structure of IPPI; (B). Energy minimized structure of IPPI used in Chimera–Autodock. (C–F). IPPI docked in four different sites in the cryo-EM model of Tau using the Chimera–Autodock Vina. The binding energies of IPPI were as follows: Site 1= -7.8 , Site 2= $-8.$, Site 3= -8.2 and Site 4= -7.5 kcal/mol [9].

2.4. Subjects

Human postmortem brain tissue samples of AD and CN subjects (male and female), each consisting of anterior cingulate cortex and corpus callosum, were obtained from Banner Sun Health Research Institute, Sun City, AZ, USA, brain tissue repository for in vitro experiments (Table 1). Brain slices, 10 μm thick, were obtained from the chunks of frozen tissue on a Leica 1850 cryotome cooled to -20 $^{\circ}\text{C}$ and collected on Fisher slides. All slides were then stored at -80 $^{\circ}\text{C}$. All postmortem human brain studies were approved by the Institutional Biosafety Committee of University of California, Irvine.

Table 1. Patient samples and data ¹.

ID	Pathology	Gender	Age Expired	Braak Score	Plaque Total ²	Tangle Total ²	[¹⁸ F]Flotaza A β ³	[¹²⁵ I]IBETA A β ⁴	[¹²⁵ I]IPPI Tau ⁵
10–39	CN	Male	93	I	0	1	0	0	0
10–63	CN	Male	79	II	0	2.5	0	0	0
10–70	CN	Male	74	I	0	2	0	0	0
13–40	CN	Male	73	II	0	2.25	0	0	0
13–49	CN	Female	75	II	0	2.5	0	0	0
12–21	CN ⁶	Female	88	II	14	3.5	++	++	0
11–107	AD	Male	75	VI	14	15	+++	++	+++
11–27	AD	Male	78	V	12.5	10	++	++	+
11–38	AD	Male	76	VI	14.5	15	++++	+++	+++

Table 1. Cont.

ID	Pathology	Gender	Age Expired	Braak Score	Plaque Total ²	Tangle Total ²	[¹⁸ F]Flotaza A β ³	[¹²⁵ I]IBETA A β ⁴	[¹²⁵ I]IPPI Tau ⁵
11–78	AD	Male	89	V	14.5	15	+++	++	+++
13–10	AD	Male	78	VI	14	14	+++	++	++
12–27	AD	Female	86	VI	15	15	+++	++	++

¹ Frozen brain samples of anterior cingulate cortex and corpus callosum were obtained from Banner Sun Health Research Institute (BHRI), Sun City, Arizona [2]; CN = cognitively normal and may include mild cognitive impairment (MCI) subjects; AD = Alzheimer's disease; ² Plaque total: Includes neuritic, cored and diffuse, in frontal, temporal, parietal, hippocampal and entorhinal cortex. Semi-quantitative scores of none, sparse, moderate and frequent were converted to numerical values 0–3 for each region and summed to provide Plaque total; Tangle total: neurofibrillary tangle density in frontal, temporal and parietal lobes, hippocampal CA1 region and entorhinal cortical regions. Numerical values 0–3 for each region were summed to provide Tangle total from different brain regions of the subjects obtained from BHRI. ³ [¹⁸F]flotaza, measured as Digital light units (DLU)/mm² ++ (<20 × 10³ DLU/mm²), +++ >20 × 10³ DLU/mm², +++++ >40 × 10³ DLU/mm²; ⁴ IBETA ++ (<20 × 10³ DLU/mm²), +++ >20 × 10³ DLU/mm²) ⁵ Tau + (<2 × 10³ DLU/mm²), ++ (<10 × 10³ DLU/mm²), +++ (>20 × 10³ DLU/mm²) ⁶ Microscopic changes of AD, insufficient for AD diagnosis.

2.5. Immunohistochemistry

All adjacent brain slices were immunostained for Tau and A β plaques. For total Tau, DAKO polyclonal antibody, which detects all 6 six isoforms of Tau, was used at a dilution 1:3000, A0024 (Agilent, Santa Clara, CA, USA) using reported protocols [27]. Brain slices from all subjects were immunostained with anti-A β Biogen 803,015 (Biogen, San Diego, CA, USA), which is reactive to amino acid residue 1–16 of β -amyloid. Anti-Tau and anti-A β immunostained slides were scanned using the Ventana Roche slide scanner, and the images generated were used for analysis by QuPath.

2.6. Autoradiography

2.6.1. [¹⁸F]Flotaza for A β

Brain sections were treated with [¹⁸F]Flotaza (740 kBq/mL) using previously reported methods [10]. Dried radiolabeled brain sections were exposed overnight on a phosphor film, and the films were read on the Phosphor Autoradiographic Imaging System (Packard Instruments Co, Boston, MA, USA). Regions of interest (ROIs) were drawn on the slices, and the extent of binding of [¹⁸F]Flotaza was measured using the OptiQuant acquisition and analysis program.

2.6.2. [¹²⁵I]IBETA for A β Plaques

Brain sections were treated with [¹²⁵I]IBETA (5 kBq/mL) using previously reported methods [11]. The brain sections were air dried, exposed for 7 days on a phosphor film and then placed on the Phosphor Autoradiographic Imaging System (Packard Instruments Co). Regions of interest (ROIs) were drawn on the slices, and the extent of binding of [¹²⁵I]IBETA was measured using the OptiQuant.

2.6.3. [¹²⁵I]IPPI and [¹²⁴I]IPPI for Tau

Brain sections were treated with [¹²⁵I]IPPI (60 mL; 3.7 kBq/mL) or with [¹²⁴I]IPPI (60 mL; 6 kBq/mL) in 10% ethanol PBS buffer pH 7.4. The chambers were incubated at 25 °C for 1.25 h, as reported [9]. The brain sections were air dried and exposed for 24 h on a phosphor film for iodine-124 due to its higher photon energy and half-life or 7 to 14 days for iodine-125 due to its lower photon energy and longer half-life. The films were then read on the Phosphor Autoradiographic Imaging System/ Cyclone Storage Phosphor System (Packard Instruments Co). Regions of interest (ROIs) were drawn on the slices, and the extent of binding of [¹²⁵I]IPPI and [¹²⁴I]IPPI was measured in DLU/mm² using the OptiQuant.

2.7. Optiquant Image Analysis

Anterior cingulate and corpus callosum were the two major regions of interest (ROIs) that were drawn on autoradiographs using Optiquant. Optiquant gave measures of digital light unit (DLU) per unit mm² area from the pixels of an autoradiographic image. Background activity levels were subtracted from all images. Higher DLU/mm² from autoradiography indicated higher [¹⁸F]flotaza, [¹²⁵I]IBETA, [¹²⁵I]IPPI and [¹²⁴I]IPPI binding. Binding in the corpus callosum was subtracted from the anterior cingulate to give a measure of the specific binding of each radiotracer. These specific binding measurements from each subject for the different radiotracers were then related to IHC.

2.8. QuPath Image Analysis

Using QuPath, a pixel threshold was created to outline the IHC images. Several annotations were made for A β plaques and Tau in the grey matter regions of the IHC brain slices of each subject. Approximately 20–25 annotations were made for A β plaques or Tau by means of visual identification of being an A β plaque or an NFT. Negative annotations (approx. 15) with no A β plaques or Tau were drawn in each subject. The pixel classifier was run (using either random trees or artificial neural networks), and the entire brain slice of each subject was generated by the pixel classifier and saved as a new image. To measure the area of A β plaques or Tau for each new pixel-classified brain slice, regions of interest (ROI) for grey matter and white matter were drawn on the new classified image. This ROI was then run through the classifier again and asked to measure all annotations. Area of A β plaques or Tau in the ROI's, total area and percent of A β or Tau were obtained for each brain slice. This percent positivity of either A β plaques or Tau was used to correlate with autoradiography measures.

3. Results

3.1. [¹²⁴I]IPPI

Electrophilic radiolabeling with iodine-124 of the tributyltin precursor was efficient. The purification and isolation of [¹²⁴I]IPPI using preparative HPLC provided the product with a purity of >95% in a final 10% radiochemical yield. Ethanolic solution of [¹²⁴I]IPPI was stable and used for in vitro studies. The stability of [¹²⁴I]IPPI was similar to our previous findings of [¹²⁵I]IPPI [9].

Our preliminary studies with [¹²⁴I]IPPI using AD anterior cingulate sections show excellent binding in Tau-rich regions with low levels of nonspecific binding in the corpus callosum. (Figure 5A). The ratio of anterior cingulate to corpus callosum binding of [¹²⁴I]IPPI was >10. This high level of binding was greater than that observed for [¹²⁵I]IPPI. Because of the higher energy emission from iodine-124 compared to iodine-125, a shorter exposure time (24hrs) is sufficient to obtain high-quality images, as seen in Figure 5A. It should be noted that alcohol used in the washing procedures enabled the low levels of nonspecific binding seen in the corpus callosum. The binding of [¹²⁴I]IPPI was blocked by the known Tau agent, MK-6240, as seen in Figure 5B and previously shown for [¹²⁵I]IPPI [9]. The complete displacement of [¹²⁴I]IPPI by MK-6240 confirmed the binding of [¹²⁴I]IPPI to the Tau sites found in the AD brain, similar to the PET imaging agent [¹⁸F]MK-6240 [14]. Adjacent brain sections' IHC staining confirmed the presence of Tau, and the binding of [¹²⁴I]IPPI correlated well with the IHC-stained anterior cingulate (Figure 5C). The absence of Tau in the corpus callosum was confirmed in the IHC (Figure 5C).

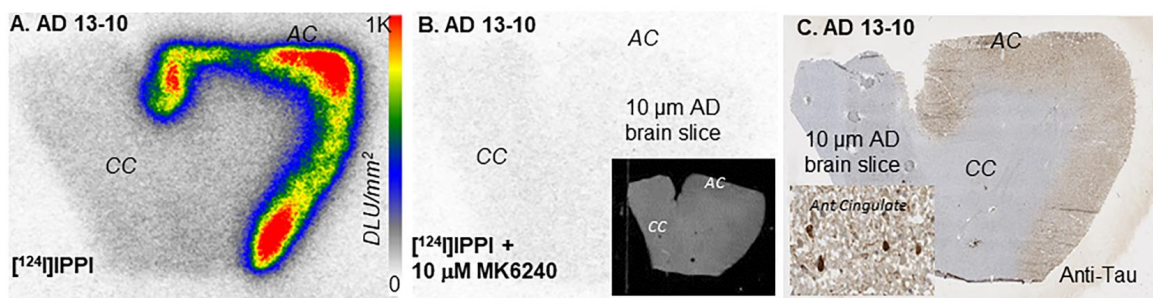

Figure 5. (A). Postmortem human brain autoradiography of 10 μm AD brain slice with [^{124}I]IPPI showing binding to Tau in anterior cingulate (AC). (B). AD brain slice with [^{124}I]IPPI + MK-6240 showing blocking effect of 10 μM MK-6240 in AC (inset shows scan of slice). (C). Immunostaining of brain slice with anti-Tau for total Tau of entire slice (inset at 20 μm showing Tau).

3.2. $\text{A}\beta$ Plaques Human Anterior Cingulate

Immunostains of the six AD subjects revealed the presence of extensive amounts of diffuse and neuritic $\text{A}\beta$ plaques (Figure 6). The $\text{A}\beta$ plaques were uniformly distributed throughout the anterior cingulate regions in all the subjects, while the corpus callosum was devoid of $\text{A}\beta$ plaques, as expected. Using QuPath, annotations were made on the $\text{A}\beta$ plaques present in the anterior cingulate regions of each subject seen in Figure 6. Negative regions were used in the corpus callosum where no $\text{A}\beta$ plaques were present. These annotations were used as the pixel thresholds, and the pixel classifier was used to identify $\text{A}\beta$ positivity in the anterior cingulate of each subject, as described in Figure 1. The percentage of $\text{A}\beta$ positivity ranged from 4% to 15% across the six AD subjects. This high positivity is evident from the images (20 μm) seen in Figure 6. Among the control subjects (Table 1), only one subject had high levels of $\text{A}\beta$ plaques. The levels of $\text{A}\beta$ plaques in this control subject were comparable to those found in AD subjects by IHC (Figure 7E). Analysis by QuPath revealed an $\text{A}\beta$ positivity of 8% in the anterior cingulate, which falls at the lower end of positivity observed in the AD subjects. It was also noted that the control subject had greater amounts of diffuse plaques with fewer neuritic plaques compared to the AD subjects (inset in Figure 7G).

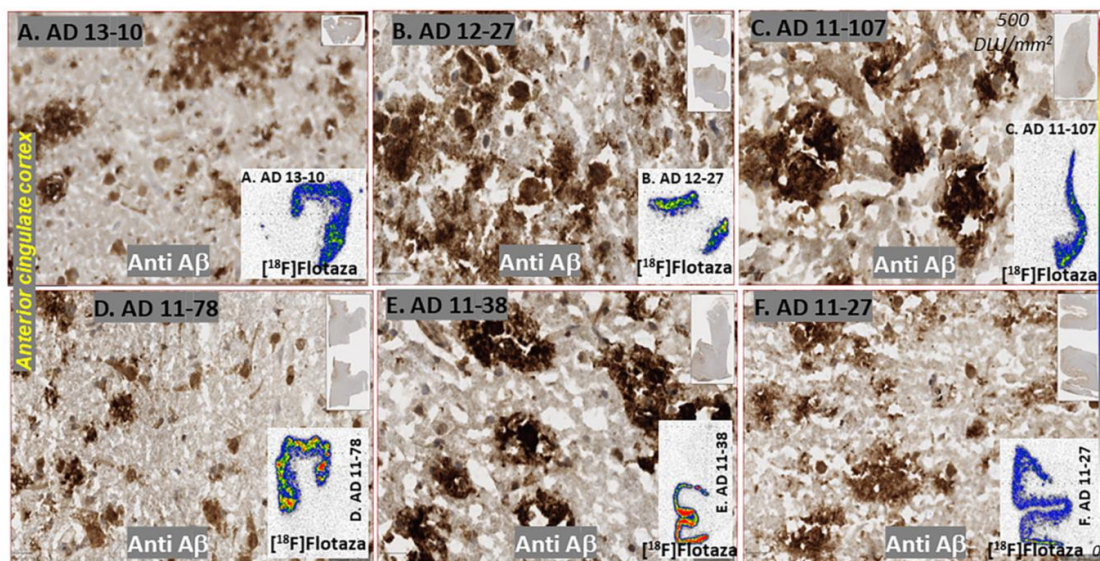

Figure 6. AD subjects Anti- $\text{A}\beta$: Anterior cingulate of six AD subjects IHC stained with anti- $\text{A}\beta$ at 20 μm resolution. All subjects show extensive neuritic, cored and diffuse plaques. Subjects showed varying amounts of $\text{A}\beta$ plaque positivity (4 to 15%). Insets in (A–F) show extensive binding of [^{18}F]flotaza to $\text{A}\beta$ plaques in the anterior cingulate (blue–green–red regions show grey matter regions of anterior cingulate with high $\text{A}\beta$ plaque content).

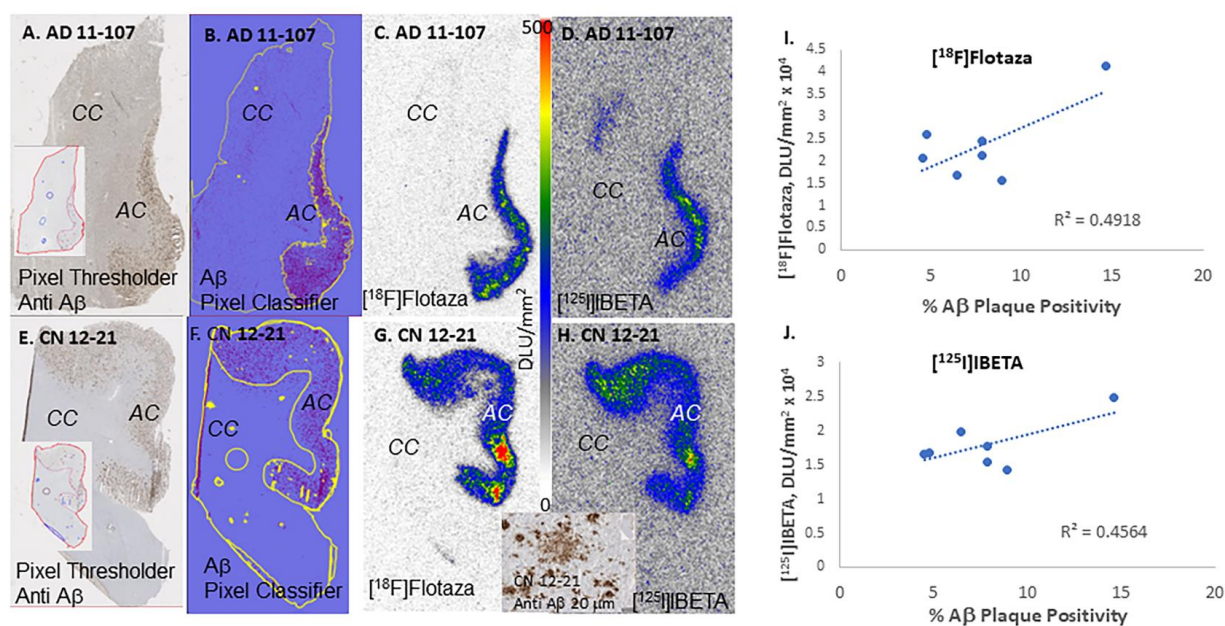

Figure 7. A β plaques in AD and control subjects: (A). Anti-A β IHC (Inset shows pixel threshold of AD 11–107); (B). A β pixel classifier image of AD 11–107; (C). [^{18}F]Flotaza binding to anterior cingulate (AC) of AD 11–107 with no binding to corpus callosum (CC); (D). [^{125}I]IBETA binding to anterior cingulate (AC) of AD 11–107 with no binding to corpus callosum (CC); (E). Anti-A β IHC (Inset shows pixel threshold of CN 12–21); (F). A β pixel classifier image of CN 12–21; (G). [^{18}F]Flotaza binding to anterior cingulate (AC) of CN 12–21 with no binding to corpus callosum (CC); (H). [^{125}I]IBETA binding to anterior cingulate (AC) of CN 12–21 with no binding to corpus callosum (CC); (Inset shows anti A β IHC at 20 μm); (I). Correlation plot of % A β plaque positivity and [^{18}F]flotaza binding in 6 AD and 1 CN subject; (J). Correlation plot of %A β plaque positivity and [^{125}I]IBETA binding in 6 AD and 1 CN subject.

Binding of [^{18}F]flotaza to A β plaques was seen in the anterior cingulate regions of the six AD subjects and one CN subject. Figure 6 insets show brain slices of all six subjects with binding of [^{18}F]flotaza in the anterior cingulate, with very little white matter binding. The high levels of [^{18}F]flotaza binding were consistent with immunostaining in adjacent sections. Because of the differences in resolution between the two modalities (IHC and autoradiography, μm^2 versus mm^2), a closer micron-level assessment of [^{18}F]flotaza binding may not be possible. However, using QuPath analysis of A β positivity of the anterior cingulate region (pixel classifier in Figure 7B) and [^{18}F]flotaza binding in the same region (Figure 7C), a correlation plot was examined (Figure 7I). The diffuse plaques in the control subject are shown in Figure 7E, which were used to develop the pixel classifier image in Figure 7F. High levels of [^{18}F]flotaza were observed in this control subject, as shown in Figure 7G,H. Since white matter binding was very small across all the AD and CN subjects, ratios between anterior cingulate and corpus callosum were found to be >70 in all the subjects. The correlation plot of percent A β positivity and specific binding of [^{18}F]flotaza in six AD and one control subject is shown in Figure 7I. Since the AD subjects used in the present study are advanced cases (Table 1) with a high level of A β plaques, a plateauing effect of [^{18}F]flotaza is seen. The high levels of [^{18}F]flotaza binding seen in the control subject suggest that [^{18}F]flotaza binds to diffuse plaques equally well. The [^{18}F]flotaza ratio of anterior cingulate to corpus callosum in the control subject was >30 .

The binding of the radioiodinated A β plaque imaging agent, [^{125}I]IBETA [11], was evaluated in all the subjects. Our previous studies of displacement of [^{125}I]IBETA by flotaza in the human postmortem AD brain [11] and the model studies reported here (Figure 3) confirm that the binding sites of both flotaza and IBETA are similar. The binding of [^{125}I]IBETA in all the six AD subjects and one control subject was high in the anterior

cingulate ($AC/CC = 20$), similar to our findings with [^{18}F]flotaza. However, the ratio of anterior cingulate to corpus callosum for AD subjects using [^{125}I]IBETA was lower (~ 40) compared to [^{18}F]flotaza, as seen in Figure 7. Anti- $A\beta$ immunostaining correlated with [^{125}I]IBETA regional binding as shown in Figure 7B,D,E,H. There was a correlation between the binding of [^{125}I]IBETA and anti- $A\beta$ in the anterior cingulate. Additionally, the binding of [^{18}F]flotaza and [^{125}I]IBETA were also correlated, confirming the similarity of binding.

3.3. Tau Human Anterior Cingulate

Tau immunostains of the six AD subjects revealed the presence of varying amounts of tangles, as shown in Figure 8. Tau was distributed throughout the anterior cingulate regions in all the subjects, while the corpus callosum was devoid of any Tau. One of the AD subjects (11–27) had very sparse Tau IHC. None of the control subjects exhibited any presence of Tau. This included the one subject CN 12–21 who had exhibited the presence of extensive amounts of $A\beta$ plaques (Figure 7G,H).

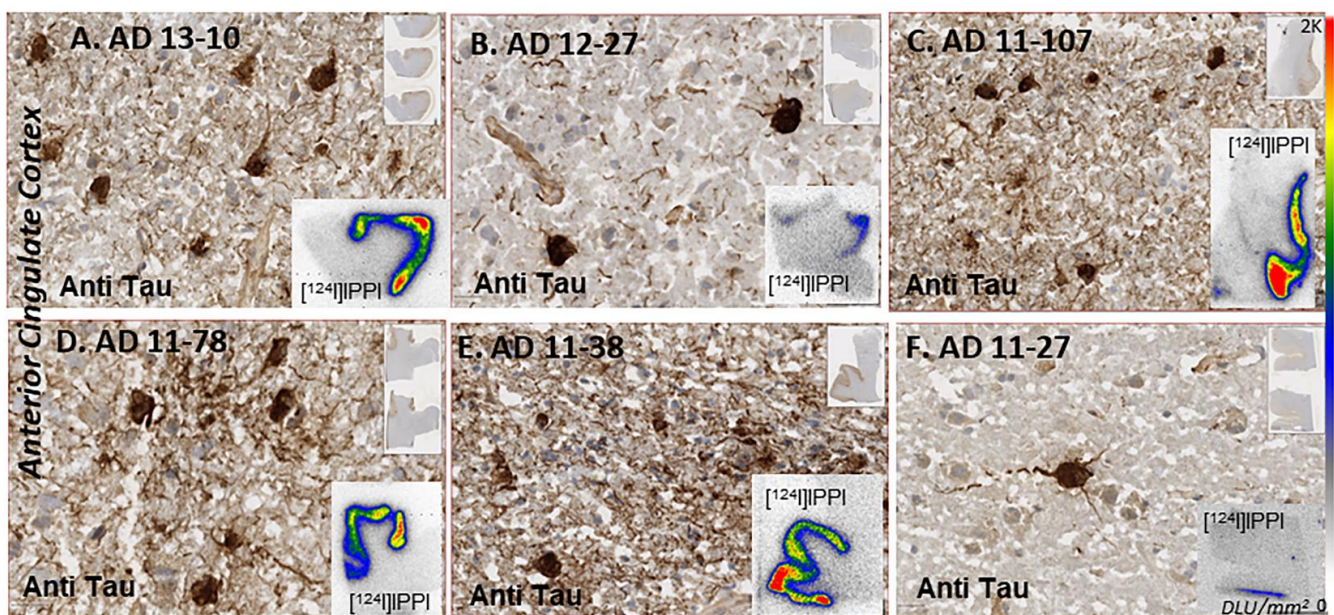

Figure 8. Anti-Tau: Anterior cingulate of six AD subjects IHC stained with anti-Tau at 20 μ m resolution. Subjects showed varying amounts of Tau positivity (1.3 to 35%). Insets in (A–F) show binding of [^{124}I]IPPI to Tau in the anterior cingulate.

Using QuPath, annotations were made on the Tau present in the anterior cingulate regions of each subject seen in Figure 8. Negative regions were used in the corpus callosum where no Tau was present. These annotations were used as the pixel thresholds, and the pixel classifier was used to identify Tau positivity in the anterior cingulate of each subject, as described in Figure 1. The percentage of Tau positivity ranged from 1.3% to 35% across the six AD subjects. This range of Tau positivity is evident from the images (20 μ m) seen in Figure 8.

Binding of [^{124}I]IPPI and [^{125}I]IPPI to Tau was seen in the anterior cingulate regions of all six AD subjects. Figure 8 insets show brain slices of all six subjects with binding of [^{124}I]IPPI in the anterior cingulate, with very little white matter binding. The high levels of [^{124}I]IPPI binding were consistent with immunostaining in adjacent sections. Because of the differences in resolution between the two modalities (IHC and autoradiography, μ m² versus mm²), a closer micron-level assessment of [$^{124}/^{125}I$]IPPI binding may not be possible. However, using QuPath analysis of Tau positivity of the anterior cingulate region (pixel classifier seen in Figure 9A,B) and [^{125}I]IPPI binding in the same region (Figure 9C), a correlation plot was examined (Figure 9D). Tau positivity ranged from low (<2%) to over 30%. The correlation plot of percent Tau positivity and specific binding of [^{125}I]IPPI in

six AD is shown in Figure 9D. Although the AD subjects used in the present study were advanced cases (Table 1), a significant linear positive correlation of $[^{125}\text{I}]\text{IPPI}$ was observed. All control subjects exhibited little binding of $[^{125}\text{I}]\text{IPPI}$ in the anterior cingulate and corpus callosum. Because of the higher photon energy of iodine-124 compared to iodine-125, the image quality of $[^{124}\text{I}]\text{IPPI}$ was superior to $[^{125}\text{I}]\text{IPPI}$.

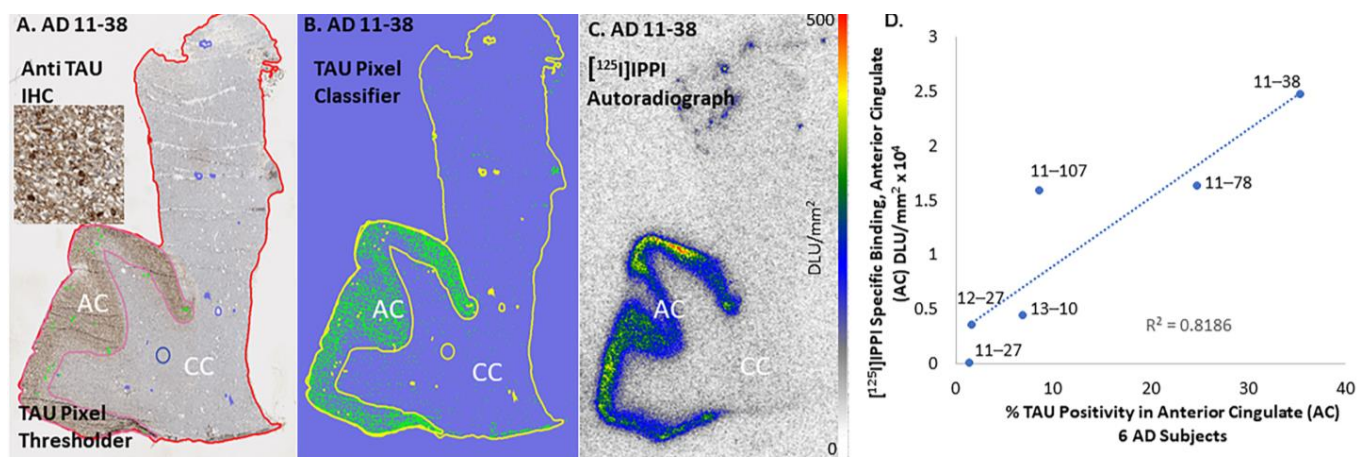

Figure 9. Tau in human anterior cingulate (AC) and corpus callosum (CC): (A). Anti-Tau IHC showing NFT in the gray matter (GM) regions with little or no staining in white matter (WM) regions; (B). Pixel threshold and pixel classifier identify all Tau positivity in GM and WM regions; (C). $[^{125}\text{I}]\text{IPPI}$ Tau, DLU/mm^2 in GM and WM regions; (D). Correlation plot of $[^{125}\text{I}]\text{IPPI}$ per mm^2 with % Tau positivity.

4. Discussion

Molecular biomarkers for AD are now indispensable for the clinical definition of the process and stage of the disease [28]. Efforts have been underway on the development and use of $\text{A}\beta$ plaque and Tau PET imaging agents [29]. Consistent with CSF measures of various forms of Tau, non-invasive imaging can play an essential role in clinical studies for the evaluation of disease progression [3]. Direct measures of brain biomarkers for earlier diagnosis need to be pursued in order to understand the stage of the disease. During the course of development of the radiotracers for the two biomarkers, in vitro autoradiographic evaluation is carried out in postmortem brain tissue, and qualitative confirmation of the binding to $\text{A}\beta$ plaques or Tau with IHC is used. Our findings reported here suggest that a more quantitative comparison of autoradiography and IHC provides a confirmation with greater certainty of the variations of radiotracer autoradiography within and across different subjects. Furthermore, this methodology may be useful to establish changes in the biomarkers with disease progression.

Several fluorine-18-labeled PET $\text{A}\beta$ -amyloid plaque radiotracers for Alzheimer's disease (AD) are in clinical use. For PET imaging, we have recently developed $[^{18}\text{F}]\text{flotaza}$ [10] and radioiodinated $[^{124/125}\text{I}]\text{IBETA}$ [11]. Molecular docking evaluation of flotaza and IBETA to the amyloid fibril revealed a preference for a similar binding site (Figure 3). The possibility of small molecule binding to several different sites in the amyloid fibril has been reported [30]. In the case of flotaza and IBETA, the similarity of the binding site has been further confirmed by in vitro competition experiments in postmortem human brains [11]. Since $\text{A}\beta$ plaques may be seen in a diffuse, opaque or neuritic forms in the AD brain [31], preservation and accessibility of the amyloid fibril structure are necessary for the radiotracers to bind in order to enable diagnosis. The six AD subjects reported here had an abundance of opaque and neuritic plaques, and all of them exhibited high binding of $[^{18}\text{F}]\text{flotaza}$ and $[^{125}\text{I}]\text{IBETA}$. The control subject with high levels of $[^{18}\text{F}]\text{flotaza}$ and $[^{125}\text{I}]\text{IBETA}$ binding appeared to have greater levels of diffuse plaques (Figure 7). It may thus be surmised that the amyloid fibril structure is preserved in the diffuse, opaque and neuritic plaques and that the radiotracers $[^{18}\text{F}]\text{flotaza}$ and $[^{125}\text{I}]\text{IBETA}$

are able to bind to them. Although it would be useful to identify this binding at the higher 10–20 μm resolution in the IHC images (Figure 6), the autoradiography image resolution is 10^2 – 10^3 times lower.

Using QuPath analysis on all the anti A β positive brain sections (6 AD subjects and 1 CN subject), the percent A β plaque positivity in the anterior cingulate ranged from approximately 4% to 15%. Within each subject's brain sections, there was a good correlation between the binding of [^{18}F]flotaza and anti-A β IHC. Due to the very low nonspecific binding of [^{18}F]flotaza in the corpus callosum, the sensitivity of [^{18}F]flotaza to measure the presence of A β plaques was very high, as seen in Figures 6 and 7. A correlation plot between [^{18}F]flotaza binding and percent A β positivity for the seven subjects are shown in Figure 7I. A moderate positive correlation was observed. This may be due to the limited number of subjects with advanced AD. Aside from one high binder, the other subjects appeared to reach a threshold of [^{18}F]flotaza binding in the four to nine percent A β positivity. The same subjects were evaluated using [^{125}I]IBETA, and the corresponding images are shown in Figure 7D,H. Because of the iodine-125 radioisotope and the physical properties of [^{125}I]IBETA, the background activity was higher. A correlation plot between [^{125}I]IBETA binding and percent A β positivity for the seven subjects in Figure 7J was similar to that observed with [^{18}F]flotaza. Efforts are currently underway on differentiating diffuse, opaque and neuritic plaques using QuPath. This will help understand the binding properties of both [^{18}F]flotaza and [^{125}I]IBETA to the different forms of A β plaque forms. It is expected that the fibril binding sites shown in Figure 3 may be conserved in the different plaque forms. However, this needs to be ascertained.

The ability to quantitatively assess the percent of A β plaque positivity in the mouse model will be useful in imaging studies of other neurotransmitter–receptor systems in the AD mouse models [32]. These approaches may also be applied to α -synucleinopathies [33–35]. Our [^{124}I]IBETA PET/CT studies in the 5 \times FAD mouse model showed greater localization of [^{124}I]IBETA in the brain regions with a high concentration of A β plaques [11]. Therefore, [^{124}I]IBETA may potentially be a useful PET radioligand for A β plaques in brain studies.

There is now increased focus on Tau as a more accurate, early predictive marker for AD diagnosis. PET imaging studies with [^{18}F]MK-6240 have been underway in AD. Development of Tau imaging agents continues because of issues of off-target binding [36], as well as a need for more selective Tau imaging agents. We developed [^{125}I]IPPI for Tau imaging of human postmortem AD [9]. The binding of IPPI on the Tau model revealed four binding sites similar to MK-6240 [9]. The binding energies of IPPI for the four sites were approximately similar. The availability of iodine-124 labeled PET radiopharmaceuticals will allow flexibility of transportation to remote PET sites. Because of its longer half-life, iodine-124 will allow for extended imaging times, enabling greater clearance of nonspecific binding and thus providing potentially better image contrast which may be useful when small levels of Tau are present. Our results show that [^{124}I]IPPI can be efficiently prepared and is stable for in vitro studies. Binding to Tau in the AD brains gave excellent contrast between anterior cingulate and corpus callosum (Figure 8, insets) and was consistent with the presence of Tau confirmed by anti-Tau IHC. The higher energy iodine-124 photon may also be useful in detecting lower levels of Tau in patients at lower Braak stages. The other iodine radioisotope of interest for single photon emission computed tomography (SPECT) imaging is iodine-123. No iodine-123 radiolabeling and in vivo imaging evaluation have been reported for Tau. The availability of SPECT imaging agents for Tau will allow nuclear medicine clinics, which may not have PET capability, to purchase the iodine-123 labeled radiopharmaceutical for SPECT imaging studies. Thus future studies will include the preparation and evaluation of [^{123}I]IPPI as a potential candidate for SPECT imaging.

Of the 12 subjects (6 AD and 6 CN), the AD subjects were positively IHC stained with anti-Tau (Figure 8). None of the control subjects had any Tau, including CN 12–21, who had significant levels of A β plaques. Subject AD 11–27 had the lowest amount of IHC-stained Tau (Figure 8F). Analysis of Tau by QuPath classifier confirmed the low levels (1.3%) of Tau positivity in AD 11–27, whereas AD 11–38 had the highest Tau positivity (35%). The high

Tau positivity in AD 11–38 (Figure 9B) also resulted in a high degree of [125 I]IPPI binding (Figure 9C) and [124 I]IPPI (Figure 8E). A good positive correlation between percent Tau positivity and [125 I]IPPI was observed (Figure 9D). The detection of Tau in lower Braak stages is more challenging. It may be assumed that all four binding sites for IPPI binding (Figure 4) are present in the lower Braak stages (< IV). It should be noted that anti-Tau measured total Tau. Although both total Tau and phosphorylated Tau (pTau) levels in AD are elevated [18], a correlation of [125 I]IPPI with pTau positivity may yield stronger. Studies suggest that pTau can quantify longitudinal changes in Tau pathology, identify neurodegeneration and predict AD progression [37]. Higher correlations between p-tau217 and [18 F]flortaucipir were corroborated in an independent trial cohort [38].

The small number of subjects in advanced stages of AD is a limitation of this study. Comparison of A β plaques and Tau in this limited cohort indicates that all AD subjects (including one control) exhibited A β plaque positivity (both using IHC and autoradiography) and Tau positivity correlated with autoradiography. Future studies will include more subjects in earlier stages of AD and mild cognitive impairment (MCI). This will allow a better correlation of A β plaque and Tau positivity with the corresponding radiotracers, [18 F]flotaza, [125 I]IBETA and [125 I]IPPI.

5. Conclusions

Autoradiography binding profile of [18 F]flotaza, [125 I]IBETA and [125 I]IPPI to A β plaques and Tau and the correlation with IHC revealed the quantitative relationship between the two modalities. This method allows a more comprehensive analysis of A β plaques and Tau in a given brain slice and across subjects. Compared to semi-quantitative histopathological scoring, our methods of analyzing IHC with radiotracer autoradiography binding provides a quantitative method of image analysis.

Author Contributions: All authors had full access to all the data in the study and took responsibility for the integrity of the data and the accuracy of the data analysis. Study concept and design: J.M. Acquisition of data: R.M., A.U.S., G.A.H.N., T.R.M., R.R.L., C.L. and J.M. Analysis and interpretation of data: R.M., Y.K.S., V.M.K., B.A.D. and J.M. Drafting of the manuscript: R.M., Y.K.S. and J.M. Statistical analysis: R.M., Y.K.S., C.L. and J.M. Obtained funding: J.M. Study supervision: J.M. All authors have read and agreed to the published version of the manuscript.

Funding: This study was funded by National Institute of Health, USA (NIH), grant number AG029479.

Institutional Review Board Statement: Not applicable.

Informed Consent Statement: Not applicable.

Data Availability Statement: The data that support the findings of this study are available from the corresponding author upon reasonable request.

Acknowledgments: Research support provided by NIH AG RF1 AG029479 (JM) and the Undergraduate Research Opportunities Program (UROP) at the University of California, Irvine. We are grateful to the Banner Sun Health Research Institute Brain and Body Donation Program of Sun City, Arizona, for the provision of brain tissue. We thank Jeffrey Kim and Delia Tifrea, Pathology and Laboratory Medicine, University of California—Irvine, for immunostaining of brain sections. We acknowledge the use of Chimera–AutoDock Vina Software for molecular modeling and QuPath Software for digital analysis of IHC.

Conflicts of Interest: The authors declare that the research was conducted in the absence of any commercial or financial relationships that could be construed as a potential conflict of interest.

References

1. Braak, H.; Thal, D.R.; Ghebremedhin, E.; Del Tredici, K. Stages of the Pathologic Process in Alzheimer’s Disease: Age Categories From 1 to 100 Years. *J. Neuropathol. Exp. Neurol.* **2011**, *70*, 960–969. [[CrossRef](#)] [[PubMed](#)]
2. Beach, T.G.; Adler, C.H.; Sue, L.I.; Serrano, G.; Shill, H.A.; Walker, D.G.; Lue, L.; Roher, A.E.; Dugger, B.N.; Maarouf, C.; et al. Arizona Study of Aging and Neurodegenerative Disorders and Brain and Body Donation Program. *Neuropathology* **2015**, *35*, 354–389. [[CrossRef](#)] [[PubMed](#)]

3. Villemagne, V.L.; Dore, V.; Burnham, S.C.; Masters, C.L.; Rowe, C. Imaging tau and amyloid- β proteinopathies in Alzheimer's disease and other conditions. *Nat. Rev. Neurol.* **2018**, *14*, 225–236. [[CrossRef](#)]
4. Chapleau, M.; Iaccarino, L.; Soleimani-Meigooni, D.; Rabinovici, G.D. The Role of Amyloid PET in Imaging Neurodegenerative Disorders: A Review. *J. Nucl. Med.* **2022**, *63* (Suppl. S1), 13S–19S. [[CrossRef](#)]
5. Cherry, J.D.; Esnault, C.D.; Baucom, Z.H.; Tripodis, Y.; Huber, B.R.; Alvarez, V.E.; Stein, T.D.; Dickson, D.W.; Mckee, A.C. Tau isoforms are differently expressed across the hippocampus in chronic traumatic encephalopathy and Alzheimer's disease. *Acta Neuropathol. Commun.* **2021**, *9*, 86. [[CrossRef](#)]
6. Vizcarra, J.C.; Gearing, M.; Keiser, M.J.; Glass, J.D.; Duggar, B.N.; Gutman, D.A. Validation of machine learning models to detect amyloid pathologies across institutions. *Acta Neuropathol. Commun.* **2020**, *8*, 59. [[CrossRef](#)] [[PubMed](#)]
7. Willroider, M.; Roeber, S.; Horn, A.K.E.; Arzberger, T.; Scheifele, M.; Respondek, G.; Sabri, O.; Barthel, H.; Patt, M.; Mishchenko, O.; et al. Superiority of Formalin-Fixed Paraffin-Embedded Brain Tissue for in vitro Assessment of Progressive Supranuclear Palsy Tau Pathology With [18F]PI-2620. *Front. Neurol.* **2021**, *12*, 684523. [[CrossRef](#)] [[PubMed](#)]
8. Dunn, W.D.; Gearing, M.; Park, Y.; Zhang, L.; Hanfelt, J.; Glass, J.D.; Gutman, D.A. Applicability of digital analysis and imaging technology in neuropathology assessment. *Neuropathology* **2016**, *36*, 270–282. [[CrossRef](#)]
9. Mukherjee, J.; Liang, C.; Patel, K.K.; Lam, P.Q.; Mondal, R. Development and evaluation [125I]IPPI for tau imaging in post-mortem human Alzheimer's disease brain. *Synapse* **2021**, *74*, e22183.
10. Kaur, H.; Felix, M.R.; Liang, C.; Mukherjee, J. Development and evaluation [18F]Flotaza for A β plaque imaging in post-mortem Alzheimer's disease brain. *Bioorg. Med. Chem. Lett.* **2021**, *46*, 128164. [[CrossRef](#)]
11. Nguyen, G.A.H.; Liang, C.; Mukherjee, J. [124I]IBETA, a new A β amyloid plaque PET imaging agent for Alzheimer's disease. *Molecules* **2022**, *27*, 4552. [[CrossRef](#)] [[PubMed](#)]
12. Mukherjee, J.; Ladwa, R.M.; Liang, C.; Syed, A.U. Elevated monoamine oxidase-A in anterior cingulate of postmortem human Parkinson's disease: A potential surrogate biomarker for Lewy bodies? *Cells* **2022**, *11*, 4000. [[CrossRef](#)] [[PubMed](#)]
13. Reddy, T.T.; Iguban, M.H.; Melkonyan, L.; Shergill, J.; Liang, C.; Mukherjee, J. Development and evaluation of [124/125I]IAZA as a new proteinopathy imaging agent for Alzheimer's disease. *Molecules* **2023**, *28*, 865. [[CrossRef](#)]
14. Aguero, C.; Dhaynaut, M.; Normandin, M.D.; Amaral, A.C.; Guehl, N.J.; Neelamegam, R.; Marquie, M.; Johnson, K.A.; El Fakhri, G.; Frosch, M.P.; et al. Autoradiography validation of novel tau PET tracer [F-18]-MK-6240 on human postmortem brain tissue. *Acta Neuropathol. Commun.* **2019**, *7*, 37. [[CrossRef](#)] [[PubMed](#)]
15. Liang, C.; Nguyen, G.A.H.; Danh, T.B.; Sandhu, A.K.; Melkonyan, L.L.; Syed, A.U.; Mukherjee, J. Abnormal [¹⁸F]NIFENE binding in transgenic 5x^{FAD} mouse model of Alzheimer's disease: In vivo PET/CT imaging studies of $\alpha 4\beta 2^*$ nicotinic acetylcholinergic receptors and in vitro correlations with A β plaques. *Synapse* **2023**, *77*, e22265. [[CrossRef](#)]
16. Dickson, T.C.; Vickers, J.C. The morphological phenotype of b-amyloid plaques and associated neuritic changes in Alzheimer's disease. *Neuroscience* **2001**, *105*, 99–107. [[CrossRef](#)]
17. Serrano-Pozo, A.; Frosch, M.P.; Masliah, E.; Hyman, B.T. Neuropathological alterations in Alzheimer's disease. *Cold Spring Harb Perspect Med.* **2011**, *1*, a006189. [[CrossRef](#)]
18. Sjogren, M.; Davidsson, P.; Tullberg, M.; Minthon, L.; Wallin, A.; Wikkelso, C.; Granérus, A.-K.; Vanderstichele, H.; Vanmechelen, E.; Blennow, K. Both total and phosphorylated tau are increased in Alzheimer's disease. *J. Neurol. Neurosurg. Psychiatry* **2001**, *70*, 624–630. [[CrossRef](#)]
19. Groot, C.; Villeneuve, S.; Smith, R.; Hansson, O.; Ossenkoppele, R. Tau PET Imaging in Neurodegenerative Disorders. *J. Nucl. Med.* **2022**, *63* (Suppl. S1), 20S–26S. [[CrossRef](#)]
20. Bankhead, P.; Loughrey, M.B.; Fernández, J.A.; Dombrowski, Y.; McArt, D.G.; Dunne, P.D.; McQuaid, S.; Gray, R.T.; Murray, L.J.; Coleman, H.G.; et al. QuPath: Open source software for digital pathology image analysis. *Sci. Rep.* **2017**, *7*, 16878. [[CrossRef](#)]
21. DeTrue, M.A.; Dickson, D.W. The neuropathological diagnosis of Alzheimer's disease. *Mol. Neurodegener.* **2019**, *14*, 32. [[CrossRef](#)]
22. Trott, O.; Olson, A.J. AutoDock Vina: Improving the speed and accuracy of docking with a new scoring function, efficient optimization, and multithreading. *J. Comput. Chem.* **2010**, *31*, 455–461. [[CrossRef](#)] [[PubMed](#)]
23. Gremer, L.; Scholzel, D.; Schenck, C.; Reinartz, E.; Labahn, J.; Ravelli, R.B.G.; Tusche, M.; Lopez-Iglesias, C.; Hoyer, W.; Heise, H.; et al. Fibril structure of amyloid-beta (1–42) by cryo-electron microscopy. *Science* **2017**, *358*, 116–119. [[CrossRef](#)] [[PubMed](#)]
24. Walti, M.A.; Ravotti, F.; Arai, H.; Riek, R. Atomic-resolution structure of a disease-relevant A β (1–42) amyloid fibril. *Proc. Natl. Acad. Sci. USA* **2016**, *113*, E4976–E4984. [[CrossRef](#)] [[PubMed](#)]
25. Reinke, A.A.; Gestwicki, J.E. Insight into Amyloid Structure Using Chemical Probes. *Chem. Biol. Drug Des.* **2011**, *77*, 399–411. [[CrossRef](#)] [[PubMed](#)]
26. Fitzpatrick, A.W.P.; Falcon, B.; He, S.; Murzin, A.G.; Murshudov, G.; Garringer, H.J.; Crowther, R.A.; Ghetti, B.; Goedert, M.; Scheres, S.H.W. Cryo-EM structures of tau filaments from Alzheimer's disease. *Nature* **2017**, *547*, 185–190. [[CrossRef](#)]
27. Ercan, E.; Eid, S.; Weber, C.; Kowalski, A.; Bichmann, M.; Behrendt, A.; Matthes, F.; Krauss, S.; Reinhardt, P.; Fulle, S.; et al. A validated antibody panel for the characterization of tau post-translational modifications. *Mol. Neurodegener.* **2017**, *12*, 87. [[CrossRef](#)]
28. Mendez, P.C.; Surace, E.; Bérnago, Y.; Calandri, I.; Vázquez, S.; Sevlever, G.; Allegri, R.F. Biomarkers for Alzheimer's disease. Where we stand and where we are headed. *Medicina* **2019**, *79*, 546–551.

29. Lemoine, L.; Gillberg, P.-G.; Svedberg, M.; Stepanov, V.; Jia, Z.; Huang, J.; Nag, S.; Tian, H.; Ghetti, B.; Okamura, N.; et al. Comparative binding properties of the tau PET tracers THK5117, THK5351, PBB3, and T807 in postmortem Alzheimer brains. *Alzheimer Res. Ther.* **2017**, *9*, 96. [[CrossRef](#)]
30. Xiao, Y.; Ma, B.; McElheny, D.; Parthasarathy, S.; Long, F.; Hoshi, M.; Nussinov, R.; Ishii, Y. A β (1–42) fibril structure illuminates self-recognition and replication of amyloid in Alzheimer’s disease. *Nat. Struct. Mol. Biol.* **2015**, *22*, 499–505. [[CrossRef](#)]
31. D’Andrea, M.R.; Nagele, R.G. Morphology distinct types of amyloid plaques point the way to a better understanding of Alzheimer’s disease pathogenesis. *Biotech. Histochem.* **2010**, *85*, 133–147. [[CrossRef](#)]
32. Samra, G.K.; Dang, K.; Ho, H.; Baranwal, A.; Mukherjee, J. Dual targeting agents for A β plaque/P-glycoprotein and A β plaque/nicotinic acetylcholine α 4 β 2* receptors—Potential approaches to facilitate A β plaque removal in Alzheimer’s disease brain. *Med. Chem. Res.* **2018**, *27*, 1634–1646. [[CrossRef](#)] [[PubMed](#)]
33. Mondal, R.; Campoy, A.-D.T.; Liang, C.; Mukherjee, J. [18F]FDG PET/CT Studies in Transgenic H α lpha-Syn(A53T) Parkinson’s Disease Mouse Model of α -Synucleinopathy. *Front. Neurosci.* **2021**, *15*, 676257. [[CrossRef](#)] [[PubMed](#)]
34. Campoy, A.-D.T.; Liang, C.; Ladwa, R.M.; Patel, K.K.; Patel, I.H.; Mukherjee, J. [18F]Nifene PET/CT imaging in mice models: Improved methods and preliminary studies of α 4 β 2* nicotinic acetylcholinergic receptors in transgenic A53T mouse model of α -synucleinopathy and post-mortem human Parkinson’s disease. *Molecules* **2021**, *26*, 7360. [[CrossRef](#)] [[PubMed](#)]
35. Vučković, M.G.; Li, Q.; Fisher, B.; Nacca, A.; Leahy, R.M.; Walsh, J.P.; Mukherjee, J.; Williams, C.; Jakowec, M.W.; Petzinger, G.M. Exercise elevates dopamine D2 receptor in a mouse model of Parkinson’s disease: In vivo imaging with [¹⁸F]fallypride. *Mov. Disord.* **2010**, *25*, 2777–2784. [[CrossRef](#)]
36. Leuzy, A.; Chiotis, K.; Lemoine, L.; Gillberg, P.-G.; Almkvist, O.; Rodriguez-Vieitez, E.; Nordberg, A. Tau PET imaging in neurodegenerative tauopathies—Still a challenge. *Mol. Psychiatry* **2019**, *24*, 1112–1134. [[CrossRef](#)]
37. Simrén, J.; Leuzy, A.; Karikari, T.K.; Hye, A.; Benedet, A.L.; Lantero-Rodriguez, J.; Mattsson-Carlgrén, N.; Schöll, M.; Mecocci, P.; Vellas, B.; et al. The diagnostic and prognostic capabilities of plasma biomarkers in Alzheimer’s disease. *Alzheimer Dement.* **2021**, *17*, 1145–1156. [[CrossRef](#)] [[PubMed](#)]
38. Janelidze, S.; Mattsson, N.; Palmqvist, S.; Smith, R.; Beach, T.G.; Serrano, G.E.; Chai, X.; Proctor, N.K.; Eichenlaub, U.; Zetterberg, H.; et al. Plasma P-tau181 in Alzheimer’s disease: Relationship to other biomarkers, differential diagnosis, neuropathology and longitudinal progression to Alzheimer’s dementia. *Nat. Med.* **2020**, *26*, 379–386. [[CrossRef](#)]

Disclaimer/Publisher’s Note: The statements, opinions and data contained in all publications are solely those of the individual author(s) and contributor(s) and not of MDPI and/or the editor(s). MDPI and/or the editor(s) disclaim responsibility for any injury to people or property resulting from any ideas, methods, instructions or products referred to in the content.