UCSF

UC San Francisco Previously Published Works

Title

Severe recurrence of reactive infectious mucocutaneous eruption with extensive ocular involvement in an adult due to SARS-CoV-2

Permalink

https://escholarship.org/uc/item/1cx3d5ft

Authors

Wu, David Lee, Ernest Y Lifton, Jacob et al.

Publication Date

2023-06-01

DOI

10.1016/j.jdcr.2022.12.026

Peer reviewed



Since January 2020 Elsevier has created a COVID-19 resource centre with free information in English and Mandarin on the novel coronavirus COVID-19. The COVID-19 resource centre is hosted on Elsevier Connect, the company's public news and information website.

Elsevier hereby grants permission to make all its COVID-19-related research that is available on the COVID-19 resource centre - including this research content - immediately available in PubMed Central and other publicly funded repositories, such as the WHO COVID database with rights for unrestricted research re-use and analyses in any form or by any means with acknowledgement of the original source. These permissions are granted for free by Elsevier for as long as the COVID-19 resource centre remains active.

49

50

51

52

53

54

55

56

57

58

59 60

61

62 63

64

65

66

67

68

69

70

71

72

73

74

75

76

77

78

79

80

81

82

83

84

85

86

87

88

89

90

91

92

93

94

95 96

97

109

110

Case report

Severe recurrence of reactive infectious mucocutaneous eruption with extensive ocular involvement in an adult due to SARS-CoV-2

David Wu, PhD, a,b Ernest Y. Lee, MD, PhD, Jacob Lifton, MD, Shannon W. Zullo, MD, Kira Seiger, MD, MBA, Rangarajan Nadadur, MD, PhD, Lindy P. Fox, MD, Daniel J. Escobar, MD, MS, f Allison S. Dobry, MD, Madeline Yung, MD, MKirsten N. Kangelaris, MD, MAS, and Ryan Y. Arakaki, MD

Key words: COVID-19; MIRM; RIME; SARS-CoV-2.

INTRODUCTION

Mucocutaneous eruptions are associated with various pathogens, including Mycoplasma pneumoniae, herpes simplex virus (HSV), and influenza, most commonly presenting in younger populations. Here we present a case of an adult with recurrent reactive infectious mucocutaneous eruption (RIME) with extensive ocular involvement, triggered by SARS-CoV-2.

CASE REPORT

A 40-year-old man presented to the emergency department with bilateral conjunctival injection and associated purulent discharge, painful oral erosions, vesiculobullous rash, and fever to 103.5 F. Two weeks prior, he antigen-tested positive for COVID-19 and had 4 days of upper respiratory symptoms that self-resolved. Given the severity of presentation and his inability to maintain adequate oral intake, the patient was admitted for further evaluation and management.

This was the fourth and most severe flare of a mucocutaneous eruption dating back 2 years. Each episode had similar findings, including bilateral conjunctival injection 1 week prior

Abbreviations used:

AMG: amniotic membrane grafting COVID-19: coronavirus disease 2019 MIRM: mycoplasma-induced rash and

mucositis RIME:

reactive infectious mucocutaneous

eruption

SARS-CoV-2: severe acute respiratory syndrome

coronavirus 2

development of painful lip and mouth erosions. Cutaneous findings were limited in prior episodes, with papules on the distal extremities and no involvement of the genitalia. These prior episodes resolved without a cause identified and did not require treatment with systemic medications.

On examination, the patient had scattered erythematous papulovesicular lesions on his trunk and extremities (Fig 1, A-E). Lesions were predominantly clustered around the hands and feet and mixed with a few bullae. Erosions and hemorrhagic crusting were noted in the oropharynx, tongue, and lips. No lymphadenopathy was appreciated. Ophthalmic examination revealed scant mucoid

From the School of Medicine, University of California San Francisco, San Francisco, California^a; Medical Scientist Training Program, University of California San Francisco, San Francisco, California^b; Department of Dermatology, University of California San Francisco, San Francisco, California^c; Department of Ophthalmology, University of California San Francisco, San Francisco, California^d; Division of Hospital Medicine, Department of Medicine, University of California San Francisco, San Francisco, California^e; and Division of Infectious Disease, Department of Medicine, University of California San Francisco, San Francisco, California.^f

Funding sources: None.

IRB approval status: ■ ■ ■.

Patient consent: Patient consent forms are on file. Consent for the publication of all patient photographs and medical information was provided by the authors at the time of article submission to the journal stating that all patients gave consent for their

photographs and medical information to be published in print and online and with the understanding that this information may be publicly available.

Prior presentation: This work has not been previously submitted, published, or presented elsewhere.

Correspondence to: Ryan Y. Arakaki, MD, Department of Dermatology, University of California San Francisco, 1701 Divisadero, San Francisco, CA 94115. E-mail: Ryan.Arakaki@ ucsf.edu.

JAAD Case Reports 2023;■■:■-■. 2352-5126

© 2023 Published by Elsevier on behalf of the American Academy of Dermatology, Inc. This is an open access article under the CC BY license (http://creativecommons.org/licenses/by/4.0/). https://doi.org/10.1016/j.jdcr.2022.12.026

JAAD CASE REPORTS

Wu et al

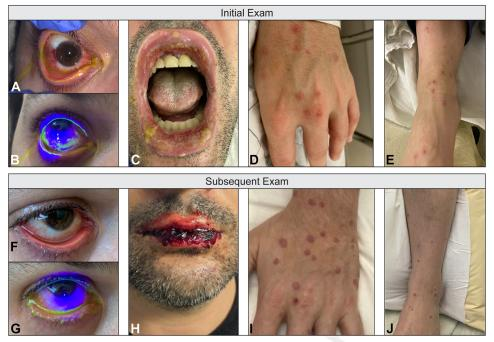

Fig 1. Mucocutaneous findings. Initial exam (A-E) and subsequent exam on day 4 (F-J), including ocular fluorescein images. Images show significant bilateral conjunctival injection and large confluent areas of inferior conjunctival ulceration, hemorrhagic crust on the lips, and scattered erythematous papulovesicular lesions with surrounding targetoid erythema on the extremities.

discharge, significant bilateral inferior conjunctival injection, and large confluent areas of inferior conjunctival ulceration, but no symblephara formation. The remainder of the patient's ocular anterior and posterior segment was unremarkable.

Initial laboratory evaluation was notable for leukocytosis and an elevated c-reactive protein. The chest X-ray showed no consolidation. RIME was initially suspected, but erythema multiforme and Stevens-Johnson syndrome/toxic epidermal necrolysis were also considered in the differential diagnosis. The patient was started on intravenous acyclovir, neomycin-polymyxin-dexamethasone ophthalmic ointment every 2 hours, and 1 mg/kg/ day of prednisone.

Broad infectious workup produced negative results for blood culture, HSV, varicella-zoster virus, cytomegalovirus, Epstein-Barr virus, Parvovirus B19, chlamydia, gonorrhea, human herpesvirus 6, human herpesvirus 7, HIV, syphilis, leptospirosis, and Hepatitis A/B/C. M. pneumoniae polymerase chain reaction (PCR) and IgM testing were both negative, though IgG was positive. SARS-CoV-2 PCR was positive. Skin and conjunctival biopsies were performed and showed vacuolar interface dermatitis. Direct immunofluorescence analysis was negative. Such biopsy findings cannot distinguish between RIME, erythema multiforme, and Stevens-Johnson syndrome/toxic epidermal necrolysis; however, overall clinicopathologic correlation was most consistent with a diagnosis of recurrent RIME triggered by SARS-CoV-2.

The patient's conjunctival ulceration progressed despite aggressive treatment, extending to the lower palpebral conjunctiva and lid margin of the right eye and involving a large area of the inferior bulbar conjunctiva of the left eye (Fig 1, F-I). Conjunctival biopsy of the left eye and local amniotic membrane grafting (AMG) to the affected areas in both eyes were performed on day 5. Vision remained at 20/20.

Acyclovir was discontinued after HSV PCR and serologies returned negative. The patient improved on prednisone and supportive care over 1 week. He was discharged home on a prednisone taper. At dermatology follow-up, the patient's lesions resolved, and he was successfully tapered off prednisone. The conjunctival ulceration resolved with mild residual superior tarsal scarring. The patient developed elevated intraocular pressure bilaterally secondary to steroid use, which resolved with tapering of topical and oral steroids.

DISCUSSION

Originally called M pneumoniae-induced rash and mucositis, RIME can be triggered by diverse pathogens, including *Chlamydophila pneumoniae*, JAAD Case Reports

Wu et al 3

Volume ■■

enterovirus, Streptococcus, influenza, recently—SARS-CoV-2.^{3,4} The vast majority of RIME cases occur in pediatric populations, with upper respiratory prodromes a week prior to mucocutaneous involvement. Recurrence is reported in a subset of cases (~8%), typically with decreasing severity. 1,5 Although SARS-CoV-2 has been reported to trigger recurrences of RIME in the pediatric population,² the association of SARS-CoV-2 with recurrent episodes in an adult is rare. Here we present a unique case of RIME triggered by SARS-CoV-2 in a 40-year-old man with recurrent episodes of worsening severity and unusually severe ocular involvement.

221

222

223

224

225

226

227

228

229

230

231

232

233

234

235

236

237

238

239

240

241

242

243

244

245

246

247

248

249

250

251

252

253

254

255

256

257

258

259

260

261

262

263

264

265

266

267

268

269

270

271

272

273

274

275

Ocular manifestations of RIME are present in up to 82% to 97% of cases, but few reports detail the ocular course, management, and outcomes. Small case series of pediatric patients^{6,7} found ocular manifestations including conjunctival injection (100%) and ulceration (20%-100%), ulceration of the eyelid margin (40%-87%), pseudo-membrane formation (6.7%-30%), corneal epithelial defects (0%-10%), and superficial punctate keratitis (14.3%). Treatment typically involves topical steroids and antibiotics, with escalation to AMG in refractory Unlike in erythema multiforme cases. Stevens-Johnson syndrome/toxic epidermal necrolysis, long-term ocular sequelae of RIME are rare and usually mild, but the potential still exists for cicatricial changes leading to blepharitis (13.3%), thickening or scarring of the lid margins (6.7%), or symblephara (6.7%). Of the few reports of RIME triggered by SARS-CoV-2, only 3 mention ocular involvement: all occurred in adolescents who had either mild conjunctivitis or discharge. 4 Our patient, in contrast, had conjunctival injection and ulceration, as well as progressive sloughing of his lid margin and bulbar conjunctiva requiring AMG, making this the most severe report of ocular RIME induced by SARS-CoV-2. Our patient ultimately responded well to treatment with only mild scarring of the superior tarsal conjunctiva.

Recurrence of RIME can be triggered by distinct pathogens, ^{2,5} which was likely in this case given negative SARS-CoV-2 testing in the past and *M pneumoniae* IgG-positivity in this admission. Estimates of recurrence rates vary, ^{1,8} though severity generally decreases in subsequent episodes. ^{2,8} However, episodes worsened in this case, culminating in a week-long hospitalization. The reason for this severe recurrence is unclear, and likely includes both host and pathogen factors.

The high health care utilization during this recurrence emphasizes the importance of long-term management. Strategies include immunomodulation (eg,

mycophenolate mofetil or adalimumab) or rescue therapy during flares (eg, prednisone or etanercept¹⁰). An unusual and previously undescribed feature present in our case is the specific prodrome marked by bilateral conjunctival injection—as opposed to upper respiratory illness—preceding the generalized mucositis. Given this consistent and early indicator of recurrence, the patient preferred rescue therapy for long-term management. Overall, this case highlights a severe manifestation of recurrent RIME induced by SARS-CoV-2 with multiple unique features.

Conflicts of interest

None disclosed.

REFERENCES

- Canavan TN, Mathes EF, Frieden I, Shinkai K. Mycoplasma pneumoniae—induced rash and mucositis as a syndrome distinct from Stevens-Johnson syndrome and erythema multiforme: a systematic review. *J Am Acad Dermatol*. 2015;72(2): 239-245.e4. https://doi.org/10.1016/j.jaad.2014.06.026
- Song A, Nicholson C, Maguiness S. Recurrent reactive infectious mucocutaneous eruption (RIME) in two adolescents triggered by several distinct pathogens including SARS-CoV-2 and influenza A. *Pediatr Dermatol.* 2021;38(5):1222-1225. https://doi.org/10.1111/pde.14780
- 3. Holcomb ZE, Hussain S, Huang JT, Delano S. Reactive infectious mucocutaneous eruption associated with SARS-CoV-2 infection. *JAMA Dermatol.* 2021;157(5):603-605. https://doi.org/10.1001/jamadermatol.2021.0385
- Ryder CY, Pedersen EA, Mancuso JB. Reactive infectious mucocutaneous eruption secondary to SARS-CoV-2. *JAAD Case Rep.* 2021;18:103-105. https://doi.org/10.1016/j. jdcr.2021.10.007
- Mazori DR, Nagarajan S, Glick SA. Recurrent reactive infectious mucocutaneous eruption (RIME): insights from a child with three episodes. *Pediatr Dermatol*. 2020;37(3):545-547. https: //doi.org/10.1111/pde.14142
- Shah PR, Williams AM, Pihlblad MS, Nischal KK. Ophthalmic manifestations of mycoplasma-induced rash and mucositis. Cornea. 2019;38(10):1305-1308. https://doi.org/10.1097/ico .00000000000001985
- Gise R, Elhusseiny AM, Scelfo C, Mantagos IS. Mycoplasma pneumoniae—induced rash and mucositis: a longitudinal perspective and proposed management criteria. Am J Ophthalmol. 2020;219:351-356. https://doi.org/10.1016/j. ajo.2020.06.010
- Liakos W, Xu A, Finelt N. Clinical features of recurrent Mycoplasma pneumoniae—induced rash and mucositis. *Pediatr Dermatol*. 2021;38(1):154-158. https://doi.org/10.1111/pde.14472
- Zhou L, Xu Z, Castiglione GM, Soiberman US, Eberhart CG, Duh EJ. ACE2 and TMPRSS2 are expressed on the human Q3 ocular surface, suggesting susceptibility to SARS-CoV-2 infection. *Ocul Surf.* 2020;18(4):537-544. https://doi.org/10.1016/j.jtos.2020.06.007
- Miller MM, Kamath S, Hughes M, Harter N, Luu M. Evaluation of Etanercept for treatment of reactive infectious mucocutaneous eruption. *JAMA Dermatol*. 2021;157(2):230-232. https: //doi.org/10.1001/jamadermatol.2020.5166

276

277

296

297

298

299

329