

UCLA

UCLA Previously Published Works

Title

Diagnostic and Prognostic Value of pH- and Oxygen-Sensitive Magnetic Resonance Imaging in Glioma: A Retrospective Study

Permalink

<https://escholarship.org/uc/item/1vv74930>

Journal

Cancers, 14(10)

ISSN

2072-6694

Authors

Yao, Jingwen
Hagiwara, Akifumi
Oughourlian, Talia C
[et al.](#)

Publication Date

2022

DOI

10.3390/cancers14102520



Copyright Information

This work is made available under the terms of a Creative Commons Attribution License, available at <https://creativecommons.org/licenses/by/4.0/>

Peer reviewed

Article

Diagnostic and Prognostic Value of pH- and Oxygen-Sensitive Magnetic Resonance Imaging in Glioma: A Retrospective Study

Jingwen Yao ^{1,2}, Akifumi Hagiwara ^{1,2}, Talia C. Oughourlian ^{1,2,3}, Chencai Wang ^{1,2}, Catalina Raymond ^{1,2}, Whitney B. Pope ², Noriko Salamon ², Albert Lai ^{4,5}, Matthew Ji ^{4,5}, Phioanh L. Nghiemphu ^{4,5}, Linda M. Liau ⁶, Timothy F. Cloughesy ^{4,5} and Benjamin M. Ellingson ^{1,2,4,*}

¹ UCLA Brain Tumor Imaging Laboratory (BTIL), Center for Computer Vision and Imaging Biomarkers, University of California, Los Angeles, CA 90024, USA; jingwen.yao@ucsf.edu (J.Y.); hagiwara.akifumi.0314@gmail.com (A.H.); toughourlian@mednet.ucla.edu (T.C.O.); chencai.wang@mednet.ucla.edu (C.W.); craymond@mednet.ucla.edu (C.R.)

² Department of Radiological Sciences, David Geffen School of Medicine, University of California, Los Angeles, CA 90024, USA; wpope@mednet.ucla.edu (W.B.P.); nsalomon@mednet.ucla.edu (N.S.)

³ Neuroscience Interdepartmental Program, David Geffen School of Medicine, University of California, Los Angeles, CA 90024, USA

⁴ UCLA Neuro-Oncology Program, University of California, Los Angeles, CA 90024, USA; albertlai@mednet.ucla.edu (A.L.); matthewji12345@ucla.edu (M.J.); pnghiemphu@mednet.ucla.edu (P.L.N.); tcloughesy@mednet.ucla.edu (T.F.C.)

⁵ Department of Neurology, David Geffen School of Medicine, University of California, Los Angeles, CA 90024, USA

⁶ Department of Neurosurgery, David Geffen School of Medicine, University of California, Los Angeles, CA 90024, USA; lliau@mednet.ucla.edu

* Correspondence: bellingson@mednet.ucla.edu; Tel.: +1-310-481-7572



Citation: Yao, J.; Hagiwara, A.; Oughourlian, T.C.; Wang, C.; Raymond, C.; Pope, W.B.; Salamon, N.; Lai, A.; Ji, M.; Nghiemphu, P.L.; et al. Diagnostic and Prognostic Value of pH- and Oxygen-Sensitive Magnetic Resonance Imaging in Glioma: A Retrospective Study. *Cancers* **2022**, *14*, 2520. <https://doi.org/10.3390/cancers14102520>

Received: 25 April 2022

Accepted: 17 May 2022

Published: 20 May 2022

Publisher's Note: MDPI stays neutral with regard to jurisdictional claims in published maps and institutional affiliations.



Copyright: © 2022 by the authors. Licensee MDPI, Basel, Switzerland. This article is an open access article distributed under the terms and conditions of the Creative Commons Attribution (CC BY) license (<https://creativecommons.org/licenses/by/4.0/>).

Simple Summary: Gliomas are known to present with an altered metabolic phenotype that contributes to the abnormal tumor microenvironment detectable on MRI. The aim of this study was to quantify metabolic statuses of glioma using pH- and oxygen-sensitive MRI and associate the measurements with genetic mutation and prognosis. Using the data of 159 adult glioma patients, we revealed that isocitrate dehydrogenase mutation, 1p/19q co-deletion, and epidermal growth factor receptor amplification statuses were associated with the MRI measurements revealing tissue acidosis and hypoxia, and these measurements were also associated with progression-free survival and overall survival, independent of patient age, treatment status, and isocitrate dehydrogenase mutation status. In conclusion, the pH- and oxygen-sensitive MRI is clinically feasible and potentially valuable for distinguishing glioma genotypes and provides additional prognostic value to clinical practice.

Abstract: Characterization of hypoxia and tissue acidosis could advance the understanding of glioma biology and improve patient management. In this study, we evaluated the ability of a pH- and oxygen-sensitive magnetic resonance imaging (MRI) technique to differentiate glioma genotypes, including isocitrate dehydrogenase (IDH) mutation, 1p/19q co-deletion, and epidermal growth factor receptor (EGFR) amplification, and investigated its prognostic value. A total of 159 adult glioma patients were scanned with pH- and oxygen-sensitive MRI at 3T. We quantified the pH-sensitive measure of magnetization transfer ratio asymmetry (MTR_{asym}) and oxygen-sensitive measure of R_2' within the tumor region-of-interest. IDH mutant gliomas showed significantly lower $MTR_{asym} \times R_2'$ ($p < 0.001$), which differentiated IDH mutation status with sensitivity and specificity of 90.0% and 71.9%. Within IDH mutants, 1p/19q codeletion was associated with lower tumor acidity ($p < 0.0001$, sensitivity 76.9%, specificity 91.3%), while IDH wild-type, EGFR-amplified gliomas were more hypoxic ($R_2' p = 0.024$, sensitivity 66.7%, specificity 76.9%). Both R_2' and $MTR_{asym} \times R_2'$ were significantly associated with patient overall survival (R_2' : $p = 0.045$; $MTR_{asym} \times R_2'$: $p = 0.002$) and progression-free survival (R_2' : $p = 0.010$; $MTR_{asym} \times R_2'$: $p < 0.0001$), independent of patient age, treatment status, and IDH status. The pH- and oxygen-sensitive MRI is a clinically feasible and potentially valuable imaging technique for distinguishing glioma subtypes and providing additional prognostic value to clinical practice.

Keywords: multiparametric MRI; glioma; survival analysis; genotype; tumor microenvironment

1. Introduction

Metabolic reprogramming in gliomas is a consequence of both genetic alternations and the unique surrounding microenvironment, as well as the interactions between them [1]. The altered metabolic phenotype in turn contributes to the abnormal tumor microenvironment. Hypoxia and tissue acidosis are two important characteristics of the glioma microenvironment [2,3], both associated with a more aggressive phenotype, by regulating multiple biological processes, including invasion, angiogenesis, immunosuppression, chemoresistance, and induction of a glioma stem cell phenotype [2,4–6].

Characterization of patient glioma microenvironment could provide valuable information to improve patient diagnosis, prognosis, and treatment assessment, as well as to better understand the pathophysiology. Among the many direct and indirect assessment methods of acidity and hypoxia, magnetic resonance imaging (MRI) is uniquely suitable for glioma evaluation, due to its non-invasive and non-ionizing nature, and the expanding capacity to measure different tissue properties. In this study, we aimed to analyze the diagnostic and prognostic values of glioma microenvironment characteristics, namely tissue acidity and hypoxia, simultaneously investigated by the amine chemical exchange saturation transfer with spin-and-gradient echo echo-planar imaging (CEST-SAGE-EPI) [7]. The amine CEST-SAGE-EPI technique provides pH sensitivity through pH-dependent CEST contrast, and sensitivity to hypoxia through measurement of reversible transverse relaxation rate R_2' , which is proportional to oxygen extraction fraction [7,8]. This simultaneous pH- and oxygen-sensitive MRI technique has the advantage of clinically feasible scan time (~7.5 min) and does not require an external contrast agent. The technique has already been demonstrated to show significantly different microenvironment characteristics of different tissue types in glioma patients [7,9], correlation with WHO 2016 glioma grade [7], and the potential to assess treatment efficacy of Bevacizumab in recurrent glioblastoma patients [10].

In this study, we aimed to further validate the clinical usefulness of the pH- and oxygen-sensitive MRI to differentiate key glioma genotypes and to predict patient survival. Although other MR-based approaches have been explored for the same purposes, including MR spectroscopy [11], diffusion imaging [12], perfusion imaging [12–16], and amide proton transfer imaging [17], our technique provides the unique sensitivity to tissue acidosis and hypoxia, which may provide complementary information to the existing approaches.

Specifically, the objectives of this retrospective study were (1) to evaluate the pH- and oxygen-sensitive imaging features associated with glioma genotypes, including isocitrate dehydrogenase (IDH) mutation, 1p/19q co-deletion, and epidermal growth factor receptor (EGFR) amplification, (2) to assess the ability of the proposed imaging technique to differentiate different glioma genotypes, and (3) to investigate the association between these imaging biomarkers with patient overall survival (OS) and progression-free survival (PFS).

2. Materials and Methods

2.1. Patients

In this study, we retrospectively included 159 histologically confirmed adult glioma patients who received advanced metabolic MRI and routine MRI scans between April 2015 and October 2019. Of the 159 patients, 96 were scanned either prior to radiation therapy and/or chemotherapy including temozolomide ($n = 85$), with ($n = 16$) or without ($n = 69$) prior resection surgery, or had been off treatment for more than one year ($n = 11$). The other 63 patients were either on active treatment or recently off treatment at the time of MRI scanning. Detailed patient characteristics are outlined in Table 1.

Table 1. Patient demographics.

	All Patients	WHO 2016 Grading		
		Grade II	Grade III	Grade IV
Number of patients (treatment naïve/on treatment)	159 (96/63)	42 (33/9)	38 (28/10)	79 (35/44)
Age median (range)	52 (19–90)	41 (22–90)	48.5 (21–70)	59 (19–83)
Sex male/female	101/58	24/18	24/14	53/26
IDH status wild-type/mutant	89/70	3/39	13/25	73/6
1p/19q status in IDH mutant non-co-deleted/co-deleted/NA	35/29/6	16/20/3	15/9/1	4/0/2
EGFR status in IDH wild-type non-amplified/amplified/NA	42/40/7	2/1/0	9/3/1	31/36/6

We collected information on patient age, sex, and mutation status of the glioma (details of the determination process described in the Supplementary Materials). Additionally, we collected the residual OS of patients, defined as the days between the MRI scan and the date of death, as well as the residual PFS, defined as the days between the MRI scan and the date of the next clinically recorded recurrence or death for all patients. This information was collected in January 2021. At the time of data collection, 63 out of the 159 patients have passed away. The other 96 patients were censored either due to loss in follow-up or having survived past the date of data collection. Of the 159 patients, 80 patients have progressed or passed away. This retrospective study was approved by the local institutional review board in accordance with the Helsinki Declaration, and all patients provided informed written consent prior to the study.

2.2. MRI Acquisition and Post-Processing

All patients received standardized brain tumor imaging protocol [18], performed on 3T MR scanners (Trio, Prisma, or Skyra, Siemens Healthcare; Erlangen, Germany). In addition, patients received advanced metabolic imaging with either a single-echo CEST-EPI sequence [19] ($n = 67$) or a multi-echo CEST-SAGE-EPI sequence [7] ($n = 92$), prior to contrast agent administration. Of the 159 patients, 150 also received dynamic susceptibility contrast (DSC) perfusion MRI. The scan time of the CEST-SAGE-EPI is 7.5 min. Detailed information on the MRI sequences are provided in the Supplementary Materials.

We performed the image post-processing using MATLAB (Release 2019b, MathWorks, Natick, MA, USA). All resulting maps were registered to the high-resolution post-contrast T_1 -weighted images for subsequent analyses. CEST-SAGE-EPI data was used to calculate the asymmetric magnetization transfer ratio (MTR_{asym}) at amine proton resonance frequency (3.0 ppm) as a measure related to tissue acidity, and the reversible transverse relaxation rate R_2' as a measurement sensitive to paramagnetic deoxyhemoglobin. We also calculated the relative cerebral blood volume (rCBV) using the DSC-MRI data. Detailed procedures of post-processing are provided in the Supplementary Materials. To summarize, CEST images were processed for all 159 patients; R_2' images were available for 92 patients scanned with CEST-SAGE-EPI sequence; and rCBV maps were available for 150 patients.

2.3. MRI Features Extraction

We defined three mutually exclusive tumor regions-of-interest (ROIs) using a semi-automated thresholding method as reported previously [20]. The tumor ROIs included: (1) contrast-enhancing tumor (CET) defined by T_1 -weighted subtraction map [20]; (2) regions of central necrosis defined by hypointensity on T_1 -weighted subtraction map within CET; and (3) hyperintense regions on T_2 -weighted FLAIR images, excluding areas of necrosis and contrast enhancement (non-enhancing tumor, NET). An example of tumor ROIs is demonstrated in Figure 1.

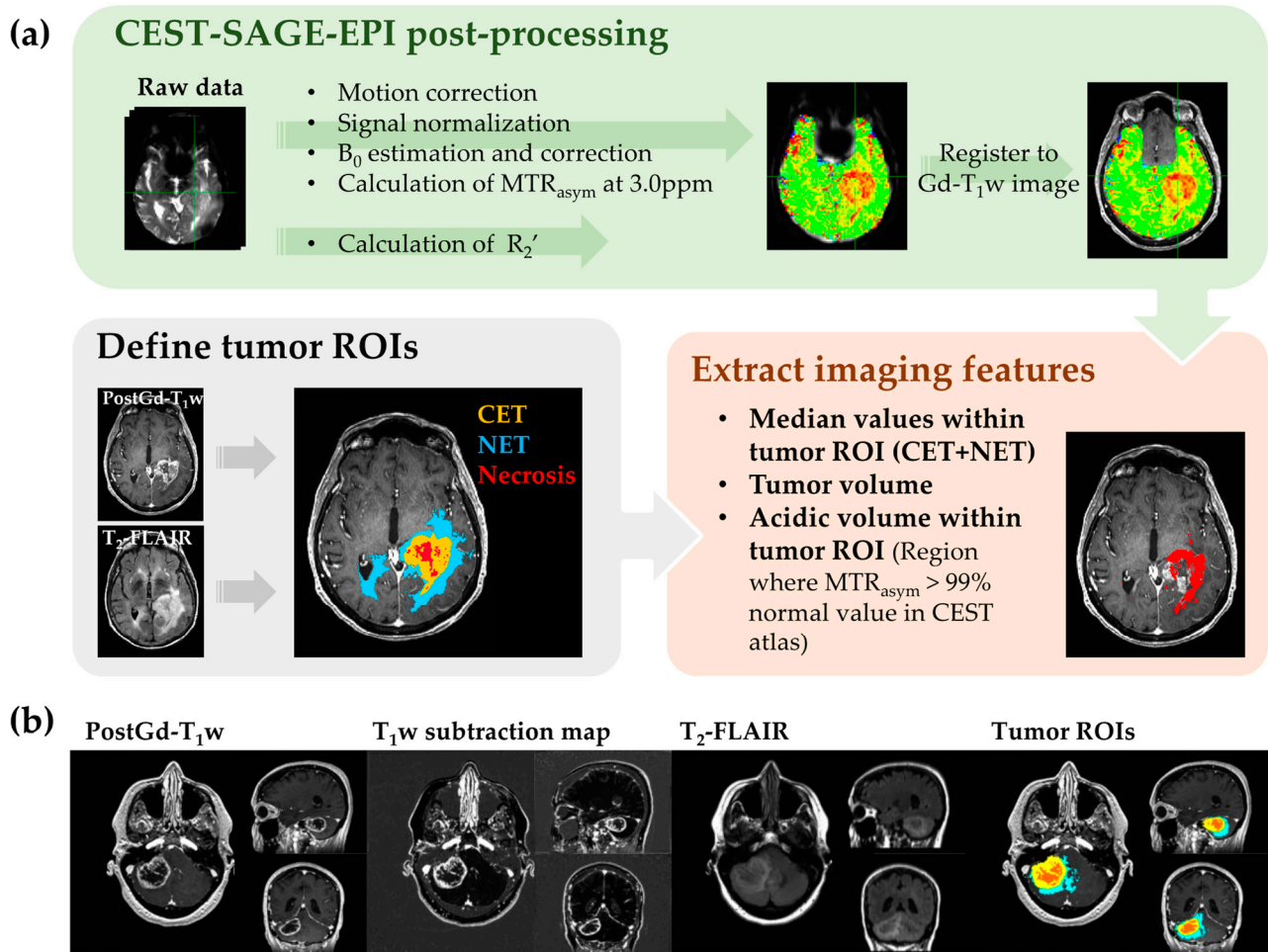

Figure 1. Workflow diagram of CEST-SAGE-EPI data processing and feature extraction. The image post-processing procedure is described in (a). (b) Demonstrates an example of tumor ROIs delineated semi-automatically using T_1 -weighted subtraction maps and T_2 -weighted FLAIR images, with the yellow ROI representing the contrast-enhancing tumor, red representing the region of central necrosis, and cyan showing the non-enhancing tumor (or edema) region.

Four imaging features were extracted from the parametric maps: the median values of MTR_{asym} at 3.0 ppm, R_2' , $rCBV$, and the product $MTR_{asym} \times R_2'$ (reflecting the degree of both acidity and hypoxia) within the tumor ROI excluding necrosis (combined ROI of CET and NET) were calculated for analysis. Additionally, we quantified the volume of tumor ROI, the acidic volume of tumor, and the acidic volume fraction, for use in analyses of association with patient prognosis. The calculation of the acidic tumor volume and the acidic volume fraction is described in the Supplementary Materials. Three patient examples are demonstrated in Figure 2.

2.4. Data Analysis and Statistics

We used Student t -test or Mann–Whitney U test, based on the normality status of the data, to compare MRI features between different genotypes: IDH mutant versus wild-type, 1p/19q co-deleted versus non-co-deleted, and EGFR-amplified versus non-amplified gliomas. The MRI features were also compared across tumor tissue types using Kruskal–Willis ANOVA. Subsequent multiple comparisons between the groups were performed with the Tukey–Kramer approach. All metrics are reported as mean \pm standard deviation. Receiver operating characteristic (ROC) analysis was performed to assess the ability of the MRI features to discriminate different genotypes. The area under the curve

(AUC), cut-off value, sensitivity, specificity, and prediction accuracy (percentage of cases predicted correctly) were reported.

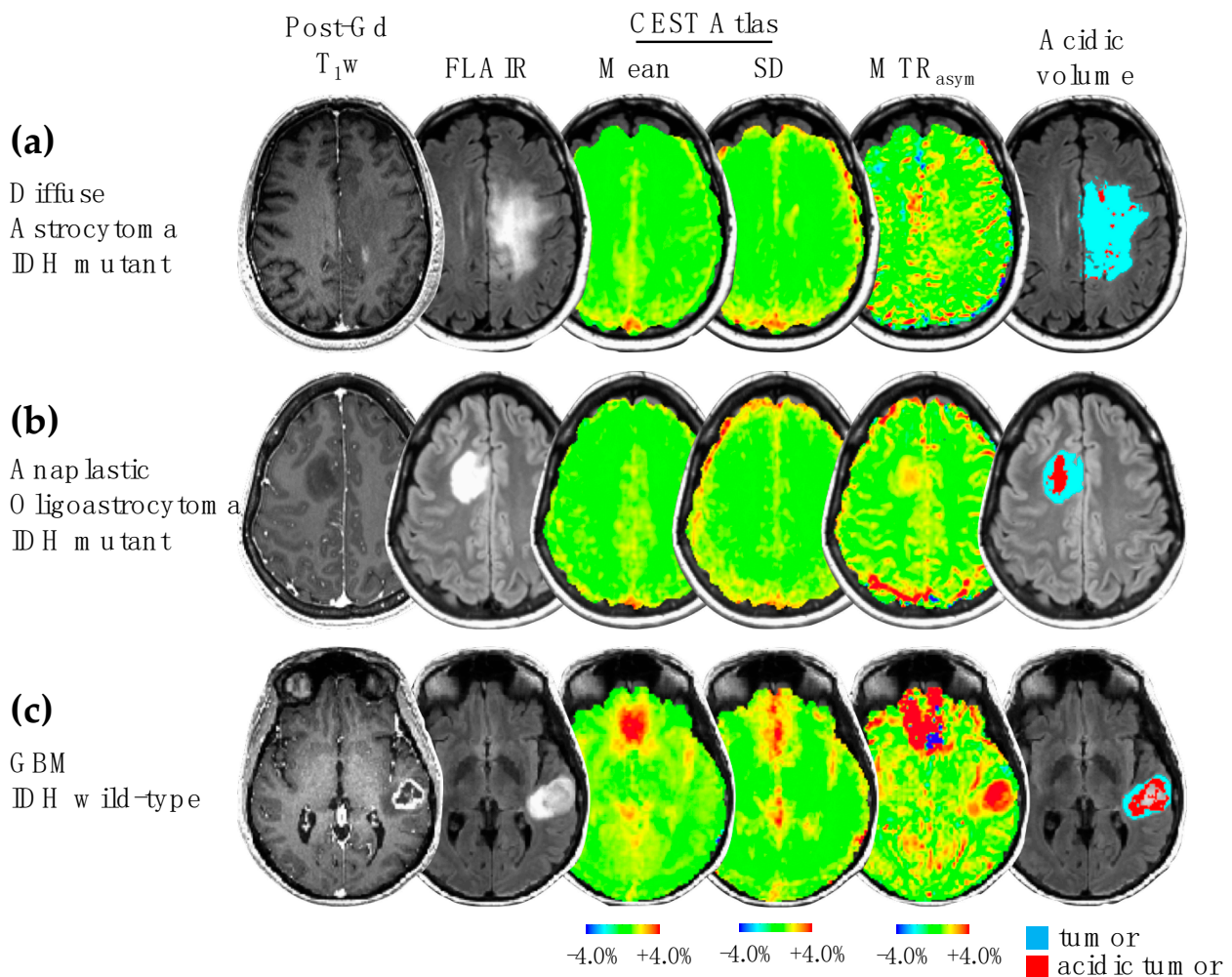

Figure 2. Examples of acidic volume determination with CEST atlas. Three patient examples with glioma grade II (a), grade III (b), and grade IV (c) are demonstrated, showing post-contrast T₁-weighted image, FLAIR image, CEST atlas, MTR_{asym} at 3.0 ppm, and the acidic volume within the tumor. The high MTR_{asym} in the frontal brain region in patient (c) was due to an artifact caused by large B₀ inhomogeneity in this region. SD: standard deviation.

We used Cox regression analysis and log-rank comparison of Kaplan–Meyer curves to evaluate the prognostic factors for residual OS and PFS. For Cox regression analysis, we performed both univariate analyses with the clinical variables (age, treatment status, and IDH status) and imaging features, as well as multivariate analyses with the imaging features, using the clinical features as covariates. 1p/19q status and EGFR status were not included as covariates due to the unavailability of the information for some patients and their high correlations with IDH status. The *p*-value, the hazard ratio (HR), and the confidence interval (CI) of the HR were reported. Besides, we have plotted the Kaplan–Meyer curves for patients stratified with different clinical variables and imaging features and performed log-rank analyses to determine the prognostic value of these variables. For binary variables, including IDH status, 1p/19q status, and EGFR status, the patients were stratified according to the presence or absence of the genetic alternation. For continuous variables, including age and all imaging features, the median values were used for separating the patient groups. *p*-values less than 0.05 were considered statistically significant. All calculations and analysis were carried out using MATLAB (Release 2019b, MathWorks, Natick, MA, USA).

3. Results

Four patient examples from different genotypes are demonstrated in Figure 3. In general, we observed that IDH mutant gliomas (Figure 3a,b) had lower acidity and hypoxia compared with IDH wild-type gliomas (Figure 3c,d). The IDH wild-type GBM patient showed high CEST and R_2' contrast, especially within the contrast-enhancing areas (Figure 3c,d). The acidic and hypoxia imaging features were significantly different across different tissue types: NAWM, CET region, NET region, and necrosis area. Detailed description the comparisons can be found in the Supplementary Materials.

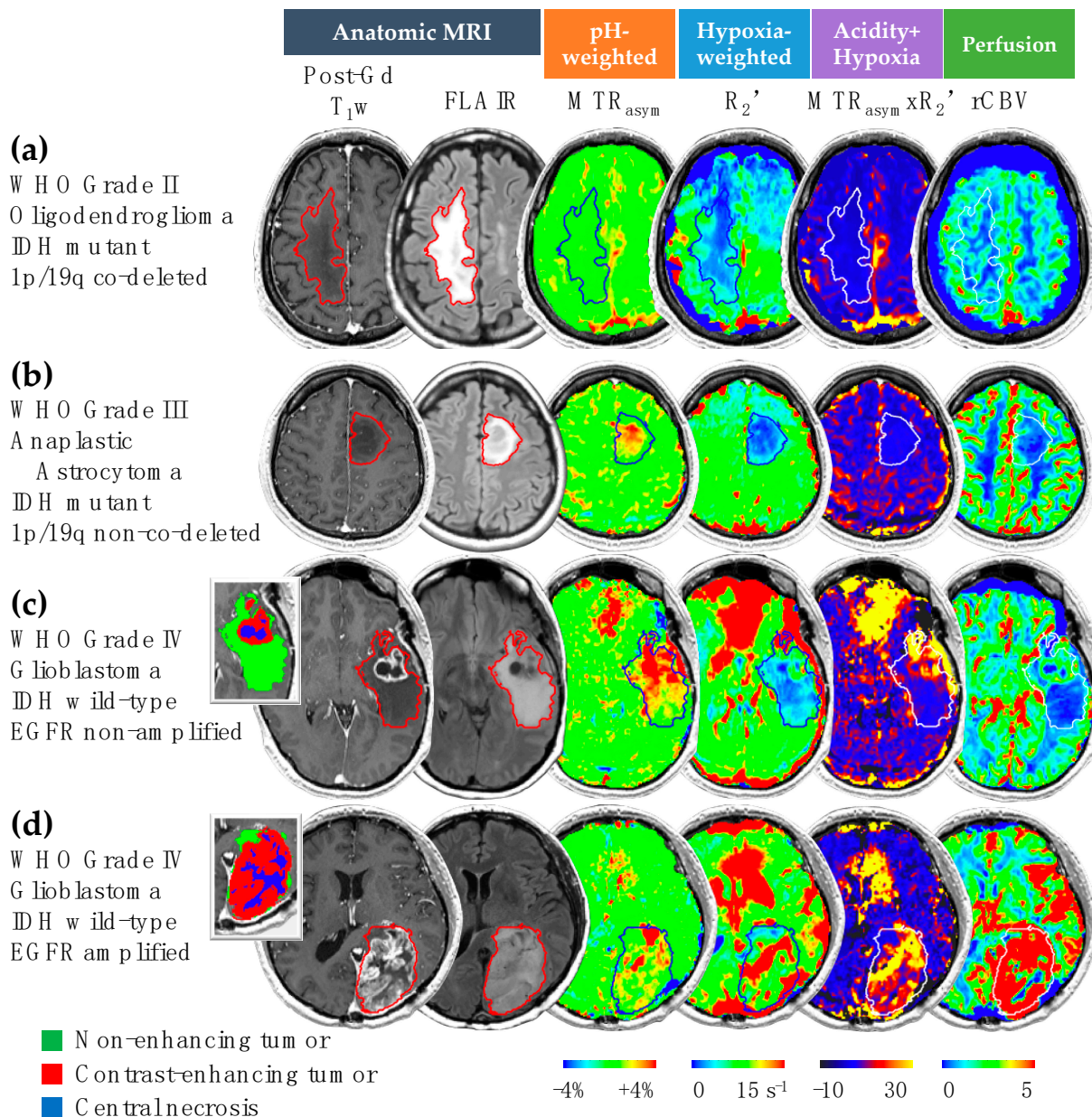

Figure 3. pH- and oxygen-sensitive MR images in representative glioma patients. Four patient examples with IDH mutant 1p/19q co-deleted glioma (a), IDH mutant 1p/19q non-co-deleted glioma (b), IDH wild-type EGFR non-amplified glioma (c), and IDH wild-type EGFR amplified glioma (d) are illustrated. Tumors are outlined in each image, with segmented tumor ROIs demonstrated for patients (c,d). Regions with elevated acidity, high hypoxia, and increased perfusion in the pH-weighted images, hypoxia-sensitive images, and perfusion images are represented by red colors, corresponding to high values of MTR_{asym} , R_2' , and rCBV, respectively. Similarly, a high level of combined acidity and hypoxia is highlighted in yellow on the $MTR_{asym} \times R_2'$ map.

3.1. Acidity and Hypoxia in IDH Mutant and Wild-Type Gliomas

As demonstrated in Figure 4a–c, tumor region MTR_{asym} at 3.0 ppm, R_2' , and $MTR_{\text{asym}} \times R_2'$ all showed significantly lower values in IDH mutant gliomas compared with IDH wild-type gliomas (MTR_{asym} $1.48 \pm 0.45\%$ vs. $1.73 \pm 0.50\%$, $p = 1.41 \times 10^{-3}$; R_2' $5.17 \pm 1.74 \text{ s}^{-1}$ vs. $5.94 \pm 1.54 \text{ s}^{-1}$, $p = 0.030$; $MTR_{\text{asym}} \times R_2'$ 6.26 ± 3.41 vs. 8.60 ± 3.57 , $p = 2.57 \times 10^{-4}$). These significant differences remained when considering only the treatment-naïve patients (MTR_{asym} $p = 1.23 \times 10^{-6}$; R_2' $p = 0.025$; $MTR_{\text{asym}} \times R_2'$ $p = 2.22 \times 10^{-5}$). After excluding GBM, the tumor acidity remained to be significantly lower in IDH mutant gliomas (MTR_{asym} $1.43 \pm 0.42\%$ vs. $1.83 \pm 0.48\%$, $p = 1.44 \times 10^{-3}$), while the tumor hypoxia level reflected by R_2' was no longer significantly different between IDH mutant and wild-type gliomas ($p = 0.744$). rCBV showed significantly higher value in IDH wild-type compared with the mutant gliomas in treatment-naïve patients (Figure 4d; IDH mutant 1.19 ± 0.44 vs. IDH wild-type 1.69 ± 0.85 , $p = 0.005$) but not in all patients.

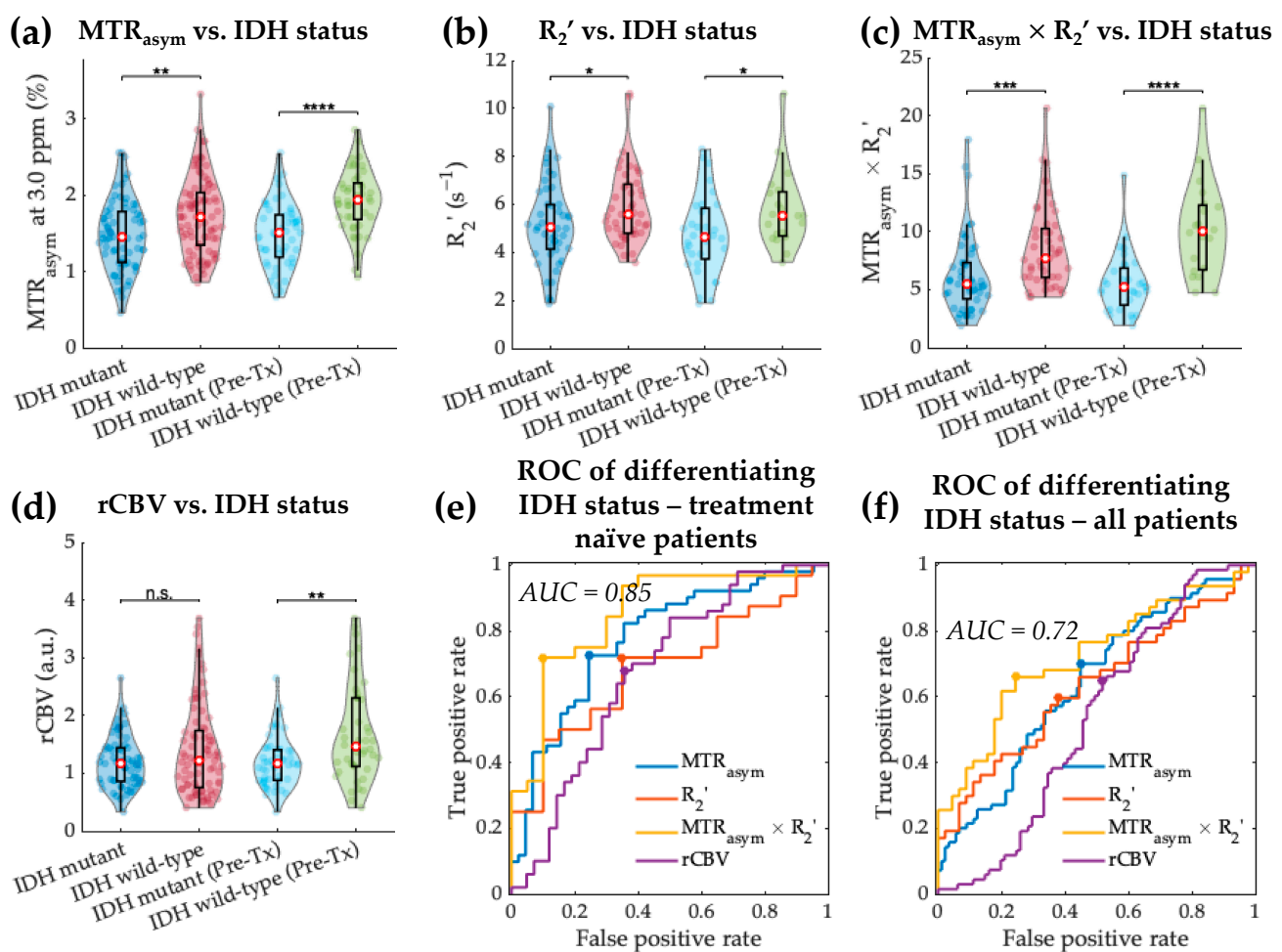

Figure 4. IDH status differentiation based on MTR_{asym} , R_2' , $MTR_{\text{asym}} \times R_2'$, and rCBV. Violin plot graphs of IDH mutant and wild-type gliomas imaging features (a–d) are demonstrated for both the entire patient cohort and treatment-naïve patients. The red dots represent the median value, while the upper and lower edges of the box plots represent the 25th and 75th percentile values, respectively. The receiver operating characteristic curves for treatment-naïve patient cohort are plotted in (e), showing the best differentiation with $MTR_{\text{asym}} \times R_2'$ (AUC = 0.85). ROC curves for all patients are plotted in (f). *: p -value < 0.05; **: p -value < 0.01; ***: p -value < 0.001; ****: p -value < 0.0001; n.s.: non-significant.

ROC analysis suggested the best differentiation of treatment-naïve IDH mutant from wild-type gliomas was achieved using $MTR_{\text{asym}} \times R_2'$ with a threshold of 6.00, which resulted in a sensitivity and specificity of 90.0% and 71.9%, respectively (Figure 4e, AUC 0.85, accuracy 78.8%). This combined acidity and hypoxia metric was also able to differentiate IDH mutation status when considering the entire patient cohort, with slightly lower sensitivity (75.6%) and specificity (66.0%) (Figure 4f, AUC 0.72, accuracy 70.7%).

3.2. Acidity and Hypoxia in 1p/19q Co-Deleted and Non-Co-Deleted IDH Mutant Gliomas

When comparing between 1p/19q genotypes within the IDH mutant gliomas, MTR_{asym} at 3.0 ppm was significantly lower in 1p/19q co-deleted gliomas (Figure 5a; $1.18 \pm 0.31\%$ vs. $1.72 \pm 0.39\%$, $p = 7.44 \times 10^{-8}$). No significant difference in R_2' was observed between the co-deleted and non-co-deleted gliomas (Figure 5b; $p = 0.792$). Similar to the MTR_{asym} measurement, $MTR_{\text{asym}} \times R_2'$ was significantly lower in 1p/19q co-deleted IDH mutant gliomas (Figure 5c, $MTR_{\text{asym}} \times R_2' p = 0.022$), while the difference in $MTR_{\text{asym}} \times R_2'$ was no longer significant when only treatment-naïve patients were considered ($MTR_{\text{asym}} p = 2.02 \times 10^{-7}$, $R_2' p = 0.426$, $MTR_{\text{asym}} \times R_2' p = 0.115$). rCBV did not demonstrate significant difference between the two 1p/19q genotypes.

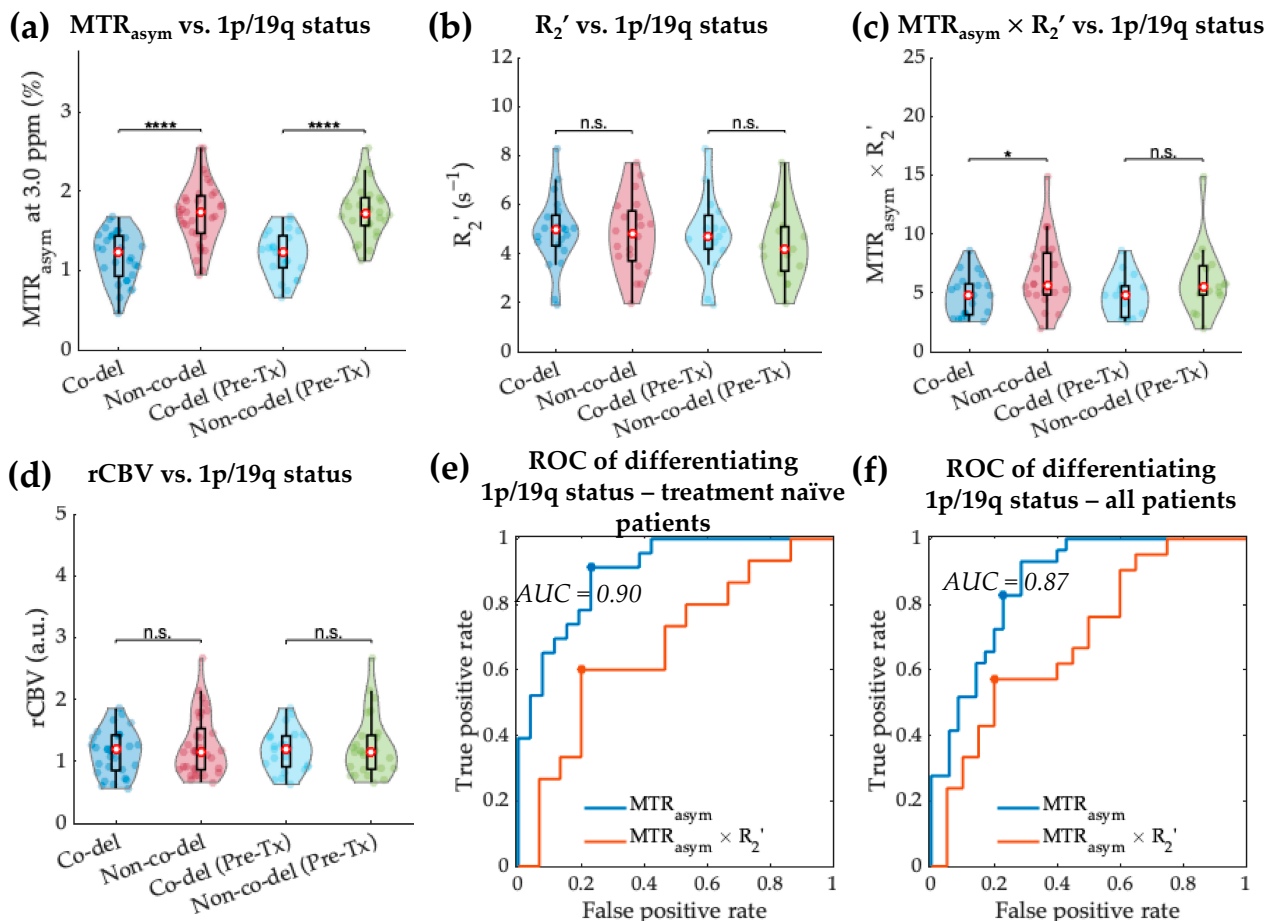

Figure 5. 1p/19q co-deletion status differentiation within IDH mutant gliomas based on MTR_{asym} , R_2' , $MTR_{\text{asym}} \times R_2'$, and rCBV. Violin plot graphs of IDH mutant 1p/19q co-deleted and non-co-deleted gliomas imaging features (a–d) are demonstrated for both the entire patient cohort and treatment-naïve patients. The red dots represent the median value, while the upper and lower edges of the box plots represent the 25th and 75th percentile values, respectively. The receiver operating characteristic curves for treatment-naïve patient cohort are plotted in (e), showing the best differentiation with MTR_{asym} (AUC = 0.90). ROC curves for all patients are plotted in (f). *: p -value < 0.05; ****: p -value < 0.0001; n.s.: non-significant.

The ROC analyses (Figure 5e,f) showed that the prediction of 1p/19q status in treatment-naïve IDH mutant gliomas was best achieved using MTR_{asym} with a threshold of 1.55%. The differentiation using tumor acidity had a sensitivity of 76.9% and a specificity of 91.3% (AUC 0.90, accuracy 83.7%). The performance of classifying 1p/19q status using MTR_{asym} for all patients was similar, with AUC of 0.87 (threshold 1.46%, sensitivity 77.1%, specificity 82.8%, and accuracy 79.7%).

3.3. Acidity and Hypoxia in EGFR-Amplified and Non-Amplified IDH Wild-Type Gliomas

MTR_{asym} at 3.0 ppm and $MTR_{asym} \times R_2'$ were not significantly different between EGFR-amplified and non-amplified tumors (Figure 6a,c; MTR_{asym} $p = 0.069$ for all patients; $MTR_{asym} \times R_2'$ $p = 0.503$ for all patients). Median R_2' was significantly higher in EGFR-amplified than non-amplified gliomas (Figure 6b; $6.36 \pm 1.52 \text{ s}^{-1}$ vs. $5.41 \pm 1.12 \text{ s}^{-1}$, $p = 0.024$). The same trend was preserved in treatment-naïve patients with non-significant difference ($6.25 \pm 1.36 \text{ s}^{-1}$ vs. $5.20 \pm 0.95 \text{ s}^{-1}$, $p = 0.066$), likely due to the small number of subjects in each group (EGFR-amplified $n = 6$, non-amplified $n = 13$). No significant difference was observed in median rCBV between EGFR-non-amplified and amplified gliomas either in the entire patient cohort (Figure 6d; 1.22 ± 0.70 vs. 1.50 ± 0.76 , $p = 0.071$) or in treatment-naïve patients ($p = 0.449$).

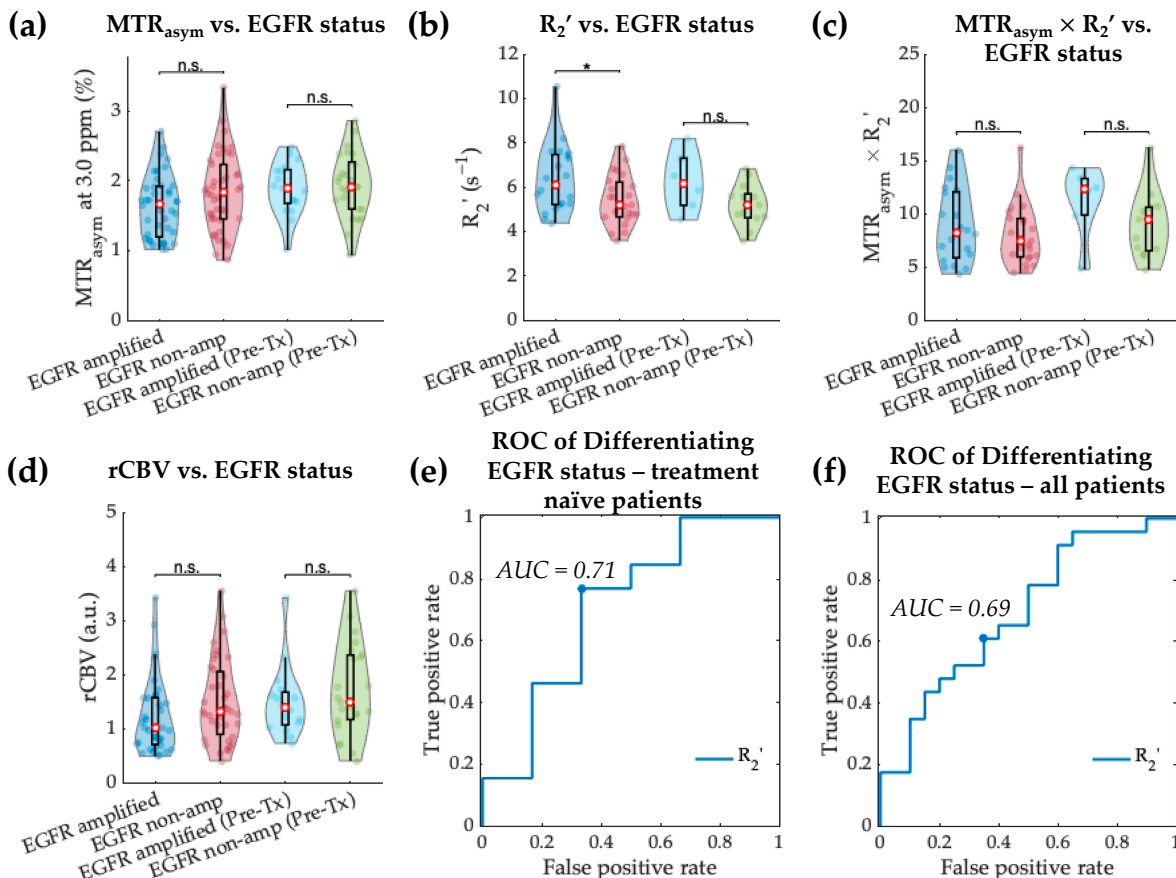

Figure 6. EGFR amplification status differentiation within IDH wild-type gliomas based on MTR_{asym} , R_2' , $MTR_{asym} \times R_2'$, and rCBV. Violin plot graphs of IDH wild-type EGFR-amplified and non-amplified gliomas imaging features (a–d) are demonstrated for both the entire patient cohort and treatment-naïve patients. The red dots represent the median value, while the upper and lower edges of the box plots represent the 25th and 75th percentile values, respectively. The receiver operating characteristic curves for treatment-naïve patient cohort are plotted in (e), showing the best differentiation with R_2' (AUC = 0.71). ROC curves in all patients are plotted in (f). *: p -value < 0.05; n.s.: non-significant.

The ROC analysis showed that R_2' was able to differentiate EGFR amplification status in treatment-naïve IDH wild-type gliomas with a threshold of 5.71 s^{-1} (Figure 6e; AUC 0.71, sensitivity 66.7%, specificity 76.9%, accuracy 73.7%). Similar results were obtained when including all patients, with AUC of 0.69 (Figure 6f; threshold 5.56 s^{-1} , sensitivity 65.0%, specificity 60.8%, accuracy 69.1%).

3.4. Acidity and Hypoxia Imaging Features Correlating with Glioma Patient Survival

Cox regression analysis was used to determine the effect of clinical factors and MRI measurements on residual OS (Table 2). Univariate analyses showed a significant decrease in residual OS associated with elderly patients ($HR = 1.04$, $p = 1.75 \times 10^{-4}$), being on treatment ($HR = 3.75$, $p = 3.84 \times 10^{-7}$), IDH wild-type status ($HR = 0.09$, $p = 4.40 \times 10^{-9}$), higher R_2' ($HR = 1.44$, $p = 2.02 \times 10^{-4}$), higher $MTR_{\text{asym}} \times R_2'$ ($HR = 1.14$, $p = 7.77 \times 10^{-4}$), larger tumor ($HR = 1.01$, $p = 7.78 \times 10^{-5}$), larger acidic tumor volume ($HR = 1.02$, $p = 2.74 \times 10^{-4}$), and higher acidic tumor volume fraction ($HR = 1.02$, $p = 0.041$). When considering age, treatment status, and IDH status as covariates in a multivariable model, R_2' and $MTR_{\text{asym}} \times R_2'$ remained to be significantly associated with patient survival (R_2' : $HR = 1.27$, $p = 0.045$; $MTR_{\text{asym}} \times R_2'$: $HR = 1.17$, $p = 0.002$). Within the treatment-naïve patients, MTR_{asym} at 3.0 ppm also showed significant association with residual OS (Supplementary Materials Table S1; $HR = 3.72$, $p = 0.003$), in addition to R_2' and $MTR_{\text{asym}} \times R_2'$ (R_2' : $HR = 1.66$, $p = 0.011$; $MTR_{\text{asym}} \times R_2'$: $HR = 1.127$, $p = 0.002$).

Table 2. Cox proportional-hazards model analysis of glioma residual overall survival (all patients).

Characteristics	OS (Univariate)			OS (Multivariate)		
	p-Value	HR	HR [95% CI]	p-Value	HR	HR [95% CI]
Age	*** 1.753×10^{-4}	1.035	1.017–1.054		Covariate	
Treatment status	**** 3.837×10^{-7}	3.748	2.250–6.241		Covariate	
IDH	**** 4.400×10^{-9}	0.093	0.042–0.206		Covariate	
MTR_{asym} at 3.0 ppm	0.2280	1.360	0.825–2.242	0.5474		0.683–2.053
R_2'	*** 2.019×10^{-4}	1.440	1.188–1.746	* 0.0445	1.2703	1.006–1.604
$MTR_{\text{asym}} \times R_2'$	*** 7.767×10^{-4}	1.140	1.056–1.231	** 0.0019	1.1655	1.058–1.284
rCBV	0.9646	0.991	0.661–1.486	0.9702	0.9924	0.664–1.483
CET + NET volume	**** 7.784×10^{-5}	1.007	1.003–1.010	0.1526	1.0027	0.999–1.006
Acidic volume	*** 2.742×10^{-4}	1.020	1.009–1.031	0.0931	1.0103	0.998–1.023
Acidic volume fraction	* 0.0410	1.021	1.001–1.041	0.3563	1.0098	0.989–1.031

OS, overall survival; CI, confidence interval; HR, hazard ratio; *: p -value < 0.05; **: p -value < 0.01; ***: p -value < 0.001; ****: p -value < 0.0001.

The clinical factors and MRI measurements performed similarly at predicting residual PFS (Table 3). Univariate analyses showed a significant decrease in residual PFS associated with elderly patients, being on treatment, IDH wild-type status, higher R_2' ($HR = 1.44$, $p = 4.59 \times 10^{-5}$), higher $MTR_{\text{asym}} \times R_2'$ ($HR = 1.18$, $p = 8.29 \times 10^{-6}$), larger tumor ($HR = 1.01$, $p = 1.90 \times 10^{-4}$), greater acidic tumor volume ($HR = 1.02$, $p = 1.56 \times 10^{-4}$), and higher acidic tumor volume fraction ($HR = 1.02$, $p = 0.013$). One difference from the residual OS analysis was that the MTR_{asym} at 3.0 ppm was also predictive of residual PFS ($HR = 1.65$, $p = 0.029$). When considering age, treatment status, and IDH status as covariates in a multivariable model, again R_2' and $MTR_{\text{asym}} \times R_2'$ remained to be significantly associated with residual PFS (R_2' : $HR = 1.30$, $p = 0.010$; $MTR_{\text{asym}} \times R_2'$: $HR = 1.19$, $p = 8.62 \times 10^{-5}$). Within the treatment-naïve patients (Supplementary Materials Table S2), MTR_{asym} at 3.0 ppm showed a significant association with PFS ($HR = 3.10$, $p = 0.002$), although the association was lost after using a multivariable model using age and IDH status as covariates.

Log-rank analyses confirmed that residual OS was significantly associated with patient age and genetic alternations (Figure 7a–d). Analysis of residual survival in patients grouped by high or low MTR_{asym} showed no significant difference when examining all patients (Figure 7e, $p = 0.909$); however, a significant survival benefit was observed in treatment-naïve patients with lower acidity (Figure 7f, $p = 0.002$). In both treatment-naïve patients

and in all patients, lower R_2' provided a significant survival advantage (Figure 7i,j; all patients $p = 0.004$; treatment-naïve patients $p = 0.003$). Similarly, lower $MTR_{asym} \times R_2'$ was associated with longer residual OS in both treatment-naïve patients (Figure 7n, $p = 0.003$) and in the entire patient cohort (Figure 7m, $p = 0.0002$). The same results were observed for residual PFS (Figure 7g,h,k,l,o,p).

Table 3. Cox proportional-hazards model analysis of glioma residual progression-free survival (all patients).

Characteristics	PFS (Univariate)			PFS (Multivariate)		
	<i>p</i> -Value	HR	HR [95% CI]	<i>p</i> -Value	HR	HR [95% CI]
Age	** 0.0014	1.025	1.010–1.041		Covariate	
Treatment status	**** 5.032×10^{-7}	3.142	2.010–4.910		Covariate	
IDH	**** 4.788×10^{-11}	0.138	0.077–0.249		Covariate	
MTR_{asym} at 3.0 ppm	* 0.0287	1.653	1.054–2.594	0.1661	1.4278	0.862–2.364
R_2'	**** 4.587×10^{-5}	1.436	1.207–1.709	* 0.0102	1.2972	1.064–1.582
$MTR_{asym} \times R_2'$	**** 8.290×10^{-6}	1.177	1.096–1.265	**** 8.617×10^{-5}	1.1919	1.092–1.301
rCBV	0.2076	1.244	0.886–1.747	0.4957	1.1293	0.796–1.602
CET + NET volume	*** 1.903×10^{-4}	1.006	1.003–1.009	0.5049	1.0011	0.998–1.004
Acidic volume	*** 1.563×10^{-4}	1.019	1.009–1.030	0.1072	1.0094	0.998–1.021
Acidic volume fraction	* 0.0125	1.022	1.005–1.040	0.2023	1.0120	0.994–1.031

PFS, progression-free survival; CI, confidence interval; HR, hazard ratio; *: p -value < 0.05; **: p -value < 0.01; ***: p -value < 0.001; ****: p -value < 0.0001.

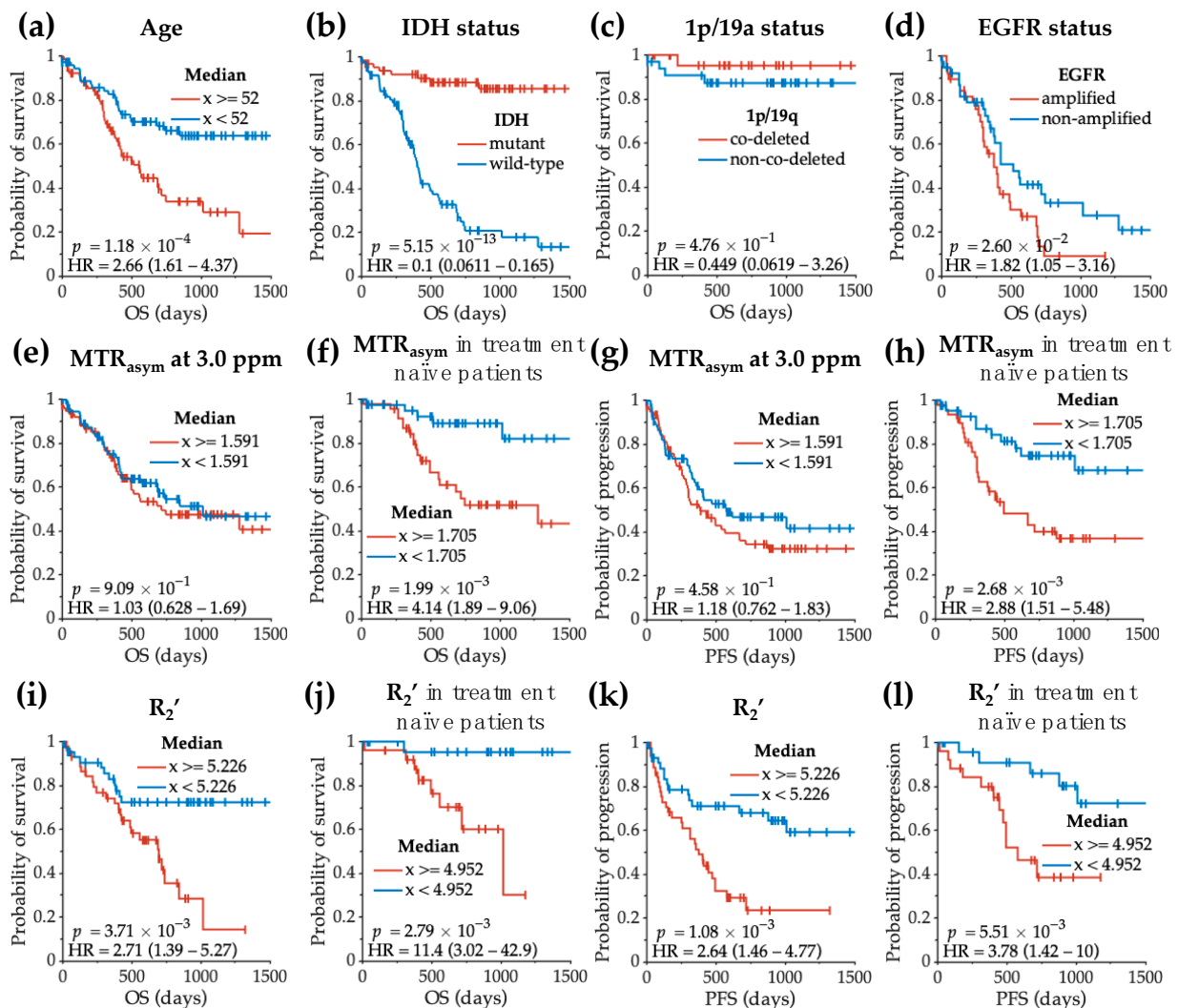

Figure 7. Cont.

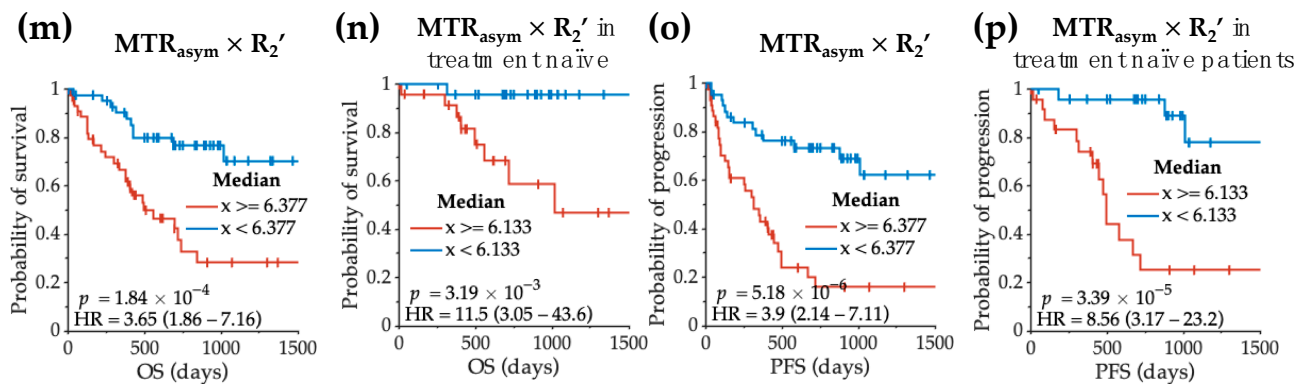

Figure 7. Log-rank analyses of residual overall survival (OS) and residual progression-free survival (PFS) with clinical variables (a–d) and MRI features (e–p). The log-rank tests were performed with the entire patient cohort if not otherwise specified. The OS refers to the residual OS from the patient scan date to the date of death. The PFS refers to the residual PFS from patient scan date to the date of disease recurrence.

Tumor volume and acidic tumor volume both stratified patients into significantly different risk groups. Patients with smaller tumors had longer residual overall survival (Figure 8a,c; all patients $p = 0.002$; treatment-naïve patients $p = 0.045$). This result was also observed for patients with smaller acidic tumor volume (Figure 8b,d; all patients $p = 1.28 \times 10^{-5}$; treatment-naïve patients $p = 0.006$), with even higher levels of significance. For residual PFS, tumor volume also stratifies patient risk in the overall patient cohort (Figure 8e, $p = 0.003$) but not in treatment-naïve patients (Figure 8g, $p = 0.112$). On the other hand, patients with lower acidic tumor volume had significantly longer residual PFS in both the entire patient cohort (Figure 8f, $p = 5.63 \times 10^{-6}$) and the treatment-naïve patient cohort (Figure 8h, $p = 0.002$).

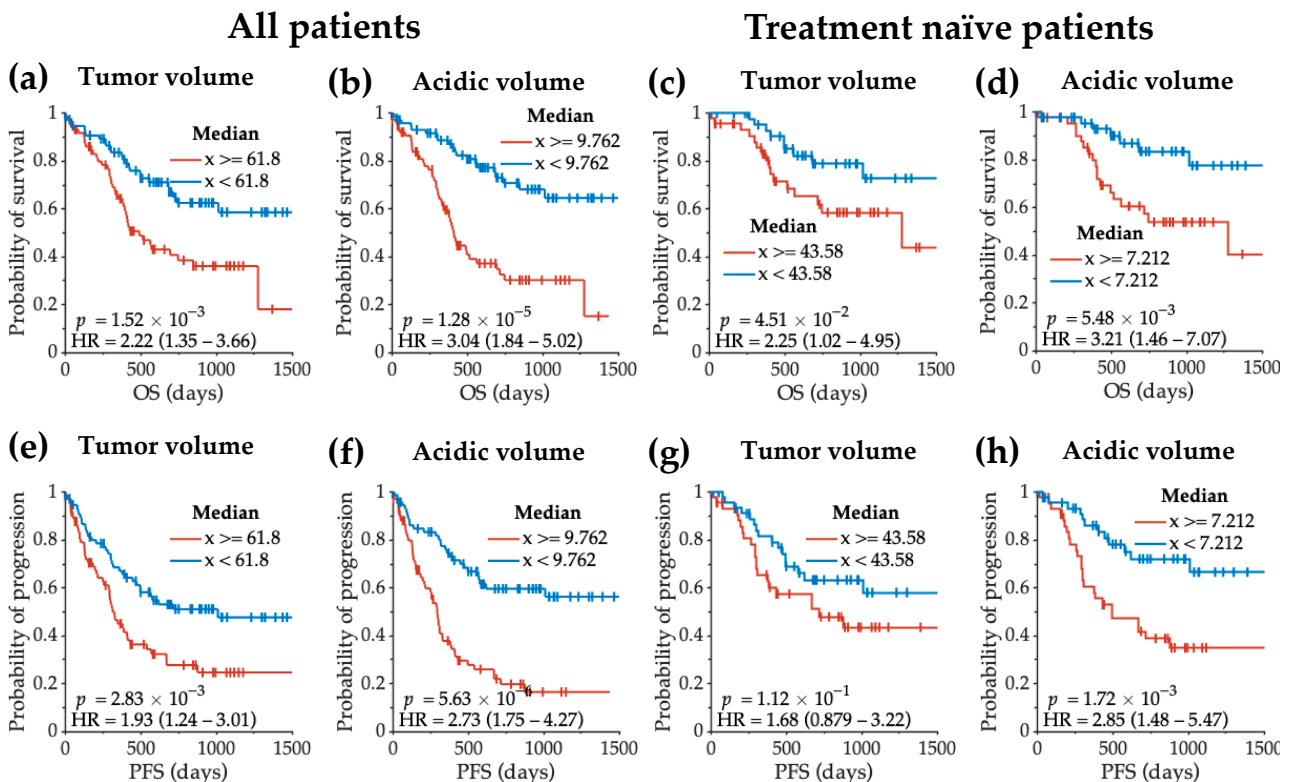

Figure 8. Log-rank analyses of residual overall survival (OS) and residual progression-free survival (PFS) with tumor volume and acidic volume. The log-rank comparisons of OS between low and high

tumor volume are plotted in (a,c), in the entire patient cohort and in treatment-naïve patients only, respectively. Similarly, the log-rank comparisons of OS between low and high acidic tumor volume are plotted in (b,d). (e–h) demonstrate the log-rank comparisons of PFS. The OS refers to the residual OS from patient scan date to the date of death. The PFS refers to the residual PFS from patient scan date to the date of disease recurrence.

4. Discussion

Taking advantage of the pH sensitivity provided by CEST contrast and sensitivity to deoxyhemoglobin of relaxation rate R_2' , we are able to simultaneously obtain tumor microenvironment information using the amine CEST-SAGE-EPI technique. The current study validated that the degree of tumor acidity and hypoxia were associated with glioma genotypes, confirming the results from previous studies with smaller sample sizes [9,21,22]. More specifically, IDH mutant gliomas exhibit both lower acidity and lower hypoxia compared with IDH wild-type gliomas. Within the IDH mutant gliomas, 1p/19q co-deletion is associated with lower tumor acidity. Within the IDH wild-type gliomas, EGFR amplification is related to a higher level of hypoxia. In addition, the acidity and hypoxia imaging biomarkers were predictive of patient survival independent of clinical status, indicating that these biomarkers could provide additional value to prognostication.

Molecular biomarkers, together with the histopathological features, provide well-established clinical values of glioma diagnosis and prognostication [23–25]. However, these specimen-based approaches require invasive procedures, which largely reduce the clinical practicality of longitudinal monitoring of disease progression. Additionally, sampling bias may affect the accuracy of the assessment and fail to evaluate the intra-tumoral heterogeneity [26,27]. It is thus of great benefit to develop imaging techniques as non-invasive biomarkers for both preoperative disease evaluation and long-term monitoring.

With the combined pH- and oxygen-sensitive imaging biomarker, we were able to differentiate IDH mutation status with high sensitivity (90%) and moderate specificity (72%). Several other non-invasive MR-based approaches have also been shown to differentiate IDH mutation status, including magnetic resonance spectroscopy-based detection of 2-hydroxyglutarate [11], diffusion imaging [12], perfusion imaging [12,13], amide proton transfer-weighted imaging (APT) [17], as well as machine learning and radiomic approaches [28,29]. Our results also demonstrate that amine CEST provides an imaging biomarker for identifying 1p/19q co-deletion, with moderate sensitivity (77%) and high specificity (91%). Previous studies showed that 1p/19q co-deleted gliomas were also characterized with the absence of T_2 -FLAIR mismatch [30], higher rCBV [14], and increased uptake of ^{18}F -fluorodeoxyglucose [31]. Deep learning and radiomic methods were also able to differentiate 1p/19q genotypes [29,32]. Lastly, the hypoxia imaging marker R_2' performed moderately in differentiating EGFR amplification status, with modest sensitivity (66.7%) and specificity (76.9%). Several studies have predicted EGFR amplification using other imaging characteristics, including a higher maximum rCBV [15]. We did not find a significant difference in median tumor rCBV between the two genotypes, which is consistent with another previous study [16]. The discrepancy of rCBV findings is likely due to the heterogeneous composition of gliomas in which EGFR-amplified and non-amplified tumor cells co-exist. Studies have also reported a lower mean apparent diffusion coefficient using diffusion MRI [16,33], increased ratio of T_2 -bright volume to enclosed T_1 -enhancing volume, and decreased T_2 border sharpness associated with EGFR amplification [34]. Compared with other imaging techniques, our proposed method has the unique capability of targeting two key components of tumor microenvironment and differentiating IDH mutation, 1p/19q co-deletion, and EGFR amplification simultaneously. Future studies comparing these techniques with the current approach are necessary to understand the correlation between the various physiological parameters.

In addition to the diagnostic value, the pH- and oxygen-sensitive imaging technique provides new insight into the mechanisms of glioma microenvironment characteristics associated with different genomic alternations (Figure 9). Our observation of lower tissue acidity in IDH mutant gliomas supports previous reports of decreased levels of hypoxia-

inducible factor 1 alpha (HIF1 α) and HIF1 α -responsive genes, including essential genes involved in glycolytic process [35,36]. The investigation within IDH mutant glioma patients further suggested that 1p/19q co-deleted gliomas have lower acidity compared with intact gliomas. Unlike in IDH mutation, the mechanism underlying low extracellular acidity associated with 1p/19q co-deletion is largely unknown. The silencing of sodium-hydrogen exchanger NHE-1 subsequent to IDH-associated DNA hypermethylation and 1p allelic loss [37] could potentially impair the ability of tumor cells to remove intracellular protons, resulting in reduced extracellular acidity. The lower level of acidification in IDH mutant gliomas and 1p/19q co-deleted gliomas revealed by this study is consistent with the less aggressive clinical course and higher sensitivity to therapies in these patients. Although few studies have examined R_2' in gliomas, it is conceivable that lower R_2' in IDH mutant gliomas could be due to lower proliferation rates and less angiogenesis compared with IDH wild-type gliomas. Within IDH wild-type gliomas, the higher hypoxia associated with EGFR amplification may be explained by two mechanisms: the translational up-regulation of EGFR induced by hypoxic microenvironment [38] and the enhanced oncogenic pathways downstream to increased EGFR activation [39].

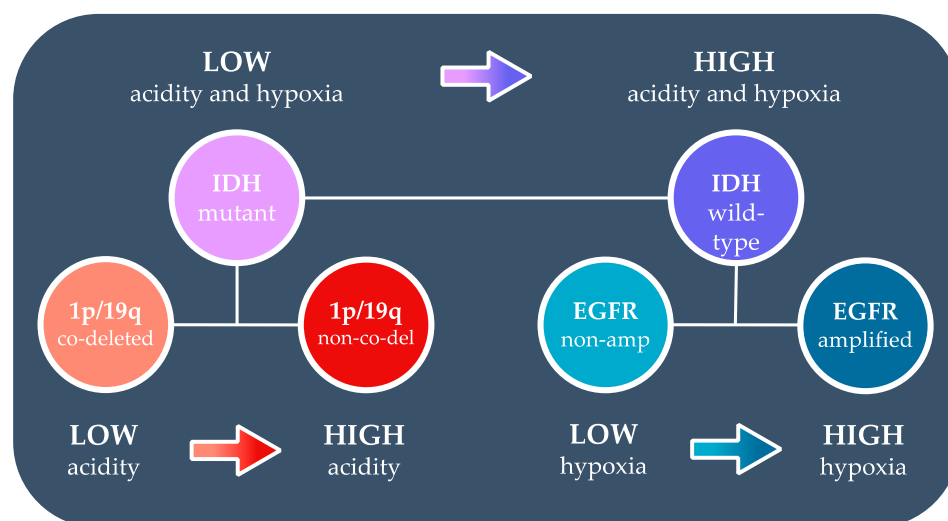

Figure 9. Summary of hypothesized tumor microenvironment differences in glioma genotypes.

Another key finding of the current study is that patients with more acidic and hypoxic tumors were likely to have shorter survival. This is in accordance with the literature showing tumor acidity and hypoxia are related to a more aggressive phenotype. Limited studies have been performed to evaluate the prognostic value of non-invasive biomarkers of tumor microenvironment in human subjects. Spence et al. showed that greater hypoxic volume and higher maximum level of hypoxia measured using ^{18}F -fluoromisonidazole PET were associated with shorter OS and PFS [40]. Compared with PET, MRI techniques have the advantage of higher spatial resolution and no dependency on tracer distribution in the brain. Recently, Paech et al. demonstrated that relaxation-compensated APT MRI at 7T was associated with survival in high-grade glioma patients [41]. The current study demonstrated the ability to use 3T MRI biomarkers targeting tumor microenvironment to predict patient outcome.

Additionally, the log-rank analysis showed that the acidic tumor volume exhibited better delineation of patients with short and long residual OS/PFS compared with tumor volume from anatomic imaging, indicating that acidic tumor volume might serve as a better measure of tumor burden. The current criteria of glioma radiographic response rely heavily on the standard anatomic T_1 -weighted and T_2 -weighted images. However, tumor volume evaluated using T_2 /FLAIR images is often unable to differentiate between infiltrative tumor and vasogenic edema. Response assessment that solely relies on anatomic MRI scans may be confounded by treatment-related pseudo-progression and pseudo-response.

Advanced MRI biomarkers, including radiomics [42,43] and other imaging biomarkers reflecting the pathophysiological features of glioma, may help to offer a potential solution. Although the current study showed promising risk stratification ability of acidic tumor volume, further validation and evaluation in treatment response assessment are needed to prove its clinical value.

One limitation of this study is the heterogeneous population, with both newly diagnosed, treatment-naïve patients, and patients treated with radiation therapy, chemotherapy, anti-angiogenic drugs, immunotherapy, or other investigative treatment methods. The retrospective nature of the current study is another limitation. Although the current mixed patient cohort could ensure a more generalizable conclusion, future prospective studies with a more clearly defined population, such as recurrent GBM patients treated with standard chemoradiation therapy, may provide greater clinical value.

5. Conclusions

The current study suggests simultaneous pH- and oxygen-sensitive amine CEST-SAGE-EPI is a clinically feasible and potentially valuable imaging technique for distinguishing glioma subtypes, revealing unique characteristics associated with IDH mutation, 1p/19q co-deletion, and EGFR amplification. The proposed imaging biomarkers were also predictive of patient residual OS and PFS. Patients with more acidic and hypoxic tumors had significantly shorter survival. These non-invasive imaging biomarkers could provide additional diagnostic and prognostic value to clinical practice.

Supplementary Materials: The following supporting information can be downloaded at: <https://www.mdpi.com/article/10.3390/cancers14102520/s1>, Supplementary Methods; Figure S1: Tissue type differentiation based on MRI features; Table S1: Cox proportional-hazards model analysis of glioma patient residual overall survival using clinical variables and MRI features (treatment-naïve patients); Table S2: Cox proportional-hazards model analysis of glioma patient residual progression-free survival using clinical variables and MRI features (treatment-naïve patients) [7,18,19,44–47].

Author Contributions: Conceptualization, J.Y. and B.M.E.; data curation, J.Y., A.H., T.C.O., C.W., C.R. and M.J.; formal analysis, A.H.; funding acquisition, J.Y., W.B.P., N.S., A.L., P.L.N., L.M.L., T.F.C. and B.M.E.; methodology, J.Y.; project administration, C.R. and B.M.E.; resources, W.B.P., N.S., A.L., P.L.N., L.M.L., T.F.C. and B.M.E.; supervision, B.M.E.; writing—original draft, J.Y. and A.H.; writing—review and editing, T.C.O., C.W., W.B.P., N.S., A.L., M.J., P.L.N., L.M.L., T.F.C. and B.M.E. All authors have read and agreed to the published version of the manuscript.

Funding: This research was funded by the American Cancer Society (ACS) Research Scholar Grant (RSG-15-003-01-CCE) (BME); University of California Research Coordinating Committee (BME); UCLA Jonsson Comprehensive Cancer Center Seed Grant (BME); UCLA SPORE in Brain Cancer (NIH/NCI 1P50CA211015-01A1) (BME, LML, PLN, AL, WBP, TFC); and NIH/NCI 1R21CA223757-01 (BME).

Institutional Review Board Statement: The study was conducted in accordance with the Declaration of Helsinki, and approved by the Institutional Review Board of University of California, Los Angeles (IRB#10-000655, first approved September 2010).

Informed Consent Statement: Informed consent was obtained from all subjects involved in the study.

Data Availability Statement: The data presented in this study are available on request from the corresponding author. The imaging data in this study are not openly available due to HIPAA compliance.

Acknowledgments: We would like to thank Sergio Godinez, Glen Nyborg, Francine Cobla, Earline Clausell, and the other schedulers and MR technologists; Saima Chaabane, Halah Mansour, Raksha Nagaraj, and the other members of the Office of Research Affairs; as well as the patients and patients' families.

Conflicts of Interest: B.M.E. is a Paid Consultant and Advisor for Siemens, Medicenna, MedQIA, Imaging Endpoints, Agios Pharmaceuticals, Neosoma, Janssen, Kazia, VBL, Chimerix/Oncocutics, Boston Biomedical Inc., ImmunoGenesis, and Ellipses Pharma. B.M.E. has received grant funding from Siemens, Agios, and Janssen. T.F.C. is cofounder, major stock holder, consultant, and board member of Katmai Pharmaceuticals; member of the board for the 501c3 Global Coalition for Adaptive

Research; holds stock option of Notable Labs; holds stock in Chimerix and receives milestone payments and possible future royalties; member of the scientific advisory board for Break Through Cancer; member of the scientific advisory board for Cure Brain Cancer Foundation; has provided paid consulting services to GCAR, Gan & Lee, BrainStorm, Katmai, Sapience, Inovio, Vigeo Therapeutics, DNATrix, Tyme, SDP, Novartis, Roche, Kintara, Bayer, Merck, Boehringer Ingelheim, VBL, Amgen, Kiyatec, Odonate Therapeutics QED, Medefield, Pascal Biosciences, Bayer, Tocagen, Karyopharm, GW Pharma, Abbvie, VBI, Deciphera, VBL, Agios, Genocera, Celgene, Puma, Lilly, BMS, Cortice, Wellcome Trust, Novocure, Novogen, Boston Biomedical, Sunovion, Human Longevity, Insys, ProNai, Pfizer, Notable labs, Medqia Trizel, and Medscape; and has contracts with UCLA for the Brain Tumor Program with Oncovir, Merck, Oncoceutics, Novartis, Amgen, Abbvie, DNATrix, Beigene, BMS, AstraZeneca, Kazia, Agios, Boston Biomedical, Deciphera, Tocagen, Orbus, AstraZenica, and Karyopharm. The funders had no role in the design of the study; in the collection, analyses, or interpretation of data; in the writing of the manuscript, or in the decision to publish the results. The other authors have no competing interest.

References

- Venneti, S.; Thompson, C.B. Metabolic Reprogramming in Brain Tumors. *Annu. Rev. Pathol.* **2017**, *12*, 515–545. [[CrossRef](#)] [[PubMed](#)]
- Kaur, B.; Khwaja, F.W.; Severson, E.A.; Matheny, S.L.; Brat, D.J.; Van Meir, E.G. Hypoxia and the Hypoxia-Inducible-Factor Pathway in Glioma Growth and Angiogenesis. *Neuro Oncol.* **2005**, *7*, 134–153. [[CrossRef](#)] [[PubMed](#)]
- Honasoge, A.; Sontheimer, H. Involvement of Tumor Acidification in Brain Cancer Pathophysiology. *Front. Physiol.* **2013**, *4*, 316. [[CrossRef](#)] [[PubMed](#)]
- Corbet, C.; Feron, O. Tumour Acidosis: From the Passenger to the Driver's Seat. *Nat. Rev. Cancer* **2017**, *17*, 577–593. [[CrossRef](#)]
- Colwell, N.; Larion, M.; Giles, A.J.; Seldomridge, A.N.; Sizzdahkhani, S.; Gilbert, M.R.; Park, D.M. Hypoxia in the Glioblastoma Microenvironment: Shaping the Phenotype of Cancer Stem-like Cells. *Neuro Oncol.* **2017**, *19*, 887–896. [[CrossRef](#)]
- Monteiro, A.R.; Hill, R.; Pilkington, G.J.; Madureira, P.A. The Role of Hypoxia in Glioblastoma Invasion. *Cells* **2017**, *6*, 45. [[CrossRef](#)]
- Harris, R.J.; Yao, J.; Chakhoyan, A.; Raymond, C.; Leu, K.; Liau, L.M.; Nghiemphu, P.L.; Lai, A.; Salamon, N.; Pope, W.B.; et al. Simultaneous PH-Sensitive and Oxygen-Sensitive MRI of Human Gliomas at 3 T Using Multi-Echo Amine Proton Chemical Exchange Saturation Transfer Spin-and-Gradient Echo Echo-Planar Imaging (CEST-SAGE-EPI). *Magn. Reson. Med.* **2018**, *80*, 1962–1978. [[CrossRef](#)]
- Tóth, V.; Förschler, A.; Hirsch, N.M.; den Hollander, J.; Kooijman, H.; Gempt, J.; Ringel, F.; Schlegel, J.; Zimmer, C.; Preibisch, C. MR-Based Hypoxia Measures in Human Glioma. *J. Neurooncol.* **2013**, *115*, 197–207. [[CrossRef](#)]
- Yao, J.; Chakhoyan, A.; Nathanson, D.A.; Yong, W.H.; Salamon, N.; Raymond, C.; Mareninov, S.; Lai, A.; Nghiemphu, P.L.; Prins, R.M.; et al. Metabolic Characterization of Human IDH Mutant and Wild Type Gliomas Using Simultaneous PH- and Oxygen-Sensitive Molecular MRI. *Neuro Oncol.* **2019**, *21*, 1184–1196. [[CrossRef](#)]
- Yao, J.; Tan, C.H.P.; Schlossman, J.; Chakhoyan, A.; Raymond, C.; Pope, W.B.; Salamon, N.; Lai, A.; Ji, M.; Nghiemphu, P.L. PH-Weighted Amine Chemical Exchange Saturation Transfer Echoplanar Imaging (CEST-EPI) as a Potential Early Biomarker for Bevacizumab Failure in Recurrent Glioblastoma. *J. Neuro-Oncol.* **2019**, *142*, 587–595. [[CrossRef](#)]
- Leather, T.; Jenkinson, M.D.; Das, K.; Poptani, H. Magnetic Resonance Spectroscopy for Detection of 2-Hydroxyglutarate as a Biomarker for IDH Mutation in Gliomas. *Metabolites* **2017**, *7*, 29. [[CrossRef](#)] [[PubMed](#)]
- Lee, S.; Choi, S.H.; Ryoo, I.; Yoon, T.J.; Kim, T.M.; Lee, S.-H.; Park, C.-K.; Kim, J.-H.; Sohn, C.-H.; Park, S.-H.; et al. Evaluation of the Microenvironmental Heterogeneity in High-Grade Gliomas with IDH1/2 Gene Mutation Using Histogram Analysis of Diffusion-Weighted Imaging and Dynamic-Susceptibility Contrast Perfusion Imaging. *J. Neurooncol.* **2015**, *121*, 141–150. [[CrossRef](#)] [[PubMed](#)]
- Kickingereder, P.; Sahn, F.; Radbruch, A.; Wick, W.; Heiland, S.; von Deimling, A.; Bendszus, M.; Wiestler, B. IDH Mutation Status Is Associated with a Distinct Hypoxia/Angiogenesis Transcriptome Signature Which Is Non-Invasively Predictable with RCBV Imaging in Human Glioma. *Sci. Rep.* **2015**, *5*, 16238. [[CrossRef](#)] [[PubMed](#)]
- Kapoor, G.S.; Gocke, T.A.; Chawla, S.; Whitmore, R.G.; Nabavizadeh, A.; Krejza, J.; Lopinto, J.; Plaum, J.; Maloney-Wilensky, E.; Poptani, H.; et al. Magnetic Resonance Perfusion-Weighted Imaging Defines Angiogenic Subtypes of Oligodendroglioma According to 1p19q and EGFR Status. *J. Neurooncol.* **2009**, *92*, 373–386. [[CrossRef](#)] [[PubMed](#)]
- Gupta, A.; Young, R.J.; Shah, A.D.; Schweitzer, A.D.; Graber, J.J.; Shi, W.; Zhang, Z.; Huse, J.; Omuro, A.M.P. Pretreatment Dynamic Susceptibility Contrast MRI Perfusion in Glioblastoma: Prediction of EGFR Gene Amplification. *Clin. Neuroradiol.* **2015**, *25*, 143–150. [[CrossRef](#)]
- Park, Y.W.; Ahn, S.S.; Park, C.J.; Han, K.; Kim, E.H.; Kang, S.-G.; Chang, J.H.; Kim, S.H.; Lee, S.-K. Diffusion and Perfusion MRI May Predict EGFR Amplification and the TERT Promoter Mutation Status of IDH-Wildtype Lower-Grade Gliomas. *Eur. Radiol.* **2020**, *30*, 6475–6484. [[CrossRef](#)]

17. Jiang, S.; Zou, T.; Eberhart, C.G.; Villalobos, M.A.V.; Heo, H.-Y.; Zhang, Y.; Wang, Y.; Wang, X.; Yu, H.; Du, Y.; et al. Predicting IDH Mutation Status in Grade II Gliomas Using Amide Proton Transfer-Weighted (APT_w) MRI. *Magn. Reson. Med.* **2017**, *78*, 1100–1109. [[CrossRef](#)]
18. Ellingson, B.M.; Bendszus, M.; Boxerman, J.; Barboriak, D.; Erickson, B.J.; Smits, M.; Nelson, S.J.; Gerstner, E.; Alexander, B.; Goldmacher, G.; et al. Consensus Recommendations for a Standardized Brain Tumor Imaging Protocol in Clinical Trials. *Neuro Oncol.* **2015**, *17*, 1188–1198. [[CrossRef](#)]
19. Harris, R.J.; Cloughesy, T.F.; Liau, L.M.; Nghiemphu, P.L.; Lai, A.; Pope, W.B.; Ellingson, B.M. Simulation, Phantom Validation, and Clinical Evaluation of Fast PH-Weighted Molecular Imaging Using Amine Chemical Exchange Saturation Transfer Echo Planar Imaging (CEST-EPI) in Glioma at 3 T. *NMR Biomed.* **2016**, *29*, 1563–1576. [[CrossRef](#)]
20. Ellingson, B.M.; Kim, H.J.; Woodworth, D.C.; Pope, W.B.; Cloughesy, J.N.; Harris, R.J.; Lai, A.; Nghiemphu, P.L.; Cloughesy, T.F. Recurrent Glioblastoma Treated with Bevacizumab: Contrast-Enhanced T₁-Weighted Subtraction Maps Improve Tumor Delineation and Aid Prediction of Survival in a Multicenter Clinical Trial. *Radiology* **2014**, *271*, 200–210. [[CrossRef](#)]
21. Oughourlian, T.C.; Yao, J.; Hagiwara, A.; Nathanson, D.A.; Raymond, C.; Pope, W.B.; Salamon, N.; Lai, A.; Ji, M.; Nghiemphu, P.L.; et al. Relative Oxygen Extraction Fraction (ROEF) MR Imaging Reveals Higher Hypoxia in Human Epidermal Growth Factor Receptor (EGFR) Amplified Compared with Non-Amplified Gliomas. *Neuroradiology* **2021**, *63*, 857–868. [[CrossRef](#)] [[PubMed](#)]
22. Yao, J.; Hagiwara, A.; Raymond, C.; Shabani, S.; Pope, W.B.; Salamon, N.; Lai, A.; Ji, M.; Nghiemphu, P.L.; Liau, L.M.; et al. Human IDH Mutant 1p/19q Co-Deleted Gliomas Have Low Tumor Acidity as Evidenced by Molecular MRI and PET: A Retrospective Study. *Sci. Rep.* **2020**, *10*, 11922. [[CrossRef](#)] [[PubMed](#)]
23. Perry, A.; Wesseling, P. Histologic Classification of Gliomas. *Handb. Clin. Neurol.* **2016**, *134*, 71–95. [[CrossRef](#)] [[PubMed](#)]
24. Louis, D.N.; Perry, A.; Wesseling, P.; Brat, D.J.; Cree, I.A.; Figarella-Branger, D.; Hawkins, C.; Ng, H.K.; Pfister, S.M.; Reifenberger, G.; et al. The 2021 WHO Classification of Tumors of the Central Nervous System: A Summary. *Neuro Oncol.* **2021**, *23*, 1231–1251. [[CrossRef](#)] [[PubMed](#)]
25. Ludwig, K.; Kornblum, H.I. Molecular Markers in Glioma. *J. Neurooncol.* **2017**, *134*, 505–512. [[CrossRef](#)] [[PubMed](#)]
26. Jackson, R.J.; Fuller, G.N.; Abi-Said, D.; Lang, F.F.; Gokaslan, Z.L.; Shi, W.M.; Wildrick, D.M.; Sawaya, R. Limitations of Stereotactic Biopsy in the Initial Management of Gliomas. *Neuro Oncol.* **2001**, *3*, 193–200. [[CrossRef](#)] [[PubMed](#)]
27. Gutt-Will, M.; Murek, M.; Schwarz, C.; Hewer, E.; Vulcu, S.; Beck, J.; Raabe, A.; Schucht, P. Frequent Diagnostic Under-Grading in Isocitrate Dehydrogenase Wild-Type Gliomas Due to Small Pathological Tissue Samples. *Neurosurgery* **2019**, *85*, 689–694. [[CrossRef](#)]
28. Choi, Y.S.; Bae, S.; Chang, J.H.; Kang, S.-G.; Kim, S.H.; Kim, J.; Rim, T.H.; Choi, S.H.; Jain, R.; Lee, S.-K. Fully Automated Hybrid Approach to Predict the IDH Mutation Status of Gliomas via Deep Learning and Radiomics. *Neuro Oncol.* **2021**, *23*, 304–313. [[CrossRef](#)]
29. Bhandari, A.P.; Liong, R.; Koppen, J.; Murthy, S.V.; Lasocki, A. Noninvasive Determination of IDH and 1p19q Status of Lower-Grade Gliomas Using MRI Radiomics: A Systematic Review. *Am. J. Neuroradiol.* **2021**, *42*, 94–101. [[CrossRef](#)]
30. Patel, S.H.; Poisson, L.M.; Brat, D.J.; Zhou, Y.; Cooper, L.; Snuderl, M.; Thomas, C.; Franceschi, A.M.; Griffith, B.; Flanders, A.E.; et al. T2-FLAIR Mismatch, an Imaging Biomarker for IDH and 1p/19q Status in Lower-Grade Gliomas: A TCGA/TCIA Project. *Clin. Cancer Res.* **2017**, *23*, 6078–6085. [[CrossRef](#)]
31. Stockhammer, F.; Thomale, U.-W.; Plotkin, M.; Hartmann, C.; Von Deimling, A. Association between Fluorine-18-Labeled Fluorodeoxyglucose Uptake and 1p and 19q Loss of Heterozygosity in World Health Organization Grade II Gliomas. *J. Neurosurg.* **2007**, *106*, 633–637. [[CrossRef](#)] [[PubMed](#)]
32. Lu, C.-F.; Hsu, F.-T.; Hsieh, K.L.-C.; Kao, Y.-C.J.; Cheng, S.-J.; Hsu, J.B.-K.; Tsai, P.-H.; Chen, R.-J.; Huang, C.-C.; Yen, Y.; et al. Machine Learning-Based Radiomics for Molecular Subtyping of Gliomas. *Clin. Cancer Res.* **2018**, *24*, 4429–4436. [[CrossRef](#)] [[PubMed](#)]
33. Young, R.J.; Gupta, A.; Shah, A.D.; Graber, J.J.; Schweitzer, A.D.; Prager, A.; Shi, W.; Zhang, Z.; Huse, J.; Omuro, A.M.P. Potential Role of Preoperative Conventional MRI Including Diffusion Measurements in Assessing Epidermal Growth Factor Receptor Gene Amplification Status in Patients with Glioblastoma. *AJNR Am. J. Neuroradiol.* **2013**, *34*, 2271–2277. [[CrossRef](#)]
34. Aghi, M.; Gaviani, P.; Henson, J.W.; Batchelor, T.T.; Louis, D.N.; Barker, F.G. Magnetic Resonance Imaging Characteristics Predict Epidermal Growth Factor Receptor Amplification Status in Glioblastoma. *Clin. Cancer Res.* **2005**, *11*, 8600–8605. [[CrossRef](#)] [[PubMed](#)]
35. Chesnelong, C.; Chaumeil, M.M.; Blough, M.D.; Al-Najjar, M.; Stechishin, O.D.; Chan, J.A.; Pieper, R.O.; Ronen, S.M.; Weiss, S.; Luchman, H.A.; et al. Lactate Dehydrogenase A Silencing in IDH Mutant Gliomas. *Neuro Oncol.* **2014**, *16*, 686–695. [[CrossRef](#)] [[PubMed](#)]
36. Khurshed, M.; Molenaar, R.J.; Lenting, K.; Leenders, W.P.; van Noorden, C.J.F. In Silico Gene Expression Analysis Reveals Glycolysis and Acetate Anaplerosis in IDH1 Wild-Type Glioma and Lactate and Glutamate Anaplerosis in IDH1-Mutated Glioma. *Oncotarget* **2017**, *8*, 49165–49177. [[CrossRef](#)]
37. Blough, M.D.; Al-Najjar, M.; Chesnelong, C.; Binding, C.E.; Rogers, A.D.; Luchman, H.A.; Kelly, J.J.; Fliegel, L.; Morozova, O.; Yip, S.; et al. DNA Hypermethylation and 1p Loss Silence NHE-1 in Oligodendroglioma. *Ann. Neurol.* **2012**, *71*, 845–849. [[CrossRef](#)]

38. Franovic, A.; Gunaratnam, L.; Smith, K.; Robert, I.; Patten, D.; Lee, S. Translational Up-Regulation of the EGFR by Tumor Hypoxia Provides a Nonmutational Explanation for Its Overexpression in Human Cancer. *Proc. Natl. Acad. Sci. USA* **2007**, *104*, 13092–13097. [[CrossRef](#)]
39. Nicholas, M.K.; Lukas, R.V.; Jafri, N.F.; Faoro, L.; Salgia, R. Epidermal Growth Factor Receptor—Mediated Signal Transduction in the Development and Therapy of Gliomas. *Clin. Cancer Res.* **2006**, *12*, 7261–7270. [[CrossRef](#)]
40. Spence, A.M.; Muzi, M.; Swanson, K.R.; O’Sullivan, F.; Rockhill, J.K.; Rajendran, J.G.; Adamsen, T.C.H.; Link, J.M.; Swanson, P.E.; Yagle, K.J.; et al. Regional Hypoxia in Glioblastoma Multiforme Quantified with [18F] Fluoromisonidazole Positron Emission Tomography before Radiotherapy: Correlation with Time to Progression and Survival. *Clin. Cancer Res.* **2008**, *14*, 2623–2630. [[CrossRef](#)]
41. Paech, D.; Dreher, C.; Regnery, S.; Meissner, J.-E.; Goerke, S.; Windschuh, J.; Oberhollenzer, J.; Schultheiss, M.; Deike-Hofmann, K.; Bickelhaupt, S.; et al. Relaxation-Compensated Amide Proton Transfer (APT) MRI Signal Intensity Is Associated with Survival and Progression in High-Grade Glioma Patients. *Eur. Radiol.* **2019**, *29*, 4957–4967. [[CrossRef](#)] [[PubMed](#)]
42. Mărginean, L.; Ștefan, P.A.; Lebovici, A.; Opincariu, I.; Csutak, C.; Lupean, R.A.; Coroian, P.A.; Suciu, B.A. CT in the Differentiation of Gliomas from Brain Metastases: The Radiomics Analysis of the Peritumoral Zone. *Brain Sci.* **2022**, *12*, 109. [[CrossRef](#)] [[PubMed](#)]
43. Csutak, C.; Ștefan, P.-A.; Lenghel, L.M.; Moroșanu, C.O.; Lupean, R.-A.; Șimonca, L.; Mișu, C.M.; Lebovici, A. Differentiating High-Grade Gliomas from Brain Metastases at Magnetic Resonance: The Role of Texture Analysis of the Peritumoral Zone. *Brain Sci.* **2020**, *10*, 638. [[CrossRef](#)] [[PubMed](#)]
44. Lai, A.; Kharbanda, S.; Pope, W.B.; Tran, A.; Solis, O.E.; Peale, F.; Forrest, W.F.; Pujara, K.; Lai, J.A.A.; Kharbanda, S.; et al. Evidence for sequenced molecular evolution of IDH1 mutant glioblastoma from a distinct cell of origin. *J. Clin. Oncol.* **2011**, *29*, 4482–4490. [[CrossRef](#)]
45. Yao, J.; Ruan, D.; Raymond, C.; Liau, L.M.; Salamon, N.; Pope, W.B.; Nghiemphu, P.L.; Lai, A.; Cloughesy, T.F.; Ellingson, B.M. Improving B0 Correction for pH-Weighted Amine Proton Chemical Exchange Saturation Transfer (CEST) Imaging by Use of k-Means Clustering and Lorentzian Estimation. *Tomography* **2018**, *4*, 123–137. [[CrossRef](#)]
46. Schmiedeskamp, H.; Straka, M.; Newbould, R.D.; Zaharchuk, G.; Andre, J.B.; Olivot, J.M.; Moseley, M.E.; Albers, G.W.; Bammer, R. Combined spin- and gradient-echo perfusion-weighted imaging. *Magn. Reson. Med.* **2012**, *68*, 30–40. [[CrossRef](#)]
47. Leu, K.; Boxerman, J.L.; Lai, A.; Nghiemphu, P.L.; Pope, W.B.; Cloughesy, T.F.; Ellingson, B.M. Bidirectional Contrast agent leakage correction of dynamic susceptibility contrast (DSC)-MRI improves cerebral blood volume estimation and survival prediction in recurrent glioblastoma treated with bevacizumab. *J. Magn. Reson. Imaging* **2016**, *44*, 1229–1237. [[CrossRef](#)]