

UCLA

UCLA Previously Published Works

Title

Phosphorylated neurofilament heavy chain is a marker of neurodegeneration in Leber hereditary optic neuropathy (LHON).

Permalink

<https://escholarship.org/uc/item/24k5v56v>

Journal

Molecular vision, 14(281)

ISSN

1090-0535

Authors

Guy, John
Shaw, Gerry
Ross-Cisneros, Fred N
et al.

Publication Date

2008

Peer reviewed

Phosphorylated neurofilament heavy chain is a marker of neurodegeneration in Leber hereditary optic neuropathy (LHON)

John Guy,^{1,2} Gerry Shaw,³ Fred N. Ross-Cisneros,⁴ Peter Quiros,⁴ Solange R. Salomao,⁶ Adriana Berezovsky,⁶ Valerio Carelli,⁷ William J. Feuer,¹ Alfredo A. Sadun^{4,5}

¹Bascom Palmer Eye Institute, McKnight Vision Research Center, Miami, FL; ²Department of Ophthalmology University of Miami Miller School of Medicine, Miami, FL; ³Department of Neuroscience, McKnight Brain Institute, University of Florida College of Medicine, Gainesville, FL; ⁴Department of Ophthalmology, Doheny Eye Institute and Keck-USC School of Medicine, Los Angeles, CA; ⁵Department of Neurosurgery, Doheny Eye Institute and Keck-USC School of Medicine, Los Angeles, CA; ⁶Department of Ophthalmology, Federal University of Sao Paulo, UNIFESP, Sao Paulo, Brazil; ⁷Dipartimento di Scienze Neurologiche, Università di Bologna, Bologna, Italy

Purpose: To determine the profile of neurodegeneration in Leber hereditary optic neuropathy (LHON).

Methods: We quantitated serum levels of phosphorylated neurofilament heavy chain (pNF-H) in a Brazilian pedigree of 16 affected patients and 59 carriers with LHON, both molecularly characterized as harboring the G to A mutation at nucleotide 11,778 of the mitochondrial genome. The association of subject characteristics to pNF-H levels was studied with multiple regression; pNF-H data were square-root transformed to effect normality of distribution of residuals. Relationships between the square-root of pNF-H and age and sex were investigated within groups with Pearson correlation and the two-sample *t*-test. Linear regression was used to assess the difference between groups and to determine if the relationship of age was different between affected individuals and carriers. Results of plotting pNF-H levels by age suggested a nonlinear, quadratic association so age squared was used in the statistical analysis. ANCOVA was used to assess the influence of age and group on pNF-H levels.

Results: In the carrier group, there was a significant correlation of square-root pNF-H (mean=0.24 ng/ml²) with age ($r=0.30$, $p=0.022$) and a stronger correlation with quadratic age ($r=0.37$, $p=0.003$). With a higher mean pNF-H (0.33 ng/ml²) for the affected group, correlations were of similar magnitude, although they were not statistically significant: age ($r=0.22$, $p=0.42$), quadratic age ($r=0.22$, $p=0.45$). There was no correlation between age and pNF-H levels (mean=0.34 ng/ml²) in the off-pedigree group: age ($r=0.03$, $p=0.87$), quadratic age ($r=0.04$, $p=0.84$). There was no difference between sexes and pNF-H levels in any of the groups (affected, $p=0.65$; carriers, $p=0.19$; off-pedigree, $p=0.93$).

Conclusions: Elevated pNF-H released into the serum of some affected LHON patients may suggest that axonal degeneration occurs at some point after loss of visual function. Increases in pNF-H levels of carriers with increasing age, not seen in off-pedigree controls, may suggest subtle subclinical optic nerve degeneration.

Leber Hereditary Optic Neuropathy (LHON) usually presents as a bilateral loss of central vision that typically progresses over weeks to months without pain, until bilateral central scotomas, dyschromatopsia, and severe visual loss remain [1–3]. The mean age of onset is in the mid-20s, although the range is extremely broad. Initially, the optic disc may be swollen and the peripapillary retinal nerve fiber layer edematous, then the optic disc atrophies. A common feature during the acute phase of LHON is peripapillary microangiopathy, which was first described by Leber in 1871 [4]. Histopathology of end-stage autopsied nerves showed axonal loss [5] that likely limits spontaneous recovery of vision. The pattern visual evoked potential is affected in the early stages of LHON and becomes extinguished at the atrophic stage, indicating the loss of function of most retinal

ganglion cells [6,7]. Nevertheless, electroretinograms remain normal, suggesting the maintenance of photoreceptor cells, bipolar cells, and the retinal pigment epithelium [8]. Though LHON is typically monosymptomatic and does not limit life-span, in early onset cases (2–4 years) other organ systems are involved, and are characterized by muscle weakness, general dystonic rigidity, impaired speech and intelligence and short stature [9–11].

LHON is the most common mitochondrial disease [12]. Almost 20 years ago, it became the first disorder for which a point mutation in mitochondrial DNA (mtDNA) was linked to a maternally inherited human disease [13]. Initial molecular characterization of LHON revealed a G to A transition at nucleotide 11,778 in mtDNA in the gene specifying the NADH dehydrogenase subunit 4 (*ND4*) of complex I, resulting in an arginine to histidine substitution at amino acid 340 [13]. Since then, approximately 45 other pathogenic point mutations in human polypeptide-coding mtDNA genes have been linked to LHON [14]. Still, only three primary mtDNA

Correspondence to: Dr. John Guy, Bascom Palmer Eye Institute, McKnight Building, Room #404, 1638 N.W. 10th Avenue, Miami, FL, 33136; Phone: (305) 326-6036; FAX: (305) 326-6036; email: jguy@med.miami.edu

mutations (G3460A, G11778A, and T14484C) account for 95% of LHON cases, with the G11778A mutation being the most common, accounting for 50% of LHON cases [15,16]. Patients with the G11778A mutation in mtDNA have the poorest visual prognosis.

Currently, there is no effective therapy for LHON [17] or for any other disease caused by mutated mtDNA [18]. Experimental approaches, such as recoding mitochondrial genes in the nuclear genetic code and directing them for import into mitochondria with a targeting sequence, have shown promise in rescuing cultured LHON cells [18–21]. One of the myriad potential problems in applying such promising experimental treatments to patients with LHON is that it is unclear when the degeneration of ganglion cells of the retina and axons of the optic nerve actually begins and when it becomes irreversible. Optical coherence tomography studies have detected thinning of the inferior temporal nerve fiber layer of the retina in asymptomatic carriers with the LHON mutation [22,23]. This finding suggests that loss of axons may occur before the visual loss. If so, then intervention may be needed before optic disc edema sets in, which is seen in LHON patients at the time of visual loss. A mouse model of LHON has shown that axonal and retinal ganglion cell (RGC) loss is not apparent when the optic nerve head is swollen, but that this axonal and RGC loss is advanced 6 months later [24]. Since heavily phosphorylated axonal form of the neurofilament heavy chain (pNF-H) has been shown to be a prospective marker of neurodegeneration [25], we evaluated serum pNF-H levels in a large Brazilian pedigree [26,27] to determine the profile of axonal and RGC loss in LHON patients and asymptomatic carriers of mutated G11778A mtDNA.

METHODS

Clinical evaluation and molecular characterization: The families (all from one pedigree) were all recruited from a rural valley between the cities of Colatina and Santa Teresa, Brazil. All signed consents and the study was approved of by both the IRBs of Fed. Univ. of Sao Paulo, Brazil and USC, LA, CA. There was a separate consent for blood drawing that was then sent separately and later from Brazil to Los Angeles under the auspices of Brazilian authorities. Descendants through seven generations of an Italian female ancestor born in 1861 were examined by a team of international and Brazilian neuroophthalmologists and research scientists. Clinical examinations included a visual acuity test measured with the EDTRS retro-illuminated “tumbling E” chart and ophthalmoscopy of the optic nerve head and retina. Abnormalities of the optic disc included optic atrophy, microangiopathy or swelling of the optic nerve head. The diagnosis of LHON was made clinically following complaints of visual loss in 16 patients, and the presence of G11778A mtDNA confirmed molecularly from DNA extracted from white blood cells obtained from peripheral blood. Also

examined were 59 carriers with the responsible mtDNA mutation, who did not complain of loss of vision. Controls consisted of the spouses of maternally related individuals having neither the mtDNA mutation nor any significant visual problems and male descendants of affected or carrier men.

pNF-H assay: Serum of G11778A LHON carriers and patients with LHON from a peripheral blood draw in 2005 were coded to mask patient identity. Prior to analysis samples were thawed out and then centrifuged at 13,000x g in an Eppendorf centrifuge to pellet out particulate material. The pNF-H assay was performed essentially as described by Shaw and coworkers [28]. Recently, the laboratories of Drs. Shaw and Petzold have independently described pNF-H capture ELISAs with excellent correlation between the two methods [29]. In brief, the assay was conducted using wells of microtiter plates coated overnight with 100 µl of affinity purified chicken pNF-H capture antibody (EnCor Biotechnology Inc., Gainesville, FL), diluted about 1:40 in 10 ml 0.05 M carbonate buffer, pH 9.5 to give a final concentration of 1 µg chicken IgG per ml. The antibody and carbonate mix was decanted and the plates blocked with 150 µl of 5% nonfat milk in Tris Buffered Saline (TBS) for 1 h. Each plate was washed with 2% nonfat milk in TBS (10 mM Tris, 150 mM NaCl, pH=7.5) and 0.1% Tween-20 (pH 7.5). For storage at 4 °C in a sealed damp box, plates were filled with 50 µl TBS and 0.1% Tween-20 with 1 mM of sodium azide added as preservative. After washing, a total of 50 µl standard or 10 µl serum sample plus 40 µl 2% nonfat milk in TBS and 0.1% Tween-20 were added in duplicate to the plate. The plates were incubated on a shaker at room temperature (RT) for 1 h. After washing, 100 µl affinity purified rabbit anti-pNF-H antibody, at a final concentration of 1 µg/ml in 2% nonfat milk in TBS plus 0.1% Tween-20, was added to each well and the plate incubated for 1 h at RT. The microtiter plate was washed and 100 µl alkaline phosphatase-labeled goat anti-rabbit antibody (Sigma, St. Louis, MO), diluted 1:1000 in TBS, was added and incubated for 1 h at RT. After a final wash, 100 µl pNP phosphatase substrate in 0.1 M glycine, 1 mM Mg²⁺, 1 mM Zn²⁺ at pH 10.4 was added per well. The plate was incubated with shaking at RT. The assay showed low background, and although usable data were obtained within 15 min, the reactions were allowed to proceed for 2 h or more. The absorbance was read at a wavelength of 405 nm on a Tecan SpectraFluor ELISA plate reader (Tecan Group Limited, Durham NC), generally 1 h after addition of chromogen. The reaction was stopped by adding 50 µl 2M NaOH per well.

Data analysis: Data analysis was performed using SPSS statistical software (Chicago, IL). The association of subject characteristics to pNF-H levels was studied with multiple regression. The pNF-H data were square-root transformed to effect normality of distribution of residuals. Relationships between the square-root of pNF-H and age and sex were investigated within groups with Pearson correlation and the

TABLE 1. CLINICAL PROFILE OF LHON PATIENTS

Sex	Age (examination)	Age (onset)	VA OD	VA OS	Disc OD	Disc OS
M	38	*	CF	CF	pale	pale
M	48	48	CF	CF	pale	pale
M	43	21	CF	CF	pale	pale
M	18	14	CF	CF	pale	pale
M	24	18	CF	CF	pale	pale
M	27	*				
F	68	35	CF	CF	pale	pale
F	62	31	HM	HM	pale	pale
M	50	25	CF	CF	pale	pale
M	41	32	CF	CF	pale	pale
M	46	35	CF	CF	pale	pale
M	17	16	CF	CF	pale	pale
M	35	13	CF	CF	pale	pale
M	52	30	HM	HM	pale	pale
M	59	40	CF	CF	pale	pale
M	48	41	CF	CF	pale	pale

The asterisk indicates missing data. This table describes the summary of sex, age at the time of examination, age of onset of visual loss, visual acuity, and optic disc appearance at the time of examination of LHON patients.

two-sample *t*-test. Linear regression was used to assess the difference between groups and to determine whether the relationship of age was different between affected individuals and carriers. Including both the carrier and affected individuals in the same analysis raised the question of what age was appropriate. We used the age at time of testing for the carriers and the age of onset for the affected individuals. Results of plotting pNF-H levels by age suggested a nonlinear, quadratic association, so age squared was used in the statistical analysis. ANCOVA was used to assess the influence of age and group on pNF-H levels.

RESULTS

Clinical profile: The clinical profile of LHON patients is shown in Table 1. Their average age was 42 years with a range from 17 to 68 years. The interval between onset of visual loss and examination ranged from 1 to 33 years, with an average of 18 years. There was a 7:1 male predominance with 14 men and two women. The women were the two oldest LHON patients studied. Visual acuity was poor, ranging from counting fingers to hand movements. Ophthalmoscopy revealed optic atrophy in all patients.

The clinical profile of carriers with mutated mtDNA is shown in [Appendix 1](#). Their average age was 36 years, with a range from 8 to 65 years. There was a 2:1 female predominance with 40 women and 19 men. While visual acuity ranged from 20/20 to counting fingers, most carriers had good vision with a mean visual acuity of 0.109 for the right eyes and 0.107 for the left eyes (ETDRS logMAR charts). We found 23 patients had abnormal ophthalmoscopy with either swelling of the nerve fiber layer, hyperemia, microangiopathy, or pallor of the optic nerve head. There were

17 men and 22 women in the off-pedigree control group. Their average age was 39 years. They had no ocular diseases.

pNF-H titers: Figure 1 shows plots of square-root pNF-H (Figure 1A) and pNF-H (Figure 1B) in affected individuals and carriers by decade of age. In the carrier group there was a significant correlation of square-root pNF-H with age ($r=0.30$, $p=0.022$) and a stronger correlation with quadratic age ($r=0.37$, $p=0.003$). Correlations were of similar magnitude but not statistically significant in the smaller affected group: age ($r=0.22$, $p=0.42$), quadratic age ($r=0.22$, $p=0.45$). There was no correlation between age and pNF-H levels in the off-pedigree group: age ($r=0.03$, $p=0.87$), quadratic age ($r=0.04$, $p=0.84$). There was no difference between sexes in pNF-H levels in any of the groups (affected, $p=0.65$; carriers, $p=0.19$; off-pedigree, $p=0.93$).

Quadratic age was significantly correlated with square-root of pNF-H ($p=0.012$), and the affected group was elevated above the carrier group ($p=0.044$). The association of quadratic age in carriers and affected groups was not significantly different ($p=0.80$, test of group by age interaction). This relationship is displayed in Figure 1. Off-pedigree individuals displayed no evidence of this relationship, and they had pNF-H measurements that were comparable to those of affected individuals.

DISCUSSION

We have shown here that phosphorylated neurofilament heavy chain appears to be a marker of neurodegeneration in affected LHON patients relative to asymptomatic carriers with mutated mtDNA. Neurofilaments are major components of the axonal cytoskeleton that consist of 3 major subunits: a light (NF-L), medium (NF-M), and heavy (NF-H) chain. They are released into the bloodstream with axonal disruption, and

the heavily phosphorylated axonal form of NF-H, pNF-H, has a collection of unusual properties that render it resistant to proteases and relatively easy to detect with ELISA and other antibody-based assays. That the heavy chain breakdown product was detectable decades after visual loss may suggest that the optic nerve neurodegeneration of LHON may be a lifelong process. This is supported by histopathologic and ultrastructural studies of autopsied LHON patients that show axons of the optic nerve in various stages of degeneration, in addition to the virtually complete axonal loss of the papillomacular bundle [5,30]. Unfortunately, here we were unable to obtain blood samples from patients when they initially lost vision. Still the single sample obtained from a patient within the first year of visual loss revealed undetectable levels of pNF-H. This may suggest that irreversible anatomic axonal injury may not present at the time of acute visual loss in some LHON patients.

Parallels of our patients with the LHON animal model reveal the optic disc edema characteristic of acute visual loss is not immediately associated with any significant loss of axons or their neuronal cell bodies [24]. These experimental findings together with the lack of pNF-H elevation in the single LHON patient examined during the first year of visual loss suggest that axonal loss in patients with acute LHON and disc edema has not yet occurred to any significant degree. Moreover, increased blood levels of pNF-H in some LHON patients suggest not all axons are lost but a number are still undergoing degeneration even many years after visual loss. These findings may suggest the potential of a longer window of opportunity for therapeutic intervention than is currently believed. Still, it must be pointed out that a purported neuroprotectant, brimonidine, was not demonstrated to be effective in preventing loss of vision even when administered topically before significant visual loss during the period of disc edema [17].

The increasing pNF-H blood levels with age of LHON carriers and reactive oxygen species found in the optic nerve of the LHON mouse [24] suggest that accumulating oxidative injury contributes to the neurodegeneration associated with mutated mtDNA. These findings point to two potential avenues of intervention in the disease process. First, antioxidant gene therapy may be useful to rescue patients with LHON from the axonal and neuronal injury responsible for persistent loss of vision [31]. Though it had no counterpart in human disease, rescue of an animal model of complex I deficiency induced by the *NDUFA1* ribozyme with a gene that neutralizes reactive oxygen species (mitochondrial superoxide dismutase) proved that in that model system, suppression of reactive oxygen species inhibited death of retinal ganglion cells, a phenomenon that we showed in the LHON animal model is also involved in the pathogenesis of neurodegeneration caused by the mutant human *ND4* complex I subunit gene [24]. Second, complementation of the defective

ND4 subunit gene with the normal *ND4* gene holds promise as an alternate way to treat LHON. We and others have used allotopic complementation with wild-type human *ND4* to rescue cultured LHON cells [19,21]. That allotopic expression can rescue complex I deficiency in vivo was proven in a murine model of Parkinson disease. Rather than complementing the defective 8 kDa complex I subunit [32] with a human gene, the investigators used the AAV vector to deliver the single-subunit NADH dehydrogenase (NDI1) of yeast (*Saccharomyces cerevisiae*) [33]. Despite the marked mismatch in the amino acid sequence and size of the yeast relative to the murine complex I, a 50% rescue of complex I activity was seen in their mice. They have also used the yeast NDI1 to rescue complex I deficiency in a mutant *ND4* cell line

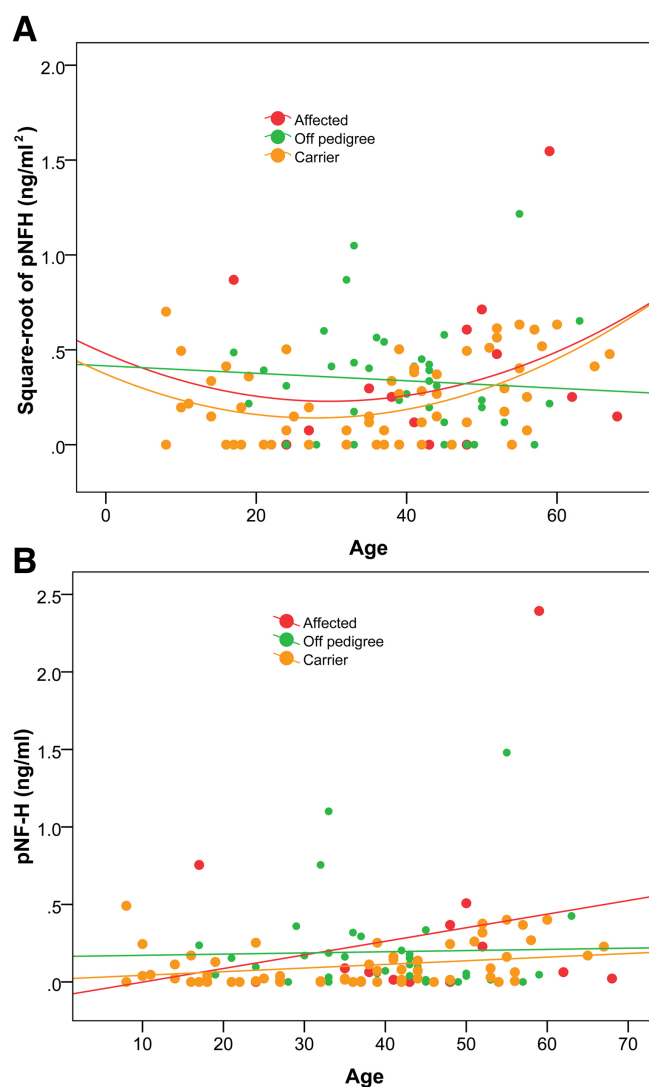

Figure 1. pNF-H levels versus age. Plots of the square root of pNF-H (ng/ml²; A) and pNF-H (ng/ml; B) show that pNF-H levels increase with advancing age of carriers and affected patients but not in the off-pedigree control group.

[34]. While other experimental approaches such as importing genes from other species, changing the ratio of heteroplasmy with specific restriction endonucleases, selecting for respiratory function or regeneration (in muscle), none of these techniques are directly applicable to the treatment of LHON caused by 100% mutated mtDNA [20,35]. Whether allotopic complementation or antioxidant gene therapy is effective in treating or preventing LHON remains to be determined.

In LHON it is unclear when the degeneration of ganglion cells of the retina and axons of the optic nerve actually begins and when it becomes irreversible. In other diseases, optical coherence tomography has revealed loss of axons in optic neuritis and multiple sclerosis (MS) patients, but could not detect neurodegeneration until after axons were gone, 3–6 months after acute visual loss [36]. In contrast, serum titers of pNF-H have been shown to be a prospective marker of neurodegeneration in optic neuritis and multiple sclerosis patients [37–39]. In those patients, elevated pNF-H titers carried a poor visual prognosis as was also the case with our LHON patients, who had been followed clinically for 5 years and had exhibited no evidence for visual recovery. Whether asymptomatic carriers with elevated pNF-H titers will progress to full blown LHON is unclear. In MS, cerebrospinal fluid pNF-H levels increased in those with primary or secondary progressive disease, but in those with relapsing remitting disease pNF-H titers were elevated acutely and decreased later [40]. These findings suggest that the patterns of neurodegeneration differ, even in a single disease such as MS. This may also be the case for LHON. Currently, the prognosis for asymptomatic family members with mutated mtDNA is unclear, despite many studies that have looked for additional genetic markers and environmental factors [27,41–43]. It will be intriguing to follow asymptomatic carriers using the pNF-H assay to determine whether the increases with advancing age will progress to frank disease or whether the progression of neurodegeneration in carriers progresses too slowly to advance beyond the threshold of clinical visual loss in their lifetime.

ACKNOWLEDGMENTS

We thank Mabel Wilson for her expertise in editing of the manuscript. This work was supported by EY018600–01 and 1R01EY017141–01A2 (J.G.). EY014801 (core center grant) IFOND and an unrestricted grant from Research to Prevent Blindness. Dr. Shaw holds equity in EnCor Biotechnology Inc., a company commercializing antibodies and assays used in this publication, and may benefit from sales and equity growth.

REFERENCES

- Howell N. Leber hereditary optic neuropathy: mitochondrial mutations and degeneration of the optic nerve. *Vision Res* 1997; 37:3495-507. [PMID: 9425526]
- Stone EM, Newman NJ, Miller NR, Johns DR, Lott MT, Wallace DC. Visual recovery in patients with Leber's hereditary optic neuropathy and the 11778 mutation. *J Clin Neuroophthalmol* 1992; 12:10-4. [PMID: 1532593]
- Brown MD, Trounce IA, Jun AS, Allen JC, Wallace DC. Functional analysis of lymphoblast and cybrid mitochondria containing the 3460, 11778, or 14484 Leber's hereditary optic neuropathy mitochondrial DNA mutation. *J Biol Chem* 2000; 275:39831-6. [PMID: 10976107]
- Leber T. Über hereditäre und congenital-angelegte Sehnervenleiden. *Graefes Archiv für klinische und experimentelle Ophthalmologie* 1871; 7:249-71.
- Sadun AA, Win PH, Ross-Cisneros FN, Walker SO, Carelli V. Leber's hereditary optic neuropathy differentially affects smaller axons in the optic nerve. *Trans Am Ophthalmol Soc* 2000; 98:223-32. [PMID: 11190025]
- Thieme H, Wissinger B, Jandek C, Christ-Adler M, Kraus H, Kellner U, Foerster MH. A pedigree of Leber's hereditary optic neuropathy with visual loss in childhood, primarily in girls. *Graefes Arch Clin Exp Ophthalmol* 1999; 237:714-9. [PMID: 10447644]
- Carroll WM, Mastaglia FL. Leber's optic neuropathy: a clinical and visual evoked potential study of affected and asymptomatic members of a six generation family. *Brain* 1979; 102:559-80. [PMID: 497804]
- Riordan-Eva P, Sanders MD, Govan GG, Sweeney MG, Da Costa J, Harding AE. The clinical features of Leber's hereditary optic neuropathy defined by the presence of a pathogenic mitochondrial DNA mutation. *Brain* 1995; 118:319-37. [PMID: 7735876]
- Bruyn GW, Bots GT, Went LN, Klinkhamer PJ. Hereditary spastic dystonia with Leber's hereditary optic neuropathy: neuropathological findings. *J Neurol Sci* 1992; 113:55-61. [PMID: 1469456]
- Shoffner JM, Brown MD, Stugard C, Jun AS, Pollock S, Haas RH, Kaufman A, Koontz D, Kim Y, Graham JR. Leber's hereditary optic neuropathy plus dystonia is caused by a mitochondrial DNA point mutation. *Ann Neurol* 1995; 38:163-9. [PMID: 7654063]
- Meire FM, Van Coster R, Cochaux P, Obermaier-Kusser B, Candaele C, Martin JJ. Neurological disorders in members of families with Leber's hereditary optic neuropathy (LHON) caused by different mitochondrial mutations. *Ophthalmic Genet* 1995; 16:119-26. [PMID: 8556281]
- Chinnery PF, Johnson MA, Wardell TM, Singh-Kler R, Hayes C, Brown DT, Taylor RW, Bindoff LA, Turnbull DM. The epidemiology of pathogenic mitochondrial DNA mutations. *Ann Neurol* 2000; 48:188-93. [PMID: 10939569]
- Wallace DC, Singh G, Lott MT, Hodge JA, Schurr TG, Lezza AM, Elsas LJ 2nd, Nikoskelainen EK. Mitochondrial DNA mutation associated with Leber's hereditary optic neuropathy. *Science* 1988; 242:1427-30. [PMID: 3201231]
- Mayorov V, Biousse V, Newman NJ, Brown MD. The role of the ND5 gene in LHON: characterization of a new, heteroplasmic LHON mutation. *Ann Neurol* 2005; 58:807-11. [PMID: 16240359]
- Esposito LA, Melov S, Panov A, Cottrell BA, Wallace DC. Mitochondrial disease in mouse results in increased oxidative stress. *Proc Natl Acad Sci USA* 1999; 96:4820-5. [PMID: 10223077]
- Carelli V, Ghelli A, Bucchi L, Montagna P, De Negri A, Leuzzi V, Carducci C, Lenaz G, Lugaresi E, Degli Esposti M.

- Biochemical features of mtDNA 14484 (ND6/M64V) point mutation associated with Leber's hereditary optic neuropathy. *Ann Neurol* 1999; 45:320-8. [PMID: 10072046]
17. Newman NJ, Biousse V, David R, Bhatti MT, Hamilton SR, Farris BK, Lesser RL, Newman SA, Turbin RE, Chen K, Keaney RP. Prophylaxis for second eye involvement in leber hereditary optic neuropathy: an open-labeled, nonrandomized multicenter trial of topical brimonidine purite. *Am J Ophthalmol* 2005; 140:407-15. [PMID: 16083844]
18. DiMauro S, Mancuso M. Mitochondrial diseases: therapeutic approaches. *Biosci Rep* 2007; 27:125-37. [PMID: 17486439]
19. Guy J, Qi X, Pallotti F, Schon EA, Manfredi G, Carelli V, Martinuzzi A, Hauswirth WW, Lewin AS. Rescue of a mitochondrial deficiency causing Leber hereditary optic neuropathy. *Ann Neurol* 2002; 52:534-42. [PMID: 12402249]
20. Bayona-Bafaluy MP, Blits B, Battersby BJ, Shoubridge EA, Moraes CT. Rapid directional shift of mitochondrial DNA heteroplasmy in animal tissues by a mitochondrially targeted restriction endonuclease. *Proc Natl Acad Sci USA* 2005; 102:14392-7. [PMID: 16179392]
21. Bonnet C, Kaltimbacher V, Ellouze S, Augustin S, Bénit P, Forster V, Rustin P, Sahel JA, Corral-Debrinski M. Allotopic mRNA localization to the mitochondrial surface rescues respiratory chain defects in fibroblasts harboring mitochondrial DNA mutations affecting complex I or v subunits. *Rejuvenation Res* 2007; 10:127-44. [PMID: 17518546]
22. Savini G, Bellusci C, Carbonelli M, Zanini M, Carelli V, Sadun AA, Barboni P. Detection and quantification of retinal nerve fiber layer thickness in optic disc edema using stratus OCT. *Arch Ophthalmol* 2006; 124:1111-7. [PMID: 16908813]
23. Barboni P, Savini G, Valentino ML, Montagna P, Cortelli P, De Negri AM, Sadun F, Bianchi S, Longanesi L, Zanini M, de Vivo A, Carelli V. Retinal nerve fiber layer evaluation by optical coherence tomography in Leber's hereditary optic neuropathy. *Ophthalmology* 2005; 112:120-6. [PMID: 15629831]
24. Qi X, Sun L, Lewin AS, Hauswirth WW, Guy J. The mutant human ND4 subunit of complex I induces optic neuropathy in the mouse. *Invest Ophthalmol Vis Sci* 2007; 48:1-10. [PMID: 17197509]
25. Petzold A. Neurofilament phosphoforms: surrogate markers for axonal injury, degeneration and loss. *J Neurol Sci* 2005; 233:183-98. [PMID: 15896809]
26. Sadun AA, Carelli V, Salomao SR, Berezovsky A, Quiros P, Sadun F, DeNegri AM, Andrade R, Schein S, Belfort R. A very large Brazilian pedigree with 11778 Leber's hereditary optic neuropathy. *Trans Am Ophthalmol Soc* 2002; 100:169-78. [PMID: 12545691]
27. Sadun AA, Carelli V, Salomao SR, Berezovsky A, Quiros PA, Sadun F, DeNegri AM, Andrade R, Moraes M, Passos A, Kjaer P, Pereira J, Valentino ML, Schein S, Belfort R. Extensive investigation of a large Brazilian pedigree of 11778/haplogroup J Leber hereditary optic neuropathy. *Am J Ophthalmol* 2003; 136:231-8. [PMID: 12888043]
28. Shaw G, Yang C, Ellis R, Anderson K, Parker Mickle J, Scheff S, Pike B, Anderson DK, Howland DR. Hyperphosphorylated neurofilament NF-H is a serum biomarker of axonal injury. *Biochem Biophys Res Commun* 2005; 336:1268-77. [PMID: 16176808]
29. Petzold A, Shaw G. Comparison of two ELISA methods for measuring levels of the phosphorylated neurofilament heavy chain. *J Immunol Methods* 2007; 319:34-40. [PMID: 17140597]
30. Carelli V, Sadun AA. Optic neuropathy in Lhon and Leigh syndrome. *Ophthalmology* 2001; 108:1172-3. [PMID: 11425664]
31. Qi X, Lewin AS, Sun L, Hauswirth WW, Guy J. SOD2 gene transfer protects against optic neuropathy induced by deficiency of complex I. *Ann Neurol* 2004; 56:182-91. [PMID: 15293270]
32. Keeney PM, Xie J, Capaldi RA, Bennett JP Jr. Parkinson's disease brain mitochondrial complex I has oxidatively damaged subunits and is functionally impaired and misassembled. *J Neurosci* 2006; 26:5256-64. [PMID: 16687518]
33. Seo BB, Nakamaru-Ogiso E, Flotte TR, Matsuno-Yagi A, Yagi T. In vivo complementation of complex I by the yeast Ndi1 enzyme. Possible application for treatment of Parkinson disease. *J Biol Chem* 2006; 281:14250-5. [PMID: 16543240]
34. Bai Y, Hájek P, Chomyn A, Chan E, Seo BB, Matsuno-Yagi A, Yagi T, Attardi G. Lack of Complex I Activity in Human Cells Carrying a Mutation in MtDNA- Encoded ND4 Subunit is Corrected by the *Saccharomyces cerevisiae* NADH- Quinone Oxidoreductase (NDI1) Gene. *J Biol Chem* 2001; 276:38808-13. [PMID: 11479321]
35. DiMauro S, Hirano M, Schon EA. Approaches to the treatment of mitochondrial diseases. *Muscle Nerve* 2006; 34:265-83. [PMID: 16810684]
36. Costello F, Coupland S, Hodge W, Lorello GR, Koroluk J, Pan YI, Freedman MS, Zackon DH, Kardon RH. Quantifying axonal loss after optic neuritis with optical coherence tomography. *Ann Neurol* 2006; 59:963-9. [PMID: 16718705]
37. Petzold A, Baker D, Pryce G, Keir G, Thompson EJ, Giovannoni G. Quantification of neurodegeneration by measurement of brain-specific proteins. *J Neuroimmunol* 2003; 138:45-8. [PMID: 12742652]
38. Petzold A, Rejdak K, Plant GT. Axonal degeneration and inflammation in acute optic neuritis. *J Neurol Neurosurg Psychiatry* 2004; 75:1178-80. [PMID: 15258226]
39. Petzold A, Eikelenboom MI, Keir G, Polman CH, Uitdehaag BM, Thompson EJ, Giovannoni G. The new global multiple sclerosis severity score (MSSS) correlates with axonal but not glial biomarkers. *Mult Scler* 2006; 12:325-8. [PMID: 16764346]
40. Petzold A, Eikelenboom MJ, Keir G, Grant D, Lazeron RH, Polman CH, Uitdehaag BM, Thompson EJ, Giovannoni G. Axonal damage accumulates in the progressive phase of multiple sclerosis: three year follow up study. *J Neurol Neurosurg Psychiatry* 2005; 76:206-11. [PMID: 15654034]
41. Bu XD, Rotter JJ. X chromosome-linked and mitochondrial gene control of Leber hereditary optic neuropathy: evidence from segregation analysis for dependence on X chromosome inactivation. *Proc Natl Acad Sci USA* 1991; 88:8198-202. [PMID: 1896469]
42. Cock HR, Tabrizi SJ, Cooper JM, Schapira AH. The influence of nuclear background on the biochemical expression of 3460

- Leber's hereditary optic neuropathy. *Ann Neurol* 1998; 44:187-93. [PMID: 9708540]
43. Tsao K, Aitken PA, Johns DR. Smoking as an aetiological factor in a pedigree with Leber's hereditary optic neuropathy. *Br J Ophthalmol* 1999; 83:577-81. [PMID: 10216058]

Appendix 1. Clinical profile of carriers

To access the data, click or select the words “[Appendix 1](#).” This will initiate the download of a compressed (pdf) archive that contains the file. The asterisk indicates missing data. This appendix describes the summary of sex, age at the

time of examination, age of onset of visual loss, visual acuity, and optic disc appearance at the time of examination of asymptomatic carriers with G11778A mutated mtDNA.