

UC San Diego

UC San Diego Previously Published Works

Title

Chronic Thromboembolic Pulmonary Hypertension

Permalink

<https://escholarship.org/uc/item/2cd8529p>

Journal

Current Treatment Options in Cardiovascular Medicine, 12(2)

ISSN

1534-3189

Authors

Wittine, Lara M.
Auger, William R.

Publication Date

2010-04-01

DOI

10.1007/s11936-010-0062-0

Peer reviewed

Chronic Thromboembolic Pulmonary Hypertension

Lara M. Wittine, MD
William R. Auger, MD*

Address

*Division of Pulmonary and Critical Care Medicine, University of California, San Diego, 9300 Campus Point Drive, La Jolla, CA 92037, USA
Email: bauger@UCSD.edu

Published online: 12 March 2010

© The Author(s) 2010. This article is published with open access at Springerlink.com

Opinion statement

The pulmonary hypertension (PH) and right heart dysfunction that results from chronic thromboembolic involvement of the pulmonary vascular bed is potentially curable with surgical endarterectomy. Over the past several decades, growing clinical experience has brought about increased recognition of this treatable form of PH. Moreover, advances in cardiothoracic surgical techniques have given an increasing number of patients with chronic thromboembolic PH (CTEPH) a surgical remedy with decreasing perioperative morbidity and mortality risks. The availability of pulmonary hypertensive—specific medical therapy for CTEPH patients with surgically inaccessible disease also has been a positive therapeutic advance over the past several years. However, despite this progress, chronic thromboembolic disease as a sequela of acute pulmonary emboli continues to be underappreciated. Furthermore, even if CTEPH has been appropriately diagnosed, misinterpretation of diagnostic information may lead to the inappropriate exclusion of patients from surgical consideration. This may result in the prescription of pulmonary hypertensive medical therapy in CTEPH patients with potentially surgically correctable disease. This difficulty arises from a lack of objective criteria as to what constitutes surgical chronic thromboembolic disease, which primarily is a result of the variability in surgical experience in specialty centers in the United States. Consequently, clinicians must be wary about using pulmonary hypertensive medications in CTEPH patients. Before prescription, it is important to exclude patients from surgical consideration by consulting a specialized center with expertise in this discipline.

Introduction

Chronic thromboembolic residua may occur following a single or recurrent episode of acute pulmonary embolism. In patients with pulmonary embolism, the mechanical obstruction of the pulmonary vascular

bed, along with the gradual development of a small vessel vasculopathy in the unobstructed vascular bed, may result in pulmonary hypertension (PH) [1•]. Estimates of the incidence of chronic thromboembolic PH

(CTEPH) after acute pulmonary embolism range from 0.5% to 3.8% [2, 3]. If unrecognized or left untreated, progressive right ventricular dysfunction with the ultimate development of right heart failure is the expected outcome. Additional observations relevant to the diagnosis of CTEPH include the following: There appears to be no age or gender bias for the diagnosis of CTEPH; this disease has been observed in pediatric patients [4]. A history of acute venous thromboembolism is not present in approximately 30% of patients presenting with CTEPH [1]. Factors that appear to predispose to the development of CTEPH include recurrent embolic events, elevated pulmonary pressures at presentation of an acute pulmonary embolic event, and greater than 50% occlusion of the pulmonary vascular bed after a "single" embolic occurrence [2, 5]. Thrombophilic states associated with CTEPH include the presence of a lupus anticoagulant, elevated levels of antiphospholipid antibodies, and elevated levels of factor VIII [6]. Deficiencies of protein C, protein S, and antithrombin III, or the presence of factor V Leiden and factor II mutations, do not appear to be associated with a higher risk of CTEPH.

The symptoms and signs of CTEPH are similar to those of other forms of PH and depend on the severity of the disease at presentation (Table 1). Exertional dyspnea and/or an unexplained decline in functional status are the most frequent presenting complaints. With the development of a significant degree of right ventricular dysfunction, symptoms such as exertional presyncope and physical signs including peripheral edema, jugular venous distention, and hepatomegaly

may become evident. A unique physical finding in 30% of patients with CTEPH is the presence of flow bruits over the lung fields, a finding not encountered in patients with small vessel variants of pulmonary arterial hypertension (PAH).

Unlike other variants of PAH, CTEPH is potentially amenable to surgical correction. Although vessel obstructions with chronic thromboemboli may occur at any level in the pulmonary arterial system, only those involving the main, lobar, or segmental arteries are amenable to surgical correction. Therefore, the primary purpose of the diagnostic evaluation is to quantify the degree of PH and right heart dysfunction (ie, right heart catheterization), to establish its etiology, and to determine the proximal extent of disease (Fig. 1) [7••].

The preferred therapy for appropriate patients with CTEPH is surgical removal of the chronic thromboembolic lesions within the proximal vessel with the intent to restore normal cardiopulmonary hemodynamics, improve functional status, and positively affect survivorship [8]. However, medical therapies directed at treating PH have been investigated and increasingly used in subcategories of CTEPH patients [9, 10]: 1) patients deemed inoperable because of extensive distal precapillary vasculopathy not amenable to surgery or those who have significant comorbidities that contraindicate surgery [11]; 2) the 10% to 15% of patients who have residual PH following thromboendarterectomy surgery [12]; and 3) patients with severe hemodynamic compromise, as a bridge to surgery.

Table 1. Signs and symptoms of chronic thromboembolic pulmonary hypertension

Exertional dyspnea
Fatigue and declining functional status
Exertional chest pain
Exertional presyncope or syncope
Lower extremity edema
Right ventricular lift
Tricuspid or pulmonic regurgitation
Jugular venous distention
Hepatomegaly
Pulmonary flow murmurs

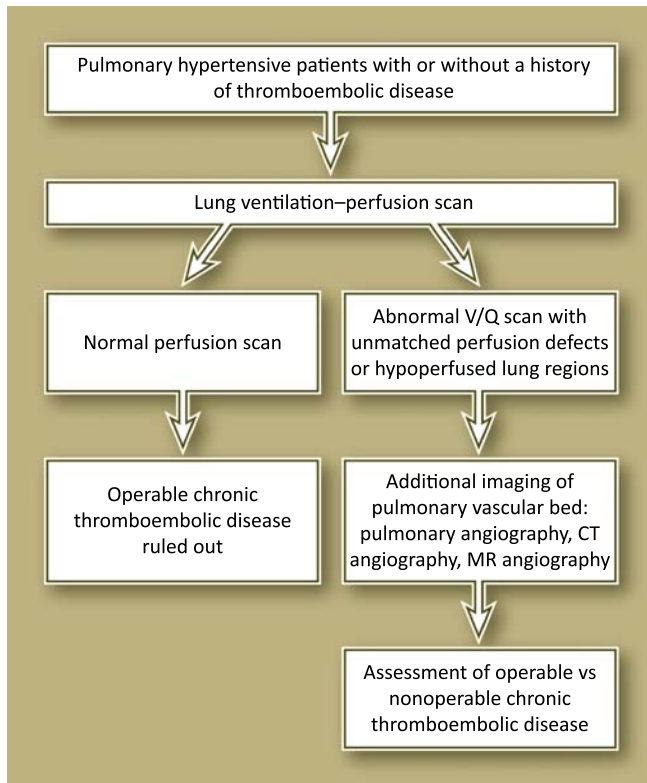

Figure 1. Diagnostic approach to chronic thromboembolic pulmonary hypertension. MR—magnetic resonance; V/Q—ventilation/perfusion. (Adapted from Hoeper et al. [7••]; with permission.)

Treatment

Pharmacologic treatment

Anticoagulation

- The mainstay of therapy for patients with CTEPH is anticoagulation, regardless of candidacy for surgical endarterectomy. Whether or not a thrombophilic state has been identified, lifelong anticoagulation is recommended [1, 7••]. The most commonly used anticoagulant is warfarin, usually with an international normalized ratio (INR) goal of 2.5 to 3.5. However, this INR target often is modified on an individual basis, such as in patients with comorbidities necessitating the use of medications that might increase bleeding risks (eg, aspirin products), elderly patients (a lower INR target), and individuals with an underlying thrombophilia (eg, those with an antiphospholipid syndrome, in whom a higher INR target might be recommended). The most common side effect of anticoagulation is an excessive bleeding tendency. For patients with contraindications to warfarin therapy, or those who have failed to adequately prevent thrombosis with warfarin, an alternative anticoagulant regimen should be administered. The use of low molecular weight heparins or factor

Xa inhibitors (fondaparinux) may be considered. Warfarin also is contraindicated during pregnancy, necessitating transition to a low molecular weight heparin or another acceptable anticoagulant regimen for postendarterectomy patients who choose and are clinically able to become pregnant.

Pulmonary hypertension pharmacotherapy

- The histopathologic examination of distal arteries in CTEPH patients reveals vascular changes similar to those in patients with primary or idiopathic PAH [13]. The mechanism as to why proximal obstruction might lead to precapillary arteriography is not known. However, this observation, as well as the acknowledgment that PH in CTEPH patients does not entirely result from mechanical obstruction of the pulmonary vasculature, establishes a pathophysiologic context for the use of pulmonary vasodilator therapy in this patient population.
- Pharmacologic therapy for CTEPH has focused on three main classes of drugs currently prescribed for treating idiopathic PAH: endothelin receptor antagonists (ERAs), cyclic guanosine monophosphate (cGMP) phosphodiesterase 5 (PDE5) inhibitors, and prostanoids. Several open-label studies of pharmacologic agents performed in small patient groups suggest a role for medical therapy in those with inoperable or residual postoperative CTEPH [14–19]. However, as few well-designed placebo-controlled, randomized control trials have been performed to evaluate the efficacy of drug treatment in these patients, it is difficult to make a strong recommendation regarding appropriate therapeutic choice.
- The BENEFiT (Bosentan Effects in Inoperable Forms of Chronic Thromboembolic Pulmonary Hypertension) trial was a double-blind, randomized, placebo-controlled study examining the use of the ERA bosentan in patients with inoperable CTEPH or residual/recurrent PH post endarterectomy. This study of 57 patients showed improved pulmonary hemodynamics (pulmonary vascular resistance [PVR] –24.1% of baseline) after 4 months of treatment with bosentan [20••]. The hemodynamic change, however, did not render a significant improvement in exercise capacity, and it is speculated that the trial did not continue long enough to be able to evaluate for this end point adequately. Sildenafil, a cGMP PDE5 inhibitor, also has been investigated as a treatment for inoperable CTEPH. The one randomized, placebo-controlled study of sildenafil use in patients with inoperable CTEPH was too underpowered ($N=19$ enrolled patients) to prove functional benefit, but the open-label portion of this study suggested that prolonged (1-year) therapy with this medication may improve PVR, exercise capacity, and symptom scores [21]. Although changes in pulmonary hemodynamics have been seen to occur with short-term administration (3–4 months) of bosentan and sildenafil, longer follow-up is needed to determine whether this will translate into improved

functional status and exercise capacity in those not able to fully benefit from endarterectomy [20••, 21]. According to the recommendations from the Fourth World Symposium on Pulmonary Hypertension for CTEPH patients with inoperable or residual postoperative disease, these patients should be referred to medical centers experienced in treating such patients for possible inclusion in clinical trials to investigate pharmacologic treatments [7••].

- In CTEPH patients who are surgical candidates for thromboendarterectomy, a variety of pharmacologic agents, including bosentan, prostacyclins, and iloprost, have been studied as a bridge to pulmonary endarterectomy (PEA); however, overall, no significant difference in postoperative hemodynamics was detected in patients who received drug before endarterectomy compared with those undergoing surgery alone [22, 23]. A large retrospective study confirmed these findings and raised the concern that patients receiving drug therapy have delayed referral to surgery and increased medical costs [10]. However, much of the impetus to affect pulmonary hemodynamics before surgery comes from the observation that CTEPH patients with preoperative PVR greater than 1,000 dynes · s · cm⁻⁵ have a significantly higher perioperative mortality risk [4]. An open-label study investigating continuous intravenous (IV) prostacyclin in 12 patients with severe PH (PVR > 1200 dynes · s · cm⁻⁵) undergoing endarterectomy surgery demonstrated a significant reduction in preoperative PVR, with a trend toward improved operative mortality [22]. Because no definitive evidence exists that pulmonary vasodilator therapy positively affects outcomes in severe, hemodynamically compromised surgical candidates (PVR > 1000 dynes · s · cm⁻⁵), the preoperative administration of prostanoids, ERAs, and/or PDE5 inhibitors in this patient group should be coordinated with a center specializing in the surgical management of CTEPH.

Endothelin receptor antagonists

Endothelin 1 is a potent vasoconstrictor that appears in higher levels in patients with PH and affects the vasculature via endothelin receptors A and B. ERAs block pulmonary vasoconstriction via one receptor (selective) or both receptors (nonselective).

Bosentan, a nonselective ERA, is the most thoroughly and rigorously studied to date of all pharmacologic therapies (via the BENEFiT trial) for patients with inoperable CTEPH or post-PEA residual PH. Bosentan improves cardiopulmonary hemodynamics, as evidenced by significant decreases in PVR and significantly improved cardiac indices. Decreased levels of pro-brain natriuretic peptide (pro-BNP) also suggest reduced right ventricular strain [20••].

Standard dosage

Bosentan: initial oral dose of 62.5 mg twice a day for 4 weeks, increasing to target dose of 125 mg twice a day. Laboratory monitoring: monthly liver function tests and complete blood count at 1 month, 3 months, then quarterly. If applicable, pregnancy screening should be done monthly and if there is an immediate concern about potential pregnancy [20••, 24].

Contraindications	Pregnancy (bosentan is a known teratogen), hypersensitivity, and concomitant administration of cyclosporine, glyburide, and lopinavir/ritonavir [24].
Main drug interactions	Contraindicated: cyclosporine and glyburide. Major interaction: ritonavir [24].
Main side effects	Mild liver function abnormalities (7–11%) to fulminant liver failure (rare), peripheral edema (5–14%), palpitations (5%), flushing (7–14%), headache (up to 24%), anemia (3–6%), and rhinitis (5%) [20••, 24].

Phosphodiesterase 5 inhibitors

PH is associated with upregulation of vascular PDE5, which rapidly degrades cGMP, leading to reduced levels of nitric oxide, a potent vasodilator. PDE5 inhibitors enhance nitric oxide-mediated vasodilation. They also may have additional beneficial effects on platelet activation and pulmonary vascular remodeling.

Sildenafil, a selective PDE5 inhibitor, significantly decreases PVR within 3 months of starting therapy in patients deemed inoperable or with residual PH after PEA surgery. This initial improvement translates into significantly improved hemodynamics (including cardiac index), BNP level, 6-min walk distance, and symptom scores with 12 months of therapy, possibly suggesting that sildenafil has disease-modifying effects on the pulmonary vasculature [21].

Standard dosage	Sildenafil: oral administration starting at 20 mg three times daily.
Contraindications	Concomitant use of nitrates (eg, nitroglycerin); hypersensitivity [24].
Main drug interactions	Contraindicated: erythryl tetranitrate, isosorbide di- or mononitrate, nitroglycerin, and pentaerythritol tetranitrate. Major interaction: dihydrocodeine and ritonavir [24].
Main side effects	Flushing (10%), dyspepsia (up to 30%), headache (16–46%), visual disturbance (3–11%) [21, 24].

Prostanoid therapy

Prostanoids have several important effects on the vasculature; they are potent vasodilators that also inhibit vascular smooth muscle proliferation and platelet aggregation.

Continuous IV administration of epoprostenol via infusion pump to patients with PVR greater than 1200 dynes \cdot s \cdot cm⁻⁵ before PEA surgery may significantly increase preoperative cardiac output and reduces PVR [10, 22]. These effects translate into reduced right ventricular strain, as measured by decreased preoperative BNP levels [22].

Open-label trials have shown that continuous subcutaneous administration of treprostinil improves hemodynamics, functional capacity, and survivability in patients with inoperable CTEPH [18]. An inhaled prostanoid, iloprost, also has been studied with variable results in CTEPH patients [19, 23]. One small study demonstrated improved pulmonary hemodynamics with acute administration of inhaled iloprost in 20 CTEPH patients (14 inoperable), suggesting a component of pulmonary vasoreactivity in these patients. However, sustained benefit with this therapy was not examined [19].

Standard dosage	Epoprostenol: 2 ng/kg/min IV initially, increasing in increments of 1 ng/kg/min to tolerance with a continuous infusion pump [22]. Treprostinil: subcutaneous administration beginning at 2 ng/kg/min, increasing to tolerance with a continuous infusion pump. The infusion site should be changed about every 28 days [18]. Continuous IV formulations also are available. Iloprost: 5- μ g inhalation via nebulizer up to six times a day [19].
Contraindications	Severe left ventricular systolic dysfunction, hypersensitivity, and pulmonary edema [24].
Main drug interactions	Major interaction: citalopram, clovoxamine, desvenlafaxine, duloxetine, escitalopram, femoxetine, flesinoxan, fluoxetine, fluvoxamine, milnacipran, nefazodone, paroxetine, sertraline, venlafaxine, and zimeldine [24].
Main side effects	Flushing (up to 60%), jaw pain (54–75%), headaches (46–83%), epigastric discomfort (up to 30%), loose stools (up to 50%), cough (with iloprost; up to 39%), and bronchospasm (with iloprost) [22, 24].

Future directions

- Without surgical intervention, the prognosis for CTEPH patients previously was observed to be poor [1•]. However, preliminary reports suggesting hemodynamic and functional benefit from the use of PH-specific pharmacotherapy in CTEPH patients who are not surgical candidates have been encouraging, with evidence of improved quality of life and survivorship in this patient group [25•]. Well-powered, randomized, placebo-controlled trials are needed to evaluate PH pharmacotherapy in these patients, and as in PAH, investigation of combination therapy likely is on the horizon.

Interventional procedures

- The routine placement of inferior vena cava filters in patients with CTEPH is not a universally accepted practice. The proposed benefit is to reduce the risk of perioperative and/or recurrent pulmonary embolism in patients with diagnosed CTEPH. At the University of California, San Diego (UCSD), inferior vena cava filter placement, in addition to lifelong anticoagulation, has resulted in recurrent, operable CTEPH in fewer than 1% of patients who have undergone thromboendarterectomy surgery.

Surgery

- Pulmonary thromboendarterectomy, or what is increasingly referred to as pulmonary endarterectomy surgery, has become the preferred treatment for selected patients with CTEPH. Often, it is permanently curative, as long as patients remain on lifelong anticoagulation, and may result in a substantial improvement in cardiopulmonary hemodynamics [8, 12, 26–28]. Significant improvements in New York Heart Association functional class, dyspnea scores, gas exchange/exercise capacity, and long-term survival have been reported [25•, 29–31].

Surgical candidacy

- Important determinants of surgical candidacy for PEA are 1) the presence of chronic organized thrombi involving the main, lobar, and/or proximal segmental pulmonary arteries; 2) hemodynamic impairment proportional to the anatomically evident disease; and 3) the lack of other significant comorbid conditions that would contraindicate surgery [1•, 26]. Although patients with PVR greater than $1000 \text{ dynes} \cdot \text{s} \cdot \text{cm}^{-5}$ have increased perioperative mortality [4, 27], referral to centers specialized in surgical treatment of CTEPH should still be pursued in a timely manner. In these cases, preoperative pharmacologic treatment to reduce PVR should be considered by the medical–surgical endarterectomy team [26].

PEA surgery

- The management of CTEPH patients involves a multidisciplinary team of surgeons, intensivists, pulmonologists, and other specialists who aid in determining surgical candidacy and caring for the patient in the perioperative setting. The surgery involves a median sternotomy followed by the initiation of cardiopulmonary bypass. The patient is cooled to the point of hypothermia; periods of intermittent circulatory arrest allow adequate visualization of the pulmonary vasculature so consecutive bilateral thromboendarterectomies can be performed [4]. PEA involves careful circumferential dissection of intraluminal fibrinous material away from the arterial intima [4, 12]. After the specimens are removed, the patient is warmed and the surgical sites are sutured closed. Occasionally, a pericardial patch may be required to close the pulmonary artery and restore its original dimensions.

Postoperative complications

- Although not inclusive, the list of common post-PEA complications is similar to that of other open chest procedures and occurs at a similar frequency: mediastinal hemorrhage, ventilator-associated pneumonia, wound infections, atrial arrhythmias, delirium, and phrenic nerve injury [8, 27]. For patients with antiphospholipid syndrome, as well as CTEPH patients undergoing an endarterectomy of a main pulmonary artery, early postoperative rethrombosis is of particular concern. The experience at UCSD has resulted in the practice of therapeutic anticoagulation within hours following the endarterectomy. Late development (1–3 weeks postoperative) of an inflammatory pericarditis occasionally may result in hemodynamic compromise and requires percutaneous or surgical drainage. Relatively unique to this patient population is the risk of postendarterectomy reperfusion lung injury (RPLI), an acute high-permeability, inflammatory condition that may develop within the first 24 h of surgery and is associated with increased oxygen and ventilator requirements. Postendarterectomy RPLI can range from mild to severe acute lung injury (occasionally

manifesting as pulmonary hemorrhage) that may result in death [1, 8, 27]. RPLI usually is treated with supportive care, but in severe cases, inhaled nitric oxide and even extracorporeal life support may be required [32]. Another postoperative difficulty is residual PH (defined as postsurgical $PVR > 500 \text{ dynes} \cdot \text{s} \cdot \text{cm}^{-5}$) despite PEA surgery, which is reported in 10–15% of patients [27, 33]. Although the presence of PH after PEA does not typically mean there has been no hemodynamic benefit from surgery, the presence of severe PH and right ventricular failure postoperatively is associated with a much greater mortality risk. In an analysis of 500 patients who underwent PEA, 17 of the 22 patients who died exhibited residual high pulmonary pressures [4].

Mortality

- With improvements in surgical technique, increased experience with this patient population, and a multidisciplinary approach to perioperative care, operative mortality has been reduced to 4–7% at select centers of excellence [4, 26]. Because the early mortality statistics were as high as 17–23% [4, 26], it is imperative to refer CTEPH patients to centers with considerable experience in the medical and surgical management of this disease.

Other considerations

- In patients with risk factors for coronary atherosclerosis, coronary angiography is recommended before surgery to determine whether cardiac artery bypass grafting should also be performed at the time of PEA. Valve repair or replacement, if required, also may be done during thromboendarterectomy [34]. Although tricuspid regurgitation is common in CTEPH patients, postoperative remodeling of the heart following relief of high pulmonary pressures may result in renewed tricuspid valve competence [4]. Therefore, tricuspid valve repair rarely is required and is performed only in patients with a severely damaged valve. Lastly, if there is evidence of improvement in the pulmonary hemodynamics as the organized thrombi are removed, surgical closure of a patent foramen ovale may be performed.

Disclosure

No potential conflicts of interest relevant to this article were reported.

Open Access

This article is distributed under the terms of the Creative Commons Attribution Noncommercial License which permits any noncommercial use, distribution, and reproduction in any medium, provided the original author(s) and source are credited.

References and Recommended Reading

Papers of particular interest, published recently, have been highlighted as:

- Of importance,
- Of major importance

1. • Auger WR, Fedullo PF: **Chronic thromboembolic pulmonary hypertension.** *Sem Resp Crit Care Med* 2009, 30:471–483, The authors provide a comprehensive review of CTEPH.

The authors provide a comprehensive review of CTEPH

2. Pengo V, Lensing A, Prins M, et al.: **Incidence of chronic thromboembolic pulmonary hypertension after pulmonary embolism.** *N Engl J Med* 2004, 350:2257–2264.
3. Miniati M, Simonetta M, Bottai M, et al.: **Survival and restoration of pulmonary perfusion in a long-term follow-up of patients after pulmonary embolism.** *Medicine* 2006, 85:253–262.
4. Jamieson S, Kapelanski D, Sakakibara N, et al.: **Pulmonary endarterectomy: experience and lessons learned in 1,500 cases.** *Ann Thorac Surg* 2003, 76:1457–1464.
5. Ribeiro A, Lindmarker P, Johnsson H, et al.: **Pulmonary embolism: one-year follow-up with echocardiography Doppler and five-year survival analysis.** *Circulation* 1999, 99:1325–1330.
6. Wolf M, Boyer-Neumann C, Parent F, et al.: **Thrombotic risk factors in pulmonary hypertension.** *Eur Respir J* 2000, 15:395–399.
7. •• Hoepfer MM, Barbera JA, Channick RN, et al.: **Diagnosis, assessment, and treatment of non-pulmonary arterial hypertension pulmonary hypertension.** *J Am Coll Cardiol Suppl* 2009, 54:S85–S96,

This is an excellent review of the diagnosis and treatment of patients in pulmonary hypertension groups 2 to 5 of the current PH classification system

8. Thistlethwaite PA, Kaneko K, Madani MM, Jamieson SW: **Technique and outcomes of pulmonary endarterectomy surgery.** *Ann Thorac Cardiovasc Surg* 2008, 14:274–282.
9. Bresser P, Pepke-Zaba J, Jais X, et al.: **Medical therapies for chronic thromboembolic pulmonary hypertension. An evolving treatment paradigm.** *Proc Am Thorac Soc* 2006, 3:594–600.
10. Jensen K, Kerr K, Fedullo P, et al.: **Pulmonary hypertensive medical therapy in chronic thromboembolic pulmonary hypertension before pulmonary thromboendarterectomy.** *Circulation* 2009, 120:1248–1254.
11. Kim N: **Assessment of operability in chronic thromboembolic pulmonary hypertension.** *Proc Am Thorac Soc* 2006, 3:589–593.
12. Darteville P, Fadel E, Mussot S, et al.: **Chronic thromboembolic pulmonary hypertension.** *Eur Resp J* 2004, 23:637–648.

13. Moser K, Bloor C: **Pulmonary vascular lesions occurring in patients with chronic major vessel thromboembolic pulmonary hypertension.** *Chest* 1993, 103:685–692.
14. Reichenberger F, Voswinckel R, Enke B, et al.: **Long-term treatment with sildenafil in chronic thromboembolic pulmonary hypertension.** *Eur Resp J* 2007, 30:922–927.
15. Hughes RJ, Jais X, Bonderman D, et al.: **The efficacy of bosentan in inoperable chronic thromboembolic pulmonary hypertension : a 1-year follow-up study.** *Eur Resp J* 2006, 28:138–143.
16. Vassallo FG, Kodric M, Scarduelli C, et al.: **Bosentan for patients with chronic thromboembolic pulmonary hypertension.** *Eur J Int Med* 2009, 20:24–29.
17. Cabrol S, Souza R, Jais X, et al.: **Intravenous epoprostenol in inoperable chronic thromboembolic disease.** *J Heart Lung Transplant* 2007, 26:357–362.
18. Skoro-Sajer N, Bonderman D, Wiesbauer F, et al.: **Treprostinil for severe inoperable chronic thromboembolic pulmonary hypertension.** *J Thromb Haemost* 2007, 5:483–489.
19. Krug S, Hammerschmidt S, Pankau H, et al.: **Acute improved hemodynamics following inhaled iloprost in chronic thromboembolic pulmonary hypertension.** *Respiration* 2008, 76:154–159.
20. •• Jais X, D'Armini A, Jansa P, et al.: **Bosentan for treatment of inoperable chronic thromboembolic pulmonary hypertension.** *J Am Coll Cardiol* 2008, 52:2127–2134,

This important double-blind, placebo-controlled study examined the efficacy of an ERA in patients with inoperable CTEPH or residual PH post endarterectomy

21. Suntharalingam J, Treacy C, Doughty N, et al.: **Long-term use of sildenafil in inoperable chronic thromboembolic pulmonary hypertension.** *Chest* 2008, 134:229–236.
22. Nagaya N, Sasaki N, Ando M, et al.: **Prostacyclin therapy before pulmonary thromboendarterectomy in patients with chronic thromboembolic pulmonary hypertension.** *Chest* 2003, 123:338–343.
23. Kramm T, Eberle B, Krummenauer F, et al.: **Inhaled iloprost in patients with chronic thromboembolic pulmonary hypertension: effects before and after pulmonary thromboendarterectomy.** *Ann Thorac Surg* 2003, 76:711–718.
24. Micromedex. Available at <http://www.thomsonhc.com/hcs/librarian>. Accessed December 2009.

25. • Condliffe R, Kiely DG, Gibbs SR, et al.: **Improved outcomes in medically and surgically treated chronic thromboembolic pulmonary hypertension.** *Am J Resp Crit Care Med* 2008, **177**:1122–1127, This article reports on the improving prognosis for CTEPH patients in the United Kingdom as a result of medical and surgical “disease-modifying therapies.”
26. Keogh A, Mayer E, Benza R, et al.: **Interventional and surgical modalities of treatment in pulmonary hypertension.** *J Am Coll Cardiol* 2009, **54**:S67–S77.
27. Hartz R, Byrne J, Levitsky S, et al.: **Predictors of mortality in pulmonary thromboendarterectomy.** *Ann Thorac Surg* 1996, **62**:1255–1260.
28. Mayer E, Klepetko W: **Techniques and outcomes of pulmonary endarterectomy for chronic thromboembolic pulmonary hypertension.** *Proc Am Thorac Soc* 2006, **3**:589–593.
29. Iwase T, Nagaya N, Ando M, et al.: **Acute and chronic effects of surgical thromboendarterectomy on exercise capacity and ventilatory efficiency in patients with chronic thromboembolic pulmonary hypertension.** *Heart* 2001, **86**:188–192.
30. Archibald CJ, Auger WR, Fedullo PF, et al.: **Long-term outcome after pulmonary thromboendarterectomy.** *Am J Respir Crit Care Med* 1999, **160**:523–528.
31. Corsico AG, D’Armini AM, Cerveri I, et al.: **Long-term outcome after pulmonary endarterectomy.** *Am J Respir Crit Care Med* 2008, **178**:419–424.
32. Thistlethwaite PA, Madani MM, Kemp AD, et al.: **Venovenous extracorporeal life support after pulmonary endarterectomy: indications, techniques, and outcomes.** *Ann Thorac Surg* 2006, **82**:2139–2145.
33. Thompson B, Tsui SSL, Dunning J, et al.: **Pulmonary endarterectomy is possible and effective without the use of complete circulatory arrest: the UK experience in over 150 patients.** *Eur J Cardiothorac Surg* 2008, **33**:157–163.
34. Thistlethwaite PA, Auger WR, Madani MM, et al.: **Pulmonary thromboendarterectomy combined with other cardiac operations: indications, surgical approach, and outcome.** *Ann Thorac Surg* 2001, **72**:13–19.