

UCSF

UC San Francisco Previously Published Works

Title

Severe Adult-Onset Non-Dystrophic Myotonia With Apnea and Laryngospasm Due to Digenic Inheritance of SCN4A and CLCN1 Variants: A Case Report.

Permalink

<https://escholarship.org/uc/item/2hx0r4rp>

Journal

Neurology: Genetics, 11(1)

ISSN

2376-7839

Authors

Tugizova, Madina

Margeta, Marta

Richie, Megan

et al.

Publication Date

2025-02-01

DOI

10.1212/nxg.000000000200223

Peer reviewed

Severe Adult-Onset Non-Dystrophic Myotonia With Apnea and Laryngospasm Due to Digenic Inheritance of *SCN4A* and *CLCN1* Variants

A Case Report

Madina Tugizova,¹ Marta Margeta,² Megan Richie,¹ Douglas Pet,¹ Laura Rosow,¹ Mark Terrelonge,¹ and Jeffrey W. Ralph¹

Correspondence

Dr. Tugizova
madina.tugizova@ucsf.edu

Neurol Genet 2025;11:e200223. doi:10.1212/NXG.0000000000200223

Abstract

Objectives

To report a case of adult-onset non-dystrophic myotonia complicated by recurrent episodes of laryngospasm.

Methods

The patient is a 35-year-old man who was admitted to our hospital for recurrent episodes of apnea requiring endotracheal intubation with mechanical ventilation. He underwent extensive evaluation, including EMG, laryngoscopy, muscle biopsy, and genetic testing, which revealed a diagnosis of non-dystrophic myotonia.

Results

His myotonic disorder was due to the synergistic effects of a pathogenic *CLCN1* variant and a newly reported *SCN4A* variant. His muscle biopsy demonstrated myofibrillar disorganization with Z-band streaming, which may reflect the severity of his clinical and electrographic myotonia. Treatment with mexiletine resulted in resolution of his episodes of laryngospasm and symptoms of myotonia in the extremities.

Discussion

Our case adds to the literature on the potentiating effects of chloride channelopathies on sodium channel myotonia. This is the first reported case of an adult-onset sodium channelopathy manifesting with respiratory failure due to laryngospasm. In addition, we present muscle biopsy findings that have not been described in the recent literature. This case also highlights that a myotonic disorder should be considered in the differential diagnosis for recurrent episodes of mixed hypoxic and hypercarbic respiratory failure.

Introduction

The non-dystrophic myotonias are muscle channelopathies caused by pathogenic variants in the skeletal muscle sodium (*SCN4A*) or chloride (*CLCN1*) channel genes.¹ Classically, variants in the *SCN4A* gene are associated with paramyotonia congenita and sodium channel myotonia while variants in the *CLCN1* gene are associated with myotonia congenita.¹ Myotonia is delayed relaxation of skeletal muscle, which patients experience as stiffness.¹ Paramyotonia congenita is an autosomal dominant disorder characterized by myotonia that worsens with exercise and is typically cold induced.¹ By contrast, myotonia congenita, which can have either an autosomal dominant or a recessive mode of inheritance, presents with the warm-up phenomenon, myotonia that improves with repetitive muscle activation.¹ In actuality, variants in

¹Department of Neurology and ²Department of Pathology, University of California, San Francisco.

The Article Processing Charge was funded by the authors.

This is an open access article distributed under the terms of the Creative Commons Attribution-Non Commercial-No Derivatives License 4.0 (CCBY-NC-ND), where it is permissible to download and share the work provided it is properly cited. The work cannot be changed in any way or used commercially without permission from the journal.

the genes encoding these ion channels have been shown to result in a spectrum of clinical presentations with complex genotype-phenotype correlations.¹ Furthermore, patients with *SCN4A* and *CLCN1* variants can have features of both archetypal channelopathies.²⁻⁵

Case Report

In this article, we report the case of a 35-year-old man with a history of an elevated left hemidiaphragm, tracheal diverticulum, and learning disability, who was found to have severe myotonia. He was born at 39 weeks of gestation through forceps-assisted vaginal delivery after an uncomplicated pregnancy. He had feeding difficulties as an infant, with frequent emesis and trouble gaining weight. He sat independently at 9–10 months and started to walk at 14 months. In high school, he played basketball and ran cross-country without limitations. He developed muscle stiffness at age 32. He described this as leg tightness on arising and taking the first few steps, which would gradually resolve as he walked. He also experienced grip myotonia and reported painless muscle stiffness provoked by cold weather. In recent years, he required recurrent hospital admissions for respiratory failure characterized by abrupt-onset severe hypoxia and hypercarbia from suspected laryngospasm, which would immediately resolve on endotracheal intubation with mechanical ventilation.

He presented to our hospital after one such apneic episode. Laryngoscopy performed shortly after endotracheal extubation did not reveal vocal fold paralysis but did show paradoxical vocal fold motion (Figure 1), which could be explained by myotonia or irritation from the endotracheal tube. On examination, he had striking percussion myotonia of the bilateral finger extensors and grip myotonia. On confrontational motor testing, he demonstrated full strength in the limbs. He also had normal bulk and tone in his limbs with mild, symmetric hyporeflexia in the upper and lower extremities. EMG showed dense electrographic myotonia in the 6 muscles tested, including the right deltoid muscle.

A left deltoid muscle biopsy, performed while awaiting the return of genetic testing results, revealed multiple histologic and ultrastructural myopathic abnormalities (Figure 2). Of interest, electron microscopy showed prominent myofibrillar disorganization with Z-band streaming, a distinctive feature that is not usually seen in non-dystrophic myotonias but has been previously reported in an archival case series of patients with severe myotonia congenita.⁶

There were no repeat expansions of the dystrophia myotonica protein kinase or zinc finger protein 9 genes, and acid alpha glucosidase enzyme activity was normal. Genetic testing using a multigene test panel revealed that he had a pathogenic missense variant in *CLCN1* c.1478C>A and a deletion in *SCN4A* c.5107_5109del of uncertain pathogenicity.

Genetic testing of his family revealed that the *CLCN1* variant was inherited from his father, who does not have clinical or electrographic myotonia (Figure 3). The *SCN4A* variant was inherited from his mother, who has subtle percussion myotonia of the bilateral finger extensors and mild electrographic myotonia (Figure 3). The patient's younger brother is asymptomatic and does not have either variant (Figure 3).

Our patient was treated with mexiletine 200 mg 3 times daily, which led to the resolution of symptoms of myotonia and allowed for tracheostomy decannulation. Correspondingly, his clinical and electrographic myotonia also improved with this medication. The patient was pleased with the effects of this treatment.

Discussion

Clinical evaluation and genetic testing of our patient's family members shed light on the etiology of his myotonic disorder. The patient's *CLCN1* c.1478C>A variant is a well-characterized pathogenic alanine-to-glutamic acid substitution in exon 14 (p.Ala493Glu). Variants affecting this amino acid, which is positioned adjacent to the chloride ion pathway, are predicted

Figure 1 Laryngoscopy Findings



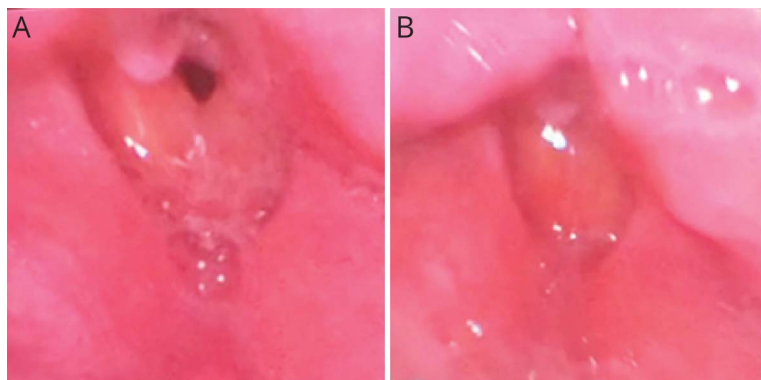

(A) Bedside laryngoscopy performed shortly after endotracheal extubation revealed laryngeal edema, likely due to intubation, and normal abduction of the vocal folds. (B) Quiet breathing was interrupted by episodes of inappropriate adduction of the vocal folds. Prolonged laryngospasm, induced and/or perpetuated by myotonia, was believed to be responsible for this patient's apneic episodes and respiratory failure.



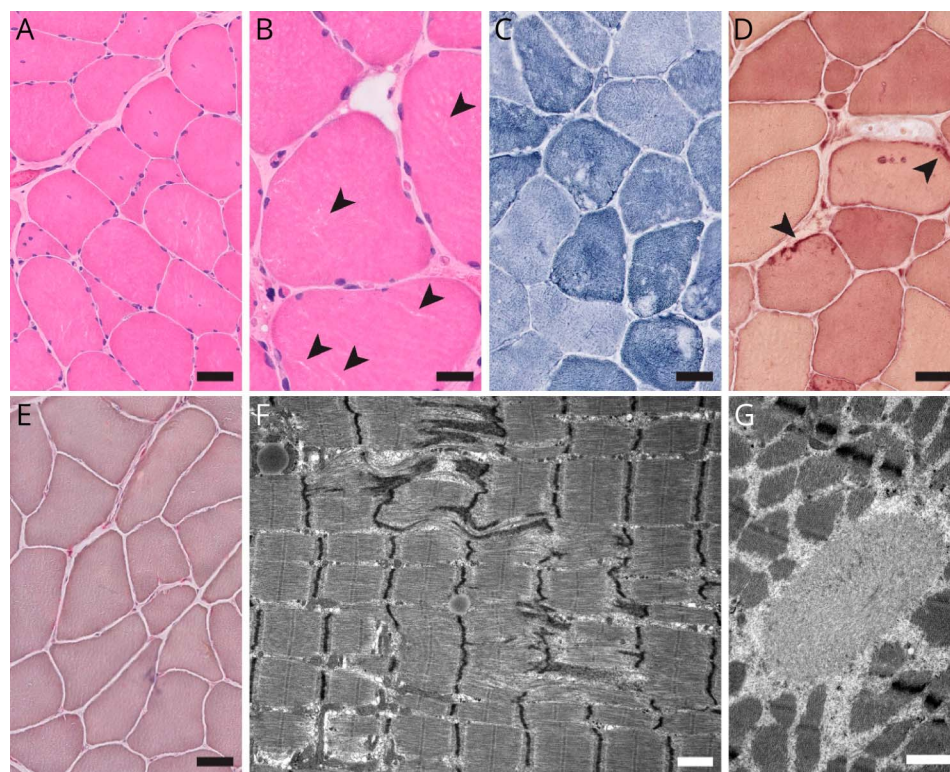

(A and B) H&E-stained cryosections showed moderate fiber size variation (fiber size range, 5–120 μm), mild endomyal fibrosis without fatty infiltration, and moderate increase in internal nucleation without subsarcolemmal nuclear aggregates or nuclear chains. Small clear irregular regions of the sarcoplasm were notable on high magnification (arrowheads in B). (C) The NADH-TR stain demonstrated moderate abnormalities of the myofibrillar matrix, with mini cores/moth-eaten change in type 1 muscle fibers and linearized internal architecture in type 2 muscle fibers. (D) The esterase stain showed scattered esterase-positive sarcolemmal patches (arrowheads). (E) Acid phosphatase stain was unremarkable, with no enlarged lysosomes or sarcoplasmic puncta (F and G). Electron microscopy showed disruption of the myofibrillar architecture with Z-band streaming (F) and occasional spheroid bodies (G), but no autophagic vacuoles, no significant increase in glycogen, no mitochondrial abnormalities, and no tubular aggregates. Scale bars: A, C, D, and E, 50 μm; B, 25 μm; F and G, 1 μm.

to cause a structural defect in the skeletal muscle chloride channel encoded by the *CLCN1* gene.⁷ This *CLCN1* variant has been seen in autosomal dominant and recessive forms of myotonia congenita.^{7,8} However, in this case, this *CLCN1* variant is unlikely to be the primary driver of the patient’s clinical phenotype because his father has the same *CLCN1* variant but neither clinical nor electrographic myotonia. An alternative explanation is that this *CLCN1* variant has variable penetrance.

The patient’s *SCN4A* c.5107_5109del variant has not been previously reported in the literature. It leads to a glutamic acid deletion in exon 24 (p.Glu1703del). This *SCN4A* deletion, currently classified as a variant of uncertain significance, affects the highly conserved C-terminal tail of the voltage-gated sodium channel, pathogenic variants in which have been shown to impair fast inactivation, thereby leading to clinical and electrical myotonia.⁹ Because the patient’s mother has the same *SCN4A* variant and exhibits clinical and electrographic myotonia, we believe that our patient’s non-dystrophic myotonia is primarily due to his *SCN4A* variant. His case provides evidence that this newly reported *SCN4A* variant is pathogenic. Future laboratory expression studies of his *SCN4A* variant may shed light on its mechanisms of pathogenicity.

The sodium channelopathies have been associated with respiratory distress secondary to severe neonatal episodic laryngospasm.^{10,11} Analogously, our patient developed recurrent episodes of apnea and laryngospasm, resulting in

respiratory failure necessitating mechanical ventilation. Resolution of his respiratory symptoms when he was treated with mexiletine, such that he was able to undergo tracheostomy decannulation, suggests that his elevated hemidiaphragm and tracheal diverticulum are incidental and that his recurrent episodes of laryngospasm were due to myotonia. His clinical presentation establishes that sodium channelopathies can cause respiratory distress secondary to laryngospasm and vocal fold motion abnormalities in adulthood.

We suspect that our patient developed a more severe myotonic disorder than his mother did because of additive effects from the pathogenic *CLCN1* variant he inherited from his father. Our patient’s myotonia is characterized by the warm-up phenomenon, which is typically associated with *CLCN1* variants. However, sodium and chloride channelopathies can have overlapping features.¹ Moreover, with chloride channelopathies, patients with the same genetic variant can present with different clinical phenotypes.¹ These variable genotype-phenotype correlations have been attributed to genetic modifiers; incomplete penetrance; and epigenetic, hormonal, or environmental factors.¹ There are other reports of patients with pathogenic *SCN4A* and *CLCN1* variants acting in combination to affect the clinical presentation.²⁻⁵ Thus, our case adds to the growing literature on the potentiating effects of *CLCN1* variants on sodium channel myotonia.

In addition, his muscle biopsy results contribute to the limited literature on histopathologic findings in the non-dystrophic

Figure 3 Pedigree



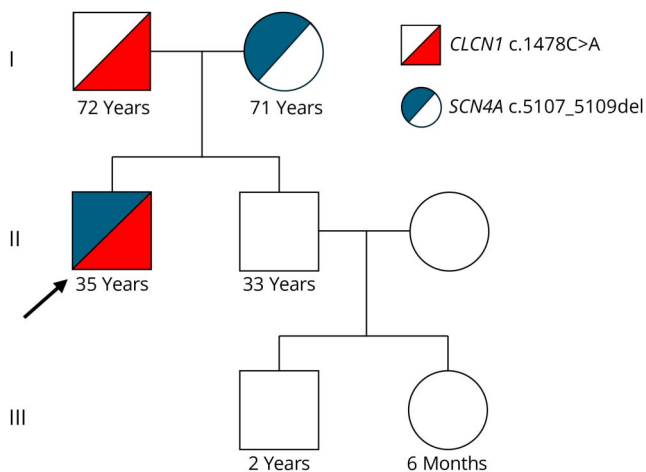

The patient inherited a pathogenic variant in the *CLCN1* gene from his asymptomatic father and a variant of uncertain significance in the *SCN4A* gene from his mother, who has milder clinical and electrographic myotonia. The patient's brother, niece, and nephew are unaffected.

myotonias. In myotonia congenita, the severity of the clinical phenotype can correspond to the degree of abnormalities on muscle biopsy.⁶ We suspect that the striking myofibrillar disorganization with Z-band streaming seen on electron microscopy may reflect the patient's severe clinical and electrographic myotonia.

In summary, in this case report, we describe a 35-year-old man with severe non-dystrophic myotonia complicated by episodes of apnea and laryngospasm secondary to pathogenic *SCN4A* and *CLCN1* variants. For 2 years, our patient was undiagnosed, his recurrent episodes of apnea considered idiopathic. His case should prompt providers to consider a myotonic disorder among the possible causes of recurrent mixed hypoxic and hypercarbic respiratory failure.

Acknowledgment

The authors thank Ms. Christine Lin for help with Figure 2.

Author Contributions

M. Tugizova: drafting/revision of the manuscript for content, including medical writing for content; major role in the acquisition of data; study concept or design; analysis or interpretation of data. M. Margeta: drafting/revision of the manuscript for content, including medical writing for content; major role in the acquisition of data; analysis or interpretation of data. M. Richie: drafting/revision of the manuscript for content, including medical writing for content; major role in the acquisition of data; analysis or interpretation of data.

D. Pet: drafting/revision of the manuscript for content, including medical writing for content; major role in the acquisition of data; analysis or interpretation of data. L. Rosow: drafting/revision of the manuscript for content, including medical writing for content; major role in the acquisition of data; analysis or interpretation of data. M. Terrelonge: drafting/revision of the manuscript for content, including medical writing for content; major role in the acquisition of data; analysis or interpretation of data. J.W. Ralph: drafting/revision of the manuscript for content, including medical writing for content; major role in the acquisition of data; study concept or design; analysis or interpretation of data.

Study Funding

The authors report no targeted funding.

Disclosure

The authors report no relevant disclosures. Go to [Neurology.org/NG](https://www.neurology.org/NG) for full disclosures.

Publication History

Received by *Neurology: Genetics* July 22, 2024. Accepted in final form October 24, 2024. Submitted and externally peer reviewed. The handling editor was Associate Editor Antonella Spinazzola, MD.

References

1. Morales F, Pusch M. An up-to-date overview of the complexity of genotype-phenotype relationships in myotonic channelopathies. *Front Neurol*. 2019;10:1404. doi:10.3389/fneur.2019.01404
2. Kato H, Kokunai Y, Dalle C, et al. A case of non-dystrophic myotonia with concomitant mutations in the *SCN4A* and *CLCN1* genes. *J Neurol Sci*. 2016;369:254-258. doi:10.1016/j.jns.2016.08.030
3. Maggi L, Ravaglia S, Farinato A, et al. Coexistence of *CLCN1* and *SCN4A* mutations in one family suffering from myotonia. *Neurogenetics*. 2017;18(4):219-225. doi:10.1007/s10048-017-0525-5
4. Furby A, Vicart S, Camdessanche JP, et al. Heterozygous *CLCN1* mutations can modulate phenotype in sodium channel myotonia. *Neuromuscul Disord*. 2014;24(11):953-959. doi:10.1016/j.nmd.2014.06.439
5. Vacchiano V, Brugnioni R, Campanale C, et al. Coexistence of *SCN4A* and *CLCN1* mutations in a family with atypical myotonic features: a clinical and functional study. *Exp Neurol*. 2023;362:114342. doi:10.1016/j.expneurol.2023.114342
6. Sokolina NA. Thomsen's myotonia (clinico-morphologic study). *Zh Nevropatol Psikhiatr Im S.S. Korsakova* 1977;77(3):325-331.
7. Skálová D, Zídková J, Vohánka S, et al. *CLCN1* mutations in Czech patients with myotonia congenita, in silico analysis of novel and known mutations in the human dimeric skeletal muscle chloride channel. *PLoS One*. 2013;8(12):e82549. doi:10.1371/journal.pone.0082549
8. Gaitán-peñas H, Armand-Ugón M, Macaya A, Estevez R. *CLCN1* myotonia congenita mutation with a variable pattern of inheritance suggests a novel mechanism of dominant myotonia: short reports. *Muscle Nerve*. 2018;58(1):157-160. doi:10.1002/mus.26098
9. Horie R, Kubota T, Koh J, et al. EF hand-like motif mutations of Nav1.4 C-terminus cause myotonic syndrome by impairing fast inactivation. *Muscle Nerve*. 2020;61(6):808-814. doi:10.1002/mus.26849
10. Pechmann A, Eckenweiler M, Schorling D, Stavropoulou D, Lochmuller H, Kirschner J. De novo variant in *SCN4A* causes neonatal sodium channel myotonia with general muscle stiffness and respiratory failure. *Neuromuscul Disord*. 2019;29(11):907-909. doi:10.1016/j.nmd.2019.09.001
11. Purkey MR, Valika T. A unique presentation and etiology of neonatal paradoxical vocal fold motion. *Int J Pediatr Otorhinolaryngol*. 2019;125:199-200. doi:10.1016/j.ijporl.2019.07.011