UCSF UC San Francisco Previously Published Works

Title

Tracking white matter degeneration in asymptomatic and symptomatic MAPT mutation carriers

Permalink

https://escholarship.org/uc/item/36k2s219

Authors

Chen, Qin Boeve, Bradley F Schwarz, Christopher G <u>et al.</u>

Publication Date

2019-11-01

DOI

10.1016/j.neurobiolaging.2019.08.011

Peer reviewed



HHS Public Access

Neurobiol Aging. Author manuscript; available in PMC 2020 November 01.

Published in final edited form as:

Author manuscript

Neurobiol Aging. 2019 November; 83: 54-62. doi:10.1016/j.neurobiolaging.2019.08.011.

Tracking white matter degeneration in asymptomatic and symptomatic *MAPT* mutation carriers

A full list of authors and affiliations appears at the end of the article.

Abstract

Our aim was to investigate the patterns and trajectories of white matter (WM) diffusion abnormalities in microtubule-associated protein tau (*MAPT*) mutations carriers. We studied 22 *MAPT* mutation carriers (12 asymptomatic, 10 symptomatic) and 20 noncarriers from 8 families, who underwent diffusion tensor imaging (DTI) and a subset (10 asymptomatic, 6 symptomatic *MAPT* mutation carriers, and 10 noncarriers) were followed annually (median = 4 years). Crosssectional and longitudinal changes in mean diffusivity (MD) and fractional anisotropy were analyzed. Asymptomatic *MAPT* mutation carriers had higher MD in entorhinal WM, which propagated to the limbic tracts and frontotemporal projections in the symptomatic stage compared with noncarriers. Reduced fractional anisotropy and increased MD in the entorhinal WM were associated with the proximity to estimated and actual age of symptom onset. The annualized change of entorhinal MD on serial DTI was accelerated in *MAPT* mutation carriers compared with noncarriers. Entorhinal WM diffusion abnormalities precede the symptom onset and track with disease progression in *MAPT* mutation carriers. Our cross-sectional and longitudinal data showed a potential clinical utility for DTI to track neurodegenerative disease progression for *MAPT* mutation carriers in clinical trials.

Keywords

Diffusion tensor image; MAPT; Asymptomatic; Frontotemporal dementia; Longitudinal

1. Introduction

Frontotemporal lobar degeneration (FTLD) is a progressive neurodegenerative disease associated with behavioral and language disorders, executive dysfunction, and impaired social cognition (Bang et al., 2015). About 30%–50% FTLD patients have an autosomal dominant pattern of inheritance (Rohrer and Warren, 2011), with many showing mutations in the microtubule associated protein tau (*MAPT*) gene (Spillantini et al., 1998). Mutations in *MAPT* result in filamentous accumulation of hyperphosphorylated tau in neurons and glia leading to neurodegeneration, atrophy, and white matter (WM) microstructure alterations

^{*}Corresponding author at: Department of Radiology, Mayo Clinic, 200 First Street SW, Rochester, MN 55905, USA. Tel.: 507-284 9770; fax: 507-284 9778. kantarci.kejal@mayo.edu (K. Kantarci).

Disclosure

The authors have no actual or potential conflicts of interest.

Appendix A. Supplementary data

Supplementary data to this article can be found online at https://doi.org/10.1016/j.neurobiolaging.2019.08.011.

years before the onset of clinical symptoms (Bunker et al., 2006; Cash et al., 2018; Dopper et al., 2014; Ingram and Spillantini, 2002; Kantarci et al., 2010). Families with *MAPT* mutations provide a unique opportunity to investigate early disease-burden brain changes and identify biomarkers for tracking disease progression in the context of potential disease-modifying therapies.

Diffusion tensor imaging (DTI) is sensitive to the WM micro-structure alterations, such as loss of myelin and axonal membranes. Loss of WM microstructural integrity on DTI was associated with cerebrospinal fluid biomarkers of tau protein and Braak staging of the neurofibrillary tangle tau pathology in Alzheimer's disease (Bendlin et al., 2012; Kantarci et al., 2017). Damage to WM caused by tau pathology is a frequent observation in postmortem examinations of genetic and sporadic cases of patients with FTLD (Kovacs et al., 2008; Larsson et al., 2000; Sima et al., 1996) and in animals expressing tau mutations (Gotz et al., 2001; Lin et al., 2003). Recently, focal myelin injury was identified as the first manifestation of tauopathy in a tauP301L mouse model (Jackson et al., 2018). Despite the growing literature of DTI findings in patients with FTLD and in asymptomatic carriers of the granulin (GRN) (Pievani et al., 2014) and chromosome 9 open reading frame 72 (C9orf72) mutations (Bertrand et al., 2018), few studies have demonstrated microstructural WM changes in asymptomatic MAPT mutation carriers (Dopper et al., 2014; Jiskoot et al., 2018, 2019; Panman et al., 2019). We hypothesized that DTI measures of WM microstructure occur early in asymptomatic MAPT mutation carriers and the trajectory of DTI changes are associated with the disease progression during longitudinal follow-up.

Our objectives were 1) to determine the DTI abnormalities across all WM regions of interest (ROIs) to distinguishing asymptomatic and symptomatic *MAPT* mutation carriers from noncarriers; 2) to estimate the relationship between diffusion abnormalities and proximity to symptom onset in *MAPT* mutation carriers; 3) to compare the trajectory of DTI changes on serial DTI in *MAPT* mutation carriers compared with noncarriers.

2. Methods

2.1. Participants

Individuals in this study were participants enrolled in the Mayo Alzheimer's Disease Research Center and Longitudinal Evaluation of Familial Frontotemporal Dementia Subjects study at the Mayo Clinic site. Longitudinal Evaluation of Familial Frontotemporal Dementia Subjects is a national multisite study longitudinally investigating the biomarkers of disease progression in familial FTLD mutation carriers. The present study included participants who had screened positive for a mutation in *MAPT* and who were followed at the Mayo Clinic. A cohort of 22 *MAPT* mutation carriers from 8 individual families was enrolled at the baseline. Noncarriers from healthy first-degree relatives of the patients were recruited as a control group after DNA screening (n = 20). Participants were followed prospectively with annual clinical evaluation at the time of magnetic resonance imaging (MRI) examination, including a medical history review, mental status examination, a neurological examination, and a neuropsychological examination. The behavioral neurologist (BB, JGR, NGR, DJ, or DK) who examined all of the participants was blinded to the mutation status. None of the participants fulfilled the exclusion criteria.

Inclusion criteria include the following: 1) participants are eligible for enrollment if they are members of families with a known mutation in *MAPT* and are aged 18 years or older, and preferably above age 30 years; 2) the predominant phenotype in the kindred should be cognitive/behavioral (i.e., kindreds in whom behavioral variant frontotemporal dementia (bvFTD) or primary progressive aphasia is the predominant clinical phenotype among affected relatives is favored over parkinsonism or ALS, although all phenotypes are eligible for enrollment); 3) a reliable informant who personally speaks with or sees that participant at least weekly; 4) participant is sufficiently fluent in English to complete all measures, 5) willing and able to consent to the protocol and undergo yearly evaluations, 6) willing and able to undergo neuropsychological testing (at least at the baseline visit), and 7) no contraindication to MRI.

Exclusion criteria include 1) absence of a known mutation in *MAPT* in the participant or family; 2) presence of a structural brain lesion (e.g., tumor, cortical infarct); 3) presence of another neurologic disorder which could impact findings (e.g., multiple sclerosis); 4) unwillingness to return for follow-up yearly; 5) unwillingness to undergo neuropsychological testing and MRI; and 6) no reliable informant.

2.2. Baseline characteristics

Participants' demographic and clinical characteristics are shown in Table 1. Of the 22 *MAPT* mutation carriers at the baseline, 12 participants had no clinical symptoms and a CDR Dementia Staging Instrument plus NACC FTLD Behavior and Language Domains sum of boxes (CDR plus NACC FTLD-SB) (Knopman et al., 2008) of 0, which we refer to as asymptomatic *MAPT* mutation carriers. The remaining *MAPT* mutation carriers (n = 10) were symptomatic and had a mean CDR plus NACC FTLD-SB score of 11.6 including 5 patients diagnosed with bvFTD, 4 with bvFTD and parkinsonism, and 1 with mild cognitive impairment behavior. The clinical status was based on the key ratings for the assessment team, including the scale, neuropsychological data, the consensus clinical diagnostic assessment (Rascovsky et al., 2011), and the confidence rating. The mutations identified in these symptomatic *MAPT* mutation carriers were as follows: V337M (n = 3), P301L (n = 3), S305N (n = 2), Q336H (n = 1) and N279K mutations (n = 1).

Estimated age of symptom onset was=calculated as the median age at symptom onset among all symptomatic carriers in each family/mutation type based on the clinical history on these families.

2.3. Longitudinal cohort

A subset of participants (n = 29) received at least 2 DTI scans with a total of 100 DTI scans. After quality control measures, we had to exclude 3 symptomatic *MAPT* mutation carriers and 17 DTI scans (8 with a head motion artifact, 7 with failure of image analysis, and 2 with incomplete brain coverage) from further analyses. Finally, 26 participants (10 asymptomatic, 6 symptomatic *MAPT* mutation carriers, and 10 noncarriers) with a total of 83 DTI scans were included in the longitudinal analysis (Supplemental Table 1).

All symptomatic *MAPT* mutation carriers described in this report have undergone clinical genetic testing and therefore they and/or their proxies are aware of their mutation status.

Most of the asymptomatic mutation carriers included in present study had not undergone clinical genetic testing, and therefore they are not aware of their mutation status. Personal identifiers have been excluded to maintain confidentiality. Informed consent, which was approved by the Mayo Institutional Review Board, was obtained from all participants before participation in the studies.

2.4. MRI and DTI scanning

All MRI studies were performed at 3T with an 8-channel phased array head coil (GE Healthcare, Milwaukee, WI, USA). A 3D high-resolution T1-weighted magnetizationprepared rapid gradient echo acquisition was performed with repetition time/echo time/ inversion time = 2300/3/900 msec, flip angle 8°, voxel resolution $1.2 \times 1 \times 1$ mm. A singleshot echo-planar DTI pulse sequence was performed in the axial plane, with repetition time 10,200 msec, in-plane matrix 128×128 , field of view 35 cm. The DTI volumes consisted of 41 diffusion-encoding gradient directions and 5 volumes of nondiffusion T2-weighted images. Parallel imaging with a SENSE factor of 2 was used. The slice thickness was 2.7 mm, corresponding to 2.7-mm isotropic resolution.

2.5. Image analysis

DTI images were initially corrected for subject motion and residual eddy current distortion by affine-registering each volume to the first image volume with no diffusion weighting. Images were skull stripped using a previously published method (Reid et al., 2018). Diffusion tensors were fit for extracted voxels using weighted linear least squares optimization, and maps of fractional anisotropy (FA) and mean diffusivity (MD) images were calculated from the eigenvalues of the tensors using Dipy (Garyfallidis et al., 2014). We performed an ROI-based analysis using the John's Hopkins University (JHU) singlesubject "Eve" DTI atlas (Oishi et al., 2008). Advanced normalization tools–symmetric normalization (ANTs-SyN) version 1.9.y (Avants et al., 2011) was used to nonlinearly register the JHU FA template to each subject's FA image and transform the atlas. We then measured the mean DTI scalar values within each atlas region. Regional values were averaged across the left/right hemispheres and gray matter regions were omitted, leaving 43 WM ROIs for analysis (Supplemental Table 2). The results were displayed on a rendered transparent brain for visualization using MRIcroGL (http://www.mccauslandcenter.sc.edu/ mricrogl/).

2.6. Genetic analysis

Analysis of *MAPT* exons 1, 7, and 9–13 was performed using primers and conditions that were previously reported (Hutton et al., 1998). PCR amplicons were purified using the Multiscreen system (Millipore, Billerica, MA, USA) and then sequenced in both directions using Big Dye chemistry following the manufacturer's protocol (Applied Biosystems, Foster City, CA, USA). Sequence products were purified using the Montage system (Millipore) before being run on an Applied Biosystem 3730 DNA Analyzer. Sequence data were analyzed using either SeqScape (Applied Bio-system) or Sequencher software (Gene Codes, Ann Arbor, MI, USA).

2.7. Statistical analysis

Baseline characteristics were described with means, standard deviations, counts, and proportions. Baseline characteristics were compared among asymptomatic, symptomatic *MAPT* mutation carriers, and noncarriers using logistic mixed effect models for sex and linear mixed effect models for the other variables. These models were adjusted for age at DTI where appropriate, and accounted for within-family correlations. Tukey contrasts based on the mixed models were used for pairwise comparisons for continuous variables.

The weighted median of the tract-based MD and FA values derived from WM JHU atlas ROIs combining the right and left hemispheric regions were determined. Because age influences DTI measures, we used the data from the noncarriers to estimate the age effects on DTI measures and adjusted the MD and FA values in the *MAPT* mutation carriers for age. Predicted probabilities accounting for family mutation was used to calculate the estimates area under the receiver operating characteristics curves (AUROC) for each ROI to distinguish the *MAPT* mutation carriers from noncarriers. The DTI values from the asymptomatic and symptomatic *MAPT* carriers were compared with noncarriers, and ranked according to AUROC values. Because we were conducting comparisons in 43 different ROIs, we adjusted for multiple comparisons to control the familywise error rate. Significant after correction for multiple comparisons were displayed on a rendered single-participant transparent brain for visualization (Fig. 1).

The association between DTI values and time to expected age of onset and time past age of onset was tested using multiple linear regression analysis after adjusting for age. We tested interactions between time from symptom onset and groups in FA and MD in these models. A significant interaction would produce a change in the estimated slopes at the time of symptom onset.

To assess the longitudinal DTI abnormalities, we modeled DTI metrics from each individual time-point to estimate annualized rate of change in FA and MD. The annual changes in FA and MD over time were modeled to compare *MAPT* mutation carriers to noncarriers using linear mixed-effect models with random subject-specific intercepts and slopes, while accounting for within-family correlations. Owing to the small sample size of this group, we only analyzed regions that showed abnormal FA and MD values in the cross-sectional analysis in asymptomatic *MAPT* mutation carriers. We coded group (noncarriers, asymptomatic, or symptomatic) using dummy variables with noncarrier as the reference, and included two-way interactions for group × age at MRI scan.

3. Results

3.1. Characteristics of participants

Characteristics of participants in each group at the baseline are listed in Table 1. The *MAPT* mutation carriers and noncarriers did not differ in sex and level of education. The asymptomatic *MAPT* mutation carriers were significantly younger than symptomatic *MAPT* mutation carriers (p < 0.001) and noncarriers (p = 0.03). Therefore, all cross-sectional analyses on the DTI data were adjusted for age. As expected, symptomatic *MAPT* mutation carriers scored lower on the Mini-Mental State Examinations and had a higher score (i.e.,

more abnormal) on CDR plus NACC FTLD-SB than asymptomatic *MAPT* mutation carriers and noncarriers. In the longitudinal cohort, there were no differences in sex and level of education across 3 groups at the baseline; however, asymptomatic *MAPT* mutation carriers were younger than symptomatic *MAPT* mutation carriers (p = 0.01) and noncarriers (p = 0.02). The symptomatic *MAPT* mutation carriers had more DTI scans compared with noncarriers (p = 0.03), but there were no differences in follow-up time range among the 3 groups.

The median follow-up time was 4 years (range 1–5 years) for the asymptomatic *MAPT* mutation carriers, 3 years (range 2–4 years) for the symptomatic *MAPT* mutation carriers, and 4 years (range 2–5 years) for the noncarriers. There were 2 asymptomatic *MAPT* mutation carriers from the same family, with a N279K mutation, who transitioned from asymptomatic to symptomatic during follow-up. Both patients were diagnosed with mild cognitive impairment behavior according to the consensus criteria (Rascovsky et al., 2011).

3.2. Cross-sectional regional WM change

On average, there were no differences in left and right hemispheric WM tract FA values (p = 0.18), but the hemispheric MD was higher on the right than the left side (p = 0.01) in *MAPT* mutation carriers at the baseline. However, for practicality, we averaged right and left hemispheric DTI measurements. We ranked the 43 JHU-atlas ROIs according to the AUROC for distinguishing asymptomatic and symptomatic *MAPT* mutation carriers from noncarriers using baseline MD and FA values (Supplemental Fig. 1A and B).

3.2.1. Asymptomatic MAPT mutation carriers versus noncarriers—The MD

values in the entorhinal WM were higher in the asymptomatic *MAPT* mutation carriers compared with the noncarriers after adjusting for age and correcting for multiple comparisons (p = 0.01). There were no differences in FA values from any of the ROIs between asymptomatic *MAPT* mutation carriers and noncarriers (Fig. 1).

3.2.2. Symptomatic MAPT mutation carriers versus noncarriers—In

symptomatic *MAPT* mutation carriers, MD was higher in a number of ROIs compared with noncarriers after applying FDR correction for multiple comparisons, including the WM connections of the limbic system network (entorhinal WM, fornix, uncinate fasciculus, cingulum, corpus callosum), as well as the subcortical WM in the temporal lobe (inferior and superior temporal WM, middle temporal WM) and frontal lobe (superior frontal WM, gyrus rectus WM, medial and lateral fronto-orbital WM), and the connections of frontal and occipital lobes (inferior fronto-occipital fasciculus, sagittal stratum, precuneus, and cuneus WM) and the corticospinal tracts (anterior and superior corona radiata, internal capsule anterior limb). The number of ROIs with lower FA in symptomatic *MAPT* mutation carriers compared with noncarriers was similar but lower than the number of ROIs showing increased MD, which also included the limbic system network (fornix, entorhinal WM, cingulum, corpus callosum), the subcortical WM in the temporal lobe (middle and inferior temporal WM) and the frontal lobe (superior and middle frontal WM, middle and lateral fronto-orbital WM) and the connections of frontal and occipital lobes (sagittal stratum, precuneus, and cuneus WM) and the connections of frontal and occipital lobe (sugerior and middle frontal WM, middle and lateral fronto-orbital WM) and the connections of frontal and occipital lobes (sagittal stratum, precuneus, and cuneus WM) (Fig. 1).

3.3. Relationship with proximity to symptom onset

Median age at symptom onset in the 8 families ranged from 30 to 67 years at the baseline. The median of estimated proximity to symptom onset was -6 years (range -24 to 0 years) in asymptomatic *MAPT* mutation carriers, and the median of actual proximity to symptom onset was 8 years (range 1-27 years) in symptomatic *MAPT* mutation carriers (Supplemental Table 3).

3.3.1. MAPT mutation carriers—Because we found DTI alterations only in the entorhinal WM ROI in asymptomatic *MAPT* carriers, an association between the estimated or actual proximity to symptom onset and DTI metrics from entorhinal WM was analyzed (Fig. 2). The FA declined as the ages of *MAPT* mutation carriers approached the estimated age of symptom onset and passed actual age at the symptom onset (p < 0.001).

3.3.2. Symptomatic versus asymptomatic *MAPT* mutation carriers—There were no differences between the slopes of entorhinal WM FA in asymptomatic and symptomatic *MAPT* mutation carriers on multiple regression analysis (p = 0.23). On the contrary, the slope in symptomatic *MAPT* mutation carriers was significantly steeper than in asymptomatic carriers (p = 0.02), and MD increased as the ages of *MAPT* mutation carriers passed the actual age at the symptom onset (p = 0.004) (Table 2).

3.4. Longitudinal entorhinal WM change

Because we found DTI alterations only in the entorhinal WM ROI in asymptomatic *MAPT* mutation carriers, we compared groupwise rates of DTI metrics in entorhinal WM between the all *MAPT* mutation carriers and noncarriers due to the small sample size. The results of linear mixed-effects models are summarized in Table 3. Fig. 3 shows that the trajectories of MD in entorhinal WM increased faster with aging in *MAPT* mutation carriers compared with noncarriers in the mixed-effect models (p = 0.002). The difference in the decline of FA in the entorhinal WM between *MAPT* mutation carriers and noncarriers did not reach statistical significance (p = 0.06).

Table 4 shows the groupwise rates of DTI metrics in entorhinal WM among 3 groups. The trajectories of MD in entorhinal WM increased faster with aging in symptomatic *MAPT* mutation carriers compared with noncarriers in the mixed-effect models (p < 0.001). The difference in the rates of annual change MD in the entorhinal WM between asymptomatic *MAPT* mutation carriers and noncarriers did not reach statistical significance (p = 0.18). No difference of the rates of annual change FA in entorhinal WM is observed in asymptomatic and symptomatic *MAPT* mutation carriers compared with noncarriers.

4. Discussion

In this study, we examined the cross-sectional and longitudinal DTI abnormalities in asymptomatic and symptomatic *MAPT* mutation carriers. Our main findings are 1) elevated MD in the entorhinal WM is present as early as the asymptomatic stage in *MAPT* mutation carriers; 2) the WM degeneration extends to the limbic tracts and the frontotemporal lobe WM in the symptomatic stage; 3) higher MD and lower FA in the entorhinal WM are

associated with the proximity to the estimated and actual age of symptom onset; and 4) longitudinal increase of MD in the entorhinal WM accelerates with aging in *MAPT* mutation carriers compared with noncarriers.

The WM alterations on DTI can be linked to a variety of degenerative changes in the WM of *MAPT* mutation carriers. Progressive accumulation of hyperphosphorylated tau in neurons and glia caused by the *MAPT* mutation can impair the neuronal and axonal transport (Coleman, 2005; McAleese et al., 2017), and initiate a degenerative loss of axons and associated demyelination in FTLD (Adalbert et al., 2018). Furthermore, WM tau pathology were also observed in postmortem studies of *MAPT* mutation carriers (Sima et al., 1996), sporadic FTLD patients (Kovacs et al., 2008; Larsson et al., 2000), and animals expressing mutant tau (Gotz et al., 2001; Lin et al., 2003), even in the asymptomatic stage (Ling et al., 2016), indicating that WM degeneration occurs early and is a significant component of pathophysiology in *MAPT* mutation carriers.

In the present study, DTI findings in asymptomatic *MAPT* mutation carriers compared with noncarriers revealed higher MD in the entorhinal WM, which harbors the perforant pathway connecting the hippocampus and the entorhinal cortex. This early entorhinal WM involvement is concordant with the pattern of gray matter atrophy predominantly involving anteromedial temporal lobe in *MAPT* mutation carriers (Rohrer et al., 2015) and FTD patients (Fumagalli et al., 2018; Whitwell and Josephs, 2012). Entorhinal cortex is affected heavily with the tau pathology and subsequent atrophy, with a volume loss of about 28% in FTD patients compared with controls (Laakso et al., 2000). However, it is not yet clear if the entorhinal WM diffusion abnormalities are due to the Wallerian degeneration secondary to the cortical tau pathology or to the tau pathology observed in the WM. Pathologic correlation would be needed to determine the underlying pathophysiology of these WM changes in *MAPT* mutation carriers.

Previous cross-sectional studies have demonstrated reduced FA and increased diffusivity in bilateral uncinate fasciculus in asymptomatic *MAPT* mutation carriers (Dopper et al., 2014; Jiskoot et al., 2018). Furthermore, lower FA in uncinate fasciculus and other WM tracts were present 2 years before symptom onset in converters with *MAPT* and *GRN* mutations, whereas no difference in FA was found between asymptomatic *MAPT* mutation carriers who remained asymptomatic and noncarriers (Jiskoot et al., 2019). In the present study, we found diffusivity changes in the uncinate fasciculus only in symptomatic *MAPT* mutation carriers, while we did not find an alteration in diffusivity in the asymptomatic *MAPT* mutation carriers in this tract. On the other hand, MD was higher in the entorhinal WM in asymptomatic *MAPT* mutation carriers. This discrepancy may be related with region specific involvement at the different time windows during the disease process. It is possible that uncinate fasciculus may be involved right before conversion to symptomatic disease as demonstrated by Jiskoot et al., and many of the asymptomatic *MAPT* mutation carriers we studied may not have reached that stage. However, our findings in symptomatic *MAPT* mutation carriers we

The DTI findings in symptomatic *MAPT* mutation carriers compared with noncarriers revealed a pattern of increased MD and reduced FA primarily involving the WM connections

of the limbic system network. Except for the entorhinal WM, increased MD was also observed in the fornix, which primarily carries the efferent projections from neurons of the hippocampus and from the subiculum to the subcortical gray matter and back; the uncinate fasciculus, which connects the anterior temporal lobe with the inferior frontal gyrus and the base of the frontal lobe; the cingulum tract, which carries hippocampal projections to the medial parietal lobe; the corpus callosum, which is the major commissure integrating the 2 hemispheres; the inferior fronto-occipital fasciculus, which connects the frontal and occipital lobes with some branches also terminating in the parietal and temporal lobes. This pattern of DTI alterations involving the limbic pathways connecting the anterio-medial temporal lobe to the subcortical gray matter, from temporal lobe to basal portion of frontal lobe and from frontal lobe, is consistent with most of the DTI studies in patients with FTLD (Bertrand et al., 2018; Dopper et al., 2014; Elahi et al., 2017; Frings et al., 2014; Kassubek et al., 2018; Mahoney et al., 2015; Pievani et al., 2014; Whitwell et al., 2010).

We found an association between the entorhinal WM diffusion abnormalities and the proximity to symptom onset, characterized by decreasing FA and increasing MD as the participants approached the estimated age of onset that continued with a similar trend after passing the actual age of onset in the symptomatic group. Furthermore, with a median 4 years of follow-up, our longitudinal data provided information on annualized rates of change in DTI metrics, indicating that the annualized rates of increase in entorhinal WM MD in MAPT mutation carriers was faster than noncarriers. These findings demonstrated that the loss of WM integrity related to neurodegeneration occurred years before symptom onset and progressed over time in *MAPT* mutation carriers. A similar pattern of diffusion abnormality was reported in converters with MAPT and GRN mutations, demonstrating longitudinal decline of FA in uncinate fasciculus, genu and posterior corpus callosum, forceps minor, and superior longitudinal fasciculus (Jiskoot et al., 2019). Increasing MD and decreasing FA were also found in animal models of tauP301L mutations, along with the WM pathology. Increased diffusivity and lower FA were detected in the WM during the early stages preceding severe tauopathy, and got worse with a "disorganized" pattern of myelinated fiber arrangement with enlarged interaxonal spaces in the later stage (Jackson et al., 2018; Sahara et al., 2014).

The association of entorhinal MD with proximity to symptom onset was mainly driven by the symptomatic *MAPT* mutation carriers. A possible explanation is that entorhinal WM integrity was already impaired before symptom onset, but accelerated after clinical symptom onset. This is supported by our cross-sectional findings of higher MD in the entorhinal WM of asymptomatic *MAPT* mutation carriers compared with noncarriers. The accelerated increase of entorhinal MD was also noted in our 2 asymptomatic *MAPT* mutation carriers after they progressed to the symptomatic stage (Fig. 3).

MD was more sensitive than FA in detecting the longitudinal diffusion abnormalities in the asymptomatic and symptomatic stages, correlating with the disease progression in *MAPT* mutation carriers as they aged. These differences may in part be explained by variations in underlying pathological findings with disease progression. Elevation of MD in the asymptomatic stage and accelerating during the symptomatic stage may be related to the astrogliosis, laminar spongiosis (Sima et al., 1996) and micro-vacuolization (Mann et al.,

1993) that would lead to an increase in free water in the extracellular space observed in *MAPT* mutation carriers during early stages of pathologic involvement. On the other hand, the consistent decline in FA may be due to a gradual loss of WM organization because of deafferentation in the projections from the ventral frontal and temporal lobe throughout disease progression, which may be linked to the neurodegenerative changes in the gray matter. FA could also be influenced by crossing fibers more than MD, which may have limited the sensitivity of FA to detect subtle WM degeneration (Jeurissen et al., 2013).

In our longitudinal cohort, we observed that 3 symptomatic carriers of the V337M *MAPT* mutation, from the same family, with disease duration up to 31 years had relatively lower MD values in entorhinal WM than symptomatic carriers of the S305N *MAPT* mutation with even shorter disease duration. Interestingly, the unusually delayed symptom onset and long duration was reported in another FTLD family with V337M mutation (Domoto-Reilly et al., 2017). Further studies are needed to fully characterize the WM abnormality and heterogeneous clinical presentation across different mutation types.

Limitations of our study include a small sample size and the unbalanced representation of MAPT families in carrier and noncarrier groups. Larger cohorts of asymptomatic MAPT mutation carriers are needed to longitudinally follow and establish the patterns of WM diffusion changes in specific tracts. Furthermore, the right hemispheric WM tracts had higher MD than the left but no difference in FA values in MAPT mutation carriers. Whether this asymmetry observed in this sample is generalizable to other samples need to be clarified in larger data sets. In addition, DTI remains an indirect measure of WM integrity. Although different DTI metrics may reflect different processes, linking them to specific pathologies remains challenging. Further studies are needed to characterize and compare the trajectory of change across different FTLD mutations, such as GRN and C9orf72 mutations. Multishell DTI that enable measurements of neurite orientation dispersion and density imaging (Zhang et al., 2012) and multitissue constrained spherical deconvolution (Jeurissen et al., 2014) may address more specific characterization of tissue microstructure in MAPT mutation carriers than conventional DTI in future studies. Because heterogeneity was a common feature in symptom onset across different MAPT mutations/families and within the same family, future studies by tracking the trajectory of DTI alteration in MAPT mutation carriers with respect to the actual time of symptom onset during a longitudinal evaluation would provide more information.

5. Conclusions

In summary, we have demonstrated that DTI measures of WM microstructure appear sensitive to the earliest entorhinal WM changes in asymptomatic *MAPT* mutation carriers, which propagate to the limbic connections and temporofrontal projections in symptomatic *MAPT* mutation carriers. The DTI metrics in the entorhinal WM were also associated with the proximity to symptom onset and the disease progression. Our cross-sectional and longitudinal data showed a potential clinical utility for DTI to track neurodegenerative disease progression for *MAPT* mutation carriers in clinical trials. Future work is needed to confirm the sensitivity and reliability of DTI measurement in individual subjects.

Supplementary Material

Refer to Web version on PubMed Central for supplementary material.

Authors

Qin Chen^{a,b}, Bradley F. Boeve^c, Christopher G. Schwarz^b, Robert Reid^b, Nirubol Tosakulwong^d, Timothy G. Lesnick^d, Jessica Bove^e, Patrick Brannelly^f, Danielle Brushaber^d, Giovanni Coppola^g, Christina Dheel^c, Bradford C. Dickerson^h, Susan Dickinsonⁱ, Kelley Faber^j, Julie Fields^k, Jamie Fong^l, Tatiana Foroud^j, Leah Forsberg^c, Ralitza H. Gavrilova^c, Debra Gearhart^c, Nupur Ghoshal^m, Jill Goldmanⁿ, Jonathan Graff-Radford^c, Neill R. Graff-Radford^o, Murray Grossman^e, Dana Haley^o, Hilary W. Heuer^I, Ging-Yuek R. Hsiung^p, Edward Hueyⁿ, David J. Irwin^e, Clifford R. Jack^b, David T. Jones^c, Lynne Jones^q, Anna M. Karydas^I, David S. Knopman^c, John Kornak^r, Joel Kramer^I, Walter Kremers^d, Walter A. Kukull^s, Maria Lapid^k, Diane Lucente^h, Codrin Lungu^t, Ian R.A. Mackenzie^u, Masood Manoochehriⁿ, Scott McGinnis^h, Bruce L. Miller^I, Rodney Pearlman^v, Leonard Petrucelli^w, Madeline Potter^j, Rosa Rademakers^w, Eliana M. Ramos^g, Katherine P. Rankin^l, Katya Rascovsky^e, Pheth Sengdy^p, Leslie Shaw^x, Jeremy Syrjanen^d, Nadine Tattonⁱ, Joanne Taylor^I, Arthur W. Toga^y, John Trojanowski^x, Sandra Weintraub^z, Bonnie Wong^h, Adam L. Boxer^I, Howie Rosen^I, Zbigniew Wszolek^o, Kejal Kantarci^{b,*} **LEFFTDS Consortium**

Affiliations

^aDepartment of Neurology, West China Hospital of Sichuan University, Chengdu, Sichuan, China

^bDepartment of Radiology, Mayo Clinic, Rochester, MN, USA

^cDepartment of Neurology, Mayo Clinic, Rochester, MN, USA

^dDepartment of Health Sciences Research, Mayo Clinic, Rochester, MN, USA

^eDepartment of Neurology, Perelman School of Medicine, University of Pennsylvania, Philadelphia, PA, USA

^tTau Consortium, Rainwater Charitable Foundation, Fort Worth, TX, USA

^gDepartment of Psychiatry and Biobehavioral Sciences, University of California, Los Angeles, Los Angeles, CA, USA

^hDepartment of Neurology, Frontotemporal Disorders Unit, Massachusetts General Hospital, Harvard University, Boston, MA, USA

ⁱAssociation for Frontotemporal Degeneration, Radnor, PA, USA

^jNational Cell Repository for Alzheimer's Disease (NCRAD), Indiana University, Indianapolis, IN, USA

^kDepartment of Psychiatry and Psychology, Mayo Clinic, Rochester, MN, USA

^IDepartment of Neurology, Memory and Aging Center, University of California, San Francisco, San Francisco, CA, USA

^mDepartments of Neurology and Psychiatry, Washington University School of Medicine, St. Louis, MO, USA

ⁿDepartment of Neurology, Columbia University, New York, NY, USA

^oDepartment of Neurology, Mayo Clinic, Jacksonville, FL, USA

^pDivision of Neurology, Department of Medicine, University of British Columbia, Vancouver, British Columbia, Canada

^qDepartment of Radiology, Washington University School of Medicine, Washington University, St. Louis, MO, USA

^rDepartment of Epidemiology and Biostatistics, University of California, San Francisco, San Francisco, CA, USA

^sNational Alzheimer Coordinating Center (NACC), University of Washington, Seattle, WA, USA

^tNational Institute of Neurological Disorders and Stroke (NINDS), Bethesda, MD, USA

^uDepartment of Pathology and Laboratory Medicine, University of British Columbia, Vancouver, British Columbia, Canada

^vBluefield Project, San Francisco, CA, USA

"Department of Neurosciences, Mayo Clinic, Jacksonville, FL, USA

^xDepartment of Pathology and Laboratory Medicine, Perelman School of Medicine, University of Pennsylvania, Philadelphia, PA, USA

^yDepartments of Ophthalmology, Neurology, Psychiatry and the Behavioral Sciences, Laboratory of Neuroimaging (LONI), USC, Los Angeles, CA, USA

^zDepartment of Neurology, Feinberg School of Medicine, Northwestern University, Chicago, IL, USA

Acknowledgements

The authors extend our appreciation to Drs. John Hsiao and Dallas Anderson from the National Institute on Aging, Dr. Marg Sutherland from the National Institute of Neurological Disorders and Stroke, the staff of all centers, and particularly to our patients and their families for their participation in this protocol.

This work is supported by the National Institutes of Health (NIH) grants U01 AG045390, U54 NS092089, U24 AG021886, U01 AG016976 and R01 AG 40042.

References

Adalbert R, Milde S, Durrant C, Ando K, Stygelbout V, Yilmaz Z, Gould S, Brion JP, Coleman MP, 2018 Interaction between a MAPT variant causing frontotemporal dementia and mutant APP affects axonal transport. Neurobiol. Aging 68, 68–75. [PubMed: 29729423]

- Avants BB, Tustison NJ, Song G, Cook PA, Klein A, Gee JC, 2011 A reproducible evaluation of ANTs similarity metric performance in brain image registration. Neuroimage 54, 2033–2044. [PubMed: 20851191]
- Bang J, Spina S, Miller BL, 2015 Frontotemporal dementia. Lancet 386,1672–1682. [PubMed: 26595641]
- Bendlin BB, Carlsson CM, Johnson SC, Zetterberg H, Blennow K, Willette AA, Okonkwo OC, Sodhi A, Ries ML, Birdsill AC, Alexander AL, Rowley HA, Puglielli L, Asthana S, Sager MA, 2012 CSF T-Tau/Abeta42 predicts white matter microstructure in healthy adults at risk for Alzheimer's disease. PLoS One 7, e37720. [PubMed: 22701578]
- Bertrand A, Wen J, Rinaldi D, Houot M, Sayah S, Camuzat A, Fournier C, Fontanella S, Routier A, Couratier P, Pasquier F, Habert MO, Hannequin D, Martinaud O, Caroppo P, Levy R, Dubois B, Brice A, Durrleman S, Colliot O, Le Ber I, Predict to Prevent Frontotemporal Lobar, D., Amyotrophic Lateral Sclerosis Study, G., 2018 Early cognitive, structural, and microstructural changes in presymptomatic C9orf72 carriers younger than 40 years. JAMA Neurol. 75, 236–245. [PubMed: 29197216]
- Bunker JM, Kamath K, Wilson L, Jordan MA, Feinstein SC, 2006 FTDP-17 mutations compromise the ability of tau to regulate microtubule dynamics in cells. J. Biol. Chem 281, 11856–11863. [PubMed: 16495230]
- Cash DM, Bocchetta M, Thomas DL, Dick KM, van Swieten JC, Borroni B, Galimberti D, Masellis M, Tartaglia MC, Rowe JB, Graff C, Tagliavini F, Frisoni GB, Laforce R Jr., Finger E, de Mendonca A, Sorbi S, Rossor MN, Ourselin S, Rohrer JD, Genetic Ftd Initiative G, 2018 Patterns of gray matter atrophy in genetic frontotemporal dementia: results from the GENFI study. Neurobiol. Aging 62, 191–196. [PubMed: 29172163]
- Coleman M, 2005 Axon degeneration mechanisms: commonality amid diversity. Nat. Rev. Neurosci 6, 889–898. [PubMed: 16224497]
- Domoto-Reilly K, Davis MY, Keene CD, Bird TD, 2017 Unusually long duration and delayed penetrance in a family with FTD and mutation in MAPT (V337M). Am. J. Med. Genet. B Neuropsychiatr. Genet 174, 70–74. [PubMed: 26990251]
- Dopper EG, Rombouts SA, Jiskoot LC, den Heijer T, de Graaf JR, de Koning I, Hammerschlag AR, Seelaar H, Seeley WW, Veer IM, van Buchem MA, Rizzu P, van Swieten JC, 2014 Structural and functional brain connectivity in presymptomatic familial frontotemporal dementia. Neurology 83, e19–e26. [PubMed: 25002573]
- Elahi FM, Marx G, Cobigo Y, Staffaroni AM, Kornak J, Tosun D, Boxer AL, Kramer JH, Miller BL, Rosen HJ, 2017 Longitudinal white matter change in frontotemporal dementia subtypes and sporadic late onset Alzheimer's disease. Neuroimage Clin. 16, 595–603. [PubMed: 28975068]
- Frings L, Yew B, Flanagan E, Lam BY, Hull M, Huppertz HJ, Hodges JR, Hornberger M, 2014 Longitudinal grey and white matter changes in fronto-temporal dementia and Alzheimer's disease. PLoS One 9, e90814. [PubMed: 24595028]
- Fumagalli GG, Basilico P, Arighi A, Bocchetta M, Dick KM, Cash DM, Harding S, Mercurio M, Fenoglio C, Pietroboni AM, Ghezzi L, van Swieten J, Borroni B, de Mendonca A, Masellis M, Tartaglia MC, Rowe JB, Graff C, Tagliavini F, Frisoni GB, Laforce R Jr., Finger E, Sorbi S, Scarpini E, Rohrer JD, Galimberti D, Genetic FTDI, 2018 Distinct patterns of brain atrophy in Genetic Frontotemporal Dementia Initiative (GENFI) cohort revealed by visual rating scales. Alzheimers Res. Ther 10, 46. [PubMed: 29793546]
- Garyfallidis E, Brett M, Amirbekian B, Rokem A, van der Walt S, Descoteaux M, Nimmo-Smith I, Dipy C, 2014 Dipy, a library for the analysis of diffusion MRI data. Front Neuroinform. 8, 8. [PubMed: 24600385]
- Gotz J, Chen F, Barmettler R, Nitsch RM, 2001 Tau filament formation in transgenic mice expressing P301L tau. J. Biol. Chem 276, 529–534. [PubMed: 11013246]
- Hutton M, Lendon CL, Rizzu P, Baker M, Froelich S, Houlden H, Pickering-Brown S, Chakraverty S, Isaacs A, Grover A, Hackett J, Adamson J, Lincoln S, Dickson D, Davies P, Petersen RC, Stevens M, de Graaff E, Wauters E, van Baren J, Hillebrand M, Joosse M, Kwon JM, Nowotny P, Che LK, Norton J, Morris JC, Reed LA, Trojanowski J, Basun H, Lannfelt L, Neystat M, Fahn S, Dark F, Tannenberg T, Dodd PR, Hayward N, Kwok JB, Schofield PR, Andreadis A, Snowden J, Craufurd D, Neary D, Owen F, Oostra BA, Hardy J, Goate A, van Swieten J, Mann D, Lynch T, Heutink P,

1998 Association of missense and 5'-splice-site mutations in tau with the inherited dementia FTDP-17. Nature 393, 702–705. [PubMed: 9641683]

- Ingram EM, Spillantini MG, 2002 Tau gene mutations: dissecting the pathogenesis of FTDP-17. Trends Mol. Med 8, 555–562. [PubMed: 12470988]
- Jackson J, Bianco G, Rosa AO, Cowan K, Bond P, Anichtchik O, Fern R, 2018 White matter tauopathy: transient functional loss and novel myelin remodeling. Glia 66, 813–827. [PubMed: 29315804]
- Jeurissen B, Leemans A, Tournier JD, Jones DK, Sijbers J, 2013 Investigating the prevalence of complex fiber configurations in white matter tissue with diffusion magnetic resonance imaging. Hum. Brain Mapp 34, 2747–2766. [PubMed: 22611035]
- Jeurissen B, Tournier JD, Dhollander T, Connelly A, Sijbers J, 2014 Multi-tissue constrained spherical deconvolution for improved analysis of multi-shell diffusion MRI data. Neuroimage 103, 411–426. [PubMed: 25109526]
- Jiskoot LC, Bocchetta M, Nicholas JM, Cash DM, Thomas D, Modat M, Ourselin S, Rombouts S, Dopper EGP, Meeter LH, Panman JL, van Minkelen R, van der Ende EL, Donker Kaat L, Pijnenburg YAL, Borroni B, Galimberti D, Masellis M, Tartaglia MC, Rowe J, Graff C, Tagliavini F, Frisoni GB, Laforce R Jr., Finger E, de Mendonca A, Sorbi S, Genetic Frontotemporal dementia, I., Papma JM, van Swieten JC, Rohrer JD, 2018 Presymptomatic white matter integrity loss in familial frontotemporal dementia in the GENFI cohort: a cross-sectional diffusion tensor imaging study. Ann. Clin. Transl. Neurol 5, 1025–1036. [PubMed: 30250860]
- Jiskoot LC, Panman JL, Meeter LH, Dopper EGP, Donker Kaat L, Franzen S, van der Ende EL, van Minkelen R, Rombouts S, Papma JM, van Swieten JC, 2019 Longitudinal multimodal MRI as prognostic and diagnostic biomarker in presymptomatic familial frontotemporal dementia. Brain 142, 193–208. [PubMed: 30508042]
- Kantarci K, Boeve BF, Wszolek ZK, Rademakers R, Whitwell JL, Baker MC, Senjem ML, Samikoglu AR, Knopman DS, Petersen RC, Jack CR Jr., 2010 MRS in presymptomatic MAPT mutation carriers: a potential biomarker for tau-mediated pathology. Neurology 75, 771–778. [PubMed: 20805522]
- Kantarci K, Murray ME, Schwarz CG, Reid RI, Przybelski SA, Lesnick T, Zuk SM, Raman MR, Senjem ML, Gunter JL, Boeve BF, Knopman DS, Parisi JE, Petersen RC, Jack CR Jr., Dickson DW, 2017 White-matter integrity on DTI and the pathologic staging of Alzheimer's disease. Neurobiol. Aging 56, 172–179. [PubMed: 28552181]
- Kassubek J, Muller HP, Del Tredici K, Hornberger M, Schroeter ML, Muller K, Anderl-Straub S, Uttner I, Grossman M, Braak H, Hodges JR, Piguet O, Otto M, Ludolph AC, 2018 Longitudinal diffusion tensor imaging resembles patterns of pathology progression in behavioral variant frontotemporal dementia (bvFTD). Front Aging Neurosci. 10, 47. [PubMed: 29559904]
- Knopman DS, Kramer JH, Boeve BF, Caselli RJ, Graff-Radford NR, Mendez MF, Miller BL, Mercaldo N, 2008 Development of methodology for conducting clinical trials in frontotemporal lobar degeneration. Brain 131 (Pt 11), 2957–2968. [PubMed: 18829698]
- Kovacs GG, Majtenyi K, Spina S, Murrell JR, Gelpi E, Hoftberger R, Fraser G, Crowther RA, Goedert M, Budka H, Ghetti B, 2008 White matter tauopathy with globular glial inclusions: a distinct sporadic frontotemporal lobar degeneration. J. Neuropathol. Exp. Neurol 67, 963–975. [PubMed: 18800011]
- Laakso MP, Frisoni GB, Kononen M, Mikkonen M, Beltramello A, Geroldi C, Bianchetti A, Trabucchi M, Soininen H, Aronen HJ, 2000 Hippocampus and entorhinal cortex in frontotemporal dementia and Alzheimer's disease: a morphometric MRI study. Biol. Psychiatry 47, 1056–1063. [PubMed: 10862805]
- Larsson E, Passant U, Sundgren PC, Englund E, Brun A, Lindgren A, Gustafson L, 2000 Magnetic resonance imaging and histopathology in dementia, clinically of frontotemporal type. Dement. Geriatr. Cogn. Disord 11, 123–134. [PubMed: 10765042]
- Lin WL, Lewis J, Yen SH, Hutton M, Dickson DW, 2003 Filamentous tau in oligodendrocytes and astrocytes of transgenic mice expressing the human tau isoform with the P301L mutation. Am. J. Pathol 162, 213–218. [PubMed: 12507904]

- Ling H, Kovacs GG, Vonsattel JP, Davey K, Mok KY, Hardy J, Morris HR, Warner TT, Holton JL, Revesz T, 2016 Astrogliopathy predominates the earliest stage of corticobasal degeneration pathology. Brain 139 (Pt 12), 3237–3252. [PubMed: 27797812]
- Mahoney CJ, Simpson IJ, Nicholas JM, Fletcher PD, Downey LE, Golden HL, Clark CN, Schmitz N, Rohrer JD, Schott JM, Zhang H, Ourselin S, Warren JD, Fox NC, 2015 Longitudinal diffusion tensor imaging in fronto-temporal dementia. Ann. Neurol 77, 33–46. [PubMed: 25363208]
- Mann DM, South PW, Snowden JS, Neary D, 1993 Dementia of frontal lobe type: neuropathology and immunohistochemistry. J. Neurol. Neurosurg. Psychiatry 56, 605–614. [PubMed: 8509772]
- McAleese KE, Walker L, Graham S, Moya ELJ, Johnson M, Erskine D, Colloby SJ, Dey M, Martin-Ruiz C, Taylor JP, Thomas AJ, McKeith IG, De Carli C, Attems J, 2017 Parietal white matter lesions in Alzheimer's disease are associated with cortical neurodegenerative pathology, but not with small vessel disease. Acta Neuropathol. 134, 459–473. [PubMed: 28638989]
- Oishi K, Zilles K, Amunts K, Faria A, Jiang H, Li X, Akhter K, Hua K, Woods R, Toga AW, Pike GB, Rosa-Neto P, Evans A, Zhang J, Huang H, Miller MI, van Zijl PC, Mazziotta J, Mori S, 2008 Human brain white matter atlas: identification and assignment of common anatomical structures in superficial white matter. Neuroimage 43, 447–457. [PubMed: 18692144]
- Panman JL, Jiskoot LC, Bouts M, Meeter LHH, van der Ende EL, Poos JM, Feis RA, Kievit AJA, van Minkelen R, Dopper EGP, Rombouts S, van Swieten JC, Papma JM, 2019 Gray and white matter changes in presymptomatic genetic frontotemporal dementia: a longitudinal MRI study. Neurobiol. Aging 76, 115–124. [PubMed: 30711674]
- Pievani M, Paternico D, Benussi L, Binetti G, Orlandini A, Cobelli M, Magnaldi S, Ghidoni R, Frisoni GB, 2014 Pattern of structural and functional brain abnormalities in asymptomatic granulin mutation carriers. Alzheimers Dement. 10 (5 Suppl), S354–S363.e1. [PubMed: 24418059]
- Rascovsky K, Hodges JR, Knopman D, Mendez MF, Kramer JH, Neuhaus J, van Swieten JC, Seelaar H, Dopper EG, Onyike CU, Hillis AE, Josephs KA, Boeve BF, Kertesz A, Seeley WW, Rankin KP, Johnson JK, Gorno-Tempini ML, Rosen H, Prioleau-Latham CE, Lee A, Kipps CM, Lillo P, Piguet O, Rohrer JD, Rossor MN, Warren JD, Fox NC, Galasko D, Salmon DP, Black SE, Mesulam M, Weintraub S, Dickerson BC, Diehl-Schmid J, Pasquier F, Deramecourt V, Lebert F, Pijnenburg Y, Chow TW, Manes F, Grafman J, Cappa SF, Freedman M, Grossman M, Miller BL, 2011 Sensitivity of revised diagnostic criteria for the behavioural variant of fronto-temporal dementia. Brain 134 (Pt 9), 2456–2477. [PubMed: 21810890]
- Reid RI, Nedelska Z, Schwarz CG, Ward C, Jack CR, 2018 Diffusion Specific Segmentation: Skull Stripping with Diffusion MRI Data Alone. Springer International Publishing, Cham, pp. 67–80.
- Rohrer JD, Nicholas JM, Cash DM, van Swieten J, Dopper E, Jiskoot L, van Minkelen R, Rombouts SA, Cardoso MJ, Clegg S, Espak M, Mead S, Thomas DL, De Vita E, Masellis M, Black SE, Freedman M, Keren R, MacIntosh BJ, Rogaeva E, Tang-Wai D, Tartaglia MC, Laforce R Jr., Tagliavini F, Tiraboschi P, Redaelli V, Prioni S, Grisoli M, Borroni B, Padovani A, Galimberti D, Scarpini E, Arighi A, Fumagalli G, Rowe JB, Coyle-Gilchrist I, Graff C, Fallstrom M, Jelic V, Stahlbom AK, Andersson C, Thonberg H, Lilius L, Frisoni GB, Pievani M, Bocchetta M, Benussi L, Ghidoni R, Finger E, Sorbi S, Nacmias B, Lombardi G, Polito C, Warren JD, Ourselin S, Fox NC, Rossor MN, Binetti G, 2015 Presymptomatic cognitive and neuroanatomical changes in genetic frontotemporal dementia in the Genetic Frontotemporal dementia Initiative (GENFI) study: a cross-sectional analysis. Lancet Neurol. 14, 253–262. [PubMed: 25662776]
- Rohrer JD, Warren JD, 2011 Phenotypic signatures of genetic frontotemporal dementia. Curr. Opin. Neurol 24, 542–549. [PubMed: 21986680]
- Sahara N, Perez PD, Lin WL, Dickson DW, Ren Y, Zeng H, Lewis J, Febo M, 2014 Age-related decline in white matter integrity in a mouse model of tauopathy: an in vivo diffusion tensor magnetic resonance imaging study. Neurobiol. Aging 35, 1364–1374. [PubMed: 24411290]
- Sima AA, Defendini R, Keohane C, D'Amato C, Foster NL, Parchi P, Gambetti P, Lynch T, Wilhelmsen KC, 1996 The neuropathology of chromosome 17-linked dementia. Ann. Neurol 39, 734–743. [PubMed: 8651645]
- Spillantini MG, Murrell JR, Goedert M, Farlow MR, Klug A, Ghetti B, 1998 Mutation in the tau gene in familial multiple system tauopathy with presenile dementia. Proc. Natl. Acad. Sci. U. S. A 95, 7737–7741. [PubMed: 9636220]

- Whitwell JL, Avula R, Senjem ML, Kantarci K, Weigand SD, Samikoglu A, Edmonson HA, Vemuri P, Knopman DS, Boeve BF, Petersen RC, Josephs KA, Jack CR Jr., 2010 Gray and white matter water diffusion in the syndromic variants of frontotemporal dementia. Neurology 74, 1279–1287. [PubMed: 20404309]
- Whitwell JL, Josephs KA, 2012 Neuroimaging in frontotemporal lobar degeneration–predicting molecular pathology. Nat. Rev. Neurol 8, 131–142. [PubMed: 22290573]
- Zhang H, Schneider T, Wheeler-Kingshott CA, Alexander DC, 2012 NODDI: practical in vivo neurite orientation dispersion and density imaging of the human brain. Neuroimage 61, 1000–1016. [PubMed: 22484410]

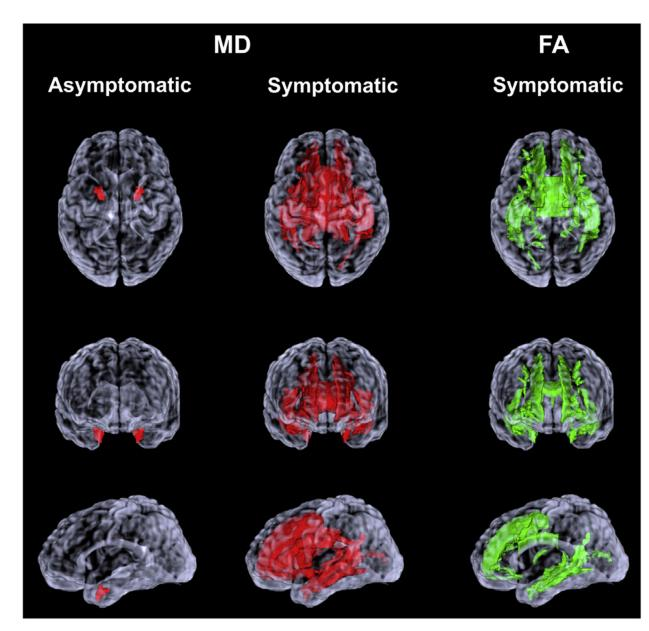

Fig. 1.

Region of interest analysis. WM regions of interest with increased MD in asymptomatic and symptomatic *MAPT* mutation carriers compared with noncarriers are displayed on a rendered transparent brain from a single participant (colored in red). WM regions of interest with reduced FA in symptomatic *MAPT* mutation carriers compared with noncarriers are colored in green. MD and FA values from regions of interest that distinguished the *MAPT* mutation carriers from noncarriers with an area under the receiver operating characteristic curve (AUROC) of p < 0.05 after adjusting for age and correcting for multiple comparisons. Abbreviations: FA, fractional anisotropy; *MAPT*, microtubule-associated protein tau; MD, mean diffusivity; WM, white matter. (For interpretation of the references to color in this figure legend, the reader is referred to the Web version of this article.)

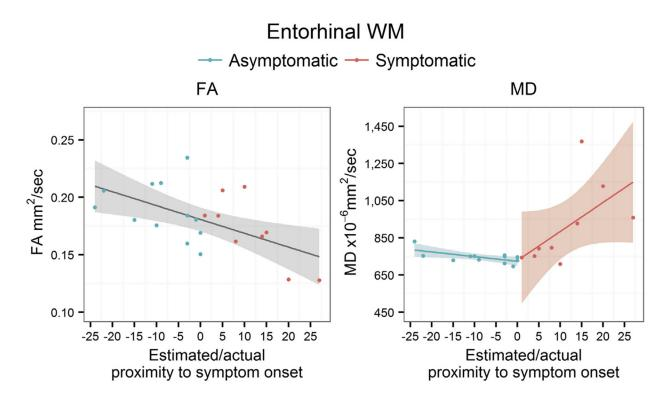

Fig. 2.

Plots of age-adjusted FA and MD from entorhinal WM and the estimated or actual proximity to symptom onset. In the horizontal axis, 0 indicates the estimated age of symptom onset for asymptomatic *MAPT* mutation carriers based on the median age at the symptom onset in symptomatic *MAPT* mutation carriers from the same family. 0 indicates the age at actual symptom onset in symptomatic *MAPT* mutation carriers. Abbreviations: FA, fractional anisotropy; MD, mean diffusivity; *MAPT*, microtubule-associated protein tau; WM, white matter.

Chen et al.

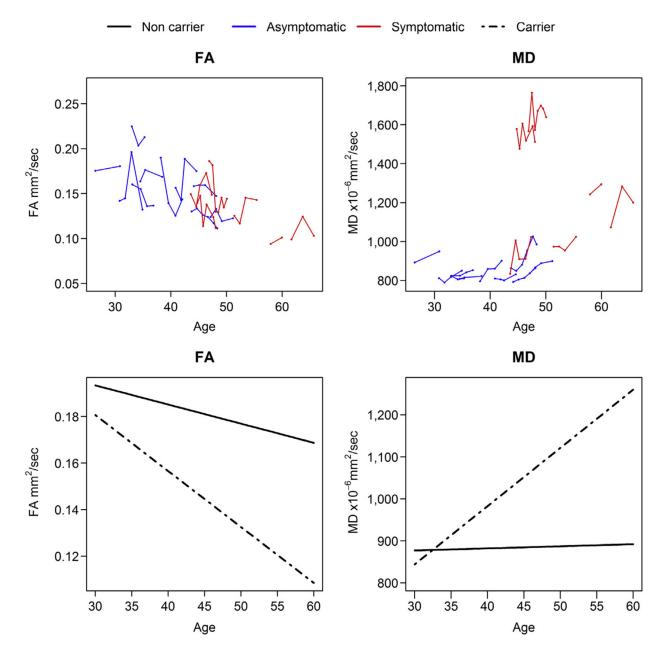

Fig. 3.

FA and MD values plotted against age at MRI. Data points for individual participants are shown in the top panel with asymptomatic (blue line) and symptomatic (red line) *MAPT* mutation carriers. The dash line in lower panel represents the average FA and MD value for all *MAPT* mutation carriers, the solid line shows the average FA and MD value for noncarriers. Abbreviations: FA, fractional anisotropy; *MAPT*, microtubule-associated protein tau; MD, mean diffusivity. (For interpretation of the references to color in this figure legend, the reader is referred to the Web version of this article.)

Table 1

Participant characteristics at the baseline

	Noncarrier $(N = 20)$	Noncarrier (N = 20) Asymptomatic (N = 12) Symptomatic (N = 10) p -value	Symptomatic (N = 10)	<i>p</i> -value
No. female (%)	9 (45%)	8(67%)	4 (40%)	0.50
Education, y	14.4 (2.6)	15.7 (2.1)	14.3 (2.5)	0.31
Age at DTI scan, y	49.1 (15.3)	36.5 (7.3)	54.2 (11.7)	<0.001 ^a
MMSE	29.4 (1.4)	29.8 (0.4)	20.2 (11.3)	$< 0.001^{b}$
CDR plus NACC FTLD SOB	0.2 (0.6)	0.1 (0.2)	11.6(7.8)	$< 0.001^{b}$
DRS total MOANS	11.6 (2.6)	14.0 (1.8)	5.2 (2.9)	<0.001 ^b
No. of longitudinal subcohort (%)	10 (50%)	10 (83%)	6 (60%)	0.58
No. DTI scans	2.5 (0.7)	3.2 (1.1)	4.3 (1.8)	$0.08^{\mathcal{C}}$
Follow-up, y	4.0 (0.7)	3.9 (0.6)	3.4 (0.8)	0.12

Data shown are n (%) or median (range).

Neurobiol Aging. Author manuscript; available in PMC 2020 November 01.

p-values are from Fisher's exact test or Kruskal-Wallis rank sum Test followed by Wilcoxon rank sum test.

Key: DTI, diffusion tensor image; MMSE, Mini-Mental State Examinations; CDR, Clinical Dementia Rating; NACC, National Alzheimer Coordinating Center; FTLD, fronto-temporal lobar degeneration; DRS, dementia rating scale; MOANS, Mayo's Older Americans Normative Studies.

 a Asymptomatic is statistically different from other groups.

 $b_{\rm Symptomatic is statistically different from other groups.$

 $\boldsymbol{\varepsilon}^{\mathrm{All}}$ groups are statistically different from each other.

Author Manuscript

Table 2

Entorhinal WM multiple regression analysis testing the relationship between entorhinal FA and MD values with estimate or actual proximity to symptom onset in MAPT mutation carriers

Est (95% CI) Intercept 0.15 (0.13, 0.17)	:				
	μ	\mathbf{R}^2	R ² Est (95% CI)	d	${f R}^2$
	<0.001	0.48	<0.001 0.48 8165 (7103, 9226) <0.001 0.60	<0.001	0.60
Time from onset -0.002 (-0.0035, -0.0007)	7) 0.006		-8 (-100, 83)	0.85	
Symptomatic 0.015 (-0.02, 0.05)	0.40		177 (-1663, 2016)	0.84	
Symptomatic × time from onset			176 (34,317)	0.02	

For FA, model includes only time from onset and group (MAPT mutation carriers) because there is no difference between asymptomatic and symptomatic MAPT mutation carriers. For MD, models include time from onset, group (symptomatic compared to asymptomatic MAPT mutation carriers) and interaction between time from onset and group.

Key: FA, fractional anisotropy; MAPT, microtubule-associated protein tau; MD, mean diffusivity; WM, white matter.

Author Manuscript

Annualized change of FA and MD in entorhinal WM from mixed-effects models (noncarrier as the reference group)

	FA		MD	
	Est (95% CI)	þ	Est (95% CI)	р
Intercept	0.22 (0.16, 0.28)	<0.001	<0.001 862 (579, 1146) <0.001	<0.001
Age at DTI scan	-0.0008 (-0.002, 0.0004) 0.17 0.50 (-3.34, 4.34) 0.80	0.17	0.50 (-3.34, 4.34)	0.80
Carrier	0.03 (-0.05, 0.12)	0.40	0.40 -433 (-724, -143) 0.006	0.006
Carrier × age at DTI scan	Carrier × age at DTI scan -0.002 (-0.003, 0.0001) 0.06 13.3 (7.50, 19.2) <0.001	0.06	13.3 (7.50, 19.2)	<0.001

Key: DTI, diffusion tensor image; FA, fractional anisotropy; MAPT, microtubule-associated protein tau; MD, mean diffusivity; WM, white matter.

Author Manuscript

Table 4

Annual change in entorhinal WM (combined left/right) FA, and MD from mixed-effects models (noncarrier as the reference group)

	FA		MD	
	Est (95% CI)	р	Est (95% CI)	d
Intercept	0.22 (0.16, 0.28)	<0.001	887 (628, 1145)	<0.001
Age at DTI scan	-0.0008 (-0.002, 0.0004)	0.19	0.28 (-2.82, 3.39)	0.86
Asymptomatic	0.05 (-0.06, 0.15)	0.34	-104 (-367, 159)	0.42
Symptomatic	0.04 (-0.10, 0.17)	0.56	-722 (-1188, -256)	0.004
Asymptomatic \times age at DTI scan	-0.002 (-0.004, 0.0002)	0.08	4.17 (-2.01, 10.4)	0.18
Symptomatic \times age at DTI scan	-0.002 (-0.004, 0.0009)	0.21	18.8 (10.4, 27.1)	<0.001

Models include age at DTI scans, group, and interaction between age and group, also accounting for family mutation.

Key: DTI, diffusion tensor image; FA, fractional anisotropy; MD, mean diffusivity; WM, white matter.

Chen et al.