

# UCLA

## UCLA Previously Published Works

### Title

Immune surveillance of nasopharyngeal carcinoma (NpC).

### Permalink

<https://escholarship.org/uc/item/36z104n0>

### Journal

Bioinformation, 7(5)

### ISSN

0973-2063

### Authors

Oluwadara, Oluwadayo  
Barkhordarian, Andre  
Giacomelli, Luca  
et al.

### Publication Date

2011

### DOI

10.6026/97320630007271

Peer reviewed

# Immune surveillance of nasopharyngeal carcinoma (NpC)

Oluwadayo Oluwadara<sup>1,4</sup>, Andre Barkhordarian<sup>1,4</sup>, Luca Giacomelli<sup>2,4</sup>, Xenia Brant<sup>1,3,4</sup>, Francesco Chiappelli<sup>1,4\*</sup>

<sup>1</sup>Oral Biology & Medicine, School of Dentistry, UCLA; <sup>2</sup>Istituto di Stomatologia, Lido di Camaiore, Italy; <sup>3</sup>CEO IPSEMG, School of Dentistry, Belo Horizonte, Brazil; <sup>4</sup>Evidence-Based Decisions Practice-Based Research Network (ebd-pbrn.org) and Div Biology & Medicine, CHS 63-090, UCLA School of Dentistry, Los Angeles, CA 90095-1668; Francesco Chiappelli - Email: chiappelli@dentistry.ucla.edu; \*Corresponding authors

Received October 10, 2011; Accepted October 11, 2011; Published October 31, 2011

## Abstract:

In the U.S., nasopharyngeal carcinoma (NpC) kills >7,600 each year. Deaths are predominantly among adult men, and in most cases, early detection and treatment can save lives. Despite the annual spending of approximately 3.2 billion dollars on head and neck cancer research, NpC remains a neglected disease since its fatality rates are among the lowest nation wide. The relative survival rates from NpC have not improved in the U.S. in the last 20 years. Infection with Epstein Barr Virus (EBV) is an important co-factor in the etiology of NpC. In other regions of the world (e.g., South-East Asia, Latin America), EBV infection and NpC-related prevalence and mortality are substantially higher and more alarming. Epidemiological data indicate high prevalence of EBV infection and increased risk for NpC among Central and South American and Asian immigrants in the U.S., and also predict a sharp increase in NpC incidence in the next decade. To face this emerging threat, it is important to develop and validate novel modes of detection and intervention for NpC. To this end, we characterized the proteomic signature of NpC, and of the tumor infiltrating lymphocytes of the CD8+, activated (CD38+, mTOR+) and regulatory immune cell (FoxP3+) phenotype. Paraffinized biopsies were processed, and tissue microarrays constructed and tested by immunohistochemistry and tri-immunohistochemistry for a battery of signaling markers, including AKT and PI3K, in conjunction with EBV status and ANKRD11, an NpC susceptibility biomarker. Microphotographs, analyzed and quantified by confocal microscopy and fractal analysis, suggest new avenues for immunotherapies of NpC.

**Keywords:** Nasopharyngeal carcinoma, Epstein Barr Virus, Tumor Infiltrating Lymphocytes, tissue microarray, immunohistochemistry, immunohistochemistry, fractal analysis, proteomic signature, signaling pathways, AKT, PI3K, mTOR, CD8+, CD38+, FoxP3, ANKRD11

## Background:

Nasopharyngeal carcinoma (NpC) is a malignant tumor of epidermoid origin, which occurs mostly in the lateral wall of the lympho-epithelium of the nasopharynx. NpC has a geographical distribution, being most common among adults in Latin America and Southeastern Asia (prevalence: 15-50/100,000), and African children. Prevalence of NpC is 2:1 higher in males, compared to females. Increased risk for NpC is associated with HLA-2, HLA-B17, and HLA-Bw26 haplotypes,

and include other etiological factors (e.g., environment, diet, and Epstein-Barr virus infection [EBV; human herpesvirus-4, HHV-4, orally transmitted  $\gamma$ -1 herpesvirus]). Exposure to cigarette smoking and other sources of nitrosamine as well as to polycyclic hydrocarbons also increase risk for NpC. Due to its rather hidden anatomical location, NpC is often difficult to detect early and is commonly diagnosed at an advanced stage, which curtails survival [1-3].

TILs-B constitutes a newly identified aspect of the immune surveillance mechanisms for a variety of malignancies. TILs-B, which account for 30-40% of the TILs, generally show evidence of maturation and recognize specific tumor and self-antigens. The presence of TILs-B yields a favorable outcome for tumor immune surveillance because they functionally associate closely with TILs-T and other tumor immune surveilling cell populations. In brief, and perhaps particularly in the instance of EBV infection of the nasopharyngeal epithelium, we propose

As previously described [16], slides were scanned at 40x magnification. The Aperio Imagescope software (Version 9.1.19.1569) was used for scoring, additional analysis and subsequent magnification. Two independent assessors evaluated the expression (signals) of each epitope based on the nuclear and cytoplasmic stains. A circle of tissue on the TMA was scored from 0 to 100, based on the extent of stain signals over the tissue. A score of 50 was interpreted as staining covering half of a circle of tissue, score of 75 means  $\frac{3}{4}$  of the

tissue were stained, while a score of 10 simply covers a small arc of a circle of tissue. Expressions of markers were ranked as low (signal scores: 1-24), negative (signal scores: 0-10), and high (signal scores  $\geq 25$ ). Expression level of each EBV marker was assigned a score of +1. Pooled results for each sample gave a score of either +1 (EBV negative or very low), +2 (intermediate EBV), +3 (intense staining for EBV markers), +4 (strong positive signal for all three EBV markers).

Microphotographs were obtained at 200X or 400 X magnifications with a Nikon microscope with bright phase for IHC, and with fluorescent illumination for IHF. Confocal microscopy was also obtained with an Olympus microscope. Statistical evaluation ( $\alpha=0.05$ ) of the effectiveness of molecular markers of EBV as adjunctive techniques for detection of oral premalignant and malignant NpC lesions was obtained as previously described [16,17]. Fractal analysis was as previously described [14, 15].



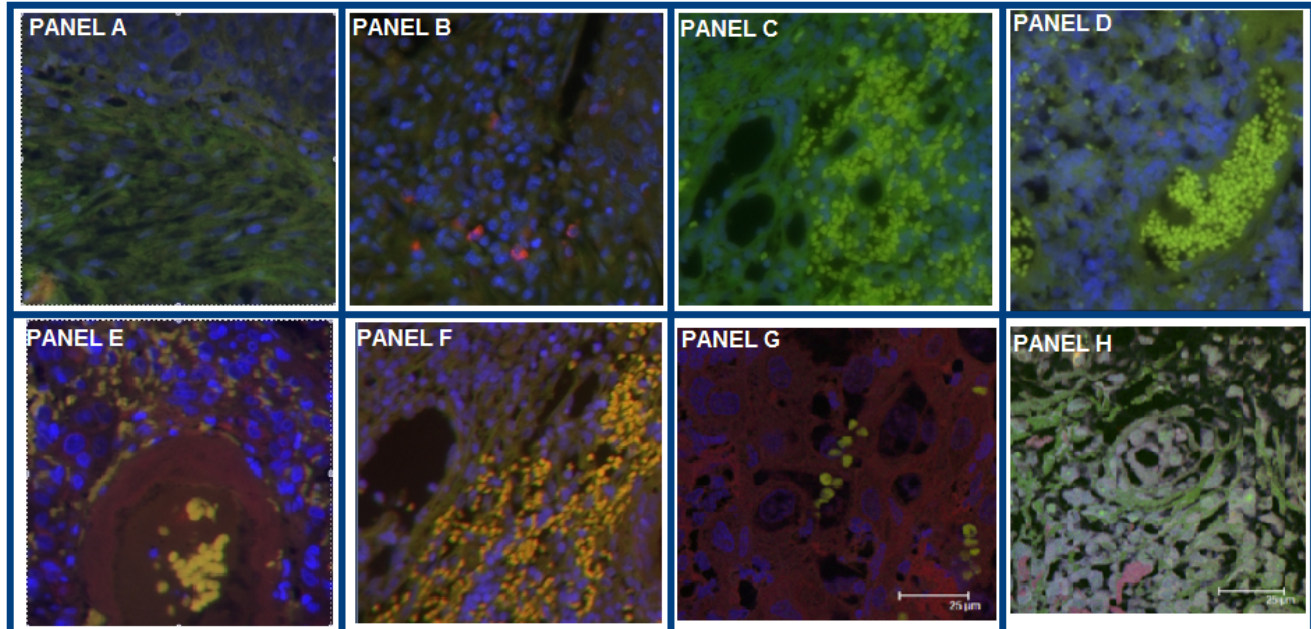

**Figure 1:** Pantomics, NPC961 microarrays were immunostained with fluorescent probes, and microphotography obtained at 200X or 400X. Fields show the three superimposed fluorochromes: the blue DAPI stain shows the cell nuclei; the green stain represent the immunofluorescence contributed by anti-CD38 fluorescein; the red stain corresponds to rhodamine immunostaining of the probant antigen; the whitish/yellowish-light green stain corresponds the overlap of the fluorescein and rhodamine stains. Panel A confirms virtually complete overlap of NpC susceptibility antigen, ANKRD11, with cells expressing the activation marker CD38. Panel B shows that the CD8+, rhodamine-conjugated, cells hardly overlap with the CD8+ cells, which is confirmed by confocal microscopy (Panel G), with purposeful reversal of the fluorochromes. Panel C and D show the disparate localization of CD38+FoxP3+ invading lymphocytes in NpC lesions proper (Panel C), compared to tissue taken adjacent to NpC tumor lesions (Panel D). Panels E and F confirm the distinct localization of immigrating CD38+ lymphocytes in tissue adjacent to NpC lesions (Panel E), compared to NpC lesions proper (Panel F). Panels E and F show activated TILs expressing mTOR. Panel H shows by confocal microscopy a high level of Akt expression pervasive in lymphocytes still captured in the blood vessels of NpC lesions proper, as well as in the tissue parenchyma

## Discussion:

Early experiments established the EBV status of the NpC microarrays. EBV staining is punctate, and was optimized by using three distinct antibodies against the epitopes for latent membrane protein expression of the early EBV antigen, for diffuse expression, and for expression of the nuclear EBV antigen. Samples with more definite reactivity with all three EBV markers were ranked EBV4+, and samples with the lesser reactivity with barely one of the EBV antigens tested were ranked EBV1+. The differences in EBV immunoreactivity appeared directly related to the functional activity of the cells, as determined by fractal analysis (Benoit fractal analysis, mean $\pm$ SD; EBV4+: 1.79 $\pm$ 0.055 vs. EBV1+: 1.50 $\pm$ 0.026; p[non-matched, equal sample size t test]=0.00005.

Cellular functional activity was taken as the state of activation and transmembrane signaling. Scoring ranked immunoreactivity to Akt and PI3K, which are directly upstream

to mTOR, and for mTOR as well. NpC samples with low to moderate EBV infection had lower PI3K staining, compared to EBV4+ tissues (median score across independent evaluators, EBV4+: 13.2 vs. EBV3+: 10.5 vs. EBV2+: 5.9 vs. EBV1+: 9.4). Similar trends were obtained with Akt immunostaining (median score, EBV4+: 50.7 vs. EBV3+: 42.9 vs. EBV2+: 24.4 vs. EBV1+: 8.9) and with mTOR immunostaining (median score, EBV4+: 45.6 vs. EBV3+: 33.8 vs. EBV2+: 29.1 vs. EBV1+: 11.7). Statistical analysis of these scores was rendered difficult due to the large amount of random error. However, Wilcoxon analyses disclosed a difference in scores of Akt and mTOR immunoreactivities between low and moderate EBV infection (EBV1+EBV3+), compared to EBV4+ ( $p=0.0006$  and  $p<1.7\times 10^{-9}$ , respectively). Akt and mTOR immunostaining was strongly correlated, revealing as much as 45% shared variance.



Fractal analyses confirmed the interdependent nature of the relationship among PI3K, Akt and mTOR, with respect to cell dimension, and presumably active cell growth. PI3K and Akt immunostained EBV4+ were found to be overall larger, and presumably more metabolically active than EBV1+ cells (respectively, PI3K fractal comparison - EBV4+:  $1.43 \pm 0.03$  vs. EBV1+:  $1.34 \pm 0.02$ ;  $p=0.0009$ ; Akt fractal comparison - EBV4+:  $1.56 \pm 0.08$  vs. EBV1+:  $1.42 \pm 0.03$ ;  $t$  test  $p=0.01295$ ). By contrast, mTOR immunostained EBV4+ were not found to be significantly larger than EBV1+ cells (EBV4+:  $1.47 \pm 0.12$  vs. EBV1+:  $1.38 \pm 0.019$ ;  $p=0.11$ ), an outcome more likely due to the large random error in measurement rather than to the lack of a biological effect.

Taken together, our IHC data could signify important deregulation in the mTOR pathway in EBV+ samples of NpC biopsies, reflected in part if alteration of the upstream regulatory activities of PI3K and Akt. The observations established a direct correspondence between the activation of these metabolic pathways and the intensity of EBV infection, as defined by the intensity of staining of three distinct EBV epitopes.

A second round of experiments sought to characterize which cell populations was mTOR-activated in these NpC samples. Tri-fluorescence IHF experiments confirmed complete overlap of cells immunostained for the NpC susceptibility antigen, ANKRD11 [4], and for the ectoenzyme cyclic ADP ribose hydrolase, CD38, a common marker of lymphocyte activation [10] (Figure 1, panel A). This important control ascertained the histologic nature of the NpC biopsies, which were expected to be of lympho-epithelial origin in the nasopharynx. By contrast, there appears to be relatively few TILs-T of the CD38 phenotype (Figure 1, panel B), and these invading CD8+ do not express the activation marker CD38. Panel C in Figure 1 shows, nevertheless, that there is a substantial influx of immune cells in the NpC lesions, and that these infiltrating lymphocytes express both the CD38 activation marker, and the marker of regulatory immune cells, FoxP3, indicating a significant migration of Bregs in NpC. This observation is confirmed at lower magnification in Panel D, which shows the substantial accumulation of CD38+FoxP3+ cells within the blood vessels of NpC lesions. It is quite evident from panels E & F (Figure 1) that these migrating CD38+ lymphocytes correspond to the mTOR+ cells analyzed by fractal analysis. Noteworthy, migrating CD38+ lymphocytes are primarily viewed in the blood vessels of tissue samples taken adjacent to tumorigenic NpC (Figure 1, panels D & E), but are localized in the tissue parenchyma of the NpC lesions proper (Figure 1, panels C & F).

We utilized confocal microscopy with reversed fluorochromes to verify our observations. Panel G of Figure 1 confirms the relative paucity of invading CD8+ cells in NpC. Furthermore, Panel H indicates that TILs in NpC found in the blood vessels or the tissue parenchyma are activated and express, in this present case, high levels of Akt, upstream of the activation of mTOR (Figure 1, panels E & F).

## Conclusion:

Histologically, the nasopharyngeal tissue is lympho-epithelial, rich of resident and transient B cells. This confers a distinct and

unique micro-environment for carcinomas [18, 19] predicated primarily on the immunoregulatory role of B cells.

Our data confirm that NpC, and adjacent areas, are endowed with relatively few TIL's with CD8+ T phenotype. Rather, NpC parenchyma exhibit substantial infiltration by TILs that express the marker of regulatory lymphocytes, FoxP3 [20], the marker of activation (CD38), and markers of transmembrane and trans-cytosolic signaling (PI3K, Akt, mTOR pathway). These observations suggest that the predominant immune surveillance mechanism for controlling NpC progression is mediated by the regulatory role of resident plasma B cell population, and Bregs.

Our data also confirm that CD38-mediated signal transduction in B cells induces activation of the PI3K pathway [21]. In line with recent findings that mTOR activation in B cells leads to a significant block in further B cell maturation [22], our results suggest that the proteomic signature of TILs-B in NpC may determine timely and critical interwoven translational research and interventions [23] aimed at redirecting B cell activation pathways in NpC immune surveillance.

Recent evidence supports this working model by suggesting that Akt emits two mutually counter-balancing signals in regulating B cell differentiation and apoptosis: one involves mTOR activation, and the other remains to be elucidated [22]. Therefore, our data may not be an epiphenomenon, but rather suggest that the FoxP3+ Bregs population might play an important role in modulating the tumor microenvironment [19] of NpC, in a manner akin to other B cell-related immune-modulatory events [20].

## Acknowledgement:

We warmly thank the Evidence-Based Decisions Active Groups of Stakeholders (EBD-AGS) of the EBD-Practice-Based Research Network and the EBD Study Group for the invaluable critical contributions to this work. We also thank the UCLA Senate for funding to FC, and the undergraduate students who participated in these studies, Raisa Avezova and David Jourabhi.

## References:

- [1] Sugerman PB *et al.* *Crit Rev Oral Biol Med.* 2002 **13**: 350 [PMID: 12191961]
- [2] Young LS & Rickinson AB, *Nat Rev Cancer.* 2004 **4**: 757 [PMID: 15510157]
- [3] Oluwadara OO & Chiappelli F, *Bioinformation* 2009 **3**: 332 [PMID: 19707295]
- [4] Neilsen PM *et al.* *J Cell Sci.* 2008 **121**: 3541 [PMID: 18840648]
- [5] Hay N & Sonenberg N, *Genes Dev.* 2004 **18**:1926 [PMID: 15314020]
- [6] Sarbassov DD *et al.* *Science.* 2005 **307**: 1098 [PMID: 15718470]
- [7] Morgensztern D & McLeod HL, *AntiCancer Drugs.* 2005 **16**: 797 [PMID: 16096426]
- [8] Malavasi F *et al.* *Physiol Rev.* 2008 **88**: 841
- [9] Johansen FE *et al.* *Blood* 2005 **106**: 593 [PMID: 15827133]
- [10] Chaganti S *et al.* *Blood* 2009 **113**: 6372 [PMID: 19351961]
- [11] Nelson BH, *J Immunol.* 2010 **185**: 4977 [PMID: 20962266]

- [12] Beyer M & Schultze JL, *Blood*. 2006 **108**: 804 [PMID: 16861339]
- [13] Lund FE & Randall TD, *Nat Rev Immunol*. 2010 **10**: 236 [PMID: 20224569]
- [14] Chiappelli F *et al.* *Front Biosci*. 2005 **10**: 3034 [PMID: 15970558]
- [15] Barkhordarian A *et al.* *Bioinformation* 2011 **5**: 278 [PMID: 21364834]
- [16] Oluwadara O *et al.* *Bioinformation*. 2009 **4**: 249 [PMID: 20975919]
- [17] Giacomelli L *et al.* *Bioinformation* 2009 **4**: 258 [PMID: 20975920]
- [18] Chiappelli F & Romeo HE, *Int J Oral Biol* 2001 **26**: 39 [PMID:none]
- [19] Oluwadara O *et al.* *Bioinformation* 2011 **5**: 285 [PMID: 21364836]
- [20] Barkhordarian A *et al.* *Bioinformation* 2011 **6**: 39 [PMID: 21464844]
- [21] Silvennoinen O *et al.* *J Immunol* 1996 **156**: 100 [PMID: 8598449]
- [22] Benhamron S & Tirosh B, *Eur J Immunol* 2011 **41**: 2390 [PMID: 21674478]
- [23] Barkhordarian A *et al.* *Patholog Res Int*. 2011 [PMID: 21660263]

Edited by P Kanguane

Citation: Oluwadara *et al.* *Bioinformation* 7(5): 271-275 (2011)

**License statement:** This is an open-access article, which permits unrestricted use, distribution, and reproduction in any medium, for non-commercial purposes, provided the original author and source are credited.