UC San Diego UC San Diego Previously Published Works

Title

Diagnosis and treatment of eosinophilic esophagitis

Permalink

https://escholarship.org/uc/item/3vk666kp

Journal

Journal of Allergy and Clinical Immunology, 145(1)

ISSN 0091-6749

Authors Gonsalves, Nirmala P Aceves, Seema S

Publication Date

DOI 10.1016/j.jaci.2019.11.011

Peer reviewed



HHS Public Access

J Allergy Clin Immunol. Author manuscript; available in PMC 2021 January 01.

Published in final edited form as:

Author manuscript

J Allergy Clin Immunol. 2020 January ; 145(1): 1–7. doi:10.1016/j.jaci.2019.11.011.

Diagnosis and Treatment of Eosinophilic Esophagitis

Nirmala P. Gonsalves, M.D.¹, Seema S. Aceves, M.D., Ph.D.²

¹Division of Gastroenterology, Department of Medicine, Northwestern University, Chicago Illinois

²Division of Allergy Immunology, Departments of Pediatrics and Medicine, University of California, San Diego and Rady Children's Hospital, San Diego

Abstract

Eosinophilic esophagitis (EoE) is an eosinophil rich, Th2 antigen mediated disease of increasing pediatric and adult worldwide prevalence.¹ Diagnosis requires greater than or equal to 15 eosinophils per high power field on light microscopy. Symptoms reflect esophageal dysfunction and typical endoscopic features include linear furrows, white plaques, and concentric rings. Progressive disease leads to pathologic tissue remodeling with ensuing esophageal rigidity and loss of luminal diameter due to strictures. Therapies include proton pump inhibitors, elimination diets and topical corticosteroids. Effective treatment canreverse tissue fibrosis in some patients as well as decrease the rate of food impactions. Esophageal dilation may be required to increase luminal patency. The chronic nature of EoE necessitates long-term therapy in order to avoid disease recurrence and complications. This review serves the function of providing our current state of the art diagnostic criteria and disease management for adult and pediatric EoE.

Keywords

Eosinophil; Dysphagia; Stricture; Fibrosis; Corticosteroid; Diet; Remodeling

Introduction

Eosinophilic esophagitis (EoE) is a Th2, antigen driven disease in which chronic, eosinophil rich inflammation causes symptoms of esophageal dysfunction.² Esophageal symptoms due to EoE can manifest in multiple ways including heartburn/regurgitation, vomiting, dysphagia, food impactions, and even abdominal pain. The differential diagnosis for EoE is broad and can include gastroesophageal reflux disease (GERD), parasitic and fungal infections, inflammatory bowel disease, allergic vasculitis, connective tissue disease, and other disorders associated with esophageal eosinophilia. Untreated EoE progresses to esophageal remodeling, rigidity, and luminal narrowing.^{3–5} EoE diagnosis rests on the

Correspondence: Seema S. Aceves, MD, PhD, Professor of Pediatrics and Medicine, 9500 Gilman Drive, MC-0760, La Jolla, CA 92093, saceves@ucsd.edu, Phone: 858-534-2983 Or Nirmala Gonsalves, MD, Professor of Medicine, Northwestern University-Feinberg School of Medicine, 676 N. St. Claire, Suite 1400, Chicago, IL 60611, n-gonsalves@northwestern.edu.

Publisher's Disclaimer: This is a PDF file of an unedited manuscript that has been accepted for publication. As a service to our customers we are providing this early version of the manuscript. The manuscript will undergo copyediting, typesetting, and review of the resulting proof before it is published in its final form. Please note that during the production process errors may be discovered which could affect the content, and all legal disclaimers that apply to the journal pertain.

presence of esophageal eosinophilia greater than or equal to 15 eosinophils per high power field under routine light microscopy following hematoxylin and eosin staining.² The diagnosis and management of EoE continues to be updated as new concepts and literature evolve. There have been 4 consensus guideline reports from the U.S. since 2006.^{2, 6–8} The goal of this article is to provide an up to date review of the current knowledge for EoE diagnosis and its management.

Clinicopathologic definition of EoE

Recent consensus recommendations based on a systematic review of the literature and expert opinion led to the diagnostic criteria that EoE is a clinicopathological disease characterized by (a) esophageal symptoms including but not limited to dysphagia and food impaction in adults and feeding intolerance and gastroesophageal reflux disease (GERD) symptoms in children and (b) eosinophil predominant inflammation of 15 eosinophils per high power field in the esophageal tissue after exclusion of other disorders associated with similar clinical, histologic, or endoscopic features.²

While the initial consensus recommendations recommended a failure of twice daily or high dose proton pump inhibitor (PPI) therapy prior to diagnosing EoE, the latest consensus guidelines have removed this recommendation.^{2, 8} Although PPIs primarily provide acid blockade, they also can have anti-inflammatory effects, including decreasing IL-13 induced eotaxin-3 production.^{9, 10} In clinical alignment with this finding, a subgroup of patients (30–50%) who meet EoE diagnostic criteria respond clinically, histologically, and endoscopically to two months of high dose PPI therapy.^{11–13} Transcription profiling using the EoE Diagnostic Panel (EDP) also shows that gene expression is identical, but less severely dysregulated, in PPI-responsive and PPI-resistant EoE.¹⁴ For these reasons, PPI responsive esophageal eosinophilia is now considered an EoE sub-phenotype and PPI is considered a therapeutic option for EoE.¹⁵

Clinical features

Age-related differences in clinical presentation have been identified in children and adults. ^{16, 17} The most common presenting symptoms in adults are dysphagia, food impaction, heartburn, and chest pain with as many as 50% of adult patients initially presenting with food impaction having a final diagnosis EoE.⁷ In contrast, children present more commonly with vomiting, heartburn, regurgitation, emesis, and abdominal pain. While younger children rarely present with dysphagia and food impaction typical of adult complaints, these presentations are commonly seen in older individuals over the age of 12 years.¹⁸ Several validated tools are now available to gauge symptoms in adults and children.^{19–22} A multicenter study demonstrates that the pediatric symptom scoring tool PEESSv2.0 can correlate with histologic changes including eosinophilia.¹⁵ The Eosinophilic Esophagitis Activity Index (EEsAI) adult metric has good correlations between symptoms, histology and patient reported outcomes.²¹ Despite this, symptoms do not provide adequate EoE diagnostic or management capacity and EoE patient care requires repeated biopsy to assess for esophageal inflammation.

Endoscopic features

Characteristic features seen during endoscopic examination can suggest an EoE diagnosis. The most common endoscopic features in adults with EoE include linear furrows (80%), mucosal rings (64%), small caliber esophagus (28%), white plaques and/or exudates (16%), and strictures (12%).²³ In a large clinical series of 381 children, the most common endoscopic features were normal appearance (32%), linear furrows (41%), esophageal rings (12%), and white plaques (15%).²⁴ Endoscopic features can be subtle and missed on endoscopy so multiple esophageal biopsies are required in all patients suspected of having EoE irrespective of endoscopic appearance.² The endoscopic reference scoring tool EREFS has been validated to objectively characterize endoscopic abnormalities in children and adults with EoE.^{25, 26}

Making the diagnosis of EoE

The gold standard for EoE diagnosis remains the biopsy findings demonstrating increased intraepithelial esophageal eosinophils without concomitant eosinophilic infiltration in the stomach or duodenum.⁸ Since eosinophilic infiltration of the esophagus may not be evenly distributed, biopsies should be obtained from the proximal and distal esophagus to increase the diagnostic yield.²⁷ At least five biopsies should be obtained at multiple esophageal levels to maximize the sensitivity based on a diagnostic threshold of 15 eosinophils per high power field.²⁷ In addition to biopsies performed during elective endoscopy for evaluation of above symptoms, biopsies are suggested in all patients undergoing endoscopy for food impaction due to high prevalence of EoE in this subset of patients.

Other histologic features of EoE include superficial layering of the eosinophils, eosinophilic micro-abscesses (clusters of 4 eosinophils), epithelial hyperplasia, intercellular edema or spongiosis, and eosinophil degranulation. Subepithelial fibrosis may be seen in biopsies of both children and adults with EoE.²⁸ Recent investigationshave developed and validated the EoE histologic severity scoring index (HSS), a newer histologic scoring system which takes into account additional inflammatory features rather than focusing solely on the eosinophil number.²⁹

The presence of eosinophilia is the key factor for a diagnosis of primary EoE so it is essential to rule out secondary causes of esophageal eosinophilia. EoE can be associated with other inflammatory intestinal diseases including inflammatory bowel disease, celiac disease, GERD, and extra-esophageal eosinophilic gastrointestinal disorders. In some of these cases, it is important to treat the potential primary disease, for example, GERD, Crohn's or celiac disease, appropriately and evaluate for the remission of esophageal eosinophilia.⁷ If still present, then a diagnosis of concurrent EoE and EoE-directed therapy are warranted. While eosinophils in the esophagus can be attributed to primary EoE as well as GERD, this distinction is made by clinical judgement. For instance, if a patient has erosive esophagitis, hiatal hernia, typical reflux symptoms and esophageal eosinophilia, the primary contribution in this patient is likely reflux versus EoE. In addition, it is imperative to understand EoE triggers that may be environmental or iatrogenic.³⁰ A diagnosis or exacerbation of EoE during a pollen season in which a patient is exposed to a triggering antigen may resolve spontaneously. Approximately 3–5% of patients on oral immunotherapy

for the treatment of food anaphylaxis are also at risk for EoE. Removal of the immunotherapeutic antigen usually results in EoE remission.³⁰

Less invasive techniques to evaluate the esophagus

Upper endoscopy is a procedure that requires general anesthesia in children and, usually, conscious sedation in adults. As such, upper endoscopy is an invasive procedure that costs healthcare dollars as well as lost work and school time. For these reasons, research has focused on the development of less invasive tools to assess esophageal inflammation. The esophageal string test (EST) is a capsule based technology that captures eosinophil associated proteins from the esophageal lumen and has shown good correlation with eosinophilic infiltration in esophageal biopsy specimens in both children and adults.³¹ The Cytosponge is another capsule based technology originally designed for assessment of esophageal mucosa in Barrett's esophagus and has recently been used to assess inflammation in EoE in adults.³² Unsedated transnasal endoscopy has been used in children and adults to assess esophageal mucosal inflammation via biopsy.^{33, 34} More recently, a tethered confocal microscopy capsule has been piloted in adults with EoE with preliminary data suggesting that comprehensive cellular data can be gathered for assessing of tissue inflammation.³⁵ Each of these modalities show promise in being able to assess inflammation without the use of standard endoscopy. While these modalities are unlikely to replace the diagnostic or therapeutic benefits of endoscopy when a diagnosis or dilation is needed, they could have an important role in replacing repeated endoscopies for disease surveillance after treatment interventions.

Additional diagnostic modalities

Thickening of the deeper layers of the esophagus has been demonstrated using endoscopic ultrasound.^{36, 37} Mucosal and submucosal fibrosis and smooth muscle hypertrophy are likely to drive decreased esophageal compliance and to contribute to dysphagia symptoms in the absence of an identifiable stricture.^{37, 38} A newer technique called the endoscopic functional luminal imaging probe (endoFLIP) has demonstrated altered esophageal wall compliance in adults and children with EoE further supporting the concern for esophageal remodeling.^{39–41} While esophageal diameter does not correlate with eosinophilic inflammation in adults, two pediatric studies have demonstrated that esophageal cross sectional area and compliance can align with eosinophilic inflammation, epithelial remodeling, and subepithelial fibrosis in children.^{40, 41} EndoFLIP can be a helpful adjunctive tool in both stricture identification and assessment when planning for esophageal dilations in adults (Gonsalves, unpublished) and esophageal rigidity can improve after treatment with either diet or medication.⁴²

While histologic assessment is the gold standard in diagnosing in EoE, there have been cases in which patients with a high pretest probability of EoE have had biopsies which do not meet the diagnostic eosinophil threshold for EoE. Tissue staining for eosinophil products such as eosinophil peroxidase (EPX) may be of utility in such cases since the eosinophil "footprint" can be detected in the absence of eosinophils.⁴³ While EPX staining remains a research tool, if EoE is suspected in a patient due to ancillary testing such as endoFLIP or by clinical symptoms, this can trigger a request for EPX staining by the local pathologist.

The EoE diagnostic panel (EDP) is a molecular tool which may help further identify and risk stratify patients. This test assesses the expression of 96 genes that are dysregulated in EoE and has high sensitivity and specificity for diagnosis.⁴⁴ Further, the EDP has distinguished molecular phenotypes in EoE.⁴⁵ Both EPX staining and the EDP can be assessed using archived tissue, allowing a post-hoc analysis. While these tests are mainly research focused tools at present, there may be clinical applicability of these tools in the future, especially in unclear or borderline EoE cases.

Therapeutic options in EoE

Dietary therapy—Amino acid formula was first described as an effective therapy in children with EoE, thereby implicating dietary antigens in its pathogenesis.⁴⁶ Further studies have confirmed the common causative food antigens.⁴⁷ Three distinct diet approaches have evolved and elimination diet has emerged as a non-pharmacologic, first-line approach for EoE management. However, the order and number of specific antigens to avoid and the order of re-introduction remains an active area of investigation.

Elemental Diet—The first study to show improvement in EoE after treatment with an elemental or amino acid based diet in EoE was a case series of 10 children with suspected GERD and esophageal eosinophilia.⁴⁶ In this landmark study, administration of an elemental diet led to symptom and inflammatory resolution in children who had failed acid blockade. Subsequently, pediatric series from several institutions confirmed an overall >90% histologic remission in EoE using amino acid formula.⁴⁸ Two prospective adult studies of elemental diet reported a lower histologic response of approximately 75%, however both trials were limited by a 4-week treatment period and high patient nonadherence and drop out due to palatability.⁴⁹ Overall, meta-analysis showed superiority of the elemental diet over specific food elimination diets.⁴⁸ However, significant obstacles limit the use of amino acid formula, including taste, limited meal variety, lack of insurance coverage, and the number of endoscopies required to identify specific triggers during food reintroduction.

Allergy testing directed elimination diet—Allergy testing based elimination diets have utilized a combination of skin prick and atopy patch testing to detect potential EoE triggers.⁵⁰ These diets have met with limited success, especially in adults.^{51, 52} Current studies demonstrate that omalizumab is not effective for EoE, suggesting that IgE is not required for triggering EoE⁵³ and consistent with disease mechanisms that rely on cellular immunity and epithelial barrier disruption (see accompanying reviews in this issue of the JACI). As such, IgE based testing does not reflect the triggering mechanism in EoE and, although validated for anaphylaxis, is insufficient for guiding EoE therapy. Atopy patch testing, while reflecting the delayed type hypersensitivity mechanism of EoE, is not standardized or validated. Milk, the most common EoE trigger, has the poorest predictive values.⁵⁰

In general, the negative predictive values for food testing in EoE are superior to the positive predictive values. Generally, the positive predictive values fall in the 44% range.^{48, 54} Additional methodologies including serum IgE testing, patch testing, and component resolved diagnosis have been attempted but have not been successful in pinpointing

triggering food antigens.^{55, 56} Despite this, skin prick testing to foods should be considered, especially in children. The empiric removal of a food in a specific food antigen IgE sensitized child can result in immediate hypersensitivity reactions upon food reintroduction. ⁵⁷ For this reason, skin prick testing, epinephrine dispensation, and office food challenge upon reintroduction should be considered.⁵¹ While food IgE testing may not delineate the causative antigen, the presence of food allergy/sensitization can align with more severe histologic disease in the context of TGF β 1 genotype.⁵⁸ In addition, children with a pre-disposing single nucleotide polymorphism for EoE in the thymic stromal lymphopoietin gene - have more food allergen triggers, demonstrating the interaction between foods and genetics in EoE.⁵⁹ Other testing modalities for causative foods, such as intra-esophageal injections, should not be used routinely unless proven to be safe.⁶⁰

Empiric Elimination Diet—Given the difficulties of an elemental diet and the variable response rates to testing based diets, several studies have utilized an empiric elimination diet. The foods eliminated are the most common food allergens in the U.S. The six food elimination diet (SFED) eliminates cow's milk, egg, soy, wheat, peanuts/tree nuts, and fish/ shellfish and has been used the most extensively. SFED has shown consistent effectiveness in the treatment of EoE with histologic remission in 74% of children.⁶¹ Similar histologic response rates were found in prospective adult EoE studies from the US and Spain.^{62, 63} In both adult and pediatric populations, milk, wheat, egg and soy have been identified as the most common food triggers for EoE leading to the investigation of the "four food elimination diet" with efficacy equivalence to SFED. Empiric elimination of single (milk) and two (milk and wheat) foods are also being actively investigated as alternatives to the SFED.^{64, 65}

Empiric elimination diets still allow the continued consumption of a restricted number table foods including fruits, vegetables, meat, poultry, rice, beans and non-wheat grains. Typical duration for empiric elimination diets is 6–8 weeks followed by a repeat endoscopy. In patients demonstrating histologic response, eliminated food groups are sequentially reintroduced while monitoring for disease recurrence using endoscopic biopsies. While there is no standardized approach to food reintroduction and follow up endoscopy after an empiric elimination diet, typically a repeat endoscopy is performed after the introduction of 1–2 foods.⁶⁵ The current requirement for repeated endoscopies during the reintroduction is a considerable drawback to this approach particularly in pediatric patients who are exposed to general anesthesia.¹ Practically, the elimination diet can be onerous due to concerns with dietary contamination, psychosocial impact of restricted diets, and costs of allergen free food products.⁶⁶ Incorporation of a dietician and allergist to provide patient education and dietary monitoring likely improves the success of the elimination diet approach. The less invasive methods for esophageal sampling may make the process of diet reintroduction more palatable.³², ⁶⁷

Since there are no controlled studies directly comparing diet to steroid therapy in EoE, the choice of treatment approach is currently individualized and based on patient preference. The dietary approach requires a highly motivated patient and physician as well as available nutritionist resources. Conversations regarding the limited timeframe required for strict elimination, the goal of ultimately liberalizing the eliminated foods, the ability to discern a

causative agent, and the appeal of not utilizing a pharmaceutical agent can help bring an elimination diet into perspective for the patient. In contrast, patients with failure to thrive or an already restricted diet should consider a non-dietary first line approach. Once a food trigger has been identified, complete avoidance is recommended, especially in children who have positive IgE testing to the food, due to the potential for loss of tolerance. In contrast, in patients with negative skin prick testing to foods, occasional dietary "indiscretion" may be acceptable and non-life-threatening. Indeed, small case series have described tolerance to baked milk in pediatric patients with cow's milk mediated EoE.⁶⁸ Dietary therapy can be an effective long term treatment in EoE.^{63, 64}

Topical corticosteroids (TCS)—Initial reports began as case studies using asthma metered dose inhalers with a puff and swallow technique for esophageal deposition. Since that time, a number of formulations have been utilized in randomized, placebo controlled pediatric and adult EoE trials.^{69–73} There are no FDA approved drugs for EoE in the U.S. but an orodispersable budesonide tablet is now available in Europe.^{72, 73} As such, patients in the U.S. are still faced with significant challenges such as proper mixing/swallowing technique and insurance coverage when using TCS for EoE.

Meta-analyses of esophageal TCS in the form of fluticasone or budesonide demonstrate the superiority of TCS to placebo for esophageal eosinophilia, endoscopic findings, and symptoms.⁷⁴ A recent meta-analysis of budesonide showed overall efficacy for all clinical endpoints with a histologic response of budesonide to placebo that demonstrated efficacy of budesonide over placebo generated an overall relative risk of 11.93 (p<0.001) in 245 pediatric and adult patients.⁷⁵ Long term TCS therapy is indicated in EoE due to frequent recurrence with TCS removal. However, spontaneous increases in esophageal eosinophils despite continued therapy is not uncommon.^{76, 77} Side effects from TCS can include oral and/or esophageal candidiasis and adrenal insufficiency.² However, adrenal crisis is not common and there have been no reported adverse effects on height.⁷⁸

PPI treatment in EoE—The reported response rates to PPI therapy in the EoE population can vary widely from 30–70%.² This is likely due to distinct clinical scenarios but there are currently no clinical features that clearly discern a patient who will respond to PPI monotherapy. Since high dose PPI is now considered an EoE directed therapy but the natural history of PPI responsive EoE is unclear, it is imperative to continue to follow patients. Differences in the pathophysiology between PPI responsive and resistant EoE remain to be determined in depth. Molecular transcriptomics demonstrate that expression of transcript for the potassium channel, Kir2.1 (gene KCNJ2) is lower in PPI responsive patients. If validated, this could provide a potential screen for personalized therapeutics.¹³ Patients with allergic rhinitis and CYP2C19 rapid metabolizers are at higher risk for loss of EoE control despite continued PPI therapy.¹³

Esophageal Dilation—Esophageal dilation has primarily been used in adult EoE patients with strictures. This approach when done conservatively is safe with a low complication rate.⁷⁹ While diet and TCS can treat the inflammatory EoE, dilation treats the structural alterations. Esophageal dilation is well-tolerated by patients and can provide long-lasting symptomatic relief but does not improve histologic changes.⁸⁰

Environmental allergy testing and control of concurrent atopic diatheses—

Abundant data demonstrate the ability of aeroallergens to trigger and/or exacerbate EoE. ^{81, 82} Given this, it is reasonable to test patients with EoE for aeroallergen sensitization and to educate patients about simple avoidance measures. Placebo controlled trials of subcutaneous immunotherapy for aeroallergens are not feasible for EoE but case reports document the success of aeroallergen immunotherapy for EoE and aeroallergen immunotherapy could be a reasonable adjuvant EoE therapy.⁸³

There is a close link between the airway and the esophagus. Asthmatic children with EoE have higher levels of esophageal eosinophilia.³⁸ Since atopic diatheses can influence one another, it is reasonable to speculate that EoE control may be improved by optimizing the management of concurrent asthma, allergic rhinitis, and eczema. To this end, it is the responsibility of the practicing allergist to treat EoE in the context of the entire allergic person.³⁰

Treatment of remodeling

EoE progresses to esophageal remodeling and stricture when left untreated or when the patient is unresponsive to therapy.^{3–5} Long-term studies in adults and children suggest that predictors of therapeutic response are female sex and initial response to therapy.^{77, 84} Current studies demonstrate that sustained response and control of complications such as food impactions and subepithelial fibrosis can be controlled in a subset of adults and children.^{38, 84, 85} Mechanisms for preventing the onset of stricture appear to include treatment early in disease course and longitudinal retention of eosinophilic inflammatory control.^{38, 85} For those patients who have a stricture at diagnosis, therapy can be difficult with poor response to TCS and requirement for repeated dilation.⁸⁶

Goals of treatment

When treating EoE, it is critical to remember that it is a chronic disease that requires chronic therapy in most patients. The best maintenance regimens, the ability to sustain therapeutic response, as well as the optimal histologic, symptom, or endoscopic endpoints, remain under investigation. What is clear is that the goal of therapy of EoE is not only to improve clinical symptoms but also to prevent disease progression and ensuing complications.⁷⁷ Both medical and dietary therapy can accomplish these goals. Critical areas that need to be further defined in this field are understanding the natural history and predictors of the different phenotypes of the disease, identification of better food trigger identification tools and development of non-invasive assessments of the esophagus.

Acknowledgments

Funding Sources: NIH/NIAID AI092135 (S.S.A.), NIH/NIAID AI135034 (S.S.A.)

COI: Dr Aceves is a co-inventor of oral viscous budesonide patented by UCSD and licensed by Shire-Takeda Pharmaceuticals. Dr Aceves is an author for Up-to-Date, has research funding from Ferring Research Institute and is a consultant for Regeneron, Astellas, Gossamer Bio, and AImmune pharmaceuticals. Dr. Gonsalves is an author for Up-to-Date and a consultant for Allakos.

Abbreviations

ЕоЕ	eosinophilic esophagitis
endoFLIP	endoscopic luminal imaging probe
GERD	gastroesophageal reflux disease
Hpf	high power field
PPI	proton pump inhibitor
SFED	six food elimination diet
TCS	topical corticosteroid

References

- Wen T, Aronow BJ, Rochman Y, Rochman M, Kc K, Dexheimer PJ, et al. Single-cell RNA sequencing identifies inflammatory tissue T cells in eosinophilic esophagitis. J Clin Invest 2019; 129:2014–28. [PubMed: 30958799]
- 2. Dellon ES, Liacouras CA, Molina-Infante J, Furuta GT, Spergel JM, Zevit N, et al. Updated international consensus diagnostic criteria for eosinophilic esophagitis: Proceedings of the AGREE conference. Gastroenterology 2018.
- Dellon ES, Kim HP, Sperry SL, Rybnicek DA, Woosley JT, Shaheen NJ. A phenotypic analysis shows that eosinophilic esophagitis is a progressive fibrostenotic disease. Gastrointest Endosc 2014; 79:577–85 e4. [PubMed: 24275329]
- 4. Warners MJ, Oude Nijhuis RAB, de Wijkerslooth LRH, Smout A, Bredenoord AJ. The natural course of eosinophilic esophagitis and long-term consequences of undiagnosed disease in a large cohort. Am J Gastroenterol 2018; 113:836–44. [PubMed: 29700481]
- Schoepfer AM, Safroneeva E, Bussmann C, Kuchen T, Portmann S, Simon HU, et al. Delay in diagnosis of eosinophilic esophagitis increases risk for stricture formation in a time-dependent manner. Gastroenterology 2013; 145:1230–6 e1–2. [PubMed: 23954315]
- Liacouras CA, Furuta GT, Hirano I, Atkins D, Attwood SE, Bonis PA, et al. Eosinophilic esophagitis: updated consensus recommendations for children and adults. J Allergy Clin Immunol 2011; 128:3–20 e6; quiz 1–2. [PubMed: 21477849]
- Dellon ES, Gonsalves N, Hirano I, Furuta GT, Liacouras CA, Katzka DA. ACG Clinical Guideline: Evidenced Based Approach to the Diagnosis and Management of Esophageal Eosinophilia and Eosinophilic Esophagitis (EoE). Am J Gastroenterol 2013.
- Furuta GT, Liacouras CA, Collins MH, Gupta SK, Justinich C, Putnam PE, et al. Eosinophilic esophagitis in children and adults: a systematic review and consensus recommendations for diagnosis and treatment. Gastroenterology 2007; 133:1342–63. [PubMed: 17919504]
- Cheng E, Zhang X, Huo X, Yu C, Zhang Q, Wang DH, et al. Omeprazole blocks eotaxin-3 expression by oesophageal squamous cells from patients with eosinophilic oesophagitis and GORD. Gut 2012.
- Zhang X, Cheng E, Huo X, Yu C, Zhang Q, Pham TH, et al. Omeprazole Blocks STAT6 Binding to the Eotaxin-3 Promoter in Eosinophilic Esophagitis Cells. PLoS One 2012; 7:e50037. [PubMed: 23185525]
- Dohil R, Newbury RO, Aceves S. Transient PPI responsive esophageal eosinophilia may be a clinical sub-phenotype of pediatric eosinophilic esophagitis. Dig Dis Sci 2012; 57:1413–9. [PubMed: 22134787]
- Molina-Infante J, Zamorano J. Distinguishing eosinophilic esophagitis from gastroesophageal reflux disease upon PPI refractoriness: what about PPI-responsive esophageal eosinophilia? Digestion 2012; 85:210. [PubMed: 22354119]

- Molina-Infante J, Rodriguez-Sanchez J, Martinek J, van Rhijn BD, Krajciova J, Rivas MD, et al. Long-Term Loss of Response in Proton Pump Inhibitor-Responsive Esophageal Eosinophilia Is Uncommon and Influenced by CYP2C19 Genotype and Rhinoconjunctivitis. Am J Gastroenterol 2015; 110:1567–75. [PubMed: 26416193]
- Wen T, Dellon ES, Moawad FJ, Furuta GT, Aceves SS, Rothenberg ME. Transcriptome analysis of proton pump inhibitor-responsive esophageal eosinophilia reveals proton pump inhibitorreversible allergic inflammation. J Allergy Clin Immunol 2015; 135:187–97. [PubMed: 25441638]
- Aceves SS, King E, Collins MH, Yang GY, Capocelli KE, Abonia JP, et al. Alignment of parentand child-reported outcomes and histology in eosinophilic esophagitis across multiple CEGIR sites. J Allergy Clin Immunol 2018; 142:130–8 e1. [PubMed: 29852258]
- 16. Gonsalves N Distinct features in the clinical presentations of eosinophilic esophagitis in children and adults: is this the same disease? Dig Dis 2014; 32:89–92. [PubMed: 24603387]
- Straumann A, Aceves SS, Blanchard C, Collins MH, Furuta GT, Hirano I, et al. Pediatric and adult eosinophilic esophagitis: similarities and differences. Allergy 2012; 67:477–90. [PubMed: 22313241]
- Noel RJ, Putnam PE, Rothenberg ME. Eosinophilic esophagitis. N Engl J Med 2004; 351:940–1. [PubMed: 15329438]
- Franciosi JP, Hommel KA, DeBrosse CW, Greenberg AB, Greenler AJ, Abonia JP, et al. Development of a validated patient-reported symptom metric for pediatric eosinophilic esophagitis: qualitative methods. BMC Gastroenterol 2011; 11:126. [PubMed: 22099448]
- Martin LJ, Franciosi JP, Collins MH, Abonia JP, Lee JJ, Hommel KA, et al. Pediatric Eosinophilic Esophagitis Symptom Scores (PEESS v2.0) identify histologic and molecular correlates of the key clinical features of disease. J Allergy Clin Immunol 2015; 135:1519–28 e8. [PubMed: 26051952]
- 21. Safroneeva E, Straumann A, Coslovsky M, Zwahlen M, Kuehni CE, Panczak R, et al. Symptoms Have Modest Accuracy in Detecting Endoscopic and Histologic Remission in Adults with Eosinophilic Esophagitis. Gastroenterology 2015.
- Schoepfer AM, Straumann A, Panczak R, Coslovsky M, Kuehni CE, Maurer E, et al. Development and Validation of a Symptom-Based Activity Index for Adults with Eosinophilic Esophagitis. Gastroenterology 2014.
- Sgouros SN, Bergele C, Mantides A. Eosinophilic esophagitis in adults: a systematic review. Eur J Gastroenterol Hepatol 2006; 18:211–7. [PubMed: 16394804]
- Liacouras CA, Spergel JM, Ruchelli E, Verma R, Mascarenhas M, Semeao E, et al. Eosinophilic esophagitis: a 10-year experience in 381 children. Clin Gastroenterol Hepatol 2005; 3:1198–206. [PubMed: 16361045]
- Hirano I, Moy N, Heckman MG, Thomas CS, Gonsalves N, Achem SR. Endoscopic assessment of the oesophageal features of eosinophilic oesophagitis: validation of a novel classification and grading system. Gut 2013; 62:489–95. [PubMed: 22619364]
- Wechsler JB, Bolton SM, Amsden K, Wershil BK, Hirano I, Kagalwalla AF. Eosinophilic Esophagitis Reference Score Accurately Identifies Disease Activity and Treatment Effects in Children. Clin Gastroenterol Hepatol 2018; 16:1056–63. [PubMed: 29248734]
- Gonsalves N, Policarpio-Nicolas M, Zhang Q, Rao MS, Hirano I. Histopathologic variability and endoscopic correlates in adults with eosinophilic esophagitis. Gastrointest Endosc 2006; 64:313–9. [PubMed: 16923475]
- 28. Aceves SS. Tissue remodeling in patients with eosinophilic esophagitis: what lies beneath the surface? J Allergy Clin Immunol 2011; 128:1047–9. [PubMed: 22036097]
- 29. Collins MH, Martin LJ, Alexander ES, Boyd JT, Sheridan R, He H, et al. Newly developed and validated eosinophilic esophagitis histology scoring system and evidence that it outperforms peak eosinophil count for disease diagnosis and monitoring. Dis Esophagus 2017; 30:1–8.
- Spergel J, Aceves SS. Allergic components of eosinophilic esophagitis. J Allergy Clin Immunol 2018; 142:1–8. [PubMed: 29980277]
- 31. Furuta GT, Kagalwalla AF, Lee JJ, Alumkal P, Maybruck BT, Fillon S, et al. The oesophageal string test: a novel, minimally invasive method measures mucosal inflammation in eosinophilic oesophagitis. Gut 2012.

- 32. Katzka DA, Geno DM, Ravi A, Smyrk TC, Lao-Sirieix P, Miremadi A, et al. Accuracy, safety, and tolerability of tissue collection by Cytosponge vs endoscopy for evaluation of eosinophilic esophagitis. Clin Gastroenterol Hepatol 2015; 13:77–83 e2. [PubMed: 24997328]
- 33. Friedlander JA, DeBoer EM, Soden JS, Furuta GT, Menard-Katcher CD, Atkins D, et al. Unsedated transnasal esophagoscopy for monitoring therapy in pediatric eosinophilic esophagitis. Gastrointest Endosc 2015.
- Philpott H, Nandurkar S, Royce SG, Gibson PR. Ultrathin unsedated transnasal gastroscopy in monitoring eosinophilic esophagitis. J Gastroenterol Hepatol 2016; 31:590–4. [PubMed: 26426817]
- 35. Tabatabaei N, Kang D, Wu T, Kim M, Carruth RW, Leung J, et al. Tethered confocal endomicroscopy capsule for diagnosis and monitoring of eosinophilic esophagitis. Biomed Opt Express 2013; 5:197–207. [PubMed: 24466487]
- Fox VL, Nurko S, Teitelbaum JE, Badizadegan K, Furuta GT. High-resolution EUS in children with eosinophilic "allergic" esophagitis. Gastrointest Endosc 2003; 57:30–6. [PubMed: 12518127]
- Straumann A, Conus S, Degen L, Frei C, Bussmann C, Beglinger C, et al. Long-term budesonide maintenance treatment is partially effective for patients with eosinophilic esophagitis. Clin Gastroenterol Hepatol 2011; 9:400–9 e1. [PubMed: 21277394]
- Rajan J, Newbury RO, Anilkumar A, Dohil R, Broide DH, Aceves SS. Long-term assessment of esophageal remodeling in patients with pediatric eosinophilic esophagitis treated with topical corticosteroids. J Allergy Clin Immunol 2016; 137:147–56 e8. [PubMed: 26233926]
- Kwiatek MA, Hirano I, Kahrilas PJ, Rothe J, Luger D, Pandolfino JE. Mechanical properties of the esophagus in eosinophilic esophagitis. Gastroenterology 2011; 140:82–90. [PubMed: 20858491]
- Menard-Katcher C, Benitez AJ, Pan Z, Ahmed FN, Wilkins BJ, Capocelli KE, et al. Influence of Age and Eosinophilic Esophagitis on Esophageal Distensibility in a Pediatric Cohort. Am J Gastroenterol 2017; 112:1466–73. [PubMed: 28508868]
- Hassan M, Aceves S, Dohil R, Gharibans A, Newbury R, Proudfoot J, et al. Esophageal Compliance Quantifies Epithelial Remodeling in Pediatric Patients With Eosinophilic Esophagitis. J Pediatr Gastroenterol Nutr 2019; 68:559–65. [PubMed: 30418408]
- Carlson DA, Hirano I, Zalewski A, Gonsalves N, Lin Z, Pandolfino JE. Improvement in Esophageal Distensibility in Response to Medical and Diet Therapy in Eosinophilic Esophagitis. Clin Transl Gastroenterol 2017; 8:e119. [PubMed: 28981080]
- 43. Protheroe C, Woodruff SA, de Petris G, Mukkada V, Ochkur SI, Janarthanan S, et al. A novel histologic scoring system to evaluate mucosal biopsies from patients with eosinophilic esophagitis. Clin Gastroenterol Hepatol 2009; 7:749–55 e11. [PubMed: 19345285]
- 44. Wen T, Stucke EM, Grotjan TM, Kemme KA, Abonia JP, Putnam PE, et al. Molecular Diagnosis of Eosinophilic Esophagitis by Gene Expression Profiling. Gastroenterology 2013.
- 45. Shoda T, Wen T, Aceves SS, Abonia JP, Atkins D. Eosinophilic oesophagitis endotype classification by molecular, clinical, and histopathological analyses: a cross sectional study Lancet Gastroenterology Hepatol 2018.
- Kelly KJ, Lazenby AJ, Rowe PC, Yardley JH, Perman JA, Sampson HA. Eosinophilic esophagitis attributed to gastroesophageal reflux: improvement with an amino acid-based formula. Gastroenterology 1995; 109:1503–12. [PubMed: 7557132]
- Gonsalves N, Kagalwalla AF. Dietary treatment of eosinophilic esophagitis. Gastroenterol Clin North Am 2014; 43:375–83. [PubMed: 24813522]
- Arias A, Gonzalez-Cervera J, Tenias JM, Lucendo AJ. Efficacy of dietary interventions for inducing histologic remission in patients with eosinophilic esophagitis: a systematic review and meta-analysis. Gastroenterology 2014; 146:1639–48. [PubMed: 24534634]
- Peterson KA, Byrne KR, Vinson LA, Ying J, Boynton KK, Fang JC, et al. Elemental diet induces histologic response in adult eosinophilic esophagitis. Am J Gastroenterol 2013; 108:759–66. [PubMed: 23381017]
- 50. Spergel JM, Brown-Whitehorn TF, Cianferoni A, Shuker M, Wang ML, Verma R, et al. Identification of causative foods in children with eosinophilic esophagitis treated with an elimination diet. J Allergy Clin Immunol 2012; 130:461–7 e5. [PubMed: 22743304]

- Aceves SS. Food allergy testing in eosinophilic esophagitis: what the gastroenterologist needs to know. Clin Gastroenterol Hepatol 2014; 12:1216–23. [PubMed: 24035776]
- Rodriguez-Sanchez J, Gomez Torrijos E, Lopez Viedma B, de la Santa Belda E, Martin Davila F, Garcia Rodriguez C, et al. Efficacy of IgE-targeted vs empiric six-food elimination diets for adult eosinophilic oesophagitis. Allergy 2014; 69:936–42. [PubMed: 24816218]
- Loizou D, Enav B, Komlodi-Pasztor E, Hider P, Kim-Chang J, Noonan L, et al. A pilot study of omalizumab in eosinophilic esophagitis. PLoS One 2015; 10:e0113483. [PubMed: 25789989]
- Shu QM, Aceves SS. Medical and dietary management of eosinophilic esophagitis. Ann Allergy Asthma Immunol 2018; 121:156–61. [PubMed: 29753831]
- 55. Armentia A, Martin-Armentia S, Martin-Armentia B, Santos-Fernandez J, Alvarez R, Madrigal B, et al. Is eosinophilic esophagitis an equivalent of pollen allergic asthma? Analysis of biopsies and therapy guided by component resolved diagnosis. Allergol Immunopathol (Madr) 2018.
- 56. van Rhijn BD, van Ree R, Versteeg SA, Vlieg-Boerstra BJ, Sprikkelman AB, Terreehorst I, et al. Birch pollen sensitization with cross-reactivity to food allergens predominates in adults with eosinophilic esophagitis. Allergy 2013; 68:1475–81. [PubMed: 24351068]
- 57. Barbi E, Gerarduzzi T, Longo G, Ventura A. Fatal allergy as a possible consequence of long-term elimination diet. Allergy 2004; 59:668–9.
- 58. Rawson R, Anilkumar A, Newbury RO, Bafna V, Aquino M, Palmquist J, et al. The TGFbeta1 Promoter SNP C-509T and Food Sensitization Promote Esophageal Remodeling in Pediatric Eosinophilic Esophagitis. PLoS One 2015; 10:e0144651. [PubMed: 26656423]
- Fahey LM, Chandramouleeswaran PM, Guan S, Benitez AJ, Furuta GT, Aceves SS, et al. Food allergen triggers are increased in children with the TSLP risk allele and eosinophilic esophagitis. Clin Transl Gastroenterol 2018; 9:139. [PubMed: 29511165]
- 60. Warners MJ, Terreehorst I, van den Wijngaard RM, Akkerdaas J, van Esch B, van Ree R, et al. Abnormal Responses to Local Esophageal Food Allergen Injections in Adult Patients With Eosinophilic Esophagitis. Gastroenterology 2018; 154:57–60 e2. [PubMed: 28870530]
- Kagalwalla AF, Sentongo TA, Ritz S, Hess T, Nelson SP, Emerick KM, et al. Effect of six-food elimination diet on clinical and histologic outcomes in eosinophilic esophagitis. Clin Gastroenterol Hepatol 2006; 4:1097–102. [PubMed: 16860614]
- Gonsalves N, Yang GY, Doerfler B, Ritz S, Ditto AM, Hirano I. Elimination diet effectively treats eosinophilic esophagitis in adults; food reintroduction identifies causative factors. Gastroenterology 2012; 142:1451–9 e1. [PubMed: 22391333]
- 63. Lucendo AJ, Arias A, Gonzalez-Cervera J, Yague-Compadre JL, Guagnozzi D, Angueira T, et al. Empiric 6-food elimination diet induced and maintained prolonged remission in patients with adult eosinophilic esophagitis: a prospective study on the food cause of the disease. J Allergy Clin Immunol 2013; 131:797–804. [PubMed: 23375693]
- Molina-Infante J, Arias A, Barrio J, Rodriguez-Sanchez J, Sanchez-Cazalilla M, Lucendo AJ. Four-food group elimination diet for adult eosinophilic esophagitis: A prospective multicenter study. J Allergy Clin Immunol 2014; 134:1093–9 e1. [PubMed: 25174868]
- Kagalwalla AF, Wechsler JB, Amsden K, Schwartz S, Makhija M, Olive A, et al. Efficacy of a 4-Food Elimination Diet for Children With Eosinophilic Esophagitis. Clin Gastroenterol Hepatol 2017; 15:1698–707 e7. [PubMed: 28603055]
- 66. Doerfler B, Bryce P, Hirano I, Gonsalves N. Practical approach to implementing dietary therapy in adults with eosinophilic esophagitis: the Chicago experience. Dis Esophagus 2015; 28:42–58. [PubMed: 24602224]
- Fillon SA, Harris JK, Wagner BD, Kelly CJ, Stevens MJ, Moore W, et al. Novel device to sample the esophageal microbiome--the esophageal string test. PLoS One 2012; 7:e42938. [PubMed: 22957025]
- Leung J, Hundal NV, Katz AJ, Shreffler WG, Yuan Q, Butterworth CA, et al. Tolerance of baked milk in patients with cow's milk-mediated eosinophilic esophagitis. J Allergy Clin Immunol 2013; 132:1215–6 e1. [PubMed: 24084076]
- 69. Konikoff MR, Noel RJ, Blanchard C, Kirby C, Jameson SC, Buckmeier BK, et al. A randomized, double-blind, placebo-controlled trial of fluticasone propionate for pediatric eosinophilic esophagitis. Gastroenterology 2006; 131:1381–91. [PubMed: 17101314]

- 70. Dellon ES, Katzka DA, Collins MH, Gupta SK, Lan L, Williams J, et al. Safety and Efficacy of Budesonide Oral Suspension Maintenance Therapy in Patients With Eosinophilic Esophagitis. Clin Gastroenterol Hepatol 2018.
- Dellon ES, Katzka DA, Collins MH, Hamdani M, Gupta SK, Hirano I, et al. Budesonide Oral Suspension Improves Symptomatic, Endoscopic, and Histologic Parameters Compared With Placebo in Patients With Eosinophilic Esophagitis. Gastroenterology 2017; 152:776–86 e5. [PubMed: 27889574]
- 72. Lucendo AJ, Miehlke S, Schlag C, Vieth M, von Arnim U, Molina-Infante J, et al. Efficacy of Budesonide Orodispersible Tablets as Induction Therapy for Eosinophilic Esophagitis in a Randomized Placebo-Controlled Trial. Gastroenterology 2019; 157:74–86 e15. [PubMed: 30922997]
- Miehlke S, Hruz P, Vieth M, Bussmann C, von Arnim U, Bajbouj M, et al. A randomised, doubleblind trial comparing budesonide formulations and dosages for short-term treatment of eosinophilic oesophagitis. Gut 2016; 65:390–9. [PubMed: 25792708]
- Murali AR, Gupta A, Attar BM, Ravi V, Koduru P. Topical steroids in eosinophilic esophagitis: Systematic review and meta-analysis of placebo-controlled randomized clinical trials. J Gastroenterol Hepatol 2016; 31:1111–9. [PubMed: 26699695]
- 75. Rawla P, Sunkara T, Thandra KC, Gaduputi V. Efficacy and Safety of Budesonide in the Treatment of Eosinophilic Esophagitis: Updated Systematic Review and Meta-Analysis of Randomized and Non-Randomized Studies. Drugs R D 2018; 18:259–69. [PubMed: 30387081]
- 76. Eluri S, Runge TM, Hansen J, Kochar B, Reed CC, Robey BS, et al. Diminishing Effectiveness of Long-Term Maintenance Topical Steroid Therapy in PPI Non-Responsive Eosinophilic Esophagitis. Clin Transl Gastroenterol 2017; 8:e97. [PubMed: 28617448]
- 77. Collins CA, Palmquist J, Proudfoot JA, Qian A, Wangberg H, Khosh-Hemmat E, et al. Evaluation of long-term course in children with eosinophilic esophagitis reveals distinct histologic patterns and clinical characteristics. J Allergy Clin Immunol 2019.
- Jensen ET, Huang KZ, Chen HX, Landes LE, McConnell KA, Almond MA, et al. Longitudinal Growth Outcomes Following First-line Treatment for Pediatric Patients With Eosinophilic Esophagitis. J Pediatr Gastroenterol Nutr 2019; 68:50–5. [PubMed: 30074576]
- Cohen MS, Kaufman AB, Palazzo JP, Nevin D, Dimarino AJ Jr., Cohen S An audit of endoscopic complications in adult eosinophilic esophagitis. Clin Gastroenterol Hepatol 2007; 5:1149–53. [PubMed: 17683993]
- Schoepfer AM, Gonsalves N, Bussmann C, Conus S, Simon HU, Straumann A, et al. Esophageal dilation in eosinophilic esophagitis: effectiveness, safety, and impact on the underlying inflammation. Am J Gastroenterol 2010; 105:1062–70. [PubMed: 19935783]
- Ram G, Lee J, Ott M, Brown-Whitehorn TF, Cianferoni A, Shuker M, et al. Seasonal exacerbation of esophageal eosinophilia in children with eosinophilic esophagitis and allergic rhinitis. Ann Allergy Asthma Immunol 2015; 115:224–8 e1. [PubMed: 26235409]
- Akei HS, Mishra A, Blanchard C, Rothenberg ME. Epicutaneous antigen exposure primes for experimental eosinophilic esophagitis in mice. Gastroenterology 2005; 129:985–94. [PubMed: 16143136]
- Ramirez RM, Jacobs RL. Eosinophilic esophagitis treated with immunotherapy to dust mites. J Allergy Clin Immunol 2013; 132:503–4. [PubMed: 23763975]
- Kuchen T, Straumann A, Safroneeva E, Romero Y, Bussmann C, Vavricka S, et al. Swallowed topical corticosteroids reduce the risk for long-lasting bolus impactions in eosinophilic esophagitis. Allergy 2014.
- 85. Greuter T, Safroneeva E, Bussmann C, Biedermann L, Vavricka SR, Katzka DA, et al. Maintenance Treatment Of Eosinophilic Esophagitis With Swallowed Topical Steroids Alters Disease Course Over A 5-Year Follow-Up Period In Adult Patients. Clin Gastroenterol Hepatol 2018.
- Eluri S, Runge TM, Cotton CC, Burk CM, Wolf WA, Woosley JT, et al. The extremely narrowcaliber esophagus is a treatment-resistant subphenotype of eosinophilic esophagitis. Gastrointest Endosc 2016; 83:1142–8. [PubMed: 26608127]

What Do we know?

EoE is a chronic immune mediated disorder characterized by symptoms related to esophageal dysfunction and eosinophilic histologic inflammation

Untreated disease can lead to esophageal remodeling and strictures and maintenance therapy is advised

Both dietary and medical therapy for this condition have been shown to effectively reduce histologic inflammation, improve clinical symptoms and endoscopic abnormalities, and remodeling in a subset of patients

What is still unknown?

Is there a way to better identify food allergens in identification of food triggers in EoE?

Are there clinical or genetic predictors of response to therapy or progression of this disease?

What are the most effective maintenance therapies?

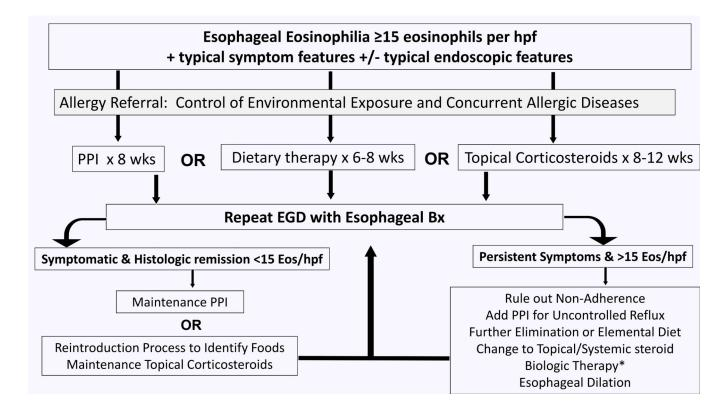

Figure 1:

Suggested algorithm for EoE management. *See Dellon and Hirano article in this issue for further information on emerging biologic therapy.