

UC Davis

UC Davis Previously Published Works

Title

First report of caprine abortions due to Chlamydia abortus in Argentina.

Permalink

<https://escholarship.org/uc/item/4398k3jd>

Journal

Veterinary medicine and science, 5(2)

ISSN

2053-1095

Authors

Di Paolo, Leandro A
Alvarado Pinedo, María F
Origlia, Javier
et al.

Publication Date

2019-05-01

DOI

10.1002/vms3.145

Peer reviewed

Case Report

First report of caprine abortions due to *Chlamydia abortus* in Argentina

Leandro A. Di Paolo*, María F. Alvarado Pinedo*, Javier Origlia†, Gerardo Fernández‡, Francisco A. Uzal§  and Gabriel E. Travería* 

*Facultad de Ciencias Veterinarias, Universidad Nacional de La Plata, CEDIVE, La Plata, Argentina, †Facultad de Ciencias Veterinarias, Cátedra de Aves y Pílferos, Universidad Nacional de La Plata, La Plata, Argentina, ‡Coprosamen, Mendoza, Argentina and §California Animal Health and Food Safety Laboratory, School of Veterinary Medicine, San Bernardino branch, University of California, Davis, California, USA

Abstract

Infectious abortions of goats in Argentina are mainly associated with brucellosis and toxoplasmosis. In this paper, we describe an abortion outbreak in goats caused by *Chlamydia abortus*. Seventy out of 400 goats aborted. Placental smears stained with modified Ziehl-Neelsen stain showed many chlamydia-like bodies within trophoblasts. One stillborn fetus was necropsied and the placenta was examined. No gross lesions were seen in the fetus, but the inter-cotyledonary areas of the placenta were thickened and covered by fibrino-suppurative exudate. The most consistent microscopic finding was found in the placenta and consisted of fibrinoid necrotic vasculitis, with mixed inflammatory infiltration in the tunica media. Immunohistochemistry of the placenta was positive for *Chlamydia* spp. The results of polymerase chain reaction targeting 23S rRNA gene performed on placenta were positive for *Chlamydia* spp. An analysis of 417 amplified nucleotide sequences revealed 99% identity to those of *C. abortus* pm225 (GenBank AJ005617) and pm112 (GenBank AJ005613) isolates. To the best of our knowledge, this is the first report of abortion associated with *C. abortus* in Argentina.

Keywords: Abortion, *Chlamydia abortus*, Goats.

Correspondence: Francisco A. Uzal, California Animal Health and Food Safety Laboratory, San Bernardino Branch, UC Davis, 105 W Central Ave, San Bernardino 92408, CA, USA. E-mail: fauzal@ucdavis.edu

Introduction

Infectious abortions are among the most significant problems for goat breeding in Argentina (Samartino 2002; Rossetti *et al.* 2017). These abortions are caused mostly by brucellosis and toxoplasmosis. Other infectious causes of abortion have been poorly characterized (Unzaga *et al.* 2014).

In goats, *Chlamydia abortus* produces abortion mostly due to placentitis associated with placental infection (Schlafer & Miller 2007; Longbottom *et al.* 2013). The oro-nasal route is the natural port of entry (Gutierrez *et al.* 2011), followed by blood spread of the organism and, in pregnant does, invasion of trophoblasts in the placentomes, from which bacteria spread to the inter-cotyledonary areas.

These changes in the placenta result in late-term abortions or stillbirths (Buxton *et al.* 2002).

C. abortus stands for the main cause of abortion in sheep and goats at global level (Aitken & Longbottom 2007). In the United Kingdom up to 37% of abortions in sheep are caused by *C. abortus* (Mearns 2007). Australia and New Zealand are considered free of *C. abortus* infection (Longbottom & Coulter 2003). Two neighbouring countries of Argentina, i.e. Uruguay and Chile, recently confirmed the presence of abortion induced by *Chlamydia* sp. in goats (OIE 2012; Giannitti *et al.* 2016).

Abortion by *Chlamydia* spp. in goats has not been reported before in Argentina. This study describes an outbreak of abortions caused by *C. abortus* in a herd of goats from Mendoza Province, Argentina.

Materials and methods

Animals

During the kidding season in the spring, 70 does in a flock of 400 criollo goats located in the San Rafael Department of Mendoza Province aborted term fetuses or gave birth to weak kids during a 6 weeks period.

The goats of the affected flock were reared under extensive grazing conditions during the day and they were locked in a small corral every night, where they were provided water ad-libitum. Health management included regular *Fasciola hepatica* treatment with triclabendazole 10% (Ganafort®, Argentina) and vaccination against brucellosis with *Brucella melitensis* Rev.1 vaccine (SENASA, Argentina).

Pathology

One stillborn kid and its placenta were submitted for necropsy and gross examination, respectively. Samples of liver, thymus, spleen, lung, complete brain and placenta were collected and fixed by immersion in 10%, buffered formalin, pH 7.2 and processed routinely for the production of 4 µm thick paraffin sections that were stained with haematoxylin and eosin. Selected sections of placenta were also processed by immunohistochemistry (IHC) for *Toxoplasma gondii*, *Coxiella burnetii* and *Chlamydia* spp., as previously described (Dilbeck & McElwain 1994; Giannitti *et al.* 2016). Briefly, antigen retrieval was performed in a decloaking chamber, followed by the quenching of endogenous peroxidase with 3% hydrogen peroxide. The following primary antibodies were used for *T. gondii*, *C. burnetii* and *Chlamydia* spp., respectively: B. Barr CAHF-D Rbt# 58 (rabbit polyclonal; University of California, Davis, CA, US), AB-COX-MAB (mouse monoclonal; U.S. Department of Defense, Critical Reagents Program, Washington DC, US) and Anti-*Chlamydia* lipopolysaccharide antibody (mouse monoclonal; Virostat Inc., Westbrook, ME, US). Primary antibodies were applied followed by anti-species horse-radish peroxidase (HRP)-labelled polymer (Biocare, #GHP516, Pacheco, CA) and a detection system,

with 3-amino-9-ethylcarbazole (ThermoScientific, #TA-125-SA, Fremont, CA) as the chromogen substrate solution. Samples of caprine placentas which were PCR positive or negative for these microorganisms were used as positive and negative controls, respectively.

Bacteriology

Impression smears from cotyledons were stained using the modified Ziehl-Neelsen stain (Poester *et al.* 2010). Cotyledon samples and abomasal content were cultured under aerobic and microaerophilic conditions on 5% sheep blood agar at 37°C for 72 h.

Molecular analysis

Samples of placenta were processed by a quantitative real-time PCR to detect the 23S rRNA gene of the *Chlamydiaceae* family as previously described (Ehrlich *et al.* 2006). Briefly, genomic DNA was extracted from 25 µg of placental tissue with the PureLink™ Genomic DNA Mini Kit (Invitrogen, Carlsbad, CA, USA). The samples were further examined using a nested PCR assay (Kaltenböeck *et al.* 1997; Sprague *et al.* 2009) of outer membrane protein A gene (*ompA* also known as *omp1*), the outer primer set 191CHOMP/CHOMP371 was used to amplify a 576-bp fragment. In the second amplification round, the following inner primers sets were used: 242B577/CHOMP336s representing *C. abortus* (formerly known as *C. psittaci* serovar 1) and 204PECOR/CHOMP336s representing *C. pecorum* (Everett *et al.* 1999). In addition, 201CHOMP/CHOMP336s was used to amplify a segment in variable domains III and IV from the *ompA* gene of all *Chlamydia* spp. for sequencing (Sachse & Hotzel 2003; Sprague *et al.* 2009). The reactions were carried out in a thermal cycler IQ™ Multicolor Real-Time PCR Detection System (Bio Rad, Hercules, CA, USA). Amplicons were separated on a 1.5% agarose gel by electrophoresis and observed with ethidium bromide under UV light.

The target amplification product from the primer set 201CHOMP/CHOMP336s was purified using an

AccuPrep® Gel Purification Kit (Bioneer Corporation, Seoul, Korea) and subjected to a direct nucleotide sequencing reaction in both directions by a sequencing service (Unidad de Genómica, Instituto de Biotecnología, Instituto Nacional de Tecnología Agropecuaria, Castelar, Argentina).

The sequence was aligned and trimmed using ClustalX (Conway Institute UCD Dublin, Dublin, Ireland) and compared through BLASTn 2.2.19 to other *Chlamydia ompA* gene fragments obtained from the GenBank data bank. The sequence was found to be most closely homologous to *C. abortus* strains in the databases. The strain was designated as *Chlamydia abortus* strain CEDIVE-G-4661/12 and submitted to GenBank (Accession number KU728158).

Serology

Serum samples from the stillborn fetus and five aborted does were tested to detect antibodies against *B. melitensis* and *T. gondii* by plate agglutination and indirect immunofluorescence tests, respectively, as previously described (Moré *et al.* 2008; Unzaga *et al.* 2014).

Results

Grossly, the placenta was thickened, with extensive multifocal necrotic foci and diffuse fibrinopurulent exudate on the chorionic surface (Fig. 1a). These lesions were particularly evident in inter-cotyledonary spaces. No significant gross abnormalities were observed in the fetus.

Microscopically, the chorioallantoic membrane showed diffuse necrosis of the villus and adjacent inter-cotyledonary epithelium, which was replaced by abundant eosinophilic karyorrhectic debris, viable and degenerate neutrophils, fewer lymphocytes, plasma cells and macrophages and multifocal mineralization. A few trophoblasts were scattered throughout the necrotic debris and were often expanded by many intracytoplasmic, basophilic, ~ 1 µm diameter inclusions (Fig. 1b). Multifocally, the blood vessels of the chorioallantoic membrane were infiltrated by eosinophilic karyorrhectic debris, neutrophils, fewer

lymphocytes, plasma cells and macrophages and small amounts of fibrin; the vascular lumen was occluded by fibrin thrombi. There were also perivascular accumulations of viable and degenerate neutrophils, macrophages, lymphocytes and plasma cells (Fig. 1c). In fetal brain, the Virchow-Robin spaces were multifocally distended by moderate numbers of lymphocytes and macrophages with fewer neutrophils and necrotic debris. The endothelial cells of these blood vessels were hypertrophic and the wall of those vessels presented similar changes to those described in the chorioallantoic membrane. Surrounding these blood vessels there was spongiosis and the myelin sheaths were dilated surrounding swollen axons. A few neurons showed central chromatolysis or were necrotic. In the liver, small multifocal areas of coagulative necrosis and multifocal infiltration with lymphocytes, macrophages and plasma cells, together with lymphoplasmacytic cholangiohepatitis were observed. In the lung, diffuse lymphoplasmacytic infiltration was observed in alveolar septae.

IHC showed strong positivity mostly in the cytoplasm of the trophoblasts but also in the intercellular space (Fig. 1d). IHC for *T. gondii* and *C. burnetii* was negative.

Smears of placenta stained with modified Ziehl-Neelsen showed a large number of red, pin point bodies free in the intercellular space and also in the cytoplasm of trophoblasts. No bacteria were isolated from the placenta.

Real-time PCR targeting 23S rRNA gene from placental tissue was positive for the presence of *Chlamydia* spp. The nested PCR was positive for *C. abortus* and negative for *C. pecorum* (Kaltenböeck *et al.* 1997; Sprague *et al.* 2009).

The results of the BLASTn sequence analysis of amplified nucleotide sequences revealed 99% identity (417 nucleotides) with sequences of the *C. abortus* strain goat origin from China and Greece (GenBank KF130872 and GenBank HQ622433, respectively) and also with the sequence of sheep strain (GenBank KC879303) and bovine strain LW508 (GenBank M73040).

Serology for brucellosis and toxoplasmosis was negative in all animals tested.

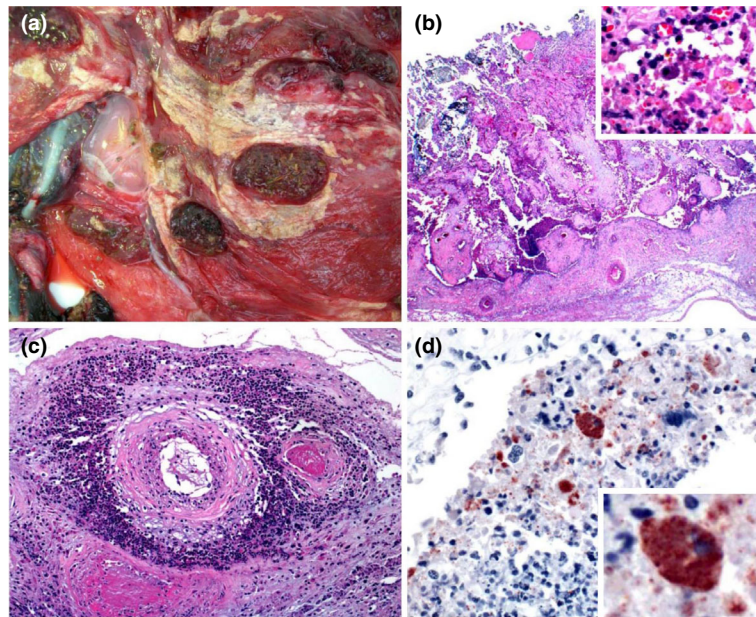

Fig. 1 Placenta of a goat that aborted due to *Chlamydia abortus* infection. (a) Gross view of the chorionic side of the placenta. The membrane is thickened, with extensive multifocal to coalescing fibrinopurulent exudate. (b) Necrosis of chorioallantoic membrane, with eosinophilic cellular and karyorrhectic debris, viable and degenerate neutrophils, fewer macrophages and multifocal mineralization. Insert: higher magnification showing inflammatory cells and a trophoblast with myriad intracytoplasmic inclusions. HE. (c) Arteries within the chorioallantoic membrane showing vasculitis, thrombosis and perivascular accumulations of viable and degenerate neutrophils, macrophages, lymphocytes and plasma cells. HE. (d) Chorionic villus showing trophoblasts with myriad intracytoplasmic inclusions stained positively for *Chlamydia abortus*. There is also extracellular positive material. Insert: higher magnification showing positively stained trophoblasts. *C. abortus* immunohistochemistry.

Discussion

A presumptive diagnosis of chlamydiosis was established based on gross and microscopic changes, including the examination of the modified Ziehl-Neelsen stained smears of placenta. Confirmation was achieved by IHC and PCR. The latter also provided confirmation that *C. abortus* was the species of chlamydia involved. In addition, the diagnosis was supported by the negative results of tests performed to rule out brucellosis, toxoplasmosis and *C. burnetii* infection, the first two being the most prevalent known causes of caprine abortion in Argentina.

In Argentina, a previous study of *Chlamydia* spp. responsible for infections in wild and captive birds detected *Chlamydia psittaci*, *Chlamydia pecorum*, *Chlamydia gallinacea* and *Chlamydia pneumoniae* (Frutos *et al.* 2015). Recently Rojas *et al.* (2018) detected Chlamydiaceae DNA in 12 samples of 251 bovine aborted fetuses (4.78%) and *C. abortus* was

detected in five of the studied cases (1.99%). The mentioned study confirmed the presence of *C. abortus* in La Pampa Province, not far from Mendoza Province, the location of the present case. Sporadic abortions in goats from Uruguay were associated with *C. pecorum* (Giannitti *et al.* 2016). However, to the best of our knowledge, there have been no reports of ovine or caprine enzootic abortion associated with *C. abortus* in Argentina.

This study shows that *C. abortus* is a cause of caprine abortion in Argentina. This microorganism is a zoonotic agent and early diagnosis is of outmost importance to prevent its transmission to people in close contact with goats and to other goats in the herd. *C. abortus* should be included in the list of etiologic agents to be investigated in cases of caprine abortion in Argentina. Presence of *C. abortus* in Argentina was probably overlooked; however since new diagnostic test were established in several Latin American countries recently, chlamydiosis was also

reported in Uruguay (Giannitti *et al.* 2016), Chile (OIE 2012) and Argentina (this report). Humans are at highest risk during and immediately after abortion or parturition as large numbers of this organism are released to the environment with the fetal fluids (Seth-Smith *et al.* 2017). Additional studies are required to determine the prevalence of *C. abortus* infection in goats in Argentina.

Acknowledgements

We thank Ms Karen Sverlow and Juliann Beingesser for excellent technical support.

Source of funding

This paper was partly funded by the California Animal Health and Food Safety Laboratory, UC Davis, USA.

Conflicts of interest

The authors declare that there are no conflicts of interest.

Ethics Statement

The authors confirm that the ethical policies of the journal, as noted on the journal's author guidelines page, have been adhered.

Contributions

Di Paolo: design, diagnosis, review Ms; Alvarado Pinedo: diagnosis, review Ms; Origlia: diagnosis, review Ms; Fernandez: diagnosis, review Ms; Uzal: diagnosis, writing the Ms; Traveria: diagnosis, writing the Ms

References

- Aitken I.D., Longbottom D. (2007) Chlamydial abortion. In: *Diseases of sheep fourth edition*, (eds I.D. Aitken), pp 105–112. Blackwell Scientific Ltd.: Oxford, UK.
- Buxton D., Anderson I.E., Longbottom D., Livingstone M., Wattegedera S. & Entrican G. (2002) Ovine chlamydial abortion: characterization of the inflammatory immune response in placental tissues. *Journal of Comparative Pathology* **127**, 133–141.
- Dilbeck P.M. & McElwain T.F. (1994) Immunohistochemical detection of *Coxiella burnettii* in formalin-fixed placenta. *Journal of Veterinary Diagnostic Investigation* **6**, 125–127.
- Ehrlich R., Slickers P., Goellner S., Hotzel H. & Sachse K. (2006) Optimized DNA microarray assay allows detection and genotyping of single PCR-amplifiable target copies. *Molecular and Cellular Probes* **20**, 60–63.
- Everett K., Bush R. & Andersen A. (1999) Emended description of the order Chlamydiales, proposal of Parachlamydiaceae fam. nov. and Simkaniaceae fam. nov., each containing one monotypic genus, revised taxonomy of the family Chlamydiaceae, including a new genus and five new species, and standards for the identification of organisms. *International Journal of Systematic Bacteriology* **49**, 415–440.
- Frutos M.C., Monetti M.S., Vaulet L.G., Cadario M.E., Fermepin M.R., Ré V.E. & Cuffini C.G. (2015) Genetic diversity of Chlamydia among captive birds from central Argentina. *Avian Pathology* **44**, 50–56. <https://doi.org/10.1080/03079457.2014.993593>.
- Giannitti F., Anderson M., Miller M., Rowe J., Sverlow K., Vasquez M., Cantón G. (2016) Chlamydia pecorum: fetal and placental lesions in sporadic caprine abortion. *Journal of Veterinary Diagnostic Investigation* **2**, 184–189. <https://doi.org/10.1177/1040638715625729>.
- Gutierrez J., Williams E.J., O'Donovan J., Brady C., Proctor A.F., Marques P.X. *et al.* (2011) Monitoring clinical outcomes, pathological changes and shedding of Chlamydophila abortus following experimental challenge of periparturient ewes utilizing the natural route of infection. *Veterinary Microbiology* **147**, 119–126. <https://doi.org/10.1016/j.vetmic.2010.06.015>
- Kaltenböeck B., Schmeer N. & Schneider R. (1997) Evidence for numerous omp1 alleles of porcine Chlamydia trachomatis and novel chlamydial species obtained by PCR. *Journal of Clinical Microbiology* **35**, 1835–1841.
- Longbottom D. & Coulter L.J. (2003) Animal chlamydioses and zoonotic implications. *Journal of Comparative Pathology* **128**, 217–244. <https://doi.org/10.1053/jcpa.2002.0629>.
- Longbottom D., Entrican G., Wheelhouse N., Brough H. & Milne C. (2013) Evaluation of the impact and control of enzootic abortion of ewes. *Veterinary Journal* **195**, 257–259. <https://doi.org/10.1016/j.tvjl.2012.06.018>.
- Mearns R. (2007) Abortion in sheep 1, investigation and principal causes. *Practice* **29**, 40–46.
- Moré G., Basso W., Bacigalupe D., Venturini M.C. & Venturini L. (2008) Diagnosis of Sarcocystis cruzi, Neospora caninum, and Toxoplasma gondii infections in cattle. *Parasitology Research* **102**, 671–675.

- OIE. (2012) Event summary: Enzootic abortion of ewes (ovine chlamydiosis), Chile. Available at: http://www.oie.int/wahis_2/public/wahid.php/Reviewreport/Review/viewsummary?fupser=&dothis=&reportid=12046 (Accessed 5 September 2018).
- Poester F.P., Nielsen K., Samartino L.E. & Yu W.L. (2010) Diagnosis of Brucellosis. *The Open Veterinary Science Journal* **4**, 46–60.
- Rojas M.D., Fort M., Bettermann S., Entrocassi C., Costamagna S.R., Sachse K., Rodriguez Fermepin M. (2018) [Detection of Chlamydia abortus in bovine reproductive losses in the province of La Pampa, Argentina]. *Revista Argentina de Microbiología* **50**:269–274. S0325-7541(17)30169-4. <https://doi.org/10.1016/j.ram.2017.10.002>.
- Rossetti C.A., Arenas-Gamboa A.M., Maurizio E. (2017) Caprine brucellosis: a historically neglected disease with significant impact on public health. *PLoS Neglected Tropical Diseases* **17**, e0005692. <https://doi.org/10.1371/journal.pntd.0005692>.
- Sachse K. & Hotzel H. (2003) Detection and differentiation of Chlamydiae by nested PCR. *Methods in molecular biology* **216**, 123–136.
- Samartino L. (2002) Brucellosis in Argentina. *Veterinary Microbiology* **90**, 71–80.
- Schlafer D.H. & Miller R.B. (2007) Female genital system. In: *Jubb, Kennedy, and Palmer's pathology of domestic animals*. 5th edn. Vol. **3**, 502–504. (ed M.G. Maxie), Elsevier: Philadelphia, PA.
- Seth-Smith H.M., Busó L.S., Livingstone M., Sait M., Harris S.R., Aitchison K.D. *et al.* (2017) European Chlamydia abortus livestock isolate genomes reveal unusual stability and limited diversity, reflected in geographical signatures. *BMC Genomics* **4**, 344. <https://doi.org/10.1186/s12864-017-3657-y>.
- Sprague L.D., Schubert E., Hotzel H., Scharf S., Sachse K. (2009) The detection of Chlamydia psittaci genotype C infection in dogs. *The Veterinary Journal* **181**, 274–279. <https://doi.org/10.1016/j.tvjl.2008.04.002>.
- Unzaga J.M., Moré G., Bacigalupe D., Rambeaud M., Pardini L., Dellarupe A. *et al.* (2014) Toxoplasma gondii and Neospora caninum infections in goat abortions from Argentina. *Parasitology International* **63**, 865–867. <https://doi.org/10.1016/j.parint.2014.07.009>.