UC Irvine UC Irvine Previously Published Works

Title

Benign lymphoid aggregates in the bone marrow: distribution patterns of B and T lymphocytes

Permalink https://escholarship.org/uc/item/44v7c78b

Journal Human Pathology, 44(4)

ISSN 0046-8177

Authors

Naemi, Kaveh Brynes, Russell K Reisian, Niloufar <u>et al.</u>

Publication Date

2013-04-01

DOI

10.1016/j.humpath.2012.06.012

Copyright Information

This work is made available under the terms of a Creative Commons Attribution License, available at https://creativecommons.org/licenses/by/4.0/

Peer reviewed



Original contribution

Human PATHOLOGY

www.elsevier.com/locate/humpath

Benign lymphoid aggregates in the bone marrow: distribution patterns of B and T lymphocytes

Kaveh Naemi DO^a, Russell K. Brynes MD^b, Niloufar Reisian MD^a, Abbey Johnston MD^a, Ramandeep Dhillon MS^a, Vighnesh Walavalkar MD^a, Xiaohui Zhao MD, PhD^a, Sherif A. Rezk MD^{a,*}

^aDepartment of Pathology and Laboratory Medicine, University of California Irvine Medical Center, Orange, CA 92868, USA ^bDepartment of Pathology, University of Southern California Keck School of Medicine, Los Angeles, CA 90033, USA

Received 7 April 2012; revised 21 June 2012; accepted 27 June 2012

Keywords:

Benign lymphoid aggregates; Bone marrow; Lymphoma; B lymphocytes; T lymphocytes Summary Benign lymphoid aggregates are seen in only a minority of bone marrow specimens, but their distinction from non-Hodgkin lymphoma, particularly B-cell lymphomas, can represent a diagnostic challenge. Although criteria have been proposed to help distinguish between benign and malignant aggregates, a detailed description of the distribution patterns of B and T lymphocytes within benign lymphoid aggregates has not been investigated. One hundred thirty-seven cases of bone marrow specimens containing benign aggregates were studied with a panel of immunostains. A subset of these cases was also examined for immunoglobulin gene rearrangements by polymerase chain reaction. The aggregates were categorized based on size, location (paratrabecular or random), presence of infiltrating edges, and distribution of lymphoid cell populations. In addition, we examined 40 cases of bone marrow biopsies with documented malignant lymphoid aggregates for comparison purposes. We report that the distribution of B and T lymphocytes within lymphoid aggregates may serve as a useful criterion to aid in the separation between benign and malignant aggregates. When aggregates exhibit a predominance of T cells, consist of a central core of T cells surrounded by a rim of B cells, or have a mixed distribution of B and T cells, they are more likely to be benign. On the other hand, an increased likelihood of malignancy occurs when aggregates exhibit a predominance of B cells or consist of a central core of B cells surrounded by a rim of T cells (excluding germinal center formation), and assessing other features worrisome of malignancy (large aggregate size, presence of infiltrative edges, cellular atypia, and paratrabecular location, among others) is warranted.

 $\ensuremath{\mathbb{C}}$ 2013 Elsevier Inc. All rights reserved.

1. Introduction

Lymphoid aggregates, whether benign or malignant, are a relatively uncommon finding in bone marrow biopsy specimens. In many cases, identifying the neoplastic nature

E-mail address: srezk@uci.edu (S. A. Rezk).

of the aggregates by morphology can be easily achieved; however, in instances when multiple aggregates are identified with no documented history of lymphoma, such distinction may be difficult to achieve with certainty. Morphologic and immunophenotypic criteria have been proposed to help distinguish between benign and malignant lymphoid aggregates. Benign lymphoid aggregates (BLAs) are typically small (<600 μ m), have distinct borders without interstitial spillage of lymphoid cells, and have a nonparatrabecular location [1-3]. On the other hand, variation in the size of the

^{*} Corresponding author. Department of Pathology, University of California Irvine Medical Center, Orange, CA 92867. Tel.: +1 714 456 5009; fax: +1 714 456 2394.

^{0046-8177/\$ –} see front matter © 2013 Elsevier Inc. All rights reserved. http://dx.doi.org/10.1016/j.humpath.2012.06.012

lymphoid aggregates, paratrabecular location, inclusion of fat cells, and location surrounding large sinuses are all features that have been reported to be worrisome for malignancy [2,3].

BLAs have been reported to be associated with a variety of conditions including aging, autoimmune diseases, inflammatory conditions, and infectious disorders [1]. They have also been reported to be commonly identified in patients with chronic myeloproliferative neoplasms, especially primary myelofibrosis [4] and, rarely, in association with myelodysplastic syndromes [5]. Moreover, an increased incidence of benign aggregates in lymphoma patients who have been treated with rituximab has recently been reported [6,7]. These aggregates are often found in postchemotherapy bone marrow specimens and can mimic residual lymphoma [7,8]. BLAs have also been rarely reported in association with tobacco use and certain medications [9,10].

The use of immunohistochemical stains to assist in distinguishing between benign and malignant aggregates has been investigated before, although in a relatively limited fashion [2,9,11]. Previous studies have focused on conventional stains but have only used a limited antibody panel, or have only investigated the distinction between BLAs and follicular lymphoma (FL) [8,12,13]. Moreover, no detailed description of the distribution of B and T lymphocytes within BLA and the significance of that distribution has been reported. In this study, we examined BLA and associated clinical conditions; however, our primary goal was to study the distribution of lymphocyte populations within the aggregates and to determine if distribution patterns can aid in the distinction of neoplastic from benign aggregates.

2. Materials and methods

A search of the pathology files at the University of California Irvine Medical Center from 1993 to 2011 identified 151 bone marrow biopsy cases with reported BLA. All cases were formalin fixed and included both the trephine and clot biopsy sections. Of these, 14 cases showed loss of the aggregates in deeper sections. On the remaining 137 cases, clinical data were examined for correlation with the presence of benign aggregates. The variables included age, sex, race, history of infectious diseases, and immunologic disorders. Forty bone marrow biopsy specimens with malignant lymphoid aggregates were selected for comparison purposes. These included 9 cases of chronic lymphocytic leukemia (CLL), 10 cases of FL, 4 cases of lymphoplasmacytic lymphoma (LPL), 3 cases of mantle cell lymphoma (MCL), 7 cases of marginal zone lymphoma (MZL), 6 cases of diffuse large B-cell lymphoma (DLBCL) with nodular aggregates, and 1 case of peripheral T-cell lymphoma (PTCL) with nodular aggregates. Follow-up information was available on 61 patients (45%), with a variable follow-up duration that consisted of 17 cases (≤ 1 year), 23 cases (1-3) years), 13 cases (3-5 years), and 8 cases (>5 years). To investigate the possible association of age with lymphocyte

distribution patterns in lymphoid aggregates, we divided the patients into age groups of less than 25, 25 to 44, 45 to 64, and 65 years and above.

A panel of immunostains that included CD3 (polyclonal 1:200; DAKO, Carpinteria, CA) and CD20 (L26, 1:400; DAKO) was performed on all cases. In addition, bcl-6 (PG-B6p, 1:20; DAKO), CD23 (MHM6, 1:200; DAKO), PD-1 (MRO-22, 1:100; Cell Margue, Rocklin, CA), and Ki-67 (MIB-1, 1:1000; DAKO) were performed on most cases (88 cases). These stains could not be performed on all cases because the aggregates significantly decreased in size or were lost in deeper sections after performing the CD3 and CD20 stains. CD23 and bcl-6 were used to identify germinal center-associated cells including follicular dendritic cells, centrocytes, and centroblasts. Additional immunostains were performed on select cases with features suspicious of malignancy. These included the following: CD79a (JCB117, 1:200; DAKO), CD43 (DF-T1, 1:400; DAKO), Kappa (polyclonal, 1:50 000; DAKO), Lambda (polyclonal, 1:40 000; DAKO), CD10 (56C6, 1:150; Leica Microsystems, Buffalo Grove, IL), and bcl-2 (124, 1:200; DAKO). We analyzed the staining pattern of the BLA with regard to the relative distribution pattern of the lymphoid populations. In addition, 20 BLA cases with different distribution patterns and corresponding flow cytometry and/or immunohistochemistry data were identified, and B-cell receptor gene rearrangement studies were performed. We were successful in obtaining data in 12 of the 20 cases.

For the B-cell gene rearrangement studies, aggregates were identified on hematoxylin and eosin-stained sections obtained from formalin-fixed clot biopsy sections and macrodissected before DNA extraction. Polymerase chain

Table 1	Immunostaining patterns of BLAs and selected
clinical fe	atures associated with BLAs

	Total cases	T-cell patterns (mostly T cells, mixed B and T cells, or a central core	B-cell patterns ^a (mostly B cells or a central core of B cells)
		of T cells)	
Total cases	137	102 (74%)	>35 (26%)
Age (y)			
<25	3	>2 (67%)	>1 (33%)
25-44	33	>27 (82%)	>6 (18%)
45-64	49	>37 (76%)	>12 (24%)
≥65	52	>35 (67%)	>17 (33%)
Male	65	>43 (66%)	>18 (34%)
Female	72	>53 (74%)	>16 (26%)
Tobacco	46	>36 (78%)	>10 (22%)
Alcohol	18	>13 (72%)	>5 (28%)
Chronic anemia	25	>20 (80%)	>5 (20%)
Immunologic disorders	24	>16 (67%)	>8 (33%)
HIV	8	>6 (75%)	>2 (25%)

^a Including cases with germinal center formation.

Table 2	Comparison of the	different morphologic features o	of bone marrow aggregates

	Total cases	T-cell patterns (mostly T cells, mixed B and T cells, or a central core of T cells)		B-cell patterns ^a (mostly B cells or a central core of B cells		Malignant cases selected for comparison purposes ^c
		All cases	Cases proven to be malignant upon follow-up ^b	All cases	Cases proven to be malignant upon follow-up ^b	
Total cases	137	102	>3 (3%)	35	>5 (14%)	40
Presence of evident infiltrative edges	5	3	>3 (100%)	2	>2 (100%)	37 (93%)
Paratrabecular location	9	3	>1 (33%)	6	>3 (50%)	20 (50%)
Presence of evident cell atypia	1	1	>1 (100%)	0	>0 (0%)	22 (55%)
Size of aggregates: small to medium	100	85	>3 (4%)	15	>1 (7%)	10 (25%)
Size of aggregates: large	37	17	>0 (0%)	20	>4 (20%)	30 (75%)

^a Including cases with germinal center formation.

^b All cases were diagnosed as malignant within 1 year of initial bone marrow biopsy, and subsequent follow-up period ranged between 2 and 4 years.

^c Including cases with a diagnosis of MCL, CLL, FL, DLBCL, LPL, MZL, and PTCL with nodular marrow involvement.

reaction (PCR) detection of B-cell clonality was restricted to the use of V_H FRII and FRIII forward primers and a J_H consensus reverse primer to amplify across the highly variable CDRII and CDRIII regions. PCR products from FRII-J_H and FRIII-J_H combinations were analyzed on polyacrylamide gel electrophoresis gels to detect monoclonal bands in the rages of 240 to 280 and 70 to 130 base pairs, respectively. IFN α R2 primers amplifying a 420-base-pair product were used as an internal control.

3. Results

3.1. Clinical features

Table 1 presents the clinical features of the patients and immunostaining patterns of the lymphoid aggregates seen in these cases. The age of the patients ranged from 12 to 99 years, with a mean age of 57 years. The incidence of BLA increased with advancing age. Many of the cases were associated with infectious disorders including HIV (8 cases), hepatitis B or C (12 cases), mycobacteriosis (2 cases) or miscellaneous fungal or bacterial infections (9 cases). Twenty-four patients with BLA had a proven diagnosis of an associated immune-mediated disorder or an inflammatory condition. A diagnosis of primary immune thrombocytopenia, made in 6 patients, was the most common.

3.2. Morphologic features

The lymphoid aggregates were categorized based on their size, location in the marrow space (paratrabecular or random distribution), and distribution of lymphocyte populations within the aggregates (Table 2). To classify the B- and T-cell distribution in the lymphoid aggregates, we defined 5 patterns using CD3 and CD20 immunostains. Pattern 1 consisted of lymphoid aggregates predominantly made up of T cells. In pattern 2, the lymphoid aggregates were composed of a mixture of B and T cells, haphazardly arranged. Pattern 3 demonstrated a core of T cells, surrounded by B cells. In pattern 4, a core of B cells was surrounded by T cells. Pattern 5 was predominantly composed of B cells (Table 1 and Fig.).

The BLAs in all age groups showed a predominance of T cells or a mixed haphazard pattern (patterns 1-3), with a minority of cases showing a B-cell pattern (patterns 4 and 5). In the age group less than 25 years, 2 of 3 cases contained aggregates with a T-cell pattern (patterns 1-3). In the 25- to 44-year age group, 82% (27/33) of the cases exhibited a T-cell pattern. In the 45- to 64-year age group, 76% (37/49) of the cases showed a T-cell pattern. In the age group of 65 years and above, 67% (35/52) of the cases had a predominant T-cell pattern. Overall, of the 137 cases studied, 102 cases (74%) had a T-cell-dominant pattern, and 35 (26%) had a B-cell-dominant pattern. Fourteen of these 137 cases contained more than 1 aggregate displaying a mixture of different patterns. Nine of the 14 cases displayed discrepant patterns, and in such situations, the case was labeled based on the dominant overall pattern. For statistical purposes, the proportions of T-cell patterns were evaluated in both the reactive and the malignant groups. Reactive cases found to be malignant upon followup were considered in the malignant group for analysis purposes. There were 129 remaining reactive cases, 99

Fig. The composite picture shows the distribution patterns of CD3-positive T cells and CD20-positive B cells in bone marrow lymphoid aggregates. Pattern 1, predominantly T cells; pattern 2, mixed B and T cells, haphazardly arranged; pattern 3, mixed with a core of T cells; pattern 4, mixed with a core of B cells; and pattern 5, predominantly B cells.

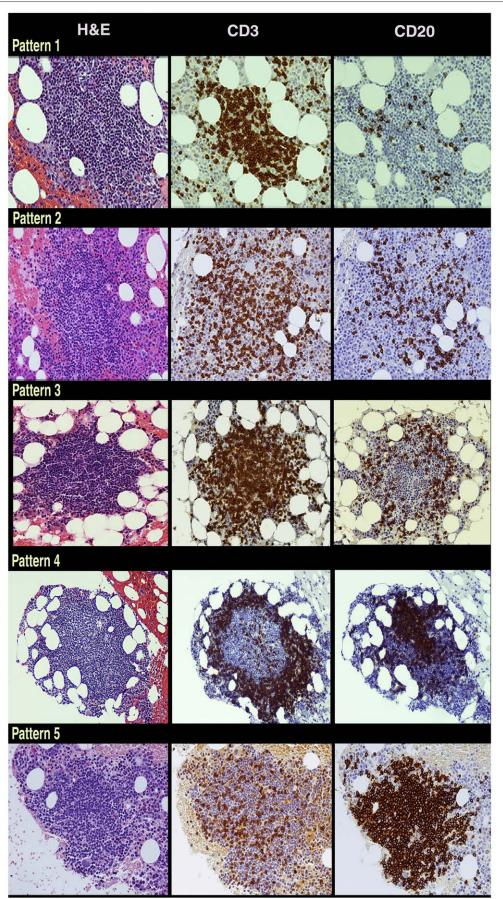

Table 3

Features of cases with B-cell gene rearrangement studies by PCR

No. Age (y) Sex Pattern PCR results Flow cytometry results Clinical history Diagnosis Comments 27 1 F 1 Inconclusive No evidence of a Diabetes Normocellular No follow-up evidence monoclonal B-cell marrow of lymphoma population 2 30 F 2 Inconclusive No evidence of a DLBCL Normocellular No follow-up available monoclonal B-cell marrow negative population for lymphoma 3 64 F 2 Inconclusive No evidence of a Classical Hodgkin Normocellular No follow-up available monoclonal B-cell lymphoma marrow negative population for lymphoma 2 Unremarkable 4 73 Μ Positive A small lambda-Significant involvement Acute restricted B-cell promyelocytic by leukemic cells in population is leukemia addition to identifying identified (3%). 2 small lymphoid aggregates. A subsequent bone marrow biopsy showed the same results. 5 62 F 2 No evidence of a CNS DLBCL Normocellular No follow-up evidence Negative monoclonal B-cell marrow negative of lymphoma population for lymphoma 6 39 F 2 Inconclusive No evidence of a Leukocytosis Normocellular Follow-up shows an monoclonal B-cell marrow infectious process population 7 71 Μ 2 Inconclusive No evidence of a Hyper IgE Normocellular No follow-up available monoclonal B-cell syndrome marrow with population mild eosinophilia 8 63 F 2 Negative No evidence of a Diabetes mellitus Hypocellular No follow-up evidence monoclonal B-cell marrow with of lymphoma population trilineage hematopoiesis 9 61 3 No evidence of a LPL Flow cytometry findings Μ Negative Minimal monoclonal B-cell involvement were negative but kappa or plasma cell by lymphoma and lambda immunostains population (1%)showed minimal rimming of the aggregates by lambda-restricted B cells that express PAX-5. Plasma cells were polyclonal. 10 81 Μ 3 Positive No evidence of a Multiple myeloma Plasma cell Results from cytogenetics monoclonal B-cell and hypertension dyscrasia studies were negative. or plasma cell involving 5% Reviewing the subsequent population of the marrow clinical notes (36 mo) showed persistent plasma cell dyscrasia but no evidence of lymphoma. 78 No evidence of a 11 Μ 3 Positive Sepsis and Normocellular Reviewing the patient's monoclonal B-cell clinical notes for the pneumonia marrow population subsequent 24 mo shows no evidence of malignancy. 12 85 3 Negative No evidence of a Coronary artery Hypercellular M Cytogenetics consistent monoclonal B-cell disease, diabetes, marrow with with MDS, no follow-up features of MDS evidence of lymphoma population and prolonged anemia 13 31 F 4 Negative No evidence of a Pancytopenia Normocellular No follow-up evidence monoclonal B-cell of lymphoma marrow population

 Table 3 (continued)

Jo.	Age (y)	Sex	Pattern	PCR results	Flow cytometry results	Clinical history	Diagnosis	Comments
4	87	М	4	Positive	No evidence of a monoclonal B-cell population	Acute myeloid leukemia	Acute myeloid leukemia arising from MDS	No follow-up available
15	77	F	4	Inconclusive	No evidence of a monoclonal B-cell population	ITP, hepatitis B, and diabetes	Normocellular marrow	No follow-up evidence of lymphoma
16	99	М	4	Positive	No evidence of a monoclonal B-cell population	Hypertension and anemia	Hypercellular marrow with features of MDS	No follow-up evidence of lymphoma
17	52	М	4	Negative	No evidence of a monoclonal B-cell population	Chronic myelogenous leukemia	Normocellular marrow with no evidence of active disease	No follow-up evidence of lymphoma
18	42	F	4	Negative	Flow cytometry not performed	Felty syndrome	Normocellular marrow	No follow-up available
19	57	F	5	Inconclusive	No evidence of a monoclonal B-cell population	Breast carcinoma and AML	Residual AML (10%)	No follow-up evidence of lymphoma
20	48	М	5	Inconclusive	Flow cytometry not performed	Lytic lesions on the spine rule out multiple myeloma	Normocellular marrow with no evidence of myeloma	Immunostains show no evidence of clonal plasma cells. No follow-up available

Abbreviations: M, male; F, female; IgE, immunoglobulin E; LPL, lymphoplasmacytic lymphoma; ITP, idiopathic thrombocytopenic purpura; AML, acute myeloid leukemia; MDS, myelodysplastic syndrome.

(76.7%) of which had a T-cell pattern. There were 48 malignant cases in total, of which 7 (14.6%) had a T-cell pattern. A 2-tailed *z* test comparing the reactive and malignant groups demonstrated significant difference (z = 7.504, P < .001).

Staining for PD-1 was negative in all cases on which it was performed, whereas rare positivity was noted for CD23 and bcl-6 in a minority of the cases. The occasional positive bcl-6 cells may suggest the presence of residual germinal center cells, although the corresponding hematoxylin and eosin morphology only rarely showed germinal center formation. The few cases with germinal center formation contained less than expected bcl-6–positive cells, but this may reflect the decrease in size and the disappearance of the germinal centers in deeper sections. The rare CD23-positive cells probably represent the presence of activated lymphocytes because the staining pattern did not show the characteristic dendritic processes usually seen within follicular dendritic networks.

Attempts to perform B-cell gene rearrangement studies by PCR on the clot biopsy sections of 20 cases with different lymphocytic distribution patterns (patterns 1-5) were successful in only 12 cases because of the lack of sufficient DNA in 8 cases (Table 3). Of the 12 cases, 7 cases had a T-cell–predominant pattern, whereas 5 cases had a B-cell–predominant pattern. A total of 5 cases showed positive results, 3 cases with a T-cell–predominant pattern (patterns 2 and 3) and 2 cases with a B-cell– predominant pattern (pattern 4). Of the 3 positive cases with a T-cell-predominant pattern, the first case showed significant involvement by acute promyelocytic leukemia with 2 small lymphoid aggregates and positive flow cytometry results for a small clonal B-cell population (2%) and was interpreted as suspicious of minimal involvement by a low-grade B-cell lymphoproliferative disorder in addition to the acute leukemia. The second case showed involvement by plasma cell myeloma, one small lymphoid aggregate, and negative flow cytometry results for a light chain-restricted B-cell population. The third case showed a normocellular marrow with left-shifted myeloid maturation in a patient with sepsis. Flow cytometry result was negative for a light chain-restricted B-cell population, and positive PCR results were obtained despite the patient's negative history and negative follow-up for lymphoma at approximately 24 months. Of the 2 positive cases with Bcell-predominant patterns, the first case was diagnosed as acute myeloid leukemia with flow cytometry negative for a light chain-restricted B-cell population. The second case showed a slightly hypercellular marrow with features suggestive of myelodysplastic syndrome. Results from cytogenetic studies were negative, and flow cytometry finding was negative for a light chain-restricted B-cell population. Unfortunately, no follow-up was available for these 2 cases. We were unable to perform molecular studies on additional cases with a B-cell-predominant pattern, exhibited suspicious features, and had clinical follow-up because the aggregates were limited to trephine biopsy sections, where decalcification hindered the extraction of high-quality DNA. An attempt to perform PCR on one such case was unsuccessful.

4. Discussion

The identification of lymphoid aggregates in the bone marrow is relatively uncommon (1%-2%), although it has been reported by some to be detected in up to 13% in older individuals [9,14]. Distinguishing between benign and malignant lymphoid aggregates in the bone marrow can be problematic in many cases, and a variety of criteria have been reported to aid in that distinction [2,9,11]. BLAs are typically small (<600 μ m), are relatively uniform in size, have a distinct border, and have a nonparatrabecular location [1,2,9]. Although exact measurements of lymphoid aggregates are typically not conducted, BLAs are more likely to be lost in deeper sections, as seen in 14 of our cases, or become smaller as seen in many of our cases, whereas larger lymphomatous aggregates are more likely to remain in deeper sections [15,16]. Among our 40 lymphoma cases used for comparison purposes and in cases that contained aggregates suspicious for lymphoma, the aggregates not only persisted, but in some cases, their paratrabecular location became more evident.

Few immunohistochemical markers have been reported in the study of BLAs. Bcl-2 was among the first to be evaluated, and although originally reported to be specific or indicative of lymphomatous involvement [17,18], results have been challenged [19]. In our experience, most benign aggregates, whether composed of small T cells or nongerminal center B cells, show expression of bcl-2, and the only indication of a lymphoproliferative disease occurs when an aggregate containing an apparent germinal center clearly expresses bcl-2. Another antiapoptotic protein, survivin was investigated as a potential marker to identify malignant lymphoid infiltrates, but without success [18]. Overexpression of CD23 has also been studied as a potential marker of malignant aggregates [8]. Others have noted that in normal bone marrow, immunohistochemical stains against low-affinity nerve growth factor receptor highlight a fine network of adventitial reticular cells, whereas the nodular aggregates of various lymphomas are characterized by the distortion of the adventitial reticular cell network and a change in the expression of low-affinity nerve growth factor receptor [20].

Molecular tests have also been used to define the clonal nature of lymphoid aggregates. PCR for immunoglobulin heavy-chain gene rearrangement may help distinguish benign from malignant bone marrow lymphoid aggregates by demonstrating clonality [21,22], although false-negative results have been encountered in some of these studies [22,23]. Others have advised caution in the use of PCR and DNA sequence analysis because they may have a high falsepositive rate in benign aggregates, particularly in patients with associated immune-mediated disorders [24]. In our study, we performed B-cell gene rearrangement studies on a subset of the cases, to assess the molecular clonality of the lymphoid aggregates. The results of the gene rearrangement study were concordant with the morphologic and immunohistochemical findings in some cases but showed possible false-positive and false-negative results in other cases, warranting careful correlation with defined morphologic and immunophenotypic criteria and not relying on molecular genetic results alone.

The distribution of B and T lymphocytes within aggregates has not been well described in previous studies, or only limited to descriptions of relative numbers of these 2 cell types. Generally, the predominance of small T lymphocytes within the aggregates is believed by many to be an indicator of the benign nature of the aggregate [9,25,26]. The presence of germinal centers within the aggregates usually indicates a reactive process, although it can be seen in certain lymphomas, particularly MCL and splenic MZL, where reactive germinal centers can be seen in association with the lymphomatous infiltrate [27]. In our study, distinct distribution patterns for B and T cells were observed (Table 1 and Fig.). Overall, predominance of T cells was found in most cases, and patterns 1, 2, and 3 (predominantly T cells, haphazard mixture of T and B cells, and centrally located T cells) were most common. Aggregates with these 3 patterns when correlated with the patient's clinical features, diagnosis, and follow-up specimens (when available) were predictive of a benign process. In contrast, the predominance of B cells or the presence of a central core of B cells surrounded by T cells (excluding the presence of a reactive germinal center) was worrisome for, but not indicative of, lymphomatous involvement.

Of the 137 total cases examined in our study, follow-up (either by reviewing clinical data and pathology reports or by reviewing subsequent bone marrow biopsy specimens) was available in 61 (45%) cases. Eight of these 61 cases showed malignant lymphoid aggregates and evidence of lymphoma on follow-up, and most of these cases were originally reported as atypical or suspicious with a comment recommending clinical follow-up. These cases were described as atypical in the pathology reports owing to the presence of 1 or more of the following: infiltrative edges, paratrabecular location, or the predominance of B cells. The follow-up specimens exhibited features similar to those seen in the original bone marrow specimens. All 8 cases were diagnosed as malignant within 1 year of the initial diagnosis, and subsequent follow-up of these cases ranged from nearly 2 to 4 years. Five of the 8 cases had a predominant B-cell pattern in the original specimen and were subsequently diagnosed as FL, MCL, and CLL. Two of the 3 cases with a T-cell pattern were diagnosed on follow-up bone marrow specimens as angioimmunoblastic T-cell lymphoma. Both cases contained multiple relatively small aggregates with ill-defined margins and an increased number of interstitial T cells. One of these 2 cases had a paratrabecular location on the original specimen. The third case was diagnosed as acute promyelocytic leukemia with flow cytometry positive for a small light chain-restricted B-cell population (2%). The aggregates were small and showed pattern 3 (central core of T cells), but exhibited evident infiltrative edges. Results from B-cell gene rearrangement studies by PCR performed subsequently were positive. Follow-up bone marrow biopsies showed a slightly increased number of aggregates with positive flow cytometry results and were diagnosed as minimal involvement by CLL, although the patient has not been treated and remains under close follow-up. Aside from these 8 cases, follow-up of the other cases was unremarkable, and any evidence of malignancy diagnosed subsequently was unrelated to the lymphoid aggregates identified in the original specimens. The 40 cases with known malignant aggregates that were selected as a control group exhibited a B-cell-predominant pattern in 36 (90%) of the 40 cases. Thirty-nine of these cases had a diagnosis of a B-cell lymphoma (CLL, MCL, FL, DLBCL, MZL, and LPL). The remaining case had a diagnosis of PTCL with nodular involvement and showed a T-cell-predominant pattern; however, the aggregates exhibited infiltrative margins and contained cytologically atypical T cells.

The predominance of T cells or the presence of a central core of T cells was also noted in patients after chemotherapy (including rituximab) and in patients with immune-related disorders. It has previously been recognized that rituximab-associated BLAs are composed entirely of T cells and that this is a useful feature to distinguish them from residual B-cell lymphoma [6,7]. We observed similar features in all of our rituximab-associated cases (mostly T cells or a central core of T cells). In HIV-positive patients, we noted many previously described features including increased size, poorly circumscribed margins, and a lymphohistiocytic pattern with no distinct granuloma formation [9,28-30]. Moreover, the loss of benign aggregates in deeper sections, an observation made by Salisbury et al [15,16], was also a prominent feature in our study.

In conclusion, benign aggregates often consist predominantly of normal-appearing T cells, contain a central core of T cells surrounded by B cells, or have a mixed haphazard distribution of B and T cells. The predominance of B cells within the aggregates, the presence of a core of B cells surrounded by T cells (except in germinal center formation), cytologic atypia, paratrabecular location, infiltrative edges, and large lymphoid aggregates that increase in size in deeper sections are all features that should raise suspicion of bone marrow involvement by a lymphoproliferative disease. Data analysis from our study revealed a statistically significant difference in the proportion of T-cell patterns in the reactive and malignant groups, where T-cell patterns were significantly associated with a reactive process.

References

 Thiele J, Zirbes TK, Kvasnicka HM, Fischer R. Focal lymphoid aggregates (nodules) in bone marrow biopsies: differentiation between benign hyperplasia and malignant lymphoma—a practical guideline. J Clin Pathol 1999;52:294-300.

- [2] Foucar K, Viswanatha DS, Wilson CS. Non-neoplastic lymphoid and plasma cell disorders. In: King DW, et al, editor. Non-neoplastic disorders of bone marrow. AFIP atlas of nontumor pathology, first series, fascicle 6. Washington, DC: American Registry of Pathology; 2008. p. 249-82.
- [3] Brunning RD, McKenna RW. Lesions simulating lymphoma and miscellaneous tumor-like lesions in the bone marrow. In: Brunning RD, McKenna RW, editors. Tumors of the bone marrow. AFIP atlas of tumor pathology, 3rd series, fascicle 9. Washington, DC: American Registry of Pathology; 1994. p. 409-37.
- [4] Franco V, Florena AM, Aragona F, Campesi G. Immunohistochemical evaluation of bone marrow lymphoid nodules in chronic myeloproliferative disorders. Virchows Arch A Pathol Anat Histopathol 1991;419:261-6.
- [5] Magalhaes SMM, Filho FDR, Vassallo J, Pinheiro MP, Metze K, Lorand-Metze I. Bone marrow lymphoid aggregates in myelodysplastic syndromes: incidence, immunomorphologic characteristics and correlation with clinical features and survival. Leuk Res 2002;26: 525-30.
- [6] Douglas VK, Gordon LI, Goolsby CL, White CA, Peterson LC. Lymphoid aggregates in bone marrow mimic residual lymphoma after rituximab therapy for non–Hodgkin lymphoma. Am J Clin Pathol 1999;112:844-53.
- [7] Raynaud P, Caulet-Maugendre S, Foussard C, et al. T-cell lymphoid aggregates in bone marrow after rituximab therapy for B-cell follicular lymphoma: a marker of therapeutic efficacy? HUM PATHOL 2008;39: 194-200.
- [8] West RB, Warnke RA, Natkunam Y. The usefulness of immunohistochemistry in the diagnosis of follicular lymphoma in bone marrow biopsy specimens. Am J Clin Pathol 2002;117:636-43.
- [9] Foucar K. Non-neoplastic disorders of lymphoid cells. In: Foucar K, Reichard K, Czuchlewski D, editors. Bone marrow pathology. 3rd ed. ASCP Press: Chicago; 2010. p. 449-73.
- [10] Demoor T, Bracke KR, Maes T, et al. Role of lymphotoxin-alpha in cigarette smoke–induced inflammation and lymphoid neogenesis. Eur Respir J 2009;34:405-16.
- [11] Bluth RF, Casey TT, McCurley TL. Differentiation of reactive from neoplastic small-cell lymphoid aggregates in paraffin-embedded marrow particle preparations using L-26 (CD20) and UCHL-1 (CD45RO) monoclonal antibodies. Am J Clin Pathol 1993;99:150-6.
- [12] Chetty R, Echezarreta G, Comley M, Gatter K. Immunohistochemistry in apparently normal bone marrow trephine specimens from patients with nodal follicular lymphoma. J Clin Pathol 1995;48:1035-8.
- [13] Torlakovic E, Torlakovic G, Brunning RD. Follicular pattern of bone marrow involvement by follicular lymphoma. Am J Clin Pathol 2002; 118:780-6.
- [14] Girodon F, Favre B, Carli PM, et al. Minor dysplastic changes are frequently observed in the bone marrow aspirate in elderly patients without haematological disease. Clin Lab Haematol 2001;23:297-300.
- [15] Salisbury JR, Deverell MH, Seaton JM, Cookson MJ. Threedimensional reconstruction of non–Hodgkin's lymphoma in bone marrow trephines. J Pathol 1997;181:451-4.
- [16] Salisbury JR, Deverell MH, Cookson MJ. Three-dimensional reconstruction of benign lymphoid aggregates in bone marrow trephines. J Pathol 1996;178:447-50.
- [17] Ben-Ezra JM, King BE, Harris AC, Todd WM, Kornstein MJ. Staining for Bcl-2 protein helps to distinguish benign from malignant lymphoid aggregates in bone marrow biopsies. Mod Pathol 1994;7:560-4.
- [18] Gandhi AM, Ben-Ezra JM. Do Bcl-2 and survivin help distinguish benign from malignant B-cell lymphoid aggregates in bone marrow biopsies? J Clin Lab Anal 2004;18:285-8.
- [19] Skálová A, Fakan F. Bcl-2 protein does not help to distinguish benign from malignant lymphoid nodules in bone marrow biopsy specimens. J Clin Pathol 1997;50:87-8.
- [20] Vega F, Medeiros LJ, Lang WH, Mansoor A, Bueso-Ramos C, Jones D. The stromal composition of malignant lymphoid aggregates in bone marrow: variations in architecture and phenotype in different B-cell tumours. Br J Haematol 2002;117:569-76.

- [21] Kremer M, Cabras AD, Fend F, et al. PCR analysis of IgH-gene rearrangements in small lymphoid infiltrates microdissected from sections of paraffin-embedded bone marrow biopsy specimens. HUM PATHOL 2000;31:847-53.
- [22] Ben-Ezra J, Hazelgrove K, Ferreira-Gonzalez A, Garrett CT. Can polymerase chain reaction help distinguish benign from malignant lymphoid aggregates in bone marrow aspirates? Arch Pathol Lab Med 2000;124:511-5.
- [23] Coad JE, Olson DJ, Christensen DR, et al. Correlation of PCRdetected clonal gene rearrangements with bone marrow morphology in patients with B-lineage lymphomas. Am J Surg Pathol 1997;21: 1047-56.
- [24] Engels K, Oeschger S, Hansmann ML, Hillebrand M, Kriener S. Bone marrow trephines containing lymphoid aggregates from patients with rheumatoid and other autoimmune disorders frequently show clonal Bcell infiltrates. HUM PATHOL 2007;38:1402-11.

- [25] Clark P, Normansell DE, Innes DJ, Hess CE. Lymphocyte subsets in normal bone marrow. Blood 1986;67:1600-6.
- [26] Horny HP, Engst U, Walz RS, Kaiserling E. "In situ" immunophenotyping of lymphocytes in human bone marrow: an immunohistochemical study. Br J Haematol 1989;71:313-21.
- [27] Nelson B, Peterson L. Bone marrow evaluation for lymphoma. In: Jaffe ES, Harris NL, Vardiman J, Campo E, Arber D, editors. Hematopathology. Philadelphia (PA): Elsevier Press; 2010. p. 887-917.
- [28] Ricci D, Ponzoni M, Zoldan MC, Germagnoli L, Faravarelli A. Bone marrow biopsy in 50 AIDS patients: a diagnostic approach. Pathologica 1995;87:640-5.
- [29] Delacrétaz F, Perey L, Schmidt PM, Chave JP, Costa J. Histopathology of bone marrow in human immunodeficiency virus infection. Virchows Arch A Pathol Anat Histopathol 1987;411:543-51.
- [30] Karcher DS, Frost AR. The bone marrow in human immunodeficiency virus (HIV)–related disease. Am J Clin Pathol 1991;95:63-71.