UCSF UC San Francisco Previously Published Works

Title

Neuroradiological Features of Mild and Severe SARS-CoV-2 Infection

Permalink

https://escholarship.org/uc/item/545022qq

Journal

Academic Radiology, 27(11)

ISSN

1076-6332

Authors

Pan, Simon Chen, Willam C Baal, Joe D <u>et al.</u>

Publication Date

2020-11-01

DOI

10.1016/j.acra.2020.08.026

Peer reviewed



Since January 2020 Elsevier has created a COVID-19 resource centre with free information in English and Mandarin on the novel coronavirus COVID-19. The COVID-19 resource centre is hosted on Elsevier Connect, the company's public news and information website.

Elsevier hereby grants permission to make all its COVID-19-related research that is available on the COVID-19 resource centre - including this research content - immediately available in PubMed Central and other publicly funded repositories, such as the WHO COVID database with rights for unrestricted research re-use and analyses in any form or by any means with acknowledgement of the original source. These permissions are granted for free by Elsevier for as long as the COVID-19 resource centre remains active.



Neuroradiological Features of Mild and Severe SARS-CoV-2 Infection

Simon Pan, PhD, Willam C. Chen, MD, Joe D. Baal, MD, Leo P. Sugrue, MD, PhD

Rationale and Objectives: An increasing number of neurological complications and corresponding radiological findings have been reported in patients with COVID-19 infection. The purpose of this study is to systematically review the current literature on COVID-19-associated neuroradiological findings and examine the prevalence of different findings in patients with both severe and mild COVID-19 infection.

Materials and Methods: A comprehensive literature search of the PubMed and Embase databases was performed. Any studies reporting CT or MRI neuroimaging findings in patients with confirmed COVID-19 infection were included. Patient demographics, main radiological findings, neurological symptoms, and severity of COVID-19 infection were tabulated and quantified according to infection severity.

Results: Sixty-one studies published between 2019 and 2020 comprising 711 patients were analyzed according to severity of respiratory symptoms. The main neuroradiological findings for patients with mild classification were cranial nerve abnormalities, ischemic infarction, and white matter abnormalities, while the main findings in patients with severe classification were white matter abnormalities, ischemic infarction, and hemorrhagic events.

Conclusion: Neuroradiological manifestations in COVID-19 infection are highly heterogeneous and differ based on the severity of COVID-19 infection. Cranial nerve abnormalities appear exclusive to mild infection, with a high degree of olfactory tract involvement, while hemorrhagic events are more common in severe infection. Notably, ischemic infarction was equally prevalent in both mild and severe COVID-19 infection. Healthcare providers treating COVID-19 patients should be aware of these potential complications and consider neurological assessment and neuroimaging studies when indicated.

Keywords: COVID-19; SARS-CoV-2; Neuroradiology; Neuroimaging; MRI.

© 2020 The Association of University Radiologists. Published by Elsevier Inc. All rights reserved.

INTRODUCTION

n 2019, the novel SARS-CoV-2 coronavirus was first reported in Wuhan, China and commenced a global pandemic that has resulted in over 21 million confirmed cases and 762,997 deaths as of August 2020 (1). Although the major cause of morbidity and mortality in COVID-19 infection is acute respiratory distress syndrome (ARDS) and subsequent respiratory failure, a surprising number of patients have been reported to exhibit neurological symptoms, ranging from acute cerebrovascular insults, encephalitis, inflammatory demyelination, to isolated sensorineural deficits—in particular, anosmia and dysgeusia (2). Therefore, it is of critical importance for healthcare providers to be aware of the

https://doi.org/10.1016/j.acra.2020.08.026

spectrum of neurological and neuroradiological manifestations that can either present as an incidental finding or initial symptom of COVID-19 infection, or as potential sequelae to a primary COVID-19 pneumonia. In particular, it is poorly understood how presentation of neurological symptoms can vary in patients with different severities of COVID-19 infection. Towards this end, a systematic review was conducted on the current literature thus far on neuroradiological findings in the setting of mild and severe SARS-CoV-2 infection.

METHODS

Literature Search

A systematic search was conducted via query of the Pubmed and Embase electronic databases with the following search terms: "((brain or neurological or neurology or neuropsychiatric or neuroimaging or anosmia or neuroradiological or neuroradiology) AND (MRI or magnetic resonance imaging or CT or computerized tomography or radiology or radiological or imaging) AND (COVID-19 or novel coronavirus or SARS-COV-2 or 2019-nCoV))." Duplicate records between the two databases and studies without sufficient abstract and title relevance were excluded in an initial screen. Screening based on the full-text of the article was then performed on the remaining studies,

Acad Radiol 2020; 27:1507-1514

From the Department of Radiology and Biomedical Imaging, Neuroradiology Section, University of California, San Francisco, California, USA (S.P., J.D.B., L.P.S.); Department of Radiation Oncology, University of California, San Francisco, 505 Parnassus Ave, San Francisco, California, 94143, USA (W.C.C.). Received August 5, 2020; revised August 19, 2020; accepted August 21, 2020. Conflicts of Interest: Authors declare that they have no conflicts of interest. This research did not receive any specific grant from funding agencies in the public, commercial, or not-for-profit sectors. Address correspondence to: L.P.S. e-mail: leo.sugrue@ucsf.edu

 $[\]ensuremath{\textcircled{\sc 0}}$ 2020 The Association of University Radiologists. Published by Elsevier Inc. All rights reserved.

excluding any that met the following predetermined criteria: (1) the study did not contain CT or MRI findings of the brain, (2) the study did not involve patients with confirmed COVID-19 infection, (3) the study was a review, editorial, or commentary (Fig 1). Literature search and study screening were performed by a single investigator and was completed by July 17, 2020. The quality of included studies was examined based on the nine item National Institutes of Health (NIH) Quality Assessment Tool for Case Series, which assesses the quality of data in a study based on the following nine questions: (1) Was the study question or objective clearly stated? (2) Was the study population clearly and fully described, including a case definition? (3) Were the cases consecutive? (4) Were the subjects comparable? (5) Was the intervention clearly described? (6) Were the outcome measures clearly defined, valid, reliable, and implemented consistently across all study participants? (7) Was the length of follow-up adequate? (8) Were the statistical methods well-described? and (9) Were the results well-described?; an overall rating of "good," "fair," or "poor" was then assigned (3). Studies Preferred Reporting Items for Systematic Reviews and Meta-Analyses (PRISMA) checklists were utilized for the study selection process (4). No institutional review board approval was required for this study.

Data extraction

Patient demographics (age, sex, and number), main radiological findings (imaging modality, anatomical localization of findings, textual descriptions, and interpretation), neurological symptoms, and severity of COVID-19 infection (out-patient, in-patient, admission to the intensive care unit (ICU),

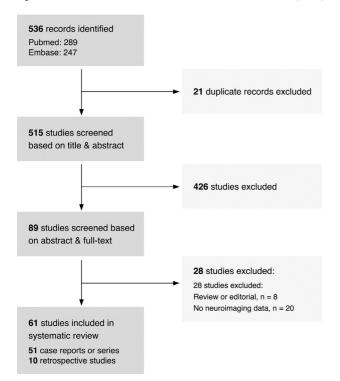

Fig. 1. PRISMA schematic of literature search and screening.

intubation, and mechanical ventilation status) were systematically extracted from primary literature by two investigators. Severity of COVID-19 infection was then binarized into mild or severe infections, in which any mention of admission to the ICU for respiratory illness, ARDS, or invasive respiratory support was classified as severe. General categories of textual descriptions of imaging findings were then quantified and tabulated by two investigators, with disputes mediated by consensual discussions and/or arbitration by the main investigator.

RESULTS

Overview of included studies

In total, 536 records were identified from Pubmed and Embase and 89 nonduplicate studies were screened based on title and abstract relevance. Twenty-eight studies were then excluded from this pool, primarily those that reported neurological symptoms in patients but did not include radiological findings. Because the SARS-COV-2 pandemic has been a rapidly emergent phenomenon, there is a relatively low number of largescale retrospective and observational studies reporting neuroradiological findings currently represented in the literature. Consequently, we decided to include 51 case reports and case series in this review for a total of 61 studies (5-65) comprising 711 patients. All of these studies used a combination of CT and MRI, with the exception of a singular instance of PET-CT to evaluate orbitofrontal function in a patient with anosmia (41). The methodological quality of the included studies as determined by the NIH quality assessment tool are detailed in Table 1 and were generally rated as "fair" and "good."

Synopsis of retrospective studies

Ten observational or retrospective studies with study cohort >10 patients describing 628 patients of median age 66 were identified and screened for inclusion in the current study (Table 2, Fig 2) (5-14). The vast majority of these patients (579, 92.2%) were admitted to the ICU, intubated and placed on mechanical ventilation, or were reported to have ARDS, and thus were classified as having severe COVID-19 infection. The predominant neuroradiological findings in this population of 628 patients were nonspecific white matter abnormalities (162, 25.8%), ischemic infarct (141, 22.5%), and cerebral hemorrhage (78, 12.4%). Less commonly reported findings included leptomeningeal enhancement (13, 2.1%), venous thrombosis (3, 0.48%), posterior reversible encephalopathy syndrome (3, 0.48%), olfactory bulb abnormalities (3, 0.48%), encephalitis (1, 0.16%). Study-specific neuroradiological findings for each of the 10 retrospective studies are detailed in Supplementary Table 1.

Synopsis of case reports and series

Fifty-one case reports and case series describing 83 patients of median age 54 years were included in the current study,

Citation	NIH Quality Assessment Tool for Case Series NIH Quality Assessment Tool Criteria					Overall Rating				
	1	2	3	4	5	6	7	8	9	
Radmanesh, 2020 (5)	Yes	Yes	NR	Yes	NA	Yes	NA	Yes	Yes	Fair
Helms, 2020 (6)	Yes	Yes	CD	Yes	NA	Yes	NA	Yes	Yes	Good
Giorgianni, 2020 (7)	Yes	Yes	Yes	Yes	NA	Yes	NA	Yes	Yes	Fair
Jain, 2020 (8)	Yes	Yes	CD	Yes	NA	Yes	NA	Yes	Yes	Good
Kandemirli, 2020 (9)	Yes	Yes	CD	Yes	NA	Yes	NA	Yes	Yes	Fair
Kremer, 2020 (10)	Yes	Yes	CD	Yes	NA	Yes	NA	Yes	Yes	Fair
Coolen, 2020 (11)	Yes	Yes	Yes	Yes	NA	Yes	NA	Yes	Yes	Good
Mahammedi, 2020 (11)	Yes	Yes	CD	Yes	NA	Yes	NA	Yes	Yes	Good
Radmanesh, 2020 (12)	Yes	Yes	Yes	Yes	NA	Yes	NA	Yes	Yes	Good
Chougar, 2020 (14)	Yes	Yes	Yes	Yes	NA	Yes	NA	Yes	Yes	Good
Falcone, 2020 (15)	Yes	Yes	NA	NA	NA	NA	NA	NA	Yes	Fair
Abdi, 2020 (16)	Yes	Yes	NA	NA	NA	NA	NA	NA	Yes	Fair
Hutchins, 2020 (17)	Yes	Yes	NA	NA	NA	NA	NA	NA	Yes	Fair
Virhammar, 2020 (18)	Yes	Yes	NA	NA	NA	NA	NA	NA	Yes	Fair
Li, 2020 (19)	Yes	Yes	NA	NA	NA	NA	NA	NA	Yes	Fair
Pinto, 2020 (20)	Yes	Yes	NA	NA	NA	NA	NA	NA	Yes	Fair
Sancho-Saldaña, 2020 (21)	Yes	Yes	NA	NA	NA	NA	NA	NA	Yes	Fair
Oguz-Akarsu, 2020 (22)	Yes	Yes	NA	NA	NA	NA	NA	NA	Yes	Fair
Zhang, 2020 (23)	Yes	Yes	NA	NA	NA	NA	NA	NA	Yes	Fair
	Yes	Yes	NA	NA	NA	NA	NA	NA	Yes	Fair
Mirzaee,2020 (24)		Yes	NA	NA	NA	NA	NA	NA	Yes	Fair
Novi, 2020 (25)	Yes									
Efe, 2020 (26)	Yes	Yes Yes	NA NA	NA NA	NA NA	NA NA	NA NA	NA NA	Yes	Fair Fair
Hayashi, 2020 (27)	Yes		NA	NA	NA	NA	NA	NA	Yes Yes	Fair
Politi, 2020 (28)	Yes	Yes								
Laurendon, 2020 (29)	Yes	Yes	NA	NA	NA	NA	NA	NA	Yes	Fair
Garaci, 2020 (30)	Yes	Yes	NA	NA	NA	NA	NA	NA	Yes	Fair
Hemasian, 2020 (31)	Yes	Yes Yes	NA NA	NA NA	NA NA	NA NA	NA NA	NA NA	Yes	Fair Fair
Wong, 2020 (32)	Yes								Yes	
Vollono, 2020 (33)	Yes	Yes	NA NA	NA NA	NA NA	NA NA	NA NA	NA NA	Yes Yes	Fair Fair
Galougahi, 2020 (34) Mariguahi, 2020 (35)	Yes Yes	Yes	NA	NA	NA	NA	NA	NA		
Moriguchi, 2020 (35)		Yes	NA				NA	NA	Yes Yes	Fair
Alberti, 2020 (36)	Yes	Yes		NA	NA	NA				Fair
Lantos, 2020 (37)	Yes	Yes	NA	NA	NA	NA	NA	NA	Yes	Fair
Yin, 2020 (38) Al-olama, 2020 (39)	Yes	Yes	NA	NA	NA	NA	NA	NA	Yes	Fair
	Yes	Yes	NA	NA	NA	NA	NA	NA	Yes	Fair
Farhadian, 2020 (40)	Yes	Yes	NA	NA	NA NA	NA	NA	NA	Yes	Fair
Karimi-Galougahi, 2020 (41)	Yes	Yes	NA	NA		NA	NA	NA	Yes	Good
Dinkin, 2020 (42)	Yes	Yes	NA	NA	NA	NA	NA	NA	Yes	Fair
Franceschi, 2020 (43)	Yes	Yes	NA	NA	NA	NA	NA	NA	Yes	Fair
Aragão, 2020 (44)	Yes Yes	Yes		Yes NA	NA	Yes	NA NA	Yes	Yes Yes	Good
Kulick-Soper, 2020 (45)		Yes	NA		NA	NA		NA		Fair
Cariddi, 2020 (46)	Yes	Yes	NA	NA	NA	NA	NA	NA	Yes	Fair
Hanafi, 2020 (47)	Yes	Yes	NA	NA	NA	NA	NA	NA	Yes	Fair
Li, 2020 (48)	Yes	Yes	NA	NA	NA	NA	NA	NA	Yes	Fair
Espinosa, 2020 (49)	Yes	Yes	NA	NA	NA	NA	NA	NA	Yes	Fair
Haddadi, 2020 (50)	Yes	Yes	NA	NA	NA	NA	NA	NA	Yes	Fair
Radmanesh, 2020 (51)	Yes	Yes	NA	NA	NA	NA	NA	NA	Yes	Fair
Parsons, 2020 (52)	Yes	Yes	NA	NA	NA	NA	NA	NA	Yes	Fair
Afshar, 2020 (53)	Yes	Yes	NA	NA	NA	NA	NA	NA	Yes	Fair
Dixon, 2020 (54)	Yes	Yes	NA	NA	NA	NA	NA	NA	Yes	Fair
Sachs, 2020 (55)	Yes	Yes	NA	NA	NA	NA	NA	NA	Yes	Fair
Zanin, 2020 (56)	Yes	Yes	NA	NA	NA	NA	NA	NA	Yes	Fair
Kaya, 2020 (57)	Yes	Yes	NA	NA	NA	NA	NA	NA	Yes	Fair
Poyiadji, 2020 (58)	Yes	Yes	NA	NA	NA	NA	NA	NA	Yes	Fair

TABLE 1. NIH Quality Assessment Tool for Case Series

(continued)

Citation	NIH Quality Assessment Tool Criteria								Overall Rating	
	1	2	3	4	5	6	7	8	9	
Nicholson, 2020 (59)	Yes	Yes	CD	Yes	NA	Yes	NA	Yes	Yes	Good
Avula, 2020 (60)	Yes	Yes	Yes	Yes	NA	Yes	NA	Yes	Yes	Good
Malentacchi, 2020 (61)	Yes	Yes	NA	NA	NA	NA	NA	NA	Yes	Fair
Kishfy, 2020 (62)	Yes	Yes	CD	Yes	NA	Yes	NA	Yes	Yes	Fair
Lang, 2020 (63)	Yes	Yes	Yes	Yes	NA	Yes	NA	Yes	Yes	Fair
Ashrafi, 2020 (64)	Yes	Yes	NR	Yes	NA	Yes	NA	Yes	Yes	Good
Morassi, 2020 (65)	Yes	Yes	NR	Yes	NA	Yes	NA	Yes	Yes	Fair

TABLE 1. (Continued)

CD, cannot determine; NA, not applicable; NIH, National Institutes of Health; NR, not reported. The NIH Quality Assessment Tool for Case Series (3) is based on nine questions: (1) Was the study question or objective clearly stated? (2) Was the study population clearly and fully described, including a case definition? (3) Were the cases consecutive? (4) Were the subjects comparable? (5) Was the intervention clearly described? (6) Were the outcome measures clearly defined, valid, reliable, and implemented consistently across all study participants? (7) Was the length of follow-up adequate? (8) Were the statistical methods well-described? (9) Were the results well-described?

summarized in (Table 3, Fig 3) (15-65). The severity of COVID-19 patients in this pool was more diverse, with 41 patients (49.4%) classified as mild and 42 patients (50.6%) classified as severe. As there is a large variation in both the neurological presentation and severity of respiratory symptoms in COVID-19 patients, we listed the prevalence of major neuroradiological findings in mild and severe COVID-19 patients separately. Amongst the 41 mild patients, the most prevalent radiological findings were cranial nerve abnormalities (13, 31.7%), many of which were abnormalities in the olfactory tract (9, 30.0%), followed closely by cerebral infarction (12, 29.3%) and white matter abnormalities (8, 19.5%). Leptomeningeal enhancement (3, 7.3%), myelopathy (2, 4.9%), cerebral hemorrhage (1, 2.4%), venous thrombosis (1, 2.4%), peripheral nerve abnormalities (1, 2.4%), and normal imaging (3, 7.3%) were less commonly reported findings. Amongst the 42 severe patients, the most prevalent radiological findings were white matter abnormalities (21, 50%), followed by cerebral infarct (13, 33.3%) and cerebral

TABLE 2.	Summar	of Retrospect	ive Studies
----------	--------	---------------	-------------

· ·	
Total number of retrospective studies	10 studies
Total number of patients	628 patients
Median age	66 years
Severity of respiratory symptoms	49 mild patients (7.8%) in 2 studies
	579 severe patients (92.2%)
	in 9 studies
Neuroradiological findings (628 pat	tients)
White matter abnormalities	162 (25.8%)
Ischemic infarct	141 (22.5%)
Cerebral hemorrhage	78 (12.4%)
Leptomeningeal enhancement	13 (0.54%)
Venous thrombosis	3 (0.48%)
Posterior reversible encephalopathy syndrome	3 (0.48%)
Olfactory bulb abnormalities	3 (0.48%)
Encephalitis	1 (0.16%)

hemorrhage (13, 33.3%). Posterior reversible encephalopathy syndrome (4, 9.5%) and venous thrombosis (1, 2.4%) were less commonly reported findings. Study-specific radiological findings and neurological symptoms are detailed for mild patients in Supplementary Table 2 and severe patients in Supplementary Table 3.

DISCUSSION

In this study, the range of potential neuroradiological findings that have been reported in patients with SARS-CoV-2 infection were systematically tabulated according to severity of the primary respiratory infection. To the best of our knowledge, this is the first systematic review on neuroradiological findings in COVID-19 performed in this manner. Surprisingly, cerebral infarction was commonly reported in cases of both mild and severe COVID-19 infection, suggesting that ischemic stroke may be a result of a virally-induced hypercoagulable state and not merely a consequence of severe systemic disease. Hemorrhagic events are also a commonly reported finding, but in contrast to ischemic infarction, the prevalence of hemorrhage appears to be more specific for severe COVID-19 patients. Although the majority of retrospective cohorts analyzed consisted solely of severe patients, one recently published study examined a comparable amount of ICU and non-ICU patients and similarly concluded that ischemic lesions were equally present across both populations while hemorrhages were limited to those with severe disease (14). In contrast, isolated cranial nerve abnormalities were exclusively reported in patients with mild infection, with a high degree of olfactory tract involvement. These structural findings are corroborated by ¹⁸FDG PET/CT imaging of an otherwise asymptomatic COVID-19 patient with anosmia demonstrating hypometabolism in the orbitofrontal cortex (41). These data suggests that cranial nerve abnormalities and anosmia could present as the initial or sole indicator of COVID-19 infection.

Many pathophysiological mechanisms of nervous system involvement in COVID-19 infection have been proposed.

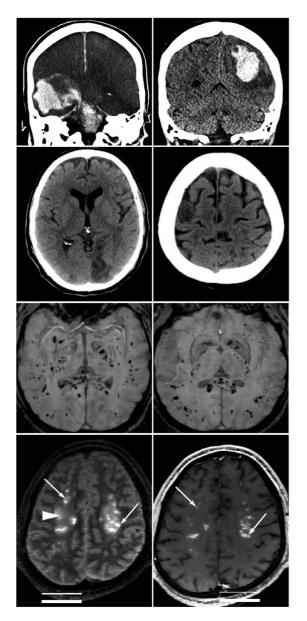

Fig. 2. Neuroimaging findings in patients with severe COVID-19 infection Head CT depicting (a) extensive acute intracranial hemorrhage in a 74-year-old man with absent brainstem reflexes following uncal, subfalcine, and transtentorial herniation and (b) left parietal intraparenchymal hemorrhage with surrounding vasogenic edema in a 61-year-old woman with right-sided weakness and numbness (13). (c,d) Noncontrast head CT showing two different ischemic lesions in the left occipital and right frontal lobes of a 64-year-old man with elevated coagulation tests (65). (e,f) Axial susceptibility weighted imaging of extensive microhemorrhages in a 57-year-old man, primarily in the subcortical white matter, corpus callosum, internal capsule and cerebellar peduncles (10). (g,h) White matter abnormalities that are hyperintense on axial T2 FLAIR imaging (g) and show perivascular enhancement on postcontrast T1-weighted images (h) in a 37-year-old male who developed ARDS and multiple organ failure (14). Panels a and b reproduced from Radmanesh et al. (13) with permission from the American Society of Neuroradiology, panels c and d reproduced from Morassi et al. (65) with permission from Springer Nature (COVID-19 PMC Open Access Subset). Panels e and f reproduced from Kremer et al. (10) and panels g and h reproduced from Chougar et al. (14) with permission from the Radiological Society of North America (COVID-19 PMC Open Access Subset).

Total number of case reports and series	42 case reports, 9 case series
Total number of patients	83 patients
Median age	54 years
Severity of respiratory symptoms	41 mild patients (49.4%) in 30 (57.7%) studies
	42 severe patients (50.6%) in 21 (42.3%) studies
Neuroradiological findings in mil patients)	d COVID-19 infection (41
Cranial nerve abnormalities	13 (31.7%)
	9 (30.0%) associated with the olfactory tract
Ischemic infarct	12 (29.3%)
White matter abnormalities	8 (19.5%)
Normal imaging	3 (7.3%)
Leptomeningeal	2 (4.9%)
enhancement	. ,
Myelopathy	2 (4.9%)
Cerebral hemorrhage	1 (2.4%)
Venous thrombosis	1 (2.4%)
Peripheral nerve	1 (2.4%)
abnormality	
Neuroradiological findings in sev	vere COVID-19 infection (42
patients)	
White matter abnormalities	21 (50%)
Ischemic infarct	13 (33.3%)
Cerebral hemorrhage	13 (31.0%)
Posterior reversible	4 (9.5%)
encephalopathy	
syndrome	
Venous thrombosis	1 (2.4%)

TABLE 3. Summary of Case Reports and Series

These include a hypercoagulable state leading to thromboembolic events, endothelial cell and neurovascular injury via ACE2-mediated tropism and subsequent hemorrhage, hypoxic ischemia secondary to acute respiratory failure, direct neurotropism and access to the brain via hematogenous spread or retrograde migration along the olfactory nerve, and inflammatory injury secondary to cytokine storms (2,66). Although anosmia can conceivably be caused by rhinitis or mucus plugging as in influenza and other viral infections, these are not typical symptoms of COVID-19 infection nor would this explanation be consistent with the length of anosmia and central localization of reported structural and functional brain abnormalities (2,8,41). The prevalence of these findings in patients with mild or asymptomatic infection further argue against a conductive anosmia and more supports a sensorineural etiology. Although some coronaviruses can invade the olfactory bulb via the cribriform plate (67), a lack of evidence for Ace2 expression in murine neurons (68) argues against direct neurotropism of SARS-CoV-2, although a recent study reported Ace2 expression in mitral cells of the olfactory bulb (69). Rather, SARS-CoV-2 may indirectly influence olfactory neural circuits via infection of non-neuronal Ace2-positive cells such as oligodendrocytes,

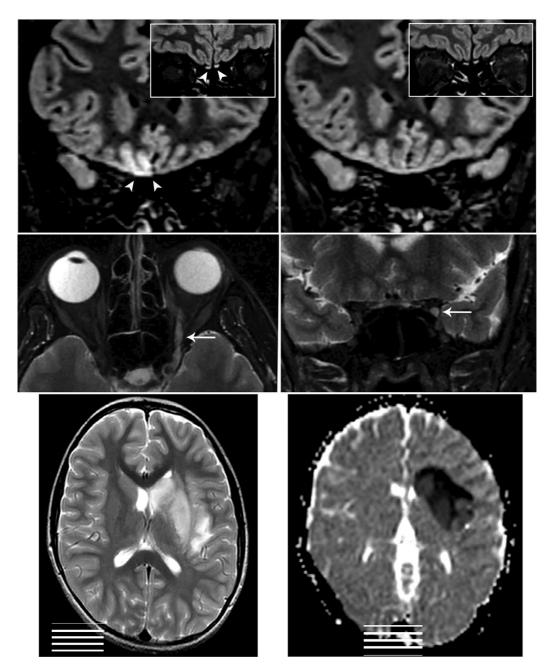

Fig. 3. Neuroimaging findings in patients with mild COVID-19 infection. (a) Coronal T2 FLAIR view of a cortical hyperintensity in the right gyrus rectus (yellow arrowheads) and subtle hyperintensities in the bilateral olfactory bulbs (inset, white arrowheads) of a 25-year-old woman with anosmia and PCR-confirmed SARS-CoV-2 infection; (b) 28 days later, the cortical hyperintensity is completely resolved with slight reductions in the intensity and thickness of the olfactory bulbs (28). Axial (c) and coronal (d) T2-weighted fat-suppressed images depicting an enlarged CN III and increased signal of the cavernous sinus-exiting nerve in a 36-year-old man (37). Axial T2-weighted MRI (e) and apparent diffusion coefficient (ADC) map (f) depicting an acute ischemic stroke in the left basal ganglia and insula, likely from focal arterial vasculopathy, in a previously healthy SARS-CoV-2-positive 12-year-old boy with seizures, right hemiparesis, and dysarthria but no respiratory symptoms or chest CT findings (24). Panels a and b reproduced from Politi et al. (28) with permission from American Medical Association, panels c and d reproduced from Lantos et al. (37) with permission from the American Society of Neuroradiology. Panels e and f reproduced from Mirzaee et al. (24) with permission from the Radiological Society of North America (COVID-19 PMC Open Access Subset).

astrocytes, and endothelial cells by pathologically altering axonal conduction velocity, metabolic and neurotransmitter homeostasis, and/or cerebral perfusion (68,70,71). The high prevalence of white matter abnormalities, ischemic infarction, and hemorrhage found on neuroimaging of COVID-19 patients support these disease mechanisms. Given the wide range of potential neurological symptoms reported in COVID-19 patients, it is likely that many or all of these mechanisms are involved to some degree across the patient population.

There are several limitations to this study. It is difficult to standardize reporting of radiological data, which can be in the form of objective observations or presumptive diagnoses that may be subject to clinical bias. Reporting standards also varied for MRI sequence details, clinical neurological symptoms, and descriptions of findings. A subset of neuroimaging abnormalities, particularly in the population of elderly, ill patients with severe infection, may be incidental findings unrelated to acute COVID-19 infection. Routine neuroimaging represents an unnecessary viral exposure risk and is not indicated in most COVID-19 patients, and so brain imaging studies are likely to be selectively done in patients with significant neurological symptoms, underreporting potential findings in patients with mild disease. Conversely, there is a high probability of publication bias in the reviewed case reports as COVID-19 patients with unremarkable neuroimaging findings are unlikely to be published.

Concluding remarks

We suggest that the findings of this systematic review provides public health utility in that incidental neuroimaging findings or unexplained neurological symptoms can prompt evaluation for mild COVID-19 infection and prevention of asymptomatic spread, as well as clinical utility in aiding surveillance and management of potential life-threatening neurological sequalae in the setting of severe COVID-19 infection such as cerebral infarction and hemorrhage. Amidst a global pandemic, dissemination of information to the medical community at all levels-from case reports to retrospective studies to meta-analyses-will be required for clinicians to make informed decisions when caring for patients with SARS-CoV-2. From a pathophysiological perspective, lateral integration of clinical data, neuroimaging findings, pathology reports, animal models, and molecular studies will be necessary to fully understand the effects of COVID-19 infection on the nervous system.

REFERENCES

- COVID-19 Map. Center for Systems Science and Engineering at Johns Hopkins University, https://coronavirus.jhu.edu/map.html. Accessed 14 August 2020.
- Ellul MA, Benjamin L, Singh B, et al. Neurological associations of COVID-19. Lancet Neurol 2020 https://doi.org/10.1016/S1474-4422(20)30221-0.
- National Heart Lung, and Blood Institute website. Study quality assessment tools. www.nhlbi.nih.gov/health-topics/study-quality-assessment-tools. Accessed 17 July 2020.
- Liberati A, Altman DG, Tetzlaff J, et al. The PRISMA statement for reporting systematic reviews and meta-analyses of studies that evaluate health care interventions: explanation and elaboration. Plos Med 2009; 6(7): e1000100.
- Radmanesh A, Derman A, Lui YW, et al. COVID-19 -associated diffuse leukoencephalopathy and microhemorrhages. Radiology 2020:202040.
- Helms J, Kremer S, Merdji H, et al. Neurologic features in severe SARS-CoV-2 infection. N Engl J Med 2020; 382(23):2268–2270.
- Giorgianni A, Vinacci G, Agosti E, et al. Neuroradiological features in COVID-19 patients: First evidence in a complex scenario. J Neuroradiology 2020.
- Jain R, Young M, Dogra S, et al. COVID-19 related neuroimaging findings: a signal of thromboembolic complications and a strong prognostic marker of poor patient outcome. J Neurol Sci 2020; 414:116923.
- 9. Kandemirli SG, Dogan L, Sarikaya ZT, et al. Brain MRI findings in patients in the intensive care unit with COVID-19 infection. Radiology 2020:201697.

- Kremer S, Lersy F, Sèze J de, et al. Brain MRI findings in severe COVID-19: a retrospective observational study. Radiology 2020:202222.
- Coolen T, Lolli V, Sadeghi N, et al. Early postmortem brain MRI findings in COVID-19 non-survivors. Neurology 2020. 10.1212/ WNL.000000000010116.
- Mahammedi A, Saba L, Vagal A, et al. Imaging in neurological disease of hospitalized COVID-19 patients: an italian multicenter retrospective observational study. Radiology 2020:201933.
- Radmanesh A, Raz E, Zan E, et al. Brain imaging use and findings in COVID-19: a single academic center experience in the epicenter of disease in the United States. Am J Neuroradiol 2020; 41(7):1179–1183.
- Chougar L, Shor N, Weiss N, et al. Retrospective observational study of brain magnetic resonance imaging findings in patients with acute SARS-CoV-2 infection and neurological manifestations. Radiology 2020:202422.
- Falcone MM, Rong AJ, Salazar H, et al. Acute abducens nerve palsy in a patient with the novel coronavirus disease (COVID-19). J Aapos Official Publ Am Assoc Pediatric Ophthalmol Strabismus 2020. S1091-8531(20) 30116-6.
- Abdi S, Ghorbani A, Fatehi F. The association of SARS-CoV-2 infection and acute disseminated encephalomyelitis without prominent clinical pulmonary symptoms. J Neurol Sci 2020; 416:117001.
- Hutchins KL, Jansen JH, Comer AD, et al. COVID-19-associated bifacial weakness with paresthesia subtype of Guillain-Barré syndrome. Ajnr Am J Neuroradiol 2020. doi:10.3174/ajnr.A6654.
- Virhammar J, Kumlien E, Fällmar D, et al. Acute necrotizing encephalopathy with SARS-CoV-2 RNA confirmed in cerebrospinal fluid. Neurology 2020. 10.1212/WNL.00000000010250.
- Li C-W, Syue L-S, Tsai Y-S, et al. Anosmia and olfactory tract neuropathy in a case of COVID-19. J Microbiol Immunol Infect Wei Mian Yu Gan Ran Za Zhi 2020. S1684-1182(20)30144-4.
- Pinto AA, Carroll LS, Nar V, et al. CNS inflammatory vasculopathy with antimyelin oligodendrocyte glycoprotein antibodies in COVID-19. Neurology R Neuroimmunol Neuroinflammation 2020; 7(5):e813.
- Sancho-Saldaña A, Á Lambea-Gil, Liesa JLC, et al. Guillain-Barré syndrome associated with leptomeningeal enhancement following SARS-CoV-2 infection. Clin Medicine Lond Engl 2020. clinmed.2020-0213.
- Oguz–Akarsu E, Ozpar R, Mirzayev H, et al. Guillain-Barré syndrome in a patient with minimal symptoms of COVID-19 infection. Muscle Nerve 2020; 62(3):E54–E57.
- Zhang Q, Shan KS, Abdollahi S, et al. Anosmia and Ageusia as the only indicators of coronavirus disease 2019 (COVID-19). Cureus 2020; 12(5): e7918.
- Mirzaee SMM, Gonçalves FG, Mohammadifard M, et al. Focal Cerebral Arteriopathy in a COVID-19 Pediatric Patient. Radiology 2020:202197.
- Novi G, Rossi T, Pedemonte E, et al. Acute disseminated encephalomyelitis after SARS-CoV-2 infection. Neurology - Neuroimmunol Neuroinflammation 2020; 7(5):e797.
- Efe IE, Aydin OU, Alabulut A, et al. COVID-19-associated encephalitis mimicking glial tumor: a case report. World Neurosurg 2020; 140:46–48.
- Hayashi M, Sahashi Y, Baba Y, et al. COVID-19-associated mild encephalitis/encephalopathy with a reversible splenial lesion. J Neurol Sci 2020; 415:116941.
- Politi LS, Salsano E, Grimaldi M. Magnetic resonance imaging alteration of the brain in a patient with coronavirus disease 2019 (COVID-19) and anosmia. Jama Neurol 2020; 77(8). doi:10.1001/jamaneurol.2020.2125.
- Laurendon T, Radulesco T, Mugnier J, et al. Bilateral transient olfactory bulbs edema during COVID-19-related anosmia. Neurology 2020. 10.1212/WNL.00000000009850.
- Garaci F, Giuliano FD, Picchi E, et al. Venous cerebral thrombosis in COVID-19 patient. J Neurol Sci 2020; 414:116871.
- Hemasian H, Ansari B. First case of Covid-19 presented with cerebral venous thrombosis: a rare and dreaded case. Rev Neurol 2020; 176 (6):521–523.
- Wong PF, Craik S, Newman P, et al. Lessons of the month 1: a case of rhombencephalitis as a rare complication of acute COVID-19 infection. Clin Medicine Lond Engl 2020; 20(3):293–294.
- **33.** Vollono C, Rollo E, Romozzi M, et al. Focal status epilepticus as unique clinical feature of COVID-19: a case report. Seizure 2020; 78:109–112.
- Galougahi MK, Ghorbani J, Bakhshayeshkaram M, et al. Olfactory bulb magnetic resonance imaging in SARS-CoV-2-Induced anosmia: the first report. Acad Radiol 2020; 27(6):892–893.

- Moriguchi T, Harii N, Goto J, et al. A first Case of Meningitis/Encephalitis associated with SARS-Coronavirus-2. Int J Infect Dis Ijid Official Publ Int Soc Infect Dis 2020; 94:55–58.
- Alberti P, Beretta S, Piatti M, et al. Guillain-Barré syndrome related to COVID-19 infection. Neurology - Neuroimmunol Neuroinflammation 2020; 7(4):e741.
- Lantos JE, Strauss SB, Lin E. COVID-19–Associated Miller Fisher syndrome: MRI findings. Am J Neuroradiol 2020; 41(7):1184–1186.
- Yin R, Feng W, Wang T, et al. Concomitant neurological symptoms observed in a patient diagnosed with coronavirus disease 2019. J Med Virol 2020. doi:10.1002/jmv.25888.
- Al-olama M, Rashid A, Garozzo D. COVID-19-associated meningoencephalitis complicated with intracranial hemorrhage: a case report. Acta Neurochir 2020; 162(7):1495–1499.
- Farhadian S, Glick LR, Vogels CBF, et al. Acute encephalopathy with elevated CSF inflammatory markers as the initial presentation of COVID-19. Bmc Neurol 2020; 20(1):248.
- Karimi-Galougahi M, Yousefi-Koma A, Bakhshayeshkaram M, et al. 18FDG PET/CT scan reveals hypoactive orbitofrontal cortex in anosmia of COVID-19. Acad Radiol 2020; 27(7):1042–1043.
- Dinkin M, Gao V, Kahan J, et al. COVID-19 presenting with ophthalmoparesis from cranial nerve palsy. Neurology 2020. 10.1212/ WNL.000000000009700.
- Franceschi AM, Ahmed O, Giliberto L, et al. Hemorrhagic posterior reversible encephalopathy syndrome as a manifestation of COVID-19 infection. Ajnr Am J Neuroradiol 2020; 41(7):1173–1176.
- Aragão MFVV, Leal MC, Filho OQC, et al. Anosmia in COVID-19 associated with injury to the olfactory bulbs evident on MRI. Ajnr Am J Neuroradiol 2020. doi:10.3174/ajnr.A6675.
- Kulick-Soper CV, McKee JL, Wolf RL, et al. Pearls & Oy-sters: Bilateral globus pallidus lesions in a patient with COVID-19. Neurology 2020. 10.1212/WNL.00000000010157.
- Cariddi LP, Damavandi PT, Carimati F, et al. Reversible encephalopathy syndrome (PRES) in a COVID-19 patient. J Neurol 2020: 1–4. doi:10.1007/s00415-020-10001-7.
- Hanafi R, Roger P-A, Perin B, et al. COVID-19 neurologic complication with CNS Vasculitis-Like pattern. Ajnr Am J Neuroradiol 2020; 41 (8):1384–1387.
- 48. Li J, Long X, Zhu C, et al. A case of COVID-19 pneumonia with cerebral hemorrhage. Thromb Res 2020; 193:22–24.
- Espinosa PS, Rizvi Z, Sharma P, et al. Neurological complications of coronavirus disease (COVID-19): encephalopathy, MRI brain and cerebrospinal fluid findings: case 2. Cureus 2020; 12(5):e7930.
- Haddadi K, Ghasemian R, Shafizad M, et al. Basal ganglia involvement and altered mental status: a unique neurological manifestation of coronavirus disease 2019. Cureus 2020; 12(4):e7869.
- Radmanesh A, Derman A, Ishida K. COVID-19-associated delayed posthypoxic necrotizing leukoencephalopathy. J Neurol Sci 2020; 415:116945.
- Parsons T, Banks S, Bae C, et al. COVID-19-associated acute disseminated encephalomyelitis (ADEM). J Neurol 2020: 1–4. doi:10.1007/ s00415-020-09951-9.
- Afshar H, Yassin Z, Kalantari S, et al. Evolution and resolution of brain involvement associated with SARS- CoV2 infection: A close Clinical – Paraclinical follow up study of a case. Mult Scler Relat Dis 2020; 43:102216.
- Dixon L, Varley J, Gontsarova A, et al. COVID-19-related acute necrotizing encephalopathy with brain stem involvement in a patient with aplastic anemia. Neurology R Neuroimmunol Neuroinflammation 2020; 7(5):e789.

- Sachs JR, Gibbs KW, Swor DE, et al. COVID-19-associated leukoencephalopathy. Radiology 2020:201753.
- Zanin L, Saraceno G, Panciani PP, et al. SARS-CoV-2 can induce brain and spine demyelinating lesions. Acta Neurochir 2020; 162(7):1491–1494.
- Kaya Y, Kara S, Akinci C, et al. Transient cortical blindness in COVID-19 pneumonia; a PRES-like syndrome: Case report. J Neurol Sci 2020; 413:116858.
- Poyiadji N, Shahin G, Noujaim D, et al. COVID-19–associated Acute Hemorrhagic Necrotizing Encephalopathy: CT and MRI Features. Radiology 2020:201187.
- Nicholson P, Alshafai L, Krings T. Neuroimaging findings in patients with COVID-19. Ajnr Am J Neuroradiol 2020; 41(8):1380–1383.
- Avula A, Nalleballe K, Narula N, et al. COVID-19 presenting as stroke. Brain Behav Immun 2020; 87:115–119.
- Malentacchi M, Gned D, Angelino V, et al. Concomitant brain arterial and venous thrombosis in a COVID-19 patient. Eur J Neurol 2020. doi:10.1111/ene.14380.
- Kishfy L, Casasola M, Banankhah P, et al. Posterior reversible encephalopathy syndrome (PRES) as a neurological association in severe Covid-19. J Neurol Sci 2020; 414:116943.
- Lang M, Buch K, Li MD, et al. Leukoencephalopathy associated with severe COVID-19 infection: sequela of hypoxemia? Ajnr Am J Neuroradiol 2020. doi:10.3174/ajnr.A6671.
- Ashrafi F, Zali A, Ommi D, et al. COVID-19-related strokes in adults below 55 years of age: a case series. Neurol Sci Offic J Italian Neurolog Soc Italian Soc Clin Neurophys 2020; 41(8):1985–1989.
- Morassi M, Bagatto D, Cobelli M, et al. Stroke in patients with SARS-CoV-2 infection: case series. J Neurol 2020; 267(8):2185–2192.
- Zubair AS, McAlpine LS, Gardin T, et al. Neuropathogenesis and neurologic manifestations of the coronaviruses in the age of coronavirus disease 2019: a review. Jama Neurol 2020; 77(8).
- Durrant DM, Ghosh S, Klein RS. The olfactory bulb: an immunosensory effector organ during neurotropic viral infections. Acs Chem Neurosci 2016; 7(4):464–469.
- Brann D, Tsukahara T, Weinreb C, et al. Nonneuronal expression of SARS-CoV-2 entry genes in the olfactory system suggests mechanisms underlying COVID-19-associated anosmia. bioRxiv 2020 https://doi.org/ 10.1101/2020.03.25.009084.
- Ueha R, Kondo K, Kagoya R, et al. Background mechanisms of olfactory dysfunction in COVID-19: expression of ACE2, TMPRSS2, and Furin in the nose and olfactory bulb in human and mice. bioRxiv 2020 https://doi. org/10.1101/2020.05.15.097352.
- Gowrisankar YV, Clark MA. Angiotensin II induces interleukin-6 expression in astrocytes: role of reactive oxygen species and NF-κB. Mol Cell Endocrinol 2016; 437:130–141.
- Muus C, Luecken MD, Eraslan G, et al. Integrated analyses of single-cell atlases reveal age, gender, and smoking status associations with cell type-specific expression of mediators of SARS-CoV-2 viral entry and highlights inflammatory programs in putative target cells. bioRxiv 2020 https://doi.org/10.1101/2020.04.19.049254.

SUPPLEMENTARY MATERIALS

Supplementary material associated with this article can be found in the online version at doi:10.1016/j.acra.2020.08.026.