

LOWER RESPIRATORY TRACT ENDOSCOPY IN THE CAT

Diagnostic approach to bronchial disease



Jonathan D Dear and Lynelle R Johnson

Why consider bronchoscopy over blind sampling?

Endoscopy of the respiratory tract is invaluable in the diagnostic work-up of animals with respiratory disease. Laryngeal examination is indicated for cats with upper airway complaints such as voice change or inspiratory difficulty and can easily be performed as a sole procedure or immediately prior to lower airway evaluation. The cat with a cough, respiratory difficulty or tachypnea is likely to have lower airway or parenchymal disease and is best examined by bronchoscopy.

Practical relevance: Respiratory endoscopy is a useful diagnostic tool to evaluate the airways for the presence of mass lesions or foreign material while allowing for sample collection for cytologic and microbiologic assessment. While bronchial disease (eosinophilic or neutrophilic) is the most common lower respiratory disease identified in cats, infectious, anomalous and neoplastic conditions can clinically mimic inflammatory bronchial disease. Diagnostic imaging is unable to define the etiology for clinical signs of cough, tachypnea or respiratory difficulty, necessitating the need for visual evaluation and collection of airway samples. Endoscopy allows intervention that can be life-saving and also confirmation of disease, which is important given that life-long medication is likely to be required for management of inflammatory airway disease.



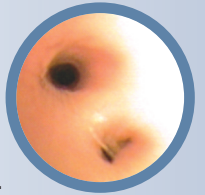

Patient group: Cats with either airway or pulmonary disease benefit from laryngoscopy, tracheoscopy and bronchoscopy to determine an etiologic diagnosis. In the best situation, animals that require these procedures present early in the course of disease before clinical decompensation precludes anesthetic intervention. However, in some instances, these tests must be performed in unstable cats, which heightens the risk of the procedure. Cats that do not respond to empiric medical therapy can also benefit from bronchoscopic evaluation.

Clinical challenges: Due to the small size of feline airways and the tendency for cats to develop laryngospasm, passage of endoscopic equipment can be difficult. Bronchoconstriction can lead to hemoglobin desaturation with oxygen and respiratory compromise.

Evidence base: This article reviews published studies and case reports pertaining to the diagnostic approach to feline respiratory disease, focusing specifically on endoscopic examination of the lower airways in cats. It also discusses appropriate case selection, equipment, endoscopic techniques and visual findings based primarily on the authors' experiences.

A thorough laryngeal examination is warranted in any cat anesthetized for a respiratory procedure because hyperemia, accumulation of secretions and edema are often found with lower airway disease.

Bronchoscopic evaluation of the respiratory tract allows visualization of airway abnormalities as well as collection of bronchoalveolar lavage (BAL) samples to investigate respiratory tract disease in cats.^{1,2} Due to the small airway diameter in cats, necessitating specialized endoscopic equipment, and the potential for life-threatening bronchoconstriction in feline patients, bronchoscopy is often reserved for severe, refractory or tertiary referral cases. Despite the potential risk associated with the procedure, bronchoscopy can be performed safely in the vast majority of cases when the

animal is examined by an experienced individual.³

Clinicians sometimes elect to perform blind endotracheal BAL due to concerns about anesthesia or the lack of appropriate equipment.⁴ While this technique might provide an appropriate cytology sample, bronchoscopy provides many advantages over blind sampling techniques through the ability to visualize the airway and to obtain samples from specific lung lobes.⁵ Airway lesions tend to be less dramatic in cats than in dogs; nonetheless, there is more to learn by performing a complete examination of the airways.

Jonathan D Dear
DVM DACVIM (SAIM)

William R Pritchard Veterinary Medical Teaching Hospital,
University of California,
One Shields Avenue,
Davis, California 95616, USA

Lynelle R Johnson
DVM MS PhD DACVIM (SAIM)

Department of Medicine and Epidemiology,
University of California,
One Shields Avenue,
Davis, California 95616, USA

Corresponding author: jddear@ucdavis.edu



Safety concerns and precautions

Proper patient selection and risk assessment is essential to optimize timing of intervention and collection of airway samples. Cats with severe respiratory distress are stabilized in oxygen and stress is reduced to the lowest level possible prior to consideration of endoscopy. Treatment and prevention of bronchoconstriction by judicious use of a B₂ agonist such as terbutaline is also indicated.^{9,6} Specialized endoscopes with an outer diameter less than 4 mm are preferred to perform feline

bronchoscopy safely and to minimize risk to the patient. Adequate oxygenation must be supplied through jet ventilation or placement of a tracheal catheter. Furthermore, the endoscopist should be well versed in the normal appearance and anatomy of the feline airways to allow rapid evaluation and efficient collection of airway samples. Advanced training allows shortened anesthesia time and better patient outcome.

Indications

Endoscopic examination of the respiratory tract undoubtedly contributes to diagnostic assessment and also allows therapeutic intervention in cats with obstructive large airway disease. As mentioned above, laryngoscopy is indicated for cats with clinical signs related to upper airway obstruction such as stertor or stridor. Gagging, voice change and inspiratory noise or effort are also indications for laryngoscopy. Some of these signs can be seen with cervical tracheal lesions and will require tracheoscopy. Radiographs of the region are helpful in localizing the lesion and determining whether laryngoscopy, tracheoscopy or bronchoscopy might be required. Importantly, a thorough laryngeal examination should be performed in any cat anesthetized for a respiratory procedure because hyperemia, accumulation of secretions and edema are often found in conjunction with lower airway disease and can contribute to clinical signs.

A common indication for bronchoscopy is to document a specific cause for acute or chronic coughing. Coughing is usually associated with an infectious or inflammatory etiology. However, other causes include airway collapse, bronchiectasis or foreign body aspiration. Bronchoscopy can also be helpful in determining the etiology for respiratory difficulty or tachypnea associated with lung disease. However, caution is particularly war-

Bronchoscopy should be avoided in cats with severe obstructive upper or lower airway disease that cannot be stabilized, severe parenchymal disease or unidentified compromise of ventilation or perfusion.



ranted in these cases because of the risks associated with anesthetizing a cat in respiratory distress.

Bronchoscopy with BAL is useful primarily in airway-oriented processes; its utility is limited in cases of interstitial lung disease and respiratory neoplasia due to the lack of cellular infiltration into the airways. While an endoscopic biopsy or brushing can detect neoplasia that is endobronchial, these lesions are rare and typically require a lung biopsy to obtain a histologic diagnosis.^{7,8}

Another advantage of performing bronchoscopy rather than blind BAL is the unique ability to perform therapeutic interventions. For example, bronchoscopy can be used to visualize and remove foreign material.⁹ It can also assist in debulking or removing airway-associated masses.¹⁰ Finally, airway samples can be collected from specific sites for cytologic or histopathologic evaluation using endoscopic brushes, transbronchial aspiration needles and endoscopy biopsy forceps.

In instances where surgical disease might be encountered (ie, significant laryngeal disease, obstructive tracheal or bronchial masses, or when there is the potential for pneumothorax to develop because of bullous disease), it is essential that appropriate surgical facilities are available following the diagnostic procedure. This will decrease patient morbidity as well as potential mortality and will facilitate transfer of care. While bronchoscopy can be safely performed in many animals, the procedure should be avoided in cats that are not suitable for anesthesia. This includes cats with severe obstructive upper or lower airway disease that cannot be stabilized, cats with severe parenchymal disease or those with unidentified compromise of ventilation or perfusion.

Endoscopy of the respiratory tract: clinical indications and contraindications

Indications

- ❖ Chronic cough
- ❖ Hemoptysis
- ❖ Foreign body removal
- ❖ Laryngeal examination
- ❖ Endobronchial biopsy
- ❖ Selective intubation for video-assisted thoracoscopic surgery
- ❖ Unexplained pulmonary infiltrates

Contraindications

- ❖ Unexplained oxygen dependency
- ❖ Multisystemic disease precluding safe anesthesia
- ❖ Upper airway obstruction without capabilities for tracheostomy placement or mechanical ventilation

Equipment for bronchoscopic evaluation

Specialized endoscopes are required for bronchoscopic evaluation of cats. The ideal flexible endoscope would have an insertion tube outer diameter of 2.5–4.0 mm (Figure 1), working insertion tube length of 55–60 cm (longer endoscopes are cumbersome to manipulate within the airway), a biopsy channel diameter of 1.2–2.0 mm, an excellent light source and, preferably, image capture capability for archiving findings. By convention, two-way deflection endoscopes are used most commonly for respiratory endoscopy. Larger endoscopes (ie, pediatric gastroscopes) have a larger biopsy channel and four-way tip deflection, which are useful for foreign body removal. However, the larger insertion tube diameter precludes evaluation

Figure 1 The outer diameter used for feline bronchoscopy and laryngoscopy ranges from 2.5–4.0 mm. This image shows flexible endoscopes with an outer diameter ranging from 2.5–5.0 mm

of all airways in the cat as well as ‘wedging’ into distal airways for BAL fluid collection.

Rigid endoscopic telescopes can be also be used for evaluation of the upper airways and trachea. Extreme care should be taken to avoid iatrogenic damage to the trachea – perforation can lead to pneumothorax or pneumomediastinum. These scopes also do not allow directed sampling of the airways through BAL.

Appropriate ventilation of feline patients can be difficult during bronchoscopy and is one of the more challenging aspects of the procedure. Some endoscopists elect to stabilize the animal under gas anesthesia and periodically extubate for bronchoscopic examination. Specialized adaptors

attached to an endotracheal tube allow administration of oxygen and anesthetic gas during the procedure; however, bronchoscopes used in cats will obstruct the lumen of the adapter and endotracheal tube, resulting in hypoventilation and hypercapnia. Smaller bronchoscopes (2.8–3.8 mm) and ureteroscopes are also too delicate to pass through endotracheal tube adapters and thus adapters attached to the endotracheal tube are rarely used in feline bronchoscopy.

Ancillary tools

Ancillary supplies that are useful for sample collection include endoscopic cytology (and microbiology) brushes, transbronchial aspiration (Wang) needles, and a variety of flexible and rigid biopsy instruments and snares (Figure 2). The size of the biopsy channel must be taken into consideration when selecting these instruments. For a 1.2 mm channel (generally found in 2.8–3.8 mm endoscopes), instruments such as biopsy forceps and brushes are sized at 1.0 mm, while in a 5.0 mm endoscope with a 2.0 mm channel, a greater variety of instruments can be used, including wire snares, three-prong grabbers, and Wang needles with a diameter of 1.8 mm.

In some practices, suction trap devices are used to collect BAL samples via a tracheal catheter or endoscopic biopsy channel and these can be utilized in line with house suction (Figure 3).

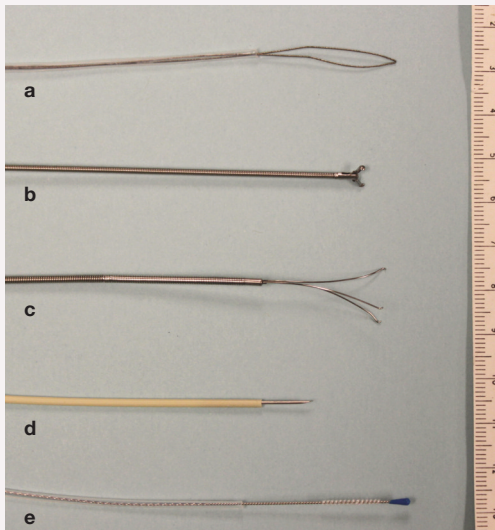

Figure 2 A variety of instruments are available for bronchoscopic procedures. Generally the outer diameter of the instrument must be 0.2 mm less than the instrument channel of the scope to safely pass the length. Pictured here are 1.8 mm instruments: (a) loop snare, (b) retrieval forceps without spike (spiked forceps are useful for biopsy), (c) three-pronged grabber, (d) Wang needle and (e) guarded microbiology brush (unguarded cytology brushes also available). Many of these instruments are also available in 1.0 mm diameter for smaller scopes with a 1.2 mm channel



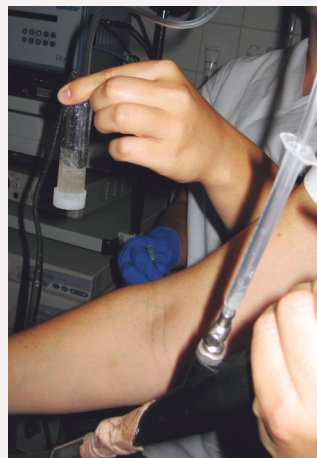

Figure 3 Suction trap used for collecting BAL samples

Cleaning of equipment

Lower respiratory endoscopy should be considered a clean procedure and, therefore, facilities should exist for proper cleaning of both endoscopes and ancillary supplies. After finishing the procedure, suction, air and water channels (if present) should be leak tested and gross organic material removed from the scope manually with a commercially available enzymatic cleaner. Next the scope should either be disinfected with high-level glutaraldehyde or sterilized by autoclave, as appropriate. Endoscopic instruments should similarly be cleaned using an ultrasonic cleaner with enzymatic cleaning solution followed by autoclave sterilization.

Pulse oximetry is valuable as a baseline assessment prior to bronchoscopy and useful for ongoing patient monitoring following the procedure and into treatment.

Patient assessment and preparation

It is important to gauge the severity of respiratory compromise and to localize disease prior to performing respiratory investigations because clinical signs can worsen during recovery from anesthesia. Respiratory rate and effort are easy clinical parameters to assess. In addition to thoracic and cervical radiographs, pulse oximetry is recommended prior to anesthesia. If SpO₂ readings do not exceed 95%, hypoxemia is likely and arterial blood gas measurement is recommended when possible. While hypoxemia is not necessarily a contraindication to bronchoscopy, pulse oximetry is valuable as a baseline assessment prior to the procedure and useful for comparison with post-procedural values. Similarly, pulse oximetry is useful as a baseline for ongoing patient monitoring following bronchoscopy and into treatment.

Bronchoscopy is typically performed with the patient in sternal recumbency with the head elevated near the edge of the table, although some clinicians prefer lateral recumbency. Terbutaline (0.01 mg/kg SC) administered before the procedure and immediately before BAL reduces the risk of life-threatening bronchoconstriction and enhances the safety of the procedure.^{3,6} While inhaled albuterol might be equally effective, bronchoconstriction

When assessing laryngeal motion, it is critical to ensure that the abduction corresponds to inspiration, as paradoxical laryngeal motion can be mistaken for normal movement.

could limit deposition of the drug at the site where it is needed. It is also unclear whether inhaled products could alter airway samples, thus parenteral drugs are used more commonly.

Intravenous access is required for anesthetic induction and to allow for resuscitation in the event of an untoward anesthetic reaction. Pre-oxygenation is performed for 5 mins prior to the procedure to delay desaturation with oxygen. For respiratory endoscopy, a combination of propofol and a benzodiazepine provides a smooth and balanced anesthetic induction; however, it is most important that the anesthetic regimen is tailored to the patient. Propofol often causes apnea during induction and at times it is necessary to administer doxapram to stimulate the respiratory cycle for proper assessment of laryngeal movement. A summary of intravenous protocols is provided in Table 1.

In cases of upper airway obstruction (laryngeal paralysis or airway-associated masses), preparations should be made to provide for temporary tracheostomy if needed to allow appropriate recovery. In the case of absent ventilation following extubation, the animal should be re-intubated and mechanical ventilation provided.

Laryngoscopy procedure

Immediately on induction, a careful laryngeal examination should be performed, especially when there is clinical evidence of upper airway disease or obstruction. It is important that laryngeal function is evaluated under a light plane of anesthesia. Rigid telescopes are easier to maneuver within the caudal oropharynx and provide excellent illumination and magnification. It is essential to have an assistant announce the respiratory cycle to the clinician to allow monitoring for appropriate laryngeal movement (abduction of the arytenoid cartilages during inspiration). Paradoxical laryngeal motion can be mistaken for normal movement; therefore, it is critical to ensure that the abduction (outward movement of the arytenoid cartilages) corresponds to inspiration.

The assistant also monitors anesthesia throughout the procedure and assists with collection of airway samples. Rigid cup biopsy forceps or long (laparoscopic) Metzenbaum scissors can be used to obtain diagnostic samples of laryngeal tissue, which is fibrous and elastic in nature. Several samples from the lesion should be collected because concurrent inflammation can mask neoplastic infiltrates. Feline laryngeal neoplasia is not commonly reported in the veterinary literature; however, lymphoma and carcinoma of laryngeal tissue

Table 1 Drugs used for respiratory endoscopy

Drug	Dose	Route
Anesthetic agents		
Propofol (10 mg/ml) and midazolam (2 mg/ml)	2–4 mg/kg slowly, then CRI (0.1–0.4 mg/kg/min) and 0.1–0.3 mg/kg	IV
Ketamine (100 mg/ml) and diazepam (5 mg/ml)	1.0 mg/kg (to effect) and 0.2–0.5 mg/kg (to effect)	IV
Local anesthetic agents		
Lidocaine (2%)	1 drop per vocal fold	Topically
Aerosolized lidocaine (10%)	1 spray	Aerosol
Bronchodilator		
Terbutaline (1 mg/ml)	0.01 mg/kg	IV, IM or SC
Anti-inflammatory		
Dexamethasone SP (4 mg/ml)	0.05–0.2 mg/kg	IV, IM or SC

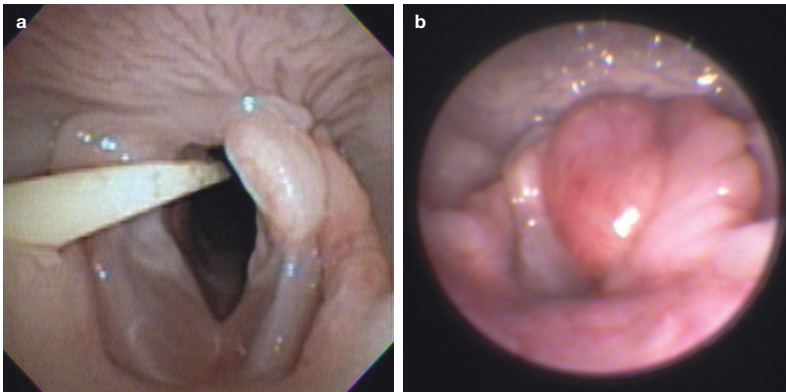

Figure 4 Laryngoscopy images showing a normal feline larynx (a) with a jet ventilator catheter traversing the laryngeal opening and (b) an obstructive carcinoma

can be diagnosed via cytology or histopathology (Figure 4).

Tracheoscopy and bronchoscopy procedures

Before an endoscope is placed into the airways, adequate depth of anesthesia is confirmed and the patient's mouth is held open with a mouth gag to avoid inadvertent injury to the bronchoscope. Spring-loaded mouth gags should be used with caution due to the potential for extensive jaw opening to compress blood supply and cause cortical blindness in cats.¹¹

Several methods can be used to maintain oxygenation throughout the procedure. A long 16 gauge catheter can be placed down the trachea and attached to a jet ventilator. A sterile open-ended red rubber catheter can be passed to the mid-thoracic trachea and attached to low flow oxygen (<1 l/min). When using this latter technique, the bronchoscope should not be wedged for BAL unless the oxygen is turned off, to prevent airway rupture and pneumothorax. Finally, an endotracheal tube can be inserted for stabilization then removed for endoscopic evaluation. Pre-oxygenation, using either an endotracheal tube or anesthesia mask, can be used to increase the blood oxygen saturation prior to beginning or between procedures. The animal is prepared for appropriate cardiovascular monitoring, including pulse oximetry, direct or indirect blood pressure monitoring and electrocardiography.

Following anesthetic induction and laryngeal examination, topical anesthesia (one drop of 2% lidocaine or aerosolized 10% lidocaine) is administered to reduce the risk of laryngospasm associated with passage of equipment through the larynx.¹² Topical preparations containing tetracaine or benzocaine should be avoided in cats due to the risk of oxidative injury and subsequent methemoglobinemia. Care should be taken to direct the

scope through the laryngeal aditus without causing excessive irritation to the arytenoid cartilages, laryngeal saccules or vocal folds. By raising and extending the neck, the trachea is straightened, allowing easier access to the lower airways.

The endoscope is advanced down the trachea while maintaining a mid-luminal view to facilitate evaluation of all mucosal surfaces. Normal mucosa appears pale pink to slightly yellow and blood vessels are generally apparent beneath the surface. The trachea can usually be quickly examined because tracheal collapse is a rare finding in cats compared with dogs.^{13,14} This allows the majority of the procedure time to be spent exploring the lower airways. A systematic approach to evaluation of the lower airways ensures that all are thoroughly examined, remembering that with a cat in sternal recumbency, the anatomy will be reversed in relation to operator's orientation facing the animal (ie, the right hemithorax appears on the left side of the screen and vice versa).¹⁵

The endoscopist must have a firm understanding of the airway branching pattern to perform a comprehensive examination (Figure 5). If location within the lower airways is unknown, the endoscope is retracted back into the trachea until the carina is reached to provide a landmark to regain perspective. Any lesions induced by the scope should be noted in the report to prevent misinterpretation as a sign of pathology.

The endoscopist must have a firm understanding of the airway branching pattern to perform a comprehensive examination.

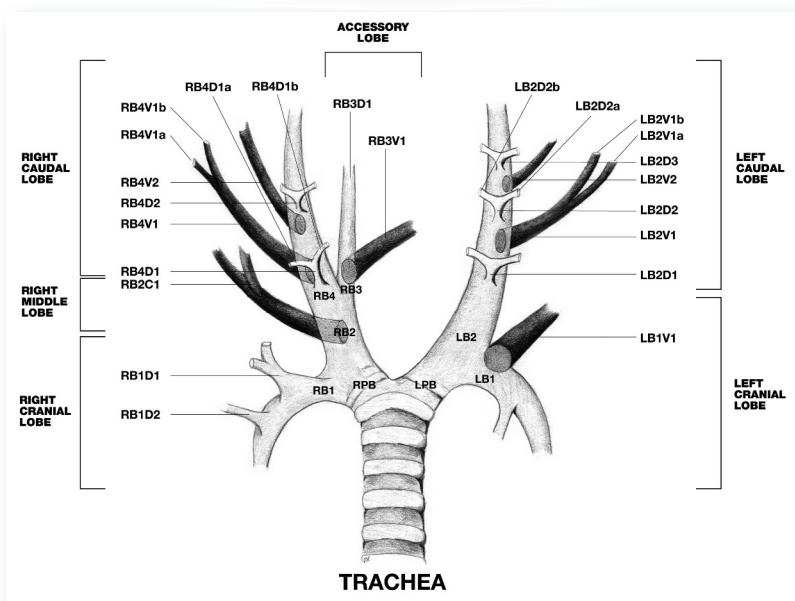

Figure 5 Illustration of the feline bronchial tree. Courtesy of Dr Roberta Caccamo

Normal and abnormal appearance of the feline airways

Feline airways are normally round in appearance with minimal mucus accumulation or mucosal irregularities. Abnormalities that can be recognized include epithelial irregularities, airway collapse, airway stenosis, mucus impaction or bronchiectasis (Figure 6). Infectious, inflammatory and neoplastic disease processes all lead to similar abnormalities in the mucosa, indicating the importance of cytologic assessment and microbiologic

cultures.² On occasion, endobronchial neoplasms can be identified (Figure 7) and, in such cases, brush cytology or histopathology samples can be obtained for laboratory evaluation. Each lobar bronchus and lower divisions should be evaluated for signs of disease such as purulent or bloody material and for inhaled foreign bodies, although most foreign bodies in feline airways are found within the trachea or at the carina (Figure 8).^{9,16,17}

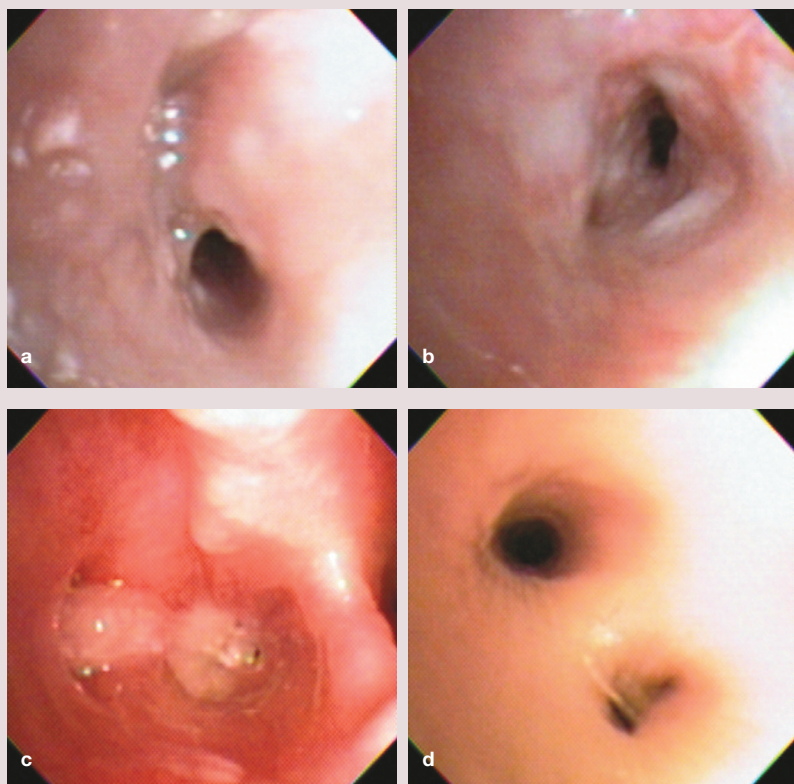

Figure 6 Bronchoscopic images showing a combination of gross findings including (a) airway collapse, (b) stenosis, (c) hyperemia and (d) mucus plugging. Unfortunately, gross findings correlate poorly with cytologic or histopathologic diagnoses

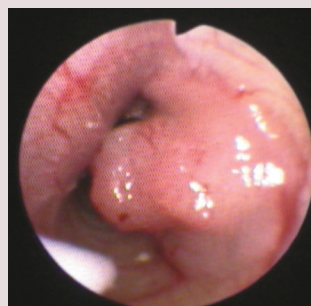

Figure 7 Endobronchial neoplasia is rarely identified in the cat. This is an image of a tracheal adenocarcinoma prior to debulking using an endoscopic snare. A catheter used for jet ventilation is in the foreground

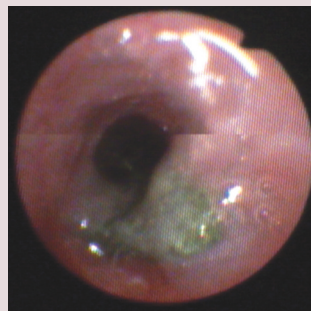

Figure 8 Piece of gravel found within the trachea of a cat, which was removed using a three-prong grabber and basket retrieval forceps

Bronchoalveolar lavage

Prior to performing BAL, the endoscope should be withdrawn orally, the external surface wiped with saline-soaked sponges and the biopsy channel flushed with sterile saline to remove any airway material. The endoscope can then be reintroduced and advanced into the lower airways, taking care to avoid oropharyngeal contamination while maintaining a luminal view. This will minimize contamination of the endoscope tip and iatrogenic contamination of lavage samples.

BAL is performed by gently advancing the distal tip of the flexible endoscope deep into the terminal airways. Aliquot volume depends on the size of the endoscope and the size of the

airway being occluded. In general, 3–5 ml aliquots of warm sterile saline are instilled at each lavage site up to a total of 10–20 ml per cat (total volume 2.5–5 ml/kg).³ During BAL fluid collection, the tip of the endoscope should be agitated slightly to prevent adherence of the channel to the mucosal wall. If negative pressure is found during aspiration, pressure should be relieved temporarily and the tip of the endoscope should be withdrawn and repositioned before subsequent suction attempts.

BAL samples are collected via the endoscopic biopsy channel into a 20 ml syringe using hand suction. Alternatively, a suction trap can be employed to collect the sample for submission. Approximately 50–75% return of fluid should be anticipated.

BAL procedure in human medicine

The BAL procedure has not yet been standardized in veterinary medicine. In human medicine, the first aliquot of BAL is discarded because it contains primarily bronchial components, and it is well known that second and third aliquots have a different cellular composition.^{18,19} This is rarely done in cats because of the overall small lung volume that is lavaged and concerns about reflex bronchoconstriction. Furthermore, though statistically significant, there is not a clinically relevant difference between cell counts in subsequent aliquots of BAL fluid.²⁰

BAL cytology

Standardization of BAL fluid analysis, interpretation and its relation to clinical disease state is currently lacking in veterinary medicine. A differential cell count is typically used to assess the predominant type of inflammation present, with 'normal' reference intervals for cats of 65–80% macrophages, up to 20% eosinophils, 10% lymphocytes and 7% neutrophils.^{20,21} The value of total cell counts has not been established although 200–400 cells/ μ l has been reported as being an accepted reference range.^{20,21} Multisegment airway lavage is recommended in animals that are stable throughout the procedure, and airway samples are submitted separately for cytologic analysis. A recent study found different cytologic interpretations in samples from separate lobar sites in approximately half of cases with diffuse lower respiratory tract disease.²¹ Interestingly, different cytologic findings at two sites were even found in cats that had normal thoracic radiographs.

Suppurative inflammation

Suppurative inflammation is characterized by airway neutrophilia and can indicate a sterile or infectious process (Figure 9).²² Sterile suppurative inflammation is encountered most commonly in chronic bronchitis but also in bronchiectasis or with neoplasia. Septic suppurative inflammation, characterized by degenerate neutrophils with intracellular bacteria, could be considered a reliable indicator of bacterial pneumonia, although culture of such samples is essential to identify species and antimicrobial susceptibility patterns.

Eosinophilic inflammation

Bronchoalveolar fluid of normal cats can have up to 20% eosinophils and, thus, airway eosinophilia is not always specific for underlying disease in a cat lacking respiratory signs.^{20,23} However, the presence of excessive eosinophils (>20%) with the corresponding clinical signs of cough, wheeze or tachypnea (in the absence of other disease) is suggestive of feline bronchial disease (Figure 10). Other causes of airway eosinophilia include eosinophilic pneumonitis or granuloma, cardiorespiratory parasites such as *Dirofilaria*, *Aelurostrongylus*, *Eucoleus* or *Paragonimus* species, systemic hypersensitivity due to external or internal parasites, larval migration of gastrointestinal parasites (*Toxocara* species), certain fungal (*Coccidioides* species) organisms or viral (feline herpesvirus-1) pneumonia. These causes should be further investigated with fecal evaluation (Baermann technique and sedimentation) for larvae, fungal titers or heartworm antibody and antigen testing.

Pyogranulomatous inflammation

The majority of nucleated cells identified within a BAL sample should be macrophages and the presence of an elevated cell count with normal differential can be difficult to interpret.

However, the presence of activated macrophages and neutrophils, with or without lymphocytes and eosinophils, is suggestive of pyogranulomatous inflammation. This generally occurs in response to significant airway insult and is usually due to chronic disease such as fungal (*Histoplasma capsulatum*) infection, chronic aspiration pneumonitis, smoke inhalation, bronchiectasis or neoplasia.

Hemorrhagic inflammation

Pulmonary hemorrhage can be found with rodenticide intoxication (vitamin K antagonists), *Dirofilaria* or *Paragonimus* species infection, trauma or erosive neoplasms, although these are infrequently encountered in feline patients. Evidence of previous airway hemorrhage (ie, erythrophagocytic macrophages) is common in cats with both congestive heart disease and chronic respiratory disease including feline bronchial disease, neoplasia and pneumonia.²⁴

Neoplastic inflammation

Endobronchial neoplasms are rarely identified in cats but occasionally malignant cells associated with primary or metastatic carcinomas will exfoliate into bronchoalveolar fluid. Pulmonary involvement with lymphoma can also be detected, although this is rare.²⁵ Cytologic markers of malignancy include cellular crowding, variation in cell size or nuclear size and shape, increased nuclear:cytoplasmic ratio and mitotic figures. These conditions can be difficult to confirm cytologically because dysplastic epithelial abnormalities associated with severe, chronic inflammation often mimic neoplastic change. Furthermore, inflammatory changes associated with necrotic lesions within a neoplasm can hinder identification of neoplastic cells. Review of several samples, advanced imaging (computed tomography) and alternate sampling techniques can be required to confirm the presence of an underlying neoplasm.

Figure 9 Suppurative inflammation is characterized by either degenerate or non-degenerate neutrophils and is consistent with infectious or inflammatory airway disease. Such samples should be carefully scrutinized for the presence of organisms, although *Mycoplasma* species are rarely identified cytologically due to lack of a cell wall

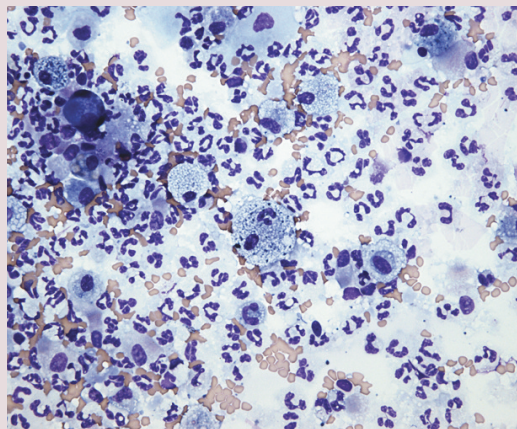

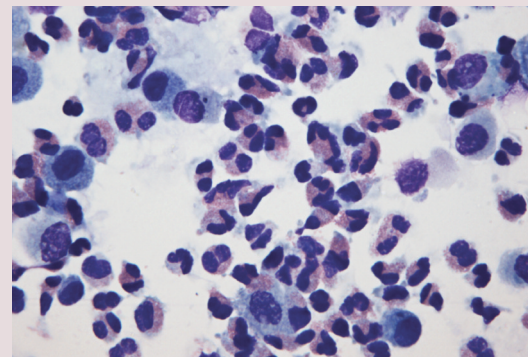

Figure 10 Eosinophils can make up to 20% of normal BAL cytology in the cat. Excessive eosinophils (>20%) are suggestive of asthma or inflammatory airway disease

BAL microbiology

Only one BAL sample or a pooled specimen from two sites is submitted for microbial culture. Organisms that have been reported as lower respiratory pathogens of cats include *Escherichia coli*, *Bordetella bronchiseptica* as well as *Pasteurella*, *Staphylococcus*, *Streptococcus*, *Pseudomonas* and *Mycoplasma* species, although specific parameters for distinguishing infection from airway contamination have not been described for cats and many of these organisms could also represent oropharyngeal contaminants.²⁶ The role of anaerobes in feline pneumonia has not been described. Presumably the presence of intracellular bacteria could be used to confirm infection, although absence does not exclude the possibility of an infectious etiology. Organisms can be present in small quantities that elude cytologic confirmation, and *Mycoplasma* species, thought by some to be a common cause of bronchopneumonia in cats, are rarely identified cytologically due to their lack of a cell wall. Culture using *Mycoplasma*-specific medium or polymerase chain reaction is generally needed to document the presence of these organisms.^{5,26}

Infectious, inflammatory and neoplastic disease processes all lead to similar abnormalities in the mucosa indicating the importance of cytologic assessment and microbiologic cultures.



to restore oxygen saturation prior to recovery. Anesthetic recovery should take place in a quiet location to minimize stimulation and patient anxiety. Following extubation, flow-by oxygen can be useful if the patient tolerates the proximity of a mask or tube. General anesthetic monitoring and post-procedural monitoring are continued until the animal is fully recovered from the procedure. It is not uncommon for crackles to be auscultated at the site of lavage for 4–12 h after the procedure; however, respiratory distress is generally not encountered.

The most significant complication encountered post-procedure is airway obstruction. This may be caused by inflammation and obstruction of the upper airway (resulting from biopsy or a pre-existing lesion), accumulation of pharyngeal secretions, or severe bronchoconstriction exacerbated by the procedure. In cases where obstruction due to upper airway inflammation is anticipated, dexamethasone (0.05–0.2 mg/kg IV) can be administered prior to extubation. Additional doses of terbutaline (IM or SC) can be considered when significant bronchoconstriction is encountered, as evidenced by reduced hemoglobin saturation with oxygen after BAL.

Funding

The authors received no specific grant from any funding agency in the public, commercial or not-for-profit sectors for the preparation of this article.

Conflict of interest

The authors do not have any potential conflicts of interest to declare.

Foreign body removal

Though uncommon, foreign bodies have been reported in the lower airways of a small number of cats. Focal, persistent alveolar infiltrates increase the degree of suspicion for this differential, although radiographic changes are absent in up to one-third of cases.⁹ If a foreign body is found or suspected, the endoscopist should evaluate each branch of the lower airways systematically for additional foreign bodies, paying close attention to areas of thick mucoid, purulent inflammation or bifurcations with proliferative lesions, although most foreign bodies in cats lodge at the trachea or carina.⁹ Three-pronged grabbers, snares, and biopsy or alligator forceps can all be used to isolate material and withdraw it orally with the endoscope. After removing one foreign body, the site of implantation should be inspected for residual or additional material.

Postoperative care and potential complications

Following completion of bronchoscopy and BAL procedures, the cat should be re-intubated with an endotracheal tube and maintained on oxygen and gaseous anesthetic for 10 mins

KEY POINTS

- ❖ Airway endoscopy with bronchoalveolar lavage (BAL) can provide crucial diagnostic information and, when combined with clinical history, physical examination and thoracic radiographs, offers a complementary assessment of the upper and lower airways of cats.
- ❖ Bronchoscopic evaluation provides several advantages over blind BAL sampling techniques including the ability to visually obtain directed lavage samples and to perform other diagnostic and therapeutic procedures.
- ❖ With appropriate case selection, anesthetic monitoring and training, laryngoscopy, tracheoscopy and bronchoscopy are rewarding additions to a clinician's diagnostic armamentarium.



References

- Hawkins EC, DeNicola DB and Kuehn NF. **Bronchoalveolar lavage in the evaluation of pulmonary disease in the dog and cat. State of the art.** *J Vet Intern Med* 1990; 4: 267–274.
- Johnson LR and Vernau W. **Bronchoscopic findings in 48 cats with spontaneous lower respiratory tract disease (2002–2009).** *J Vet Intern Med* 2011; 25: 236–243.
- Johnson LR and Drazenovich TL. **Flexible bronchoscopy and bronchoalveolar lavage in 68 cats (2001–2006).** *J Vet Intern Med* 2007; 21: 219–225.
- Kirschvink N, Leemans J, Delvaux F, Snaps F, Clercx C and Gustin P. **Bronchodilators in bronchoscopy-induced airflow limitation in allergen-sensitized cats.** *J Vet Intern Med* 2005; 19: 161–167.
- Foster SF, Martin P, Braddock JA and Malik R. **A retrospective analysis of feline bronchoalveolar lavage cytology and microbiology (1995–2000).** *J Feline Med Surg* 2004; 6: 189–198.
- Hawkins EC and DeNicola DB. **Collection of bronchoalveolar lavage fluid in cats using an endotracheal tube.** *Am J Vet Res* 1989; 50: 855–859.
- Cohn LA, Norris CR, Hawkins EC, Dye JA, Johnson CA and Williams KJ. **Identification and characterization of an idiopathic pulmonary fibrosis-like condition in cats.** *J Vet Intern Med* 2004; 18: 632–641.
- Norris CR, Griffey SM, Samii VF, Christopher MM and Mellema MS. **Thoracic radiography, bronchoalveolar lavage cytopathology, and pulmonary parenchymal histopathology: a comparison of diagnostic results in 11 cats.** *J Am Anim Hosp Assoc* 2002; 38: 337–345.
- Tenwolde AC, Johnson LR, Hunt GB, Vernau W and Zwingenberger AL. **The role of bronchoscopy in foreign body removal in dogs and cats: 37 cases (2000–2008).** *J Vet Intern Med* 2010; 24: 1063–1068.
- Queen EV, Vaughan MA and Johnson LR. **Bronchoscopic debulking of tracheal carcinoma in 3 cats using a wire snare.** *J Vet Intern Med* 2010; 24: 990–993.
- Stiles J, Weil AB, Packer RA and Lantz GC. **Post-anesthetic cortical blindness in cats: twenty cases.** *Vet J* 2012; 193: 367–373.
- Dyson DH. **Efficacy of lidocaine hydrochloride for laryngeal desensitization: a clinical comparison of techniques in the cat.** *J Am Vet Med Assoc* 1988; 192: 1286–1288.
- Mims HL, Hancock RB, Leib MS and Waldron DR. **Primary tracheal collapse in a cat.** *J Am Anim Hosp Assoc* 2008; 44: 149–153.
- Hendricks JC and O'Brien JA. **Tracheal collapse in two cats.** *J Am Vet Med Assoc* 1985; 187: 418–419.
- Caccamo R, Twedt DC, Buracco P and McKiernan BC. **Endoscopic bronchial anatomy in the cat.** *J Feline Med Surg* 2007; 9: 140–149.
- Dimski DS. **Tracheal obstruction caused by tree needles in a cat.** *J Am Vet Med Assoc* 1991; 199: 477–478.
- Zambelli AB. **Pneumomediastinum, pneumothorax and pneumoretroperitoneum following endoscopic retrieval of a tracheal foreign body from a cat.** *J S Afr Vet Assoc* 2006; 77: 45–50.
- Rennard SI, Ghafouri M, Thompson AB, Linder J, Vaughan W, Jones K, et al. **Fractional processing of sequential bronchoalveolar lavage to separate bronchial and alveolar samples.** *Am Rev Respir Dis* 1990; 141: 208–217.
- Sweeney CR, Rossier Y, Ziemer EL and Lindborg S. **Effects of lung site and fluid volume on results of bronchoalveolar lavage fluid analysis in horses.** *Am J Vet Res.* 1992; 53: 1376–1379.
- Hawkins EC, Kennedy-Stoskopf S, Levy J, Meuten DJ, Cullins L, Denicola D, et al. **Cytologic characterization of bronchoalveolar lavage fluid collected through an endotracheal tube in cats.** *Am J Vet Res* 1994; 55: 795–802.
- Ybarra WL, Johnson LR, Drazenovich TL, Johnson EG and Vernau W. **Interpretation of multisegment bronchoalveolar lavage in the cat (1/2001–1/2011).** *J Vet Intern Med* 2012; 26: 1281–1287.
- Johnson L. **Small animal bronchoscopy.** *Vet Clin North Am Small Anim Pract* 2001; 31: 691–705.
- Padrid PA, Feldman BF, Funk K, Samitz EM, Reil D and Cross CE. **Cytologic, microbiologic, and biochemical analysis of bronchoalveolar lavage fluid obtained from 24 healthy cats.** *Am J Vet Res* 1991; 52: 1300–1307.
- DeHeer HL and McManus P. **Frequency and severity of tracheal wash hemosiderosis and association with underlying disease in 96 cats: 2002–2003.** *Vet Clin Pathol* 2005; 34: 17–22.
- Brown MR, Rogers KS, Mansell KJ and Barton C. **Primary intratracheal lymphosarcoma in four cats.** *J Am Anim Hosp Assoc* 2003; 39: 468–472.
- Foster SF, Martin P, Allan GS, Barrs VR and Malik R. **Lower respiratory tract infections in cats: 21 cases (1995–2000).** *J Feline Med Surg* 2004; 6: 167–180.
- Foster SF and Martin P. **Lower respiratory tract infections in cats: reaching beyond empirical therapy.** *J Feline Med Surg* 2011; 13: 313–332.

Available online at jfms.com

Reprints and permission: sagepub.co.uk/journalsPermissions.nav