

UC San Diego

UC San Diego Previously Published Works

Title

Quantitative magnetic resonance imaging of meniscal pathology ex vivo

Permalink

<https://escholarship.org/uc/item/5dw347tb>

Journal

Skeletal Radiology, 50(12)

ISSN

0364-2348

Authors

Bae, Won C

Tadros, Anthony S

Finkenstaedt, Tim

et al.

Publication Date

2021-12-01

DOI

10.1007/s00256-021-03808-6

Copyright Information

This work is made available under the terms of a Creative Commons Attribution License, available at <https://creativecommons.org/licenses/by/4.0/>

Peer reviewed



Quantitative magnetic resonance imaging of meniscal pathology *ex vivo*

Won C. Bae^{1,2} · Anthony S. Tadros² · Tim Finkenstaedt³ · Jiang Du² · Sheronda Statum^{1,2} · Christine B. Chung^{1,2}

Received: 17 November 2020 / Revised: 25 April 2021 / Accepted: 2 May 2021 / Published online: 13 May 2021
© The Author(s) 2021

Abstract

Objective To determine the ability of conventional spin echo (SE) T2 and ultrashort echo time (UTE) T2* relaxation times to characterize pathology in cadaveric meniscus samples.

Materials and methods From 10 human donors, 54 triangular (radially cut) meniscus samples were harvested. Meniscal pathology was classified as normal ($n = 17$), intrasubstance degenerated ($n = 33$), or torn ($n = 4$) using a modified arthroscopic grading system. Using a 3-T MR system, SE T2 and UTE T2* values of the menisci were determined, followed by histopathology. Effect of meniscal pathology on relaxation times and histology scores were determined, along with correlation between relaxation times and histology scores.

Results Mean \pm standard deviation UTE T2* values for normal, degenerated, and torn menisci were 3.6 ± 1.3 ms, 7.4 ± 2.5 ms, and 9.8 ± 5.7 ms, respectively, being significantly higher in degenerated ($p < 0.0001$) and torn ($p = 0.0002$) menisci compared to that in normal. In contrast, the respective mean SE T2 values were 27.7 ± 9.5 ms, 25.9 ± 7.0 ms, and 35.7 ± 10.4 ms, without significant differences between groups (all $p > 0.14$). In terms of histology, we found significant group-wise differences (each $p < 0.05$) in fiber organization and inner-tip surface integrity sub-scores, as well as the total score. Finally, we found a significant weak correlation between UTE T2* and histology total score ($p = 0.007$, $R_s^2 = 0.19$), unlike the correlation between SE T2 and histology ($p = 0.09$, $R_s^2 = 0.05$).

Conclusion UTE T2* values were found to distinguish normal from both degenerated and torn menisci and correlated significantly with histopathology.

Keywords Knee · Meniscus · Ultrashort echo time · Osteoarthritis · Degeneration

Introduction

Meniscal injury is one of the most common intra-articular knee derangements [1]. As a well-known risk factor for the development of osteoarthritis (OA) of the knee [2–8], meniscal injury represents the most frequent cause of orthopedic

surgical intervention [1, 9]. Although magnetic resonance imaging (MRI) is the established method for the diagnosis of meniscal lesions, accuracy of conventional MR techniques ranges from 70 to 90% compared to that of surgery [10, 11]. As conventional morphologic MR assessment is limited to the detection of gross meniscal tissue loss and changes in hydration [12], it often results in late-stage diagnosis. Quantitative MRI has therefore been proposed as a method for identifying early biochemical changes of the injured meniscus.

Several quantitative MR techniques have been studied in the meniscus, with T2 mapping [13, 14] representing the most established technique. Based on work in articular cartilage, T2 relaxation times have been shown to reflect meniscal collagen architecture and water content [15, 16] as well as proteoglycan status [17–19], respectively. Due to the highly organized collagen ultra-structure of the meniscus and resultant short T2 relaxation time [20], more recent

✉ Christine B. Chung
cbchung@ucsd.edu

¹ Radiology Service, Veterans Affairs San Diego Healthcare System, MC-114, 3350 La Jolla Village Drive, San Diego, CA 92161, USA

² Department of Radiology, University of California, San Diego, 9427 Health Sciences Drive, La Jolla, CA 92093-0997, USA

³ Institute of Diagnostic and Interventional Radiology, University Hospital Zurich, University of Zurich, Zurich, Switzerland

studies have focused on ultrashort echo time (UTE) techniques [12, 21–23]. These pulse sequences allow the signal to be detected much earlier after proton excitation and thereby improve quantification of MR properties. Several ex vivo studies recently have correlated conventional T2 [24] or UTE T2* [25] values of the meniscus against histologic measures, and we aim to build upon the past studies by also considering pathologic classification [26] of the menisci, often used in clinical settings.

The purpose of this study was to further elucidate the ability of quantitative MRI to characterize meniscal pathology in ex vivo specimens. We sought to investigate T2 and UTE-T2* measures of meniscal integrity using a modified arthroscopic classification as well as histopathologic grading as reference standards in cadaveric donor tissues.

Materials and methods

Samples

This cadaveric study was exempt from the institutional review board approval. Cadaveric knees were obtained from 10 human donors (South Texas Blood and Tissue Center, San Antonio, TX). There were 5 males, 3 females, and 2 unknown sexes. Age range was 60 to 87 years with a mean age of 79 years. Medial ($n=10$) and lateral menisci ($n=8$) were harvested from intact donor knee joints. Triangular pieces ($n=54$), 5-mm thick, were harvested from the anterior horn, body, and posterior horn of each meniscus (Fig. 1A). Samples were then frozen at -40 C° (Bio-Freezer; Forma Scientific) until imaging. Prior to imaging, samples were thawed for 3 h at room temperature and submerged in

perfluorocarbon (SynQuest Labs, Alachua, FL) to reduce MR susceptibility artifacts during imaging.

MR imaging

MR imaging was performed on a 3 T GE Signa HDX system (GE Healthcare, Milwaukee, WI) in a 1" diameter solenoid coil. Samples were mounted in an MR-compatible device with meniscal circumferential fibers oriented parallel to B_0 . Scanning was performed in an axial plane (perpendicular to B_0).

For morphologic examination, imaging protocol consisted of a proton density-weighted non-fat-suppressed turbo-spin echo sequence (Fig. 1B) (TR=2500 ms, TE=15 ms, field of view=4 cm, matrix=320×320, slice thickness=1 mm, number of slices=1, number of excitations=2, flip angle=90 degrees, bandwidth=±19 kHz) and 2D UTE fat-suppressed (Fig. 1C) and non-fat-suppressed sequences (TR=300 ms, TE=0.01, 12 ms, field of view=4 cm, matrix=512×455, slice thickness=2 mm, number of excitations=2, flip angle=45 degrees, bandwidth=±25 kHz).

Quantitative imaging protocol consisted of a 2D spin echo multi echo T2 mapping (SE T2) sequence based on Carr-Purcell-Meiboom-Gill acquisition (Fig. 2A to C) (TR=2000 ms, TE=14, 27, 41, 55, 68, 82, 96, 109 ms, field of view=5 cm, matrix=320×256, slice thickness=2 mm, number of slices=1, number of excitations=1, flip angle=90 degrees, bandwidth=±21 kHz) and a 2D UTE T2* mapping sequence (Fig. 2E to G) (radial acquisition; TR=100 ms, TE=0.01, 0.1, 0.2, 0.4, 0.6, 0.8, 2, 4, 8, 12, and 20 ms, field of view=5 cm, matrix=256×255, slice thickness=2 mm, number of excitations=2, flip angle=35 degrees, bandwidth=±31 kHz).

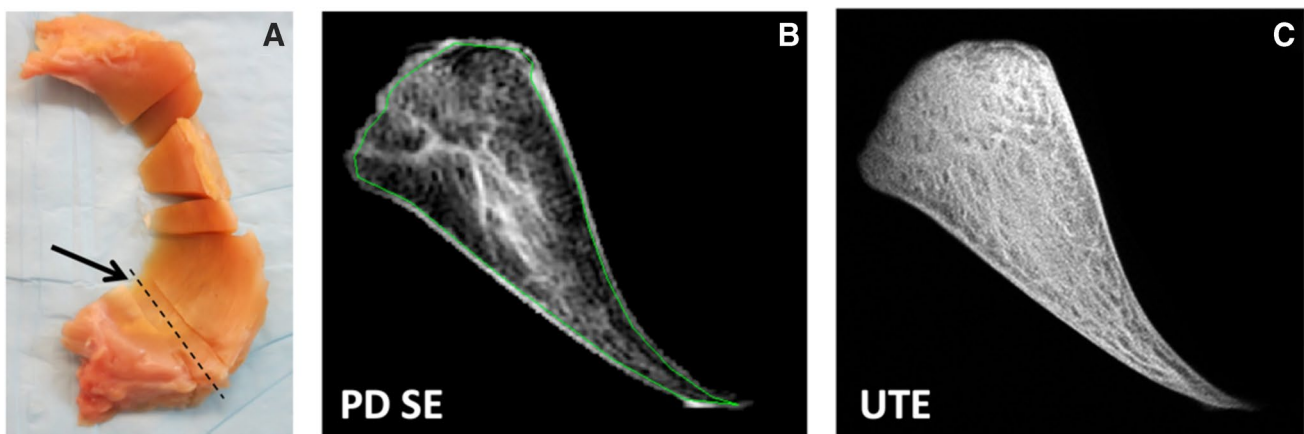

Fig. 1 An 80-year-old male cadaveric donor with degenerated medial meniscus. **A** Cross section of the posterior meniscus (arrow) with dashed line indicating plane of MR imaging. **B** Proton density-weighted spin echo image (TE=15 ms) with abnormal intra-meniscal

signal that was graded as having mild intrasubstance degeneration. **C** Ultrashort echo time image (TE=0.01 ms) reveals detailed fibrous architecture not seen in the conventional spin echo image

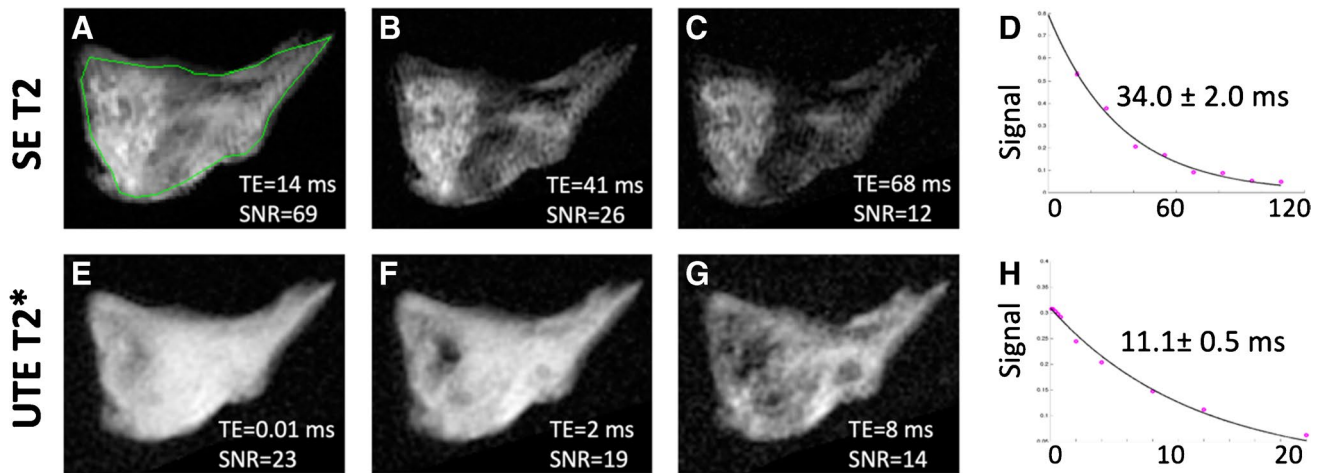

Fig. 2 Quantitative MR data acquisition from a degenerated meniscal specimen. T2 (A, B, C) and UTE T2* (E, F, G) images of the meniscus obtained at increasing echo times (left to right) demonstrate corresponding decreasing signal-to-noise ratios (SNR), determined from the average intensity of the whole sample divided by background

signal intensity. SE T2 (D) and UTE T2* (H) signal decay curves were subsequently generated for each set of images, from which fitted relaxation values \pm standard errors were obtained. Green line (A) illustrates region of interest used to determine the relaxation times

MR image analysis

Regions of interest (ROIs) were manually drawn for the entire meniscus sample by one individual (AST) with 4 years of experience (Fig. 2A). In cases of meniscal tear, only meniscal tissue was included in the ROI. Mean and standard error of the mean (SEM) relaxation times for SE

T2 and UTE T2* were obtained using nonlinear least square mono-exponential curve fitting (without offset) of average signal intensities (Fig. 2D and H). Color maps (Fig. 3) were also generated to compare with the average ROI values and to demonstrate spatial variations in MR values within the sample. Analysis was performed using an in-house software developed with MATLAB (MathWorks, Natick, MA).

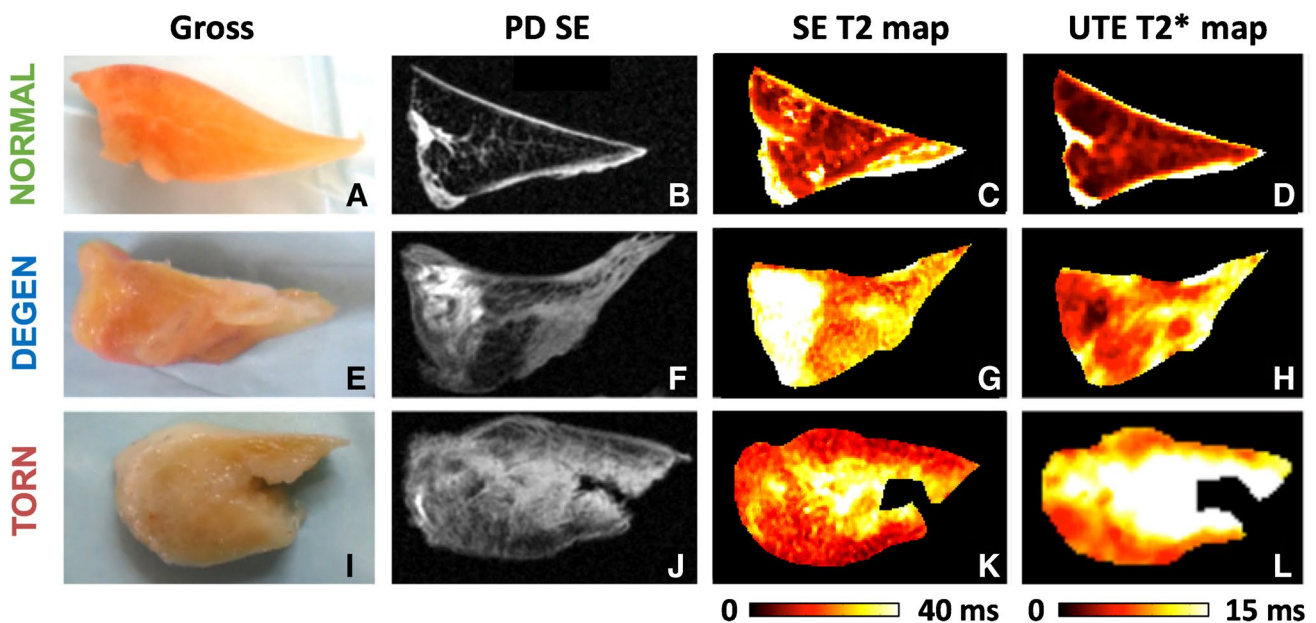

Fig. 3 Quantitative MR data displayed for representative normal (A, B, C, D), degenerated (E, F, G, H), and torn (I, J, K, L) menisci. Pixel maps for SE T2 (C, G, K) and UTE T2* (D, H, L) quantitative MR data demonstrate heterogeneously increased relaxation times in degenerated and torn menisci; color bar indicates relative magnitude

of T2 and T2* values. Note increased quantitative values in the torn specimen predominantly surround the tear. Gross specimen photos (A, E, I) and proton density-weighted spin echo (PD SE) images (B, F, J) demonstrate corresponding loss of tissue architecture and abnormal increased intra-meniscal signal, respectively

Gross and morphologic MR classification

Meniscus samples were classified as normal, intrasubstance degeneration (degenerated), or torn using a modified arthroscopic grading system [26] consisting of gross tissue inspection and palpation. Loss of tissue architecture and decreased firmness with probing were considered arthroscopic signs of meniscal degeneration. Surface irregularity or surface defect with extension into the meniscal substance were consistent with meniscal tear. High-resolution proton density-weighted spin echo and UTE morphologic MRI were examined. Abnormal altered MR signal within the meniscus was considered the primary indicator of intrasubstance degeneration. Linear signal extending to a meniscal surface defined meniscal tear. High-resolution conventional imaging facilitated detection of tears and abnormal signal intensity, while UTE imaging enabled visualization of detailed fibrous architecture. The classification was performed by a fellowship trained musculoskeletal radiologist with 4 years of experience who was blinded to quantitative MR data and histology.

Histopathology

Meniscus samples were processed for histology by fixation in Z-fix (Anatech, Battle Creek, MI) for 3 days, dehydration in graded ethanol, and embedded in paraffin. Sections (5- μ m thick) were stained with hematoxylin and eosin (H&E) [27] to evaluate cellularity, cellular morphology, and tissue organization. Safranin-O Fast Green (Saf-O) [27, 28] staining (Figs. 5A and 6) was performed to determine the distribution of proteoglycan content.

Meniscus histopathology was based on a published grading system (Table 1) [29], evaluating surface integrity (femoral side, tibial side, inner rim; each scored from 0 to 3), cellularity (0 to 3), collagen fiber organization (0 to 3), and Safranin-O staining (0 to 3). These individual

sub-scores were added to determine the total score; a score of 0 would represent a healthy normal meniscus, while the maximum score of 18 would represent a severely degenerated or abnormal meniscus. We selected standard magnification and views for each grading criteria, to ensure consistent and repeatable measurement. Two readers (TF and NA) independently performed the reading and the scores were averaged.

Statistical analysis

Descriptive statistics on cadaveric donors are reported. Effect of region (anterior, body, posterior) on the observed frequency of different meniscal pathology was evaluated using chi-square test. To determine the effects of meniscal pathology on quantitative MR properties, analysis of variance (ANOVA) was performed to compare mean relaxation times of the normal, degenerated, and torn samples. Normality of MR data was first checked with Shapiro–Wilk test. Since both SE T2 (Shapiro–Wilk $p=0.07$) and UTE T2* (Shapiro–Wilk $p=0.001$) data were somewhat skewed in distribution, the data were log-transformed prior to performing ANOVA. Tukey’s test was used for subsequent pairwise comparisons. Power analysis was performed using the G*Power software [30].

To determine effects of meniscal pathology on histology scores, Kruskal–Wallis test [31] was used, along with pairwise comparisons using Bonferroni adjustment of significance. Lastly, to examine the correlation between histopathology scores and relaxation times, we performed Spearman rank correlation. Correlation was performed for the individual scores (e.g., fiber organization) as well as the summed total score. Differences were considered significant at $p < 0.05$. Shapiro–Wilk test, ANOVA, Kruskal–Wallis test, and Spearman correlation were performed using the Systat software package (version 12; Systat Software Inc., San Jose, CA).

Table 1 Histopathology grading scheme

Grading feature	<—Normal Score Abnormal—>			
	0	1	2	3
Femoral surface irregularity	Smooth	Slight fibrillation	Moderate	Severe
Tibial surface irregularity	Smooth	Slight fibrillation	Moderate	Severe
Inner rim surface irregularity	Smooth	Slight fibrillation	Moderate	Severe
Cellularity	Normal	Diffuse hypercellular	Diffuse hypo/acellular	Hypocellular
Matrix/fiber organization	Organized; homogeneous	Organized; foci of hyaline or mucoid degeneration	Unorganized; bands of hyaline/mucoid degen.; fraying	Unorganized; fibrocartilaginous separation; severe fraying
Saf-O/fast green intensity	None	Mild	Moderate	Strong

Table 2 Distribution of meniscal pathology by anatomic region

Meniscal region	Classification of pathology		
	Normal	Degenerated	Torn
Lateral-anterior	5	3	0
Lateral-body	1	6	1
Lateral-posterior	3	4	1
Medial-anterior	7	3	0
Medial-body	1	7	2
Medial-posterior	0	10	0
Sub total	17	33	4

Results

Gross specimen examination and morphologic MR grading diagnosed 17 (31% of 54 samples) meniscus samples as normal, 33 (61%) intrasubstance degeneration (degenerated), and 4 (7%) torn, all extending to the meniscal surface. The distribution of pathology by region of meniscus is presented in Table 2. While lateral and medial regions had a similar frequency of normal and degenerated menisci (chi-square $p=0.24$), compared to anterior regions, both the body ($p=0.0004$) and posterior ($p=0.0008$) regions had a greater frequency of degenerated samples.

Mean and standard deviation of SE T2 values (Fig. 4A) for normal, degenerated, and torn menisci were 27.7 ± 9.5 ms, 25.9 ± 7.0 ms, and 35.7 ± 10.4 ms, respectively. Mean UTE T2* values (Fig. 4B) of normal, degenerated, and torn menisci were 3.6 ± 1.3 ms, 7.4 ± 2.5 ms, and 9.8 ± 5.7 ms, respectively. Using ANOVA, UTE T2* mean relaxation times showed overall significant differences between the groups (ANOVA $p < 0.0001$; power = 0.99), as well as pairwise differences between

normal and degenerated menisci ($p < 0.0001$) and between normal and torn menisci ($p = 0.0002$). In contrast, no significant differences in mean SE T2 values were observed between groups ($p = 0.17$; power = 0.33). Regional variation (in pooled samples regardless of pathology) showed no significant difference in SE T2 ($p = 0.5$) or UTE T2* values ($p = 0.08$). Two-way ANOVA could not be performed due to incomplete distribution of pathology in the three anatomic regions.

Histology images (Fig. 5A) showed good visual correspondence with UTE MR images (Fig. 5B) while additionally revealing micro-structural alterations. In terms of histologic grades, we found significant differences in several individual sub-scores as well as in the total score between groups (Fig. 5C). We found that the surface integrity of the inner rim (Fig. 6A, B, C) was significantly worse for torn samples compared to all others (each $p < 0.05$), while the fiber organization (Fig. 6D, E, F) of degenerated samples were worse ($p < 0.01$) compared to the normal samples. However, there was no statistically significant difference between the groups in the histology total score (all $p > 0.08$).

We found no correlation between SE T2 values and histology total scores (Fig. 7A), with a $R_s^2 = 0.05$ and $p = 0.09$. In contrast, between UTE T2* and histology total scores (Fig. 7B), we found a statistically significant ($p = 0.008$) but weak positive correlation with a $R_s^2 = 0.13$. When correlated vs. histology sub-scores, we found a significant ($p = 0.002$), weak, and positive correlation ($R_s^2 = 0.18$) between UTE T2* and fiber organization, and a nearly significant weak positive correlation vs. surface integrity of the inner rim ($p = 0.054$, $R_s^2 = 0.07$). All other correlations with sub-scores were not statistically significant.

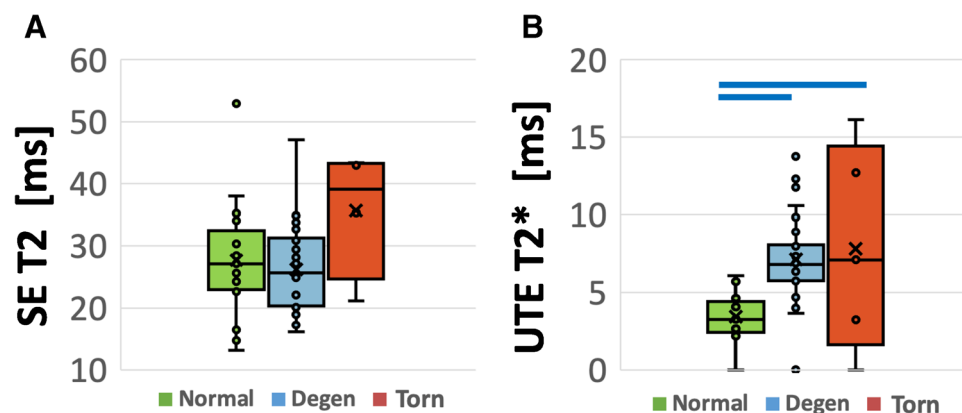

Fig. 4 Box plots of SE T2 (A) and UTE T2* (B) relaxation times in each experimental group, indicating data points (o), 1st to 3rd quartile (box), the minimum to maximum value (vertical bar), the median value (horizontal line within the box), and the mean value (x). While no significant differences were observed between groups (all $p > 0.14$)

for SE T2 values (A), significant differences between normal and degenerated ($p < 0.0001$), and normal vs. torn ($p < 0.0002$) samples were found for the UTE T2* values (B). Blue horizontal bars on top of the plots indicate significant differences with $p < 0.0002$

Fig. 5 Representative Saf-O and fast green–stained histologic (A) and UTE MR (B) images of normal, degenerated, and torn samples, showing a good correspondence in gross morphology. (C) Box plot of histology scores show a general trend of elevated scores from normal to degenerated to torn samples, with notably increased sub-scores of inner rim surface irregularity and fiber organization, indicated by blue horizontal bars (each $p < 0.05$)

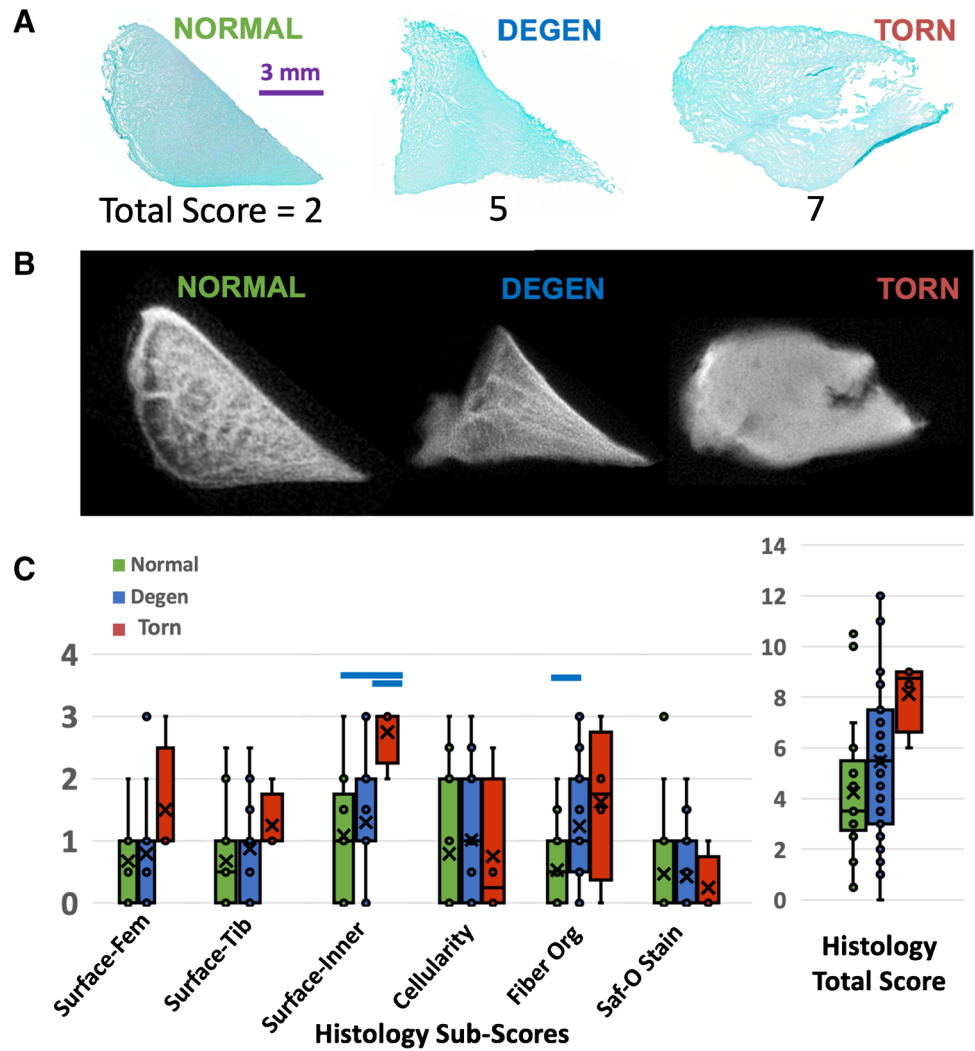

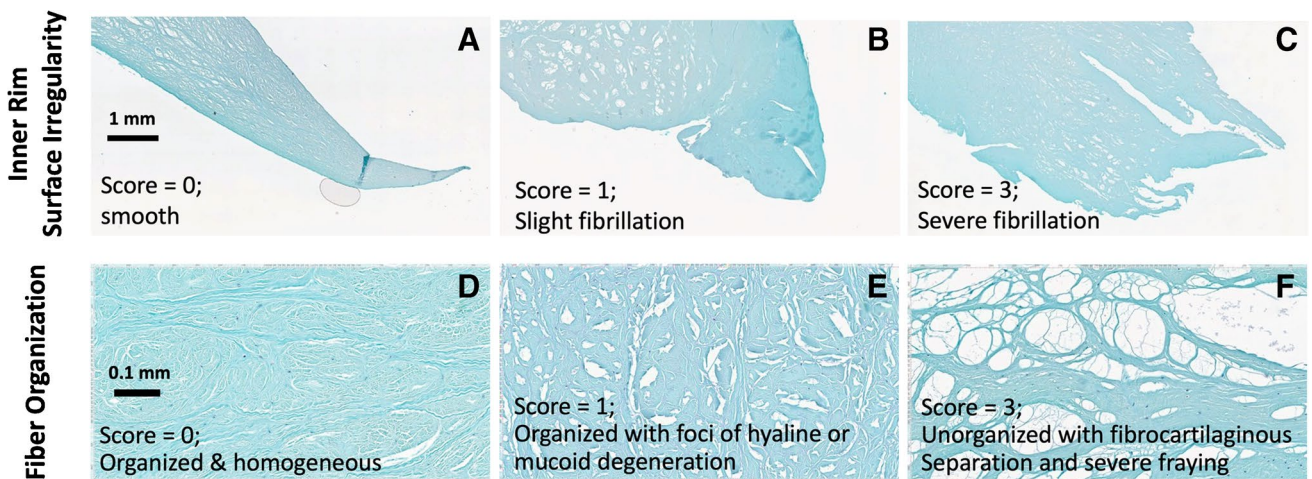

Fig. 6 Examples of micrographs used for inner rim surface irregularity (A, B, C) and fiber organization (D, E, F) histology scoring

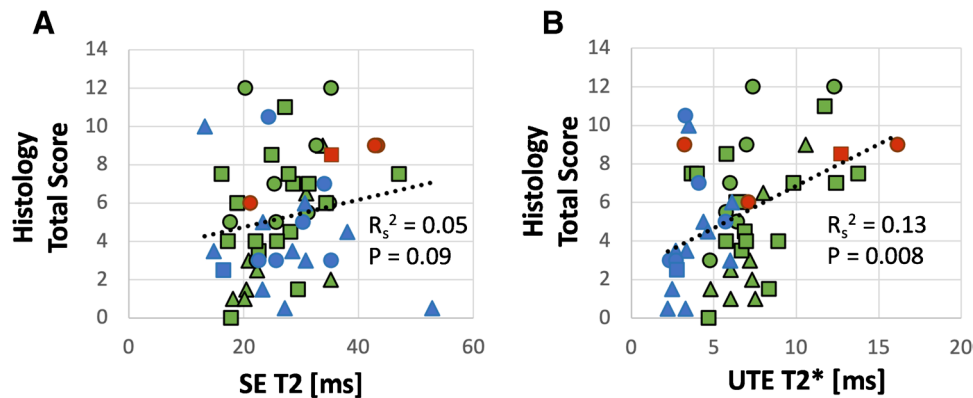

Fig. 7 Correlation between histology total score and SE T2 (A) or UTE T2* (B) relaxation times. Symbols indicate the anatomic region where the sample was harvested: triangle=anterior horn, circle=body, square=posterior horn. Colors indicate meniscal pathol-

ogy: green=normal, blue=degenerated, and red=torn. When all data points were pooled for correlation, while there was no correlation between SE T2 and histology score (A), UTE T2* correlation (B) was positive and weak

Discussion

In this study, quantitative MRI using SE T2 and UTE T2* techniques was used to evaluate cadaveric human menisci with modified arthroscopic classification of pathology and compared against histology. Spin echo T2 (SE T2) relaxation times of the meniscus were unable to distinguish normal from (intrasubstance) degenerated or torn menisci. These results conflict with a previous work by Rauscher et al., which demonstrated increased meniscal T2 values in patients with clinically mild or severe OA compared to that in healthy controls [13]. Similar findings were shown in a subsequent study that found elevated T2 values in patients with meniscal tears compared to patients without tears, as determined by morphologic MRI [14]. We suspect that our discrepant results are attributable to several confounding factors. First, our tissue donors were of old age (average 79 years), which could have led to high sample variability and overall loss of tissue integrity even in relatively normal samples, reducing the difference in SE T2 values between the experimental groups. Secondly, our degenerated samples often had focal intrasubstance degeneration, but our analysis was performed using a global region of interest. This may have reduced the sensitivity of T2 measurement to the focal pathology. Thirdly, it is possible that our samples had changes in short T2 components that were inadequately quantified using the Carr-Purcell-Meiboom-Gill (CPMG) technique. This sequence uses a relatively long minimum TE (14 ms in this study) and long TE spacing (> 10 ms), which can result in suboptimal sampling of the T2 decay curve. Other T2 quantification techniques, such as gradient echo with magnetization preparation [32] and double-echo steady-state [33] techniques, may be more sensitive to changes in short T2 components. These sequences take advantage of a shorter minimum

TE (2 to 4 ms) and shorter TE spacing. In particular, both of the aforementioned studies [13, 14] that correlated T2 values with meniscal injury employed SPGR sequences combined with nonselective T2 preparation. Despite all of these observations, when meniscal degeneration without tearing has been compared to normal menisci, a previous work has been unsuccessful in differentiating these entities using T2 mapping [14]. Meniscal quantification using UTE T2* technique has therefore been an area of active interest.

In contrast to SE T2, our UTE T2* relaxation times were able to distinguish normal from both degenerated and torn menisci. These results are consistent with previous studies, which found UTE T2* mapping capable of detecting subclinical meniscal degeneration in ACL-injured patients without meniscal tears compared to that in uninjured subjects [12, 22]. Given the complex collagen matrix of the meniscus, it is composed of approximately half bound and half free water pools that result in multicomponent transverse relaxation of magnetization [34]. UTE T2*, as calculated from a mono-exponential fit in this study, therefore represented a combination of both short and long T2* decay components. Histologic analyses have showed that osteoarthritic menisci are characterized by collagen loss and disorganization [35]. Consequently, changes related to collagen breakdown and its bound water fraction were likely responsible for increased UTE T2* relaxation times in degenerated and torn specimens. This premise is supported by a recent analysis by Juras et al., which showed higher sensitivity and specificity for meniscal lesions using the short component of T2* compared to the mono-exponentially calculated T2* [36]. Our UTE T2* results also stress the limitation of our CPMG protocol, which likely only effectively evaluated longer T2 components and therefore was insensitive to structural alterations in the meniscus.

Histology results further supported higher sensitivity of UTE T2* technique to meniscal pathology compared to SE T2. We found that, while the histology sub-scores generally worsened from normal-to-degenerated-to-torn menisci, the most marked changes were in the collagen fiber organization (Fig. 5C). Fiber organization was normal and homogeneous (Fig. 6D) in majority of the normal samples but became more disorganized with foci or bands of hyaline or mucoid degeneration (Fig. 6E), along with fraying (Fig. 6F), in degenerated and torn samples. These alterations corresponded with marked increases in UTE T2* values. These results are in line with a past study by Nebelung et al. [25] who also found markedly increased UTE T2* values in menisci with high histologic grades in samples retrieved from total knee surgery.

Potential clinical applications of quantitative MRI of the meniscus have focused on the post-operative knee. For example, Chu et al. demonstrated normalization of elevated UTE T2* values in intact menisci two years following ACL reconstruction [22]. The relationship of UTE T2* and meniscal healing was further investigated in a preliminary study evaluating patients 6-months and 12-months post-meniscal surgery, although no correlation with morphologic MRI was found [23]. Additional work is needed to determine whether these measurements can possibly serve as biomarkers for treatment efficacy and help guide the course of post-operative patients. While the results of this demonstrated that lower UTE T2* values (~less than 5 ms) were generally indicative of healthier menisci, it is premature to guide clinical decisions, without further examination of how the T2* values change with acquisition resolution and different imaging planes affected by the magic angle effect.

There are several limitations to this study. First, our study specimens were obtained from cadaveric donors. While this may have affected tissue hydration, it would be expected to have a negligible effect on comparative results as it would impact all specimens. Samples were previously frozen, which is known to impact tissue microstructure through enlargement of collagen fibrils [37], though its effect on quantitative MR properties is uncertain. Further specimen preparation using a perfluorocarbon submersion may have also influenced tissue signal; however, this suspension has been shown to have no significant effect on T2 and T2* values [38]. Second, ROIs of the entire meniscus sample were measured, when it is known that meniscal biochemical changes and quantitative MR relaxation times vary by meniscal zone [35, 39–41] or occur focally. Although not used in this study, pixel maps of MR properties would be useful for detecting zonal or focal alterations. Considering the zonal/focal variation could provide additional sensitivity for quantitative analyses, as pathologic changes may initiate focally then spread to adjacent regions. Third, there were very few torn menisci found in our pool of samples, which

limited our assessment for regional differences in this group. Lastly, in order to minimize magic angle effects, menisci were non-physiologically oriented with circumferential fibers parallel to B_0 . As a result, absolute relaxation times are not generalizable. However, all specimens underwent a constant experimental procedure, and therefore, the relationships between measured values are expected to remain valid.

In conclusion, UTE T2* values were found to distinguish normal from both degenerated and torn menisci and correlated significantly with histopathology. This noninvasive technique may provide an advantage over arthroscopy, which is limited to the examination of meniscal surface areas. Detection of intrasubstance meniscal abnormality may ultimately allow for improved monitoring of disease as well as earlier non-operative treatment.

Acknowledgment The authors thank Nirusha Abeydeera for her contribution on histologic work, and Reni Biswas for her contribution with sample preparation and MR imaging. This work was supported by grants from the National Institute of Arthritis and Musculoskeletal and Skin Diseases of the National Institutes of Health in support of Dr. Christine B. Chung (Grant Number R01 AR064321) and Dr. Won C. Bae (Grant Number R01 AR066622). Additional support included Award Number 5I01CX000625 (Project ID: 1161961) from the Clinical Science Research & Development of the VA Office of Research and Development in support of Dr. Christine B. Chung. The contents of this paper are solely the responsibility of the authors and do not necessarily represent the official views of the National Institutes of Health or Veterans Affairs.

Declarations

Conflict of interest The authors declare no competing interests.

Open Access This article is licensed under a Creative Commons Attribution 4.0 International License, which permits use, sharing, adaptation, distribution and reproduction in any medium or format, as long as you give appropriate credit to the original author(s) and the source, provide a link to the Creative Commons licence, and indicate if changes were made. The images or other third party material in this article are included in the article's Creative Commons licence, unless indicated otherwise in a credit line to the material. If material is not included in the article's Creative Commons licence and your intended use is not permitted by statutory regulation or exceeds the permitted use, you will need to obtain permission directly from the copyright holder. To view a copy of this licence, visit <http://creativecommons.org/licenses/by/4.0/>.

References

1. Makris EA, Hadidi P, Athanasiou KA. The knee meniscus: structure-function, pathophysiology, current repair techniques, and prospects for regeneration. *Biomaterials*. 2011;32(30):7411–31.
2. Bhattacharyya T, Gale D, Dewire P, Totterman S, Gale ME, McLaughlin S, et al. The clinical importance of meniscal tears demonstrated by magnetic resonance imaging in osteoarthritis of the knee. *J Bone Joint Surg Am*. 2003;85(1):4–9.
3. Berthiaume MJ, Raynauld JP, Martel-Pelletier J, Labonte F, Beaudoin G, Bloch DA, et al. Meniscal tear and extrusion are strongly

- associated with progression of symptomatic knee osteoarthritis as assessed by quantitative magnetic resonance imaging. *Ann Rheum Dis.* 2005;64(4):556–63.
4. Hunter DJ, Zhang YQ, Niu JB, Tu X, Amin S, Clancy M, et al. The association of meniscal pathologic changes with cartilage loss in symptomatic knee osteoarthritis. *Arthritis Rheum.* 2006;54(3):795–801.
 5. Ding C, Martel-Pelletier J, Pelletier JP, Abram F, Raynauld JP, Cicuttini F, et al. Meniscal tear as an osteoarthritis risk factor in a largely non-osteoarthritic cohort: a cross-sectional study. *J Rheumatol.* 2007;34(4):776–84.
 6. Englund M, Guermazi A, Gale D, Hunter DJ, Aliabadi P, Clancy M, et al. Incidental meniscal findings on knee MRI in middle-aged and elderly persons. *N Engl J Med.* 2008;359(11):1108–15.
 7. Roemer FW, Guermazi A, Hunter DJ, Niu J, Zhang Y, Englund M, et al. The association of meniscal damage with joint effusion in persons without radiographic osteoarthritis: the Framingham and MOST osteoarthritis studies. *Osteoarthritis Cartilage.* 2009;17(6):748–53.
 8. Crema MD, Guermazi A, Li L, Nogueira-Barbosa MH, Marra MD, Roemer FW, et al. The association of prevalent medial meniscal pathology with cartilage loss in the medial tibiofemoral compartment over a 2-year period. *Osteoarthritis Cartilage.* 2010;18(3):336–43.
 9. Salata MJ, Gibbs AE, Sekiya JK. A systematic review of clinical outcomes in patients undergoing meniscectomy. *Am J Sports Med.* 2010;38(9):1907–16.
 10. Blackmon GB, Major NM, Helms CA. Comparison of fast spin-echo versus conventional spin-echo MRI for evaluating meniscal tears. *AJR Am J Roentgenol.* 2005;184(6):1740–3.
 11. Tarhan NC, Chung CB, Mohana-Borges AV, Hughes T, Resnick D. Meniscal tears: role of axial MRI alone and in combination with other imaging planes. *AJR Am J Roentgenol.* 2004;183(1):9–15.
 12. Williams A, Qian Y, Golla S, Chu CR. UTE-T2* mapping detects sub-clinical meniscus injury after anterior cruciate ligament tear. *Osteoarthritis Cartilage.* 2012;20(6):486–94.
 13. Rauscher I, Stahl R, Cheng J, Li X, Huber MB, Luke A, et al. Meniscal measurements of T1rho and T2 at MR imaging in healthy subjects and patients with osteoarthritis. *Radiology.* 2008;249(2):591–600.
 14. Zarins ZA, Bolbos RI, Pialat JB, Link TM, Li X, Souza RB, et al. Cartilage and meniscus assessment using T1rho and T2 measurements in healthy subjects and patients with osteoarthritis. *Osteoarthritis Cartilage.* 2010;18(11):1408–16.
 15. Nieminen MT, Toyras J, Rieppo J, Hakumaki JM, Silvennoinen J, Helminen HJ, et al. Quantitative MR microscopy of enzymatically degraded articular cartilage. *Magn Reson Med.* 2000;43(5):676–81.
 16. Lusse S, Claassen H, Gehrke T, Hassenpflug J, Schunke M, Heller M, et al. Evaluation of water content by spatially resolved transverse relaxation times of human articular cartilage. *Magn Reson Imaging.* 2000;18(4):423–30.
 17. Akella SV, Regatte RR, Gougoutas AJ, Borthakur A, Shapiro EM, Kneeland JB, et al. Proteoglycan-induced changes in T1rho-relaxation of articular cartilage at 4T. *Magn Reson Med.* 2001;46(3):419–23.
 18. Regatte RR, Akella SV, Borthakur A, Kneeland JB, Reddy R. In vivo proton MR three-dimensional T1rho mapping of human articular cartilage: initial experience. *Radiology.* 2003;229(1):269–74.
 19. Duvvuri U, Reddy R, Patel SD, Kaufman JH, Kneeland JB, Leigh JS. T1rho-relaxation in articular cartilage: effects of enzymatic degradation. *Magn Reson Med.* 1997;38(6):863–7.
 20. Chang EY, Du J, Chung CB. UTE imaging in the musculoskeletal system. *J Magn Reson Imaging.* 2015;41(4):870–83.
 21. Du J, Carl M, Diaz E, Takahashi A, Han E, Szeverenyi NM, et al. Ultrashort TE T1rho (UTE T1rho) imaging of the Achilles tendon and meniscus. *Magn Reson Med.* 2010;64(3):834–42.
 22. Chu CR, Williams AA, West RV, Qian Y, Fu FH, Do BH, et al. Quantitative magnetic resonance imaging UTE-T2* mapping of cartilage and meniscus healing after anatomic anterior cruciate ligament reconstruction. *Am J Sports Med.* 2014;42(8):1847–56.
 23. Sneag DB, Shah P, Koff MF, Lim WY, Rodeo SA, Potter HG. Quantitative ultrashort echo time magnetic resonance imaging evaluation of postoperative menisci: a pilot study. *HSS J.* 2015;11(2):123–9.
 24. Eijgenraam SM, Bovendeert FAT, Verschueren J, van Tiel J, Bastiaansen-Jenniskens YM, Wesdorp MA, et al. T2 mapping of the meniscus is a biomarker for early osteoarthritis. *Eur Radiol.* 2019;29(10):5664–72.
 25. Nebelung S, Tingart M, Pufe T, Kuhl C, Jahr H, Truhn D. Ex vivo quantitative multiparametric MRI mapping of human meniscus degeneration. *Skeletal Radiol.* 2016;45(12):1649–60.
 26. Dorfmann H, Juan LH, Bonvarlet JP, Boyer T. Arthroscopy of degenerative lesions of the internal meniscus Classification and treatment. *Rev Rhum Mal Osteoartic.* 1987;54(4):303–10.
 27. Rosenberg L. Chemical basis for the histological use of safranin O in the study of articular cartilage. *J Bone Joint Surg Am.* 1971;53(1):69–82.
 28. Shepard N, Mitchell N. The localization of proteoglycan by light and electron microscopy using safranin O A study of epiphyseal cartilage. *J Ultrastruct Res.* 1976;54(3):451–60.
 29. Pauli C, Grogan SP, Patil S, Otsuki S, Hasegawa A, Koziol J, et al. Macroscopic and histopathologic analysis of human knee menisci in aging and osteoarthritis. *Osteoarthritis Cartilage.* 2011;19(9):1132–41.
 30. Faul F, Erdfelder E, Lang AG, Buchner A. G*Power 3: a flexible statistical power analysis program for the social, behavioral, and biomedical sciences. *Behav Res Methods.* 2007;39(2):175–91.
 31. Theodorsson-Norheim E. Kruskal-Wallis test: BASIC computer program to perform nonparametric one-way analysis of variance and multiple comparisons on ranks of several independent samples. *Comput Methods Programs Biomed.* 1986;23(1):57–62.
 32. Rauscher I, Bender B, Grozinger G, Luz O, Pohmann R, Erb M, et al. Assessment of T1, T1rho, and T2 values of the ulnocarpal disc in healthy subjects at 3 tesla. *Magn Reson Imaging.* 2014;32(9):1085–90.
 33. Heule R, Ganter C, Bieri O. Rapid estimation of cartilage T2 with reduced T1 sensitivity using double echo steady state imaging. *Magn Reson Med.* 2014;71(3):1137–43.
 34. Diaz E, Chung CB, Bae WC, Statum S, Znamirovski R, Bydder GM, et al. Ultrashort echo time spectroscopic imaging (UTESI): an efficient method for quantifying bound and free water. *NMR Biomed.* 2012;25(1):161–8.
 35. Sun Y, Mauerhan DR, Kneisl JS, James Norton H, Zinchenko N, Ingram J, et al. Histological examination of collagen and proteoglycan changes in osteoarthritic menisci. *Open Rheumatol J.* 2012;6:24–32.
 36. Juras V, Apprich S, Zbyn S, Zak L, Deligianni X, Szomolanyi P, et al. Quantitative MRI analysis of menisci using biexponential T2* fitting with a variable echo time sequence. *Magn Reson Med.* 2014;71(3):1015–23.
 37. Gelber PE, Gonzalez G, Lloreta JL, Reina F, Caceres E, Monllau JC. Freezing causes changes in the meniscus collagen net: a new ultrastructural meniscus disarray scale. *Knee surgery, sports traumatology, arthroscopy : official journal of the ESSKA.* 2008;16(4):353–9.
 38. Chang EY, Du J, Bae WC, Statum S, Chung CB. Effects of Achilles tendon immersion in saline and perfluorochemicals on T2 and T2*. *J Magn Reson Imaging.* 2014;40(2):496–500.
 39. Gatehouse PD, Thomas RW, Robson MD, Hamilton G, Herlihy AH, Bydder GM. Magnetic resonance imaging of the knee with ultrashort TE pulse sequences. *Magn Reson Imaging.* 2004;22(8):1061–7.
 40. Son M, Goodman SB, Chen W, Hargreaves BA, Gold GE, Levenston ME. Regional variation in T1rho and T2 times in osteoarthritic

- human menisci: correlation with mechanical properties and matrix composition. *Osteoarthritis Cartilage*. 2013;21(6):796–805.
41. Tsai PH, Chou MC, Lee HS, Lee CH, Chung HW, Chang YC, et al. MR T2 values of the knee menisci in the healthy young population: zonal and sex differences. *Osteoarthritis Cartilage*. 2009;17(8):988–94.

Publisher's note Springer Nature remains neutral with regard to jurisdictional claims in published maps and institutional affiliations.