

UCLA

UCLA Previously Published Works

Title

FDG-PET/CT Imaging Predicts Histopathologic Treatment Responses after Neoadjuvant Therapy in Adult Primary Bone Sarcomas.

Permalink

<https://escholarship.org/uc/item/5md0n2ch>

Authors

Benz, Matthias R
Czernin, Johannes
Tap, William D
et al.

Publication Date

2010

DOI

10.1155/2010/143540

Peer reviewed

Clinical Study

FDG-PET/CT Imaging Predicts Histopathologic Treatment Responses after Neoadjuvant Therapy in Adult Primary Bone Sarcomas

Matthias R. Benz,¹ Johannes Czernin,¹ William D. Tap,² Jeffrey J. Eckardt,³ Leanne L. Seeger,⁴ Martin S. Allen-Auerbach,¹ Sarah M. Dry,⁵ Michael E. Phelps,¹ Wolfgang A. Weber,⁶ and Fritz C. Eilber^{1,7}

¹ Ahmanson Biological Imaging Division, Department of Molecular and Medical Pharmacology, David Geffen School of Medicine, University of California Los Angeles, Los Angeles, CA 90095-1782, USA

² Division of Medical Oncology, David Geffen School of Medicine, University of California Los Angeles, Los Angeles, CA 90095-1782, USA

³ Department of Orthopedic Oncology, David Geffen School of Medicine, University of California Los Angeles, Los Angeles, CA 90095-1782, USA

⁴ Department of Radiology, David Geffen School of Medicine, University of California Los Angeles, Los Angeles, CA 90095-1782, USA

⁵ Department of Pathology, David Geffen School of Medicine, University of California Los Angeles, Los Angeles, CA 90095-1782, USA

⁶ Abteilung Nuklearmedizin, University of Freiburg, 79106 Freiburg, Germany

⁷ Division of Surgical Oncology, David Geffen School of Medicine, University of California Los Angeles, Los Angeles, CA 90095-1782, USA

Correspondence should be addressed to Johannes Czernin, jczernin@mednet.ucla.edu

Received 2 September 2009; Revised 18 December 2009; Accepted 8 February 2010

Academic Editor: Marcus Schlemmer

Copyright © 2010 Matthias R. Benz et al. This is an open access article distributed under the Creative Commons Attribution License, which permits unrestricted use, distribution, and reproduction in any medium, provided the original work is properly cited.

Purpose. The aim of this study was to prospectively evaluate whether FDG-PET allows an accurate assessment of histopathologic response to neoadjuvant treatment in adult patients with primary bone sarcomas. **Methods.** Twelve consecutive patients with resectable, primary high grade bone sarcomas were enrolled prospectively. FDG-PET/CT imaging was performed prior to the initiation and after completion of neoadjuvant treatment. Imaging findings were correlated with histopathologic response. **Results.** Histopathologic responders showed significantly more pronounced decreases in tumor FDG-SUVmax from baseline to late follow up than non-responders ($64 \pm 19\%$ versus $29 \pm 30\%$, resp.; $P = .03$). Using a 60% decrease in tumor FDG-uptake as a threshold for metabolic response correctly classified 3 of 4 histopathologic responders and 7 of 8 histopathologic non-responders as metabolic responders and non-responders, respectively (sensitivity, 75%; specificity, 88%). **Conclusion.** These results suggest that changes in FDG-SUVmax at the end of neoadjuvant treatment can identify histopathologic responders and non-responders in adult primary bone sarcoma patients.

1. Introduction

Positron emission tomography (PET) with the glucose analog [¹⁸F]fluorodeoxyglucose (¹⁸F-FDG) can be used to diagnose [1], grade [2], stage [3, 4], and to assess treatment response [5–7] in soft tissue and bone sarcomas. We have recently reported that treatment monitoring with FDG-PET in patients with soft tissue sarcoma provides

accurate response information (as determined by %-necrosis in excised tumors) after the initial cycle [5] and after completion [8] of neoadjuvant therapy when thresholds of 35% and 60% reductions in tumor FDG SUV were applied.

Histopathologic response to neoadjuvant therapy is a well established and significant prognostic factor for disease-free and overall survival in patients with bone sarcomas [9, 10]. Bone sarcomas tend to have higher response

rates to neoadjuvant treatment than soft tissue sarcomas with 5-year disease-free survival rates of 60%–75% [11]. In agreement with previous observations in patients with soft tissue sarcomas [8], a study in bone sarcomas has suggested that a reduction of tumor metabolic activity by more than 60% at the end of treatment accurately predicts histopathologic tumor response [7]. For the current study we tested whether applying this threshold of 60% reduction in tumor FDG SUVmax after completion of therapy in a prospectively enrolled study group yielded reliable histopathologic response predictions in patients with bone sarcomas.

2. Material and Methods

2.1. Patients and Study Design. From February 2005 to November 2007, twelve adult patients with resectable high-grade bone sarcomas were prospectively enrolled in this study. Participants underwent a pretreatment (baseline) PET/CT scan and a followup scan after the completion of neoadjuvant therapy. The study population consisted of 7 females and 5 males with a mean age of 31.6 ± 15.0 years (range, 18–61 years). All patients presented with primary, nonmetastatic disease at the time of the first PET/CT scan.

The study group consisted of six patients with osteosarcoma (50%), 3 with Ewing's sarcoma (25%), 2 with dedifferentiated chondrosarcoma (17%), and 1 with a malignant giant cell tumor of the bone (8%).

A baseline FDG-PET/CT scan was performed prior to the initiation of neoadjuvant therapy after a mean interval of 6.1 ± 5.2 days (range, 1–15). A followup scan after completion of neoadjuvant treatment was performed in all patients after a mean interval of 15.3 ± 7.6 days (range, 3–24 days) prior to surgical resection. The study design is depicted in Figure 1.

All participants gave written informed consent after the details of the study were explained by a study physician. The study was approved by the UCLA Institutional Review Board.

2.2. Neoadjuvant Therapy. The neoadjuvant treatments varied with the bone sarcoma subtype. Patients with Ewing's sarcoma were treated with alternating cycles of VAC (vincristine, adriamycin, cytoxan) and IE (ifosfamide, etoposide) [11]. Patients underwent 4 cycles (2 VAC and 2 IE) prior to surgical resection. Patients with osteosarcoma underwent treatment protocols that utilized a 3-drug regimen in the neoadjuvant setting. This consisted of two cycles of chemotherapy. Each cycle consisted of doxorubicin (75 mg/m^2) and cisplatin (100 mg/m^2) followed by two doses of high-dose methotrexate (12 grams/m^2) with leucovorin rescue. If age or performance status prevented the use of methotrexate, two cycles of doxorubicin and cisplatin were given prior to resection. Patients with the malignant giant cell tumor and the dedifferentiated chondrosarcomas received ifosfamide and doxorubicin-based chemotherapy. Five of 12 patients (42%) received additional neoadjuvant external beam radiation.

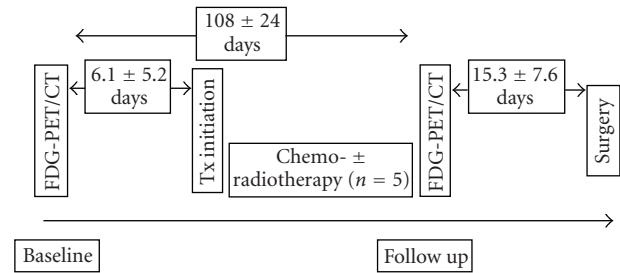

FIGURE 1: Study design.

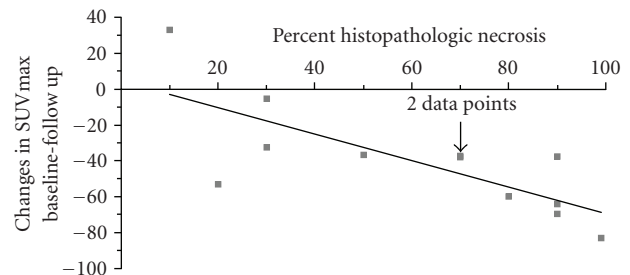

FIGURE 2: Changes in SUVmax from baseline to late followup are significantly correlated with percent of histopathologic necrosis in the excised tumor tissue (Pearson Correlation Coefficient = -0.75 ; $P = .005$).

2.3. PET/CT Image Acquisition and Reconstruction. PET/CT studies were performed using a hybrid device consisting of a PET scanner with LSO detectors (ECAT ACCEL) and a dual detector helical CT scanner (Siemens Biograph Duo PET/CT scanner).

To standardize imaging conditions and to assure that elevated blood glucose levels would not affect FDG uptake measurements, patients were instructed to fast for at least 6 hours prior to FDG-PET/CT imaging. Blood glucose was measured before the injection of FDG (mean: $96 \pm 16 \text{ mg/dL}$; range: 78–141 mg/dL).

The CT acquisition parameters were: 130 kVp, 120 mAs, 1 second rotation, and 4 mm slice collimation, 8-mm/s bed speed. The CT portion of the study was performed with the administration of intra-venous contrast (Omnipaque, Novaplu) in 11 patients at baseline and 8 patients at followup. In addition, 12 patients received oral contrast at baseline and 11 patients at followup, respectively.

Approximately sixty minutes before image acquisition patients were injected intravenously with 0.21 mCi/kg of ^{18}F -FDG. Depending on the patient's body weight PET emission scan duration per bed position varied between 1 to 5 minutes as previously described [12, 13]. Care was taken to assure a similar time interval from injection of FDG to the start of imaging for baseline and followup studies.

The CT images were reconstructed using conventional filtered back-projection, at 3.4 mm axial intervals to match the slice separation of the PET data.

PET images were reconstructed using iterative algorithms (OSEM two iterations, eight subsets). To correct for photon

attenuation a previously published CT-based algorithm was applied [14].

2.4. Image Analysis. The Mirada workstation (REVEALMVS; CTI Mirada Solutions) was used to view PET and CT images and to measure tumor FDG uptake. All FDG images were analyzed by one observer who was blinded to histopathologic treatment response. The single maximum pixel value within the slice with the highest radioactivity concentration was detected on baseline and followup scans as previously described [15]. The maximum standardized uptake value (SUVmax) was calculated by dividing the activity in that pixel by the administered dose normalized to patient body weight (g/mL). One radiologist blinded to PET and histopathological response data measured tumor diameters on baseline and followup CT images.

2.5. Metabolic Response Criteria. As previously reported, a reduction in tumor SUV by $\geq 60\%$ after the course of neoadjuvant treatment accurately predicts histopathologic tumor response in sarcomas [7, 8]. We therefore applied this threshold prospectively in the current study population.

2.6. Reference Standard. Following excision, a complete cross section of tumor was submitted in multiple cassettes for histopathologic evaluation. The fraction of tissue with treatment effect (necrosis and/or fibrosis) of the total tumor tissue served as reference standard. This is based on previous studies demonstrating that $>90\%$ treatment effect in excised tissue after neoadjuvant treatment is associated with favorable survival in bone sarcoma patients [9, 10].

2.7. Histopathology. Each sarcoma subtype showed characteristic histopathologic features, as described in standard texts. Pathologic diagnoses were made by a pathologist (S.D.) with expertise in sarcoma pathology who was blinded to PET data. Osteosarcomas consisted of malignant osteoblasts with associated malignant osteoid formation. Ewing's sarcomas showed sheets of small round blue cells with scant cytoplasm and strong CD99 membrane positivity. Dedifferentiated chondrosarcomas showed a biphasic pattern with foci of hyaline cartilage, with scattered atypical chondrocytes, admixed with a nonchondroid high-grade sarcoma. The malignant giant cell tumor showed a mixture of giant cells with pleomorphic nuclei and atypical mitoses and admixed ovoid stromal cells also with atypical nuclei and mitoses; an extensive panel of immunohistochemical stains in this case was all negative. A complete cross section of each resected tumor was submitted in multiple cassettes. Treatment effect, indicated by tumor necrosis and fibrosis, was evaluated in each case.

2.8. Statistical Analysis. Quantitative data are presented as mean \pm SD, median, and range. The Mann-Whitney test and the Wilcoxon signed rank test were used for unpaired and paired comparisons between quantitative parameters. The Pearson correlation was performed to correlate changes in SUVmax with percent of histopathologic necrosis in the

excised tumor. P values $< .05$ were considered statistically significant except for the bivariate correlation (correlation is significant at the 0.01 level). Statistical analyses were performed using SPSS software for Windows (version 14.0, SPSS Inc., Chicago, USA) and Statistica software for Windows (version V8.0StatSoft, Inc., Tulsa, USA).

3. Results

3.1. Changes in Tumor Diameter. Baseline and followup CT tumor size measurements are listed in Table 1.

Mean tumor size at baseline averaged 11.7 ± 5.1 cm (median, 10.1 cm; range, 6.5–22.1 cm) and 11.3 ± 4.9 cm (median, 9.5 cm; range, 6.5–21.8 cm) at followup. Tumor size did not change significantly during the course of treatment ($P = .37$).

3.2. Histopathologic Response. The necrotic fraction of the tumors averaged $61 \pm 31\%$ of the entire tumor volume (median, 70%, range, 10%–99%). Four of 12 patients (2 Ewing's sarcomas, 2 Osteosarcomas) exhibited $\geq 90\%$ treatment effect in the resected specimen and were therefore classified as histopathologic responders (33% response rate). Five patients (42%) exhibited $\leq 50\%$, and 3 patients (25%) between 50 and 90% treatment effect after neoadjuvant therapy. These patients were classified as histopathologic nonresponders.

3.3. Changes in Tumor Size and Histopathologic Response. Tumor size changes in response to treatment were small and did not differ significantly among histopathologic responders ($n = 4$) and nonresponders ($n = 8$) ($-1 \pm 4\%$ versus $4 \pm 9\%$; $P = .16$) (Figure 3).

3.4. Changes in Tumor FDG Uptake. Baseline and followup SUVmax measurements are listed in Table 1. SUVmax decreased by $40 \pm 31\%$ from 8.1 ± 4.1 g/mL at baseline to 4.5 ± 2.7 g/mL at late followup ($P = .006$). Tumor SUVmax and changes in SUVmax did not differ significantly among the sarcoma subtypes ($P = \text{NS}$).

3.5. Changes in FDG Uptake and Histopathologic Response. Histopathologic responders showed significantly more pronounced decreases in tumor FDG uptake from baseline to late followup compared to nonresponders ($64 \pm 19\%$ versus $29 \pm 30\%$; $P = .03$). Changes in SUVmax in response to treatment were significantly correlated with percent necrosis in the excised tumor (Pearson Correlation Coefficient = -0.75 ; $P = .005$; Figure 2).

A 60% decrease in SUVmax from baseline to late followup as threshold criterion correctly classified 3 of 4 histopathologic responders as metabolic responders (sensitivity, 75%) and 7 of 8 histopathologic nonresponders as metabolic nonresponders (specificity, 88%).

A single histopathologic responder and one histopathologic nonresponder were misclassified as metabolic nonresponder and responder, respectively (Figure 3; Table 2).

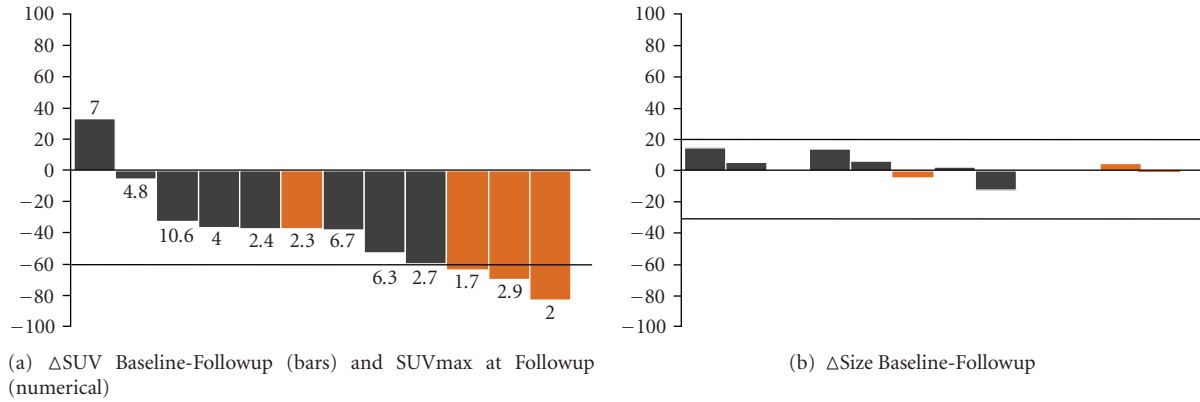

FIGURE 3: (a) SUVmax values (numerical) and changes in SUVmax (bars) after completion of neoadjuvant treatment for each patient. (b) depicts changes in tumor size from baseline to end of treatment. Histopathologic responders are illustrated in orange. Three of four histopathologic responders showed decreases in SUVmax by $\geq 60\%$ from baseline to followup scan. One histopathologic responder with a 38% decrease in FDG uptake from baseline to followup showed an SUVmax value after completion of neoadjuvant therapy of < 2.5 and was therefore correctly classified. Size changes in response to treatment were marginal.

TABLE 1: Patient characteristics and imaging findings.

| n | Subtypes | Location | Age | Sex | Baseline | | End of treatment | | Metabolic response (decrease $\geq 60\%$) | Necrosis |
|----|-------------------|------------|-----|-----|----------|------|------------------|------|---|----------|
| | | | | | SUVmax | Size | SUVmax | Size | | |
| 1 | Ewing's Sarcoma* | Femur | 22 | M | 12.2 | 22.1 | 2.0 | 21.8 | Yes | 99 |
| 2 | Ewing's Sarcoma* | Fibula | 19 | F | 4.7 | 7.8 | 1.7 | 7.8 | Yes | 90 |
| 3 | Osteosarcoma | Fibula | 23 | M | 3.6 | 6.8 | 2.3 | 6.5 | No | 90 |
| 4 | Osteosarcoma | Tibia | 58 | M | 9.7 | 8.5 | 2.9 | 8.8 | Yes | 90 |
| 5 | Ewing's Sarcoma* | Femur | 29 | M | 6.8 | 17.3 | 2.7 | 17.3 | Yes | 80 |
| 6 | Osteosarcoma | Femur | 31 | F | 10.8 | 15.0 | 6.7 | 15.3 | No | 70 |
| 7 | Osteosarcoma | Tibia | 18 | F | 3.9 | 11.2 | 2.4 | 11.9 | No | 70 |
| 8 | Giant Cell Tumor* | Iliac Wing | 44 | F | 6.4 | 9.3 | 4.0 | 10.5 | No | 50 |
| 9 | Osteosarcoma | Femur | 32 | F | 5.0 | 6.5 | 4.8 | 6.8 | No | 30 |
| 10 | Chondrosarcoma* | Humerus | 61 | M | 15.7 | 17.4 | 10.6 | # | No | 30 |
| 11 | Chondrosarcoma | Sternum | 19 | F | 13.5 | 10.9 | 6.3 | 9.5 | No | 20 |
| 12 | Osteosarcoma | Tibia | 23 | F | 5.3 | 7.1 | 7.0 | 8.2 | No | 10 |

* Patients received additional radiation therapy; # not measurable due to obliquity of bone.

4. Discussion

The current prospective study demonstrates that post-neoadjuvant treatment FDG-PET evaluations in adult patients with bone sarcomas identified histopathological treatment responders accurately when a prospective cut-off of $\geq 60\%$ reductions in SUVmax was applied.

The inability of changes in tumor size to distinguish treatment responders from nonresponders is not surprising and has been well established in bone sarcomas and various types of cancers [16]. Parameters assessed by conventional radiography such as tumor location, tumor size, radiographic appearance, margination, cortical destruction, and periosteal reaction are of limited use in assessing therapeutic responses [17].

As a prerequisite for monitoring of treatment effects most bone sarcomas exhibit markedly increased FDG-uptake with a mean baseline SUVmax of 8.1 ± 4.1 g/mL (range,

3.6 to 15.7 g/mL). This observation is in concordance with two previously published papers that describe mean SUVs of 9.6 and 7.9, respectively [3, 18]. Thus, it should be feasible to determine changes in FDG uptake in response to treatment and to use this information for predicting treatment responses. This has been reported in some earlier prospective and retrospective studies [7, 18–22]. Schulte et al. [7] observed in 27 patients with osteosarcoma that a decrease in FDG SUV tumor to background ratio from baseline to end of treatment by at least 60% detected histopathologic response with a sensitivity of 100% and a specificity of 80%.

In the current study we prospectively applied this previously reported threshold as a response criterion. A 60% threshold for a metabolic response correctly classified 7 of 8 histopathologic nonresponders as metabolic nonresponder (specificity, 88%) and 3 of 4 histopathological responders as metabolic responders (sensitivity, 75%). The single “false negative” response by PET occurred in the patient with

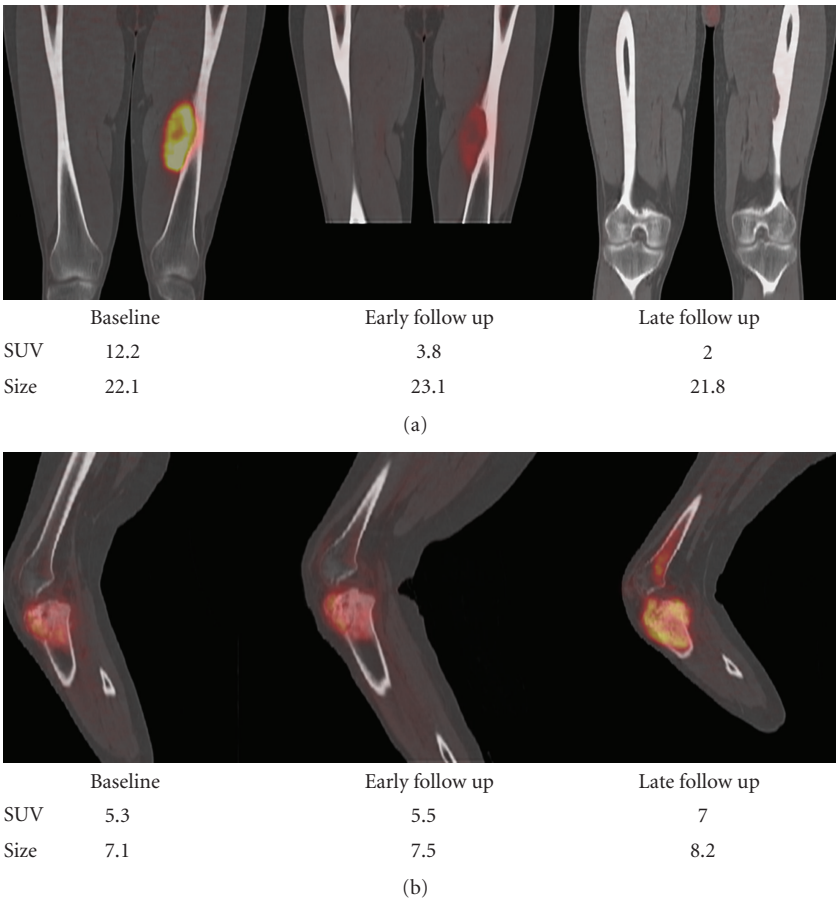

FIGURE 4: FDG-PET/CT at baseline, early followup, and after completion of neoadjuvant treatments in a histopathological responder (a) and a nonresponder (b).

TABLE 2: Correlation between histopathologic and metabolic response ($\geq 60\%$ decreases in SUVmax).

| Metabolic response | Histopathology | | |
|---|--------------------------------------|--------------------------------------|--|
| | Responder ($\geq 90\%$ necrosis) | Nonresponder ($< 90\%$ necrosis) | |
| Responder ($\geq 60\%$ decrease in SUVmax) | 3 | 1 | Positive predictive value 3/4 = 75% |
| Nonresponder ($< 60\%$ decrease in SUVmax) | 1 | 7 | Negative predictive value 7/8 = 88% |
| | Sensitivity 3/4 = 75% | Specificity 7/8 = 88% | Accuracy 10/12 = 83% |

the lowest baseline tumor FDG uptake of all study participants (SUVmax at baseline: 3.6 g/mL). In this patient SUVmax decreased from baseline to late followup by only 38%, to 2.3 g/mL. This false negative result is consistent with the notion that response assessments by FDG-PET are less reliable in tumors with lower FDG baseline uptake [23].

In a subgroup analysis that excluded patients with chondrosarcoma and giant cell tumor the sensitivity of FDG-PET in assessing histopathologic response was identical (sensitivity, 75%). However, excluding patients with those subtypes resulted in a decreased specificity (80% versus 88% resp.).

In a retrospective analysis of 36 patients with Ewing sarcoma family of tumors, Hawkins et al. [18] found that a decrease in SUV $\geq 50\%$ and an end of treatment SUVmax of < 2.5 g/mL detected histopathologic response with a sensitivity of 83% and 76%, respectively. Despite the superiority of changes in SUV in the detection of histopathologic responses, an end of treatment SUV of less than 2.5 g/mL was more predictive of progression free survival in their study. We therefore tested whether an end of treatment tumor SUVmax of < 2.5 could also identify treatment responders. This resulted in a sensitivity of 75% and a specificity of 88% for predicting tissue responses. However, the combination

of both response criteria (response: $\geq 60\%$ decrease in SUVmax or SUVmax at late followup < 2.5 ; nonresponse: $< 60\%$ decreases in SUVmax and SUVmax at late followup > 2.5) correctly identified all histopathological responder as metabolic responder (sensitivity, 100%) and 6 of 8 histopathologic nonresponder as metabolic nonresponder (specificity, 75%).

End of treatment evaluations has limited impact on patient management. We have previously shown that reductions in SUVmax by $\geq 35\%$ after the initial cycle of neoadjuvant treatment predicts histopathological responses in soft tissue [5] sarcomas. In another prospective study at our institution such early response assessments were obtained in 4 patients with bone sarcomas. A metabolic response of 35% correctly classified 1 of 1 histopathologic responder as metabolic responder and 2 of 3 histopathologic nonresponders as metabolic nonresponders (Figure 4). Future studies need to determine whether such early response predictions hold up in larger patient populations.

PET data can be analyzed semiquantitatively. This allows for a reliable definition of metabolic tumor activity before, during, and after neoadjuvant therapy. However, few studies have attempted to apply response criteria across institutions and study populations. The current study adds to a growing body of evidence established in sarcoma and other cancers that late reductions in SUV by $\geq 60\%$ can accurately predict responses to neoadjuvant therapy [7, 8, 24, 25].

Besides the evaluation of response/nonresponse by PET, new imaging modalities such as dynamic magnet resonance imaging [26] and new image analysis methods/response criteria [27] are currently under investigation for early response assessments in sarcoma patients. Previously published data suggest that a combination of changes in tumor density ($> 15\%$ change) and in modified tumor size ($> 10\%$) accurately detects early response in gastrointestinal stromal tumors (GIST) to Imatinib treatment [27]. Whether these imaging modalities or response criteria are superior over PET and the proposed definition of a metabolic response needs to be addressed in future studies.

The primary limitation of this study is the small study population. However, we felt that reporting this trial adds to growing body of literature that addresses the ability of FDG-PET/(CT) for monitoring treatment responses in sarcoma patients. Larger prospective studies are needed to confirm these data. Another limitation was the heterogeneity of the study population with regards to tumor histology and treatment regimens. However, we believe that any useful imaging test used for monitoring therapeutic interventions needs to be applied across disease subtypes and treatment approaches.

In conclusion, serial FDG-PET imaging accurately classified histopathologic response/nonresponse to neoadjuvant therapy in adult primary bone sarcomas. It is noteworthy that a combination of previously applied response criteria (reductions in SUVmax by $\geq 60\%$ and a posttreatment tumor SUVmax of < 2.5) provided the best response predictions. This information could now be applied prospectively to examine whether PET-guided therapeutic decisions affect survival of bone sarcoma patients.

Acknowledgments

This work was supported by the UCLA ICMIC (5 P50 CA086306) and the UCLA DOE (DE-FG02-06ER64249) grants.

References

- [1] R. E. Ferner, J. F. Golding, M. Smith, et al., "[18F]2-fluoro-2-deoxy-D-glucose positron emission tomography (FDG PET) as a diagnostic tool for neurofibromatosis 1 (NF1) associated malignant peripheral nerve sheath tumours (MPNSTs): a long-term clinical study," *Annals of Oncology*, vol. 19, no. 2, pp. 390–394, 2008.
- [2] A. L. Folpe, R. H. Lyles, J. T. Sprouse, E. U. Conrad III, and J. F. Eary, "(F-18) fluorodeoxyglucose positron emission tomography as a predictor of pathologic grade and other prognostic variables in bone and soft tissue sarcoma," *Clinical Cancer Research*, vol. 6, no. 4, pp. 1279–1287, 2000.
- [3] T. Völker, T. Denecke, I. Steffen, et al., "Positron emission tomography for staging of pediatric sarcoma patients: results of a prospective multicenter trial," *Journal of Clinical Oncology*, vol. 25, no. 34, pp. 5435–5441, 2007.
- [4] M. H. M. Schwarzbach, A. Dimitrakopoulou-Strauss, F. Willeke, et al., "Clinical value of [18-F] fluorodeoxyglucose positron emission tomography imaging in soft tissue sarcomas," *Annals of Surgery*, vol. 231, no. 3, pp. 380–386, 2000.
- [5] M. R. Benz, J. Czernin, M. S. Allen-Auerbach, et al., "FDG-PET/CT imaging predicts histopathologic treatment responses after the initial cycle of neoadjuvant chemotherapy in high-grade soft-tissue sarcomas," *Clinical Cancer Research*, vol. 15, no. 8, pp. 2856–2863, 2009.
- [6] S. M. Schuetze, B. P. Rubin, C. Vernon, et al., "Use of positron emission tomography in localized extremity soft tissue sarcoma treated with neoadjuvant chemotherapy," *Cancer*, vol. 103, no. 2, pp. 339–348, 2005.
- [7] M. Schulte, D. Brecht-Krauss, M. Werner, et al., "Evaluation of neoadjuvant therapy response of osteogenic sarcoma using FDG PET," *Journal of Nuclear Medicine*, vol. 40, no. 10, pp. 1637–1643, 1999.
- [8] V. Evilevitch, W. A. Weber, W. D. Tap, et al., "Reduction of glucose metabolic activity is more accurate than change in size at predicting histopathologic response to neoadjuvant therapy in high-grade soft-tissue sarcomas," *Clinical Cancer Research*, vol. 14, no. 3, pp. 715–720, 2008.
- [9] P. Picci, T. Bohling, G. Bacci, et al., "Chemotherapy-induced tumor necrosis as a prognostic factor in localized Ewing's sarcoma of the extremities," *Journal of Clinical Oncology*, vol. 15, no. 4, pp. 1553–1559, 1997.
- [10] M. Hudson, M. R. Jaffe, N. Jaffe, et al., "Pediatric osteosarcoma: therapeutic strategies, results, and prognostic factors derived from a 10-year experience," *Journal of Clinical Oncology*, vol. 8, no. 12, pp. 1988–1997, 1990.
- [11] H. E. Grier, M. D. Krailo, N. J. Tarbell, et al., "Addition of ifosfamide and etoposide to standard chemotherapy for Ewing's sarcoma and primitive neuroectodermal tumor of bone," *New England Journal of Medicine*, vol. 348, no. 8, pp. 694–701, 2003.
- [12] B. S. Halpern, M. Dahlbom, A. Quon, et al., "Impact of patient weight and emission scan duration on PET/CT image quality and lesion detectability," *Journal of Nuclear Medicine*, vol. 45, no. 5, pp. 797–801, 2004.

- [13] B. S. Halpern, M. Dahlbom, M. A. Auerbach, et al., "Optimizing imaging protocols for overweight and obese patients: a lutetium orthosilicate PET/CT study," *Journal of Nuclear Medicine*, vol. 46, no. 4, pp. 603–607, 2005.
- [14] P. E. Kinahan, D. W. Townsend, T. Beyer, and D. Sashin, "Attenuation correction for a combined 3D PET/CT scanner," *Medical Physics*, vol. 25, no. 10, pp. 2046–2063, 1998.
- [15] M. R. Benz, V. Evilevitch, M. S. Allen-Auerbach, et al., "Treatment monitoring by 18F-FDG PET/CT in patients with sarcomas: interobserver variability of quantitative parameters in treatment-induced changes in histopathologically responding and nonresponding tumors," *Journal of Nuclear Medicine*, vol. 49, no. 7, pp. 1038–1046, 2008.
- [16] W. A. Weber and H. Wieder, "Monitoring chemotherapy and radiotherapy of solid tumors," *European Journal of Nuclear Medicine and Molecular Imaging*, vol. 33, supplement 1, pp. S27–S37, 2006.
- [17] H. C. Holscher, J. Hermans, M. A. Nooy, A. H. Taminiau, P. C. Hogendoorn, and J. L. Bloem, "Can conventional radiographs be used to monitor the effect of neoadjuvant chemotherapy in patients with osteogenic sarcoma?" *Skeletal Radiology*, vol. 25, no. 1, pp. 19–24, 1996.
- [18] D. S. Hawkins, S. M. Schuetze, J. E. Butrynski, et al., "[18F]Fluorodeoxyglucose positron emission tomography predicts outcome for ewing sarcoma family of tumors," *Journal of Clinical Oncology*, vol. 23, no. 34, pp. 8828–8834, 2005.
- [19] D. S. Hawkins, J. G. Rajendran, E. U. Conrad III, J. D. Bruckner, and J. F. Eary, "Evaluation of chemotherapy response in pediatric bone sarcomas by [F-18]-fluorodeoxy-D-glucose positron emission tomography," *Cancer*, vol. 94, no. 12, pp. 3277–3284, 2002.
- [20] N. Nair, A. Ali, A. A. Green, et al., "Response of osteosarcoma to chemotherapy: evaluation with F-18 FDG-PET scans," *Clinical Positron Imaging*, vol. 3, no. 2, pp. 79–83, 2000.
- [21] Z. Ye, J. Zhu, M. Tian, et al., "Response of osteogenic sarcoma to neoadjuvant therapy: evaluated by 18F-FDG-PET," *Annals of Nuclear Medicine*, vol. 22, no. 6, pp. 475–480, 2008.
- [22] C. Franzius, J. Sciuk, C. Brinkschmidt, H. Jurgens, and O. Schober, "Evaluation of chemotherapy response in primary bone tumors with F-18 FDG positron emission tomography compared with histologically assessed tumor necrosis," *Clinical Nuclear Medicine*, vol. 25, no. 11, pp. 874–881, 2000.
- [23] W. A. Weber, "Use of PET for monitoring cancer therapy and for predicting outcome," *Journal of Nuclear Medicine*, vol. 46, no. 6, pp. 983–995, 2005.
- [24] C. Dooms, E. Verbeken, S. Stroobants, K. Nackaerts, P. De Leyn, and J. Vansteenkiste, "Prognostic stratification of stage IIIA-N2 non-small-cell lung cancer after induction chemotherapy: a model based on the combination of morphometric-pathologic response in mediastinal nodes and primary tumor response on serial 18-fluoro-2-deoxy-glucose positron emission tomography," *Journal of Clinical Oncology*, vol. 26, no. 7, pp. 1128–1134, 2008.
- [25] R. J. Downey, T. Akhurst, D. Ilson, et al., "Whole body 18FDG-PET and the response of esophageal cancer to induction therapy: results of a prospective trial," *Journal of Clinical Oncology*, vol. 21, no. 3, pp. 428–432, 2003.
- [26] B. L. Viglianti, M. Lora-Michiels, J. M. Poulson, et al., "Dynamic contrast-enhanced magnetic resonance imaging as a predictor of clinical outcome in canine spontaneous soft tissue sarcomas treated with thermoradiotherapy," *Clinical Cancer Research*, vol. 15, no. 15, pp. 4993–5001, 2009.
- [27] H. Choi, C. Charnsangavej, S. C. Faria, et al., "Correlation of computed tomography and positron emission tomography in patients with metastatic gastrointestinal stromal tumor treated at a single institution with imatinib mesylate: proposal of new computed tomography response criteria," *Journal of Clinical Oncology*, vol. 25, no. 13, pp. 1753–1759, 2007.