

# UC Irvine

## UC Irvine Previously Published Works

### Title

Quantitative assessment of brown adipose tissue metabolic activity and volume using 18F-FDG PET/CT and  $\beta$ 3-adrenergic receptor activation.

### Permalink

<https://escholarship.org/uc/item/65w0p8dw>

### Journal

EJNMMI research, 1(1)

### ISSN

2191-219X

### Authors

Mirbolooki, M Reza  
Constantinescu, Cristian C  
Pan, Min-Liang  
et al.

### Publication Date

2011-12-01

### DOI

10.1186/2191-219x-1-30

Peer reviewed

ORIGINAL RESEARCH

Open Access

# Quantitative assessment of brown adipose tissue metabolic activity and volume using $^{18}\text{F}$ -FDG PET/CT and $\beta 3$ -adrenergic receptor activation

M Reza Mirbolooki, Cristian C Constantinescu, Min-Liang Pan and Jogeshwar Mukherjee\*

## Abstract

**Background:** Brown adipose tissue [BAT] metabolism *in vivo* is vital for the development of novel strategies in combating obesity and diabetes. Currently, BAT is activated at low temperatures and measured using 2-deoxy-2- $^{18}\text{F}$ -fluoro-D-glucose [ $^{18}\text{F}$ -FDG] positron-emission tomography [PET]. We report the use of  $\beta 3$ -adrenergic receptor-mediated activation of BAT at ambient temperatures using (*R, R*)-5-[2-[2,3-(3-chlorophenyl)-2-hydroxyethyl-amino]propyl]-1,3-benzodioxole-2,2-dicarboxylate, disodium salt [CL316,243] (a selective  $\beta 3$ -adrenoceptor agonist) and measured by  $^{18}\text{F}$ -FDG PET/computed tomography [CT].

**Methods:** Control and CL316,243-treated (2 mg/kg) male Sprague-Dawley rats were administered with  $^{18}\text{F}$ -FDG for PET/CT studies and were compared to animals at cold temperatures. Receptor-blocking experiments were carried out using propranolol (5 mg/kg). Dose effects of CL316,243 were studied by injecting 0.1 to 1 mg/kg 30 min prior to  $^{18}\text{F}$ -FDG administration. Imaging results were confirmed by autoradiography, and histology was done to confirm BAT activation.

**Results:** CL316,243-activated interscapular BAT [IBAT], cervical, periaortic, and intercostal BATs were clearly visualized by PET.  $^{18}\text{F}$ -FDG uptake of IBAT was increased 12-fold by CL316,243 vs. 1.1-fold by cold exposure when compared to controls.  $^{18}\text{F}$ -FDG uptake of the CL-activated IBAT was reduced by 96.0% using intraperitoneal administration of propranolol. Average  $^{18}\text{F}$ -FDG uptake of IBAT increased 3.6-, 3.5-, and 7.6-fold by doses of 0.1, 0.5, and 1 mg/kg CL, respectively. *Ex vivo*  $^{18}\text{F}$ -FDG autoradiography and histology of transverse sections of IBAT confirmed intense uptake in the CL-activated group and activated IBAT visualized by PET.

**Conclusion:** Our study indicated that BAT metabolic activity could be evaluated by  $^{18}\text{F}$ -FDG PET using CL316,243 at ambient temperature in the rodent model. This provides a feasible and reliable method to study BAT metabolism.

**Keywords:** BAT, CL316,243,  $\beta 3$ -adrenoceptor,  $^{18}\text{F}$ -FDG, obesity

## Introduction

The brown adipose tissue [BAT] plays a critical role in regulating body fat stores and may hold promise in combating obesity and diabetes given its extraordinary metabolic capacity [1,2]. Brown adipocytes are rich in mitochondria with densely packed cristae expressing uncoupling protein-1 [UCP-1]. They use lipids and carbohydrates to generate heat by uncoupling electron transport from oxidative phosphorylation [3]. The

physiologic consequence of this function is an unrestrained oxidation by drawing lipids and carbohydrates from outside the cell [4]. BAT has also been found to be important in understanding the mechanism of insulin resistance [5], reducing adiposity, and improving type 2 diabetes [6] which make it a valuable target to study the pathogenicity of obesity and diabetes.

Measuring the metabolic activity of BAT and assessing the factors that influence BAT activity are important for the development of novel strategies in the regulation of body weight. BAT is active when its thermogenic function is stimulated [7], and accumulation of 2-deoxy-2-

\* Correspondence: j.mukherjee@uci.edu  
Preclinical Imaging Center, Department of Psychiatry and Human Behavior,  
University of California-Irvine, Irvine, CA, 92697, USA

$^{18}\text{F}$ -fluoro-D-glucose [ $^{18}\text{F}$ -FDG] is a direct consequence of BAT activity [8]. Metabolic imaging of BAT using  $^{18}\text{F}$ -FDG positron-emission tomography [PET] was first reported in a cold-activated BAT in rodents [9]. Consequently, several  $^{18}\text{F}$ -FDG PET studies have been performed in the cold in both humans (approximately 16°C) [10] and rodents (approximately 4°C) [11] with some degree of success [12]. In order to activate BAT at ambient temperatures, several pharmacological challenges have been reported [13,14]. These include nicotine, caffeine, ephedrine, and norepinephrine, all of which directly or indirectly stimulate the noradrenergic receptors (Figure 1a).

$\beta$ 3-Adrenergic receptors [ $\beta$ 3-AR] are found predominantly on brown adipocytes [15]. BAT is innervated by the sympathetic nerves containing norepinephrine which activates  $\beta$ 3-AR (Figure 2). Exposure to cold temperatures may promote metabolism indirectly through the activation of  $\beta$ 3-AR [16]. Efforts have been made to develop  $\beta$ 3-AR-selective agonists as possible therapeutic agents for the treatment of obesity. (*R, R*)-5-[2-[2,3-(3-chlorophenyl)-2-hydroxyethyl-amino]propyl]-1,3-benzodioxole-2,2-dicarboxylate, disodium salt [CL316,243] (Figure 1b) is a  $\beta$ 3-AR-selective agonist. Binding affinity of CL316,243 is low for the  $\beta$ 1- and  $\beta$ 2-ARs, thus exhibiting a > 10,000-fold selectivity (binding affinities of CL316,243:  $K_i$ :  $\beta$ 1  $\geq 10^{-4}$  M;  $\beta$ 2 =  $3 \times 10^{-5}$  M;  $\beta$ 3 =  $3 \times 10^{-9}$  M) [17,18].

Chronic CL316,243 administration has been shown to have an antiobesity effect in mice and rats [19,20]. Direct evidence on the ability of acute  $\beta$ 3-AR stimulation by CL316,243 to increase BAT metabolism *in vivo* using PET has not been reported. Our goal in this study was to quantitatively analyze  $^{18}\text{F}$ -FDG uptake in rats treated with CL316,243 using PET and computed tomography [CT]. The studies performed included the (1) measurement of acute effects of CL316,243 to activate and quantitate different BAT regions in the normal rat at ambient temperature using  $^{18}\text{F}$ -FDG uptake; (2) evaluation of dose effects of CL316,243 in BAT activation; (3) comparison of  $^{18}\text{F}$ -FDG uptake in cold temperature and propranolol (a  $\beta$ -AR antagonist) in CL316,243-treated rats; and (4) evaluation of BAT histology of the control and CL316,243-treated rats.

## Materials and methods

### General methods

Radioactivity was counted using a CRC-R dose calibrator (Capintec, Inc., Ramsey, NJ, USA), while low-level counting (< 60 kcps) was done using a Caprac-R well counter (Capintec, Inc.). An Inveon dedicated PET scanner (Siemens Medical Solutions, Inc., Malvern, PA, USA), which has a resolution of 1.46 mm in the center of the field of view [21], was used for the PET studies.

An Inveon Multimodality [MM] CT scanner (Siemens Medical Solutions, Inc.) was used for CT acquisitions in combined PET/CT experiments. All *in vivo* and *ex vivo* images were analyzed using ASIPro VM (Siemens Medical Solutions, Inc.), PMOD Software (PMOD Technologies Ltd., Zurich, Switzerland), and Inveon Research Workplace [IRW] software (Siemens Medical Solutions, Inc.). Slices of BAT were prepared using the CM1850 cryotome (Leica Microsystems Inc., Buffalo Grove, IL, USA). *Ex vivo*  $^{18}\text{F}$ -FDG-labeled sections were exposed to phosphor films and read using the Cyclone Phosphor Imaging System (Packard Instruments, Meriden, CT, USA) and were analyzed using the OptiQuant software (Packard Instruments). All animal studies were approved by the Institutional Animal Health Care and Use Committee of the University of California-Irvine.

### Animals

Male Sprague-Dawley rats, aged 11 to 12 weeks, weighing  $343 \pm 9$  g at the beginning of the experiment, were used in this study. The rats were purchased from Harlan Laboratories, Inc. (Placentia, CA, USA) and housed under controlled temperatures of  $22^\circ\text{C} \pm 1^\circ\text{C}$  in a 12-h light-dark cycle, on at 6 a.m., with water and food chow *ad libitum*.

### Experimental protocol

#### General procedures

All rats were fasted for 24 h before  $^{18}\text{F}$ -FDG administration. The control, cold-exposed, and CL316,243- (Tocris Bioscience, Ellisville, MO, USA) and propranolol-pretreated (Sigma-Aldrich Corporation, St. Louis, MO, USA) rats were administered intravenously [i.v.] with  $14 \pm 1.5$  MBq  $^{18}\text{F}$ -FDG under 2% isoflurane anesthesia. Following the injections, the rats were awake for 60 min and subsequently placed in the supine position in a rat holder and anesthetized with 2% isoflurane for upper-body PET imaging. The rat holder was placed on the PET/CT bed, and all animals had a CT scan after the PET scan for attenuation correction and anatomical delineation of PET images.

#### Drug effects

The control and CL316,243-pretreated rats (CL316,243, 2 mg/kg i.v., 30 min before  $^{18}\text{F}$ -FDG administration) were anesthetized for upper-body PET imaging ( $n = 3$ , each group). The same method of injection of  $^{18}\text{F}$ -FDG was used for all rats, as was the recovery period and re-anesthetization for PET. Dose effects of CL316,243 were investigated by injecting 0.1, 0.5, and 1 mg/kg of CL316,243 30 min prior to  $^{18}\text{F}$ -FDG administration. To evaluate whether enhanced  $^{18}\text{F}$ -FDG uptake in activated BAT could be reduced by pharmacologic interventions, 5 mg/kg propranolol was given intraperitoneally in the anesthetized rats 30 min prior to CL316,243

**a**



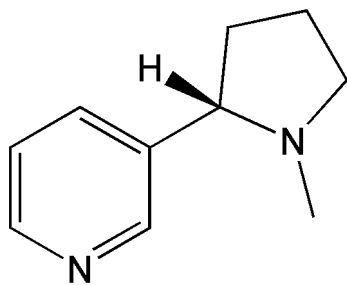

1. Nicotine



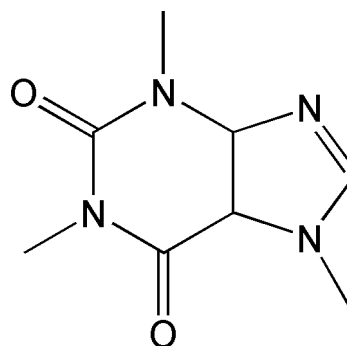

2. Caffeine

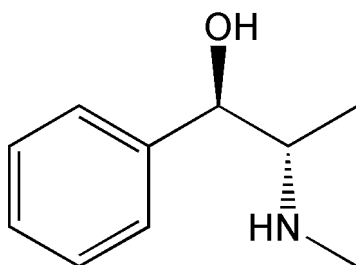

3. Ephedrine



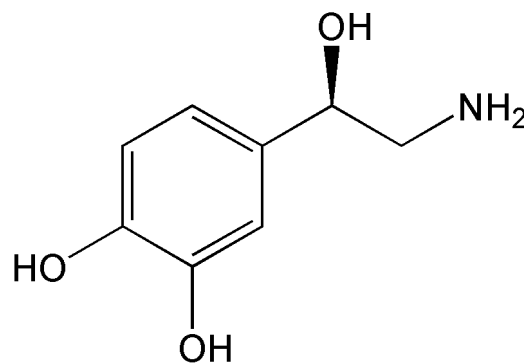

4. Norepinephrine

**b**



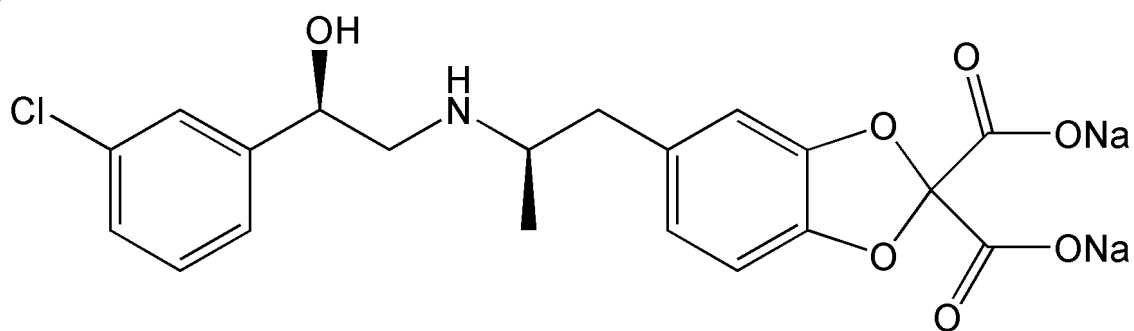

CL 316,243

**Figure 1** Chemical structures of compounds used to activate BAT and measured by  $^{18}\text{F}$ -FDG. Nicotine (1), caffeine (2), ephedrine (3), and norepinephrine (4) (a) and CL 316,243 (b).

administration. Immediately after PET imaging, the rats were sacrificed; BAT and white adipose tissue [WAT] were harvested for autoradiography and counted in the well counter.

#### Temperature effects

Cold-exposed rats ( $n = 3$ , each group; cold treatment was at  $8^\circ\text{C}$  for 120 min prior to PET imaging) were administered i.v. with  $^{18}\text{F}$ -FDG under 2% isoflurane



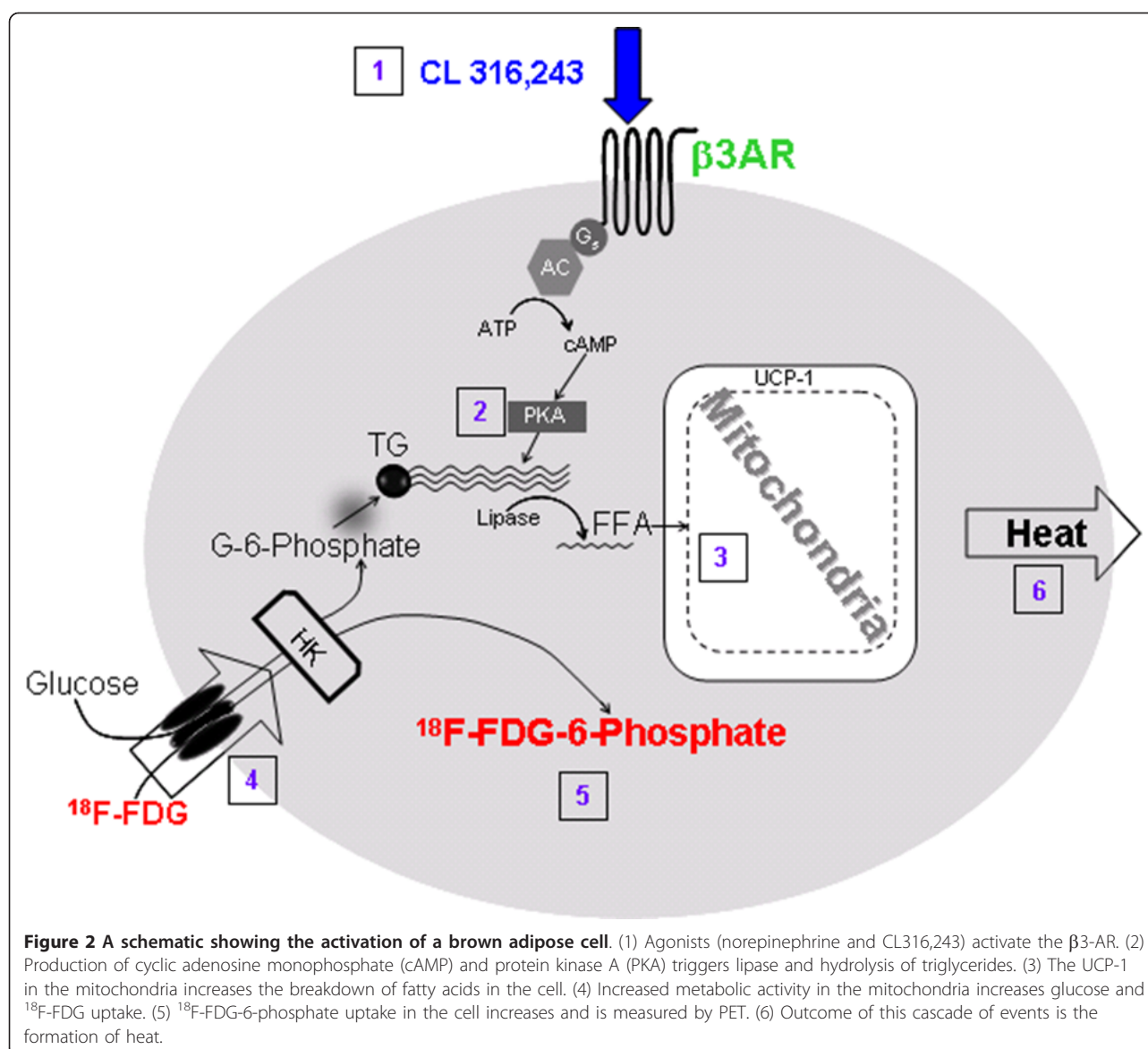

anesthesia. During cold exposure, the rats were caged alone without any sand bedding. Following the injections, the rats were awake for 60 min at ambient temperature (for control) and 8°C (for cold treatment) and subsequently anesthetized with 2% isoflurane for PET imaging.

#### <sup>18</sup>F-FDG PET/CT imaging

The Inveon PET and MM CT scanners were placed in the 'docked mode' for combined PET/CT experiments. After 60 min of <sup>18</sup>F-FDG uptake, the rats were anesthetized and placed in supine position with their chest, neck, and head within the field of view of the PET scanner. PET data were acquired for 30 min, followed by a CT scan (large area detector, 10 cm × 10 cm field of

view) for attenuation correction and anatomical delineation of PET images. The CT projections were acquired with the detector-source assembly rotating over 360° and 720 rotation steps. A projection bin factor of 4 was used in order to increase the signal-to-noise ratio in the images. The CT images were reconstructed using cone-beam reconstruction with a Shepp filter with a cutoff at the Nyquist frequency and a binning factor of 2, resulting in an image matrix of 480 × 480 × 632 and a voxel size of 0.206 mm. The PET images were spatially transformed to match the reconstructed CT images. PET images were corrected for randoms, attenuation, and scatter and were reconstructed as 128 × 128 × 159 matrices with a transaxial pixel of 0.776 mm and a slice thickness of 0.796 mm using a fast maximum *a*

*posteriori* [fastMAP] algorithm in conjunction with three-dimensional ordered subset expectation maximization [OSEM3D] (2 OSEM3D iterations, MAP 18 iterations, 0.1 smoothing factor). All images were calibrated in units of becquerels per cubic centimeter by scanning a  $^{68}\text{Ge}$  cylinder (diameter 6 cm) with a known activity and reconstructing the acquired image with parameters identical to those of  $^{18}\text{F}$ -FDG images.

### Image analysis

#### $^{18}\text{F}$ -FDG quantitation

The magnitude of BAT  $^{18}\text{F}$ -FDG activation was expressed as the standard uptake value [SUV] which was defined as the average  $^{18}\text{F}$ -FDG activity in each volume of interest [VOI] (in kilobecquerels per cubic centimeter) divided by the injected dose (in megabecquerels) times the body weight of each animal (in kilograms). The SUVs were thus expressed in units of [kilobecquerels per cubic centimeter per (megabecquerel per kilogram)].

#### Volume measurement of BAT

The interscapular, cervical, periaortic, and intercostal BAT were visualized on 3-D CT images with the 3-D Visualization toolbox of the IRW software. For quantitative analysis, VOIs were drawn on PET images using PMOD. Similar to as described previously [22], the VOIs were first delineated visually by contouring the  $^{18}\text{F}$ -FDG activity that was clearly above the normal background activity (Figure 3).

In order to measure the volume of activated BAT, a new VOI contour was delineated based on a threshold equal to the mean  $^{18}\text{F}$ -FDG activity minus one standard deviation of all voxels within the primary visually defined VOI. The volume of the newly delineated VOI was used to report the activated BAT volume.

### Autoradiography

Transverse sections obtained from the soft tissue of the interscapular BAT [IBAT] region at the level of T5 were frozen on dry ice to provide 60- $\mu\text{m}$ -thick slides for autoradiography. The slides were exposed to phosphor screens for 1 h and scanned using the Cyclone Plus storage phosphor system. The acquired image was then analyzed with the OptiQuant<sup>TM</sup> software where data in each ROI were quantified in digital light units per millimeter squared [DLU/ $\text{mm}^2$ ].

To confirm IBAT activation, biopsies were taken for histological evaluation (hematoxylin and eosin [H&E] staining) using 20- $\mu\text{m}$ -thick frozen sections. Samples were viewed by light microscopy to determine the presence of multilocular droplets. Images were saved as TIFF files (16 bits) and were quantified using the ImageJ software for light intensity (range 0 to 256).

### Statistical analysis

Statistical differences between groups were determined using either independent Student's *t* test or one-way ANOVA with a Bonferroni *post hoc* test in the SPSS statistical software, version 16.0 for Windows (Chicago, IL, USA). A *p* value of  $< 0.05$  was considered to indicate statistical significance.

### Results

#### Acute effects of CL316,243

PET/CT images revealed intense  $^{18}\text{F}$ -FDG uptake in IBAT of CL316,243-treated rats at ambient temperature (Figure 4a). The effect of increased  $^{18}\text{F}$ -FDG was consistent across animals treated with CL316,243. Treatment of rats with CL316,243 (2 mg/kg) at ambient temperature, 30 min before  $^{18}\text{F}$ -FDG administration, increased the total  $^{18}\text{F}$ -FDG uptake of IBAT to  $22.7 \pm 15.0$  kBq/ $\text{cm}^3$ /(MBq/kg) which is about 12-fold greater ( $p < 0.001$ ) compared to the  $^{18}\text{F}$ -FDG uptake in untreated rats of  $1.8 \pm 0.8$  kBq/ $\text{cm}^3$ /(MBq/kg). This high amount of  $^{18}\text{F}$ -FDG uptake in IBAT induced by CL316,243 was decreased dramatically by preinjection of propranolol (reduced by 96.0% to  $0.9 \pm 0.5$  kBq/ $\text{cm}^3$ /(MBq/kg),  $p < 0.001$ ). Reduction in the levels of  $^{18}\text{F}$ -FDG in the propranolol-treated group is consistent with previous findings on the effects of propranolol on BAT (Figure 4b).

#### Cold-temperature activation

For purposes of comparison of CL316,243-treated rats at ambient temperature, the rats exposed to cold temperatures also exhibited increases in  $^{18}\text{F}$ -FDG uptake of IBAT (Figure 4a). However, the increase in the average  $^{18}\text{F}$ -FDG uptake of IBAT was only 1.1-fold over the control rats at ambient temperature ( $2.0 \pm 0.9$  vs.  $1.8 \pm 0.8$  kBq/ $\text{cm}^3$ /(MBq/kg), NS; Figure 4b). This increase in  $^{18}\text{F}$ -FDG uptake is lower when compared to the effects of CL316,243.

#### BAT subtypes

Treatment of rats with CL316,243 (2 mg/kg) at ambient temperature increased the total  $^{18}\text{F}$ -FDG uptake of all regions of BAT significantly. Activated interscapular, cervical, periaortic, and intercostal BATs were clearly observed in a 3-D analysis of  $^{18}\text{F}$ -FDG PET/CT images, and regions were confirmed anatomically by CT coregistration (Figure 4c; see Additional files 1 and 2). The rank order of  $^{18}\text{F}$ -FDG uptake in the different BAT areas was found to be IBAT = periaortic > cervical > intercostal (Table 1). This regional distribution was consistent among the different rats treated with CL316,243. In the control rats, the order of  $^{18}\text{F}$ -FDG uptake was similar but was approximately 10-fold lower. Smaller areas such as the intercostal BAT were difficult to discern under control conditions.



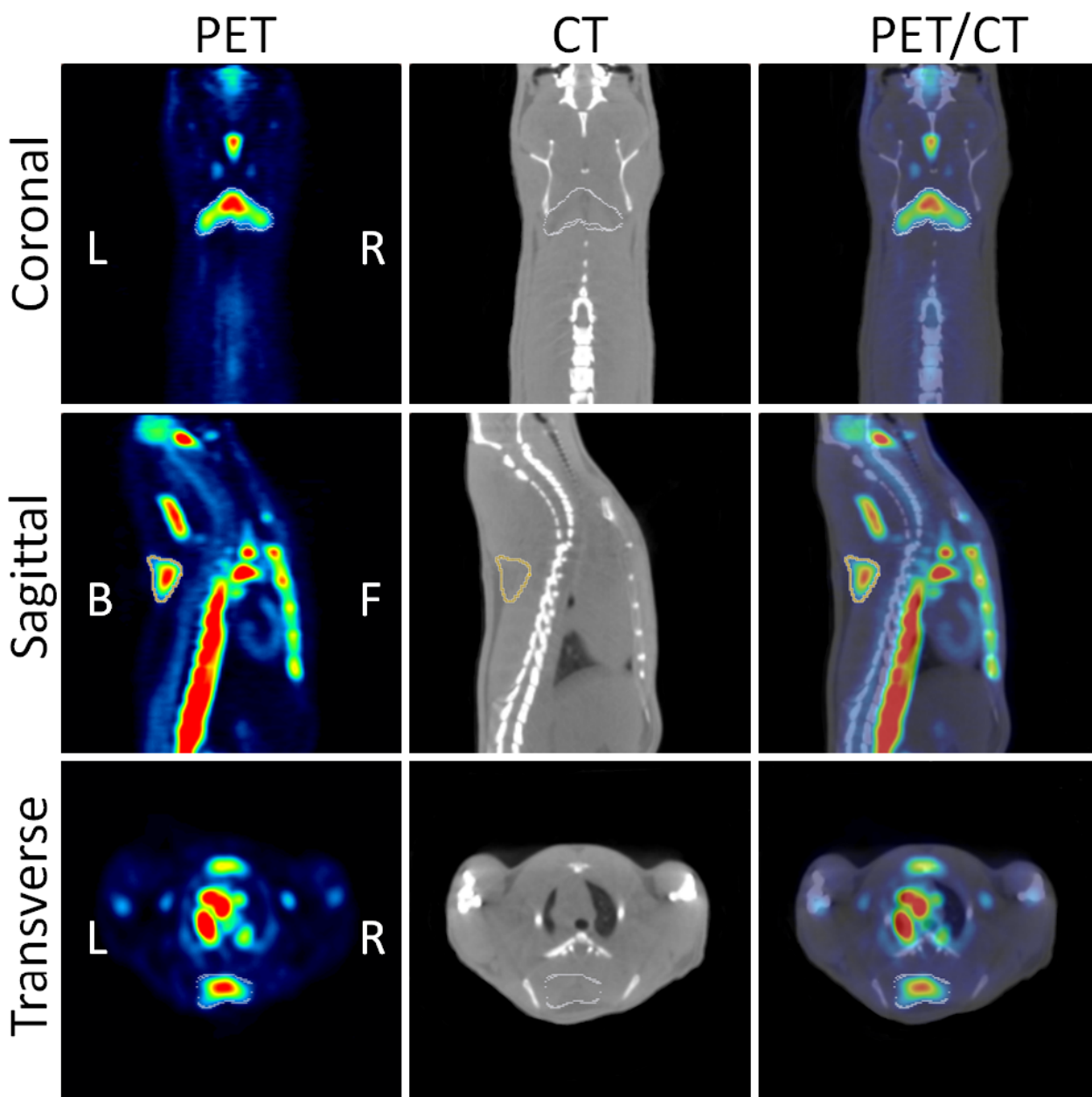

**Figure 3 Coronal, sagittal, and transverse views of PET/CT images.** The images show how automatic contour VOIs were drawn on the CL316,243-activated BATs: PET (left), CT (middle), and fused PET/CT (right).

#### Volume of IBAT

The volume of the cold-activated IBAT increased 3.3-fold ( $0.18 \pm 0.08$  vs.  $0.057 \pm 0.001$  cm<sup>3</sup>,  $p < 0.001$ ), whereas the volume of the CL-activated IBAT increased 7.7-fold ( $0.44 \pm 0.02$  vs.  $0.057 \pm 0.001$  cm<sup>3</sup>,  $p < 0.001$ ) compared to the control (Figure 5a). Propranolol blocked the activation induced by CL316,243 and reduced the IBAT-activated volume. Using 3-D PET image analysis, distinct morphological features of IBAT were discerned in CL316,243-treated rats as seen in

Figure 5b. The bilateral multilobular structure of IBAT is shown in Figure 5c with the medial lobe (a) being larger and bifurcating and tapering to two smaller lobes (b and c). This structure of IBAT was seen with approximately a similar profile bilaterally. Based on the <sup>18</sup>F-FDG uptake of IBAT, greater activation of IBAT begins in the medial parts of the lobe (a) and progresses laterally in the lobes (b) and (c). This morphology of IBAT was consistent in several animals that were treated with CL316,243.



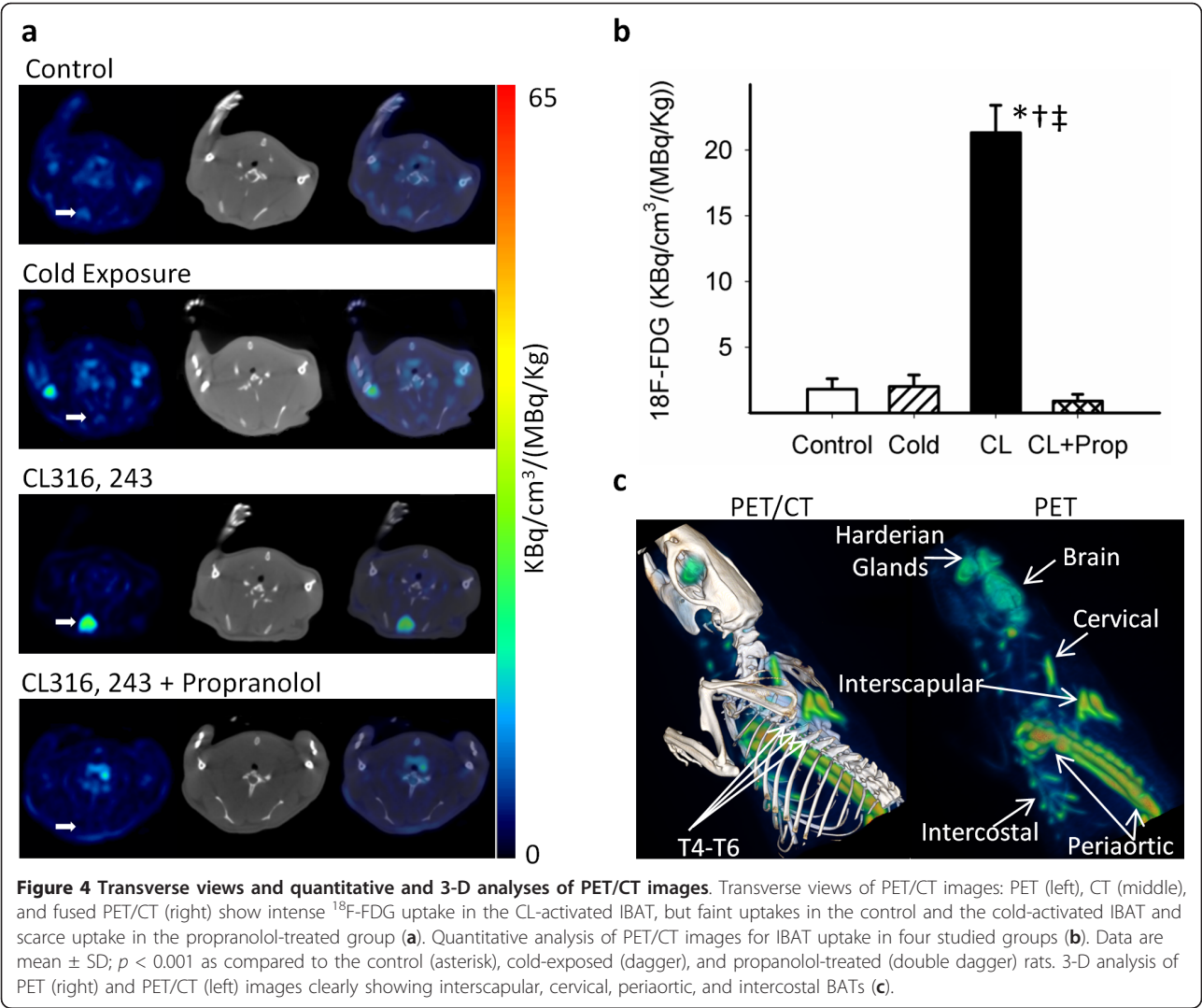

**CL 316,243 dose effects**

Rats treated acutely with 2 mg/kg of CL316,243 did not show any pharmacological effects and any changes in vital signs. Since chronic studies in rats with lower doses of CL316,243 have been reported, we evaluated a CL316,243 dose-dependent relationship on <sup>18</sup>F-FDG uptake. Compared to the 12-fold increase by 2 mg/kg, average <sup>18</sup>F-FDG uptake of IBAT increased 3.6-, 3.4-,

and 7.6-fold using doses of 0.1, 0.5, and 1 mg/kg CL, respectively (Figure 6). A fivefold increase in the CL316,243 dose did not significantly affect IBAT <sup>18</sup>F-FDG uptake.

**Autoradiography**

IBAT isolated from the control and CL316,243-treated rats had distinct features as seen in Figure 7a.

**Table 1 <sup>18</sup>F-FDG in different BAT regions in the rat**

BAT type	Control <sup>a</sup> (kBq/cm <sup>3</sup> /(MBq/kg))	CL316,243 <sup>a</sup> (kBq/cm <sup>3</sup> /(MBq/kg))	Ratio (CL/control)
Interscapular	1.8 ± 0.8	22.7 ± 15	12.6
Cervical	1.7 ± 0.4	16.3 ± 6.2	9.6
Periaortic	2.5 ± 1.1	23.2 ± 11.6	9.3
Intercostal	NA	9.7 ± 2.2	NA

<sup>a</sup>Mean ± SD, *n* = 3 measured in PET/CT experiments with regions of BAT identified in PET/CT images as shown in Figure 1c; NA, the regions of intercostal BAT in the control animals were unidentifiable due to their small size and very low activity; BAT, brown adipose tissue; CL316,243, (R, R)-5-[2-[2,3-(3-chlorophenyl)-2-hydroxyethyl-amino]propyl]-1,3-benzodioxole-2,2-dicarboxylate, disodium salt.





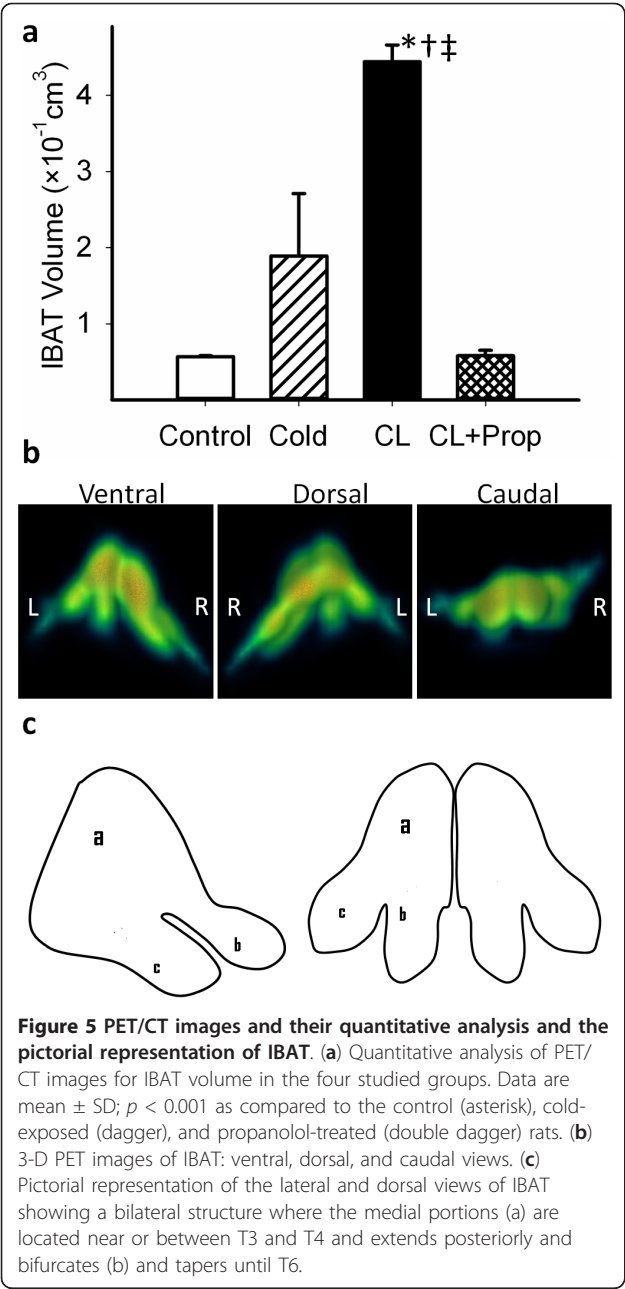

Treatment with CL316,243 induced clear differentiation of large BAT areas compared to the control rats. These BAT areas in CL316,243-treated animals had significant amounts of  $^{18}\text{F}$ -FDG uptake as seen in autoradiographic images of the transverse sections obtained from the IBAT region. Muscle and WAT areas seen in the histologic consecutive sections showed little  $^{18}\text{F}$ -FDG uptake. The quantitative data of the autoradiography and autopsy measures in the IBAT and WAT regions are summarized in Table 2. The control animals showed an IBAT/WAT ratio of approximately 3, while the ratio of



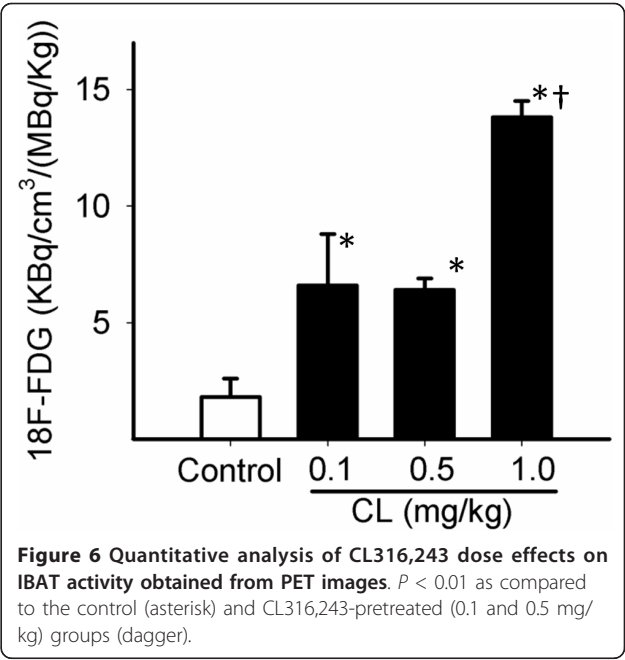

CL316,243-treated rats was significantly higher, consistent with what is seen in the images in Figure 7a.

#### Histology analysis

Staining IBAT of the control animals with H&E showed multicellular cells containing numerous lipid vacuoles which were scarce in the BAT of the CL316,243-treated animals (Figure 7b). The quantitative data of the histology studies showed that the total lipid content of the activated IBAT was significantly reduced (average light intensity  $176 \pm 2.0$  vs.  $188 \pm 3.5$ ,  $p < 0.004$ ; Figure 7c). There was no significant difference in the WAT lipid content between the two conditions both visually and quantitatively (data not shown).

#### Discussion

Our findings support the sympathetic and sensory innervations of BAT where stimulation of  $\beta_3$ -adrenoceptors using a selective  $\beta_3$ -agonist turns on a cascade of intracellular events ending in hypermetabolism as depicted in Figure 4c and in the Additional files for Figure 4c. In this work, activation of the  $\beta_3$ -adrenoceptors using CL316,243 at ambient temperature was able to rapidly stimulate BAT and trigger the uptake of  $^{18}\text{F}$ -FDG in different regions of the body known to contain BAT. This high degree of  $^{18}\text{F}$ -FDG enabled the delineation of the extent of different BAT areas including interscapular, periaortic, cervical, and intercostal BATs. It also provided morphological lobular features of IBAT which consists of bilateral lobes at the midline between the T4 to T6 vertebrae, and each lobe extends and



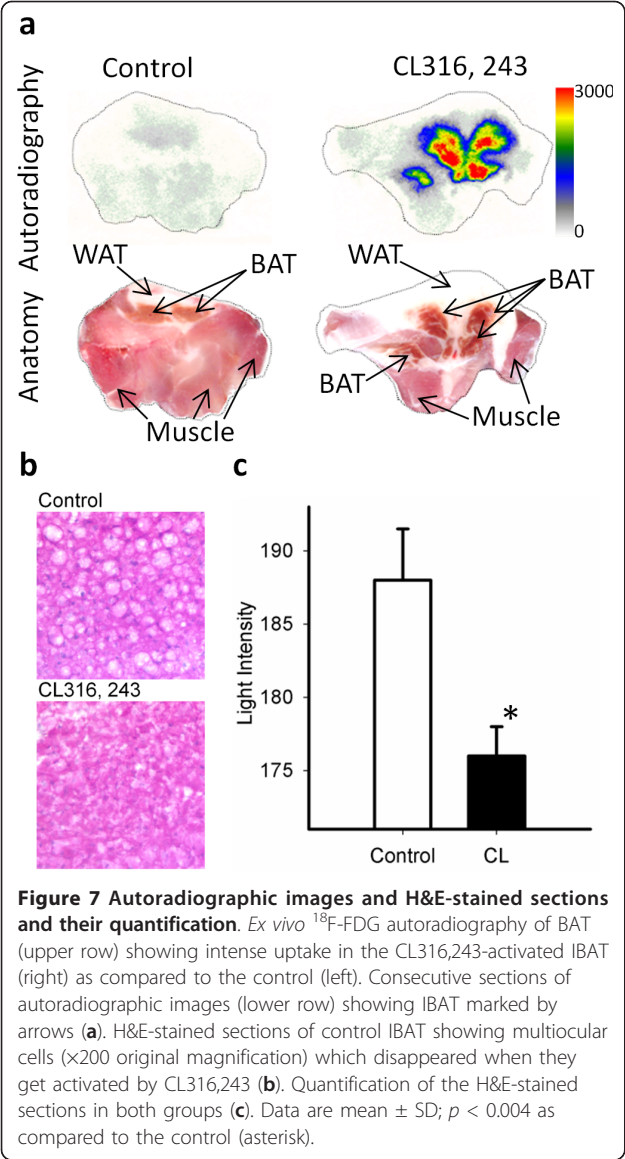

bifurcates laterally (Figure 5b, c). The periaortic BAT was visualized as a large region extending along the vertebral column.

Quantitative increase of  $^{18}\text{F}$ -FDG in the CL316,243-treated IBAT was more than 12-fold compared to that in

the control rats at ambient temperature, and the volume of the activated BAT was over sevenfold compared to the controls. This increase is substantially higher than that of previously reported pharmacological challenge studies using nicotine and ephedrine [13]. Because of the selective nature of CL316,243, it may be inferred that the increase in  $^{18}\text{F}$ -FDG uptake occurred due to the stimulation of the  $\beta 3$ -adrenoreceptor. Propranolol, a nonselective  $\beta$ -blocker, inhibited CL316,243-induced BAT activation to below control levels and confirmed the likelihood of action of CL316,243 via the  $\beta 3$ -adrenoreceptor.

Activation of BAT by cold exposure has been studied by PET [9]. Long time exposure to cold temperature prior to PET was used to visualize the presence of BAT. However, the difficulty of this method is the variations in sympathetic responses to low temperature in different rats, reducing the reliability of the imaging method. The effect of cold activation on BAT in this study is smaller than that in previous reports [9,11,13] and may be due to the difference in duration and the intensity of cold exposure reported previously ( $4^{\circ}\text{C}$  for 4 h).

Our findings of a significant increase in  $^{18}\text{F}$ -FDG uptake in BAT from a very low dose of CL316,243 (0.1 mg/kg) may suggest a direct role of stimulation of  $\beta 3$ -AR. This is consistent with the reported effects of CL316,243 on the overall energy expenditure in BAT [19]. At higher doses, the volume of hypermetabolic BAT increased significantly. Although CL316,243 promotes BAT mitochondrial proliferation, it is unclear if the increases in BAT volume in  $^{18}\text{F}$ -FDG PET are due to an increase in both brown adipocyte activation and proliferation. Energy expenditure in brown fat is capable of ranging over many orders of magnitude, controlled primarily by sympathetic stimulation. Increases in uncoupled respiration are mediated by rapid changes in UCP intrinsic activity (within seconds), increases in the amount of UCP per cell (within hours), increases in the number of mitochondria per adipocyte (within days), and finally, hyperplasia of brown adipocytes (over days to weeks) [23].

In the early stages of exposure to cold temperatures, mobilization of fatty acids from WAT is also known to be a primary source for the activation of BAT rather

**Table 2** *Ex vivo* measures of  $^{18}\text{F}$ -FDG in IBAT and WAT

Groups	IBAT		WAT		Ratio (IBAT/WAT)	
	Autorad <sup>a</sup> (10 <sup>6</sup> DLU/mm <sup>2</sup> )	Autopsy <sup>b</sup> (kBq/g/(MBq/kg))	Autorad <sup>a</sup> (10 <sup>6</sup> DLU/mm <sup>2</sup> )	Autopsy <sup>b</sup> (kBq/g/(MBq/kg))	Autorad <sup>a</sup> (10 <sup>6</sup> DLU/mm <sup>2</sup> )	Autopsy <sup>b</sup> (kBq/g/(MBq/kg))
Control	1.6 $\pm$ 0.2**	4.3 $\pm$ 0.4**	0.5 $\pm$ 0.1	1.6 $\pm$ 0.1	3.2 $\pm$ 0.2	2.7 $\pm$ 0.1
CL316,243-treated	13.7 $\pm$ 0.1*, **	68.1 $\pm$ 18.0*, **	1.1 $\pm$ 0.3*	2.4 $\pm$ 0.2*	12.5 $\pm$ 3.3*	27.6 $\pm$ 5.5*

<sup>a</sup>Results of autoradiography in transverse sections of IBAT and the surrounding WAT mean  $\pm$  SD,  $n = 3$ ; \* $p < 0.05$  as compared to the control; \*\* $p < 0.05$  as compared to WAT; <sup>b</sup>Results of counted radioactivity concentrations in autopsied IBAT and the surrounding WAT mean  $\pm$  SD,  $n = 3$ ; \* $p < 0.05$  as compared to the control; \*\* $p < 0.05$  as compared to WAT. IBAT, interscapular brown adipose tissue; WAT, white adipose tissue; CL316,243, (R, R)-5-[2-[2,3-(3-chlorophenyl)-2-hydroxyethyl-amino]propyl]-1,3-benzodioxole-2,2-dicarboxylate, disodium salt.

than the breakdown of fat depot stored in BAT [24]. Our histology studies showed that the number of lipid vacuoles in BAT was substantially decreased after stimulation by CL316,243, while there was no significant change in the WAT lipid content between the two conditions. Therefore, we believe that in the acute administration of CL316,243, glucose metabolism and lipolysis of stored lipids in BAT are primary sources for the activation of the tissue rather than the mobilization of fatty acids from WAT. Although  $^{18}\text{F}$ -FDG uptake on PET/CT scans is generally known to represent activation of BAT, one may argue that the observed effect of the agonist might be merely due to a shift in basal BAT metabolism from fatty acids to glucose [25]. Our data confirm an increase in BAT metabolism due to both lipolysis and glucose uptake.

Autoradiography and excised tissue  $^{18}\text{F}$ -FDG concentration demonstrated that  $^{18}\text{F}$ -FDG uptake is specific to BAT. Small effects of CL316,243 on WAT  $^{18}\text{F}$ -FDG uptake were observed. The appearance of brown adipocytes in white fat depots has been recently reported [26]. The origin of these brown adipocytes in WAT is still uncertain, and it is not clear whether these cells develop through differentiation of specific precursors or from white adipocytes.  $^{18}\text{F}$ -FDG PET/CT is a good imaging tool for measuring small changes in BAT activity and perhaps dispersed brown adipocytes activated by  $\beta$ 3-adrenergic agonists or other BAT-activating agents.

## Conclusion

Our results suggest that CL316,243 significantly activates BAT, measurable by  $^{18}\text{F}$ -FDG uptake at ambient temperature in the rodent model. This is consistent with the  $\beta$ 3-adrenoreceptor-mediated metabolic increase in BAT and provides a mechanism to enhance and study BAT activity.  $\beta$ 3-AR agonists are potential targets for the pharmacotherapy of obesity and diabetes; however, a better understanding of the mechanisms underlying the metabolism of BAT is needed which will advance management of obesity and diabetes.

## Additional material

**Additional file 1: Projection  $^{18}\text{F}$ -FDG PET image.** Projection  $^{18}\text{F}$ -FDG PET image of a CL316,243-treated rat showing the BAT, brain, and Harderian glands.

**Additional file 2: Projection  $^{18}\text{F}$ -FDG PET/CT image.** Projection  $^{18}\text{F}$ -FDG PET/CT image of a CL316,243-treated rat showing the BAT and Harderian glands.

## Acknowledgements

The project described was supported by the National Institute of Diabetes and Digestive and Kidney Diseases (NIDDK) with award numbers

RC1DK087352 and R21DK092917. We like to thank Dr. Evgueni Sevrioukov and Adriana Garcia for the technical assistance.

## Endnotes

The project was presented in part at the 58th Annual Meeting of The Society of Nuclear Medicine, San Antonio, Texas, June 3-8, 2011.

## Authors' contributions

The microPET imaging studies and autoradiographic studies and analyses were carried out by MRM. The microPET/CT data analysis was carried out by CCC. M-LP assisted in the FDG studies. The study and all data acquired were reviewed and the manuscript was coordinated by JM. All authors read and approved the final manuscript.

## Competing interests

The authors declare that they have no competing interests.

Received: 6 November 2011 Accepted: 1 December 2011

Published: 1 December 2011

## References

- Jacene HA, Cohade CC, Zhang Z, Wahl RL: **The relationship between patients' serum glucose levels and metabolically active brown adipose tissue detected by PET/CT.** *Mol Imaging Biol* 2010.
- Enerbäck S: **Brown adipose tissue in humans.** *Int J Obes* 2010, **34**:43-46.
- Nicholls DG, Locke RM: **Thermogenic mechanisms in brown fat.** *Physiol Rev* 1984, **64**:1-64.
- Watanabe M, Yamamoto T, Mori C, Okada N, Yamazaki N, Kajimoto K, Kataoka M, Shinohara Y: **Cold-induced changes in gene expression in brown adipose tissue: implications for the activation of thermogenesis.** *Biol Pharm Bull* 2008, **31**:775-784.
- Valverde AM, Benito M: **The brown adipose cell: a unique model for understanding the molecular mechanism of insulin resistance.** *Mini Rev Med Chem* 2005, **5**:269-278.
- Kato H, Ohue M, Kato K, Nomura A, Toyosawa K, Furutani Y, Kimura S, Kadowaki T: **Mechanism of amelioration of insulin resistance by beta3-adrenoceptor agonist AJ-9677 in the KK-Ay/Ta diabetic obese mouse model.** *Diabetes* 2001, **50**:113-122.
- Cannon B, Nedergaard J: **Brown adipose tissue: function and physiological significance.** *Physiol Rev* 2004, **84**:277-359.
- Inokuma K, Ogura-Okamatsu Y, Toda C, Kimura K, Yamashita H, Saito M: **Uncoupling protein 1 is necessary for norepinephrine-induced glucose utilization in brown adipose tissue.** *Diabetes* 2005, **54**:1385-1391.
- Tatsumi M, Engles JM, Ishimori T, Nicely O, Cohade C, Wahl RL: **Intense ( $^{18}\text{F}$ -FDG uptake in brown fat can be reduced pharmacologically.** *J Nucl Med* 2004, **45**:1189-1193.
- van Marken Lichtenbelt WD, Vanhommerig JW, Smulders NM, Drossaerts JM, Kemerink GJ, Bouvy ND, Schrauwen P, Teule GJ: **Cold-activated brown adipose tissue in healthy men.** *N Engl J Med* 2009, **360**:1500-1508.
- Baba S, Jacene HA, Engles JM, Honda H, Wahl RL: **CT Hounsfield units of brown adipose tissue increase with activation: preclinical and clinical studies.** *J Nucl Med* 2010, **51**:246-250.
- Saito M, Okamatsu-Ogura Y, Matsushita M, Watanabe K, Yoneshiro T, Nio-Kobayashi J, Iwanaga T, Miyagawa M, Kameya T, Nakada K, Kawai Y, Tsujisaki M: **High incidence of metabolically active brown adipose tissue in healthy adult humans: effects of cold exposure and adiposity.** *Diabetes* 2009, **58**:1526-1531.
- Baba S, Tatsumi M, Ishimori T, Lilien DL, Engles JM, Wahl RL: **Effect of nicotine and ephedrine on the accumulation of  $^{18}\text{F}$ -FDG in brown adipose tissue.** *J Nucl Med* 2007, **48**:981-986.
- Wu C, Cheng W, Xing H, Dang Y, Li F, Zhu Z: **Brown adipose tissue can be activated or inhibited within an hour before  $^{18}\text{F}$ -FDG injection: a preliminary study with microPET.** *J Biomed Biotechnol* 2011.
- Arch JR, Ainsworth AT, Cawthorne MA, Piercy V, Sennitt MV, Thody VE, Wilson C, Wilson S: **Atypical  $\beta$ -adrenoceptor on brown adipocytes as target for anti-obesity drugs.** *Nature* 1984, **309**:163-165.
- Vijgen GH, Bouvy ND, Teule GJ, Brans B, Schrauwen P, van Marken Lichtenbelt WD: **Brown adipose tissue in morbidly obese subjects.** *PLoS One* 2011, **6**:e17247.
- Bloom JD, Dutia MD, Johnson BD, Wissner A, Burns MG, Largis EE, Dolan JA, Claus TH: **Disodium (R, R)-5-[2-[(2-(3-chlorophenyl)-2-hydroxyethyl)]-**

- amino]propyl]-1,3-benzodioxole-2,2-dicarboxylate (CL 316,243). A potent beta-adrenergic agonist virtually specific for beta 3 receptors. A promising antidiabetic and antiobesity agent. *J Med Chem* 1992, **35**:3081-3084.
18. Yoshida T, Sakane N, Wakabayashi Y, Umekawa T, Kondo M: **Anti-obesity effect of CL316,243, a highly specific  $\beta$ 3-adrenergic receptor agonist, in yellow KK mice.** *Life Sci* 1994, **54**:491-498.
  19. Himms-Hagen J, Cui J, Danforth E Jr, Taatjes DJ, Lang SS, Waters BL, Claus TH: **Effect of CL-316,243, a thermogenic beta 3-agonist, on energy balance and brown and white adipose tissues in rats.** *Am J Physiol* 1994, **266**:R1371-1382.
  20. de Souza CJ, Hirshman MF, Horton ES: **CL-316,243, a beta3-specific adrenoceptor agonist, enhances insulin-stimulated glucose disposal in nonobese rats.** *Diabetes* 1997, **46**:1257-1263.
  21. Constantinescu CC, Mukherjee J: **Performance evaluation of an Inveon PET preclinical scanner.** *Phys Med Biol* 2009, **54**:2885-2899.
  22. Schinagel DA, Span PN, Oyen WJ, Kaanders JH: **Can FDG PET predict radiation treatment outcome in head and neck cancer? Results of a prospective study.** *Eur J Nucl Med Mol Imaging* 2011, **38**:1449-1458.
  23. Lowell BB, Flier JS: **Brown adipose tissue, beta 3-adrenergic receptors, and obesity.** *Annu Rev Med* 1997, **48**:307-316.
  24. Delellis JA, Liu LF, Belury MA, Rim JS, Shin S, Lee K: **Beta(3)-adrenergic signaling acutely down regulates adipose triglyceride lipase in brown adipocytes.** *Lipids* 2010, **45**:479-489.
  25. Baba S, Engles JM, Huso DL, Ishimori T, Wahl RL: **Comparison of uptake of multiple clinical radiotracers into brown adipose tissue under cold-stimulated and nonstimulated conditions.** *J Nucl Med* 2007, **48**:1715-1723.
  26. Seale P, Conroe HM, Estall J, Kajimura S, Frontini A, Ishibashi J, Cohen P, Cinti S, Spiegelman BM: **Prdm16 determines the thermogenic program of subcutaneous white adipose tissue in mice.** *J Clin Invest* 2011, **121**:96-105.

doi:10.1186/2191-219X-1-30

**Cite this article as:** Mirbolooki et al.: Quantitative assessment of brown adipose tissue metabolic activity and volume using  $^{18}\text{F}$ -FDG PET/CT and  $\beta$ 3-adrenergic receptor activation. *EJNMMI Research* 2011 **1**:30.

**Submit your manuscript to a SpringerOpen<sup>®</sup> journal and benefit from:**

- Convenient online submission
- Rigorous peer review
- Immediate publication on acceptance
- Open access: articles freely available online
- High visibility within the field
- Retaining the copyright to your article

---

Submit your next manuscript at ► [springeropen.com](http://springeropen.com)