

UC Irvine

UC Irvine Previously Published Works

Title

Effect of adipose tissue-derived stem cell injection in a rat model of urethral fibrosis.

Permalink

<https://escholarship.org/uc/item/66j812z7>

Journal

Canadian Urological Association Journal, 10(5-6)

ISSN

1911-6470

Authors

Sangkum, Premsant

Yafi, Faysal

Kim, Hogyoung

et al.

Publication Date

2016

DOI

10.5489/cuaj.3435

Peer reviewed

Effect of adipose tissue-derived stem cell injection in a rat model of urethral fibrosis

Premsant Sangkum, MD;¹ Faysal A. Yafi, MD;² Hogyoun Kim, PhD;² Mostafa Bouljihad, PhD;³ Manish Ranjan, PhD;² Amrita Datta, PhD;² Sree Harsha Mandava, MD;² Suresh C Sikka, PhD;² Asim B. Abdel-Mageed, PhD;² Wayne J.G. Hellstrom, MD²

¹Division of Urology, Ramathibodi Hospital, Mahidol University, Bangkok, Thailand; ²Department of Urology, Tulane University School of Medicine, New Orleans, LA, United States; ³Division of Comparative Pathology, Tulane National Primate Research Center, Covington, LA, United States

Cite as: *Can Urol Assoc J* 2016;10(5-6):E175-80. <http://dx.doi.org/10.5489/auaj.3435>
Published online May 12, 2016.

Abstract

Introduction: We sought to evaluate the therapeutic effect of adipose tissue-derived stem cells (ADSCs) in a rat model of urethral fibrosis.

Methods: Eighteen (18) male Sprague-Dawley rats (300–350 g) were divided into three groups: (1) sham (saline injection); (2) urethral fibrosis group (10 µg transforming growth factor beta 1 (TGF-β1) injection); and (3) ADSCs group (10 µg TGF-β1 injection plus 2 × 10⁵ ADSCs). Rat ADSCs were harvested from rat inguinal fat pads. All study animals were euthanized at two weeks after urethral injection. Following euthanasia, rat urethral tissue was harvested for histologic evaluation. Type I and III collagen levels were quantitated by Western blot analysis.

Results: TGF-β1 injection induced significant urethral fibrosis and increased collagen type I and III expression (p<0.05). Significant decrease in submucosal fibrosis and collagen type I and III expression were noted in the ADSCs group compared with the urethral fibrosis group (p<0.05). TGF-β1 induced fibrotic changes were ameliorated by injection of ADSCs.

Conclusions: Local injection of ADSCs in a rat model of urethral fibrosis significantly decreased collagen type I and III. These findings suggest that ADSC injection may prevent scar formation and potentially serve as an adjunct treatment to increase the success rate of primary treatment for urethral stricture disease. Further animal and clinical studies are needed to confirm these results.

Introduction

Urethral stricture disease is a scarring process of the urethral mucosa and the surrounding spongy tissue of the corpus spongiosum.¹ The reported estimated incidence of urethral stricture disease in an older veterans population is 0.6%.² The incidence of urethral stricture diagnoses among Medicare beneficiaries was 1.4% in 1992 and

0.9% in 2001, respectively.³ Various modalities are available for the treatment of urethral strictures, including urethral dilatation, direct visual internal urethrotomy (DVIU), and various urethroplasty techniques. The long-term recurrence-free rates after DVIU and urethral dilatation remain quite poor.⁴ Urethroplasty remains the standard of care for urethral strictures, but recurrence rates as high as 15.6% have been reported following surgery.⁵ Factors predictive of treatment failure are not well-documented.⁵ However, long stricture length (>4–5 cm), lichen sclerosus, infectious or iatrogenic etiologies, prior urethroplasty, and failed endoscopic therapy are risk factors of urethroplasty failure.^{6,7} Current adjunctive treatments that aim to improve treatment outcomes include injection of mitomycin c and steroids.^{8–10} Results of these different treatment options remain inconsistent and, as such, none of these modalities have been widely adopted.

Stem cells have the ability to undergo self-renewal and multilineage differentiation, and to form terminally differentiated cells.¹¹ Furthermore, a number of animal studies have demonstrated that mesenchymal stem cells have antifibrotic properties that can reduce fibrosis in the lung, kidney, and liver.^{12–14} We sought to evaluate the potential therapeutic benefits of adipose-derived stem cell (ADSCs) therapy in decreasing fibrotic tissue in a rat model of urethral fibrosis.

Methods

Study design

These experiments were performed according to the American Guidelines for the Ethical Care of Animals, and were approved by the Tulane University Animal Care and Use committee. A total of 18 adult male Sprague-Dawley rats (300–350 g) were purchased from Harlan Laboratories (Indianapolis, IN, U.S.) and housed in a regulated environment with a 12-hour light and dark cycle in an approved

experimental laboratory. The animals had free access to food and water. Animals were randomized into three equal groups: (1) sham (saline injection to urethra); (2) urethral fibrosis (10 µg transforming growth factor beta 1 (TGF-β1; Aviscera Bioscience, Santa Clara, CA, U.S.) injection); and (3) ADSC (10 µg TGF-β1 injection plus 2x10⁵ ADSCs). All rats were euthanized at two weeks following normal saline or TGF-β1 or TGF-β1 plus ADSCs injection. Urethral tissues were harvested and divided into two pieces for further analysis. Histological assessment of urethral tissues was then performed. Type I and III collagen levels were evaluated by Western blot analysis.

Adipose tissue-derived stem cell isolation and culture

ADSCs were harvested from the inguinal fat tissue of a donor male Sprague-Dawley rat (300–350 g). A lower abdominal skin incision was made and the fat pads around both sides of the inguinal area and spermatic cord were excised. Approximately 1 g of fresh inguinal fat tissue was washed three times in Dulbecco's phosphate-buffered saline (DPBS) and minced on ice using a sterile blade into three 1 mm pieces. The minced tissue was suspended in 2 mg/ml of collagenase type-I (GIBCO, Invitrogen, Carlsbad, CA, U.S.) dissolved in DPBS. The tissue/collagenase suspension was incubated at 37°C in a shaking water bath for 2.5 hours. The tissue suspension was then filtered first through a 70 µm, followed by 40 µm, cell strainer to remove the tissue debris. Following this, mature adipocytes were removed by centrifugation (1500 g for 10 minutes). The formed pellet was then suspended in DPBS and centrifuged again. The resulting stromal vascular fraction pellet was suspended and incubated for two minutes in red blood cell lysis solution (0.15 M ammonium chloride, 10 mM potassium bicarbonate and 0.1 mM EDTA). ADSCs were washed in 2 ml of 1% bovine serum albumin (Sigma-Aldrich, St. Louis, MO, U.S.), suspended in Dulbecco's modified eagle's medium (DMEM)/F12 medium (GIBCO, Invitrogen, Carlsbad, CA, U.S.) supplemented with 20% fetal bovine serum and 1% antibiotic-antimycotic solution (penicillin G, streptomycin, and amphotericin B; Mediatech, Herndon, VA, U.S.), and maintained at 37°C in a cell culture incubator with 5% CO₂.

Flow cytometry

The rat ADSCs (passage ≤3) were evaluated for viability and stained for flow cytometry analysis, as previously described by Donnenberg.¹⁵ Briefly, 2 x 10⁵ cells were suspended in PBS and were incubated with anti-rat monoclonal antibodies for CD29, CD45, CD90, and CD105.¹⁶ Also, 2 x 10⁵ rat ADSCs were suspended in 50 µL PBS with anti-human CD90 or anti-human CD105 conjugated with either phycoerythrin or fluorescein isothiocyanate (BD Biosciences,

Franklin Lakes, NJ, U.S.) in 50 µL of PBS for 30 minutes in the dark at 4°C. The conjugated cells were washed thrice followed by analysis on a fluorescence-activated cell sorter (FACSCalibur; BD Biosciences, Franklin Lakes, NJ, U.S.). Data acquisition and analysis were performed using Cell Quest software (Becton Dickinson, Franklin Lakes, NJ, U.S.).

Urethral injection procedure

The urethral injection procedure was performed as previously described.¹⁷ Briefly, each rat was anesthetized with 100 mg/kg ketamine (NWI Veterinary Supply, Boise, ID, U.S.) and 10 mg/kg xylazine (Akorn, Decatur, IL, U.S.) intraperitoneally. The rats were placed in the supine position. To facilitate urethral exposure and prevent urethral injury, a lubricated urinary catheter (polyethylene tube, 0.61 mm in diameter [equal to 1.8 French]) was gently inserted into the urethra. A small penoscrotal incision was created and the rat urethra was meticulously dissected. In the sham group, 0.05 ml normal saline was injected into the urethra at the 3 and 9 o'clock positions with a 30-gauge needle. The other two groups were injected with 10 µg of TGF-β1 (0.05 ml) using the same technique in order to induce urethral fibrosis. In the ADSCs group, 2 x 10⁵ ADSCs were injected into the same area immediately after TGF-β1 injection. A non-absorbable suture was placed into the corpus cavernosum at the same level of the urethral injection to serve as a landmark for future site identification. The penile skin was approximated with 4-0 interrupted absorbable sutures.

The rats were euthanized at two weeks following the urethral injection. The urethral tissues were harvested and stored for further analysis. The same investigator performed all injections and sacrifice procedures.

Histology

The rat urethral specimens were harvested and fixed in 10% buffered neutral formalin and processed using routine histological methods. Haematoxylin and eosin (H&E) and Masson's trichrome (MT) stained urethral cross sections (4–6 µm thick) were examined using a digital camera (Leica EC3, Leica Microsystems, Heerbrugg, Switzerland) coupled with an optical microscope (Leica Model DM 2500; Leica Microsystems CMS, Weltzar, Germany). The degree of fibrosis was evaluated and described as minimal, mild, moderate, and severe.¹⁷ All sections were reviewed by the same pathologist, who was blinded to the study design.

Western blot

Urethral tissue was collected and samples were prepared by homogenizing in radioimmunoprecipitation assay lysis buffer (Santa Cruz Biotechnology, Santa Cruz, CA, U.S.).

Results

Characterization of ADSCs

ADSCs were isolated from the harvested inguinal adipose tissue of a donor rat, and were passaged when 80% confluence was reached. To ascertain the characteristics of ADSCs, flow cytometric analysis was performed. The ADSCs were strongly positive for mesenchymal stem cell surface markers CD29 (97.48%), CD90 (98.48%), and CD105 (96.16%), whereas they were negative (0.00%) for hematopoietic stem cell marker CD45 (Figs. 1A–D). Furthermore, rat ADSCs were also negative for anti-human CD90 (0.77%) as well as anti-human CD105 (0.22%), establishing the specificity of anti-rat antibodies. The last panel revealed the unstained rat ADSCs isotypes (Fig. 1G).

Histology

Comparative microscopic evaluation of representative H&E and MT-stained urethral cross-sections revealed normal urethral structure without submucosal fibrosis in the sham group, whereas there was moderate fibrosis with densely packed collagenous stroma involving submucosal tissue in the positive control group. In contrast, there was only mild submucosal urethral fibrosis in the ADSC group (Fig. 2).

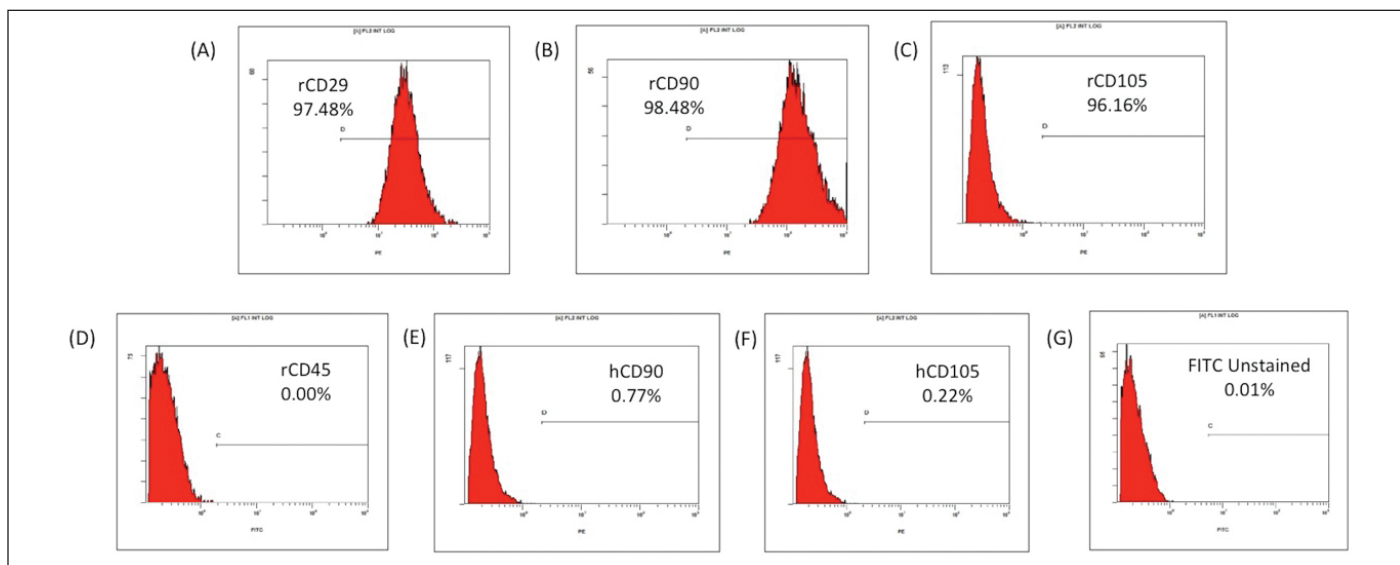

Fig. 1. Characterization of adipose tissue-derived stem cells (ADSCs). Flow cytometric analysis of early passage rat ADSCs depicting positive expression for: **(A)** CD29 (97.48%); **(B)** CD90 (98.48%); **(C)** CD105 (96.16%); and **(D)** negative expression for CD45 (0.00%). Rat ADSCs were also negative for anti-human: **(E)** CD90 (0.77%) and **(F)** CD105 (0.22%), further verifying the specificity of the anti-rat antibodies. **(G)** Unstained ADSC isotypes are shown.

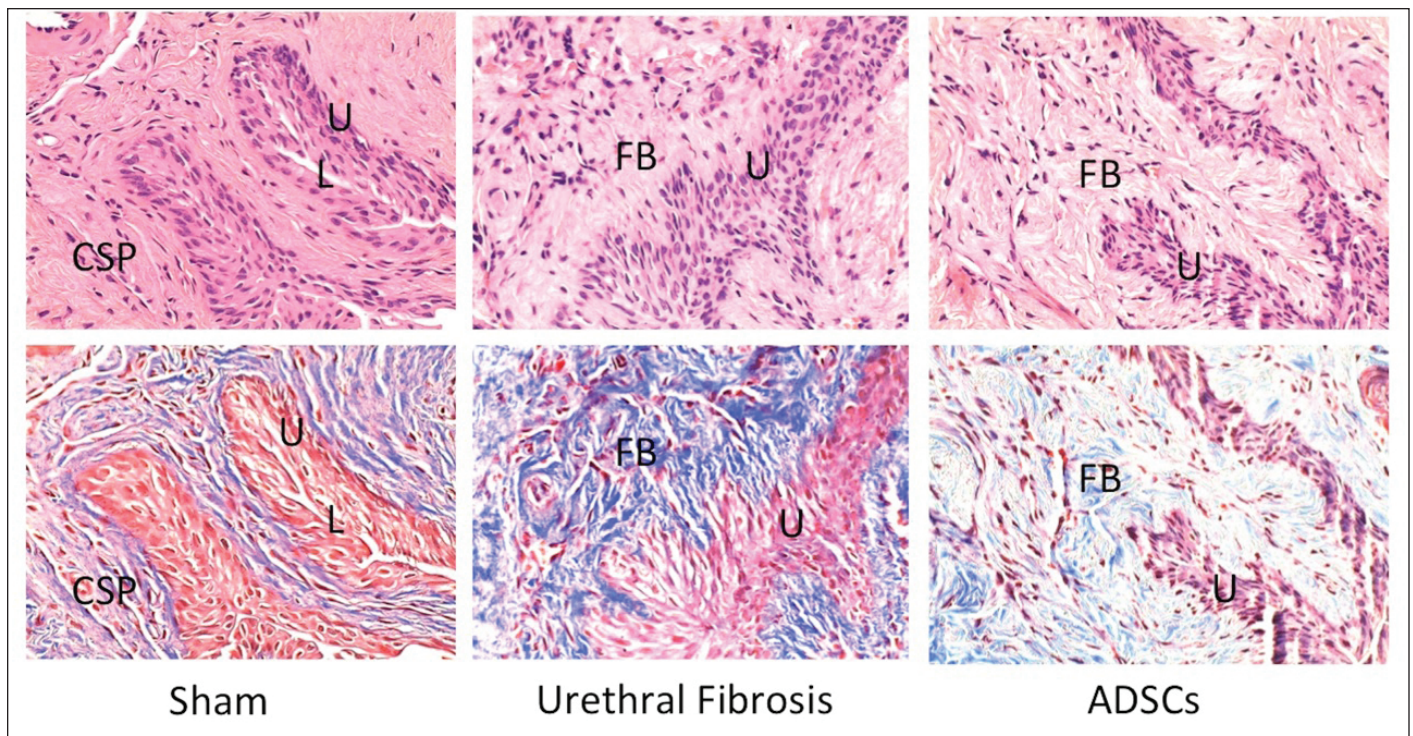

Fig. 2. Histological assessments of the rat urethral tissue sections (top-H&E stain, bottom-MT stain, x400) demonstrate normal urothelium surrounded by smooth muscle cells without fibrosis in the sham group, moderate submucosal fibrosis with disorganized densely packed collagenous stroma in the urethral fibrosis group, and mild submucosal fibrosis in the ADSC group. Urethral lumen (L), urothelium (U), fibrosis (FB), corpus spongiosum (CSP).

Western blot analysis

Representative chemiluminescence images of blotted membranes containing protein extract from all three groups are shown in Fig. 3. Western blot analysis demonstrated significantly increased expression of type I and type III collagen levels in the urethral fibrosis group as compared to the sham group. In the ADSC group, there was a significant decrease in collagen type I and III expression ($p < 0.05$) in comparison with the urethral fibrosis group. Western blot analysis of the expression of collagen corroborated with the histologic findings.

Discussion

Stem cells are undifferentiated cells that have self-renewal capabilities and are able to differentiate into mature non-regenerative and effector cells.^{19,20} Currently, stem cells can be obtained from embryos, gestational tissue, adult tissue, and using advanced reprogramming techniques. Adult stem cells can be isolated from various sources, such as bone marrow, adipose tissue, peripheral blood, connective tissue of dermis, skeletal muscle, etc.¹⁸ There is an abundance of stem cells in adipose tissue and this is an ideal stem cell source because it can be easily obtained by using a minimally invasive approach. ADSCs are autologous stem cells, which eliminates the risk of rejection and immunosuppres-

sion. Furthermore, there are no obvious ethical concerns with using ADSCs, compared to embryonic stem cells.¹⁸

The study by Liu et al demonstrated that human ADSCs have the capacity to differentiate into urothelium-like cells when co-cultured with urothelial cells.¹⁹ Furthermore, several animal studies determined that the administration of mesenchymal-derived stem cells significantly reduced fibrosis in the lung, kidney, and liver.¹²⁻¹⁴ There are, however, no reports of stem cell-based therapy in the clinical management of urethral stricture disease. Our study is a proof-of-concept study that demonstrates that local injection of ADSCs prevents fibrosis induced by TGF- β 1 injection.

ADSC injection therapy has been previously studied in a rat model of Peyronie's disease.^{21,22} Local injection of ADSCs into the tunica albuginea decreased Peyronie's-like changes by decreasing the expression of tissue inhibitors of metalloproteinases (TIMPs) and increasing expression of matrix metalloproteinases (MMPs), which resulted in decreased elastosis and fibrosis.^{21,22} Urethral stricture disease and Peyronie's disease have similar fibrotic properties despite involving different anatomic locations. Both conditions are characterized by the formation of fibrous tissue with the same types of collagen.²³⁻²⁶ These findings support our observations that local ADSC injection can decrease fibrosis and collagen type I and type III expression in rat urethral tissue. To the best of our knowledge, this is the first animal study

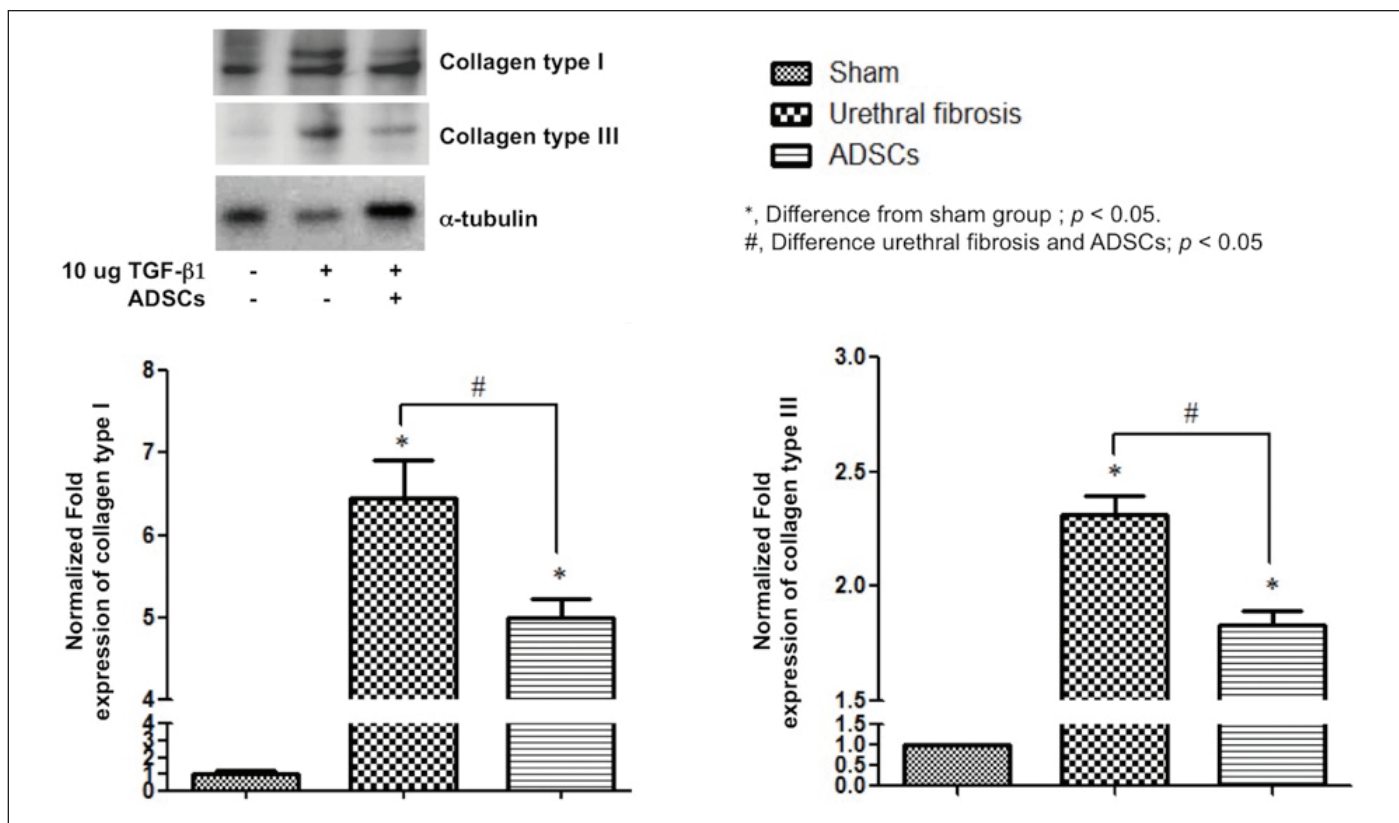

Fig. 3. Representative Western blot demonstrating significantly increased collagen type I and type III in the urethral fibrosis group, whereas there is a significant decrease of collagen type I and type III in the ADSC group. Densitometry demonstrating relative density values of collagen proteins expressed as protein expression relevant to α -tubulin control. Results are expressed as mean \pm standard errors ($p < 0.05$ is significant, using GraphPad Prism 5.0).

that has investigated the effect of ADSCs-based injection therapy in a model of urethral fibrosis.

In recent years, stem cell-seeded tissue engineering has been investigated for the surgical treatment of urethral strictures.^{27,28} The concept of the tissue engineering approach is using natural or synthetic matrices (scaffolds) to provide proper position and orientation to promote tissue regeneration.^{19,29} Cell-seeding helps promote the regeneration or reconstruction of new functional tissue. The synthetic matrices or scaffolds are degraded and eventually replaced by an extracellular matrix secreted by the invading cells.^{19,30} ADSCs seeded on a porous silk fibrin scaffold have been successfully used to repair a rabbit urethral defect. Histological examination revealed spontaneous angiogenesis with urethral epithelium and smooth muscle regeneration in the ADSC-seeded group compared to the simple porous silk fibrin scaffold or the control group.²⁸

Autologous grafts (buccal, bladder mucosa, lingual, etc.) or flaps have been widely accepted and adopted for use during urethral reconstruction, particularly in the setting of recurrent or complex urethral strictures. Our study demonstrates that ADSC injection therapy significantly reduced tissue fibrosis and collagen expression. Stem cell-based injection therapy to the area of a graft-augmented urethro-

plasty would be more practical and easily translatable to clinical practice. We hypothesize that additional injections of autologous ADSCs may improve the outcomes and potentially decrease the recurrence rates after either graft or flap urethroplasty procedures. Further animal and clinical studies are warranted to validate this concept.

One of the limitations of our study is the animal model used. There is no universally accepted animal model for study of urethral stricture disease. The rat model of TGF- β 1 induced-urethral fibrosis is a novel animal model of urethral fibrosis. Based on our previously published study, we observed a number of TGF- β 1 receptors in both human and rat urethras, and there was a significant increase in collagen type I and III expression following TGF- β 1 injection in the same manner as in human urethral stricture specimens.¹⁷ Furthermore, researchers have demonstrated that halofuginone, which is a specific inhibitor of TGF- β 1 up-regulation, can prevent urethral fibrosis formation in rat urethra.^{31,32} As such, we postulate this animal model to be suitable for our proof-of-concept study to evaluate the effects of ADSC injections. Our study was focused on the prevention of scar or fibrosis formation. Therapeutic benefits of ADSC injection may not be the same in urethral stricture patients who already have fibrotic scar. However, our findings suggest

that ADSC injection potentially decreases or prevents scar formation and may potentially serve as an adjunct treatment to increase the success rate of primary treatment for urethral stricture disease patients. Further studies are needed to validate these findings and the potential role of ADSCs injection in urethral stricture patients.

Conclusion

Local injection of ADSCs significantly attenuates urethral tissue fibrosis, specifically collagen type I and III expression, in a rat model of urethral fibrosis. This data suggests a potential role for ADSC injection therapy in the adjunctive treatment of urethral stricture disease.

Competing interests: Dr. Hellstrom has been an Advisory Board member for Abbvie, Allergan, AMS, Astellas, Coloplast, Endo, Lipocine, Pfizer, and Repron; a Speakers' Bureau member for Endo, Menarini; has received grants/honoraria from Endo/Auxillium; and has participated in clinical trials for Coloplast and NERI. The remaining authors declare no competing financial or personal interests.

This paper has been peer-reviewed.

References

- Lumen N, Hoebcke P, Willemsen P, et al. Etiology of urethral stricture disease in the 21st century. *J Urol* 2009;182:983-7. <http://dx.doi.org/10.1016/j.juro.2009.05.023>
- Santucci RA, Joyce GF, Wise M. Male urethral stricture disease. *J Urol* 2007;177:1667-74. <http://dx.doi.org/10.1016/j.juro.2007.01.041>
- Anger JT, Santucci R, Grossberg AL, et al. The morbidity of urethral stricture disease among male medicare beneficiaries. *BMC Urol* 2010;10:3. <http://dx.doi.org/10.1186/1471-2490-10-3>
- Veeratterapillay R, Pickard RS. Long-term effect of urethral dilatation and internal urethrotomy for urethral strictures. *Curr Opin Urol* 2012;22:467-73. <http://dx.doi.org/10.1097/MOU.0b013e32835621a2>
- Meeks JJ, Erickson BA, Granieri MA, et al. Stricture recurrence after urethroplasty: A systematic review. *J Urol* 2009;182:1266-70. <http://dx.doi.org/10.1016/j.juro.2009.06.027>
- Kinnaird AS, Levine MA, Ambati D, et al. Stricture length and etiology as preoperative independent predictors of recurrence after urethroplasty: A multivariate analysis of 604 urethroplasties. *Can Urol Assoc J* 2014;8:E296-300. <http://dx.doi.org/10.5489/cuaj.1661>
- Breyer BN, McAninch JW, Whitson JM, et al. Multivariate analysis of risk factors for long-term urethroplasty outcome. *J Urol* 2010;183:613-7. <http://dx.doi.org/10.1016/j.juro.2009.10.018>
- Rivers TA, Campbell JT, Greene LF. Treatment of urethral strictures by intralesional injections of steroids, internal urethrotomy and intubation with silastic catheter. *J Urol* 1974;111:502-3.
- Mazdak H, Meshki I, Ghassami F. Effect of mitomycin C on anterior urethral stricture recurrence after internal urethrotomy. *Eur Urol* 2007;51:1089-92; discussion 92. <http://dx.doi.org/10.1016/j.eururo.2006.11.038>
- Redshaw JD, Broghammer JA, Smith TG, et al. Intralesional injection of mitomycin C at transurethral incision of bladder neck contracture may offer limited benefit: TURNS study group. *J Urol* 2015;193:587-92. <http://dx.doi.org/10.1016/j.juro.2014.08.104>
- Bunnell BA, Flaot M, Gagliardi C, et al. Adipose-derived stem cells: Isolation, expansion and differentiation. *Methods* 2008;45:115-20. <http://dx.doi.org/10.1016/j.ymeth.2008.03.006>
- Alfarano C, Roubeix C, Chaaya R, et al. Intraparenchymal injection of bone marrow mesenchymal stem cells reduces kidney fibrosis after ischemia-reperfusion in cyclosporine-immunosuppressed rats. *Cell Transplant* 2012;21:2009-19. <http://dx.doi.org/10.3727/096368912X640448>
- Moodley Y, Atienza D, Manuelpillai U, et al. Human umbilical cord mesenchymal stem cells reduce fibrosis of bleomycin-induced lung injury. *Am J Pathol* 2009;175:303-13. <http://dx.doi.org/10.2353/ajpath.2009.080629>
- Zhao W, Li JJ, Cao DY, et al. Intravenous injection of mesenchymal stem cells is effective in treating liver fibrosis. *World J Gastroenterol* 2012;18:1048-58. <http://dx.doi.org/10.3748/wjg.v18.i10.1048>
- Donnenberg VS, Donnenberg AD, Zimmerlin L, et al. Localization of CD44 and CD90 positive cells to the invasive front of breast tumors. *Cytometry B Clin Cytom* 2010;78:287-301. <http://dx.doi.org/10.1002/cyto.b.20530>
- Ma L, Yang Y, Sikko SC, et al. Adipose tissue-derived stem cell-seeded small intestinal submucosa for tunica albuginea grafting and reconstruction. *Proc Natl Acad Sci USA* 2012;109:2090-5. <http://dx.doi.org/10.1073/pnas.1113810109>
- Sangkum P, Gokce A, Tan RB, et al. TGF-beta1 induced urethral fibrosis in a rat model. *J Urol* 2015;194:820-7. <http://dx.doi.org/10.1016/j.juro.2015.02.014>
- Kim H, Naura AS, Errami Y, et al. Cordycepin blocks lung injury-associated inflammation and promotes BRCA1-deficient breast cancer cell killing by effectively inhibiting PARP. *Mol Med* 2011;17:893-900.
- Fu Q, Cao YL. Tissue engineering and stem cell application of urethroplasty: From bench to bedside. *Urology* 2012;79:246-53. <http://dx.doi.org/10.1016/j.urol.2011.08.043>
- Blau HM, Brazelton TR, Weimann JM. The evolving concept of a stem cell: Entity or function? *Cell* 2001;105:829-41. [http://dx.doi.org/10.1016/S0092-8674\(01\)00409-3](http://dx.doi.org/10.1016/S0092-8674(01)00409-3)
- Gokce A, Abd Elmageed ZY, Lasker GF, et al. Adipose tissue-derived stem cell therapy for prevention and treatment of erectile dysfunction in a rat model of Peyronie's disease. *Andrology* 2014;2:244-51. <http://dx.doi.org/10.1111/j.2047-2927.2013.00181.x>
- Castiglione F, Hedlund P, Van der Aa F, et al. Intratunical injection of human adipose tissue-derived stem cells prevents fibrosis and is associated with improved erectile function in a rat model of Peyronie's disease. *Eur Urol* 2013;63:551-60. <http://dx.doi.org/10.1016/j.eururo.2012.09.034>
- Cavalcanti AG, Costa WS, Baskin LS, et al. A morphometric analysis of bulbar urethral strictures. *BJU Int* 2007;100:397-402. <http://dx.doi.org/10.1111/j.1464-410X.2007.06904.x>
- Da-Silva EA, Sampaio FJ, Dornas MC, et al. Extracellular matrix changes in urethral stricture disease. *J Urol* 2002;168:805-7. [http://dx.doi.org/10.1016/S0022-5347\(05\)64747-7](http://dx.doi.org/10.1016/S0022-5347(05)64747-7)
- Somers KD, Sismour EN, Wright GL Jr, et al. Isolation and characterization of collagen in Peyronie's disease. *J Urol* 1989;141:629-31.
- Luangkhot R, Rutchik S, Agarwal V, et al. Collagen alterations in the corpus cavernosum of men with sexual dysfunction. *J Urol* 1992;148:467-71.
- Wu S, Liu Y, Bharadwaj S, et al. Human urine-derived stem cells seeded in a modified 3D porous small intestinal submucosa scaffold for urethral tissue engineering. *Biomaterials* 2011;32:1317-26. <http://dx.doi.org/10.1016/j.biomaterials.2010.10.006>
- Zhang Y, Zhou Y, Jia LS, et al. Repairing urethral defect with adipose-derived mesenchymal stem cells seeded on a porous silk. *Jiangsu Med J* 2010;36:199-201.
- Shokeir AA, Harraz AM, El-Din AB. Tissue engineering and stem cells: Basic principles and applications in urology. *Int J Urol* 2010;17:964-73. <http://dx.doi.org/10.1111/j.1442-2042.2010.02643.x>
- Koh CJ, Atala A. Prospects for engineering the urinary tract. *Nephron Experimental Nephrology* 2004;98:e65-70. <http://dx.doi.org/10.1159/000080681>
- Nagler A, Gofrit O, Ohana M, et al. The effect of halofuginone, an inhibitor of collagen type I synthesis, on urethral stricture formation: In vivo and in vitro study in a rat model. *J Urol* 2000;164:1776-80. [http://dx.doi.org/10.1016/S0022-5347\(05\)67105-4](http://dx.doi.org/10.1016/S0022-5347(05)67105-4)
- Krane LS, Gorbachinsky I, Sirintrapun J, et al. Halofuginone-coated urethral catheters prevent periurethral spongiobrosis in a rat model of urethral injury. *J Endourol* 2011;25:107-12. <http://dx.doi.org/10.1089/end.2010.0514>

Correspondence: Dr. Wayne Hellstrom, Department of Urology, Tulane University School of Medicine, New Orleans, LA, United States; whellst@tulane.edu