

Lawrence Berkeley National Laboratory

Nuclear Science

Title

Anesthesia management of an aged patient with giant abdominal tumor and large hiatal hernia: A case report and literature review

Permalink

<https://escholarship.org/uc/item/6jt2h24c>

Authors

Xiang, Bingbing

Yi, Mingliang

Yin, Hong

et al.

Publication Date

2022

DOI

10.3389/fsurg.2022.921887

Copyright Information

This work is made available under the terms of a Creative Commons Attribution License, available at <https://creativecommons.org/licenses/by/4.0/>

Peer reviewed



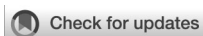

OPEN ACCESS

EDITED BY

Giuseppe Di Buono,
University of Palermo, Italy

REVIEWED BY

Manuel Ángel Gómez-Ríos,
A Coruña University Hospital Complex
(CHUAC), Spain
Giuseppe Accurso,
Azienda Ospedaliera Universitaria Policlinico
Paolo Giaccone, Italy

*CORRESPONDENCE

Feng Yuan
307037664@qq.com;
Rui Chen
153131472@qq.com

SPECIALTY SECTION

This article was submitted to Visceral Surgery, a section of the journal Frontiers in Surgery

RECEIVED 16 April 2022

ACCEPTED 26 September 2022

PUBLISHED 25 October 2022

CITATION

Xiang B, Yi M, Yin H, Chen R and Yuan F (2022) Anesthesia management of an aged patient with giant abdominal tumor and large hiatal hernia: A case report and literature review. *Front. Surg.* 9:921887. doi: 10.3389/fsurg.2022.921887

COPYRIGHT

© 2022 Xiang, Yi, Yin, Chen and Yuan. This is an open-access article distributed under the terms of the [Creative Commons Attribution License \(CC BY\)](https://creativecommons.org/licenses/by/4.0/). The use, distribution or reproduction in other forums is permitted, provided the original author(s) and the copyright owner(s) are credited and that the original publication in this journal is cited, in accordance with accepted academic practice. No use, distribution or reproduction is permitted which does not comply with these terms.

Anesthesia management of an aged patient with giant abdominal tumor and large hiatal hernia: A case report and literature review

Bingbing Xiang, Mingliang Yi, Hong Yin, Rui Chen* and Feng Yuan*

Department of Anesthesiology, Chengdu Fifth People's Hospital (The Second Clinical Medical College, Geriatric Diseases Institute of Chengdu/Cancer Prevention and Treatment Institute of Chengdu, Affiliated Fifth People's Hospital of Chengdu University of Traditional Chinese Medicine), Chengdu, China

Introduction: A giant abdominal tumor with a large hiatal hernia remains a rare disease with few studies regarding its implications in anesthesia. A large hiatal hernia may compress the heart and cause arrhythmia and even cardiac arrest, which greatly increases the risks and challenges of anesthesia management.

Case description: We present a case in which a patient with a giant abdominal desmoid tumor and large hiatal hernia experienced a critical situation during anesthesia and surgery.

Conclusions: It is a great challenge for anesthesiologists to manage a patient's respiratory system and circulation. Careful perioperative management and optimized multidisciplinary teams are the key factors in the successful management of this rare condition. In addition, awake endotracheal intubation, ventilation preserving spontaneous breathing and target-directed fluid therapy play an essential role in anesthesia management.

KEYWORDS

aggressive fibromatosis, hiatal hernia, anesthesia management, arrhythmia, case report

Introduction

Hiatal hernia is not a rare complication, but it can be a serious complication of giant abdominal tumors caused by increased intra-abdominal pressure (1). A large hiatal hernia can increase intrathoracic pressure and compress the heart and even cause arrhythmia and cardiac arrest, which greatly increases the risks of anesthesia and the challenges of perioperative management (2–5). We present a case in which a patient with a giant abdominal tumor and large hiatal hernia experienced a critical situation during anesthesia and surgery (Figure 1).

Abbreviations

CECT, contrast enhanced computed tomography; MDT, multidisciplinary team; BP, blood pressure; ECG, electrocardiogram; SpO₂, saturation of pulse oxygen; CO, cardiac output; SVR, systemic vascular resistance; SV, stroke volume; SVV, stroke volume variation; ETCO₂, end-tidal carbon dioxide; ICU, intensive care unit.

Written informed consent was obtained from the patient, and this manuscript adheres to the CARE reporting guidelines.

Case description

An 82-year-old female (weight, 41.5 kg; height, 155 cm) was admitted for a large abdominal mass (Figure 2). The patient had a history of hypertension and valvular heart disease. Contrast-enhanced computed tomography (CECT) scans of the abdomen revealed a giant tumor (15.5 cm × 18.1 cm × 26.5 cm) located in the abdominal and pelvic cavities with moderate ascites. CECT of the chest revealed a large hiatal hernia within the intrathoracic stomach located just behind the heart and part of the ascites herniated into the thoracic cavity (Figure 3). Doppler echocardiography was also performed and revealed an enlarged left atrium, severe tricuspid regurgitation, moderate pulmonary hypertension, moderate mitral regurgitation, and decreased left ventricular diastolic function. In addition, pulmonary function tests demonstrated mild obstructive ventilatory dysfunction and a severe reduction in ventilatory reserve rate (56%). The laboratory examinations revealed that the NT-proBNP level was 5475 cpng/ml.

According to the recommendation of the multidisciplinary team (MDT), the abdominal tumor was first excised under general anesthesia with tracheal intubation. Since the

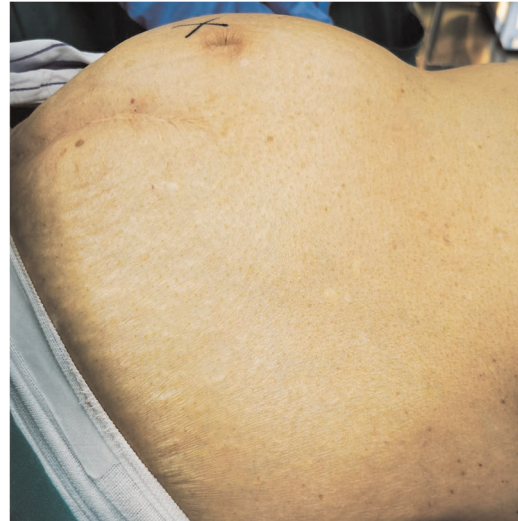

FIGURE 2 Physical examination showed obvious periumbilical eminence and palpable abdominal mass measured about 30 cm × 30 cm × 30 cm.

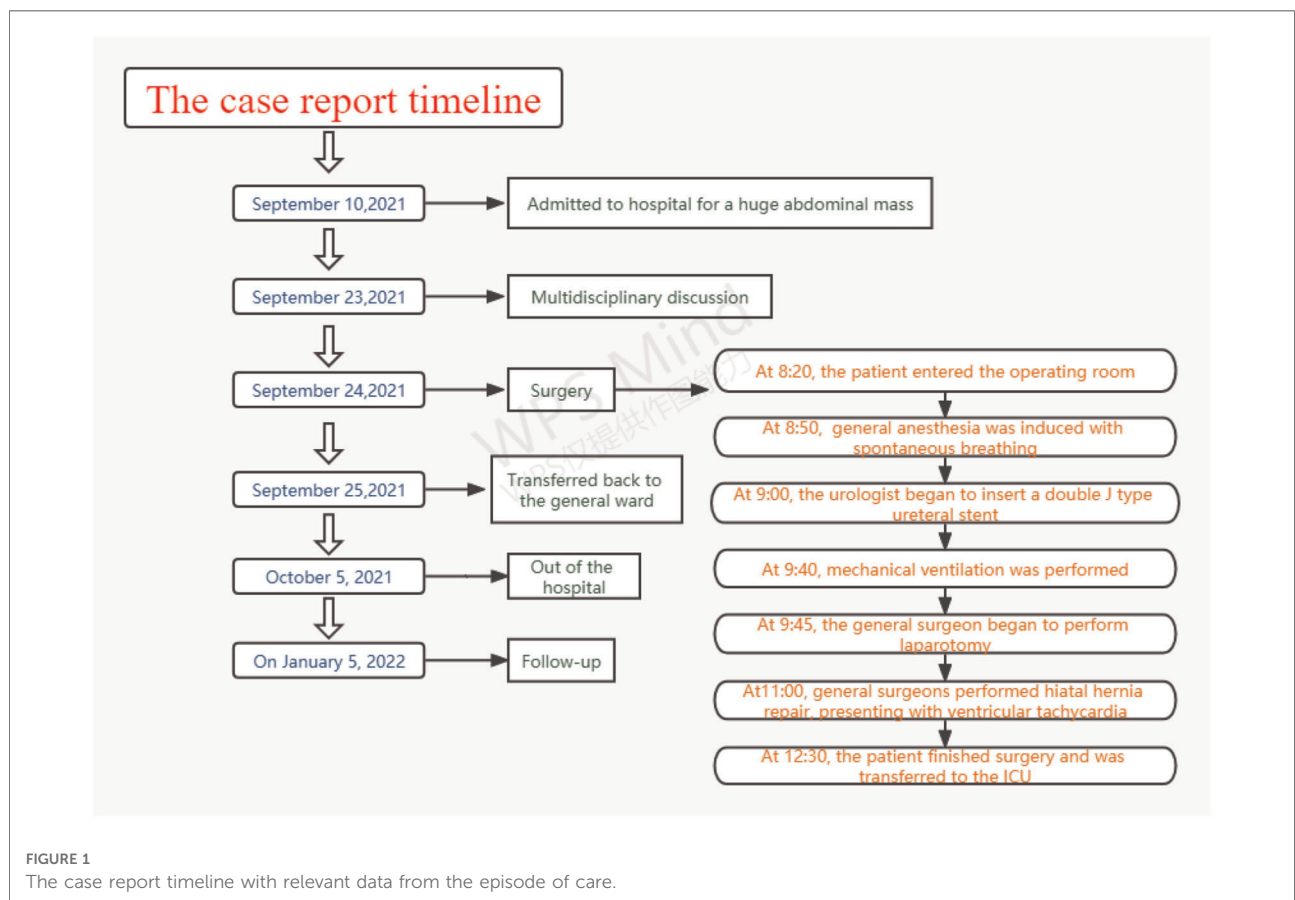

FIGURE 1 The case report timeline with relevant data from the episode of care.



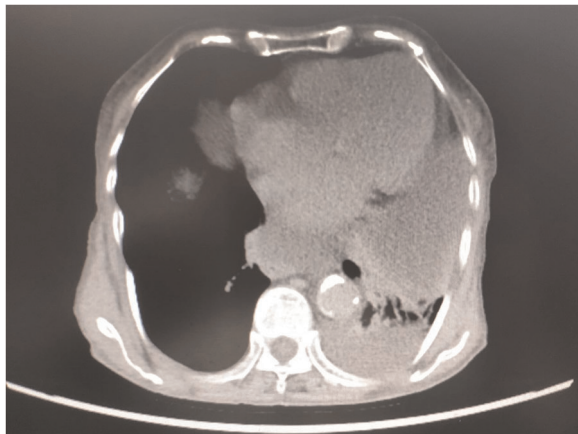

FIGURE 3
CECT of the chest revealed a large hiatal hernia within the intrathoracic stomach located just behind the heart, and part of the ascites herniated into the thoracic cavity.

neoplasms may have invaded the ureter, the urologist intended to insert a double *J*-type ureteral stent prior to surgery.

After the patient entered the operating room at 08:20, noninvasive blood pressure (BP), electrocardiogram (ECG) and saturation of pulse oxygen (SpO₂) were monitored. Her heart rate was 104 beats/min, her blood pressure was 150/81 mmHg, and her oxygen saturation was 89% under air inhalation. Before general anesthesia, radial artery catheterization and deep vein catheterization were performed under local anesthesia for continuous invasive blood pressure and cardiac output (CO) monitoring. At this point, her CO was 4.65 L/min, systemic vascular resistance (SVR) was 1,326 BSA, stroke volume (SV) was 57 ml, and stroke volume variation (SVV) was 13.9%.

Anesthesia induction was performed with continuous remifentanyl pumping at 0.1 µg/kg/min and dexmedetomidine pumping at 0.2 µg/kg/h at 08:50. The mucosa of the oral cavity, root of the tongue and throat were surface anesthetized with a 2% lidocaine nebulizer. Then, 2 ml of 2% lidocaine was extracted with a 5 ml syringe for thyrocricoid puncture, and endotracheal surface anesthesia was fully performed as the patient coughed. Minutes later, endotracheal intubation was performed using a fiberoptic bronchoscope while the patient was under sedation and still breathing spontaneously. Her breathing rate was 15 times/min, end-tidal carbon dioxide partial pressure (ETCO₂) was 34 mmHg, SpO₂ was 100%, BP was 127/47 mmHg, HR was 98 beats/min, CO was 4.98 L/min, SVR was 1,502 BSA, SV was 55 ml, and SVV was 12.9%. Subsequently, the patient was given continuous inhalation of 2% sevoflurane, and the urologist began to insert a double *J*-type ureteral stent.

At 9:35, the patient's breathing rate gradually decreased to approximately 10 times/min, with ETCO₂ at 46 mmHg. We

had to manually pinch the breathing balloon for ventilatory support. After her breathing rate decreased to 7 times/min at 9:40, mechanical ventilation was performed with an intravenous injection of 10 µg sufentanil. Due to the high airway pressure of 37 mmHg, 30 mg rocuronium was added intravenously. The patient's airway pressure was reduced to normal, with SpO₂ being 100% and ETCO₂ being 33 mmHg. However, her blood pressure dropped suddenly to 59/21 mmHg; her heart rate rose rapidly to 132 beats/min; and her CO was 2.34 L/min, SVR was 2,595 BSA, SV was 20 ml, and SVV was 15.9%. Immediately, 6 mg ephedrine was injected intravenously to raise blood pressure, and the general surgeons were requested to perform laparotomy to relieve intra-abdominal pressure. At 9:45, hemodynamics gradually stabilized after laparotomy and decompression. At that time, the patient's BP was 133/46 mmHg, HR was 81 beats/min, CO was 3.11 L/min, SVR was 2,875 BSA, SV was 33 ml, and SVV was 7.07%. When the abdominal mass was removed at 10:40, the patient's BP was 95/27 mmHg, HR was 77 beats/min, CO was 2.51 L/min, SVR was 2,222 BSA, SV was 33 ml, and SVV was 15.5%. Considering the patient's lack of volume due to SVV over 13%, fluid infusion of 500 ml was accelerated. Subsequently, the patient's hemodynamics stabilized, and SVV decreased to 7%. At 11:00, frequent premature ventricular followed by ventricular tachycardia were observed during hiatal hernia repair by general surgeons. We immediately ordered the surgeon to suspend the procedure, and the patient's heart rhythm returned to normal.

After surgery, the patient was transferred to the intensive care unit (ICU) with ventilation at 12:30, and her SpO₂ was 100%, ETCO₂ was 29 mmHg, BP was 101/30 mmHg, HR was 64 beats/min, CO was 2.90 L/min, SVR was 1,915 BSA, SV was 46 ml, and SVV was 6.59%. The endotracheal tube was removed in the ICU on the second day after surgery, and the patient was transferred back to the general ward. The patient fully recovered and was discharged home on the tenth day after surgery.

Follow-up

After being followed up for 3 months, the patient was free of abdominal discomfort, sweating, acid reflux, neurological complications or symptoms of heart failure. Meanwhile, there were no signs of recurrence through CT evaluation.

Discussion and conclusions

The patient was diagnosed with a giant abdominal tumor with large hiatal hernia and suffered from hypertension and valvular heart disease. In addition, postoperative histopathology of the tumor revealed a spindle cell tumor,

and the patient was eventually diagnosed with aggressive fibromatosis (**Figure 4**). Aggressive fibromatosis, also known as desmoid tumor or desmoid type fibromatosis, was first described by MacFarlane in 1,832 (6). It is a rare tumor of fibroblast origin; the tumor is benign pathologically, with no distant metastasis but local invasive growth (7, 8). The clinical symptoms of patients are usually characterized by hard and fixed masses with a long history, and some are accompanied by pain (9). The tumor can occur anywhere in the body, and the most common sites are the proximal extremities and abdomen (8, 9).

The patient developed a large hiatal hernia due to the abdominal mass that increased intra-abdominal pressure. CECT of the chest demonstrated that the stomach and part of the ascites had herniated into the thoracic cavity from the esophageal hiatus. It has been widely reported that gastrothorax can increase intrathoracic pressure and compress the heart and can even cause cardiac arrest (2, 3, 5, 10). The increased BNP level on admission in this case might indicate diastolic dysfunction due to cardiac compression (11). Once positive pressure mechanical ventilation is applied to the patient, the dramatically boosted intrathoracic pressure will crush the heart violently and cause a sharp drop in blood pressure. Therefore, auxiliary ventilation preserving the patient's spontaneous breathing was performed during the induction of anesthesia. When the patient is awake and breathing spontaneously, the diaphragm has a strong contractile force, which can prevent further tissue herniation and excessive pressure in the chest cavity (12, 13). Therefore, we adopted the awake endotracheal intubation technique and

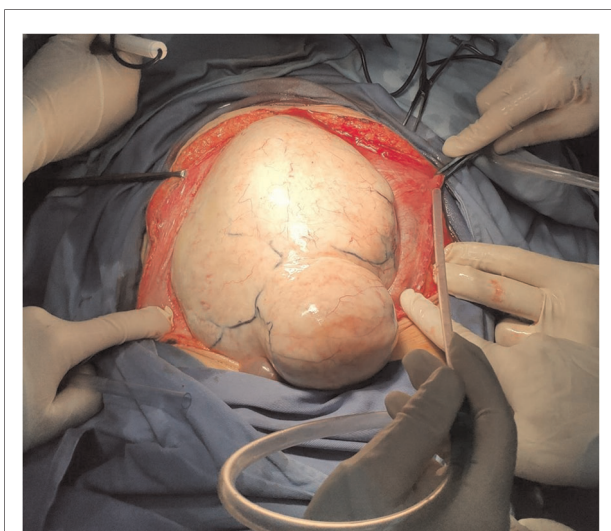

FIGURE 4

A single, giant tumor with smooth surface was observed after laparotomy, which eventually diagnosed as aggressive fibromatosis, characterized by hard and fixed masses with a long history.

avoided the use of muscle relaxants. However, due to prolonged sedation and anesthesia, the patient's breathing rate became progressively slower, which was something we did not foresee. After 50 min, positive pressure mechanical ventilation was eventually needed, and the muscle relaxant was administered intravenously. At this point, the patient's hemodynamics deteriorated suddenly and then were rapidly resuscitated, followed by laparotomy and decompression by the general surgeons.

A multidisciplinary team is very important for assessing perioperative risks and conducting individualized treatment protocols. The large mass compressed the gastrointestinal tract, resulting in delayed gastric emptying. Therefore, the patient was treated as having a full stomach to prevent aspiration of gastric contents during anesthesia induction. Awake endotracheal intubation can effectively avoid this situation. For severe valvular heart disease and hypertensive heart disease, the total volume and speed of fluid should be controlled during the perioperative period to avoid heart failure. Therefore, invasive arterial blood pressure and cardiac output were monitored dynamically during surgery. Based on continuous monitoring of CO and SVV, target-directed fluid therapy was adopted to maintain fluid balance and reduce cardiac volume load. Furthermore, the circulation and blood pressure plummeted rapidly when the tumor was removed due to a sharp decrease in the compression of the abdominal aorta and inferior vena cava. The patient was closely monitored at this time, and over time, fluids were replenished. Although rarely reported, patients with paraesophageal hernia may experience arrhythmia, including sinus tachycardia, atrial flutter, atrial fibrillation, supraventricular extrasystole and ventricular tachycardia (2, 4, 14–21). In this case, frequent premature ventricular followed by ventricular tachycardia were observed during the operation, which were closely monitored. Gnanenthiran et al (14), also reported a novel case of ventricular tachycardia caused by posterior cardiac compression from a large hiatal hernia. The literature written in English published from 1989 to 2022 was reviewed, and approximately 10 cases of arrhythmias caused by hiatal hernia have been reported (**Table 1**) (2, 4, 14–21).

In summary, giant abdominal desmoid tumors with large hiatal hernias remain a rare disease with few studies in the literature regarding its implications in anesthesia. Early resection of desmoid tumors and repair of hiatal hernias is an optimal treatment. It is a great challenge to anesthesiologists to manage the patient's respiratory system and circulation. Careful perioperative management and optimized multidisciplinary teams are the key factors in the successful management of this rare condition. In addition, sufficient preparation, rigorous monitoring, awake endotracheal intubation, ventilation preserving spontaneous breathing and target-directed fluid therapy play an essential role in anesthesia management.

TABLE 1 Clinical features of arrhythmia caused by hiatal hernia from published case reports.

Ref.	Year	Age	Sex	ECG	ECHO	CT or x-ray	Clinical features
Gleadle J et al. (15)	1989	65	F	Sinus tachycardia	Hiatal hernia compressing and displacing the heart	Very large hiatal hernia	Vomiting
Schilling RJ et al. (16)	1998	72	M	Atrial flutter with 2:1 AV block	Normal	Large mediastinal mass	Heart palpitations
Tursi A et al. (17)	2001	75	F	Supraventricular extrasystole, atypical right bundle branch block pattern	No information	Giant gastric hiatal hernia compressing LA	Weakness, dysphagia, heartburn
Gürgün C et al. (18)	2002	76	F	Atrial fibrillation	Normal	Cardiomegaly, a dome shaped air level overlapping cardiac silhouette	Dyspnea
Duygu H et al. (19)	2008	79	F	Atrial fibrillation	TR, MR, high PAP	Hiatal hernia	Chest pain
Patel A et al. (4)	2014	80	F	Atrial flutter	High PAP	Large hiatal hernia	Failure to thrive and weakness
Cristian DA et al. (20)	2015	77	F	Atrial fibrillation	Mass compressing LA, MR	Large shadow overlapping the heart	Dyspnea
Schumer W (21)	2017	73	M	Left bundle branch block	No information	Large hiatal hernia	Dyspnea, chest pain
Gnanenthiran SR et al. (14)	2018	78	M	Ventricular tachycardia	Mass compressing LA, dyskinesis of LV	No information	Syncope
KrawiecK. et al. (2)	2021	51	M	Sinus tachycardia, incomplete right bundle branch block	No information	Giant hiatal hernia compressing and displacing the heart	Abdominal pain

F, female; M, male; LA, left atrium; TR, tricuspid regurgitation; MR, mitral regurgitation; PAP, pulmonary arterial pressure; LV, left ventricle.

Data availability statement

The raw data supporting the conclusions of this article will be made available by the authors, without undue reservation.

Ethics statement

Written informed consent was obtained from the individual(s) for the publication of any potentially identifiable images or data included in this article.

Author contributions

B.B.X. implemented anesthesia management of the patient, analyzed the literature and completed the draft manuscript. H.Y. directed the anesthetic protocols and its implementation. M.L.Y. analyzed and interpreted the patient data. R.C. helped the collection of clinical data and with literature analysis. F.Y. helped postoperative follow-up and reviewed the manuscript. All authors contributed to the article and approved the submitted version.

Funding

Project supported by the Chengdu University of Traditional Chinese Medicine “Xinglin Scholar” Discipline Talent Research Promotion Plan - Hospital Special (YYZX2020025). The funder was not involved in the design of the study and collection, analysis, and interpretation of data and in writing the manuscript.

Conflict of interest

The authors declare that the research was conducted in the absence of any commercial or financial relationships that could be construed as a potential conflict of interest.

Publisher’s note

All claims expressed in this article are solely those of the authors and do not necessarily represent those of their affiliated organizations, or those of the publisher, the editors and the reviewers. Any product that may be evaluated in this article, or claim that may be made by its manufacturer, is not guaranteed or endorsed by the publisher.

References

- Sfara A, Dumitrascu DL. The management of hiatal hernia: an update on diagnosis and treatment. *Med Pharm Rep.* (2019) 92(4):321–5.
- Krawiec K, Szczasny M, Kadej A, Piasecka M, Blaszczyk P, Glowniak A. Hiatal hernia as a rare cause of cardiac complications - case based review of the literature. *Ann Agric Environ Med: AAEM.* (2021) 28(1):20–6.
- Harada K, Tamura U, Ichimiya C, Terada N, Yokoyama Y, Kageyama N, et al. Left ventricular obstruction caused by a large hiatal hernia. *Echo (Mount Kisco, NY).* (2017) 34(8):1254–6. doi: 10.1111/echo.13563
- Patel A, Shah R, Nadavaram S, Aggarwal A. Hiatal hernia squeezing the heart to flutter. *Am J Emerg Med.* (2014) 32(4):392. doi: 10.1016/j.ajem.2013.10.024
- Naoum C, Falk GL, Ng AC, Lu T, Ridley L, Ing AJ, et al. Left atrial compression and the mechanism of exercise impairment in patients with a large hiatal hernia. *J Am Coll Cardiol.* (2011) 58(15):1624–34. doi: 10.1016/j.jacc.2011.07.013
- Ganeshan D, Amini B, Nikolaidis P, Assing M, Vikram R. Current update on desmoid fibromatosis. *J Comput Assist Tomogr.* (2019) 43(1):29–38. doi: 10.1097/RCT.0000000000000790
- Garcia-Ortega DY, Martín-Tellez KS, Cuellar-Hubbe M, Martínez-Said H, Álvarez-Cano A, Brenner-Chaoul M, et al. Desmoid-Type fibromatosis. *Cancers (Basel).* (2020) 12(7).
- Jenayah AA, Bettaieb H, Saoudi S, Gharsa A, Sfar E, Boudaya F, et al. Desmoid tumors: clinical features and treatment options: a case report and a review of literature. *Pan Afr Med J.* (2015) 21:93.
- Escobar C, Munker R, Thomas JO, Li BD, Burton GV. Update on desmoid tumors. *Ann Oncol.* (2012) 23(3):562–9. doi: 10.1093/annonc/mdr386
- Sobczyk D, Darocha T, Gałazkowski R, Urbańczyk-Zawadzka M, Drwila R. Echocardiography is essential in detection of cardiac tamponade due to sliding hiatal hernia. *J Cardiothorac Vasc Anesth.* (2015) 29(5):e60–61. doi: 10.1053/j.jvca.2015.04.008
- Hokamaki J, Kawano H, Miyamoto S, Sugiyama S, Fukushima R, Sakamoto T, et al. Dynamic electrocardiographic changes due to cardiac compression by a giant hiatal hernia. *Intern Med (Tokyo, Japan).* (2005) 44(2):136–40. doi: 10.2169/internalmedicine.44.136
- Kazakova T, Hammond B, Talarek C, Sinha AC, Brister NW. Anesthetic management for paraesophageal hernia repair. *Thorac Surg Clin.* (2019) 29(4):447–55. doi: 10.1016/j.thorsurg.2019.07.007
- Singh M, Sood A, Rehman MU, Othman M, Afonso L. Elevated hemidiaphragms as a cause of ST-segment elevation: a case report and review of literature. *J Electrocardiol.* (2017) 50(5):681–5. doi: 10.1016/j.jelectrocard.2017.04.001
- Gnanenthiran SR, Naoum C, Kilborn MJ, Yiannikas J. Posterior cardiac compression from a large hiatal hernia-A novel cause of ventricular tachycardia. *HeartRhythm Case Rep.* (2018) 4(8):362–6. doi: 10.1016/j.hrcr.2018.05.003
- Gleadle J, Dennis M. A thrilling case of hiatus hernia. *Postgrad Med J.* (1989) 65(769):832–4. doi: 10.1136/pgmj.65.769.832
- Schilling RJ, Kaye GC. Paroxysmal atrial flutter suppressed by repair of a large paraesophageal hernia. *Pacing and Clin Electrophysiol: PACE.* (1998) 21(6):1303–5. doi: 10.1111/j.1540-8159.1998.tb00191.x
- Tursi A, Cuoco L. Recurrent supraventricular extrasystolia due to retrocardiac stomach. *Am J Gastroenterol.* (2001) 96(1):257–8. doi: 10.1111/j.1572-0241.2001.03494.x
- Gürgün C, Yavuzgil O, Akin M. Images in cardiology. Paraesophageal hiatal hernia as a rare cause of dyspnoea. *Heart (British Cardiac Society).* (2002) 87(3):275. doi: 10.1136/heart.87.3.275
- Duygu H, Ozerkan F, Saygi S, Akyüz S. Persistent atrial fibrillation associated with gastroesophageal reflux accompanied by hiatal hernia. *Anadolu Kardiyol Derg: AKD=the Anatol J Cardiol.* (2008) 8(2):164–5.
- Cristian DA, Constantin AS, Barbu M, Spătaru D, Burcoş T, Grama FA. Paroxysmal postprandial atrial fibrillation suppressed by laparoscopic repair of a giant paraesophageal hernia compressing the left atrium. *J Gastroin and Liver Dis: JGLD.* (2015) 24(1):113–6. doi: 10.15403/jgld.2014.1121.dac
- Schummer W. Hiatal hernia mimicking heart problems. *BMJ Case Rep.* (2017):2017.