UC Irvine

UC Irvine Previously Published Works

Title

Pigmented ependymoma, a tumor with predilection for the middle-aged adult: case report with methylation classification and review of 16 literature cases.

Permalink

https://escholarship.org/uc/item/6x2769sk

Authors

Himstead, Alexander S Perez-Rosendahl, Mari Fote, Gianna M et al.

Publication Date

2022

DOI

10.17879/freeneuropathology-2022-4076

Peer reviewed

Case Report

Pigmented ependymoma, a tumor with predilection for the middle-aged adult: case report with methylation classification and review of 16 literature cases

Alexander S. Himstead, BS^{1,2}; Mari Perez-Rosendahl, MD²; Gianna M. Fote, PhD¹; Angie Zhang, MD¹; Michael G. Kim, MD¹; David Floriolli, MD³; Martha Quezado, MD⁴; Kenneth Aldape, MD⁴; Drew Pratt, MD⁴; Zied Abdullaev, PhD⁴; Edwin S. Monuki, MD, PhD²; Frank P. K. Hsu, MD, PhD¹; William H. Yong, MD, FCAP²

- ¹ Department of Neurosurgery, University of California, Irvine School of Medicine, Orange, CA, USA
- ² Department of Pathology and Laboratory Medicine, University of California, Irvine School of Medicine, Orange, CA, USA
- ³ Department of Radiology, University of California, Irvine School of Medicine, Orange, CA, USA
- ⁴ Laboratory of Pathology, Center for Cancer Research, National Cancer Institute, National Institutes of Health, Bethesda, MD, USA

Corresponding author:

William H. Yong, MD, FCAP · Department of Pathology and Laboratory Medicine · UC Irvine Health, School of Medicine · 101 The City Drive South · Orange, CA 92868 · USA yongwh@hs.uci.edu

Additional resources and electronic supplementary material: supplementary material

Submitted: 09 June 2022 · Accepted: 21 June 2022 · Copyedited by: Mónica Miranda · Published: 08 July 2022

Abstract

Ependymomas have rarely been described to contain pigment other than melanin, neuromelanin, lipofuscin or a combination. In this case report, we present a pigmented ependymoma in the fourth ventricle of an adult patient and review 16 additional cases of pigmented ependymoma from the literature. A 46-year-old female showed up with hearing loss, headaches, and nausea. Magnetic resonance imaging revealed a 2.5 cm contrast-enhancing cystic mass in the fourth ventricle, which was resected. Intraoperatively, the tumor appeared greybrown, cystic, and was adherent to the brainstem. Routine histology revealed a tumor with true rosettes, perivascular pseudorosettes and ependymal canals consistent with ependymoma, but also showed chronic inflammation and abundant distended pigmented tumor cells that mimicked macrophages in frozen and permanent sections. The pigmented cells were positive for GFAP and negative for CD163 consonant with glial tumor cells. The pigment was negative for Fontana-Masson, positive for Periodic-acid Schiff and autofluorescent, which coincide with characteristics of lipofuscin. Proliferation indices were low and H3K27me3 showed partial loss. H3K27me 3 is an epigenetic modification to the DNA packaging protein Histone H3 that indicates the tri-methylation of lysine 27 on histone H3 protein. This methylation classification was compatible with a posterior fossa group B ependymoma (EPN_PFB). The patient was clinically well without recurrence at three-month post-operative follow-up appointment. Our analysis of all 17 cases, including the one presented, shows that pigmented



ependymomas are most common in the middle-aged with a median age of 42 years and most have a favorable outcome. However, one patient that also developed secondary leptomeningeal melanin accumulations died. Most (58.8%) arise in the 4th ventricle, while spinal cord (17.6%) and supratentorial locations (17.6%) were less common. The age of presentation and generally good prognosis raise the question of whether most other posterior fossa pigmented ependymomas may also fall into the EPN_PFB group, but additional study is required to address that question.

Keywords: Pigmented; Ependymoma; Lipofuscin; Fourth ventricle; Case report; Posterior fossa; Methylation

Introduction

Primary pigmented tumors of the central nervous system (CNS) are rare entities and often contain melanin.¹ Primary pigmented intracranial tumors include melanoma, melanocytoma, schwannomas,²

meningiomas,¹ and, less commonly, gliomas,³ neurocytomas,⁴ ependymomas and choroid plexus tumors.²

Ependymomas are glial neoplasms found, most commonly, intracranially in the posterior fossa of children and within the spinal cord of adults.⁵ Prog-

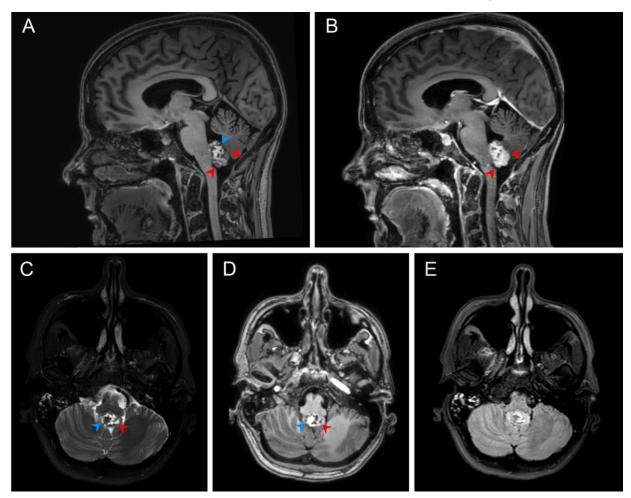

Figure 1. A. Sagittal pre-contrast T1 demonstrates an intraventricular mass involving the floor of the fourth ventricle and heterogenous T1 signal with areas of prominent intrinsic T1 hyperintensity (blue arrow), areas isointense to brain (red arrows), and scattered areas of low signal. B. Fat saturated sagittal post-contrast T1 demonstrates enhancement of the previously isointense portions (red arrows) with persistent areas of low signal. C. Axial fat saturated T2 at the level of the lesion demonstrates cystic areas of high T2 signal (red arrow) which correspond to low intensity of pre-contrast T1. D. A prominent low signal area on T2 is intrinsically bright on T1 (blue arrow), suggesting high protein and/or lipid contents. E. Axial FLAIR demonstrates predominantly iso- to hyperintense signal.

nosis primarily depends on location, with intracranial ependymomas harboring worse outcomes than spinal variants.^{6,7} Pigmented ependymomas are most commonly melanotic,8 although these neoplasms are often incompletely characterized in the literature. Furthermore, cases of pigmentation with neuromelanin and lipofuscin have been previously described.^{2,9} Nowadays, subtyping of ependymomas includes genetic and methylation profiling, therefore several methylation profiles have emerged which may correlate with clinical prognosis. 10 Here, we describe a pigmented ependymoma of the fourth ventricle that contains lipofuscin and has a methylation profile consistent with a posterior fossa group B ependymoma (EPN PFB). We also review the available published cases pertaining to pigmented ependymomas by characterizing their age distribution, location, clinical features and outcomes.

Case

History

A 46-year-old Hispanic female presented with hearing loss for one year and worsening headaches and nausea for two months. Her physical examination revealed no focal neurological deficits. Magnetic resonance imaging (MRI) revealed a 2.2 x 1.5 x 2.6 cm mass involving the floor of the fourth ventricle, which showed marked intrinsic T1 hyperintensity, variable T2 signal (with areas of both hyperintensity and hypointensity), predominantly hyperintense fluid-attenuated inversion recovery (FLAIR) signal and areas of contrast-enhancement (Fig. 1). After informed consent to surgery and involvement in research (IRB ethics approval deferred as University of California, Irvine policy permits reports of up

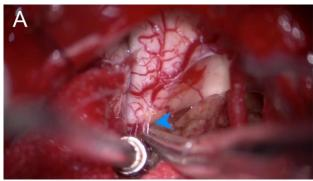

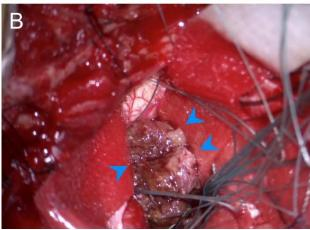

Figure 2. Intraoperative photographs of the tumor demonstrating: **A**. dissection of arachnoid bands tethering the tumor to the floor of the fourth ventricle and **B**. the macroscopic appearance of the lesion with notable grey-brown color (blue arrows).

to 3 individuals), she underwent a suboccipital craniotomy for resection of the mass. Intraoperatively, the tumor appeared as a grey-brown cystic mass within the fourth ventricle that was tightly adherent to the posterior inferior cerebellar arteries and lower brainstem (Fig. 2). Radiographic gross-total resection (GTR) was achieved. The patient's postoperative course was uncomplicated, and she was without radiographic recurrence and satisfied with her treatment at one- and three-month follow-up appointments (Fig. 3).

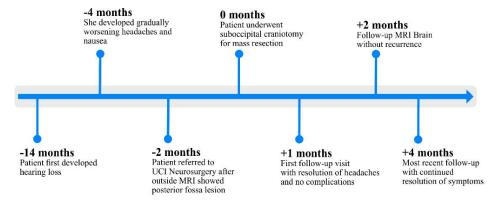

Figure 3. Patient care timeline.

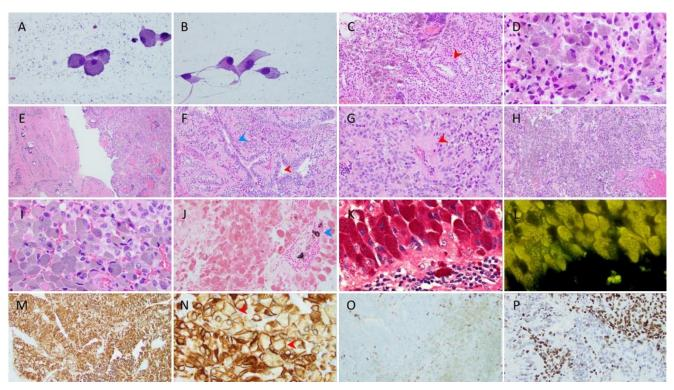

Figure 4. Staining is with hematoxylin and eosin (H&E) unless otherwise specified. A. (400X) Smear- swollen pigmented tumor cells. B. (400X) Smear- unpigmented and pigmented tumor cells. C. (100X) Frozen section- "epithelial" surfaces resembling glands (red arrowhead). D. (400X) Frozen section- Fine, grey-brown pigment. Figures E-I are from permanent sections. E. (40X) Cellular tumor (right fragment) and areas reminiscent of subependymoma gliopil (left fragment). F. (100X) Ependymal canal (blue arrowhead) and pseudopapillary configuration (red arrowhead). G. (200X) Perivascular pseudorosette (red arrowhead). H. (100X), I. (400X) Swollen pigmented cells. J. (200X) Fontana-Masson stain- tumor cells negative; few perivascular macrophages positive (blue arrowhead). K. (600X) PAS stain. L. (600X) Fluorescence microscopy shows autofluorescence. M. (200X), N. (400X) GFAP- pigmented cells immunopositive (red arrowheads). O. (200X) CD163- tumor cells negative; scattered microglia immunopositive. P. (200X) H3K27me3- loss in subset of tumor cells.

Clicking into the figure will lead you to the full virtual slide.

Pathology

Intraoperative smears showed pigmented cells often with swollen granular cytoplasm mimicking macrophages (Fig. 4A), as well as a population of cells with ovoid nuclei and a moderate amount of cytoplasm with variably epithelioid features (Fig. 4B). Intraoperative frozen sections showed perivascular chronic inflammation, abundant pigmented cells and sheets of tumor cells with epithelial surfaces mimicking glands, but reflecting ependymal rosettes or canals (arrowhead) (Fig. 4C). The pigment was fine and grey-brown in micrographs of the frozen section (Fig. 4D).

Permanent sections showed tumor tissue that was mostly cellular (right fragment) with minor areas where the background consisted of an eosinophilic gliopil (left fragment) (Fig. 4E). Ependymal

canals (blue arrowhead) were focally prominent, sometimes suggesting a papillary configuration (red arrowhead) (Fig. 4F). Perivascular pseudorosettes could also be seen (Fig. 4G). Swollen cells with greybrown pigment were abundant in some areas (Fig. 4H, I). The pigmented cells were negative for melanin and neuromelanin by Fontana-Masson (Fig. 4J); only scant focal often coarser and/or larger blackstaining pigment was seen extracellularly and in a few perivascular macrophages (arrowhead). These cells stained strongly with PAS (Fig. 4K) and were autofluorescent with fluorescence microscopy (Fig. 4L). Concerning the GFAP staining, the tumor was diffusely and strongly positive (Fig. 4M), as were the swollen pigmented cells, which showed GFAP staining at the cytoplasmic periphery (arrowheads) consistent with a glial origin (Fig. 4N). Both unpigmented and pigmented tumor cells were negative

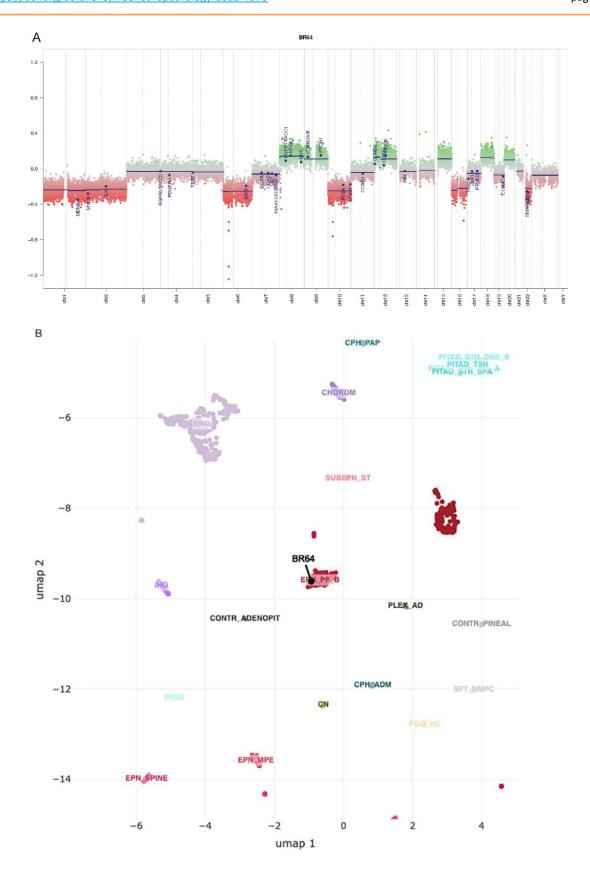

Figure 5. Methylation analysis results. **A**. Genome-wide copy number profile generated from DNA methylation array signal intensities. The copy number profile shows numeric whole chromosome changes, which are typical for EPN_PFB group. **B**. The UMAP embedding of DNA methylation array data for select tumor groups. Sample tumor embeds with EPN_PFB tumor cluster.

for the macrophage marker CD163; with only scattered, interspersed, small darkly staining microglia (Fig. 4O). Collectively, these findings indicated a lipofuscin-pigmented ependymoma. An H3K27me3 immunostain showed immunonegativity in approximately 20-30% of tumor cells, but did not show global loss (Fig. 4P). Whole slide digital images of frozen H&E (sFig. 1), permanent H&E (sFig. 2), PAS (sFig. 3), GFAP (sFig. 4) and H3K27me3 (sFig. 5) slides are available in the Supplement section.

DNA Methylation Arrays and Analysis

Methylation profiling was performed at the National Institutes of Health (NIH), Bethesda, MD, USA.

Genomic DNA was extracted from formalin-fixed paraffin-embedded (FFPE) tissue sections on slides using an AllPrep DNA/RNA FFPE kit (Qiagen, Venlo, Netherlands). The DNA was bisulfite-converted using the EZ DNA Methylation Kit (Zymo Research, Irvine, CA, USA), and processed to create a beadchip (850K methylation sites) using the Infinium Methylation EPIC kit (Illumina, San Diego, CA, USA). The beadchip was then scanned on the iScan reader (Illumina). Methylation profiling was carried out through an NIH pipeline using UMAP, the NCI-EPIC methylation classifier, and the Heidelberg classifier (brain, versions 11b6 and 12.5), obtained from the German Cancer Research Center in Heidelberg, Germany.

Table 1. Individual patient cases								
Author/Year	Age/ Sex	Site	Pigment Type	Grade	Clinical Presentation	Imaging Findings	Treatment	Outcome
Rosenblum 1990	13F	Frontoparietal lobes	Melanin	Not reported	Headache Right hemipareisis	Multicystic mass	GTR + RTX	No recurrence at 13 years
	52M	Fourth ventricle	Melanin	Subependymoma	Asymptomatic	No imaging obtained	None	Patient died from hyperparathyroidis m and lesion was found incidentally
McCloskey 1976	30F	Posterior temporal lobe	Melanin	Not reported	Generalized epilepsy BLE weakness Incontinence Vision loss	Cyst with enhancing mural nodule	GTR	No recurrence at 18 months
Chan 2003	45M	Fourth ventricle	Lipofuscin + Neuromelanin	Not reported	Headache Cerebellar ataxia Obstructive hydrocephalus	Contrast-enhancing solid tumor	STR + RTX	Alive with residual disease at 9 months
Albayram 2005	36M	Fourth ventricle, leptomeninges	Melanin	Not reported	Dysarthria Bilateral hearing loss	Slightly hyperintense linear band on pial surface of cerebrum, cerebellum, and brainstem on T1 Striking signal voids on T2	STR	Death at POD 12
Ertan 2010	35F	Fourth ventricle	Lipofuscin + Neuromelanin	WHO grade II	Headache	T1: Iso-hypointense T2: Iso-hyperintense Heterogeneously contrast-enhancing solid tumor	GTR	Long-term outcome not reported
Yang 2013	44M	C7-T3	Melanin	WHO grade II	LLE numbness and weakness	T1: Hyperintense T2: Hypointense Slightly contrast enhancing	RTX + GTR	No recurrence at 82 months



Vana 2012	I				1			
Yang 2013	44M	MO-C2	Melanin	WHO grade III	Neck pain Four-limb weakness	Nonspecific pattern mimicking conventional ependymoma Heterogenous contrast enhancement with cystic areas	GTR + RTX	No recurrence at 11 months
	60F	Fourth ventricle	Melanin	WHO grade II	RUE numbness RLE weakness	T1: Hypointense lobulated mass with cystic foci T2: Heterogenous internal lobulated mass with focal necrosis and calcifications Moderately enhancing solid tumor with cystic areas	GTR	No recurrence at 43 months
	59F	Fourth ventricle	Melanin	WHO grade III	Headache Dizziness Vomiting	T1: Hypointense oval mass T2: Heterogenous oval mass Moderate enhancement with cystic areas	GTR + RTX	Dementia state at 47 months
	27F	Fourth ventricle	Melanin	WHO grade II	Asymptomatic	T1: Hyperintense irregular mass T2: Heterogenous internal irregular mass Moderate enhancement with cystic areas	GTR	No recurrence at 26 months
	35F	Fourth ventricle	Melanin	WHO grade II	Headache Dizziness Vomiting	T1: Hyperintense oval mass intermixed with heterogenous signal T2: Heterogenous internal oval mass Mild enhancement with cystic areas	GTR	No recurrence at 72 months
Ogawa 2016	26M	Sella turcica	Melanin	Not reported	Headache	T1: Iso-hypointense T2: Hyperintense	GTR + Gamma knife	No recurrence at 24 months
Lyu 2020	42M	C2-4 Intramedullary	Melanin	Not reported	Not reported	T1: Isointense T2: Hyperintense No contrast enhancement	Not reported	Not reported
	47M	Not reported	Not reported	Not reported	Not reported	Not reported	Not reported	Not reported
Malhotra 2021	16M	Fourth ventricle	Lipofuscin	Not reported	Headache Cerebellar ataxia Obstructive hydrocephalus	T1: Isointense T2: Hyperintense Homogenously contrast-enhancing solid mass	STR	Long-term outcome not reported
Present Case	46F	Fourth ventricle	Lipofuscin	WHO grade II	Hearing loss Headache Nausea	T1: Contrast-enhancing T2: Variable signal FLAIR: Hyperintense	GTR	No recurrence at 1 month
	60000 V	20 100 100 20 20 20 20	197 181 71 17	20000000 20 92 124	NO 1000 MON 10 NO	N 99 (995-996) 1-	10.190	5550 2000-1000

Abbreviations: M, male; F, female; MO, medulla oblongata; LLE, left lower extremity; RLE, right lower extremity; RUE, right upper extremity; STR, subtotal resection; GTR, gross total resection; RTX, radiation therapy; POD, postoperative day; WHO, World Health Organization; FLAIR, fluid-attenuated inversion recovery; BLE, bilateral lower extremities.



The sample was classified as ependymoma, posterior fossa group B with a score of 0.47 on version 11b6, and the same methylation class with a higher score of 0.98 on version 12.5 of the Heidelberg classifier. On the UMAP, this sample embedded with the EPN_PFB cluster (Fig. 5). The consensus methylation profile, in the context of the clinical and histopathologic features, supported EPN_PFB, CNS World Health Organization (WHO) grade II.

Discussion

Ependymomas are glial neoplasms with a slight male predominance that represent, approximately, 2-6% of all intracranial tumors and 50% of intramedullary spinal tumors. 11,12 Much less common are pigmented ependymomas.² These rare tumors may contain three types of pigment: melanin, neuromelanin, or lipofuscin. 13 The most common pigment in pigmented ependymomas is melanin, a tyrosine derivative present in the choroid of the eye and, sometimes, in the meninges.¹³ Rarely, pigmented ependymomas contain neuromelanin, which is likely produced by nonenzymatic oxidation of dopamine or lipofuscin. Lipofuscin arises from iron-catalyzed peroxidation of membrane lipids and lipoproteins within lysosomes, and tends to accumulate with cellular aging.^{2,13} A recent case report and literature review on pigmented ependymomas describes only one previous case, in which lipofuscin was discovered to be the sole pigment contained within a pigmented ependymoma in a 16-year-old male.² Here, we report on an additional case of lipofuscinpigmented ependymoma of the fourth ventricle in a 46-year-old female with the EPN_PFB subtype.

Given the rarity of this entity, a literature review was performed using the PubMed and Scopus search engines to identify previously described cases of pigmented ependymoma. Keywords used included "pigment", "melanin", "lipofuscin", "neuromelanin" and "ependymoma". This yielded 8 total studies^{2,8,9,14-19} reporting on ¹⁶ total patients with pathologically confirmed pigmented ependymoma (Table 1). Melanin was the most common pigment found in these ependymomas (n=12, 70.6%), followed by lipofuscin and neuromelanin (n=2, 11.8%) and lipofuscin alone (n=2, 11.8%). In one case, the pigment composition was not reported.16 Only two studies reported the tumor grade using the WHO

classification.^{8,15} Six cases were WHO grade II, and two were WHO grade III anaplastic ependymoma according to the WHO schema at that time.

Pigmented ependymomas tend to occur in young adults, most commonly in the 4th ventricle, and present with symptoms caused by local mass effect. The primary treatment described was resection variably with adjuvant radiation therapy, and gross-total resection was reported in all but 5 cases (29.4%). The average age at time of diagnosis was 38.6 years and the median age was 42 years (range 13-52) (Fig. 6). There was a slight male predominance with 9 out of 17 male patients (52.9%). The most common location was the fourth ventricle (n=10, 58.8%), followed by the cervical spine (n=2, 11.8%), the thoracic spine, temporal lobe, frontoparietal lobe, and sella turcica (n=1, 5.9% each) (Table 2).

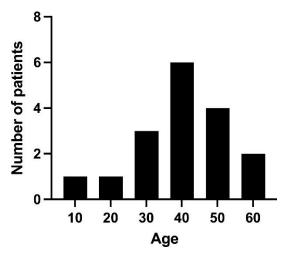

Figure 6. Histogram demonstrating age distribution of patients with pigmented ependymomas.

The primary clinical presentation was based on mass effect from the tumor location. Several patients with fourth ventricular tumors presented with symptoms of obstructive hydrocephalus (n=4). One patient was asymptomatic. Another developed right upper extremity numbness and right lower extremity weakness. Only one noteworthy case described a posterior fossa melanotic ependymoma complicated by secondary pial accumulation of melanin, resulting in dysarthria, hearing loss and death of the patient twelve days after subtotal resection. This was the only death reported in the literature and may be related to the secondary leptomeningeal pigment accumulation. The typical treatment for

these tumors was attempted GTR, with adjuvant radiation therapy in six cases. There was one case where the patient was intact after resection, but developed hydrocephalus in the setting of adjuvant radiotherapy and devolved into a coma.8 In all other cases, the patients were alive without recurrence at last follow-up, with a mean follow up of 43.7 months.

Table 2. Summary of patient and neoplasm characteristics

Total patients	17	
Median age in years (range)	42	(13-52)
		0/
Female	N 8	% 47.1
	0	47.1
Pigment type	40	70.6
Melanin	12	70.6
Lipofuscin + Neuromelanin	2	11.8
Lipofuscin	2	11.8
Neuromelanin	0	0.0
Not reported	1	5.9
Location		
Fourth ventricle	10	58.8
Cervical spine	2	11.8
Thoracic spine	1	5.9
Temporal lobe	1	5.9
Frontoparietal lobe	1	5.9
Sella turcica	1	5.9
Not reported	1	5.9

All data presented as N (%) or median unless otherwise specified

There are three distinct molecular variants of posterior fossa ependymoma, including posterior fossa group A ependymoma (EPN_PFA), EPN_PFB, and subependymoma, distinguished by their DNA methylation profile. Patients with EPN_PFB are typically adults, whereas EPN_PFA is more likely to be diagnosed in infants. Given the age of onset (adult) and typical lack of recurrence, we hypothesize that the methylation profiles of the posterior fossa pigmented ependymomas described in the literature are likely to be EPN PFB in most cases. The molecular subgroup has been demonstrated to be a powerful independent predictor of outcomes. 10 A recent study found that EPN_PFB was associated with an excellent 10-year overall survival (OS) rate of 96.1% after GTR, whereas EPN_PFA, the other posterior fossa variant, had worse outcomes; 5-year OS after GTR was 65.2% in females and 45.5% in males. Furthermore, EPN_PFA was a highly significant predictor of poor progression-free survival (hazard ratio [HR] 2.14; 95% confidence interval [CI] 1.31 to 3.49; p=0.002) and overall survival (HR 4.30; 95% CI 1.88 to 9.87; p<0.001) in this cohort.¹⁰

In addition to differences in methylation profile, EPN PFA and EPN PFB differ by protein exprestrimethylated histone (H3K27me3).^{20,21} A study of 112 childhood ependymomas showed that 100% of EPN PFA ependymomas had H3K27me3 loss defined as staining in less than 80% of cells.20 In contrast, only 1 out of 40 EPN PFB ependymomas (2.5%) had less than 80% H3K27me3 immunopositivity.²⁰ In a later study, two out of 15 EPN PFB tumors (13.3%) showed H3K27me3 loss with immunopositivity in 10% and 60% of cells respectively.²² The specificity for EPN_PFB is 100%, but sensitivity is only 86.7% using the 80% immunopositivity cutoff.²² While all 29 EPN PFA tumors showed H3K27me3 loss, the amount of "loss" was quite variable. A majority (62%) of EPN_PFA tumors showed H3K27me3 immunopositivity that ranged from 5-50%; another 38% of EPN PFA tumors expressed H3K27me3 in less than 5% of cells.22 Our case, which demonstrated an estimated 70-80% H3K27me3 immunopositivity, is in the vicinity of the original 80% cutoff for EPN PFB and is at a level of expression above that of most EPN_PFA tumors.

The only previous case of ependymoma containing only lipofuscin pigment was reported by Malhotra et al. in 2021.2 They describe a fourth ventricular mass in a 16-year-old male that demonstrated perivascular pseudorosettes, ependymal canals, and tumor cells with plump cytoplasm filled with a greyish granular pigment and a high mitotic count (5 in 10 high-power fields in hotspots). Similar to the present case, the cells stained positively for PAS, but were negative for Fontana-Masson. In addition, the cells autofluoresced. Two 4th ventricle tumors demonstrated the presence of both lipofuscin and neuromelanin. The basis of the excessive intracellular lipofuscin accumulation is unclear. Ultimately, the prognostic significance of lipofuscin-pigmented ependymomas has yet to be determined given the small number of cases and limited long-term followup. Nonetheless, this literature review suggests a generally good prognosis in pigmented ependymoma, especially if GTR is achieved.

Conclusion

Here, we present an additional case of lipofuscin-pigmented ependymoma of the fourth ventricle and review the literature pertaining to these unique, uncommon neoplasms. Pigmented ependymomas occur most commonly in the 4th ventricle and in middle-aged patients, typically contain melanin, and seem to be associated with good long-term outcomes, especially when gross-total resec-

References

- 1. Smith AB, Rushing EJ, Smirniotopoulos JG. Pigmented lesions of the central nervous system: radiologic-pathologic correlation. *Radiographics*. 2009;29(5): 1503-1524. https://doi.org/10.1148/rg.295095109.
- 2. Malhotra A, Rao S, Santhoshkumar R, Muralidharan N, Mitra S, Shetty S. Pigmented ependymoma of the fourth ventricle-a curious entity: report of a rare case with review of literature. *International Journal of Surgical Pathology*. 2021;29(1): 80-84. https://doi.org/10.1177/1066896920926700.
- 3. Vajtai I, Yonekawa Y, Schäuble B, Paulus W. Melanotic astrocytoma. *Acta Neuropathol.* 1996;91(5): 549-553. https://doi.org/10.1007/s004010050465.
- 4. Ng TH, Wong AY, Boadle R, Compton JS. Pigmented central neurocytoma: case report and literature review. *The American Journal of Surgical Pathology*. 1999;23(9): 1136-1140. https://doi.org/10.1097/00000478-199909000-00019.
- 5. Brown NJ, Wilson B, Lien BV, et al. Citation analysis of the most influential ependymoma research articles illustrates improved knowledge of the molecular biology of ependymoma. *Neurosurgical Review*. 2021;45: 1041-1088. https://doi.org/10.1007/s10143-021-01579-1.
- 6. Boström A, von Lehe M, Hartmann W, et al. Surgery for spinal cord ependymomas: outcome and prognostic factors. *Neurosurgery*. 2011;68(2): 302-308; discussion 309. https://doi.org/10.1227/NEU.0b013e3182004c1e.
- 7. Cage TA, Clark AJ, Aranda D, et al. A systematic review of treatment outcomes in pediatric patients with intracranial ependymomas. *Journal of Neurosurgery: Pediatrics.* 2013;11(6): 673-681. https://doi.org/10.3171/2013.2.Peds12345.
- 8. Yang C, Li G, Fang J, Wu L, Deng X, Xu Y. Clinical analysis of primary melanotic ependymoma in the central nervous system: case series and literature review. *Acta Neurochirurgica*. 2013;155(10): 1839-1847. https://doi.org/10.1007/s00701-013-1810-1.
- 9. Chan AC, Ho LC, Yip WW, Cheung FC. Pigmented ependymoma with lipofuscin and neuromelanin production. *Archives of Pathology & Laboratory Medicine*. 2003;127(7): 872-875. https://doi.org/10.5858/2003-127-872-pewlan.
- 10. Ramaswamy V, Hielscher T, Mack SC, et al. Therapeutic impact of cytoreductive surgery and irradiation of posterior fossa ependymoma in the molecular era: a retrospective multicohort analysis. *Journal of Clinical Oncology*. 2016;34(21): 2468-2477. https://doi.org/10.1200/jco.2015.65.7825.
- 11. Iwasaki Y, Hida K, Sawamura Y, Abe H. Spinal intramedullary ependymomas: surgical results and immunohistochemical analysis of tumour proliferation activity. *British Journal of Neurosurgery*. 2000;14(4): 331-336. https://doi.org/10.1080/026886900417315.

tion is achieved. Secondary leptomeningeal melanin accumulations may portend a worse prognosis. Further study, molecular profiling, and long-term follow-up are required to better understand the natural history and recommended treatment for this rare central nervous system neoplasm.

Acknowledgments

We thank Dr. Jack Reid for assistance in creating whole slide digital images.

- 12. Rawlings CE, 3rd, Giangaspero F, Burger PC, Bullard DE. Ependymomas: a clinicopathologic study. *Surgical Neurology*. 1988;29(4): 271-281. https://doi.org/10.1016/0090-3019(88)90158-9.
- 13. Double KL, Dedov VN, Fedorow H, et al. The comparative biology of neuromelanin and lipofuscin in the human brain. *Cellular and Molecular Life Sciences*. 2008;65(11): 1669-1682. https://doi.org/10.1007/s00018-008-7581-9.
- 14. Albayram S, Urger E, Oz B, Kafadar A, Islak C, Kocer N. MR imaging of pial melanosis secondary to a posterior fossa melanotic ependymoma. *American Journal of Neuroradiology*. 2005;26(4): 804-808. https://doi.org/15814924.
- 15. Ertan Y, Sarsik B, Ozgiray E, Kitis O, Dalbasti T, Akalin T. Pigmented ependymoma with signet-ring cells and Rosenthal fibers: a rare variant of ependymoma. *Neuropathology*. 2010;30(1): 71-75. https://doi.org/10.1111/j.1440-1789.2009.01031.x.
- 16. Lyu L, Zou L, Jiang Y, et al. Clinical characteristics and treatment outcomes of pigmented tumors in central nervous system: focusing on melanocytic tumors. *Journal of Clinical Neuroscience*. 2020;81: 83-89. https://doi.org/10.1016/j.jocn.2020.09.009.
- 17. McCloskey JJ, Parker JC, Jr., Brooks WH, Blacker HM. Melanin as a component of cerebral gliomas: the melanotic cerebral ependymoma. *Cancer.* 1976;37(5): 2373-2379. <a href="https://doi.org/10.1002/1097-0142(197605)37:5<2373::aid-cncr2820370529>3.0.co;2-2">https://doi.org/10.1002/1097-0142(197605)37:5<2373::aid-cncr2820370529>3.0.co;2-2
- 18. Ogawa Y, Watanabe M, Jokura H, Tominaga T. Primary intrasellar melanotic ependymoma successfully treated by combined transsphenoidal and gamma knife surgeries. *International Journal of Clinical and Experimental Medicine*. 2016;9 (1): 371-375.
- 19. Rosenblum MK, Erlandson RA, Aleksic SN, Budzilovich GN. Melanotic ependymoma and subependymoma. *The American Journal of Surgical Pathology*. 1990;14(8): 729-736. https://doi.org/10.1097/00000478-199008000-00005.
- 20. Panwalkar P, Clark J, Ramaswamy V, et al. Immunohistochemical analysis of H3K27me3 demonstrates global reduction in group-A childhood posterior fossa ependymoma and is a powerful predictor of outcome. *Acta Neuropathologica*. 2017;134(5): 705-714. https://doi.org/10.1007/s00401-017-1752-4.
- 21. Bayliss J, Mukherjee P, Lu C, et al. Lowered H3K27me3 and DNA hypomethylation define poorly prognostic pediatric posterior fossa ependymomas. *Science Translational Medicine*. 2016;8(366): 366ra161. https://doi.org/10.1126/scitranslmed.aah6904.
- 22. Fukuoka K, Kanemura Y, Shofuda T, et al. Significance of molecular classification of ependymomas: C11orf95-RELA fusion-negative supratentorial ependymomas are a heterogeneous group of tumors. *Acta Neuropathologica Communications*. 2018;6(1): 134. https://doi.org/10.1186/s40478-018-0630-1.

