

UC Davis

UC Davis Previously Published Works

Title

Skin Necrosis Distal to a Rapid Infusion Catheter: Understanding Possible Complications of Large-bore Vascular Access Devices.

Permalink

<https://escholarship.org/uc/item/7pq0p97b>

Journal

Cureus, 11(1)

ISSN

2168-8184

Authors

Chou, Wesley H
Rinderknecht, Tanya N
Mohabir, Paul K
et al.

Publication Date

2019

DOI

10.7759/cureus.3854

Peer reviewed

Skin Necrosis Distal to a Rapid Infusion Catheter: Understanding Possible Complications of Large-bore Vascular Access Devices

Wesley H. Chou¹, Tanya N. Rinderknecht², Paul K. Mohabir³, Andrew W. Phillips⁴

1. Medical Student, Harvard Medical School, Boston, USA 2. Surgery, Stanford Hospital and Clinics, Stanford, USA 3. Critical Care, Stanford Hospital and Clinics, Palo Alto, USA 4. Emergency Medicine, University of North Carolina, Chapel Hill, USA

✉ **Corresponding author:** Wesley H. Chou, wesley_chou@hms.harvard.edu

Disclosures can be found in Additional Information at the end of the article

Abstract

Rapid infusion catheters (RICs) allow expedient conversion of peripheral intravenous (PIV) catheters to peripheral sheaths; however, little is known about potential complications. In this case, a 64-year-old male polytrauma patient had a 20-gauge PIV catheter in the right cephalic vein upsized to an 8.5 French (Fr) RIC without incident during an arrest with pulseless electrical activity (PEA). On RIC post-placement day two, the patient developed edema and ecchymosis extending from the right dorsal mid-hand to the antecubital fossa, just distal to the RIC insertion point. Compartments were soft; the volar surface (including an arterial line location), fingers, and upper arm were normal. The RIC flushed and returned blood appropriately. Ultrasound revealed a noncompressible cephalic vein either related to the catheter or thrombosis, and imaging of the hand showed an ulnar styloid fracture and a minimally displaced triquetral fracture. The RIC was removed immediately. Over the next week, the areas of ecchymosis developed bullae and then sloughed, leaving open wounds extending into the dermis. The patient later expired from unrelated causes.

The area and timing of the skin necrosis were highly suspicious for a catheter-associated complication, despite the presence of the arterial line and small distal fractures. The necrosis was potentially due to thrombosis of the superficial venous outflow system, leading to congestion and skin compromise, but we found no similar reports. Alternatively, the catheter may have ruptured the vein and caused a gravity-dependent ecchymosis, but the volar surface was not impacted, and the catheter was functioning properly. The RIC may also have encroached on the arterial space, decreasing flow, but we would have expected distal hand changes. The only published reports we could find on RIC complications involved a lost guide wire, fragmentation of a catheter during placement, and a case of compartment syndrome, raising the question of whether skin necrosis is truly a rare event or simply underreported with the RIC. Although the exact causal relationship remains unknown in our case, RICs should be removed as soon as possible after immediate stabilization.

Received 12/29/2018

Review began 01/03/2019

Review ended 01/07/2019

Published 01/08/2019

© Copyright 2019

Chou et al. This is an open access article distributed under the terms of the Creative Commons Attribution License CC-BY 3.0., which permits unrestricted use, distribution, and reproduction in any medium, provided the original author and source are credited.

Categories: Emergency Medicine, Trauma

Keywords: rapid infusion catheter, ric, complication

Introduction

Rapid infusion catheters (RICs) allow for large-bore peripheral access in emergent situations

How to cite this article

Chou W H, Rinderknecht T N, Mohabir P K, et al. (January 08, 2019) Skin Necrosis Distal to a Rapid Infusion Catheter: Understanding Possible Complications of Large-bore Vascular Access Devices. Cureus 11(1): e3854. DOI 10.7759/cureus.3854

requiring timely large-volume infusions. They are short, large-caliber (7 or 8.5 French (Fr)), peripheral catheters placed by upsizing existing traditional peripheral intravenous (PIV) catheters using a Seldinger technique (unpublished study on file at Arrow International, Incorporated: Cavallaro DL, Rosemurgy AS, Michlin JP, Bronleewe SH). RIC use is reported with great success in a broad variety of clinical settings and populations: trauma (adult and pediatric; civilian and military), code resuscitations, obstetric bleeding, and liver transplant cases are the most commonly cited [1-5]. RICs are appealing for their ease and speed of placement (conversion from an existing PIV catheter), their large caliber allowing for up to 750 mL/min infusion rates (unpublished study on file at Arrow International, Incorporated: Cavallaro DL), and their lack of central line-associated complications. The most common complications in antecubital PIV catheters include thrombophlebitis, infection, and hematoma [6]. Despite the extensive innervation of the arm, peripheral nerve injuries from insertion of PIV catheters are rare [7]. Infusion of fluids under excessive pressure can also result in infiltration, which can lead to compartment syndrome in severe cases [8]. However, to date, little is reported in the literature about the risk of complications in RICs. We report a case of skin necrosis of the dorsal forearm distal to a right antecubital RIC.

Case Presentation

A 64-year-old male patient was admitted after a fall from four stories with multiple orthopedic injuries in the chest, back, pelvis, and extremities. On post-injury day one, he underwent pelvic fixation complicated by an arrest with pulseless electrical activity (PEA). During the code, his right antecubital fossa 20-gauge PIV catheter was upsized to an 8.5 Fr RIC without immediate complication. This patient also received placement of a right radial arterial line. The patient received vasopressin and epinephrine after his PEA arrest, but was weaned off of these medications within 24 hours.

On RIC post-placement day two (post-injury day three), the patient's dorsal hand and forearm became swollen with ecchymosis extending from the hand to the level of the elbow, while the upper arm and volar surfaces remained normal (Figure 1). The patient's compartments were soft and the neurovascular exam was normal. All skin findings were isolated to the right arm.

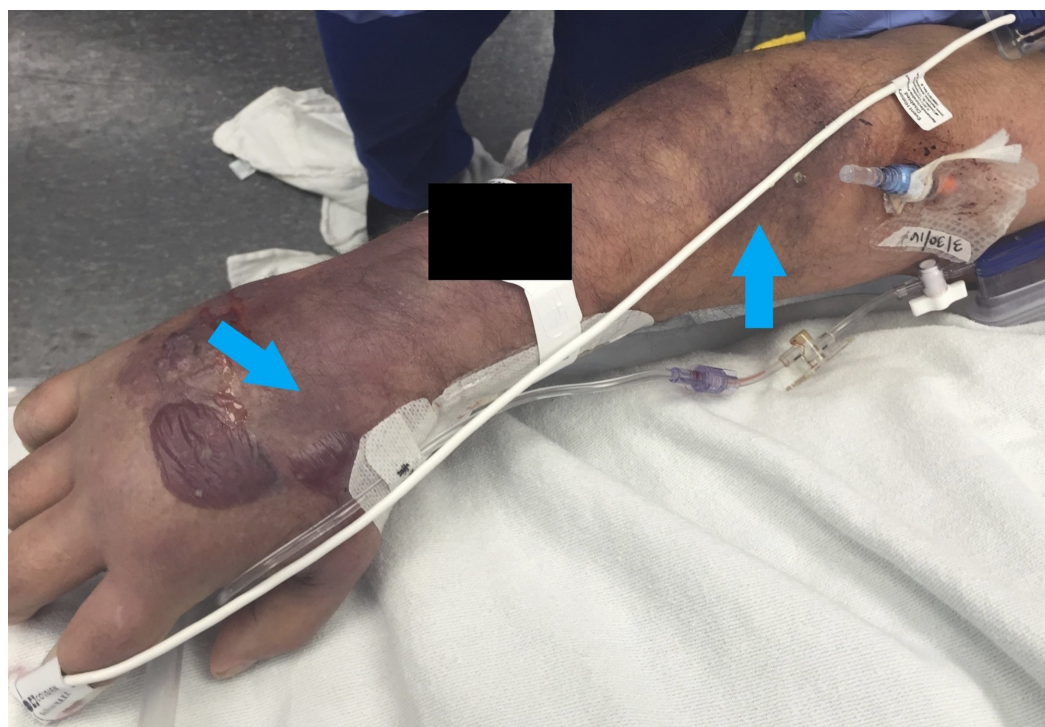

FIGURE 1: Post-injury day two findings

Sites of ecchymosis (blue arrows) just distal to the catheter site but not involving an arterial distribution were present and extended down the patient's dorsal hand and forearm.

Ultrasound revealed a noncompressible cephalic vein, related to either the catheter or thrombosis, and imaging of the hand showed an ulnar styloid fracture and a minimally displaced triquetral fracture.

The RIC was eventually removed, even in the setting of appropriate flushing and blood withdrawal. Over the next week, the areas of ecchymosis progressed to bullae and sloughing. Skin necrosis extended to the epidermis and dermis (partial thickness) of two-thirds of the dorsal forearm and hand, requiring debridement and local wound care (Figure 2). This patient's forearm wounds continued to heal but he ultimately expired from other causes.

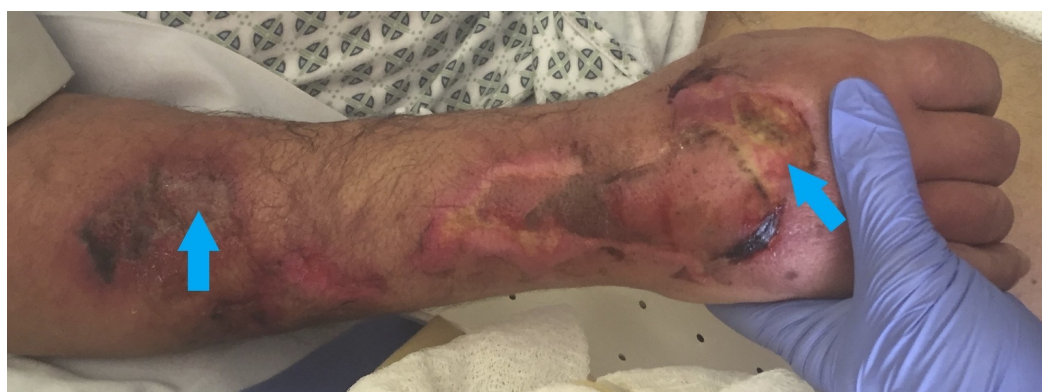

**FIGURE 2: Post-injury day seven findings**

Areas of skin necrosis (blue arrows) extending to epidermis and dermis were present and slow to heal after debridement.

Discussion

The location and timing of the skin necrosis in our case is highly suspicious for a catheter-associated complication. We considered several possibilities and posit that the most likely explanation is thrombosis of the superficial venous outflow system, leading to congestion and skin compromise. Ligation of veins at this level is usually well-tolerated and performed frequently in vascular surgery, but the distribution, in this case, seems to implicate venous compromise. Alternatively, the catheter may have ruptured the vein and caused a gravity-dependent ecchymosis, but the gravity-dependent volar surface was not impacted and the catheter was functioning properly. The RIC may also have encroached on the arterial space and decreased flow, but we would have expected distal hand changes. Additionally, the patient received the vasoactive medications vasopressin and epinephrine after his PEA arrest, but these were unlikely to have contributed to the skin findings. The skin changes were relatively proximal, and these medications were weaned quickly prior to skin changes. The lack of distal hand changes also speaks against a complication with the previously placed radial arterial line on the ipsilateral wrist. The bony injuries were too small and distal to explain the more proximal changes, and the timing of skin complications was not consistent with immediate traumatic insults such as burn or friction injury.

The RIC in our case was used according to manufacturer instructions in a vein large enough to accept the large-bore catheter. The RIC remained in place for only two days and notably, there is no manufacturer's recommended time limit for the catheter [9].

There is sparse literature specific to RICs to inform safest use. The Food and Drug Administration's (FDA) Manufacturer and User Facility Device Experience (MAUDE) database describes two case reports; one involved retention of a guidewire in a patient's arm, while the other involved fragmentation of a catheter during placement with embolization of pieces to pulmonary circulation [10-11]. Another report describes a case of compartment syndrome of the arm after pressurized infusion through a RIC, with the hypothesis that the untapered large diameter catheter may predispose veins to rupture during cannulation or under high infusion pressure [12].

Conclusions

RICs allow for simple and timely peripheral vascular access with subsequent fast, large-volume fluid infusions to critically ill patients in a range of settings. The clinical course of localized skin necrosis in our patient's case is concerning for a serious RIC complication, given that no fracture or other device was temporally or spatially related to the site of necrosis. Limited reports of RIC complications in the literature leave the question of whether complications are truly rare or perhaps simply underreported. However, the clinical course of our patient reinforces that RICs should be removed as soon as the patient is stabilized and more definitive access can be established. Further studies are also warranted to establish a safe time frame for the catheter to remain in place.

Additional Information

Disclosures

Human subjects: Consent was obtained by all participants in this study. **Conflicts of interest:** In compliance with the ICMJE uniform disclosure form, all authors declare the following:

Payment/services info: All authors have declared that no financial support was received from any organization for the submitted work. **Financial relationships:** All authors have declared that they have no financial relationships at present or within the previous three years with any organizations that might have an interest in the submitted work. **Other relationships:** All authors have declared that there are no other relationships or activities that could appear to have influenced the submitted work.

References

1. Hulse EJ, Thomas GO: Vascular access on the 21st century military battlefield . J R Army Med Corps. 2010, 156:385-90. [10.1136/jramc-156-04s-20](#)
2. Parker BM, Mayes JT, Henderson JM, Savage RM: Combined aortic valve replacement and orthotopic liver transplantation. J Cardiothorac Vasc Anesth. 2001, 15:474-476. [10.1053/jcan.2001.24993](#)
3. Badgwell JM: The traumatized child. Anesthesiol Clin North America. 1996, 14:151-171. [10.1016/S0889-8537\(05\)70394-1](#)
4. Spiro MD, Ellers H: Intraoperative care of the transplant patient. Anesthesiol Clin. 2013, 31:705-721. [10.1016/j.anclin.2013.09.005](#)
5. DiCarlo JV, Auerbach SR, Alexander SR: Clinical review: alternative vascular access techniques for continuous hemofiltration. Crit Care. 2006, 10:230. [10.1186/cc5035](#)
6. Getzen LC, Pollack EW: Short-term femoral vein catheterization: a safe alternative venous access?. Am J Surg. 1979, 138:875-878. [10.1016/0002-9610\(79\)90314-3](#)
7. Stahl S, Kaufman T, Ben-David B: Neuroma of the superficial branch of the radial nerve after intravenous cannulation. Anesth Anal. 1996, 83:180-2. [10.1097/00005539-199607000-00032](#)
8. Sweeney MN: Vascular access in trauma: options, risks, benefits, and complications .

- Anesthesiol Clin North America. 1999, 17:97-106. [10.1016/S0889-8537\(05\)70081-X](#)
9. Arrow: rapid infusion catheter (RIC) exchange product . Accessed: December 27, 2018: <https://www.teleflexvascular.com/files/ifu/C-09850-131B.pdf>.
 10. MAUDE adverse event report: Arrow International, Inc. rapid infusion catheter exchange set . (2006). Accessed: July 31, 2016: https://www.accessdata.fda.gov/scripts/cdrh/cfdocs/cfMAUDE/detail.cfm?mdrfoi__id=760224.
 11. MAUDE adverse event report: Arrow 7 Fr rapid infusion catheter exchange set . (2015). Accessed: December 27, 2018: https://www.accessdata.fda.gov/scripts/cdrh/cfdocs/cfmaude/detail.cfm?mdrfoi__id=4792796&pc=DQO.
 12. Tobias MD, Hanson CW, Heppenstall RB, Aukburg SJ: Compartment syndrome after pressurized infusion. Br J Anaesth. 1991, 67:332-4. [10.1093/bja/67.3.332](#)