

# UC Irvine

## UC Irvine Previously Published Works

### Title

Increased OMAR MA1 DV in PTSD

### Permalink

<https://escholarship.org/uc/item/7rj947vv>

### Journal

Molecular Psychiatry, 18(9)

### ISSN

1359-4184

### Authors

Neumeister, A  
Normandin, MD  
Pietrzak, RH  
[et al.](#)

### Publication Date

2013-09-01

### DOI

10.1038/mp.2013.94

### Copyright Information

This work is made available under the terms of a Creative Commons Attribution License, available at <https://creativecommons.org/licenses/by/4.0/>

Peer reviewed

IMAGE

## Increased OMAR MA1 DV in PTSD

A Neumeister<sup>1,2</sup>, MD Normandin<sup>3,4</sup>, RH Pietrzak<sup>5,6</sup>, D Piomelli<sup>7</sup>, M-Q Zheng<sup>3</sup>, A Gujarró-Anton<sup>7</sup>, MN Potenza<sup>6,8</sup>, CR Bailey<sup>9</sup>, S-F Lin<sup>3</sup>, S Najafzadeh<sup>3</sup>, J Ropchan<sup>3</sup>, S Henry<sup>3</sup>, S Corsi-Travali<sup>1,2</sup>, RE Carson<sup>3</sup> and Y Huang<sup>3</sup>



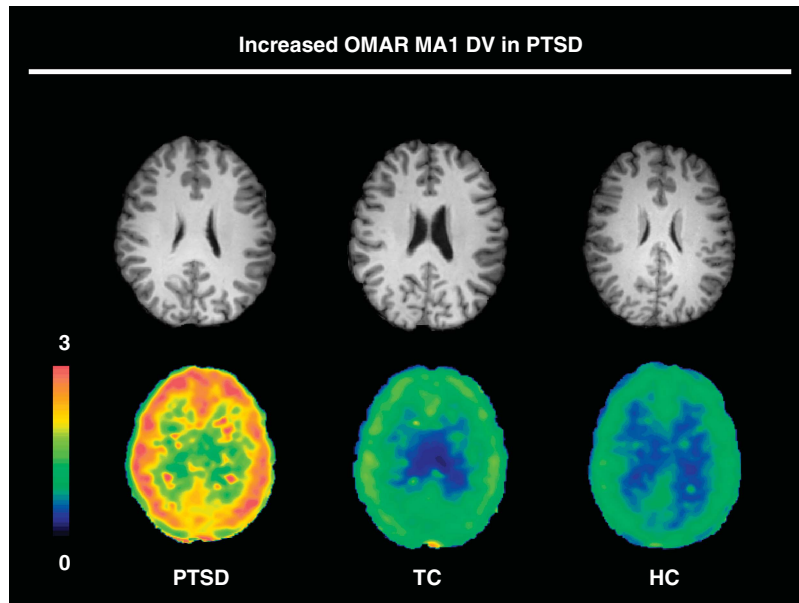

*Molecular Psychiatry* (2013) **18**, 953; doi:10.1038/mp.2013.94

PTSD: AF150 (slice 96, posterior cingulate); TC: PQ063 (slice 96, posterior cingulate), HC: JC446 (slice 96, posterior cingulate). For more information on this topic, please refer to the article by Neumeister *et al.*, on pages 1034–1040.

<sup>1</sup>Molecular Imaging Program, Department of Psychiatry and Radiology, New York University School of Medicine, New York, NY, USA; <sup>2</sup>Steven and Alexandra Cohen Veterans Center for the Study of Posttraumatic Stress and Traumatic Brain Injury, Department of Psychiatry, New York University Langone Medical Center, New York, NY, USA; <sup>3</sup>Positron Emission Tomography Center, Department of Diagnostic Radiology, Yale University School of Medicine, New Haven, CT, USA; <sup>4</sup>Center for Advanced Medical Imaging Sciences, Division of Nuclear Medicine and Molecular Imaging, Department of Radiology, Massachusetts General Hospital, Harvard Medical School, Boston, MA, USA; <sup>5</sup>Clinical Neurosciences Division, Department of Veterans Affairs National Center for Posttraumatic Stress Disorder, West Haven, CT, USA; <sup>6</sup>Department of Psychiatry, Yale University School of Medicine, New Haven, CT, USA; <sup>7</sup>Department of Anatomy and Biology, and Biological Chemistry, University of California, Irvine, CA, USA; <sup>8</sup>Department of Neurobiology and Child Study Center, Yale University School of Medicine, New Haven, CT, USA and <sup>9</sup>John Hopkins School of Medicine, Baltimore, MD, USA