

UC San Diego

UC San Diego Previously Published Works

Title

High mutation detection rates in cerebral cavernous malformation upon stringent inclusion criteria: one-third of probands are minors

Permalink

<https://escholarship.org/uc/item/7rx4b2j9>

Journal

Molecular Genetics & Genomic Medicine, 2(2)

ISSN

2324-9269

Authors

Spiegler, Stefanie
Najm, Juliane
Liu, Jian
et al.

Publication Date

2014-03-01

DOI

10.1002/mgg3.60

Peer reviewed

ORIGINAL ARTICLE

High mutation detection rates in cerebral cavernous malformation upon stringent inclusion criteria: one-third of probands are minors

Stefanie Spiegler¹, Juliane Najm¹, Jian Liu², Stephanie Gkalypoudis¹, Winnie Schröder¹, Guntram Borck³, Knut Brockmann⁴, Miriam Elbracht⁵, Christine Fauth⁶, Andreas Ferbert⁷, Leonie Freudenberg⁸, Ute Grasshoff⁹, Yorck Hellenbroich¹⁰, Wolfram Henn¹¹, Sabine Hoffjan¹², Irina Hüning¹⁰, G. Christoph Korenke¹³, Peter M. Kroisel¹⁴, Erdmute Kunstmann¹⁵, Martina Mair¹¹, Susanne Munk-Schulenburg¹⁶, Omid Nikoubashman¹⁷, Silke Pauli¹⁸, Sabine Rudnik-Schöneborn⁵, Irene Sudholt¹⁹, Ulrich Sure²⁰, Sigrid Tinschert^{21,*}, Michaela Wiednig²², Barbara Zoll¹⁸, Mark H. Ginsberg² & Ute Felbor¹

¹Department of Human Genetics, University Medicine Greifswald and Interfaculty Institute of Genetics and Functional Genomics, University of Greifswald, Greifswald, Germany

²Department of Medicine, University of California San Diego, San Diego, California

³Institute of Human Genetics, University of Ulm, Ulm, Germany

⁴Department of Paediatrics and Paediatric Neurology, University of Göttingen, Göttingen, Germany

⁵Institute of Human Genetics, University of Aachen, Aachen, Germany

⁶Division of Human Genetics, Medical University Innsbruck, Innsbruck, Austria

⁷Department of Neurology, Klinikum Kassel GmbH, Kassel, Germany

⁸Department of Neuropaediatrics, University Hospital Dresden, Dresden, Germany

⁹Institute of Medical Genetics and Applied Genomics, Rare Disease Center Tübingen, University of Tübingen, Tübingen, Germany

¹⁰Institute of Human Genetics, University of Lübeck, Lübeck, Germany

¹¹Department of Human Genetics, Saarland University, Homburg/Saar, Germany

¹²Department of Human Genetics, Ruhr-University, Bochum, Germany

¹³Department of Neuropaediatrics, Children's Hospital, Oldenburg, Germany

¹⁴Institute of Human Genetics, Medical University Graz, Graz, Austria

¹⁵Institute of Human Genetics, University of Würzburg, Würzburg, Germany

¹⁶Institute of Human Genetics, University of Freiburg, Freiburg, Germany

¹⁷Department for Interventional and Diagnostic Neuroradiology, University Hospital Aachen, Aachen, Germany

¹⁸Institute of Human Genetics, University of Göttingen, Göttingen, Germany

¹⁹Institute of Medical Genetics, University of Zürich, Zürich, Switzerland

²⁰Department of Neurosurgery, University Hospital Essen, Essen, Germany

²¹Institute of Clinical Genetics, Technical University of Dresden, Dresden, Germany

²²Department of Environmental Dermatology and Venereology, Medical University Graz, Graz, Austria

Keywords

Age at disease onset, *CCM1*, *CCM2*, *CCM3*, cerebral cavernous malformation, HEG1, mutation detection rate, predictive testing

Correspondence

Ute Felbor, Department of Human Genetics, University Medicine Greifswald, Fleischmannstr. 42-44, D-17475 Greifswald, Germany. Tel: +49-3834-86-5371; Fax: +49-3834-86-5369; E-mail: felbor@uni-greifswald.de

Present address

*Division of Human Genetics, Medical University Innsbruck, Innsbruck, Austria

Abstract

Cerebral cavernous malformations (CCM) are prevalent vascular malformations occurring in familial autosomal dominantly inherited or isolated forms. Once CCM are diagnosed by magnetic resonance imaging, the indication for genetic testing requires either a positive family history of cavernous lesions or clinical symptoms such as chronic headaches, epilepsy, neurological deficits, and hemorrhagic stroke or the occurrence of multiple lesions in an isolated case. Following these inclusion criteria, the mutation detection rates in a consecutive series of 105 probands were 87% for familial and 57% for isolated cases. Thirty-one novel mutations were identified with a slight shift towards proportionally more *CCM3* mutations carriers than previously published (*CCM1*: 60%, *CCM2*: 18%, *CCM3*: 22%). In-frame deletions and exonic missense variants requiring functional analyses to establish their pathogenicity were rare: An in-frame deletion within the C-terminal FERM domain of *CCM1* resulted in decreased protein expression and impaired binding to the transmembrane

Funding Information

Stefanie Spiegler and Juliane Najm are funded by EU grant EnVision (FP7-REGPOT-2010-1, grant no. 264143). M. H. G. is funded by the National Institutes of Health (NIH; R01 HL106489). This work was supported by the Bavarian Genome Network.

Received: 2 September 2013; Revised: 22 November 2013; Accepted: 2 December 2013

Molecular Genetics & Genomic Medicine
2014; 2(2): 176–185

doi: 10.1002/mgg3.60

Introduction

Cerebral cavernous malformations (CCM; MIM 116860, 603284, 603285) are autosomal dominantly inherited vascular malformations mainly caused by unambiguously pathogenic heterozygous loss-of-function mutations in one of three genes, *CCM1*, *CCM2* or *CCM3*. In 2008, we had presented a first follow-up on 28 probands affected with CCM (Stahl et al. 2008). The mutation detection rates had been extremely high, being 94% for familial CCM and 60% for isolated CCM. Since 2005, inclusion criteria for diagnostic genetic testing have either been a positive family history or the occurrence of multiple lesions in an isolated case. Of note, our molecular genetic testing had been based on direct sequencing of *CCM1*, *CCM2*, and *CCM3*, quantitative analyses to detect larger *CCM1-3* deletions/duplications using multiplex ligation-dependent probe amplifications (MLPA), and – when required – transcript, protein expression, and interaction analyses from the very beginning onwards.

We here present a consecutive series of 77 further index cases analyzed since 2009 and highlight that the proportion of children and adolescents under the age of 18 presenting as index cases is higher than previously thought (Günel et al. 1996; Siegel et al. 2005). In our cohort, one-third of index patients that were shown to carry a heterozygous mutation in either *CCM1*, *CCM2* or *CCM3* are children or adolescents. Since fulminant courses of the disease have only rarely been reported in infants affected with CCM (Ng et al. 2006; Sürücü et al. 2006; Gianfrancesco et al. 2007), we describe two *CCM1* mutation carriers who presented with hemiparesis during their second and third year of life requiring immediate surgical intervention. One individual's younger sibling had predictive genetic testing several years later.

protein heart of glass (HEG1). Notably, 20% of index cases carrying a *CCM* mutation were below age 10 and 33% below age 18 when referred for genetic testing. Since fulminant disease courses during the first years of life were observed in *CCM1* and *CCM3* mutation carriers, predictive testing of minor siblings became an issue.

Materials and Methods**Genetic testing**

Genotype-phenotype analyses of individuals affected with CCM were approved by local ethics committees (University of Würzburg, Study 21/05, University Medicine Greifswald, No. BB 94/11a) and performed with informed consent. Genomic DNA was extracted from peripheral blood leukocytes and all coding *CCM1-3* exons and adjacent splice sites were directly sequenced on an ABI 3130xl automated sequencer (Applied Biosystems, Life Technologies GmbH, Darmstadt, Germany) and analyzed with SeqPilot software (JSI medical systems GmbH, Kippenheim, Germany). Mutation-negative individuals were subsequently screened for large *CCM1-3* alterations using SALSA MLPA Kits P130 & P131 (MRC Holland, Amsterdam, Netherlands) (Gaetzner et al. 2007). GenBank and Ensembl accession numbers are as follows: *CCM1* (GenBank: NM_194456.1, Ensembl: ENST00000394507; numbering of coding exons 5-20), *CCM2* (GenBank: NM_031443.3, Ensembl: ENST00000258781), and *CCM3* (GenBank: NM_145860.1, Ensembl: ENST00000392750; numbering of coding exons 4-10). Sequences were analyzed in SeqPilot with the Ensembl datasets. DNA mutation numbering is based on cDNA sequence with +1 corresponding to the A of the ATG translation initiation codon. In silico analyses to predict the pathogenicity of unclassified variants were performed using MutationTaster (<http://www.mutationtaster.org/>), MutPred (<http://mutpred.mutdb.org/>), PolyPhen-2 (<http://genetics.bwh.harvard.edu/pph2/>), and SIFT (http://sift.jcvi.org/www/SIFT_enst_submit.html) for the exonic missense and small in-frame mutations and BDGP (http://www.fruitfly.org/seq_tools/splice.html), Human Splicing Finder (<http://www.umd.be/HSF/>), and NetGene2 (<http://www.cbs.dtu.dk/services/NetGene2/>) for mutations affecting splice sites and c.313G>C.

Transcript analyses

In order to analyze the effects of the *CCM1:c.2025+1G>A* splice site mutation, RNA was extracted from untreated peripheral blood leukocytes using the PAXgene Blood RNA kit (PreAnalytiX, Qiagen, Hilden, Germany). cDNA was synthesized using SuperScript™ III Reverse Transcriptase (Invitrogen, Life Technologies GmbH, Darmstadt, Germany). The region around the presumed skipping of exon 18 of *CCM1* was amplified using a cDNA-specific forward primer complementary to the exon 16/exon 17 junction (5'-AGCAAGGTTTCCTAAATGAAG-3') and a specific reverse primer complementary to the exon 19/exon 20 junction (5'-CGAGACCAGCCTGTTTTGTA-3'). PCR products were size-separated by agarose gel electrophoresis prior to TOPO TA-Cloning (Invitrogen) and sequencing.

Generation of plasmids

The human full-length FLAG-tagged *CCM1* (FLAG-CCM1) construct used for transient expression in HEK293 cells has been described previously (Stahl et al. 2008). To generate FLAG-CCM1:p.N607_K675del, the altered coding sequence of *CCM1* lacking human exon 18 (*CCM1:c.2025+1G>A*, *CCM1:p.N607_K675del*) was similarly fused to a FLAG tag, PCR-cloned into the pCR2.1 vector and subcloned into pcDNA3.1(+) vector. The plasmid pRc/CMV2-EGFP served as positive control for transfections and as negative control for western blots.

Protein expression and HEG1-binding assay

HEK293A cells were cultured in DMEM (MediaTek) supplemented with 10% FBS (Sigma, Saint Louis, MO), L-glutamine, nonessential amino acids, and penicillin/streptomycin (all from Invitrogen). Cells were transfected with Lipofectamine Plus (Invitrogen) reagent following the manufacturer's protocol. Twenty-four hours after transfection, cells were washed twice with ice-cold PBS and lysed in ice-cold lysis buffer (50 mmol/L Tris-HCl pH 7.4, 150 mmol/L NaCl, 0.5% NP-40, 5 mmol/L MgCl₂) with freshly supplemented EDTA-free protease inhibitors (Roche, Mannheim, Germany). Cell lysates were cleared by centrifuging at 20,000g for 15 min at 4°C. An aliquot of supernatant was boiled in SDS-PAGE sample buffer and resolved by SDS-PAGE. After transferring onto a nitrocellulose membrane, western blot was performed using mouse anti-FLAG M2 antibody (Sigma) to determine the FLAG-tagged CCM1 protein expressions.

The final lysate volumes were adjusted to level the expression of FLAG-CCM1 wild-type and mutant proteins. Recombinant biotinylated HEG1 and integrin α IIb

cytoplasmic tail protein production was described previously (Kleaveland et al. 2009). ELISA plates were coated with 50 μ L of 10 μ g/mL neutravidin (Thermo, Schwerte, Germany) for overnight, blocked with 1% BSA (Sigma) and then incubated with 2 μ g/mL HEG1 tail protein or α IIb tail protein, respectively. After washing three times with wash buffer (0.2% Triton X-100, 1 \times PBS), plates were incubated with cell lysates accordingly. After washing, the plates were incubated with mouse anti-FLAG M2 antibody (Sigma) and subsequently rabbit anti-mouse IgG HRP-conjugated antibody (Thermo). The plates were developed with chemiluminescence reagent (Thermo) and read using Victor 2 plate reader (PerkinElmer, Waltham, MA). Data were analyzed in Graphpad Prizm software.

Results

Summarizing the data published by Stahl et al. (2008; 28 probands divided into 23 mutation carriers and five mutation-negative individuals, see Table S1) and those derived from the current series of 77 further probands (Table 1; including 56 mutation carriers, two unclassified variants and 19 mutation-negative individuals), 79 of the 105 index cases were found to carry a heterozygous mutation in either the *CCM1*, the *CCM2* or the *CCM3* gene. 60% of mutations were found in the *CCM1* gene ($n = 48$), 18% in *CCM2* ($n = 14$), and 22% in *CCM3* ($n = 17$). 32% ($n = 25$) of index cases had a stop mutation, 34% ($n = 27$) a frameshift mutation, 28% ($n = 22$) a splice site mutation, affecting or located next to a consensus AG/GT splice site and predicted to result in a frameshift, and 4% ($n = 3$) a large genomic deletion. In two cases (2%), a splice site mutation resulted in single exon in-frame deletions of *CCM1* exon 18 and *CCM1* exon 19, respectively. A three base pair in-frame deletion within *CCM1* in an isolated case and an exonic *CCM1* missense mutation were categorized as unclassified variants (UV) and are highlighted by bold letters in Table 1. In its last column, Table 1 also demonstrates that one-third of index cases carrying a *CCM* mutation were below age 18 when referred for genetic testing.

Case report of a 1-year-old *CCM1* mutation carrier and predictive testing of his infant sister

As an example for fulminant disease courses in infants, we here depict in more detail an index case that had experienced progressive right-sided hemiparesis at the age of 18 months prior to resection of a hemorrhaging cavernoma in the left cerebral hemisphere. At that time, a further larger cavernoma had been observed in the right frontal lobe, which increased in size and was electively

Table 1. CCM1–3 mutations and UVs in the current series of 77 consecutive, unrelated probands.

Gene	Exon ¹	Nucleotide exchange	Predicted amino acid change	Presentation ²	Reference	Age at referral to genetic testing
CCM1	6	c.143dupA	p.R49Efs*15	f	Cavé-Riant et al. (2002)	51
	7	c.313G>C	p.G105R	f	Novel	12
	8	c.406C>T	p.Q136*	f	Novel	46
	9	c.557dupT	p.T188Nfs*2	f	Novel	1
	IVS9	c.729+5G>A	p.Q201Rfs*2 ³	f	Novel	44
	IVS9	c.730-1G>A	p.?	i	Davenport et al. (2001)	27
	10	c.842delA	p.D281Afs*7	f	Novel	28
	IVS10	c.845+1G>A	p.?	i	Novel	36
	IVS10	c.845+1G>T	p.?	f	Novel	77
	11	c.877delC	p.H293Tfs*12	f	Novel	15
	12	c.1093G>T	p.G365*	f	Novel	1
	13	c.1166delG	p.G389Efs*5	f	Novel	71
	13	c.1197_1199delCAA	p.N399del	f	Novel	44
	IVS13	c.1255-1G>A	p.Y419Ffs*15 ³	f	Cavé-Riant et al. (2002)	31
	14	c.1255_1270delTATGAAAAAGTTCGAA	p.E420Tfs*12	f	Novel	78
	14	c.1267C>T ⁴	p.R423*	i/f	Cavé-Riant et al. (2002)	23,63,79,44,32
	14	c.1306_1310delTTGAA	p.L436Afs*4	f	Battistini et al. (2007)	7
	IVS14	c.1412-1G>C	p.?	i	Novel	26
	15	c.1431T>A	p.Y477*	i	Novel	24
	15	c.1531delG	p.D511Mfs*2	i	Novel	23
	IVS15	c.1564-1G>A	p.?	f	Novel	32
	16	c.1619T>A	p.L540*	f	Novel	10
	16	c.1660_1678delTTGGCAAGTCTGCTTTTGC	p.L554Kfs*2	i	Novel	14
	16	c.1678C>T	p.Q560*	f	Stahl et al. (2008)	8
	IVS16	c.1730+4_1730+7delAGTA ⁴	p.I522* ³	f	Cavé-Riant et al. (2002)	51,17
	17	c.1806_1807insAT	p.H603Ifs*59	i	Novel	31
	18	c.1950dupC	p.S651Qfs*4	f	Novel	13
	18	c.1961_1962delAA	p.K654Sfs*21	f	Novel	43
	IVS18	c.2025+1G>A	p.N607_K675del ³	f	Denier et al. (2004)	21
	IVS18	c.2026-12A>G	p.A676_Q714del ³	f	Laberge-le Couteux et al. (1999), Cavé-Riant et al. (2002)	5
CCM2	1	Deletion of entire CCM1 gene		f	Gaetzner et al. (2007)	51
	1	c.1-36_4del, 40 bp deletion including start codon	p.?	i	Novel	35
	1	c.30G>A ⁴	No transcript	i/f	Liquori et al. (2003)	16,71
	IVS2	c.205-2_205-1delAGinsT	p.Y69Vfs*3 ³	f	Stahl et al. (2008)	43
	10	c.1071_1074dupCCCT	p.E359Pfs*2	f	Novel	47
CCM3	10	c.1255dupG	p.D419Gfs*2	f	Novel	33
	4	c.63_64dupCC	p.L22Pfs*13	f	Novel	42
	5	c.103C>T ⁴	p.R35*	i/f	Bergametti et al. (2005)	8,11,20,1
	5	c.113delIT	p.L38Rfs*7	f	Novel	53
	IVS6	c.269-1G>T	p.?	f	Novel	3
	7	c.317delA	p.K106Rfs*20	i	Novel	2
	7	c.334_337delCAAA	p.Q112Ffs*13	f	Novel	20
	7	c.391delA	p.I131Sfs*4	f	Novel	1
	IVS8	c.475-2A>G	p.A119Gfs*42 ³	i	Novel	22
	IVS9	c.558-1G>C ⁴	p.?	i/f	Novel	11,36
IVS9	c.558-2A>C	p.?	i	Novel	3	
10	c.586C>T	p.R196*	i	Bergametti et al. (2005)	17	
10	c.598C>T	p.Q200*	f	Schröder et al. (2014)	50	

UVs are depicted in bold letters. The 19 mutation-negative index cases of this cohort are not included.

¹Exon numbering according to Ensembl CCM1 transcript NM_194456.1 (coding Exons 5–20), CCM2 transcript NM_031443.3 and CCM3 transcript NM_145860.1 (coding Exons 4–10).

²Presentation: f, familial; i, isolated.

³Confirmed by transcript analysis.

⁴Was observed in two or more independent families as judged by family history, ages are given for all index patients.

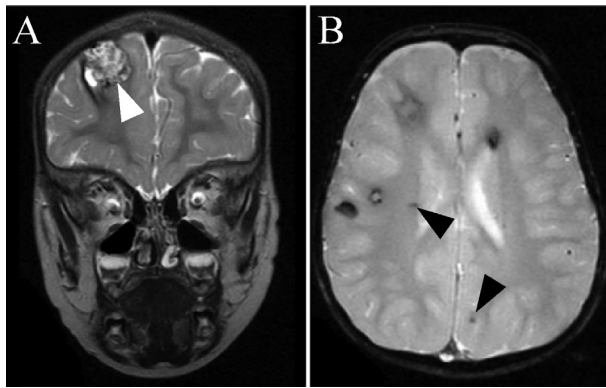

Figure 1. Characteristic MRI findings in CCM. MRI of a 1-year-old *CCM1* mutation carrier showing coronal (A) T2 and (B) axial T2*w sequences. (A) There is a huge mulberry-like cavernoma in the right frontal lobe (white arrowhead). Blood-degradation products of varying age cause a reticulated signal within the cavernoma. (B) T2*w imaging reveals multiple hypointense areas corresponding to hemosiderin depositions of several larger and dot-sized cavernomas (arrowheads).

resected at the age of 2 years and 4 months (Fig. 1A). In addition, the boy revealed multiple further silent cavernomas (Fig. 1B) and a vascular retinal malformation. At the age of 3½ years, mild residual hemiparesis primarily of the right leg was documented, while yearly MRI demonstrated stable cavernomatosis until the age of currently 8 years. The proband was already listed in the cohort from Stahl et al. 2008 and is heterozygous for the *CCM1* gene mutation c.1255-4_1255-2delGTA, which is predicted to destroy the splice acceptor site of exon 14 and to result in a truncated protein. This mutation had also been reported to segregate in a three-generation pedigree (Verlaan et al. 2002).

The proband's father reported that he had experienced headaches in his childhood, but has been asymptomatic thereafter. The parents are first degree cousins and both parents decided to be genetically tested and actively asked for predictive testing of their younger daughter when she was 3 years and 8 months old. Only the father, but not his daughter turned out to carry his son's mutation, but thus far has not decided to ask for neuroimaging.

Functional characterization of a single exon in-frame deletion within the FERM domain of *CCM1*: decreased protein expression and loss of binding to HEG1

Previously, a genomic deletion involving *CCM2* exon 2 had been shown to lead to an in-frame deletion of 58 amino acids resulting in impaired binding of *CCM2*: p.P11_K68del to *CCM1* and the inability to form a

CCM1/CCM2:p.P11_K68del/*CCM3* complex in vitro (Stahl et al. 2008). An in-frame deletion of 18 amino acids encoded by *CCM3* exon 5 (*CCM3*:p.L33_K50del) had been reported to result in loss of *CCM3*: p.L33_K50del binding to serine/threonine protein kinases *STK25* and *MST4* (Voss et al. 2009). Therefore, we intended to elucidate the mechanisms of action of *CCM1*: p.N607_K675del identified in this study.

The mutation c.2025+1G>A within *CCM1* (*CCM1*: p.N607_K675del) was found in a 21-year-old female who reported to have experienced sudden right-sided hemiparesis at the age of 2 years. A large cavernoma in the left basal ganglia had only been partially removed and her right-sided hemiparesis persisted. Her mother suffered from drug-resistant epilepsy due to multiple cavernomas since the age of 42 and underwent surgical resection of two temporal cavernomas at the age of 46 (Fig. 2A). She also turned out to be a heterozygous carrier of *CCM1*: c.2025+1G>A (Fig. 2B and C).

CCM1:c.2025+1G>A affects a canonical splice site and is predicted to lead to an in-frame deletion of exon 18 (Fig. 2D). Screening of the entire *CCM1*, *CCM2*, and *CCM3* genes by direct sequencing and MLPA did not demonstrate a further pathogenic mutation in this proband. Consequently, cDNA analyses were performed demonstrating aberrant splicing of exon 18 resulting in a *CCM1* transcript lacking exon 18 (Fig. 2E and F). *CCM1* Exons 14 to 20 encode for the C-terminal FERM domain of the *CCM1/KRIT1* protein. Numerous mutations of all types have been reported to cluster within this region. In particular, independent transcript analyses have shown that the splice site mutation *CCM1*:c.2026-12A>G results in the deletion of entire exon 19, which encodes 39 amino acids (*CCM1*:p.A676_Q714del) (Table 1 and Laberge-le Couteux et al. 1999; Cavé-Riant et al. 2002; Riant et al. 2013b).

CCM1:c.2025+1G>A is predicted to cause a 69 amino acid deletion (*CCM1*:p.N607_K675del), which resides within the C-terminal FERM domain of the *CCM1/KRIT1* protein that has been shown to interact with several proteins including RAS-related protein *RAP1*, which was shown to maintain the integrity of endothelial junctions (Glading et al. 2007). Most recently, the structure of the complex of *CCM1* FERM domains and the C-terminus of the transmembrane protein heart of glass (*HEG1*) was solved (Gingras et al. 2012). As demonstrated in a model of the FERM domain (Fig. 3A), the N-terminal beta sheet of the F3 lobe that forms an essential part of the *HEG1*-binding site is deleted in *CCM1*:p.N607_K675del, while the major *RAP1*-binding site is spared. In order to investigate whether such a structurally altered protein would be stable, the expression of recombinant mutant *CCM1*: p.N607_K675del protein was analyzed. Recombinant

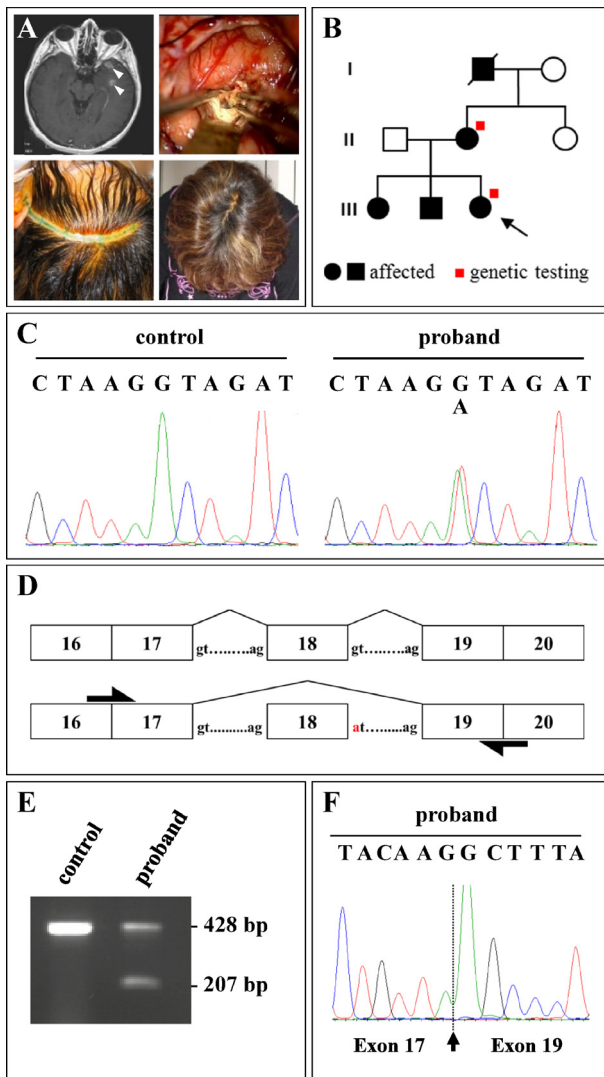

Figure 2. Single exon in-frame deletion within the FERM domain of CCM1. (A) Contrast-enhanced T1-weighted MR showing two left temporal cavernomas (white arrowheads) causing drug-resistant epilepsy in a 46-year-old female (upper left panel). Intraoperative view after resection of the two temporal cavernomas and their surrounding hemosiderin (upper right panel). Minimal skin incision (lower left panel). Cosmetic result after 1 week (lower right panel). (B) Pedigree of the proband's family. (C and D) Direct sequencing revealed the splice site mutation c.2025+1G>A within *CCM1* likely resulting in skipping of exon 18. (E) A smaller transcript is visible in the proband. (F) Electropherogram showing the junction between exon 17 and exon 19 in the smaller transcript.

FLAG-tagged CCM1 protein lacking the 69 amino acids encoded by exon 18 (FLAG-CCM1:p.N607_K675del) was expressed with significantly reduced efficiency (~20%) in HEK293 cells when compared to FLAG-tagged CCM1 (Fig. 3B). To analyze whether interaction of CCM1:p.N607_K675del with HEG1 is abrogated, cell lysates were

adjusted accordingly to make sure that the abundance of both wild-type and mutant proteins were similar. Capture ELISA assays revealed that FLAG-CCM1:p.N607_K675del showed markedly reduced binding to the HEG1 cytoplasmic tail when compared to FLAG-tagged CCM1 protein indicating that loss of exon 18 disrupts the interaction capacity of CCM1 to HEG1 (Fig. 3C). Thus, the in-frame deletion of exon 18 within *CCM1* fits into the spectrum of loss-of-function mutations observed for *CCM1*, *CCM2*, and *CCM3*.

Unclassified variants within *CCM1*

The small in-frame deletion c.1197_1199delCAA (CCM1:p.N399del) results in the omission of a conserved asparagine within the ankyrin 4 repeat domain. According to Mutation Taster and SIFT, this deletion is probably damaging. It was found in a 42-year-old individual who had been diagnosed as having multiple cavernomas after a severe attack of headaches. However, this in-frame deletion was inherited from his mother who was asymptomatic and had no lesions on MRI at the age of 70 years. Further in silico analyses revealed no differences in potential splice sites (HSF, NetGene2, BDGP). Taken together, c.1197_1199delCAA was classified as UV.

The novel UV c.313G>C within the *CCM1* gene was found in a 12-year-old proband whose family did not consent to transcript and segregation analyses so far. In silico analyses suggest that this exonic missense variant changes a conserved glycine into an arginine (p.G105R) and is probably damaging (Polyphen2, Mutation Taster, SIFT, MutPred). According to HSF, the use of an alternative downstream splice acceptor within exon 7 is also conceivable. However, *CCM1*:c.313G>C cannot be considered to be a disease-causing mutation at this stage. The patient's parents have been informed that neuroradiological imaging is currently recommended to those at-risk family members who want to specify their disease risk.

Discussion

Taken together, mutation detection rates for all 105 index cases analyzed between 2005 and 2012 are 87% for familial ($n = 55$ of 63) and 57% for isolated cases ($n = 24$ of 42). Thus, they are slightly lower but consistent with the ones reported previously (Denier et al. 2006; Stahl et al. 2008). Given that Knudson's two-hit hypothesis has been confirmed for several hereditary vascular malformations (Limaye et al. 2009), one explanation of the observed lower mutation detection rate in isolated cases would be the postzygotic occurrence of both hits that may remain undetected in peripheral blood cells with the mutation scanning techniques applied. Notably, the CCM cohort

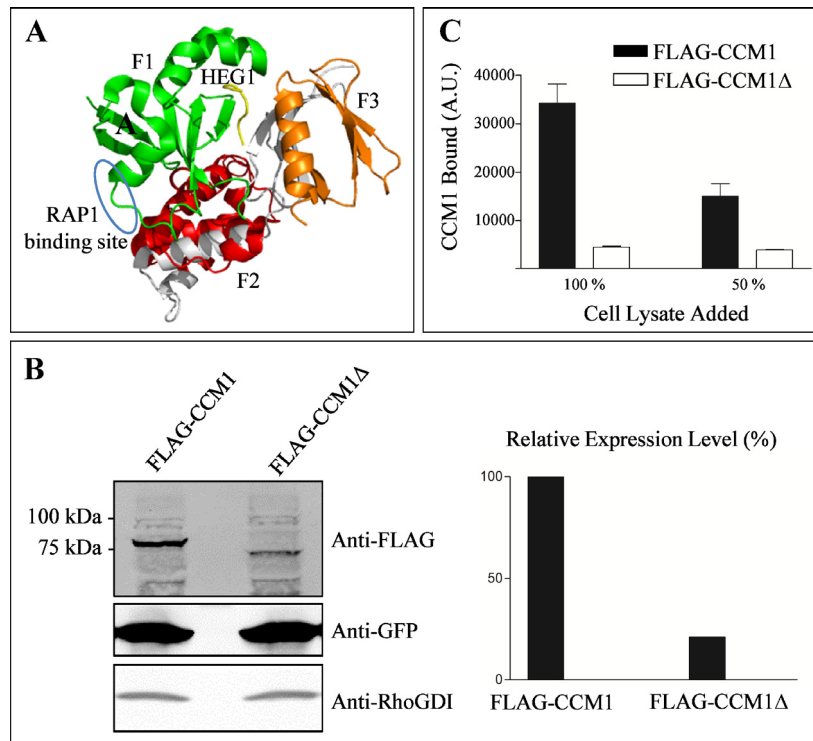

Figure 3. Single exon in-frame deletion within the FERM domain of CCM1 results in decreased protein expression and abrogates binding to HEG1. (A) Molecular view of CCM1 FERM domain bound to the HEG1 tail. The HEG1 tail is shown in yellow. The CCM1 FERM domain consists of three subdomains: F1 (green), F2 (red), and F3 (orange). The deletion in CCM1 encompassing the amino acids encoded by exon 18 is shown in gray and results in the deletion of structural elements within the FERM subdomains F2 and F3. The model also illustrates that the deletion spares the RAP1-binding site within CCM1 which is encircled in blue. (B) Western blot analysis of protein lysates. Compared with wild-type 84 kDa FLAG-CCM1 (lane 1), FLAG-CCM1:p.N607_K675del (FLAG-CCM1Δ) migrated at about 77 kDa (lane 2) and its expression was significantly reduced to ~20% of the FLAG-CCM1 wildtype, while cotransfected GFP and endogenous RhoGDI levels were not altered. (C) Capture ELISA assays demonstrate that HEG1-bound significantly reduced amounts of FLAG-CCM1Δ (open bars) when compared to FLAG-CCM1 (black bars). Cell lysates were adjusted to match the FLAG-CCM1 expression levels.

presented in this study was initiated in 2005 in a combined diagnostic and research setting using stringent inclusion criteria. A recent *CCM1-3* gene analysis which included patients referred for cerebral hemorrhages of unknown etiology yielded a significantly lower mutation detection rate of 44% (Riant et al. 2013b).

13% ($n = 8$) of familial and 43% ($n = 18$) of isolated cases of this cohort remain mutation-negative (Fig. 4), if the two carriers of the unclassified variants (UV, only 2%) are not considered as pathogenic. Although some of the mutation-negative cases may bear a mutation in regulatory regions of the known *CCM1-3* genes, this observation alludes to further genetic heterogeneity in CCM. However, the identification of novel CCM genes using trio-based exome sequencing may be hampered by the above-mentioned postzygotic somatic mosaicism in isolated mutation-negative cases, genetic heterogeneity itself, and incomplete disease penetrance. Magnetic resonance imaging of parents from isolated cases revealed that a

large proportion of presumed isolated cases are in fact unrecognized familiar forms (Labauge et al. 1998). Therefore, we suggested to the referring physicians that genetic counseling and molecular as well as neuroradiological evaluation should be offered to parents and subsequently to further at-risk family members of all isolated cases with multiple lesions. Most relatives of individuals categorized as isolated in this study have not yet decided to pursue further steps.

Regarding the distribution of *CCM1*, *CCM2*, and *CCM3* mutation rates, a slight shift toward proportionally more *CCM3* mutations carriers than previously published (Stahl et al. 2008) was observed: 60% of mutations were found in the *CCM1* gene ($n = 48$), 18% in *CCM2* ($n = 14$), and 22% in *CCM3* ($n = 17$). Such a tendency can also be observed in the French cohorts: *CCM3* mutation carriers were found in 13% in 2006, which increased to 16% and 18% in 2013 (Denier et al. 2006; Riant et al. 2013a,b), the distribution being comparable with the

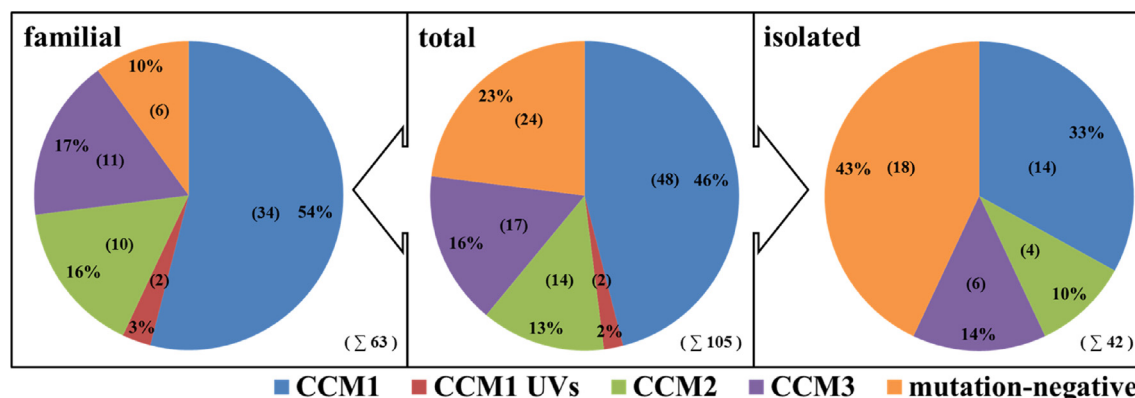

Figure 4. Distribution of mutations of the entire CCM cohort. The data reported by Stahl et al. (2008) are included. Total numbers are given in brackets. UV, unclassified variant, integrated into the figure as a separate entity.

cohort presented here: 63% for *CCM1*, 19% for *CCM2*, and 18% for *CCM3* (Riant et al. 2013b). Furthermore, it was suggested in the larger French cohort that *CCM3* mutations might be associated with the development of multiple meningiomas (Riant et al. 2013a): seven unrelated *CCM3* mutation carriers out of 54 were shown to have dural-based lesions with typical radiological features of meningiomas. In line with this observation, two *CCM3* mutations were associated with meningiomas in our group of 17 *CCM3* mutation carriers: c.317delA (unpublished data) and c.598C>T (Schröder et al. 2014).

Notably, the mean age at referral was 18 years for index patients with a *CCM3* mutation (ranging from 1 to 53 years), while the mean age at referral was 30.5 years for *CCM1* probands (ranging from 1 to 79 years) and 40 years for *CCM2* probands (ranging from 16 to 71 years) (Table 1 and Table S1 adding the age at referral to the probands published by Stahl et al. (2008), see Table S1).

Since predictive testing of infant at-risk relatives becomes an issue, we have grouped children and adolescents into two groups, those below age 10 who might require sedation for MRI and those below age 18. In our cohort of 79 index patients who harbored a mutation in *CCM1*, *CCM2*, or *CCM3*, 20% ($n = 16$) of index cases were below the age of 10 and 33% ($n = 26$) of index cases below the age of 18. *CCM1* mutations were identified in 15 probands younger than 18 years (19%) and *CCM3* mutations in 10 (13%), while a *CCM2* mutation was observed only once in this age group in our cohort (1%). Given that the age of disease manifestation (e.g., 2 years for the proband carrying *CCM1*:c.2025+1G>A; Fig. 2) has previously been much earlier than the age at referral to genetic testing (e.g., 21 years for the same proband), disease manifestation is likely much earlier than previously reported.

In the past, it has been referenced that 9% of individuals become symptomatic before age 10 (Siegel et al. 2005). However, the original publication (Gunel et al. 1996) referred to by Siegel et al. (2005) was likely biased toward *CCM1* mutation carriers: Among 47 patients mostly derived from Hispanic American kindreds that later turned out to carry a nonsense founder mutation in *CCM1* (Sahoo et al. 1999; Zhang et al. 2000), only four were given a diagnosis before the age of 10. More recently, mutation carriers have been grouped in two categories, those with disease manifestation before and after age 15 (Denier et al. 2006). In this cohort, 20% of patients became symptomatic before age 15, the proportions being 17% for *CCM1*, 19% for *CCM2*, and 50% for *CCM3* (Denier et al. 2006). The proportions of our patients with an onset below age 15 are 25% for *CCM1* (12/48), 0% for *CCM2* and 53% for *CCM3* (9/17). One explanation for earlier disease manifestation in *CCM3* mutation carriers has been the observation that children harboring a *CCM3* mutation present with significantly more lesions than those with a *CCM1* mutation at a similar age (Nikoubashman et al. 2013).

Predictive testing of at-risk family members below age 18 was requested and performed in 12 cases after thorough genetic counseling (for further information on counseling in the context of predictive testing for CCM see Schröder et al. 2014). As demonstrated for the family of the *CCM1*:c.1255-4_1255-2delGTA mutation carrier who had experienced increasing right-sided hemiparesis at the age of 18 months (Fig. 1A and B), the respective familial mutation was excluded in eight relatives under the age of 18 (data not shown), thus relieving these relatives and their families of unnecessary anxieties and medical examinations.

Improved neuroimaging methods have led to increased identification of incidental isolated cavernomas that often

remain clinically silent. Similarly, it can be anticipated that entire *CCM* gene deletions or small mutations within known *CCM* genes will occur as coincidental findings during diagnostic genome-wide array or next-generation sequencing analyses of, for example, syndromic neonates or infants with developmental delay. Better knowledge of early disease manifestations and courses resulting in guidelines on neuropsychiatric and neuroradiological monitoring and management of mutation carriers in this age group will be useful for genetic counseling of their families.

Acknowledgments

The authors thank the patients for their cooperation. S. Göbel and S. Gätzner are thanked for technical assistance. S. S., J. N. and U. F. are funded by EU grant EnVision (FP7-REGPOT-2010-1, Grant No 264143). M. H. G. is funded by the National Institutes of Health (NIH; R01 HL106489). This work was supported by the Bavarian Genome Network (U.F.).

Conflict of Interest

None declared.

References

- Battistini, S., R. Rocchi, A. Cerase, A. Citterio, L. Tassi, G. Lando, et al. 2007. Clinical, magnetic resonance imaging, and genetic study of 5 Italian families with cerebral cavernous malformation. *Arch. Neurol.* 64:843–848.
- Bergametti, F., C. Denier, P. Labauge, M. Arnoult, S. Boetto, M. Clanet, et al. 2005. Mutations within the programmed cell death 10 gene cause cerebral cavernous malformations. *Am. J. Hum. Genet.* 76:42–51.
- Cavé-Riant, F., C. Denier, P. Labauge, M. Cécillon, J. Maciazek, A. Joutel, et al. 2002. Spectrum and expression analysis of *KRIT1* mutations in 121 consecutive and unrelated patients with cerebral cavernous malformations. *Eur. J. Hum. Genet.* 10:733–740.
- Davenport, W. J., A. M. Siegel, J. Dichgans, P. Drigo, I. Mammi, P. Pereda, et al. 2001. *CCM1* gene mutations in families segregating cerebral cavernous malformations. *Neurology* 56:540–543.
- Denier, C., S. Goutagny, P. Labauge, V. Krivosic, M. Arnoult, A. Cousin, et al. 2004. Mutations within the *MGC4607* gene cause cerebral cavernous malformations. *Am. J. Hum. Genet.* 74:326–337.
- Denier, C., P. Labauge, F. Bergametti, F. Marchelli, F. Riant, M. Arnoult, et al. 2006. Genotype–phenotype correlations in cerebral cavernous malformations patients. *Ann. Neurol.* 60:550–556.
- Gaetzner, S., S. Stahl, O. Sürücü, A. Schaafhausen, B. Halliger-Keller, H. Bertalanffy, et al. 2007. *CCM1* gene deletion identified by MLPA in cerebral cavernous malformation. *Neurosurg. Rev.* 30:155–159; discussion 159–160.
- Gianfrancesco, F., M. Cannella, T. Martino, V. Maglione, T. Esposito, G. Innocenzi, et al. 2007. Highly variable penetrance in subjects affected with cavernous cerebral angiomas (*CCM*) carrying novel *CCM1* and *CCM2* mutations. *Am. J. Med. Genet. B Neuropsychiatr. Genet.* 144:691–695.
- Gingras, A. R., J. J. Liu, and M. H. Ginsberg. 2012. Structural basis of the junctional anchorage of the cerebral cavernous malformations complex. *J. Cell Biol.* 199:39–48.
- Glading, A., J. Han, R. A. Stockton, and M. H. Ginsberg. 2007. *KRIT-1/CCM1* is a Rap1 effector that regulates endothelial cell cell junctions. *J. Cell Biol.* 179:247–254.
- Gunel, M., I. A. Awad, K. Finberg, J. A. Anson, G. K. Steinberg, H. H. Batjer, et al. 1996. A founder mutation as a cause of cerebral cavernous malformation in Hispanic Americans. *N. Engl. J. Med.* 334:946–951.
- Kleaveland, B., X. Zheng, J. J. Liu, Y. Blum, J. J. Tung, Z. Zou, et al. 2009. Regulation of cardiovascular development and integrity by the heart of glass-cerebral cavernous malformation protein pathway. *Nat. Med.* 15:169–176.
- Labauge, P., S. Laberge, L. Brunereau, C. Levy, and E. Tournier-Lasserre. 1998. Hereditary cerebral cavernous angiomas: clinical and genetic features in 57 French families. *Lancet* 352:1892–1897.
- Laberge-le Couteulx, S., H. H. Jung, P. Labauge, J. P. Houtteville, C. Lescoat, M. Cécillon, et al. 1999. Truncating mutations in *CCM1*, encoding *KRIT1*, cause hereditary cavernous angiomas. *Nat. Genet.* 23:189–193.
- Limaye, N., L. M. Boon, and M. Vikkula. 2009. From germline towards somatic mutations in the pathophysiology of vascular anomalies. *Hum. Mol. Genet.* 18:R65–R74.
- Liquori, C. L., M. J. Berg, A. M. Siegel, E. Huang, J. S. Zawistowski, T. Stoffer, et al. 2003. Mutations in a gene encoding a novel protein containing a phosphotyrosine-binding domain cause type 2 cerebral cavernous malformations. *Am. J. Hum. Genet.* 73:1459–1464.
- Ng, B. H. K., E. Mulyadi, J. K. Pereira, S. Ghedia, J. Pinner, D. Mowat, et al. 2006. Familial cerebral cavernous haemangioma diagnosed in an infant with a rapidly growing cerebral lesion. *Australas. Radiol.* 50:583–590.
- Nikoubashman, O., M. Wiesmann, E. Tournier-Lasserre, K. Mankad, M. Bourgeois, F. Brunelle, et al. 2013. Natural history of cerebral dot-like cavernomas. *Clin. Radiol.* 68: e453–e459.
- Riant, F., F. Bergametti, H. Fournier, F. Chapon, S. Michalak-Provost, M. Cécillon, et al. 2013a. *CCM3* mutations are associated with early-onset cerebral hemorrhage and multiple meningiomas. *Mol. Syndromol.* 4:165–172.
- Riant, F., M. Cécillon, P. Saugier-veber, and E. Tournier-Lasserre. 2013b. *CCM* molecular screening in a

- diagnosis context: novel unclassified variants leading to abnormal splicing and importance of large deletions. *Neurogenetics* 14:133–141.
- Sahoo, T., E. W. Johnson, J. W. Thomas, P. M. Kuehl, T. L. Jones, C. G. Dokken, et al. 1999. Mutations in the gene encoding KRIT1, a Krev-1/rap1a binding protein, cause cerebral cavernous malformations (CCM1). *Hum. Mol. Genet.* 8:2325–2333.
- Schröder, W., J. Najm, S. Spiegler, M. Mair, J. Viera, W. Henn, et al. 2014. Predictive genetic testing of at-risk relatives requires analysis of all CCM genes after identification of an unclassified CCM1 variant in an individual affected with cerebral cavernous malformations. *Neurosurg. Rev.* 37:161–165.
- Siegel, A. M., H. Bertalanffy, J. J. Dichgans, C. E. Elger, H. Hopf, N. Hopf, et al. 2005. Familiäre Kavernome des Zentralnervensystems. Eine klinische und genetische Studie an 15 deutsche Familien. (Familial cavernous malformations of the central nervous system. A clinical and genetic study of 15 German families). *Nervenarzt* 76:175–180.
- Stahl, S., S. Gaetzner, K. Voss, B. Brackertz, E. Schleider, O. Sürücü, et al. 2008. Novel CCM1, CCM2, and CCM3 mutations in patients with cerebral cavernous malformations: in-frame deletion in CCM2 prevents formation of a CCM1/CCM2/CCM3 protein complex. *Hum. Mutat.* 29:709–717.
- Sürücü, O., U. Sure, S. Gaetzner, S. Stahl, L. Benes, H. Bertalanffy, et al. 2006. Clinical impact of CCM mutation detection in familial cavernous angioma. *Childs Nerv. Syst.* 22:1461–1464.
- Verlaan, D. J., W. J. Davenport, H. Stefan, U. Sure, A. M. Siegel, and G. A. Rouleau. 2002. Cerebral cavernous malformations: mutations in *Krit1*. *Neurology* 58:853–857.
- Voss, K., S. Stahl, B. M. Hogan, J. Reinders, E. Schleider, S. Schulte-Merker, et al. 2009. Functional analyses of human and zebrafish 18-amino acid in-frame deletion pave the way for domain mapping of the cerebral cavernous malformation 3 protein. *Hum. Mutat.* 30:1003–1011.
- Zhang, J., R. E. Clatterbuck, D. Rigamonti, and H. C. Dietz. 2000. Mutations in *KRIT1* in familial cerebral cavernous malformations. *Neurosurgery* 46:1272–1277; discussion 1277–1299.

Supporting Information

Additional Supporting Information may be found in the online version of this article:

Table S1. Age at referral to genetic testing of 23 probands carrying a CCM mutation published by Stahl et al. (2008).