## UCLA UCLA Previously Published Works

## Title

The Connection Between Patent Foramen Ovale and Migraine

## Permalink

https://escholarship.org/uc/item/7tq9d9tp

## Journal

Neuroimaging Clinics of North America, 29(2)

## ISSN

1052-5149

## Authors

Kumar, Preetham Kijima, Yasufumi West, Brian H <u>et al.</u>

## **Publication Date**

2019-05-01

## DOI

10.1016/j.nic.2019.01.006

## **Copyright Information**

This work is made available under the terms of a Creative Commons Attribution License, available at <u>https://creativecommons.org/licenses/by/4.0/</u>

Peer reviewed

eScholarship.org

# The Connection Between Patent Foramen Ovale and Migraine



Preetham Kumar, MD<sup>a</sup>, Yasufumi Kijima, MD, PhD<sup>b</sup>, Brian H. West, MD, Ms<sup>a</sup>, Jonathan M. Tobis, MD<sup>a,\*</sup>

#### **KEYWORDS**

• Migraine headache • Patent foramen ovale • Right-to-left shunt

#### **KEY POINTS**

- Although observational studies have shown that migraineurs with aura respond well to patent foramen ovale (PFO) closure, randomized trials have not confirmed this.
- Until a randomized double-blinded study clearly demonstrates a significant benefit of PFO closure to reduce migraines, medical therapy will remain the treatment of choice for migraines.
- One challenge in conducting such a study is adequate patient recruitment in a timely fashion given strict inclusion criteria.

#### BACKGROUND

A patent foramen ovale (PFO) is a remnant of the fetal circulation that permits oxygenated blood from the placenta to pass from the inferior vena cava across the atrial septum into the arterial circulation (Fig. 1). This mechanism of bypassing the nonfunctional fetal lungs and directing oxygenated blood to the fetal brain is critical for fetal development and is preserved by evolution in all mammals. After birth, the lungs are aerated and serve to oxygenate the blood; the pressure in the left atrium exceeds that in the right atrium and the septum primum closes over the foramen ovale and fuses with the septum secundum. By genetically determined mechanisms,<sup>1</sup> the foramen ovale remains patent in 20% to 30% of the general adult population. Thus, PFO is by far the most common congenital heart defect. Although most people with a PFO remain asymptomatic, in people who have migraine with aura, the presence of a PFO is about 50%.<sup>2</sup> One hypothesis for this 2-fold higher frequency of PFO is that a genetic influence might predispose some patients to a higher risk of developing both migraine and atrial septal abnormalities. Another hypothesis is that migraine, especially migraine with aura, may be triggered by vasoactive substances (eg, serotonin) that are ordinarily metabolized during passage through the lungs, and the presence of a right-to-left shunt such as a PFO or a pulmonary arteriovenous malformation allows these chemicals to bypass metabolic alteration in the lungs and gain entry to the arterial circulation in a higher concentration so that on reaching the brain, they stimulate receptors in susceptible individuals, which produces the cerebral migraine phenomena. The latter hypothesis was derived after the observation that PFO closure often resulted in relief of migraine headaches (**Figs. 2–5**).

#### OBSERVATIONAL STUDIES SUGGESTING AN ASSOCIATION BETWEEN MIGRAINE AND PATENT FORAMEN OVALE

In 1998, Del Sette and colleagues at the University of Genova, Italy, described the first association between right-to-left shunting, stroke, and migraine with aura. Del Sette and colleagues

<sup>a</sup> Cardiology, University of California, Los Angeles, Room B-976 Factor Building, Box # 951717, Los Angeles, CA 90095-1717, USA; <sup>b</sup> Department of Cardiovascular Medicine, St. Luke's International Hospital, 9-1 Akaishi-cho, Chuo-ku, Tokyo 104-8560, Japan \* Corresponding author.

E-mail address: Jtobis@mednet.ucla.edu

Neuroimag Clin N Am 29 (2019) 261–270 https://doi.org/10.1016/j.nic.2019.01.006 1052-5149/19/© 2019 Elsevier Inc. All rights reserved.

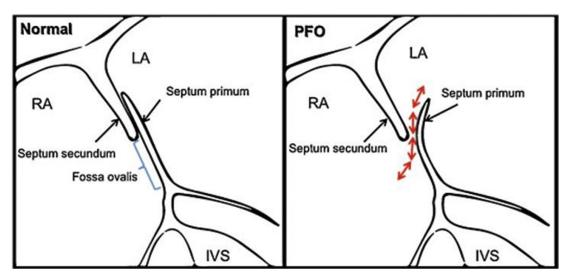

Fig. 1. PFO anatomy. IVS, interventricular septum; LA, left atrium; RA, right atrium. (*From* Yasunaga D, Hamon M. MDCT of interatrial septum. Diagn Interv Imaging 2015;96:893; with permission.)

carried out a case-control study in which 44 patients suffering from migraine with aura, 73 patients younger than 50 year with a history of cryptogenic focal cerebral ischemia, and 50 controls asymptomatic for cerebrovascular disease and without a history of migraine underwent bilateral transcranial Doppler (TCD) with injection of contrast medium during normal ventilation and during Valsalva maneuver. The prevalence of a right to left shunt was 41% (18/44) in patients with migraine with aura and 35% (26/73) in patients with cryptogenic stroke, compared with 16% (8/50) in normal controls (P<.005).<sup>3</sup>

Schwedt and colleagues<sup>4</sup> conducted a systematic review of case-control studies published up to 2008 looking at PFO and migraines and concluded that there is a bidirectional association. Migraine with aura (but not without aura) is more common in patients with PFO than in the general population, and PFO is more prevalent in patients who have migraine with aura than in the general population. Anzola and colleagues<sup>5</sup> compared the frequency of right-to-left shunt using TCD in 113 patients who had migraine with aura, 53 patients who had migraine without aura, and 25 age-matched controls. PFO was present in 48% of subjects who had migraine with aura, but was not different in migraineurs without aura (23%), compared with the control group without migraine (20%) (P = .002).

Wilmshurst and colleagues<sup>6</sup> were the first to report the benefits of PFO closure on migraine headache. Of 37 patients who underwent PFO closure, 21 (57%) had a history of migraines, with 16 having a history of migraine with aura and 5

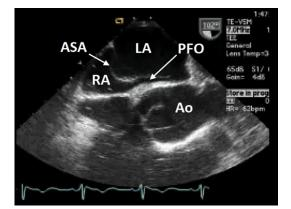

Fig. 2. Transesophageal echocardiography showing a long-tunnel PFO with an atrial septal aneurysm (ASA). Ao, aorta; LA, left atrium; RA, right atrium.

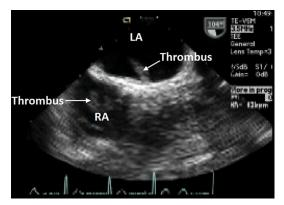

Fig. 3. A thrombus caught straddling the PFO between the right and left atrium. LA, left atrium; RA, right atrium.

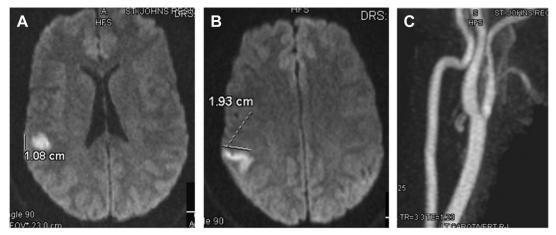

Fig. 4. (A, B) Axial diffusion-weighted images showing a  $1.08 \times 1.93$  cm cortical infarct. (C) MR angiogram of the neck showing patent carotid arteries.

having a history of migraine without aura. Following PFO closure, 7 out of 16 (44%) migraineurs with aura had complete resolution of migraines and 8 of the remaining 9 had an improvement in both frequency and severity of migraines, whereas 3 out of 5 (60%) migraineurs without aura had complete resolution of migraines.

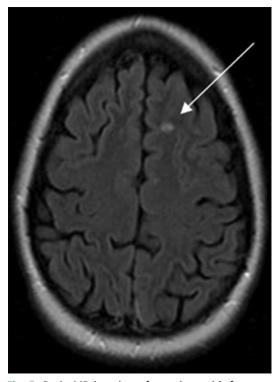

Fig. 5. Brain MR imaging of a patient with frequent migraines who had white matter lesions. *Arrow* identifies white matter lesion visible on FLAIR axial image.

Khessali and colleagues<sup>7</sup> assessed the prevalence of right-to-left shunt in patients with visual aura and evaluated the effect of shunt closure on resolution of aura. The investigators divided the study population into 2 groups, one group with visual aura (n = 225) and the other group as the control (n = 200). The visual aura group was further subdivided into 3 subgroups. Group A (n = 175) consisted of patients who had a history of visual aura that was followed by a migraine headache immediately or within 60 mins. Group B (n = 29) consisted of patients with a history of visual aura and migraine headache that were temporally unrelated (ie, not occurring within 60 mins of each other). Group C (n = 21) consisted of patients with a history of visual aura without a history of headache. In the 3 groups, 168 (96%, P<.0001), 21 (72%, P<.0001), and 14 (67%, P<.0001) patients were positive for right-to-left shunt, respectively. PFO closure was performed in 67 (40%), 8 (38%), and 5 (36%) patients within each group, respectively; and 52% (35/67), 75% (6/8), and 80% (4/5) had complete resolution of visual aura at the 12-month follow-up. The similar distribution of right-to-left shunt in all 3 patient groups and the correlation between PFO closure and improvement of aura suggests a similar pathophysiology between the presence of PFO and the visual aura phenomenon, regardless of whether headache is present in the symptom complex.

In contrast to the findings of the above mentioned studies, Rundek and colleagues<sup>8</sup> conducted a population-based study in which 1101 patients with a history of migraines were evaluated for PFO using transthoracic echocardiography (ITE) with saline contrast and provocative maneuvers and the investigators did not find a significant difference in the prevalence of PFO among

subjects who had migraine compared with those who did not have migraine (14.6% vs 15%). It is important to understand that the frequency of finding a right-to-left shunt highly depends on the type of testing that is performed. TTE has a 40% false-negative rate, and TCD is the most sensitive noninvasive test with a 3% false-negative rate when all 3 studies are compared with a diagnostic right heart catheterization and probing the atrial septum with a guidewire.<sup>9</sup>

The aforementioned studies are summarized in **Table 1**.

#### RANDOMIZED CLINICAL TRIALS SUGGESTING AN ASSOCIATION BETWEEN MIGRAINE AND PATENT FORAMEN OVALE

The previous studies were all observational and subject to recognized bias of nonrandomized data. The MIST (Migraine Intervention with STAR-Flex Technology) trial was the first to investigate the effects of PFO closure for migraine in a prospective, randomized, double-blind, shamcontrolled clinical trial. Patients who suffered from migraine with aura, experienced frequent migraine attacks, had more than or equal to 2 previously failed classes of prophylactic treatments, and had a moderate or large right-to-left shunt consistent with the presence of a PFO were randomized to transcatheter PFO closure with the STARFlex implant or to a sham procedure. One hundred forty-seven patients were randomized and followed for 6 months. The primary efficacy end point was complete cessation of migraine headache 91 to 180 days after the procedure. No significant difference was observed in the primary end point of migraine headache cessation between implant and sham groups (3/74 vs 3/73, respectively; P = .51). The secondary efficacy end point was the frequency of migraine headache days. The reduction in migraine days was not statistically significant. Two hypotheses were developed to explain why the MIST trial did not achieve the expected success and dramatic reduction in frequency of migraine headaches that was described in the observational studies. The first hypothesis stated that the patient population was somehow fundamentally different on a mechanistic or physiologic basis than the patient populations that were treated in the observational studies. The second hypothesis stated that the right to left shunt in the study population was not effectively closed by the particular device used.<sup>10</sup>

The PREMIUM (Prospective, Randomized Investigation to Evaluate Incidence of Headache Reduction in Subjects with Migraine and PFO Using the AMPLATZER PFO Occluder to Medical Management) trial was a double-blind study investigating migraine characteristics for more than 1 year in subjects randomized to medical therapy and PFO closure with the Amplatzer PFO Occluder device (Abbott Vascular, Chicago) versus medical therapy and a sham procedure (right heart catheterization). Subjects had to have 6 to 14 days of migraine per month, had failed at least 3 migraine

#### Table 1

Observational studies of the prevalence of migraine in patients referred for PFO closure and the effect of the procedure on migraine

Study	Prevalence of Migraine in Patients Referred for PFO Closure	% Migraine Improved/ Cured Following PFO Closure	Length of Follow-up (mo <u>)</u>
Wilmshurst et al, <sup>32</sup> 2000	21/37 (57%)	86	30
Morandi et al, <sup>33</sup> 2003	17/62 (27%)	88	6
Schwerzmann et al, <sup>34</sup> 2004	48/215 (22%)	81	12
Post et al, <sup>35</sup> 2004	26/66 (39%)	65	6
Reisman et al, <sup>36</sup> 2005	57/162 (35%)	70	12
Azarbal et al, <sup>37</sup> 2005	37/89 (42%)	76	18
Donti et al, <sup>38</sup> 2006	35/131 (27%)	91	20
Anzola et al, <sup>39</sup> 2006	50/163 (31%)	88	12
Kimmelstiel et al, <sup>40</sup> 2007	24/41 (59%)	83	3
Papa et al, <sup>41</sup> 2009	28/76 (37%)	82	12
Khessali et al, <sup>7</sup> 2012	204/590 (35%)	76	12
Total	547/1632 (34%)	80.5	$13\pm7.5$

preventive medications, and had a significant right-to-left shunt defined by TCD grade 4 or 5. Of 1653 subjects consented, 230 were enrolled. The primary efficacy endpoint was responder rate (defined as 50% reduction in migraine attacks). The primary endpoint was achieved in 45/117 (38.5%) patients randomized to device and 33/103 (32%) patients randomized to control, failing to show statistical significance (P = .32). The secondary efficacy endpoint was reduction in migraine days. The study group experienced migraines less often than the control group and the difference was statistically significant (-3.4 vs -2.0 d/mo, P = .025). In addition, 10 of 117 patients (8.5%) who underwent PFO closure had complete migraine remission by 1 year versus 1 (1%) in the control group (P = .01). Although the PREMIUM trial did not demonstrate efficacy for PFO closure using the primary endpoint of responder rate, an additional subset analysis was performed that evaluated subjects who had aura as a consistent component of their migraine attacks (aura present in >50% of migraine episodes). For this subgroup analysis, there was a significant difference in the responder rate: 49% (19 of 39) versus 23% (9 of 40) for device versus control group, respectively (P = .015). In addition, for subjects with frequent aura, 15.4% (6 of 39) had complete cessation of their migraine attacks versus 2.5% (1 of 40) in the control group (P = .04). The potential benefit in a minority of migraine patients suggests a need to further investigate populations who are more likely to benefit from PFO closure than the medication refractory population.<sup>11</sup> It is expected that future trials will focus on PFO closure in a more select patient population of migraine with frequent aura.

The PRIMA (Percutaneous closure of patent foramen ovale in migraine with aura) trial was a multiprospective, randomized, open-label center, international trial that evaluated if percutaneous PFO closure was effective in reducing migraine headaches in patients with migraine with aura that were refractory to medical treatment. Participants had to be diagnosed with migraine before the age of 50, had to experience more than or equal to 3 migraine attacks or more than or equal to 5 migraine headache days per month and less than 15 migraine days per month over the 3 months preceding enrollment, and had to be unresponsive to 2 commonly prescribed preventive medications. Of 705 subjects screened over a 90-day screening period involving 3 screening visits, 107 were enrolled. The enrolled patients were subsequently randomized 1:1 to either percutaneous PFO closure (n = 53) or medical management (n = 54) and then followed for 12 months. Of note, within 14 days of randomization, both groups were given acetylsalicylic acid 75 to 100 mg/d for 6 months and clopidogrel 75 mg/d for 3 months. The primary efficacy endpoint was reduction in monthly migraine days during months 9 to 12 after randomization compared with months 1 to 3 before randomization. Although the PFO closure group experienced less migraine days per month than the control group, the difference was not significant (-2.9 vs -1.7 days, respectively, P = .17). The secondary efficacy endpoint was average reduction in migraine attacks and although the PFO closure group experienced less migraine attacks than the control group, the difference was not significant (-2.1 attacks vs -1.3 attacks, respectively, P = .097). Four of forty patients (10%) in the PFO closure group were completely free of migraine attacks during months 10 to 12 compared with 0 of 41 patients (0%) in the control group but this was not significant (P = .055). Neither antiplatelet agent had significant influence on headache days. Although the PRIMA trial failed to show that PFO closure significantly reduced overall monthly migraine days compared with ongoing medical management in patients with refractory migraine with aura and PFO, a post hoc analysis focusing solely on migraines with aura showed that the number of migraine with aura days and migraine with aura attacks were markedly reduced in the PFO closure group compared with controls (-2.4 vs -0.6 days, respectively, [P = .0141] and -2.0 vs -0.5 attacks, respectively, [P = .0003]). In addition, 16 of 40 patients (40%) in the PFO closure group were completely free of migraine attacks with aura compared with 4 of 40 patients (10%) in the control group (P = .004). These latter findings support the hypothesis that PFOs play a major role in pathogenicity for migraine with aura. In stroke, the ROPE score is used to determine if a PFO is stroke related or incidental. Similarly, it is theorized that the presence or absence of aura can resolve the question of incidental versus pathogenic PFO. Limitations to the trial include lack of blinding of the PRIMA patients, premature termination of the study by the sponsor due to slow enrollment, due to slow enrollment, lack of a sham intervention, and failure to completely abolish the rightto-left shunts in 12% of the PFO closure group.<sup>12</sup>

#### ASSOCIATION OF PATENT FORAMEN OVALE, MIGRAINE, AND CRYPTOGENIC STROKE

People who have migraine headache, especially migraineurs with aura, have an increased risk of cryptogenic stroke.<sup>13</sup> Cryptogenic stroke, or stroke of unknown cause, is a diagnosis of

exclusion after standard causes of stroke have been ruled out by an extensive workup. This definition typically applies to people younger than 60 years, above which it is assumed that atherosclerosis is present and is the most likely cause of the stroke. The origin of the thrombus is usually not found unless a peripheral deep vein thrombosis is present. It is hypothesized that one cause of cryptogenic stroke is a venous thrombus, perhaps from peripheral or pelvic varicose veins, that bypasses the lungs via a PFO and enters the arterial circulation. Occasionally, this paradoxic embolism can be documented by echocardiography when a large thrombus trapped in a PFO (Fig. 3). The venous clots that produce cryptogenic stroke are usually less than 3 mm in diameter. However, once the clot passes to the brain, it is not possible to prove how it got there.

According to a meta-analysis of 6 case-control studies, the relative risk (RR) of ischemic stroke for migraine with aura and migraine without aura are 2.3 and 1.8, respectively. The RR of ischemic stroke in women with migraine using oral contraceptives is increased to 8.7, suggesting that women with migraine should not take oral contraceptives.<sup>14</sup> One study in the Netherlands used MR imaging to assess 134 patients who had migraine without aura, 61 patients who had migraine with aura, and 140 matched controls. Although the total percentage of patients with an ischemic infarct was not increased in migraineurs versus controls (5% vs 8.1%), when the data were analyzed by vascular supply, there was an increased incidence of posterior circulation infarcts in migraineurs with aura (8.1% vs 0.7%).<sup>15</sup>

In Iceland, the Age Gene/Environment Susceptibility (AGES) – Reykjavík study prospectively observed 4689 people for an average of 25 years and then performed a brain MR imaging. Migraine was present in 12.2% of the participants and 63% of this subgroup was identified as having migraine with aura. Patients who had migraine with aura had an increased risk of subsequent infarct lesions on MR imaging (OR 1.4; 95% CI 1.1–1.8). However, because the study did not assess for the presence of right-to-left shunting, we do not know the relative frequency of PFO in those migraineurs who developed stroke versus the migraineurs who did not develop a stroke.<sup>16</sup>

According to the initial theory of migraines and aura, it was believed that migraine was "a vascular headache" due to ischemia caused by intense arterial vasospasm. It was also thought that if the arterial constriction was prolonged and severe enough, a cerebral infarct could ensue. Over time, the understanding of the cause of migraine has changed. Several lines of evidence, including functional MR imaging, PET imaging during migraine, and gene insertion studies of familial migraine with hemiplegia in mice, demonstrate that migraine is initiated by vasodilation and then vasoconstriction (not the converse), but the severity of decreased flow is about 25%, which is not sufficient to induce an infarct. The current theory is that migraine represents neurovascular dysfunction associated with allodynia (painful response to any stimuli) involving multiple areas within the brain. The transient neurologic deficits, manifested as aura, are due to a spreading wave of depolarization over the cerebral cortex (cortical spreading depression [CSD]) that starts in the occipital area and progresses over the sensory and motor cortex at 2 to 3 mm/min. The aura sequence corresponds to the timing of the CSD and usually lasts 20 minutes. The question remains, why is there a higher prevalence of stroke in migraineurs? One possibility is that there is an association of migraine with accelerated atherosclerosis, but there has never been any evidence to demonstrate this metabolic hypothesis.

The prevalence of migraine headache in people who present with cryptogenic stroke is approximately 30% to 50%. Both migraine with aura and cryptogenic stroke are associated with a higher frequency of PFO. So, in people with migraine headaches who develop stroke, what is the frequency of right-to-left shunting? Wilmshurst and colleagues<sup>17</sup> demonstrated that the prevalence of a right-to-left shunt in patients with a history of migraine with aura who had a stroke (84%) was significantly greater compared with patients with a history of migraine with aura but no history of stroke (38.1%, *P*<.001), patients without a history of migraine who had a stroke (55.6%, P<.05), and population controls (12.2%, P<.001). In addition, the prevalence of right-to-left shunt in patients with a history of migraine without aura who had a stroke (75%) was also significantly greater compared with patients who had migraine with aura but no history of stroke (38.1%, P<.05) and population controls (12.2%, P<.001). This observation led to the theory that the increased frequency of stroke in migraineurs is due to the presence of a PFO for both conditions: the PFO is the pathway through which the migraine with aura is chemically triggered and also increases the likelihood of having a paradoxic embolism pass from the venous side to the brain.

This theory is also consistent with the higher risk of stroke in migraineurs who are on birth control pills or hormone replacement therapy.<sup>18</sup> Estrogen increases the risk of venous thrombosis. If a PFO is present, as suggested by the history of migraine with aura, it is possible that a venous thrombus, induced by the addition of estrogen, may permit a paradoxic embolism to occur and result in a cryptogenic stroke. If this hypothesis can be confirmed, the next step would be evaluation of prophylactic closure of PFO in a randomized trial to test whether it is an effective method of treatment for prevention of stroke in migraineurs. However, this type of study would be difficult to perform as the absolute risk of stroke in migraineurs is small. Therefore, a large number of patients would need to be treated with PFO closure and followed-up over many years to show an effect.

Between January 2008 and November 2017, the UCLA Comprehensive Stroke Center identified 712 patients with ischemic stroke; 127 patients (18%) were diagnosed as having a cryptogenic stroke. Of these, 68 patients had adequate testing for PFO and a documented migraine history. Of the 34 patients with both cryptogenic stroke and migraines, 27 (79%) had a PFO. Of the 15 patients with cryptogenic stroke and migraine with frequent aura, 14 (93%) had a PFO. Of the 34 patients with cryptogenic stroke but without a history of migraines, 20 (59%) had a PFO. The difference in prevalence of PFO between patients with cryptogenic stroke with migraine, with migraine with aura, and without migraine was statistically significant (P = .042). When compared with a control general population of 200 people where the prevalence of PFO was 18%, patients with cryptogenic stroke with or without migraine had significantly greater prevalence of PFO (P<.00001 and P<.00001, respectively).<sup>13</sup> These observations suggest that the majority (60%) of cryptogenic strokes are associated with a PFO and that the strokes that occur in migraineurs with aura are almost always associated with a PFO.

#### ASSOCIATION OF MIGRAINE AND FLOW RATE ACROSS A PATENT FORAMEN OVALE

A retrospective study in 142 migraine subjects looked at the relationship between the degree of right-to-left shunt and visual aura. Eighty-two (58%) subjects were classified into the frequent aura (aura present in >50% of migraine attacks) group, and 60 (42%) were classified into the occasional ( $\leq$ 50%) or no aura group. The degree of right-to-left shunt was measured by TCD using the Spencer Logarithmic Scale, which assigns a score of 0 to 5, with grade 3 or higher considered as a positive result representing a significant right-to-left shunt. TCD Spencer grade in the frequent aura group was significantly greater than that in the occasional or no aura group both at rest and post-Valsalva ( $3.2 \pm 1.4 \text{ vs } 2.1 \pm 1.6$ , *P*<.001 for

rest;  $4.3 \pm 1.0$  vs  $3.8 \pm 1.3$ , P = .009 for post-Valsalva). Therefore, migraineurs who have frequent visual aura have a greater degree of right-to-left shunt than migraineurs with infrequent visual aura.<sup>19</sup> This observation that the degree of right-to-left shunting affects the frequency of migraine aura demonstrates that there is a doseresponse effect between PFO flow and aura frequency.

# MIGRAINE AND CEREBRAL WHITE MATTER LESIONS

Migraineurs have a higher frequency of white matter lesions (WML) in the brain detected by MR imaging.<sup>20</sup> WML are usually 2 to 5 mm hyperintense signals appearing on FLAIR or T2 sequences that are secondary to axonal degeneration, gliosis, and demyelination believed to be the result of microvascular ischemia (see Fig. 5). WML can be detected anywhere along the white matter tracts of the cerebrum, cerebellum, and the brainstem. WML appear similar to lesions found in multiple sclerosis, vasculitis, and lacunar strokes. It is not clear why migraineurs should have a higher incidence of WML, but the assumption has been that migraine produces vascular constriction and ischemia that could damage the axonal myelin. A second possibility is that migraine stimulates a metabolic process that is detrimental to the myelin sheath.

In one study from France, 1643 individuals older than 65 years had WML on MR imaging and were followed-up for 5 years. The risk of developing a subsequent stroke in these patients was directly correlated with the volume of the WML and was 5 times higher for the highest quartile of WML volume. However, the presence of WML did not predict other cardiovascular outcomes, suggesting that the pathophysiology of WML may be different from large vessel atherosclerosis.<sup>21</sup> The presence of a PFO was not assessed in this population.

Another theory for the presence of WML in migraineurs is ischemic insult associated with a right-to-left shunt due to embolic material such as platelet clumps that could bypass filtration in the lungs and enter the cerebral circulation. An Italian group headed by Carlo Vigna conducted an observational study of 82 patients, all of whom had a PFO, severe migraine, and WML on MR imaging. All 82 patients were offered PFO closure and 53 patients elected to undergo a PFO closure procedure. In the subjects who had their PFO closed, the number of migraine attacks was reduced from  $32 \pm 9$  in the 6 months before closure to  $7 \pm 7$  in the 6 months after closure (*P*<.001). In the 29 subjects who elected not to

#### Kumar et al

undergo PFO closure, there was no significant reduction in migraines (from  $36 \pm 13$  to  $30 \pm 21$ ). This study suggests that migraineurs with WML may identify a group that is particularly sensitive to PFO closure. It also suggests that in some people, the presence of a PFO could be causally related to WML. However, it is unclear whether this is because PFO is casually related to migraine, or whether the WML are a sign of greater responsiveness to PFO closure.<sup>22</sup> In addition, this was an observational study and not a randomized trial.

Data supporting this hypothesis have been conflicting. Bosca and colleagues<sup>23</sup> imaged 44 migraineurs with and without aura; 29 patients (66%) had WML but only 7 of the 29 (24%) patients with WML had a right-to-left shunt. This suggests either that there are multiple causes for WML in migraine or that right-to-left shunting is unrelated to WML. Del Sette and colleagues<sup>24</sup> conducted a similar study with 80 patients and arrived at the same conclusion.

In support of the theory that migraine produces WML is the observation that migraineurs without a PFO have a high incidence of WML on MR imaging.<sup>23,24</sup> But WML also are present in people with PFO who do not have migraine. This is a difficult area to study, because there is an increase in WML with increasing age, so that comparison studies need to adjust for the age of the subjects. In addition, it is difficult to obtain a control population of people who are asymptomatic but have had a brain MR imaging. There are several openaccess repositories of brain MR imaging in a normal population.<sup>25</sup> The prevalence of WML per decade was looked at in subjects with a known right-to-left shunt versus this control general population (Yasufumi Kijima, MD and Jonathan M. Tobis, MD, unpublished data, 2016). There were 397 subjects who had a documented right-to-left shunt using TCD with bubble contrast who underwent brain MR imaging. These subjects were then divided into migraineur (N = 244) and nonmigraineur (N = 153) groups. Between 20 and 60 years of age, in nonmigraineurs with a rightto-left shunt, WML were more prevalent compared with age-matched controls. However, in people aged 60 to 80 years, the incidence of WML in nonmigraineurs with known right-to-left shunt was no greater than that of the general elderly population. Within each 2 decade age group of migraineurs with a right-to-left shunt (group A), nonmigraineurs with a right-to-left shunt (group B), and the control subjects (group C), WML were more prevalent in migraineurs versus controls in 2 age groups: 20 to 39 years (27% vs 13% vs 10%, P<.01) and 40 to 59 years (58% vs 47% vs 30%, P<.001). However, WML were also more prevalent than controls

in the group with a right-to-left shunt but without migraine in the 40 to 59 year olds. This observation suggests that both migraine without a right-to-left shunt and a right-to-left shunt without migraine may predispose to the development of WML. The results of prior studies may vary if they did not take into account the age of the subjects.

One concern regarding the presence of WML is the long-term consequences. To date, WML have been linked to strokes, cognitive impairment, and dementia but some of these links have conflicting evidence. In regard to stroke, a 2010 metaanalysis of 12 studies looking at the association of white matter hyperintensities with risk of first ever stroke demonstrated a significant association between the 2 (hazard ratio [HR] 3.3, 95% CI: 2.6-4.4, P<.001).<sup>26</sup> Furthermore, a pooled populationbased analysis of the Atherosclerosis Risk in Communities Study and Cardiovascular Health Study (CHS), which followed 4872 clinically stroke-free individuals over a median of 13 years, demonstrated that greater MR imaging-defined burden of WML was a risk factor for spontaneous intraparenchymal hemorrhage (P<.0001).<sup>27</sup> In regard to cognitive impairment, a study looking at 67 American participants with normal cognition found that high baseline WML was related to the risk of progression to mild cognitive impairment (MCI) (HR 3.3; 95% CI 1.33-8.2, P = .01) but the Framingham Offspring Study, which observed 1694 participants for a mean duration of 6.2 years, showed that the volume of WML was associated with risk of MCI only in those aged 60 years or older (OR 1.49, 95% CI: 1.14-1.97, P<.05).28,29 Lastly, other studies, showed that the burden of WML was significantly associated with an increased risk of dementia.<sup>29,30</sup>

#### THE PATHWAY FORWARD

Although observational studies have shown that migraineurs with aura respond well to PFO closure, randomized trials have not confirmed this. Until a randomized double-blinded study clearly demonstrates a significant benefit of PFO closure to reduce migraines, medical therapy will remain the treatment of choice for migraines. One challenge in conducting such a study is adequate patient recruitment in a timely fashion given strict inclusion criteria. For example, a large number of patients who were screened for MIST II were excluded because the number of headache days exceeded the upper cutoff for the trial. Another challenge is finding patients with similar clinical characteristics to those who benefitted from PFO closure in the observational studies. Often, these patients presented with migraine

#### Patent Foramen Ovale and Migraine

and frequent aura or cryptogenic stroke. Another proposal has been to enroll patients who respond to antiplatelet therapy.<sup>31</sup> The authors are optimistic that a future randomized trial of PFO closure to reduce migraine will identify the correct patient subset, and PFO closure will become part of the treatment options for people who suffer from migraine.

#### REFERENCES

- Wilmshurst P, Nightingale S. Relationship between migraine and cardiac and pulmonary right-to-left shunts. Clin Sci 2001;100:215–20.
- Niessen K, Karsan A. Notch signaling in the developing cardiovascular system. Am J Physiol Cell Physiol 2007;293(1):C1–11.
- 3. Del Sette M, Angeli S, Leandri M, et al. Migraine with aura and right-to-left shunt on transcranial Doppler: a case-control study. Cerebrovasc Dis 1998;8:327.
- Schwedt TJ, Demaerschalk BM, Dodick DW. Patent foramen ovale and migraine: a quantitative systematic review. Cephalalgia 2008;28:531.
- Anzola GP, Magoni M, Guindani M, et al. Potential source of cerebral embolism in migraine with aura: a trans-cranial Doppler study. Neurology 1999;52(8):1622–5.
- 6. Wilmshurst PT, Pearson MJ, Nightingale S, et al. Inheritance of persistent foramen ovale and atrial septal defects and the relation to familial migraine with aura. Heart 2004;90(11):1315–20.
- Khessali H, Mojadidi MK, Gevorgyan R, et al. The effect of patent foramen ovale closure on visual aura without headache or typical aura with migraine headache. JACC Cardiovasc Interv 2012;5(6): 682–7.
- Rundek T, Elkind MS, Di Tullio MR, et al. Patent foramen ovale and migraine: a cross-sectional study from the Northern Manhattan Study (NOMAS). Circulation 2008;118:1419.
- Mojadidi MK, Roberts SC, Winoker JS, et al. Accuracy of transcranial Doppler for the diagnosis of intracardiac right-to-left shunt: a bivariate meta-analysis of prospective studies. JACC Cardiovasc Imaging 2014;7(3):236–50.
- Dowson A, Mullen M, Peatfield R, et al. Migraine intervention with STARFlex technology (MIST) trial. Circulation 2008;117(11):1397–404.
- Tobis J, Charles A, Silberstein SD, et al. Percutaneous closure of patent foramen ovale in patients with migraine: the PREMIUM trial. J Am Coll Cardiol 2017;70(22):2766–74.
- Mattle HP, Evers S, Hildick-Smith D, et al. Percutaneous closure of patent foramen ovale in migraine with aura, a randomized controlled trial. Eur Heart J 2016;37:2029–36.

- West BH, Noureddin N, Mamzhi Y, et al. Frequency of patent foramen ovale and migraine in patients with cryptogenic stroke. Stroke 2018; 49(5):1123–8.
- Etminan M, Takkouche B, Isorna FC, et al. Risk of ischaemic stroke in people with migraine: systematic review and meta-analysis of observational studies. BMJ 2005;330(7482):63.
- Kruit MC, van Buchem MA, Hofman PA, et al. Migraine as a risk factor for subclinical brain lesions. JAMA 2004;291(4):427–34.
- Scher AI, Gudmundsson LS, Sigurdsson S, et al. Migraine headache in middle age and late-life brain infarcts. JAMA 2009;301(24):2564–70.
- Wilmshurst P, Nightingale S, Pearson M, et al. Relation of atrial shunts to migraine in patients with ischemic stroke and peripheral emboli. Am J Cardiol 2006;98(6):831–3.
- MacGregor EA. Estrogen replacement and migraine. Maturitas 2009;63(1):51–5.
- Kijima Y, Miller N, Noureddin N, et al. The degree of right-to-left shunt is associated with visual aura due to migraine. J Am Coll Cardiol 2015;66(15): TCT–738.
- Kruit M, Buchem MV, Launer L, et al. Migraine is associated with an increased risk of deep white matter lesions, subclinical posterior circulation infarcts and brain iron accumulation: the population-based MRI CAMERA study. Cephalalgia 2010;30(2): 129–36.
- Buyck JF, Dufouil C, Mazoyer B, et al. Cerebral white matter lesions are associated with the risk of stroke but not with other vascular events: the 3-City Dijon Study. Stroke 2009;40(7):2327–31.
- 22. Vigna C, Marchese N, Inchingolo V, et al. Improvement of migraine after patent foramen ovale percutaneous closure in patients with subclinical brain lesions: a case-control study. JACC Cardiovasc Interv 2009;2(2):107–13.
- 23. Bosca M, Tembl J, Bosca I, et al. Study of the relationship between white matter lesions in the magnetic resonance imaging and patent foramen ovale. Neurologia 2008;23(8):499–502.
- Sette MD, Dinia L, Bonzano L, et al. White matter lesions in migraine and right-to-left shunt: a conventional and diffusion MRI study. Cephalalgia 2008; 28(4):376–82.
- Job DE, Dickie DA, Rodriquez D, et al. A brain imaging repository of normal structural MRI across the life course: brain images of normal subjects (BRAINS). Neuroimage 2017;144(B):200–304.
- Debette S, Markus HS. The clinical importance of white matter hyperintensities on brain magnetic resonance imaging: systematic review and metaanalysis. BMJ 2010;341:c3666.
- 27. Folsom AR, Yatsuya H, Mosley TH Jr, et al. Risk of intraparenchymal hemorrhage with magnetic

resonance imaging-defined leukoaraiosis and brain infarcts. Ann Neurol 2012;71:552–9.

- 28. Smith EE, Egorova S, Blacker D, et al. Magnetic resonance imaging white matter hyperintensities and brain volume in the prediction of mild cognitive impairment and dementia. Arch Neurol 2008;65: 94–100.
- 29. Debette S, Beiser A, DeCarli C, et al. Association of MRI markers of vascular brain injury with incident stroke, mild cognitive impairment, dementia, and mortality: the Framingham Offspring Study. Stroke 2010;41:600–6.
- Kuller LH, Lopez OL, Newman A, et al. Risk factors for dementia in the cardiovascular health cognition study. Neuroepidemiology 2003;22:13–22.
- Sommer RJ. PFO closure for migraine: dead, alive, or in need of another trial? Denver (CO): TCT; 2017.
- **32.** Wilmshurst PT, Nightingale S, Walsh KP, et al. Effect on migraine of closure of cardiac right-to-left shunts to prevent recurrence of decompression illness or stroke or for haemodynamic reasons. Lancet 2000; 356(9242):1648–51.
- Morandi E, Anzola GP, Angeli S, et al. Transcatheter closure of patent foramen ovale: a new migraine treatment? J Interv Cardiol 2003;16(1):39–42.
- Schwerzmann M, Wiher S, Nedeltchev K, et al. Percutaneous closure of patent foramen ovale reduces the frequency of migraine attacks. Neurology 2004;62(8):1399–401.

- Post MC, Thijs V, Herroelen L, et al. Closure of a patent foramen ovale is associated with a decrease in prevalence of migraine. Neurology 2004;62(8): 1439–40.
- Reisman M, Christofferson RD, Jesurum J, et al. Migraine headache relief after transcatheter closure of patent foramen ovale. J Am Coll Cardiol 2005; 45(4):493–5.
- Azarbal B, Tobis J, Suh W, et al. Association of interatrial shunts and migraine headaches: impact of transcatheter closure. J Am Coll Cardiol 2005; 45(4):489–92.
- Donti A, Giardini A, Salomone L, et al. Transcatheter patent foramen ovale closure using the Premere PFO occlusion system. Catheter Cardiovasc Interv 2006;68(5):736–40.
- Anzola GP, Frisoni GB, Morandi E, et al. Shunt-associated migraine responds favorably to atrial septal repair: a case-control study. Stroke 2006;37(2): 430–4.
- Kimmelstiel C, Gange C, Thaler D. Is patent foramen ovale closure effective in reducing migraine symptoms? A controlled study. Catheter Cardiovasc Interv 2007;69(5):740–6.
- Papa M, Gaspardone A, Fragasso G, et al. Usefulness of transcatheter patent foramen ovale closure in migraineurs with moderate to large right-to-left shunt and instrumental evidence of cerebrovascular damage. Am J Cardiol 2009; 104(3):434–9.