

UC Davis

UC Davis Previously Published Works

Title

Interdisciplinary consensus statements on imaging of scapholunate joint instability

Permalink

<https://escholarship.org/uc/item/7x81567w>

Journal

European Radiology, 31(12)

ISSN

0938-7994

Authors

Dietrich, Tobias Johannes

Toms, Andoni Paul

Cerezal, Luis

et al.

Publication Date

2021-12-01

DOI

10.1007/s00330-021-08073-8

Copyright Information

This work is made available under the terms of a Creative Commons Attribution License, available at <https://creativecommons.org/licenses/by/4.0/>

Peer reviewed



Interdisciplinary consensus statements on imaging of scapholunate joint instability

Tobias Johannes Dietrich^{1,2} · Andoni Paul Toms³ · Luis Cerezal⁴ · Patrick Omoumi⁵ · Robert Downey Boutin⁶ · Jan Fritz⁷ · Rainer Schmitt⁸ · Maryam Shahabpour⁹ · Fabio Becce⁵ · Anne Cotten¹⁰ · Alain Blum¹¹ · Marco Zanetti^{2,12} · Eva Llopis¹³ · Maciej Bień¹⁴ · Radhesh Krishna Lalam¹⁵ · P. Diana Afonso^{16,17} · Vasco V. Mascarenhas^{16,18} · Reto Sutter^{2,19} · James Teh²⁰ · Grzegorz Pracon^{14,21} · Milko C. de Jonge²² · Jean-Luc Drapé²³ · Marc Mespreuve²⁴ · Alberto Bazzocchi²⁵ · Guillaume Bierry²⁶ · Danoob Dalili²⁷ · Marc Garcia-Elias²⁸ · Andrea Atzei²⁹ · Gregory Ian Bain³⁰ · Christophe L. Mathoulin³¹ · Francisco del Piñal³² · Luc Van Overstraeten^{33,34} · Robert M. Szabo³⁵ · Emmanuel J. Camus³⁶ · Riccardo Luchetti³⁷ · Adrian Julian Chojnowski³⁸ · Jörg G. Grünert³⁹ · Piotr Czarnecki⁴⁰ · Fernando Corella^{41,42,43} · Ladislav Nagy^{2,44} · Michiro Yamamoto⁴⁵ · Igor O. Golubev⁴⁶ · Jörg van Schoonhoven⁴⁷ · Florian Goetz⁴⁷ · Maciej Klich⁴⁸ · Iwona Sudoł-Szopińska²¹

Received: 24 January 2021 / Revised: 12 April 2021 / Accepted: 12 May 2021 / Published online: 8 June 2021

© The Author(s) 2021

Abstract

Objectives The purpose of this agreement was to establish evidence-based consensus statements on imaging of scapholunate joint (SLJ) instability by an expert group using the Delphi technique.

Methods Nineteen hand surgeons developed a preliminary list of questions on SLJ instability. Radiologists created statements based on the literature and the authors' clinical experience. Questions and statements were revised during three iterative Delphi rounds. Delphi panellists consisted of twenty-seven musculoskeletal radiologists. The panellists scored their degree of agreement to each statement on an eleven-item numeric scale. Scores of '0', '5' and '10' reflected complete disagreement, indeterminate agreement and complete agreement, respectively. Group consensus was defined as a score of '8' or higher for 80% or more of the panellists.

Results Ten of fifteen statements achieved group consensus in the second Delphi round. The remaining five statements achieved group consensus in the third Delphi round. It was agreed that dorsopalmar and lateral radiographs should be acquired as routine imaging work-up in patients with suspected SLJ instability. Radiographic stress views and dynamic fluoroscopy allow accurate diagnosis of dynamic SLJ instability. MR arthrography and CT arthrography are accurate for detecting scapholunate interosseous ligament tears and articular cartilage defects. Ultrasonography and MRI can delineate most extrinsic carpal ligaments, although validated scientific evidence on accurate differentiation between partially or completely torn or incompetent ligaments is not available.

Conclusions Delphi-based agreements suggest that standardized radiographs, radiographic stress views, dynamic fluoroscopy, MR arthrography and CT arthrography are the most useful and accurate imaging techniques for the work-up of SLJ instability.

Key Points

- *Dorsopalmar and lateral wrist radiographs remain the basic imaging modality for routine imaging work-up in patients with suspected scapholunate joint instability.*
- *Radiographic stress views and dynamic fluoroscopy of the wrist allow accurate diagnosis of dynamic scapholunate joint instability.*
- *Wrist MR arthrography and CT arthrography are accurate for determination of scapholunate interosseous ligament tears and cartilage defects.*

Keywords Wrist injuries · Joint instability · Diagnostic imaging · Guidelines · Surveys and questionnaires

✉ Tobias Johannes Dietrich
tobiasjdietrich@gmail.com

Abbreviations

CT	Computed tomography
CTA	Computed tomography arthrography

Extended author information available on the last page of the article

DCSS	Dorsal capsulo-scapholunate septum
DIC	Dorsal intercarpal ligament
DISI	Dorsal intercalated segmental instability
DRC	Dorsal radiocarpal ligament
DRUJ	Distal radioulnar joint
EWAS	European Wrist Arthroscopy Society
IQR	Interquartile range
I-WRIST 2021	International Wrist Radiologic evaluation for the Instability of the Scapholunate and DRUJ/TFCC
LRL	Long radiolunate ligament
MC	Midcarpal
MRA	Magnetic resonance arthrography
MRI	Magnetic resonance imaging
OA	Osteoarthritis
RC	Radiocarpal
RSCL	Radioscaphocapitate ligament
SL	Scapholunate
SLIL	Scapholunate interosseous ligament
SLJ	Scapholunate joint
SRL	Short radiolunate ligament
STTL	Scaphotrapezial-trapezoidal ligament
TFCC	Triangular fibrocartilage complex

Introduction

Instability of the scapholunate joint (SLJ) is usually caused by insufficiency of the scapholunate interosseous ligament (SLIL) and secondary stabilizers [1]. A variety of static and dynamic diagnostic imaging techniques are being proposed for the work-up of SLJ instability, including radiography, fluoroscopy and ultrasonography, as well as computed tomography (CT) and magnetic resonance imaging (MRI), both with or without arthrography [1, 2]. Each imaging modality has its strengths and weaknesses. Although there is an increasing body of research in the literature, there are substantial uncertainties regarding the optimal diagnostic imaging work-up of wrist instability in clinical practice [2, 3].

Increasing interdisciplinary understanding and cooperation between radiologists and hand surgeons might help identify the most appropriate wrist instability imaging approach and ultimately optimize treatments and clinical outcomes. Therefore, a Delphi-based process was initiated by a small group of radiologists and hand surgeons to understand better the diagnostic performance of the various imaging techniques in wrist instability. The I-WRIST 2021 (International Wrist Radiologic evaluation for the Instability of the Scapholunate Joint and DRUJ/TFCC) group of radiologists and hand surgeons was established to provide interdisciplinary consensus statements on imaging of the two most frequent types of post-traumatic wrist instability that involves the SLJ and distal

radioulnar joint (DRUJ)/triangular fibrocartilage complex (TFCC).

The purpose of this research was to establish evidence-based consensus statements on imaging of SLJ instability by experts using the Delphi technique for consensus-building.

Materials and methods

Panellists

The founders of the I-WRIST project (M.B., M.K., I.S.S.) invited experts in radiology and hand surgery for consensus-building. Twenty-seven radiologists with experience in clinical practice, research and teaching of musculoskeletal imaging from Switzerland (n = 5), France (n = 4), UK (n = 4), Poland (n = 3), Belgium (n = 2), Portugal (n = 2), Spain (n = 2), USA (n = 2), Germany (n = 1), Italy (n = 1) and the Netherlands (n = 1) were invited by the senior author (ISS). All radiologists consented to take part in the I-WRIST 2021 project. The senior author presented the consecutive stages of the I-WRIST project, particularly the Delphi technique for consensus-building and task leader of the scapholunate instability project (T.J.D.) during the first face-to-face meeting of the panellists at the annual meeting of the European Society of Musculoskeletal Radiology in Lisbon, Portugal, 2019 [4]. Hand surgeons recognized as experts in the diagnosis and management of wrist instabilities were invited by the I-WRIST founders to join the panel. Nineteen out of 22 hand surgeons from Spain (n = 3), France (n = 2), Germany (n = 2), Italy (n = 2), Poland (n = 2), Switzerland (n = 2), Australia (n = 1), Belgium (n = 1), Japan (n = 1), Russia (n = 1), UK (n = 1) and USA (n = 1) accepted the invitation.

Questions

In the first step, hand surgeons were asked to develop questions on the imaging of SLJ instability to be put to the radiologists. The surgeons were also asked to select the most relevant clinical classifications to illustrate to radiologists the clinical relevance of imaging in the surgical decision-making process. A preliminary list of four SLJ instability questions was developed (Table 1). The selected classifications were the Garcia-Elias, Lluch and Stanley staging [5] (Table 2), the European Wrist Arthroscopy Society (EWAS) classification [6] (Table 3) and the Van Overstraeten and Camus classification [7] (Table 4).

Bibliographic search strategy

A word search of MEDLINE and the Cochrane Library using the terms ‘imaging’, ‘radiographs’, ‘magnetic resonance imaging’, ‘computed tomography’, ‘ultrasonography’,

Table 1 Preliminary list of four questions on scapholunate joint instability proposed by hand surgeons

No.	Question
1	Which imaging techniques can provide information on the type of lesions in the scapholunate joint instability according to Garcia-Elias staging (including cartilage lesions)?
2	Which imaging techniques can provide information on the type of scapholunate interosseous ligament lesion according to EWAS classification?
3	Which imaging techniques can provide information if the secondary stabilizers of the scapholunate joint, listed below, are intact or incompetent or completely torn? (RSCL, STTL, LRL, SRL, DRC, DIC)?
4	Which imaging techniques can provide information on the type of DCSS lesion according to Van Overstraeten and Camus classification?

Abbreviations: *DCSS* dorsal capsulo-scapholunate septum. *DIC* dorsal intercarpal ligament. *DRC* dorsal radiocarpal ligament. *EWAS* European Wrist Arthroscopy Society. *LRL* long radiolunate ligament. *RSCL* radioscapohcapitate ligament. *SRL* short radiolunate ligament. *STTL* scaphotrapezial-trapezoidal ligament

‘scapholunate instability’, ‘scapholunate dissociation’, ‘scapholunate ligament tear’ and ‘scapholunate ligament injury’ revealed 696 articles. Subsequently, all radiologists were asked to supplement the literature database with additional publications on scapholunate instability. Publications were excluded if they were not meta-analyses or original scientific articles addressing techniques, diagnostic criteria and diagnostic performance data on imaging of SLJ instability. This left three meta-analyses and 91 original articles that formed the evidence base for the Delphi process and were archived in a cloud-based directory accessible to all radiologists.

Task groups

The project leaders (T.J.D., I.S.S.) nominated experts into separate task groups. For consecutive Delphi rounds, each task group developed one statement as an answer to the assigned question in Table 1, followed by a short discussion and a list of references. The scientific evidence level according to the five-point scale developed by the Oxford Centre for Evidence-Based Medicine was assigned to every article of the discussion by the experts of each task group [8].

Delphi process

Overall, three Delphi rounds were conducted using survey administration software (Google Forms, <https://www.google.com/forms/about/>). All 27 radiologists completed the first,

second and third Delphi surveys in the periods 09/05/2020–05/06/2020, 12/07/2020–18/08/2020 and 27/09/2020–19/10/2020, respectively.

The panellists were asked to classify their degree of agreement to each statement according to an 11-point Likert-type scale, in which 0 reflects complete disagreement, 5 reflects neither agreement nor disagreement, greater than or equal to 8 (≥ 8) reflects agreement and 10 reflects complete agreement.

In the first Delphi round, the panellists were invited to comment on the phrasing or content of the four preliminary questions and statements listed in Table 1, particularly if their rating did not reflect full agreement (scoring ≤ 7). The feedback of the panellists was used to insert additional questions and rephrase the statements for the next Delphi rounds [4]. In this way, questions and statements underwent iterative revision according to the scores, suggestions and comments of the panellists of the first and second Delphi rounds in preparation for subsequent review. The second and third Delphi rounds included the revised and extended questions and statements and the corresponding questions and statements of the former round. Statistics and graphs illustrating the level of group agreement for each statement of the former round were included. Questions and statements #1–5 and #7 were added in the second Delphi round in response to panellists’ feedback to elaborate on the initial questions and statements. Statements were subdivided (#6.a–b, #8.a–d and #9.a–b) where the points were closely related, and new questions created when the points could be considered independently. The final fifteen

Table 2 Staging of scapholunate dissociations as proposed by Garcia-Elias et al [5]

Scapholunate dissociation stage	Anatomopathological abnormality
1	Is there a partial rupture with a normal dorsal scapholunate ligament?
2	If ruptured, can the dorsal scapholunate ligament be repaired?
3	Is the scaphoid normally aligned (radioscaphoid angle $\leq 45^\circ$)?
4	Is the carpal malalignment easily reducible?
5	Are the cartilages at both radiocarpal and midcarpal joints normal?
6	Complete scapholunate ligament injury with irreducible malalignment and cartilage degeneration?

Table 3 EWAS classification of scapholunate tears [6]

Arthroscopic stage (EWAS)	Arthroscopic testing of SLIL from midcarpal joint	Anatomopathological findings
I	No passage of the probe	Not found in the cadaver Specimens of Messina et al [6]
II lesion of membranous SLIL	Passage of the tip of the probe in the SL space without widening (stable)	Lesion of proximal/membranous part of SLIL
IIIA Partial lesion involving the palmar SLIL	Palmar widening on dynamic testing from MC joint (palmar laxity)	Lesion of palmar and proximal part of SLIL with or without lesion of RSCL- LRL
IIIB Partial lesion involving the dorsal SLIL	Dorsal SL widening on dynamic testing (dorsal laxity)	Lesion of proximal and dorsal part of SLIL with partial lesion of DIC
IIIC Complete SLIL tear, joint is reducible	Complete widening of SL space on dynamic testing, reducible with removal of probe	Complete lesion of SLIL (palmar, proximal, dorsal), complete lesion of one extrinsic ligament (DIC lesion or RSCL/ LRL)
IV Complete SLIL tear with SL gap	SL gap with passage of the arthroscope from MC to RC joint No radiographic abnormalities	Complete lesion of SLIL (palmar, proximal, dorsal), lesion of extrinsic ligaments (DIC and RSCL/ LRL)
V	Wide SL gap with passage of the arthroscope through SL joint. Frequent X Ray abnormalities such as an increased SL gap, DISI deformity	Complete lesion of SLIL, DIC, LRL, RSCL, involvement of one or more other ligaments (triquetrohamate, scaphotrapezial, DRC).

Abbreviations: *DIC* dorsal intercarpal ligament. *DISI* dorsal intercalated segmental instability. *DRC* dorso radiocarpal. *LRL* long radiolunate ligament. *MC* midcarpal. *RC* radiocarpal. *RSCL* radioscapophcapitate ligament. *SL* scapholunate. *SLIL* scapholunate interosseous ligament

questions and statements (#1–#10) of the second and third Delphi round are listed in Table 5. The third and final Delphi round was limited to the five questions and statements (#4, #5, #6.a, #6.b and #7) that did not achieve group consensus in the previous rounds. The end of the Delphi process was predetermined at a maximum of three rounds or achievement of group consensus for each statement, whichever came first [4].

Statistical analysis

Standards for consensus in Delphi surveys have never been established [9]. A systematic review revealed that the median threshold for consensus of Delphi studies was 75% with a broad range between 50 and 97% [10]. Group consensus of the present survey was defined as 80% or more of the panellists rating their agreement level as ‘8’, ‘9’ or ‘10’ [11]. Median and interquartile range (IQR) values are provided as supplemental measures of polarization among the panellists [9].

Table 4 Classification of the dorsal capsulo-scapholunate septum as proposed by Van Overstraeten and Camus [7]

Stage	Arthroscopic findings
S0	Normal tension during palpation with a probe. Intact DCSS with continuous fibers mimicking cathedral arches
S1	DCSS loosened during palpation with a probe. Partial detached fibers with more than 50% continuous fibers
S2	DCSS elongated and loosened during palpation with a probe. Partial tear with less than 50% continuous fibers
S3	Totally torn DCSS or disappearance of DCSS

Abbreviation: *DCSS* dorsal capsulo-scapholunate septum

Results

Literature research on diagnostic imaging of SLJ instability revealed a heterogeneous spread of scientific evidence between level 1 and level 5 according to criteria of the Oxford Centre for Evidence-Based Medicine (Table 5) [8]. Ten statements achieved group consensus in the second Delphi round (statements #1, #2, #3, #8.a–d, #9.a–b, #10). The remaining five statements achieved group consensus in the third Delphi round (statements #4, #5, #6.a–b and #7). The percentages, medians and IQRs of agreement of the Delphi panellists are provided in Table 5.

The final questions and statements are listed below:

Question #1: Which radiographs should be obtained for the diagnostic work-up of SLJ instability?

Statement #1: Dorsopalmar and lateral radiographs should be acquired as routine imaging work-up in patients with suspected SLJ instability. Radiographic stress

Table 5 Second and third Delphi round: questions, statements and agreement of 27 panellists

No.	Questions and statements	Scientific evidence level *	Agreement [median] (IQR)
Which radiographs should be obtained for the diagnostic work-up of SLJ instability?			
#1	Dorsopalmar and lateral radiographs should be acquired as routine imaging work-up in patients with suspected SLJ instability. Radiographic stress views and dynamic fluoroscopy allow accurate diagnosis of dynamic SLJ instability.	3	89% (24/27) [9] (8–9)
Is MRI equivalent to MR arthrography (MRA) for the assessment of SLIL tears?			
#2	MRA provides better diagnostic accuracy for the determination of SLIL tears than MRI.	1	89% (24/27) [9] (9–10)
Is CT arthrography (CTA) appropriate for the assessment of SLIL tears?			
#3	CTA is very accurate for the determination of SLIL tears.	3	89% (24/27) [9] (9–10)
Should ultrasonography be included as part of the standard diagnostic work-up of SLJ instability?			
#4	Ultrasonography should not be part of the standard diagnostic work-up due to limited data on the diagnostic performance and reportedly low sensitivity.	3	100% (27/27) [9] (8–9)
Should kinematic-CT and kinematic-MRI be considered as standard imaging modalities for the SLJ instability?			
#5	Kinematic-CT and kinematic-MRI may detect dynamic SLJ instability; however, there are no established imaging protocols and guidelines for image interpretation outside dedicated imaging centers nor evidence showing an improved diagnostic accuracy of these techniques compared to dynamic fluoroscopy.	CT: 2 MRI: 3	96% (26/27) [9] (9–10)
Which imaging techniques can provide information if the secondary stabilizers of the scapholunate joint, listed below, are intact or incompetent or completely torn? (RSCL, LRL, SRL, STTL, DRC, DIC)?			
#6.a	Based on panellists' expert opinion and a low scientific level of evidence, ultrasonography can delineate some extrinsic and intrinsic carpal ligaments, particularly the RSCL, LRL, DRC and DIC. However, validated scientific evidence on an accurate differentiation between partially or completely torn or incompetent ligaments is not available.	4	82% (22/27) [9] (8–10)
#6.b	Based on panellists' expert opinion and a low scientific level of evidence, MRI/MRA can delineate most extrinsic and intrinsic carpal ligaments, particularly the RSCL, LRL, DRC and DIC. However, validated scientific evidence on an accurate differentiation between partially or completely torn or incompetent ligaments is not available. In contrast, some ligaments, such as the SRL and STTL, remain difficult to visualize.	4	93% (25/27) [9] (8–10)
Are CTA and MRA accurate for the assessment of cartilage defects in SLJ instability?			
#7	CTA and MRA are accurate for detecting cartilage defects; however, comparative data for imaging performance of the two modalities for assessing cartilage defects in SLJ instability are missing.	CTA: 3 MRA: 2	96% (26/27) [9] (9–10)
Which imaging techniques provide information on the type of lesions in SLJ instability according to Garcia-Elias staging system, including cartilage lesions?			
#8.a	Different imaging methods may provide accurate information for SLJ instability according to the Garcia-Elias staging, including a partial versus complete tear of the SLIL, quality of the dorsal scapholunate ligament, joint alignment and cartilage quality.	3	82% (22/27) [8] (8–9)
#8.b	Dorsopalmar and lateral radiographs as a basic imaging modality are generally recommended for the diagnostic work-up according to the Garcia-Elias staging, particularly for the evaluation of scaphoid alignment, advanced disease with complete scapholunate ligament injury, irreducible malalignment and cartilage degeneration (scapholunate dissociation stages 3 and 6).	3	100% (27/27) [9] (9–10)

Table 5 (continued)

No.	Questions and statements	Scientific evidence level *	Agreement [median] (IQR)
#8.c	Stress radiographs combined with standard dorsopalmar/lateral radiographs or dynamic fluoroscopy enable evaluation on the reducibility of carpal malalignment (scapholunate dissociation stage 4).	3	93% (25/27) [9] (8–10)
#8.d	According to the Garcia-Elias staging, MRA or CTA are generally recommended for the diagnostic work-up for ligamentous and early cartilage defects (scapholunate dissociation stages 1 and 5). All four statements (#8.a–d) achieved group consensus in the second round. 82% (22/27), 100% (27/27), 93% (25/27) and 100% (27/27) of the panel rated the items ‘8’ or higher).	CTA: 3 MRA: 3	100% (27/27) [9] (9–10)
	Which imaging techniques provide information on the type of SLIL lesion according to the EWAS classification?		
#9.a	CTA and MRA supplemented by dynamic studies, if essential, provide the most accurate diagnosis of proximal, palmar and dorsal lesions of the SLIL and partial and complete tears of the secondary stabilizers, according to the EWAS classification.	CTA: 3 MRA: 3	96% (26/27) [9] (8–10)
#9.b	Dorsopalmar and lateral radiographs are generally recommended as an initial imaging modality for the diagnostic work-up according to the EWAS classification, but their specificity is limited to advanced stages, such as increased scapholunate gap and DISI deformity.	3	96% (26/27) [9] (9–10)
	Which imaging techniques can accurately diagnose the type of DCSS lesion, according to the Van Overstraeten and Camus classification [8]?		
#10	Based on panellists’ expert opinion, MRA and CTA provide the most accurate diagnosis of DCSS tears, although scientific evidence is not available.	5 (expert opinion)	82% (22/27) [9] (8–10)

Abbreviations: CTA CT arthrography. DCSS dorsal capsulo-scapholunate septum. DIC dorsal intercarpal ligament. DISI dorsal intercalated segmental instability. DRC dorsal radiocarpal ligament. EWAS European Wrist Arthroscopy Society. IQR Interquartile Range. LRL long radiolunate ligament. MRA MR arthrography. MRI magnetic resonance imaging. RSCL radioscaphocarpate ligament. SLJ scapholunate joint. SLIL scapholunate interosseous ligament. SRL short radiolunate ligament. STTL scaphotrapezial-trapezoidal ligament. Asterisk (*) indicates scientific evidence level according to the five-item scale of the Oxford Centre for Evidence-Based Medicine [8]

views and dynamic fluoroscopy allow accurate diagnosis of dynamic SLJ instability.

Statement #1 achieved group consensus in the second round. Eighty-nine percent (24/27) of the panel rated the items ‘8’, ‘9’ or ‘10’.

Question #2: Is MRI equivalent to MR arthrography (MRA) for the assessment of SLIL tears?

Statement #2: MRA provides better diagnostic accuracy for the determination of SLIL tears than MRI.

Statement #2 achieved group consensus in the second round. Eighty-nine percent (24/27) of the panel rated the items ‘8’ or higher.

Question #3: Is CT arthrography (CTA) appropriate for the assessment of SLIL tears?

Statement #3: CTA is very accurate for the determination of SLIL tears.

Statement #3 achieved group consensus in the second round. Eighty-nine percent (24/27) of the panel rated the items ‘8’ or higher.

Question #4: Should ultrasonography be included as part of the standard diagnostic work-up of SLJ instability?

Statement #4: Ultrasonography should not be part of the standard diagnostic work-up due to limited data on the diagnostic performance and reportedly low sensitivity.

Statement #4 achieved group consensus in the third round. One hundred percent (27/27) of the panel rated the items ‘8’ or higher.

Question #5: Should kinematic-CT and kinematic-MRI be considered as standard imaging modalities for the SLJ instability?

Statement #5: Kinematic-CT and kinematic-MRI may detect dynamic SLJ instability; however, there are no established imaging protocols and guidelines for image interpretation outside dedicated imaging centers nor evidence showing an improved diagnostic accuracy of these techniques compared to dynamic fluoroscopy.

Statement #5 achieved group consensus in the third round. Ninety-six percent (26/27) of the panel rated the items ‘8’ or higher.

Question #6: Which imaging techniques can provide information if the secondary stabilizers of the scapholunate joint, listed below, are intact or incompetent or completely torn?

- Radioscaphocapitate ligament (RSCL)
- Long radiolunate ligament (LRL)

- Short radiolunate ligament (SRL)
- Scaphotrapezial-trapezoidal ligament (STTL)
- Dorsal radiocarpal ligament (DRC)
- Dorsal intercarpal ligament (DIC)

Statement #6.a: Based on panellists’ expert opinion and a low scientific level of evidence, ultrasonography can delineate some extrinsic and intrinsic carpal ligaments, particularly the RSCL, LRL, DRC and DIC. However, validated scientific evidence on an accurate differentiation between partially or completely torn or incompetent ligaments is not available.

Statement #6.b: Based on panellists’ expert opinion and a low scientific level of evidence, MRI/MRA can delineate most extrinsic and intrinsic carpal ligaments, particularly the RSCL, LRL, DRC and DIC. However, validated scientific evidence on an accurate differentiation between partially or completely torn or incompetent ligaments is not available. In contrast, some ligaments, such as the SRL and STTL, remain difficult to visualize.

Both statements #6.a and #6.b achieved group consensus in the third round. Eighty-two percent (22/27) and 93% (25/27) of the panel rated the items ‘8’ or higher.

Question #7: Are CTA and MRA accurate for the assessment of cartilage defects in SLJ instability?

Statement #7: CTA and MRA are accurate for detecting cartilage defects; however, comparative data for imaging performance of the two modalities for assessing cartilage defects in SLJ instability are missing.

Statement #7 achieved group consensus in the third round. Ninety-six (26/27) of the panel rated the items ‘8’ or higher.

Question #8: Which imaging techniques provide information on the type of lesions in SLJ instability according to Garcia-Elias staging system, including cartilage lesions?

Statement #8.a: Different imaging methods may provide accurate information for SLJ instability according to the Garcia-Elias staging, including a partial versus complete tear of the SLIL, quality of the dorsal scapholunate ligament, joint alignment and cartilage quality.

Statement #8.b: Dorsopalmar and lateral radiographs as a basic imaging modality are generally recommended for the diagnostic work-up according to the Garcia-Elias staging, particularly for the evaluation of scaphoid alignment, advanced disease with complete scapholunate ligament injury, irreducible malalignment and cartilage degeneration (scapholunate dissociation stages 3 and 6).

Statement #8.c: Stress radiographs combined with standard dorsopalmar/lateral radiographs or dynamic fluoroscopy enable evaluation on the reducibility of carpal malalignment (scapholunate dissociation stage 4).

Statement #8.d: According to the Garcia-Elias staging, MRA or CTA are generally recommended for the diagnostic work-up for ligamentous and early cartilage defects (scapholunate dissociation stages 1 and 5).

All four statements (#8.a–d) achieved group consensus in the second round. Eighty-two percent (22/27), 100% (27/27), 93% (25/27) and 100% (27/27) of the panel rated the items ‘8’ or higher.

Question #9: Which imaging techniques provide information on the type of SLIL lesion according to the EWAS classification?

Statement #9.a: CTA and MRA supplemented by dynamic studies, if essential, provide the most accurate diagnosis of proximal, palmar and dorsal lesions of the SLIL and partial and complete tears of the secondary stabilizers, according to the EWAS classification.

Statement #9.b: Dorsopalmar and lateral radiographs are generally recommended as an initial imaging modality for the diagnostic work-up according to the EWAS classification, but their specificity is limited to advanced stages, such as increased scapholunate gap and DISI deformity.

Both statements #9.a and #9.b achieved group consensus in the second round. Ninety-six percent (26/27) and 96% (26/27) of the panel rated the items ‘8’ or higher.

Question #10: Which imaging techniques can accurately diagnose the type of DCSS lesion, according to the Van Overstraeten and Camus classification?

Statement #10: Based on panellists’ expert opinion, MRA and CTA provide the most accurate diagnosis of DCSS tears, although scientific evidence is not available.

Statement #10 achieved group consensus in the second round. Eighty-two percent (22/27) of the panel rated the items ‘8’ or higher.

Discussion

The most important findings of this consensus agreement are that radiographs, radiographic stress views, dynamic fluoroscopy, MRA and CTA are either the most accurate imaging techniques for the diagnostic work-up of SLJ instability or, in the absence of published scientific evidence, considered to be the most reasonable by the I-WRIST expert panel.

Standardized dorsopalmar and lateral radiographs remain the first-line imaging approach for assessing patients with SLJ instability where malalignment of the carpal bones may indicate static instability [12–19] (Fig. 1).

The large number of 27 panellists from eleven different countries including the USA and Europe was selected to ensure that the consensus statements were based on broad expert opinions from a heterogeneous clinical background. This was reflected in the first round of the Delphi process where it proved a challenge to gain consensus on the preliminary list of four questions on scapholunate joint instability proposed by the hand surgeons (Table 1). These four questions were redrafted based on the scores and comments obtained during

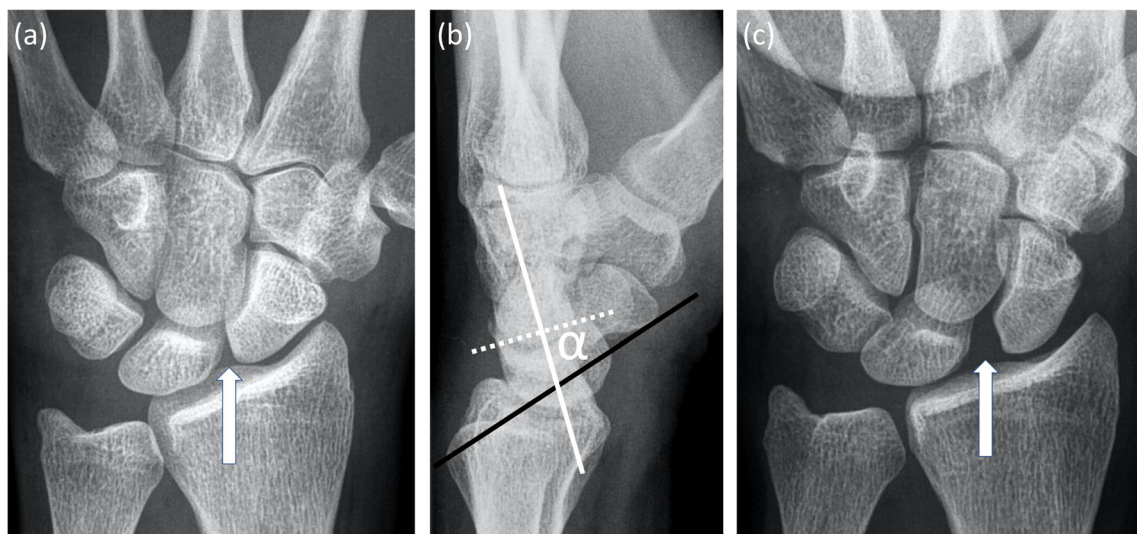

Fig. 1 A 28-year-old male patient with symptoms of scapholunate joint instability after a left-sided rotational wrist injury due to accidentally jammed drilling machine. **a** Dorsopalmar radiograph shows a slightly increased scapholunate distance (arrow) and a signet ring sign of the

scaphoid. **b** The lateral radiograph presents an abnormally increased scapholunate angle of 73° (α). **c** Dorsopalmar clenched ball view as a radiographic stress view demonstrates a definitely abnormal increased scapholunate distance

the first Delphi round to create more focused questions with rephrased and subdivided statements that presented more specific statements about the utility of the various imaging techniques for the next Delphi rounds [4]. This iterative revision of questions and statements achieved group consensus for ten statements in the second Delphi round and for five statements in the third Delphi round.

Question and statements addressing ultrasonography, kinematic-CT, kinematic-MRI and assessment of extrinsic carpal ligaments underwent a third Delphi round. This may be because the opinions and experience of the individual panellist for these topics are more heterogeneous than for those questions and statements that achieved consensus in round 2. The topics covered in the third Delphi round were also characterized by either low levels of scientific evidence and small numbers of published original articles.

Radiographic stress views such as variations of clenched fist views allow detection of dynamic SLJ instability in patients with a normal scapholunate distance on standardized dorsopalmar radiographs in neutral position [12].

Dynamic fluoroscopy provides real-time interactive imaging to differentiate between static and dynamic SLJ instability [14, 15, 20]. A sensitivity of 90%, a specificity of 97% and a diagnostic accuracy of 93% were reported for dynamic fluoroscopy in detecting SLJ instability [20].

MRI and MRA demonstrate high diagnostic accuracy for detecting SLIL tears [21–30], with MRA outperforming conventional MRI [21]. A meta-analysis for detecting SLIL injury determined a sensitivity of 82% and specificity of 93% for MRA compared to surgery or gross pathology as standard of reference [24].

CTA demonstrates high diagnostic accuracy for detecting SLIL tears [21–23, 31–33] (Fig. 2), which is higher than conventional MRI [21]. A sensitivity of 94% and specificity of 86% were reported to detect SLIL tears on CTA compared to arthroscopy as standard of reference [32].

A very high specificity (100%) and high diagnostic accuracy (89%) but a low sensitivity (< 50%) were reported for ultrasonography in the diagnostic work-up of SLJ instability [34].

Kinematic-CT can diagnose SLJ instability, especially when the conventional diagnostic evaluation is inconclusive [35–38]. It has been suggested that kinematic-MRI is a fast and reliable technique for detecting dynamic SLJ instability with a diagnostic accuracy comparable to dynamic fluoroscopy [39–41]. Aside from the lack of established protocols, implementation of kinematic cross-sectional imaging requires a change in workflow and training of the medical staff. Although promising, the applicability of kinematic-CT and kinematic-MRI in clinical routine may be challenging. MRI, MRA and ultrasonography can identify several intact or torn secondary stabilizers of the SLJ but the level of evidence for the accuracy of these tests is low due to a small number of study participants and importantly a lack of valid reference standards [42–46]. The assessment of secondary stabilizers of the SLJ on ultrasonography demands an experienced and subspecialized examiner, which may further limit its applicability in many institutions.

Advanced osteoarthritis with articular cartilage defects can be diagnosed by conventional radiography, but CTA and MRA are considered to be more accurate for diagnosing early cartilage defects. CTA has a reported sensitivity of between 45 and 100% and a specificity of 93 to 100% for detecting wrist cartilage defects [22, 32, 33], whereas MRA has a sensitivity of 84% and a specificity of 96% [30].

The Garcia-Elias staging of SLIL injuries focuses on static and dynamic evaluation of the SLJ and the SLIL [6] (Table 2). This 6-stage scapholunate dissociation grading system evaluates SLJ dysfunction from the least to most advanced stages, including differentiation between complete and partial SLIL rupture with a normal dorsal scapholunate ligament,

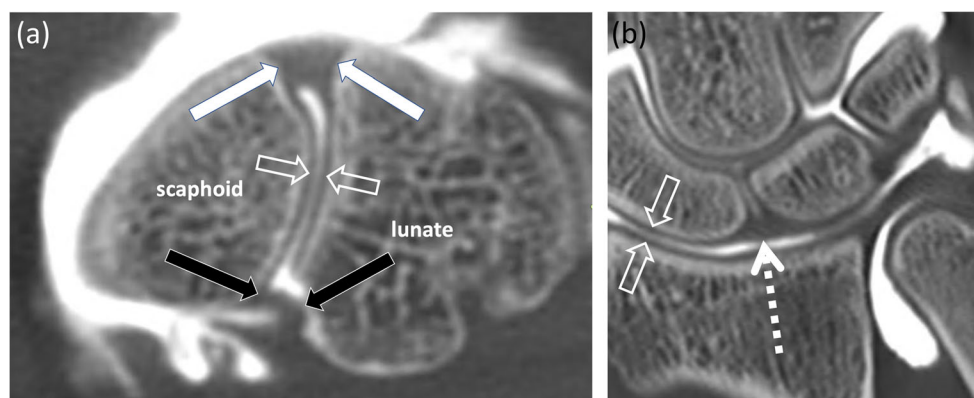

Fig. 2 A 20-year-old male patient underwent tricompartmental CT arthrography to assess the scapholunate ligaments after a wrist trauma. CT arthrography demonstrates normal findings with continuity of the palmar band (a, black arrows), the dorsal band (a, white arrows) and

proximal/membranous band (b, dashed arrow) of the scapholunate ligament on transverse (a) and coronal images (b). Open arrows (a, b) indicate regular articular cartilage in both imaging planes

evaluation of SLJ alignment and reducibility and assessment of radiocarpal and midcarpal articular cartilage.

Dynamic evaluation of SLJ instability, originally proposed as a radiographic criterion in the Garcia-Elias staging (scapholunate dissociation stage 4), may also be evaluated by dynamic fluoroscopy, ultrasonography, kinematic-CT and kinematic-MRI. As of yet, there is no comparative data for determining the accuracy of these dynamic modalities.

The EWAS classification [7] (Table 3) requires static and dynamic arthroscopic evaluation of the SLJ to assess the anatomopathological structures, particularly the SLIL and several secondary stabilizers of the SLJ. The scientific literature demonstrates that CTA or MRA alone provides the most accurate morphological assessment of the most anatomopathological structures involved in the EWAS classification; however, some ligaments are not consistently visible on MRI or MRA, such as the triquetrohamate and scaphotrapezium ligaments [1, 42, 43, 46].

A limitation of this work relates to the selection of the expert panel members. Most of the radiologists came from university teaching hospitals and had an academic track record in musculoskeletal imaging and were selected predominantly from Europe. Therefore, the constitution of the expert panel may bias the results against the practical and theoretical perspective of non-academic radiologists, particularly outside Europe.

In conclusion, the present consensus agreement suggests that radiographs, radiographic stress views, dynamic fluoroscopy, MRA and CTA are currently the most useful and accurate imaging techniques for the work-up of SLJ instability.

Acknowledgements The European Society of Musculoskeletal Radiology covered the expenses for the statistician of the I-WRIST 2021 interdisciplinary consensus statement project.

Funding Open Access funding provided by Universität Zürich. This study has received funding by the European Society of Musculoskeletal Radiology to cover the expenses for the statistician of the I-WRIST 2021 interdisciplinary consensus statement project as stated in the acknowledgements above.

Declarations

Guarantor The scientific guarantor of this publication is Tobias Johannes Dietrich (first author) and Iwona Sudol-Szopińska (senior author).

Conflict of Interest The authors of this manuscript declare no relationships with any companies whose products or services may be related to the subject matter of the article.

Statistics and Biometry Małgorzata Mańczak kindly provided statistical advice for this manuscript.

Informed Consent Written informed consent was not required for this study because neither patients nor volunteers were directly included as participants.

Ethical Approval Institutional Review Board approval was not required because patients nor volunteers were directly included as participants. Thus, Institutional Review Board approval was not required because the present study fulfils the conditions for not requiring official approval for operation according the Swiss Federal Act on Research Involving Human Beings (Human Research Act).

Methodology

- Prospective
- Multicentre study

Open Access This article is licensed under a Creative Commons Attribution 4.0 International License, which permits use, sharing, adaptation, distribution and reproduction in any medium or format, as long as you give appropriate credit to the original author(s) and the source, provide a link to the Creative Commons licence, and indicate if changes were made. The images or other third party material in this article are included in the article's Creative Commons licence, unless indicated otherwise in a credit line to the material. If material is not included in the article's Creative Commons licence and your intended use is not permitted by statutory regulation or exceeds the permitted use, you will need to obtain permission directly from the copyright holder. To view a copy of this licence, visit <http://creativecommons.org/licenses/by/4.0/>.

References

1. Shahabpour M, Staelens B, Van Overstraeten L et al (2015) Advanced imaging of the scapholunate ligamentous complex. *Skeletal Radiol* 44:1709–1725
2. Ramamurthy NK, Chojnowski AJ, Toms AP (2016) Imaging in carpal instability. *J Hand Surg Eur Vol* 41:22–34
3. Ruston J, Konan S, Rubinraut E, Sorene E (2013) Diagnostic accuracy of clinical examination and magnetic resonance imaging for common articular wrist pathology. *Acta Orthop Belg* 79:375–380
4. Steurer J (2011) The Delphi method: an efficient procedure to generate knowledge. *Skeletal Radiol* 40:959–961
5. Garcia-Elias M, Lluch AL, Stanley JK (2006) Three-ligament tenodesis for the treatment of scapholunate dissociation: indications and surgical technique. *J Hand Surg Am* 31:125–134
6. Messina JC, Van Overstraeten L, Luchetti R, Fairplay T, Mathoulin CL (2013) The EWAS classification of scapholunate tears: an anatomical arthroscopic study. *J Wrist Surg* 2:105–109
7. Van Overstraeten L, Camus EJ (2016) Arthroscopic classification of the lesions of the dorsal capsulo-scapholunate septum (DCSS) of the wrist. *Tech Hand Up Extrem Surg* 20:125–128
8. Oxford Centre for Evidence-Based Medicine 2011 Levels of Evidence (2011) Centre for Evidence-Based Medicine, Oxford. Available via <https://www.cebm.net/wp-content/uploads/2014/06/CEBM-Levels-of-Evidence-2.1.pdf>. Accessed January 14, 2021
9. von der Gracht HA (2012) Consensus measurement in Delphi studies: review and implications for future quality assurance. *Technol Forecast Soc Chang* 79:1525–1536
10. Diamond IR, Grant RC, Feldman BM et al (2014) Defining consensus: a systematic review recommends methodologic criteria for reporting of Delphi studies. *J Clin Epidemiol* 67:401–409

11. Mascarenhas VV, Castro MO, Rego PA et al (2020) The Lisbon Agreement on Femoroacetabular Impingement Imaging-part 1: overview. *Eur Radiol* 30:5281–5297
12. Patel RM, Kalainov DM, Chillelli BJ, Makowicz RL (2015) Comparisons of three radiographic views in assessing for scapholunate instability. *Hand (N Y)* 10:233–238
13. Said J, Baker K, Fernandez L, Komatsu DE, Gould E, Hurst LC (2018) The optimal location to measure scapholunate diastasis on screening radiographs. *Hand (N Y)* 13:671–677
14. Pliefke J, Stengel D, Rademacher G, Mutze S, Ekkernkamp A, Eisenschenk A (2008) Diagnostic accuracy of plain radiographs and cineradiography in diagnosing traumatic scapholunate dissociation. *Skeletal Radiol* 37:139–145
15. Cheriex KCAL, Sulkers GSI, Terra MP, Schep NWL, van Aard BJPL, Strackee SD (2017) Scapholunate dissociation; diagnostics made easy. *Eur J Radiol* 92:45–50
16. Chan K, Vutescu ES, Wolfe SW, Lee SK (2019) Radiographs detect dorsal scaphoid translation in scapholunate dissociation. *J Wrist Surg* 8:186–191
17. Domberger JE, Rademacher G, Mutze S, Eisenschenk A, Stengel D (2015) Accuracy of simple plain radiographic signs and measures to diagnose acute scapholunate ligament injuries of the wrist. *Eur Radiol* 25:3488–3498
18. Gondim Teixeira PA, De Verbizier J, Aptel S et al (2016) Posterior radioscapoid angle as a predictor of wrist degenerative joint disease in patients with scapholunate ligament tears. *AJR Am J Roentgenol* 206:144–150
19. Özçelik A, Günel I, Köse N (2005) Stress views in the radiography of scapholunate instability. *Eur J Radiol* 56:358–361
20. Sulkers GS, Schep NW, Maas M, van der Horst CM, Goslings JC, Strackee SD (2014) The diagnostic accuracy of wrist cineradiography in diagnosing scapholunate dissociation. *J Hand Surg Eur Vol* 39:263–271
21. Lee RK, Ng AW, Tong CS et al (2013) Intrinsic ligament and triangular fibrocartilage complex tears of the wrist: comparison of MDCT arthrography, conventional 3-T MRI, and MR arthrography. *Skeletal Radiol* 42:1277–1285
22. Moser T, Dosch JC, Moussaoui A, Dietemann JL (2007) Wrist ligament tears: evaluation of MRI and combined MDCT and MR arthrography. *AJR Am J Roentgenol* 188:1278–1286
23. Schmid MR, Schertler T, Pfirrmann CW et al (2005) Interosseous ligament tears of the wrist: comparison of multi-detector row CT arthrography and MR imaging. *Radiology* 237:1008–1013
24. Hafezi-Nejad N, Carrino JA, Eng J et al (2016) Scapholunate interosseous ligament tears: diagnostic performance of 1.5 T, 3 T MRI, and MR arthrography—a systematic review and meta-analysis. *Acad Radiol* 23:1091–1103
25. Andersson JK, Andemord D, Karlsson J, Fridén J (2015) Efficacy of magnetic resonance imaging and clinical tests in diagnostics of wrist ligament injuries: a systematic review. *Arthroscopy* 31:2014–20.e2
26. Lee YH, Choi YR, Kim S, Song HT, Suh JS (2013) Intrinsic ligament and triangular fibrocartilage complex (TFCC) tears of the wrist: comparison of isovolumetric 3D-THRIVE sequence MR arthrography and conventional MR image at 3 T. *Magn Reson Imaging* 31:221–226
27. Magee T (2009) Comparison of 3-T MRI and arthroscopy of intrinsic wrist ligament and TFCC tears. *AJR Am J Roentgenol* 192:80–85
28. Zanetti M, Bräm J, Hodler J (1997) Triangular fibrocartilage and intercarpal ligaments of the wrist: does MR arthrography improve standard MRI? *J Magn Reson Imaging* 7:590–594
29. Ochman S, Wieskötter B, Langer M, Vieth V, Raschke MJ, Stehling C (2017) High-resolution MRI (3T-MRI) in diagnosis of wrist pain: is diagnostic arthroscopy still necessary? *Arch Orthop Trauma Surg* 137:1443–1450
30. Schmitt R, Christopoulos G, Meier R et al (2003) Direct MR arthrography of the wrist in comparison with arthroscopy: a prospective study on 125 patients. *Rofa* 175:911–919
31. Lee RK, Griffith JF, Ng AW et al (2017) Intrinsic carpal ligaments on MR and multidetector CT arthrography: comparison of axial and axial oblique planes. *Eur Radiol* 27:1277–1285
32. Bille B, Harley B, Cohen H (2007) A comparison of CT arthrography of the wrist to findings during wrist arthroscopy. *J Hand Surg Am* 32:834–834
33. De Filippo M, Pogliacomini F, Bertellini A et al (2010) MDCT arthrography of the wrist: diagnostic accuracy and indications. *Eur J Radiol* 74:221–225
34. Dao KD, Solomon DJ, Shin AY, Puckett ML (2004) The efficacy of ultrasound in the evaluation of dynamic scapholunate ligamentous instability. *J Bone Joint Surg Am* 86:1473–1478
35. Abou Arab W, Rauch A, Chawki MB et al (2018) Scapholunate instability: improved detection with semi-automated kinematic CT analysis during stress maneuvers. *Eur Radiol* 28:4397–4406
36. Demehri S, Hafezi-Nejad N, Morelli JN et al (2016) Scapholunate kinematics of asymptomatic wrists in comparison with symptomatic contralateral wrists using four-dimensional CT examinations: initial clinical experience. *Skeletal Radiol* 45:437–446
37. Athlani L, Rouizi K, Granero J et al (2020) Assessment of scapholunate instability with dynamic computed tomography. *J Hand Surg Eur Vol* 45:375–382
38. Rauch A, Arab WA, Dap F, Dautel G, Blum A, Gondim Teixeira PA (2018) Four-dimensional CT analysis of wrist kinematics during radioulnar deviation. *Radiology* 289:750–758
39. Boutin RD, Buonocore MH, Immerman I et al (2013) Real-time magnetic resonance imaging (MRI) during active wrist motion—initial observations. *PLoS One* 8:e84004
40. Langner I, Fischer S, Eisenschenk A, Langner S (2015) Cine MRI: a new approach to the diagnosis of scapholunate dissociation. *Skeletal Radiol* 44:1103–1110
41. Shaw CB, Foster BH, Borgese M et al (2019) Real-time three-dimensional MRI for the assessment of dynamic carpal instability. *PLoS One* 14:e0222704
42. Theumann NH, Etehami G, Duvoisin B et al (2006) Association between extrinsic and intrinsic carpal ligament injuries at MR arthrography and carpal instability at radiography: initial observations. *Radiology* 238:950–957
43. Theumann NH, Pfirrmann CW, Antonio GE et al (2003) Extrinsic carpal ligaments: normal MR arthrographic appearance in cadavers. *Radiology* 226:171–179
44. Boutry N, Lapegue F, Masi L, Claret A, Demondion X, Cotten A (2005) Ultrasonographic evaluation of normal extrinsic and intrinsic carpal ligaments: preliminary experience. *Skeletal Radiol* 34: 513–521
45. Lacelli F, Muda A, Sconfienza LM, Schettini D, Garlaschi G, Silvestri E (2008) High-resolution ultrasound anatomy of extrinsic carpal ligaments. *Radiol Med* 113:504–516
46. Özkan S, Khetarpal A, Palmer WE, Chen NC (2019) Dorsal Extrinsic Ligament Injury And Static Scapholunate Diastasis On Magnetic Resonance Imaging Scans. *J Hand Surg Am* 44:641–648

Publisher's note Springer Nature remains neutral with regard to jurisdictional claims in published maps and institutional affiliations.

Affiliations

Tobias Johannes Dietrich^{1,2}  · Andoni Paul Toms³ · Luis Cerezal⁴ · Patrick Omoumi⁵ · Robert Downey Boutin⁶ · Jan Fritz⁷ · Rainer Schmitt⁸ · Maryam Shahabpour⁹ · Fabio Becce⁵ · Anne Cotten¹⁰ · Alain Blum¹¹ · Marco Zanetti^{2,12} · Eva Llopis¹³ · Maciej Bieñ¹⁴ · Radhesh Krishna Lalam¹⁵ · P. Diana Afonso^{16,17} · Vasco V. Mascarenhas^{16,18} · Reto Sutter^{2,19} · James Teh²⁰ · Grzegorz Pracon^{14,21} · Milko C. de Jonge²² · Jean-Luc Drapé²³ · Marc Mespreuve²⁴ · Alberto Bazzocchi²⁵ · Guillaume Bierry²⁶ · Danoob Dalili²⁷ · Marc Garcia-Elias²⁸ · Andrea Atzei²⁹ · Gregory Ian Bain³⁰ · Christophe L. Mathoulin³¹ · Francisco del Piñal³² · Luc Van Overstraeten^{33,34} · Robert M. Szabo³⁵ · Emmanuel J. Camus³⁶ · Riccardo Luchetti³⁷ · Adrian Julian Chojnowski³⁸ · Jörg G. Grünert³⁹ · Piotr Czarnecki⁴⁰ · Fernando Corella^{41,42,43} · Ladislav Nagy^{2,44} · Michiro Yamamoto⁴⁵ · Igor O. Golubev⁴⁶ · Jörg van Schoonhoven⁴⁷ · Florian Goetz⁴⁷ · Maciej Klich⁴⁸ · Iwona Sudol-Szopińska²¹

¹ Division of Radiology and Nuclear Medicine, Kantonsspital St. Gallen, Rorschacherstrasse 95, CH 9007 St. Gallen, Switzerland

² Faculty of Medicine, University of Zurich, Pestalozzistrasse 3, 8091 Zurich, Switzerland

³ Norwich Medical School, University of East Anglia, Norwich Research Park, Norwich NR4 7TJ, UK

⁴ Radiology Department, DMC-Diagnóstico Médico Cantabria, Castilla 6-Bajo, 39002 Santander, Spain

⁵ Department of Diagnostic and Interventional Radiology, Lausanne University Hospital and University of Lausanne, Rue du Bugnon 46, 1011 Lausanne, Switzerland

⁶ Department of Radiology, Stanford University School of Medicine, 300 Pasteur Drive, MC-5105, Stanford, CA 94305, USA

⁷ Department of Radiology, New York University Grossman School of Medicine, NYU Langone Health, 660 First Avenue, New York, NY 10016, USA

⁸ Klinikum der Ludwig-Maximilians-Universität München, Klinik und Poliklinik für Radiologie, Marchioninistraße 15, D-81377 München, Germany

⁹ Department of Radiology, Universitair Ziekenhuis Brussel, Vrije Universiteit Brussel, Brussels, Belgium

¹⁰ Service de Radiologie et Imagerie Musculosquelettique, CCIAL, CHU de Lille, 59800 Lille, France

¹¹ Guilloz Imaging Department, Central Hospital, University Hospital Center of Nancy, UDL, 29 avenue du Maréchal de Lattre de Tassigny, 54035 Nancy, France

¹² Department of Musculoskeletal Radiology, Clinic Hirslanden Zurich, Witellikerstrasse 40, 8008 Zurich, Switzerland

¹³ Hospital de la Ribera, IMSKE, Valencia, Paseo Ciudadela 13, 46003 Valencia, Spain

¹⁴ Gamma Medical Center, Broniewskiego 3, 01-785 Warsaw, Poland

¹⁵ Department of Radiology, Robert Jones and Agnes Hunt Orthopaedic Hospital, Oswestry, UK

¹⁶ Musculoskeletal Imaging Unit, Imaging Center, Radiology Department, Hospital da Luz, Grupo Luz Saúde, Av. Lusitana 100, 1500-650 Lisbon, Portugal

¹⁷ Hospital Particular da Madeira, HPA, Funchal, Madeira, Portugal

¹⁸ AIRC, Advanced Imaging Research Consortium, Lisbon, Portugal

¹⁹ Radiology, Balgrist University Hospital, University of Zurich, Forchstrasse 340, CH-8008 Zurich, Switzerland

²⁰ Department of Radiology, Nuffield Orthopaedic Centre, Oxford University Hospitals NHS Trust, Oxford, UK

²¹ Department of Radiology, National Institute of Geriatrics, Rheumatology and Rehabilitation, Spartańska 1, 02-637 Warsaw, Poland

²² Department of Radiology, St. Antonius Hospital Utrecht, Utrecht, The Netherlands

²³ Service de Radiologie B, Groupe Hospitalier Cochin, AP-HP Centre, Université de Paris, 75014 Paris, France

²⁴ Department of Medical Imaging, University Hospital Ghent, Corneel Heymanslaan 10, 9000 Ghent, Belgium

²⁵ Diagnostic and Interventional Radiology, IRCCS Istituto Ortopedico Rizzoli, Via G. C. Pupilli 1, 40136 Bologna, Italy

²⁶ MSK Imaging, University Hospital, 1 Avenue Molière, 67098 Strasbourg Cedex, France

²⁷ Epsom & St Helier University Hospitals NHS Trust Radiology Department, Dorking Road, Epsom, London KT18 7EG, UK

²⁸ Hand and Upper Extremity Surgery, Creu Blanca, P^o Reina Elisenda 57, 08022 Barcelona, Spain

²⁹ Pro-Mano, Treviso, Italy and Ospedale Koelliker, Corso G. Ferraris 247, 10134 Torino, Italy

³⁰ Department of Orthopaedic Surgery, Flinders University, Bedford Park, Adelaide, South Australia, Australia

³¹ International Wrist Center, Clinique Bizet, 23 Rue Georges Bizet, 75116 Paris, France

³² Instituto de Cirugía Plástica y de la Mano, Serrano 58 1B, 28001 Madrid, Spain

³³ Hand and Foot Surgery Unit (HFSU) SPRL, Rue Pierre Caille 9, 7500 Tournai, Belgium

³⁴ Department of Orthopaedics and Traumatology, Erasme University Hospital, Route de Lennik, 808 Brussels, Belgium

- ³⁵ Department of Orthopaedic Surgery, University of California Davis, Health System, 4800 Y Street, Sacramento, CA 95817, USA
- ³⁶ Hand Surgery Unit, Clinique de Lille Sud, 96 Rue Gustave Delory, Lesquin, France
- ³⁷ Rimini Hand Surgery and Rehabilitation Center, Rimini, Italy
- ³⁸ Orthopaedics and Trauma Department, Hand and Upper Limb Surgery, Norfolk and Norwich University NHS Trust Hospital, Colney Lane, Norwich NR4 7UY, UK
- ³⁹ Department of Hand, Plastic and Reconstructive Surgery, Kantonsspital St. Gallen, St. Gallen, Switzerland
- ⁴⁰ Traumatology, Orthopaedics and Hand Surgery Department, Poznan University of Medical Sciences, ul. 28 Czerwca 1956r. nr 135/147, 61-545 Poznań, Poland
- ⁴¹ Orthopedic and Trauma Department, Hospital Universitario Infanta Leonor, C/ Gran Vía del Este N° 80, 28031 Madrid, Spain
- ⁴² Hand Surgery Unit, Hospital Universitario Quirónsalud Madrid, Madrid, Spain
- ⁴³ Surgery Department, School of Medicine, Universidad Complutense de Madrid, Madrid, Spain
- ⁴⁴ Division for Hand Surgery and Surgery of Peripheral Nerves, Balgrist University Hospital, University of Zurich, Forchstrasse, 340, 8008 Zurich, Switzerland
- ⁴⁵ Department of Hand Surgery, Nagoya University, 65 Tsurumai-cho, Showa-ku, Nagoya, Japan
- ⁴⁶ Hand and Microsurgery Division, National Medical Research Centre of Traumatology and Orthopaedic named after N.N. Priorov, Moscow, Russia
- ⁴⁷ Clinic for Hand Surgery, Rhön Medical Center, Campus Bad Neustadt, Von Guttenberg-Straße 11, 97616 Bad Neustadt/Saale, Germany
- ⁴⁸ Department of Traumatology and Orthopaedics, Postgraduate Medical Center, A. GrUCA Teaching Hospital, Otwock, Poland