UC Davis

UC Davis Previously Published Works

Title

Clostridium sordellii-associated gas gangrene in 8 horses, 1998-2019.

Permalink

https://escholarship.org/uc/item/7xx6x0p5

Journal

Journal of veterinary diagnostic investigation : official publication of the American Association of Veterinary Laboratory Diagnosticians, Inc, 32(2)

ISSN

1040-6387

Authors

Sacco, Sofia C Ortega, Joaquín Navarro, Mauricio A <u>et al.</u>

Publication Date

2020-03-01

DOI

10.1177/1040638719877844

Peer reviewed



Clostridium sordellii—associated gas gangrene in 8 horses, 1998–2019

Journal of Veterinary Diagnostic Investigation 2020, Vol. 32(2) 246–251 © 2019 The Author(s) Article reuse guidelines: sagepub.com/journals-permissions DOI: 10.1177/1040638719877844 jvdi.sagepub.com

Sofia C. Sacco, Doaquín Ortega, Mauricio A. Navarro, Karina C. Fresneda, Mark Anderson, Leslie W. Woods, Janet Moore, Francisco A. Uzal Doaquín Ortega, Mauricio A. Navarro, N

Abstract. Gas gangrene occurs in several animal species and is caused by one or more clostridial species. In horses, the disease is most often caused by *Clostridium perfringens* type A. Although *Clostridium sordellii* has been associated with gas gangrene in ruminants and humans, cases of the disease associated with this microorganism have not been described in horses, to our knowledge. We report herein 8 cases of gas gangrene caused by *C. sordellii* in horses. These cases were characterized by myonecrosis and cellulitis, associated with systemic changes suggestive of toxic shock. The diagnosis was confirmed by gross and microscopic changes combined with anaerobic culture, fluorescent antibody test, immunohistochemistry, and/or PCR. The predisposing factor in these cases was an injection or a traumatic skin injury. *C. sordellii* should be considered as a possible etiologic agent in cases of gas gangrene in horses.

Key words: Clostridium sordellii; gas gangrene; horses; muscle; subcutaneous tissue.

Introduction

Gas gangrene (formerly known as malignant edema) is a rapidly progressing infection of muscle and subcutaneous tissue produced by one or more clostridial species, characterized by severe myonecrosis and/or cellulitis in humans and several animal species. ^{28,32} The pathogenesis of gas gangrene involves skin or mucosal wounds through which vegetative forms or spores of the clostridial species involved gain entry to the animal. At the port of entry, the organism multiplies rapidly and produces toxins that act locally and enter the bloodstream, producing toxic shock syndrome and multi-organ failure. ^{22,29} Septicemia is also a common complication of the disease. ^{8,28}

Gas gangrene in horses is most often caused by *Clostridium perfringens* type A,²³ although sporadic cases have been described in association with other clostridial species, including *C. septicum*, *C. chauvoei*, *C. novyi*, *C. ramosum*, *C. sporogenes*, and *C. fallax*.^{2,5,7,14,23,24,28,37} The majority of cases of equine gas gangrene described in the literature have been produced by a single clostridial species, although mixed infections with 2 or more clostridial species have been reported occasionally.^{15,23,27,37}

Clostridium sordellii is one of the members of the gas gangrene complex and has been described as a cause of gas gangrene in humans, 3,10,16,30 cattle, 38 and sheep, 20,35 and also in a series of cases of omphalitis in foals. 22 However, to our knowledge, cases of gas gangrene associated with *C. sordellii* have not been described in horses.

C. sordellii is a gram-positive, anaerobic bacillus, which is a common inhabitant of soil²⁹ and, rarely, the intestinal content of healthy animals. Most cases of clostridial gas gan-

grene, including those produced by *C. sordellii*, occur via contamination of wounds, including those associated with parturition and injections. Trauma-associated tissue necrosis generates local hypoxia, alkaline pH, and protein breakdown products required for clostridial proliferation.²⁶ In humans, clostridial toxic shock is a rare syndrome occurring postpartum and post-abortion, characterized by tachycardia, hypotension, and lack of fever.³⁹ The patients frequently progress to fatal toxic shock syndrome.¹²

Most strains of *C. sordellii* characterized to date encode sordellilysin (*sdl*), phospholipase C, and neuraminidase. ⁹ In addition, some *C. sordellii* isolates may produce lethal toxin (TcsL) and/or hemorrhagic toxin (TcsH), both of which are considered the main virulence factors for toxic shock syndrome in humans. ^{29,31} Although the role of these toxins in animal gas gangrene has not been determined, it is likely that the toxins play a role similar to that in human disease. We describe herein 8 equine cases of gas gangrene produced by *C. sordellii*.

Veterinary Sciences Institute of Litoral and Morphological Sciences Department, Veterinary Sciences School, National University of Litoral, Santa Fe, Argentina (Sacco); Pathology and Animal Health Department, Veterinary Faculty, CEU-Cardenal Herrera University, CEU Universities, Moncada, Valencia, Spain (Ortega); California Animal Health and Food Safety Laboratory, Davis, CA (Anderson, Woods) and San Bernardino (Navarro, Fresneda, Moore, Uzal) branches, School of Veterinary Medicine, University of California, Davis, CA.

¹Corresponding author: Francisco A. Uzal, California Animal Health and Food Safety Laboratory, University of California, 105 W Central Avenue, San Bernardino, CA 92408. fauzal@ucdavis.edu

Case	Age (y)	e (y) Sex Breed		Clinical history	Main clinical signs	Anatomic region affected
1	NR	NR	NR	Vaccination (EHV-1, influenza, tetanus) 3 d before onset	Local edema and pain	Left side neck and chest
2	14	F	Quarter Horse	Vaccination (rabies) 3 d before onset	Anorexia and seizures	Left gluteal region
3	3	F	Arabian	Injection (selenium-tocopherol, DMSO) 2 d before onset	Local pain, colic, and shock	Lumbar region and both thighs
4	5	F	Quarter Horse	NR	Sudden death	Both thighs
5	20	F	NR	Traumatic skin wound before onset (interval NR)	NR	Left thigh
6	2	M	Appaloosa	Traumatic skin wound 5 d before onset	NR	Left thigh
7	19	F	Quarter Horse	Chronic cellulitis of unknown origin and duration	Anorexia	Both thighs

Traumatic skin wound 7 d before

onset

Table 1. Signalment, clinical history, main clinical signs, and affected region of 8 horses with gas gangrene caused by *Clostridium sordellii*.

F = female; M = male; NR = not reported.

7

8

Materials and methods

Quarter Horse

We searched the records of the California Animal Health and Food Safety Laboratory System (CAHFS) at the University of California in Davis for cases of horses submitted for autopsy between 1998 and 2019 that had a diagnosis of gas gangrene that was attributed to *C. sordellii*. This included 8 cases in which: 1) the horses had severe necrotizing cellulitis and/or myositis, 2) *C. sordellii* had been isolated from the affected muscle and/or detected intralesionally by immunohistochemistry, fluorescent antibody test, and/or PCR, and 3) the horses had died spontaneously or been euthanized because of severe clinical disease associated with this infection (Table 1). An autopsy was performed in all cases. Three horses died (cases 2, 4, and 5), and 2 were euthanized (cases 3 and 8). Information on the manner of death was not available in cases 1, 6, and 7.

Samples of lung, liver, kidney, heart, skeletal muscle, stomach, small and large intestine, spleen, thymus, lymph node, uterus, ovary, adrenal gland, pituitary gland, thyroid gland, salivary gland, peripheral nerve, trachea, spinal cord, sciatic nerve, trigeminal ganglia, tongue, pancreas, urinary bladder, subcutaneous tissue, and/or the whole brain were collected in most cases and fixed in 10% neutral-buffered formalin (pH 7.2) for several days. The brains were then cut into ~0.5-cm thick slices, and fixed in fresh formalin for an additional 7-10 d; next, samples of parietal cortex, corpus striatum, thalamus, mid-brain at the level of rostral colliculi, pons, cerebellar peduncles, cerebellum, and medulla at the level of the obex were collected. All tissues were routinely processed to obtain 4-µm thick, hematoxylin and eosinstained sections. In all cases, selected sections of subcutaneous tissue and muscle were also stained with Gram stain.

Samples of muscle and subcutaneous tissue from grossly affected areas, and multiple organs including one or more of

liver, spleen, lung, skin, peripheral lymph nodes, peritoneal fluid, aqueous humor, and small intestinal and cecal content from most horses were collected aseptically, inoculated onto 5% sheep blood agar, and incubated aerobically and/or anaerobically at 37°C for 48 h (Table 2). Subsamples of most of these specimens were also inoculated into cooked meat medium and incubated anaerobically at 37°C for 48 h. All isolates were identified by conventional biochemical techniques.

Right shoulder

Local edema and pain

Muscle smears of cases 1, 2, 7, and 8 were also subjected to direct fluorescent antibody test (FAT) for *C. sordellii*, *C. chauvoei*, *C. novyi*, and *C. septicum* as described previously²² (Table 2). Reference strains of the clostridial species mentioned above were used as controls for each FAT preparation.

Immunohistochemistry (IHC) was performed on formalin-fixed, paraffin-embedded (FFPE) sections of skeletal muscle and subcutaneous tissue of cases 3, 4, 6, and 8 as described previously. Briefly, a streptavidin-biotin kit was used according to the manufacturer's instructions (LSAB-peroxidase K675; Dako, Carpinteria, CA). Primary rabbit polyclonal antibodies against *C. sordellii* (VMRD, Seattle, WA) were used. Positive controls consisted of muscle sections of a horse from which *C. sordellii* had been isolated. Negative controls consisted of sections incubated with normal rabbit serum instead of the primary antibody, and of muscle sections of a healthy horse from which no anaerobes had been isolated.

PCR for 3 genes specific to *C. sordellii* [i.e., sordellilysin (*sdl*), lethal toxin of *C. sordellii* (*tcsL*), and hemorrhagic toxin of *C. sordellii* (*tcsH*)] was performed on muscle from cases 4, 6, and 8. For this, three 5- μ m thick scrolls of FFPE skeletal muscle were placed into 1.5-mL microcentrifuge tubes for dewaxing by adding 1 mL of xylene, followed by centrifugation for 2 min at 13,000×g. The xylene was then removed, and the pellet was washed with 1 mL of 100% ethanol and

Sacco et al.

Table 2. Microbiologic and molecular findings in skeletal muscle of 8 horses with gas gangrene caused by Clostridium sordellii.

			FAT		C. sordellii PCR				
Case	C. sordellii isolation	Gram stain	C. sordellii	C. chauvoei; C. septicum; C. novyi	sdl	tcsL	tcsH	C. sordellii IHC	Other bacteria isolated
1	+	+	_	_	NP	NP	NP	NP	_
2	+	+	+	_	NP	NP	NP	NP	_
3	+	_	NP	NP	NP	NP	NP	_	C. perfringens
4	+	+	NP	NP	+	+	_	+	C. perfringens; Enterococcus spp.
5	+	+	NP	NP	NP	NP	NP	NP	Mixed flora; <i>Streptococcus</i> sp. gamma-hemolytic*
6	+	+	NP	NP	+	+	_	+	E. coli
7	+	+	+	_	NP	NP	NP	NP	_
8	+	NP	+	_	+	+	_	+	Mixed flora; <i>Enterococcus</i> spp.

FAT = fluorescent antibody test; IHC = immunohistochemistry; += positive; -= negative; NP = not performed.

centrifuged for 2 min at $13,000 \times g$. The ethanol was discarded, and the samples were air-dried at room temperature for 45 min. Then, DNA was extracted from dewaxed tissues (QIAamp DNA FFPE tissue kit; QIAGEN, Hilden, Germany) following the manufacturer's instructions. The extracted DNA was used as template for conventional PCR detection of sdl, tcsL, and tcsH genes using the following sets of primers, respectively: 5'-CCATAAGTGGTGGTGCTTCG-3' (sdlF) and 5'-TGATTGCAGCGTATAAGCAAAT-3'(sdlR; 138bp); 5'-GACCCAACGAAGAGTGGAGC-3' (TcsLF) 5'-TCAAGTGTACCAGCAGGAGC-3' (TcsLR; 146bp); 5'-GGGACACCTTCTGTAAGTGTAGG-3' (TcsHF) and 5'-AGGTTCAACTGTATGCCCAACT-3' (TcsHR; 133 bp). PCR was performed in a total volume of 25 µL containing 5 μL of extracted DNA, 0.25 μL of each primer (10 μM), 7 μL of nuclease-free water, and 12.5 μL of DreamTag green PCR master mix 2× (Thermo Scientific, Waltham, MA), which contains DreamTaq DNA polymerase, 2× DreamTaq green buffer, dNTPs (0.4 mM each), and MgCl₂ (4 mM). The following thermocycler profiles were used: 95°C for 4min, 35 cycles at 95°C for 30 s, 54°C for 30 s, and 72°C for 1 min followed by a final extension step at 72°C for 5 min, and a final hold at 4°C. DNA extracted from the C. sordellii JGS6382 strain was used as positive control. This strain is positive for sdl, tcsL, and tcsH. Scrolls from the C. sordellii– negative skeletal muscle used for IHC (see above) and reactions in which nuclease-free water was used instead of DNA were used as negative controls. PCR amplicons were visualized in ethidium bromide-stained 1.5% agarose gels (Agarose SFR; Amresco, Solon, OH).

Results

In cases 1–3 and 5–8, there was a history of skin injury that was thought to be the portal of entry for *C. sordellii*. No information about a possible portal of entry was available in

case 4. The skin injuries were injections (cases 1–3), trauma (5, 6, and 8), and chronic cellulitis (7). The clinical signs were observed 2–7 d before death and included local edema (cases 1 and 8), pain (1, 3, and 8), anorexia (2 and 7), seizures (2), and colic and shock (3). No information about clinical signs was available for cases 5 and 6. Case 4 was found dead without clinical signs being observed.

Grossly, the lesions involved muscle and/or subcutaneous tissue underneath areas of skin injuries except for one case (case 4), in which no skin lesions were seen. In all cases, the affected subcutaneous tissue had extensive, moderate-tosevere, foul-smelling, yellow, gelatinous edema, and hemorrhage, which frequently extended into the underlying musculature, separating muscle bundles (Fig. 1). The muscle of these areas was multifocally dark red with irregular pale areas, and was friable, soft, and dry, often with gas bubbles (Fig. 2). The lungs were diffusely congested and edematous, and had petechiae throughout the parenchyma and on the pleura. The heart had epicardial, myocardial, and subendocardial petechiae and ecchymoses that were most marked in the left and right ventricle, but were also observed in both atria. In addition, ascites, hydrothorax, and hydropericardium were observed in cases 1, 4, 6, and 8. Diffuse mucosal edema and subserosal petechiae were observed in the colon of cases 1, 2, 4, 5, and 8.

Microscopically, the lesions in skeletal muscle were similar in all animals. There was multifocal-to-coalescing necrosis of muscle fibers, characterized by a diffuse, dense, eosinophilic, and glassy appearance of the cytoplasm, with loss of cross-striations, fragmentation, vacuolation, hypercontraction bands, mineralization, karyorrhexis, and karyolysis (Figs. 2, 3). Multifocally, within the cytoplasm of the necrotic myofibers, there were moderate numbers of degenerate and viable neutrophils, and fewer macrophages (Fig. 4). The interstitium and fascia were expanded by moderate-to-severe hemorrhage, edema, fibrin, neutrophils, and fewer

^{*} Bacteria isolated from a muscle different from which C. sordellii was isolated.

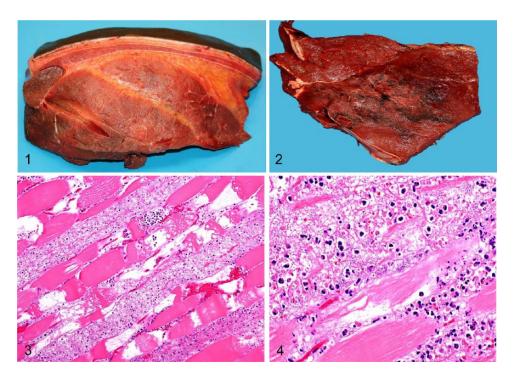

Figure 1–4. Skeletal muscle from horses with gas gangrene produced by *Clostridium sordellii*. **Figure 1.** Severe subcutaneous and interstitial edema. **Figure 2.** Focally extensive necrosis and hemorrhage. **Figure 3.** Coagulative necrosis, hemorrhage, edema, and neutrophil infiltration. H&E. **Figure 4.** Neutrophil infiltration within necrotic fibers, and large numbers of intralesional rods. H&E.

lymphocytes, plasma cells, and macrophages. The interstitium also had multifocal, large empty clear vacuoles with well-defined borders in cases 1–3 and 5–8, and large numbers of gram-positive rods, singly or in clusters (Fig. 5). These bacteria were $\sim 5-7 \,\mu\text{m} \times 0.8-1 \,\mu\text{m}$, with parallel borders and round ends, and many of them had central or subterminal spores (Fig. 5). Fibrinoid, necrosuppurative vasculitis was observed in areas of muscle necrosis in cases 1 and 6. The subcutaneous tissue overlying the areas of myonecrosis in all cases showed pronounced expansion with edema, hemorrhage, fibrin, neutrophils, lymphocytes, plasma cells, and macrophages. The deep dermis was distended by fibrin, edema, and hemorrhage; blood vessels had multifocal and perivascular neutrophil infiltrates. In addition, cases 3, 5, and 7 had mild, multifocal myocardial necrosis, characterized by swollen myofibers with hypercontraction bands, which were surrounded by a mild neutrophilic and lymphoplasmacytic infiltrate. Multifocal, mild-to-severe interstitial hemorrhage was seen in endocardium, myocardium, and epicardium. The kidneys of cases 1-6 were congested, with homogeneous eosinophilic protein casts in the lumen of renal tubules. Acute proximal tubular necrosis was observed in cases 1 and 3.

C. sordellii was isolated from muscle in all horses (Table 2). In addition, C. perfringens type A, Streptococcus spp., Enterococcus spp., Escherichia coli, and mixed aerobic and anaerobic flora were also isolated from affected muscle in cases 3–6 and 8. All 3 FFPE samples analyzed by PCR were

positive for *C. sordellii sdl* and *tcsL* genes, but negative for the *tcsH* gene.

FAT for *C. sordellii* was positive in 3 of the 4 cases tested; FAT was negative for *C. chauvoei*, *C. novyi*, and *C. septicum* in the 4 cases. Sections of skeletal muscle and subcutaneous tissue from 3 of the 4 cases tested by *C. sordellii* IHC were positive (Fig. 6). The positive-stained bacteria were in the same location and had similar morphology to those described for the Gram-stained sections. Positive control tissues stained positively with FAT, and no staining was observed in any of the negative controls.

Discussion

We established a diagnosis of gas gangrene by *C. sordellii* on the basis of clinical history, gross and microscopic findings, and detection of the microorganism by bacterial culture, IHC, FAT, and/or PCR. Although Gram stain and IHC were negative in 1 case, *C. sordellii* was isolated from that animal, which, coupled with the gross and microscopic lesions, confirmed the diagnosis. It is likely that the sections used for IHC and Gram stain in that case were prepared from an area with low or no bacterial load, which resulted in negative IHC and Gram stain. The isolation of *C. sordellii* in pure culture from muscle of 3 horses and the supportive gross and microscopic lesions suggest that this microorganism can act as a primary pathogen to produce gas gangrene in horses.

Sacco et al.

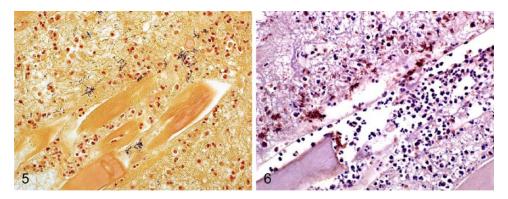

Figure 5, 6. Muscle from horses with gas gangrene produced by *Clostridium sordellii*. **Figure 5.** Clusters of gram-positive rods. Gram stain. **Figure 6.** *C. sordellii* stained by immunohistochemistry.

Although *C. perfringens* type A was isolated in only small numbers in 2 cases, it is possible that it acted synergistically with *C. sordellii* to produce gas gangrene. Other microorganisms that can produce similar lesions in horses (e.g., *C. septicum, C. novyi*, and *C. chauvoei*) were ruled out by culture and/or FAT.

Clostridial gas gangrene has been reported in horses previously. 4,18,23,25,27,33,34 However, *C. sordellii* has not been reported associated with gas gangrene in horses to our knowledge. In a previous report of 37 cases of gas gangrene, ²³ *C. perfringens* type A was isolated in purity in 25 cases, and in combination with other clostridia in 4 cases. Based on those results, the authors concluded that *C. perfringens* type A is the most common cause of gas gangrene in horses; *C. sordellii* was not isolated from any case. ²³

In a 2003 study, lesions consisted of severe necrotizing fasciitis and myositis in the region of the inciting wound, coupled with splenic, hepatic, renal, and/or myocardial necrosis.²³ In our cases, similar local and systemic lesions were observed, the latter suggesting that toxic shock syndrome also occurred. These lesions are similar to those described in cases of gas gangrene in several animal species.^{20,28}

C. sordellii has been associated with multiple histotoxic infections in a variety of animals, including omphalitis in foals, ²² gas gangrene in ruminants, ^{20,35} emphysematous abomasitis in lambs, ³⁶ and metritis in sheep. ⁶ This microorganism has also been blamed for sudden death syndrome in cattle ³⁸ and lions. ¹¹ Solid evidence for the role in the latter is, however, lacking. *C. sordellii* and its TcsL have also been suggested to be associated with equine atypical myopathy, ³¹ a condition also affecting skeletal muscle.

In humans, *C. sordellii* has been associated with fulminant necrotizing omphalitis in babies, ^{1,17,19} and endometritis and toxic shock syndrome in women. ²¹ The cause of death of humans with *C. sordellii* infection is thought to be septic shock, including disseminated intravascular coagulation. The toxins generated by the microorganism at the site of infection are thought to spread systemically, leading to septic shock. ¹³ The gross and microscopic findings described in the

8 horses of our study suggest that a similar mechanism of death occurred in these horses. In our study, a skin injury, either iatrogenic (injection) or accidental, was considered the portal of entry of the agent. This is consistent with most cases of gas gangerne reported previously in horses and other animal species. ^{24,25,27,33,34}

In humans, it is believed that 1 or 2 of the 2 main virulence factors of *C. sordellii* (TcsL and TcsH) are responsible for the main lesions and clinical signs observed in cases of gas gangrene. TcsL triggers apoptosis of endothelial cells, leading to vascular compromise, edema, and shock. The gene encoding TcsL was identified in the 3 cases available for PCR in our study, suggesting that this toxin might have been the main virulence factor responsible for these infections.

Acknowledgments

We thank J Beingesser for excellent technical assistance. SC Sacco was supported by the "Programa de Movilidad Académico-Científica (PROMAC 2018-2019)" of the National University of Litoral, Argentina. J Ortega was supported by "Ayudas a la movilidad investigadora CEU–Banco Santander", Spain.

Declaration of conflicting interests

The authors declare no potential conflicts of interest with respect to the research, authorship, and/or publication of this article.

Funding

This study was funded by the California Animal Health and Food Safety Laboratory, University of California–Davis.

ORCID iDs

Sofia C. Sacco Dhttps://orcid.org/0000-0003-0797-7968

Mauricio A. Navarro Dhttps://orcid.org/0000-0002-7744-8052

Francisco A. Uzal Dhttps://orcid.org/0000-0003-0681-1878

References

 Adamkiewicz TV, et al. Neonatal Clostridium sordellii toxic omphalitis. Pediatr Infect Dis J 1993;12:253–257.

- Allen SD, et al. Clostridium. In: Manual of Clinical Microbiology. 7th ed. Washington, DC: ASM Press, 1999:654–671.
- Bouvet P, et al. Foot infection by Clostridium sordellii: case report and review of 15 cases in France. J Clin Microbiol 2015;53(Suppl 4):S1423–1427.
- Bruehaus BA, et al. Clostridial muscle infections following intramuscular injections in the horse. J Equine Vet Sci 1983;3:42–46.
- 5. Choi YK, et al. *Clostridium perfringens* type A myonecrosis in a horse in Korea. J Vet Med Sci 2003;65:1245–1247.
- Clark S. Sudden death in periparturient sheep associated with Clostridium sordellii. Vet Rec 2003;153:340.
- Coloe PJ, et al. Clostridium fallax as a cause of gas edema disease in a horse. J Comp Pathol 1983;3:597–601.
- Cooper BJ, Valentine BA. Muscle and tendon. In: Maxie MG, ed. Jubb, Kennedy, and Palmer's Pathology of Domestic Animals. 6th ed. Vol. 1. St. Louis, MO: Elsevier, 2016:230–232.
- Couchman EC, et al. Clostridium sordellii genome analysis reveals plasmid localized toxin genes encoded within pathogenicity loci. BMC Genomics 2015;16:392.
- Cunniffe JG. Clostridium sordellii bacteraemia. J Infect 1996;33:127–129.
- 11. de la Fe C, et al. Sudden death associated with *Clostridium sordellii* in captive lions (*Panthera leo*). Vet Pathol 2006;43: 370–374.
- Elkbuli A, et al. Survival from *Clostridium* toxic shock syndrome: case report and review of the literature. Int J Surg Case Rep 2018;50:64–67.
- Gray SF, Dieudonne BE. Clostridium sordellii causing malignant edema in a trauma patient: a case report and review of literature. Pan Afr Med J 2018;30:118.
- 14. Hagemoser WA, et al. *Clostridium chauvoei* infection in a horse. J Am Vet Med Assoc 1980;176:631–633.
- Jeanes LV, et al. Clostridial myonecrosis in horses. Compend Contin Educ Pract Vet 2001;23:577.
- 16. Kimura AC, et al. Outbreak of necrotizing fasciitis due to *Clostridium sordellii* among blacktar heroin users. Clin Infect Dis 2004;38:87–91.
- Kosloske AM, Bartow SA. Debridement of periumbilical necrotizing fasciitis: importance of excision of the umbilical vessels and urachal remnant. J Pediatr Surg 1991;26:808–810.
- MacKay RJ, et al. Clostridium perfringens associated with a focal abscess in a horse. J Am Vet Med Assoc 1979;175:71–72.
- Mason WH, et al. Omphalitis in the newborn infant. Pediatr Infect Dis J 1989;8:521–525.
- Morris WE, et al. Malignant oedema associated with bloodsampling in sheep. Aust Vet J 2002;5:280–281.
- Murray S, Wooltorton E. Septic shock after medical abortions with mifepristone (Mifeprex, RU 486) and misoprostol. CMAJ 2005;173:485.

- 22. Ortega J, et al. Infection of internal umbilical remnant in foals by *Clostridium sordellii*. Vet Pathol 2007;44:269–275.
- 23. Peek SF, et al. Clostridial myonecrosis in horses (37 cases 1985–2000). Equine Vet J 2003;35:86–92.
- Perdrizet JA, et al. Successful management of malignant edema caused by *Clostridium septicum* in a horse. Cornell Vet 1987;77:328–338.
- Pfisterer BR, et al. Pathology in practice. J Am Vet Med Assoc 2019:254:681–683.
- Quinn PJ, et al. Clostridium species. In: Veterinary Microbiology and Microbial Diseases. 2nd ed. West Sussex, UK: Wiley-Blackwell, 2011:241.
- Rebhun WC, et al. Malignant edema in horses. J Am Vet Med Assoc 1985;187:732–736.
- Silva ROS, et al. Gas gangrene (malignant edema). In: Uzal FA, et al., eds. Clostridial Disease of Animals. Ames, IA: Wiley, 2016:243–254.
- Songer G, Post K. The genus *Clostridium*. In: Veterinary Microbiology. Bacterial and Fungal Agents of Animal Diseases. St. Louis, MO: Saunders Elsevier, 2005:268.
- Tsokos M, et al. Pathology of fatal traumatic and nontraumatic clostridial gas gangrene: a histopathological, immunohistochemical, and ultrastructural study of six autopsy cases. Int J Legal Med 2008;22:35–41.
- Unger-Torroledo L, et al. Lethal toxin of *Clostridium sor-dellii* is associated with fatal equine atypical myopathy. Vet Microbiol 2010;144:487–492.
- Uzal FA, et al. Animal models to study the pathogenesis of human and animal *Clostridium perfringens* infections. Vet Microbiol 2015;179:23–33.
- 33. Valberg SJ, McKinnon AO. Clostridial cellulitis in the horse: a report of five cases. Can Vet J 1984;25:67–71.
- Van Heerden J, Batha WS. Clostridial myositis in a horse. J S Afr Med Assoc 1982;53:211.
- 35. Vannelli SA, et al. *Clostridium sordellii* asociado a un caso de gangrene gaseosa ovina [*Clostridium sordellii* associated to a case of ovine gas gangrene]. Vet Arg 1996;12:420–422. Spanish.
- Vatn S, et al. Sarcina-like bacteria, Clostridium fallax and Clostridium sordellii in lambs with abomasal bloat, haemorrhage and ulcers. J Comp Pathol 2000;122:193–200.
- Vengust M, et al. Preliminary evidence for dormant clostridial spores in equine skeletal muscle. Equine Vet J 2003;35: 514–516.
- 38. Williams BM. Clostridial myositis in cattle: bacteriology and gross pathology. Vet Rec 1977;100(Suppl 5):S90–91.
- 39. Zane S, Guarner J. Gynecologic clostridial toxic shock in women of reproductive age. Curr Infect Dis Rep 2011;13: 561–570.