

UCLA

UCLA Previously Published Works

Title

Intrauterine Candida albicans infection elicits severe inflammation in fetal sheep.

Permalink

<https://escholarship.org/uc/item/8h6594m1>

Journal

Pediatric research, 75(6)

ISSN

0031-3998

Authors

Payne, Matthew S
Kemp, Matthew W
Kallapur, Suhas G
et al.

Publication Date

2014-06-01

DOI

10.1038/pr.2014.35

Peer reviewed



Published in final edited form as:

Pediatr Res. 2014 June ; 75(6): 716–722. doi:10.1038/pr.2014.35.

Intrauterine *Candida albicans* infection elicits severe inflammation in fetal sheep

Matthew S. Payne^{1,‡}, Matthew W. Kemp^{1,‡,Ω}, Suhas G. Kallapur^{1,2}, Paranthaman Senthamarai Kannan², Masatoshi Saito^{1,3}, Yuichiro Miura^{1,3}, John P. Newnham¹, Sarah Stock^{1,5}, Demelza J. Ireland¹, Boris W. Kramer^{1,4}, and Alan H. Jobe^{1,2}

¹School of Women's and Infants' Health, The University of Western Australia, Perth, Western Australia ²Division of Pulmonary Biology, Cincinnati Children's Hospital Medical Centre, University of Cincinnati School of Medicine Cincinnati, Ohio USA ³Division of Perinatal Medicine, Tohoku University Hospital, Sendai, Japan ⁴Department of Paediatrics, School of Oncology and Developmental Biology, Maastricht University Medical Center, Maastricht, the Netherlands ⁵MRC Centre for Reproductive Health Queen's Medical Research Institute University of Edinburgh Edinburgh, UK

Abstract

Background—Preventing preterm birth and subsequent adverse neonatal sequelae is among the greatest clinical challenges of our time. Recent studies suggest a role for *Candida* spp. in preterm birth and fetal injury, as a result of their colonization of either the vagina and/or the amniotic cavity. We hypothesised that intraamniotic *C. albicans* would cause a vigorous, acute fetal inflammatory response.

Methods—Sheep carrying singleton pregnancies received single intraamniotic (IA) injections of either saline (control) or 10^7 CFU *C. albicans* 1 or 2 d prior to surgical delivery and euthanasia at 124 ± 2 d gestation.

Results—Colonization of the amniotic cavity by *C. albicans* resulted in a modest inflammatory response at 1 d and florid inflammation at 2 d, characterised by fetal thrombocytopenia, lymphopenia and significant increases of inflammatory cytokines/chemokines in the fetal membranes skin, lung and the amniotic fluid.

Conclusion—Acute colonization of the amniotic cavity by *C. albicans* causes severe intrauterine inflammation and fetal injury. *C. albicans* is a potent fetal pathogen which can contribute to adverse pregnancy outcomes.

Users may view, print, copy, and download text and data-mine the content in such documents, for the purposes of academic research, subject always to the full Conditions of use: http://www.nature.com/authors/editorial_policies/license.html#terms

^ΩCORRESPONDING AUTHOR: Matthew W. Kemp Ph.D., School of Women's and Infants' Health, The University of Western Australia, Perth, Western Australia 6009., Phone: 61-8-6488-7970, Fax: 61-8-6488-7971, matthew.kemp@uwa.edu.au.

[‡]Authors MSP and MWK contributed equally to this study.

Reprints will not be available.

CONFLICT OF INTEREST STATEMENT: None declared.

Findings were presented at the 65th Annual Meeting, Society for Gynaecologic Investigation, Orlando, FL, March 18–21, 2013 and the Pediatric Academic Societies Annual Meeting, Washington D.C., May 4–7, 2013.

Introduction

Preterm birth remains a leading cause of neonatal mortality and morbidity worldwide. Although the causes of preterm birth are multi-factorial, infection of the amniotic cavity and subsequent intrauterine inflammation are both strongly associated with preterm delivery and adverse neonatal outcomes (including respiratory, gastrointestinal and neurological injuries), most notably in deliveries occurring at <32 weeks completed gestation^{1–3}. Culture and molecular-based analyses have identified bacterial genera including *Ureaplasma*, *Fusobacterium*, *Streptococcus*, *Bacteroides* and *Gardnerella* spp. as the microorganisms most commonly isolated from preterm deliveries^{1,4,5}. Recent studies suggest that many of the intrauterine infections associated with preterm labour are polymicrobial in nature^{5,6}.

Historically, the role of *Candida* spp. in preterm birth and neonatal injury has been somewhat unclear. However, recent molecular data suggest that *Candida albicans* may colonise the amniotic cavity more frequently than initially suggested by culture-based analyses, and cases of congenital candidiasis have been reported in the literature^{7–12}. Rode and colleagues have suggested a possible association between serial amniocenteses and candida chorioamnionitis¹³. More recently, Bean *et al.* published the resolution of two cases of intraamniotic *Candida albicans* infection with maternal and intraamniotic fluconazole. Key conclusions of this case report were that intraamniotic *Candida albicans* infection has devastating implications for the fetus and that prompt diagnosis and treatment of infection is essential for pregnancy wellbeing¹⁴.

Candida spp., (most commonly *C. albicans*) are believed to asymptomatically colonise the vagina of 20% of healthy women (more frequently during pregnancy), and invasive candidiasis can be a primary cause of death and neurological injury in extremely low birth-weight infants (<1000 g)^{5,15–17}. Although a causal association for bacterial infection in early preterm labour is well established, the role of *Candida* spp. in uterine infection and preterm delivery is more controversial^{5,16}. A large multi-centre study of pregnancy outcomes and *Candida* spp. colonization in 13,914 women concluded that colonization with *Candida* spp. was not associated with low birth weight or preterm delivery¹⁸. In direct contrast, a retrospective study of 38,151 infants, identified a 34–64% reduction in preterm birth in a subset (8.1%) born to mothers that received Clotrimazole (anti-*Candida* spp.) treatment during pregnancy¹⁹. In addition, more recent smaller intervention studies reported either a significant reduction or a trend to reduction in preterm birth in groups receiving treatment for asymptomatic vaginal candidiasis^{16,20}. Of particular interest is research suggesting an apparent association between indwelling contraceptives and cervical cerclage with *Candida* spp. infection of the amniotic cavity⁵.

We have previously utilised pregnant sheep to investigate the effects of *E.coli* lipopolysaccharides (LPS)²¹, antenatal corticosteroids²², interleukin (IL)-1²³ and live *Ureaplasma* spp.²⁴ on the fetal lung²⁵, gut²⁶ and skin²⁷ and modulation of the fetal immune system²⁸. In light of emerging clinical data, animal studies are now needed to clarify the impact of acute intraamniotic *C. albicans* infection. To that end, we tested the pathogenicity of acute intrauterine *C. albicans* infection in a sheep model of human

pregnancy. We hypothesised that intraamniotic *C. albicans* would cause a vigorous, acute fetal inflammatory response.

Materials and Methods

Animals

All procedures involving animals were performed at The University of Western Australia (Perth, Western Australia) following review and approval by the animal care and use committees of The University of Western Australia and Cincinnati Children's Hospital (Cincinnati, OH.). Twenty nine date-mated Australian merino ewes with singleton pregnancies were randomised to receive either: **i**) a single ultrasound-guided intraamniotic injection of 2 mL saline (n=13); or **ii**) a single ultrasound-guided intraamniotic injection of 10^7 CFU *C. albicans* (Western Australian clinical isolate) in 2 mL saline with delivery after 1 d (1 d Candida group; n=8) or 2 d (2 d Candida group; n=8). Successful placement of intraamniotic injections were confirmed with electrolyte (Cl^-) analysis of amniotic fluid using a Siemens Rapidlab 1265 Analyser (Siemens, Munich, Germany). No fetal losses occurred in the 1 d Candida, 2 d Candida or Saline control groups.

Fetuses were surgically delivered at 124 ± 2 d GA, and euthanized with intravenous pentobarbitone (100 mg/kg). Fetal lung fluid and tissues for protein and mRNA expression analyses were collected at autopsy and snap frozen in liquid nitrogen. To eliminate a potential sampling bias, fetal skin was selectively collected from the fetal groins. A minimum of five, randomly selected animals were analysed from each group. Fetal lung tissues for histological analysis were inflation fixed in 10% neutral buffered formalin for 24 h before paraffin embedding. Fetal skin tissues for histological analysis were cryopreserved in OCT.

Candida albicans culture for intraamniotic injection

A single Western Australian clinical isolate of *C. albicans* was cultured on Difco Sabaraud-Dextrose agar (Becton Dickinson & Co., Franklin Lakes, NJ.) at 37°C for 48 h and single colonies were inoculated into sterile $1 \times$ phosphate buffered saline (Sigma-Aldrich, St. Louis, MO.). *C. albicans* colony morphology was confirmed by growth on Brilliance Candida Agar (Oxoid). Inoculums were quantified using a plate dilution series as per standard microbiological methods and recorded as CFU/mL. Quantified inoculums (10^7 CFU in 2 mL $1 \times$ phosphate buffered saline) were stored at -80°C prior to use.

Nucleic acid extraction

To develop a standard curve for quantitation of *C. albicans* in fetal tissues, total RNA was extracted from 250 μL of *C. albicans* (the same Western Australian clinical isolate used *in vivo* in this study) using the Versant Sample Preparation kit 1.0 (Siemens, Munich, Germany) on a Kingfisher automated extraction platform (Thermo Scientific, Rockford, IL.) as per manufacturer's instructions. Total RNA was extracted from liquid nitrogen-homogenised fetal tissues using TRIzol as previously reported²¹. Extracted RNA was treated with Turbo-DNase (Life Technologies, Carlsbad, CA.) to remove any residual DNA and

subsequently quantified on a Qubit fluorometer (Life Technologies) using a broad-range RNA quantitation kit. RNA yields from fetal tissues were normalised to 100 ng/ μ L.

Candida albicans detection/quantitation

RNA extracted from fetal lung, skin, chorioamnion and spleen was screened using a real-time PCR assay targeting the RNase P RNA gene of *C. albicans*²⁹. RNA-based reactions were performed using an EXPRESS One-Step SuperScript qRT-PCR Kit (Life Technologies) with 0.5 μ M each primer, 0.2 μ M probe, 400 ng template RNA and water to a final volume of 20 μ L. To enable quantitation of *C. albicans* within each sample, a standard curve of pure *C. albicans* (study isolate) RNA was included in each assay at a final concentration of 40, 4 and 0.4 ng per 20 μ L reaction. Reaction cycling conditions were as follows: 15 min reverse transcription at 50°C and an initial denaturation at 95°C for 20 s, followed by 40 cycles of 95°C for 3 s and 60°C for 30 s. All reactions were performed in 96 well plates on a ViiA7 real-time PCR thermocycler (Life Technologies). The presence of viable *C. albicans* in amniotic fluid samples was determined using a Sabaraud-Dextrose agar plate dilution series as described above. Three single colonies from positive plates were subsequently inoculated onto Candida Brilliance agar (Oxoid, Basingstoke, UK) for confirmation of isolate identification.

Relative quantification of mRNA expression

Ovine-specific PCR primers and hydrolysis probes for IL-1 β , IL-6, IL-8, TNF- α , MCP-1 and MCP-2 (Life Technologies) were used to perform quantitative PCR reactions on RNA from fetal lung, skin, and chorioamnion tissue. Reactions were performed using an EXPRESS One-Step SuperScript qRT-PCR Kit (Life Technologies) with 400 ng template RNA in a total volume of 20 μ L. Reaction cycling conditions were as described above. Cq values were normalised to 18s rRNA and expressed as fold changes relative to pooled control values. Reaction efficiencies were within limits proposed in the MIQE guidelines³⁰.

Enzyme-linked immunosorbent assays

Quantification of IL-1 β and IL-8 protein concentrations in AF was performed as previously described³¹. AF samples were diluted 1:5 in assay buffer. Quantification of IL-6 protein concentration in ovine AF was performed using an identical protocol with the following modifications: Plate wells were coated overnight at 4°C with 5 μ g/mL capture antibody (MCA1659; ABD Serotech, Kidlington, UK). Recombinant sheep IL-6 protein standards (Protein Express, Cincinnati, OH.) and AF samples, diluted 1:2 in assay buffer, were incubated overnight at 4°C. The detection antibody (AHP424; ABD Serotech) was diluted 1:750 in assay buffer. All samples and standards were assayed in duplicate. Cortisol measurements were performed with a Cortisol EIA kit (Oxford Biomedical Research, Rochester Hills, MI.) on 1:10 diluted fetal arterial cord blood plasma according to the manufacturer's instructions.

Haematology

Complete blood counts (CBC) and differential analyses were performed with an automated Coulter counter customised for sheep blood.

Histology

5 µm-thick sections from formalin fixed lung (right upper lobe) tissues embedded in paraffin blocks or 10 µm-thick sections from cryopreserved skin tissues embedded in OCT were stained with haematoxylin and eosin. For lung tissues, five random fields were scored for inflammatory cell infiltration and airway consolidation as follows: 0: Normal; 1: Airway inflammatory cells, no consolidation; 2: Airway inflammatory cells + microconsolidation foci (1–2/5 Low Power Field); 3: Airway inflammatory cells + microconsolidation foci (3–5/5 Low Power Field); and 4: Extensive airway inflammatory cells and consolidation. Immunohistochemical staining of fetal lung for CD3 (A0452, Dako, Glostrup, Denmark, working concentration 1:100) and *C. albicans* (B65411R, Meridian Life Science, Inc. Memphis, TN., working concentration 1:50) was performed as previously published³². CD3 counts in fetal lung were obtained by counting positively stained cells in five randomly selected, non-overlapping fields at 20 × objective magnification.

Statistical analyses

All values are expressed as mean ± standard deviation (SD). All analyses were performed using IBM SPSS Statistics for Windows, software version 20.0 (IBM Corp. Armonk, NY.). Data were assessed for normality with Shapiro-Wilk tests and histograms. Parametric data were screened for outliers with Dixon's Q-parameter and differences tested for significance with one-way ANOVA employing an α -value of 0.05. Multiple post-hoc comparisons were performed using Tukey's test. Apparent differences in non-parametric data were tested for significance with Kruskal-Wallis one-way ANOVA employing an α -value of 0.05. Multiple post-hoc comparisons were performed using Rank Sum Tests with an α -value corrected for n multiple comparisons.

Results

Intrauterine infection with 10^7 CFU *C. albicans* resulted in florid intrauterine inflammation at 2 d post-infection. Limited histological changes in skin and lung, and relatively modest increases in cytokine/chemokine expression were detected in fetal tissues collected 1 d post-infection.

Detection of viable *Candida albicans*

Amniotic fluid from all 1 d and 2 d *C. albicans* exposed animals but none of the controls were positive for viable *C. albicans* growth (data not shown). qPCR analysis demonstrated increased *C. albicans* RNA in fetal lung (3.8 ± 3 ng), chorioamnion (78 ± 32 ng) and skin (50 ± 48 ng) taken from animals exposed to *C. albicans* for 2 d, relative to fetal lung (0.2 ng ± 0.1 ng), chorioamnion (14 ± 10 ng) and skin (6.0 ± 5.0 ng) exposed to *C. albicans* for 1 d (Figure 1a). The highest levels of *C. albicans* RNA were detected in chorioamnion tissue after a 2 d exposure ($p < 0.010$ vs. 2 d fetal lung). No *C. albicans* RNA was detected in the fetal spleen after either 1 d or 2 d *C. albicans* exposure or in any saline control animal.

Cytokine/chemokine protein concentration in fetal plasma, amniotic fluid and fetal lung fluid

No changes in IL-1 β , IL-6 or IL-8 protein concentration were detected in fetal plasma from animals exposed to *C. albicans* for either 1 d or 2 d, relative to control (data not shown). Analysis of IL-1 β , IL-6 and IL-8 protein concentrations in the AF demonstrated significant increases in the concentration of: **i**) IL-1 β in 2 d *C. albicans* exposed animals relative to 1 d *C. albicans* exposed animals ($p=0.001$) and control ($p=0.002$); and **ii**) IL-8 in 2 d *C. albicans* exposed animals relative to 1 d *C. albicans* exposed animals ($p=0.044$) and control ($p=0.046$). No change in IL-6 concentration was detected (Figure 1b). Analysis of IL-1 β , IL-6 and IL-8 protein concentration in fetal lung fluid demonstrated significant increases in the concentration of: **i**) IL-1 β in 2 d *C. albicans* exposed animals relative to control (680 ± 900 pg/mL vs. 157 ± 10 pg/mL; $p=0.048$); and **ii**) IL-8 in 2 d *C. albicans* exposed animals, relative to control (20 ± 18.5 ng/mL vs. 1.4 ± 2.0 ng/mL $p=0.002$). No change in fetal lung fluid IL-6 concentration was detected (data not shown).

Elevated circulating fetal cortisol

Concentrations of cortisol in fetal arterial plasma demonstrated variable, but significant increases in concentration at 2 d post-infection relative to 1 d post-infection ($p=0.007$) and control ($p=0.002$) (Figure 2).

Haematological analyses

Complete/differential fetal blood counts demonstrated marked thrombocytopenia and leukopenia after 2 d intrauterine *C. albicans* infection (Table 1); circulating platelets ($p=0.026$) and white blood cells ($p=0.006$) were significantly reduced relative to control. Lymphocytes at 2 d post-infection were significantly reduced relative to counts at 1 d post-infection ($p=0.015$) and an apparent reduction relative to control counts closely approached significance ($p=0.08$).

Elevated cytokine/chemokine mRNA expression in the fetal lung, skin and membranes

Analysis of cytokine/chemokine expression in the fetal lung, skin and membranes identified a pattern of significant mRNA up-regulation at 2 d post-*C. albicans* infection, relative to both control and 1 d post-*C. albicans* infection tissues. Significant increases in IL-1 β ($p=0.007$), IL-6 ($p=0.007$), IL-8 ($p=0.010$), TNF- α ($p=0.003$) and MCP-1 ($p=0.003$) mRNA expression were identified in the fetal lung at 2 d post-infection, relative to control (Figure 3a). In the fetal skin, significant mRNA increases were observed in the expression of IL-6 at 2 d ($p=0.004$), TNF- α at 2 d ($p=0.019$), IL-8 at 1 d ($p=0.000$) and 2 d ($p=0.000$), and MCP-2 at 1 d ($p=0.031$) and 2 d ($p=0.000$) post-*C. albicans* infection, relative to control (Figure 3b). In fetal membranes, a significant increase was only observed in IL-8 mRNA expression ($p=0.020$) at 2 d post-*C. albicans* infection, relative to control (Figure 3c).

Histological analysis of the fetal lung and skin

Seven of eight fetal lung samples from the 2 d *Candida* group assessed for inflammation and consolidation were graded 2 ($n=4$) or 3 ($n=3$) (Figure 4a), consistent with robust inflammation of the fetal lung. A marked increase in *C. albicans* staining intensity and

distribution was apparent in lung tissues taken from 2 d *C. albicans*-exposed animals, relative to 1 d *C. albicans*-exposed and saline control animals (Figure 4a insert). CD3-positive cells were significantly increased (33.0 ± 8.0 vs. 12.0 ± 4.0 cells/low power field, $p=0.006$) in the fetal lung of animals exposed to *C. albicans* for 2 d, relative to control (Figure 4b). Haematoxylin and eosin staining of transverse fetal skin sections demonstrated numerous foci of basophilic infiltration of the *stratum corneum* at 2 d post-infection (Figure 5a). Immunofluorescent analysis of IL-8 expression in the fetal skin demonstrated distinct increases in signal intensity and distribution in 1 d and 2 d *C. albicans* exposed tissues, relative to control (Figure 5b).

Discussion

Comparatively little animal data are available to describe the inflammatory response to acute *C. albicans* colonization of the amniotic cavity^{33–35}. We present novel data demonstrating: **i)** the colonization of the amniotic environment by *C. albicans* following intra-amniotic infection; and **ii)** that intrauterine infection with *C. albicans* rapidly progresses to an active infection involving multiple fetal surfaces yielding florid intrauterine inflammation and depletion of circulating fetal immunocytes and platelets. These findings add weight to recent clinical reports concluding that the prompt diagnosis and treatment of intraamniotic *C. albicans* infection is critical to pregnancy wellbeing¹⁴.

Infection of the amniotic cavity with *C. albicans* was characterised by a quasi-latent period of at least 1 d post-infection. Although significant increases in IL-6, IL-8 and MCP-2 mRNA transcript expression were identified in the fetal skin and IL-8 protein concentration in the AF at 1 d post-infection, no changes were identified in lung or chorioamnion mRNA expression, fetal arterial plasma cortisol levels or fetal white blood cell counts. At 2 d post-infection, significant increases in mRNA expression were detected in the fetal skin and lung, with a limited (IL-8 only) response detected in the chorioamnion.

Cytokine/chemokine mRNA expression in the fetal skin and lung, and cytokine protein concentrations in the fetal lung fluid correlated with increased *C. albicans* RNA levels at 2 d. Interestingly, the vigorous inflammatory response identified in the fetal lung in the 2d post-infection group was disproportionate to the comparatively low level of *C. albicans* RNA detected. Conversely, the inflammatory response detected in the chorioamnion was comparatively mild (given the high levels of *C. albicans* RNA isolated from this tissue) at both 1 d and 2 d. These data suggest a differential sensitivity between tissues (lung, skin and chorioamnion) to inflammatory stimulation by *C. albicans*. Surprisingly, no *C. albicans* RNA was detected in the fetal spleen in either the 1 d or 2 d post-infection groups. Although we did not extensively culture from aseptically harvested fetal organs, these molecular data indicate that *C. albicans* does not gain access to the fetal circulation by 2 d despite significant colonization of the fetal lung and skin. This observation also suggests that the systemic changes (alterations in leukocyte counts and fetal arterial plasma) identified in this study are due to inflammatory signalling derived from amniotic fluid-exposed skin/amnion and lung. Using chronically instrumented preterm lambs, we have previously demonstrated the importance of the fetal lung to acute systemic inflammation³². Those findings are supported by data in the present study, which also suggest that fetal lung inflammation is a

key mediator of a systemic fetal response. Additionally, our data also suggest that inflammation of the fetal skin/chorioamnion, in the absence of fetal lung inflammation, is sufficient to increase cytokine (IL-8) concentrations in the AF. Although not investigated in the present study, it would be of great interest to assess the inflammatory and structural changes deriving from colonization of the fourth AF-exposed fetal surface, the gastro-intestinal tract, by *C. albicans*.

Our data also contrast with earlier LPS-based studies in this model, wherein intraamniotic injection of 10 mg LPS resulted in broad increases in mRNA expression in both the fetal lung and chorioamnion at 1 d post-injection³⁶. The isolation of fetal inflammatory response to the skin at 1 d post *C. albicans* infection may derive from the complete exposure of the fetal skin to the AF and *C. albicans*' preference this epithelial surface³⁷. It may also reflect a temporal difference in inflammatory response between skin and chorioamnion in the sheep. Interestingly, the magnitude and scope of inflammatory response elicited by 2 d infection with *C. albicans* was much greater than that identified in previous studies in fetal sheep involving *E. coli* lipopolysaccharides or *Ureaplasma* spp. over a similar time frame^{27,38,39}.

The marked increase in fetal cortisol identified in the 2 d post-infection group is consistent with a robust fetal inflammatory response⁴⁰ and is similar in relative size to that demonstrated by Challis and colleagues in chronically catheterised fetal sheep immediately prior to parturition⁴¹; chorioamnionitis and elevated levels of IL-1 β and IL-6 have also been demonstrated to increase fetal cortisol production, inducing fetal lung maturation and reduced birth weight^{40,42}.

Thrombocytopenia is a salient feature of congenital and neonatal candidiasis^{43,44}; an especially striking feature of 2 d *C. albicans* infection in the present study was a marked reduction in fetal platelets. In contrast to our 2 d findings, however, congenital candidiasis is associated with a marked increase in total white blood cells^{8,9,45}. This difference may relate to species or gestation-dependent responses to *C. albicans* infection or be a function of the acute (2 d) nature of our experimental model.

Limitations of this study include the acute time frame over which the impact of *C. albicans* infection was assessed and that the infection was established by intraamniotic injection as opposed to ascending vaginal infection and penetration of the fetal membranes, the hypothesised route of the majority of intrauterine infection in humans². Further studies, potentially employing a low-titre inoculum and sub-chorionic infection to mimic ascending infection via a focal breach in the fetal membranes⁴⁶, are warranted to advance our understanding of the pathogenic role played by *C. albicans* in pregnancy.

Conclusions

An increasing number of clinical studies now suggest a role for *Candida* spp. in preterm birth and fetal injury. Our data support the recently published findings of Bean and colleagues¹⁴ and further suggest a likely role for *C. albicans* in preterm birth and chorioamnionitis. Importantly, our data demonstrate that an untreated acute infection of the

amniotic cavity with *C. albicans* can cause a devastating, florid fetal inflammatory response that is consistent with adverse neonatal outcomes. Additional animal and clinical studies are warranted to further assess the role of *Candida* spp. in preterm birth and fetal injury, the potential benefits of *Candida* spp. screening and the best means of administering prophylaxis and treatment in pregnancy.

Acknowledgments

STATEMENT OF FINANCIAL SUPPORT: This work was supported by NIH grant HD 57869 to SK and by grants from the Women and Infants Research Foundation (Western Australia) and the Financial Markets Foundation for Children (Australia) to MWK.

The authors wish to thank: Pietro Presicce and Manuel Alvarez Jr. for expert technical assistance; Icon Agriculture (Darkan, Western Australia) for their expertise in date-critical animal breeding and Siemens Australia for the generous donation of Rapidlab 1265 reagents and consumables.

References

1. Agrawal V, Hirsch E. Intrauterine infection and preterm labor. *Seminars in Fetal and Neonatal Medicine*. 2012; 17:12–9. [PubMed: 21944863]
2. Goldenberg RL, Culhane JF, Iams JD, Romero R. Epidemiology and causes of preterm birth. *Lancet*. 2008; 371:75–84. [PubMed: 18177778]
3. Romero R, Espinoza J, Kusanovic JP, et al. The preterm parturition syndrome. *BJOG: An International Journal of Obstetrics and Gynaecology*. 2006; 113:17–42. [PubMed: 17206962]
4. Bastek JA, Gomez LM, Elovitz MA. The role of inflammation and infection in preterm birth. *Clinics in Perinatology*. 2011; 38:385–406. [PubMed: 21890015]
5. DiGiulio DB. Diversity of microbes in amniotic fluid. *Seminars in Fetal and Neonatal Medicine*. 2012; 17:2–11. [PubMed: 22137615]
6. Jones HE, Harris KA, Azizia M, et al. Differing prevalence and diversity of bacterial species in fetal membranes from very preterm and term labor. *PLoS ONE*. 2009; 4:1–9.
7. DiGiulio DB, Romero R, Kusanovic JP, et al. Prevalence and Diversity of Microbes in the Amniotic Fluid, the Fetal Inflammatory Response, and Pregnancy Outcome in Women with Preterm Pre-Labor Rupture of Membranes. *American Journal of Reproductive Immunology*. 2010; 64:38–57. [PubMed: 20331587]
8. Darmstadt GL, Dinulos JG, Miller Z. Congenital cutaneous candidiasis: Clinical presentation, pathogenesis, and management guidelines. *Pediatrics*. 2000; 105:438–44. [PubMed: 10654973]
9. Gonçalves-Ferri WA, Sato DA, Ramalho FS, De Carvalho Panzeri Carlotti AP, Duarte G, Mussi-Pinhata MM. Congenital systemic candidiasis without skin lesions presenting as septic shock in a late preterm infant. *Journal of Pediatric Infectious Diseases*. 2012; 7:131–4.
10. Tiraboschi ICN, Niveyro C, Mandarano AM, et al. Congenital candidiasis: Confirmation of mother-neonate transmission using molecular analysis techniques. *Medical Mycology*. 2010; 48:177–81. [PubMed: 19306215]
11. Van Winter JT, Ney JA, Ogburn PL Jr, Johnson RV. Preterm labor and congenital candidiasis: A case report. *Journal of Reproductive Medicine for the Obstetrician and Gynecologist*. 1994; 39:987–90. [PubMed: 7884760]
12. DiGiulio DB, Romero R, Amogan HP, et al. Microbial prevalence, diversity and abundance in amniotic fluid during preterm labor: A molecular and culture-based investigation. *PLoS ONE*. 2008;3.
13. Rode ME, Morgan MA, Ruchelli E, Forouzan I. *Candida* chorioamnionitis after serial therapeutic amniocenteses: A possible association. *Journal of Perinatology*. 2000; 20:335–7. [PubMed: 10920796]
14. Bean LM, Jackson JR, Dobak WJ, Beiswenger TR, Thorp JA. Intra-amniotic fluconazole therapy for *Candida albicans* intra-amniotic infection. *Obstetrics and Gynecology*. 2013; 121:452–4. [PubMed: 23344406]

15. Mendling W, Brasch J. Guideline vulvovaginal candidosis (2010) of the german society for gynecology and obstetrics, the working group for infections and infectimmunology in gynecology and obstetrics, the german society of dermatology, the board of german dermatologists and the german speaking mycological society. *Mycoses*. 2012; 55:1–13. [PubMed: 22519657]
16. Roberts CL, Rickard K, Kotsiou G, Morris JM. Treatment of asymptomatic vaginal candidiasis in pregnancy to prevent preterm birth: An open-label pilot randomized controlled trial. *BMC Pregnancy and Childbirth*. 2011;11. [PubMed: 21276263]
17. Sobel JD. Vulvovaginal candidosis. *Lancet*. 2007; 369:1961–71. [PubMed: 17560449]
18. Cotch MF, Hillier SL, Gibbs RS, et al. Epidemiology and outcomes associated with moderate to heavy *Candida* colonization during pregnancy. *American Journal of Obstetrics and Gynecology*. 1998; 178:374–80. [PubMed: 9500502]
19. Czeizel AE, Fladung B, Vargha P. Preterm birth reduction after clotrimazole treatment during pregnancy. *Eur J Obstet Gynecol Reprod Biol*. 2004; 116:157–63. [PubMed: 15358456]
20. Kiss H, Petricevic L, Husslein P. Prospective randomised controlled trial of an infection screening programme to reduce the rate of preterm delivery. *British Medical Journal*. 2004; 329:371–4. [PubMed: 15294856]
21. Snyder CC, Wolfe KB, Gisslen T, et al. Modulation of lipopolysaccharide-induced chorioamnionitis by *Ureaplasma parvum* in sheep. *American Journal of Obstetrics and Gynecology*. 2013; 208:399.e1–e8. [PubMed: 23410690]
22. Moss TJ, Nitsos I, Knox CL, et al. *Ureaplasma* colonization of amniotic fluid and efficacy of antenatal corticosteroids for preterm lung maturation in sheep. *Am J Obstet Gynecol*. 2009; 200:96.e1–6. [PubMed: 19121661]
23. Kallapur SG, Nitsos I, Moss TJM, et al. IL-1 mediates pulmonary and systemic inflammatory responses to chorioamnionitis induced by lipopolysaccharide. *American Journal of Respiratory and Critical Care Medicine*. 2009; 179:955–61. [PubMed: 19234101]
24. Moss TJM, Knox CL, Kallapur SG, et al. Experimental amniotic fluid infection in sheep: Effects of *Ureaplasma parvum* serovars 3 and 6 on preterm or term fetal sheep. *American Journal of Obstetrics and Gynecology*. 2008; 198:122.e1–e8. [PubMed: 18166324]
25. Moss TJ, Nitsos I, Ikegami M, Jobe AH, Newnham JP. Experimental intrauterine *Ureaplasma* infection in sheep. *Am J Obstet Gynecol*. 2005; 192:1179–86. [PubMed: 15846199]
26. Wolfs TGAM, Kallapur SG, Knox CL, et al. Antenatal *ureaplasma* infection impairs development of the fetal ovine gut in an IL-1-dependent manner. *Mucosal Immunology*. 2013; 6:547–56. [PubMed: 23149664]
27. Kemp MW, Saito M, Kallapur SG, et al. Inflammation of the fetal ovine skin following in utero exposure to *Ureaplasma parvum*. *Reproductive Sciences*. 2011; 18:1128–37. [PubMed: 22031190]
28. Kallapur SG, Kramer BW, Knox CL, et al. Chronic fetal exposure to *Ureaplasma parvum* suppresses innate immune responses in sheep. *J Immunol*. 2011; 187:2688–95. [PubMed: 21784974]
29. Innings A, Ullberg M, Johansson A, et al. Multiplex real-time PCR targeting the RNase P RNA gene for detection and identification of *Candida* species in blood. *J Clin Microbiol*. 2007; 45:874–80. [PubMed: 17215340]
30. Bustin SA, Benes V, Garson JA, et al. The MIQE guidelines: Minimum information for publication of quantitative real-time PCR experiments. *Clinical Chemistry*. 2009; 55:611–22. [PubMed: 19246619]
31. Zhang L, Saito M, Jobe A, et al. Intra-amniotic administration of *e coli* lipopolysaccharides causes sustained inflammation of the fetal skin in sheep. *Reproductive Sciences*. 2012; 19:1181–9. [PubMed: 22598485]
32. Kemp MW, Kannan PS, Saito M, et al. Selective Exposure of the Fetal Lung and Skin/Amnion (but Not Gastro-Intestinal Tract) to LPS Elicits Acute Systemic Inflammation in Fetal Sheep. *PLoS ONE*. 2013;8.
33. Carrara MA, Donatti L, Damke E, Svidizinski TIE, Consolaro MEL, Batista MR. A new model of vaginal infection by *Candida albicans* in rats. *Mycopathologia*. 2010; 170:331–8. [PubMed: 20532984]

34. Clemons KV, Spearow JL, Parmar R, Espiritu M, Stevens DA. Genetic susceptibility of mice to *Candida albicans* vaginitis correlates with host estrogen sensitivity. *Infection and Immunity*. 2004; 72:4878–80. [PubMed: 15271952]
35. Fidel PL Jr, Lynch ME, Sobel JD. *Candida*-specific cell-mediated immunity is demonstrable in mice with experimental vaginal candidiasis. *Infection and Immunity*. 1993; 61:1990–5. [PubMed: 8097493]
36. Kramer BW, Moss TJ, Willet KE, et al. Dose and time response after intraamniotic endotoxin in preterm lambs. *American Journal of Respiratory and Critical Care Medicine*. 2001; 164:982–8. [PubMed: 11587983]
37. Zhu W, Filler SG. Interactions of *Candida albicans* with epithelial cells. *Cellular Microbiology*. 2010; 12:273–82. [PubMed: 19919567]
38. Kallapur SG, Willet KE, Jobe AH, Ikegami M, Bachurski CJ. Intra-amniotic endotoxin: Chorioamnionitis precedes lung maturation in preterm lambs. *American Journal of Physiology - Lung Cellular and Molecular Physiology*. 2001; 280:L527–L36. [PubMed: 11159037]
39. Kemp MW, Saito M, Nitsos I, Jobe AH, Kallapur SG, Newnham JP. Exposure to in utero lipopolysaccharide induces inflammation in the fetal ovine skin. *Reproductive Sciences*. 2011; 18:88–98. [PubMed: 20923949]
40. Watterberg KL. Adrenocortical function and dysfunction in the fetus and neonate. *Seminars in Neonatology*. 2004; 9:13–21. [PubMed: 15013472]
41. Challis JRG, Dille SR, Robinson JS, Thorburn GD. Prostaglandins in the circulation of the fetal lamb. *Prostaglandins*. 1976; 11:1041–52. [PubMed: 935521]
42. Newnham JP, Moss TJM, Nitsos I, Sloboda DM. Antenatal corticosteroids: The good, the bad and the unknown. *Current Opinion in Obstetrics and Gynecology*. 2002; 14:607–12. [PubMed: 12441700]
43. Benjamin DK Jr, DeLong ER, Steinbach WJ, Cotton CM, Walsh TJ, Clark RH. Empirical therapy for neonatal candidemia in very low birth weight infants. *Pediatrics*. 2003; 112:543–7. [PubMed: 12949281]
44. Dyke MP, Ott K. Severe thrombocytopenia in extremely low birthweight infants with systemic candidiasis. *Journal of Paediatrics and Child Health*. 1993; 29:298–301. [PubMed: 8373677]
45. Baud O, Boithias C, Lacaze-Masmonteil T, et al. Congenital disseminated candidiasis in very preterm infants. *Infection maternofetale disseminee a Candida albicans et grande prematurite*. 1997; 4:331–4.
46. Kim MJ, Romero R, Gervasi MT, et al. Widespread microbial invasion of the chorioamniotic membranes is a consequence and not a cause of intra-amniotic infection. *Laboratory Investigation*. 2009; 89:924–36. [PubMed: 19506551]

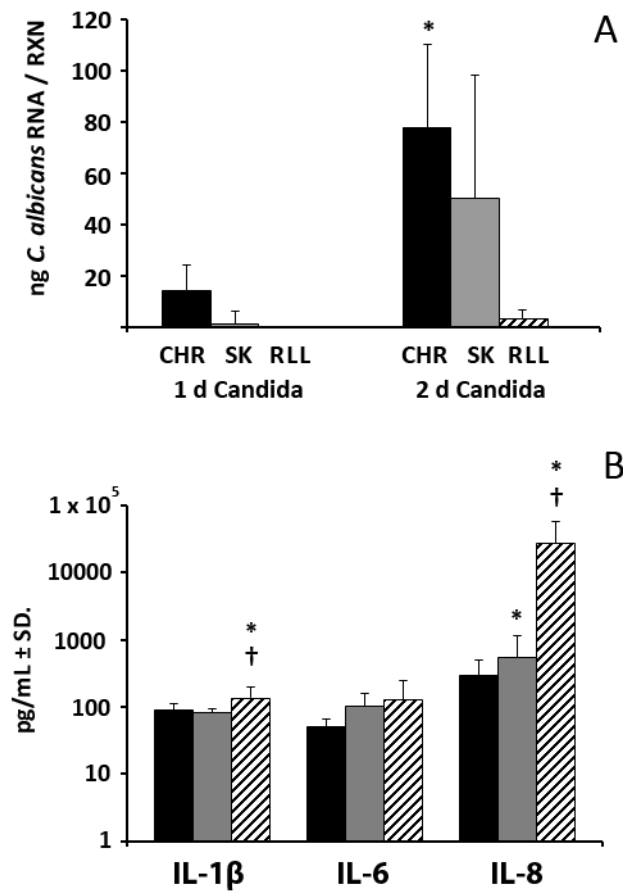

Figure 1.

Panel A: *C. albicans* RNA in fetal tissues in 1 d and 2 d post-infection groups. (1 d Candida n=5; 2 d Candida n=5). CHR, chorioamnion; SK, skin; RLL, right lower lobe of lung. *, significant difference ($p < 0.010$) vs. RUL. **Panel B:** Concentration of IL-1β (Black bars, Control n=10; Grey bars, 1 d Candida n=8; Hatched bars, 2 d Candida n=8) and IL-8 (Black bars, Control n=6; Grey bars, 1 d Candida n=6; Hatched bars, 2 d Candida n=6), but not IL-6 (Black bars, Control n=6; Grey bars, 1 d Candida n=6; Hatched bars, 2 d Candida n=6;) is increased in AF in response to IAI with *C. albicans*. * $p < 0.05$ vs. control; † $p < 0.05$ vs. 1 d *Candida albicans* exposure.

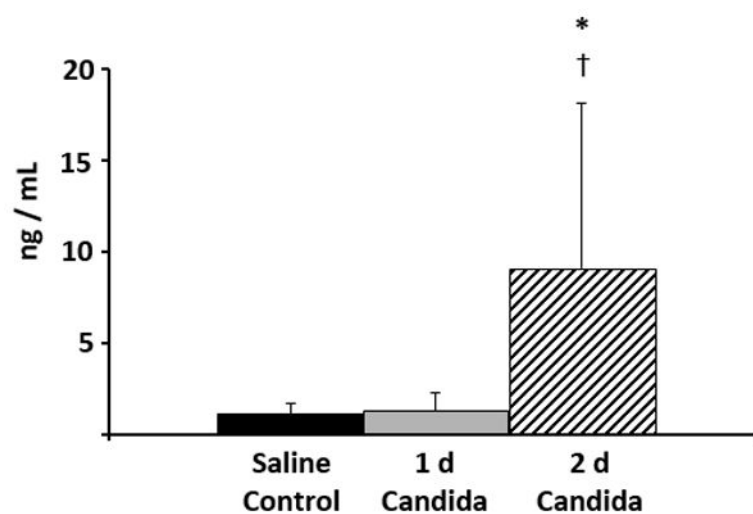

Figure 2.

Concentration of fetal arterial plasma cortisol (Control n=13; 1 d Candida n=8; 2 d Candida n=8) is increased in response to 2 d *C. albicans* exposure, vs. control. * $p < 0.05$ vs. control; † $p < 0.05$ vs. 1 d *C. albicans* exposure.

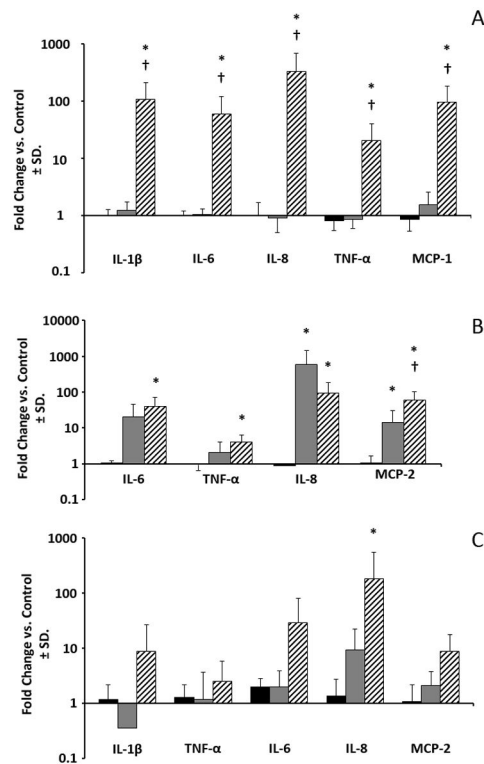

Figure 3.

Panel A: Expression of cytokine/chemokine mRNA is increased in the fetal lung in response to 2 d *C. albicans* exposure. Black bars, Control n=13; Grey bars, 1 d *Candida* n=8; Hatched bars, 2 d *Candida* n=8. * $p < 0.05$ vs. control; † $p < 0.05$ vs. 1 d *C. albicans* exposure.

Panel B: Expression of cytokine/chemokine mRNA is variably increased in the fetal skin in response to 1 d and 2 d *C. albicans* exposure. Black bars, control n=6; Grey bars, 1 d *Candida* n=5; Hatched bars, 2 d *Candida* n=6. * $p < 0.05$ vs. control; † $p < 0.05$ vs. 1 d *C. albicans* exposure. **Panel C:** Only IL-8 is significantly increased in the chorioamnion in response to 1 d and 2 d *C. albicans* exposure. Black bars, Control n=6; Grey bars, 1 d *Candida* n=6; Hatched bars, 2 d *Candida* n=5) * $p < 0.05$ vs. control.

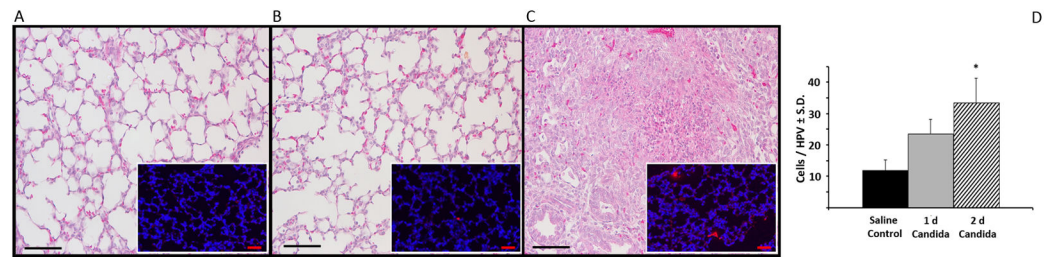

Figure 4.

Infiltration and consolidation of the fetal lung in response to 2 d *C. albicans* exposure (Control n=13; 1 d *Candida* n=8; 2 d *Candida* n=8). **Panel A:** Control; **Panel B:** 1 d *C. albicans* exposure; and **Panel C:** 2 d *C. albicans* exposure. Inserts: Immunofluorescent staining for cell nuclei (DAPI; blue) and *C. albicans* (Alexa 594; red). All scale bars represent 50 μ m. **Panel D:** Analysis of Infiltration of fetal lung by CD3-positive cells in response to colonization with *C. albicans*. (Control n=6; 1 d *Candida* n=5; 2 d *Candida* n=5) * $p < 0.05$ vs. control. HPV, high power view.

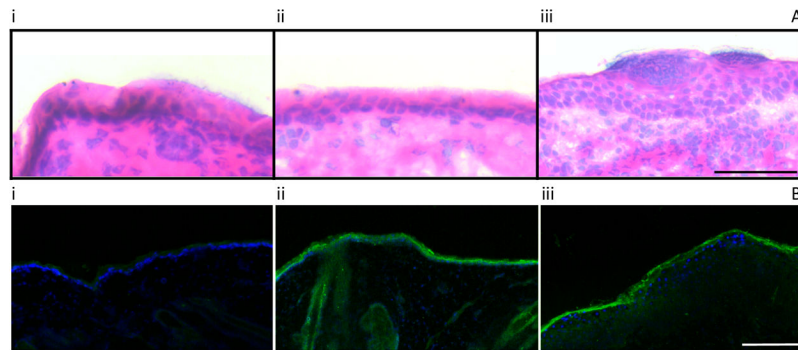

Figure 5.

Panel A: Infiltration of the fetal skin in response to *C. albicans* exposure. (Control n=5; 1 d *Candida* n=5; 2 d *Candida* n=5). i: Control; ii: 1 d *C. albicans* exposure; and iii: 2 d *C. albicans* exposure. Scale bar represents 50 μ m. **Panel B:** Relative to control, immunofluorescent staining for IL-8 (Alexa 488; green) is increased in the fetal dermis and epidermis after 1 d and 2 d *C. albicans* exposure. i: Control n=5 ii: 1 d *Candida* n=5; iii: 2 d *Candida* n=5. Cell nuclei are stained blue with DAPI. Scale bar represents 200 μ m.

Group, birth-weight and differential blood count summary data for control (n=13), 1 d (n=8) and 2 d (n=8) Candida post-infection groups.

Table 1

	n	Fetal Weight Kg	Platelet 10 ⁹ /L	Total WBC 10 ¹¹ /L	Monocytes 10 ⁹ /L	Lymphocytes 10 ⁹ /L
Saline	13	2.8 ± 0.3	616 ± 157	2.83 ± 1.3	0.1 ± 0.1	1.90 ± 1.0
1 d Candida	8	3.1 ± 0.4	576 ± 63	3.50 ± 1.0	0.2 ± 0.01	2.30 ± 1.0
2 d Candida	8	2.9 ± 0.2	437 ± 170[*]	1.50 ± 1.1[*]	0.2 ± 0.10	0.90 ± 0.80 [†]

^{*} $p < 0.05$ vs. control;

[†] $p < 0.05$ vs. 1 d Candida post-infection group.