

UCLA

UCLA Previously Published Works

Title

Immunomodulation by imiquimod in patients with high-risk primary melanoma.

Permalink

<https://escholarship.org/uc/item/8k607466>

Journal

The Journal of investigative dermatology, 132(1)

ISSN

0022-202X

Authors

Narayan, Rupa
Nguyen, Hong
Bentow, Jason J
et al.

Publication Date

2012

DOI

10.1038/jid.2011.247

Peer reviewed



Published in final edited form as:

J Invest Dermatol. 2012 January ; 132(1): 163–169. doi:10.1038/jid.2011.247.

Immunomodulation by imiquimod in patients with high-risk primary melanoma

Rupa Narayan, MD^{1,4}, Hong Nguyen, MD^{1,4}, Jason J. Bentow, MD¹, Lauren Moy¹, Diana K. Lee¹, Stephanie Greger, MD^{1,4}, Jacquelyn Haskell¹, Veena Vanchinathan, MD^{1,4}, Pei-Lin Chang¹, Shanli Tsui, PhD¹, Tamiko Konishi¹, Begonya Comin-Anduix, PhD^{4,5}, Christine Dauphine, MD^{3,4}, Hernan I. Vargas, MD^{3,4}, James S. Economou, MD, PhD^{4,6}, Antoni Ribas, MD^{4,5,6}, Kevin W. Bruhn, PhD^{1,4}, and Noah Craft, MD, PhD, DTMH^{1,2,4}

¹Division of Dermatology, Los Angeles Biomedical Research Institute at Harbor-UCLA Medical Center, Torrance, CA, USA

²Division of Adult Infectious Disease, Department of Medicine, Los Angeles Biomedical Research Institute at Harbor-UCLA Medical Center, Torrance, CA, USA

³Department of Surgery, Los Angeles Biomedical Research Institute at Harbor-UCLA Medical Center, Torrance, CA, USA

⁴David Geffen School of Medicine at the University of California at Los Angeles, Los Angeles, CA, USA

⁵Division of Hematology-Oncology, Department of Medicine, UCLA

⁶Division of Surgical Oncology, Department of Surgery, UCLA

Abstract

Imiquimod is a synthetic Toll-like receptor 7 (TLR7) agonist approved for the topical treatment of actinic keratoses, superficial basal cell carcinoma, and genital warts. Imiquimod leads to an 80–100% cure rate of lentigo maligna, but studies of invasive melanoma are lacking. We conducted a pilot study to characterize the local, regional, and systemic immune responses induced by imiquimod in patients with high-risk melanoma. After treatment of the primary melanoma biopsy site with placebo or imiquimod cream, we measured immune responses in the treated skin, sentinel lymph nodes (SLN), and peripheral blood. Treatment of primary melanomas with 5% imiquimod cream was associated with an increase in both CD4⁺ and CD8⁺ T cells in the skin, and CD4⁺ T cells in the SLN. Most of the CD8⁺ T cells in the skin were CD25 negative. We could not detect any increases in CD8⁺ T cells specifically recognizing HLA-A*0201-restricted melanoma epitopes in the peripheral blood. The findings from this small pilot study demonstrate that topical imiquimod treatment results in enhanced local and regional T cell numbers in both the skin and

Users may view, print, copy, and download text and data-mine the content in such documents, for the purposes of academic research, subject always to the full Conditions of use:http://www.nature.com/authors/editorial_policies/license.html#terms

Corresponding Author: Noah Craft, LA BioMed, Bldg HH-207, 1124 West Carson St., Torrance, CA 90502, ncraft@ucla.edu, **Phone:** (310)781-1447, **Fax:** (310)781-9328, **Send reprint requests to:** Noah Craft, LA BioMed, Bldg HH-207, 1124 West Carson St., Torrance, CA 90502.

CONFLICT OF INTEREST

Some research funding was provided by 3M Pharmaceuticals and later Graceway Pharmaceuticals.

SLN. Further research into TLR7 immunomodulating pathways as a basis for effective immunotherapy against melanoma in conjunction with surgery is warranted.

INTRODUCTION

Invasive melanoma accounts for 4% of skin cancers, but causes approximately 71% of skin cancer deaths, largely due to aggressive metastatic disease. Primary melanomas can induce immune suppression in the sentinel draining lymph node (SLN) (Lee *et al.*, 2005; Shu *et al.*, 2006). Specifically, antigen presentation by dendritic cells (DCs) can be negatively impacted in the sentinel nodes, leading to deficient tumor-specific T cell induction and inefficient control of metastatic spread (Pinzon-Charry *et al.*, 2005). Identification of immunomodulating agents to enhance immune responses may result in better systemic immunity and improved control of metastases. After a biopsy demonstrates an invasive melanoma with a Breslow thickness greater than 1 mm, the current standard of care is to immediately excise the melanoma with wide surgical margins and to biopsy the SLN. However, the use of immune stimulating agents before surgical removal of the primary melanoma and SLN biopsy may provide additional immunoprotective benefit to patients with thicker high-risk melanoma (Erickson and Miller, 2010).

Imiquimod is a topical immunomodulator that is FDA-approved for use in external genital warts, superficial basal cell carcinoma, and actinic keratosis (Gaspari *et al.*, 2009). It belongs to the imidazoquinoline small molecule family of Toll-like receptor (TLR) agonists. TLRs are conserved receptors that are important in pathogen recognition as well as linking innate and acquired immunity (Takeda and Akira, 2004). Imiquimod modulates immune responses through activation of TLR7 (Hemmi *et al.*, 2002) located on endosomal membranes of antigen presenting cells (APCs), including myeloid and plasmacytoid dendritic cells (pDCs), monocytes, and macrophages. TLR7 activation induces secretion of proinflammatory cytokines, predominantly IFN- α , IL-12, and TNF α (Stanley, 2002), and facilitates the maturation and migratory capabilities of DCs (Prins *et al.*, 2006). These responses help to bridge innate and acquired immune responses, leading to CD4⁺ T helper type 1 cell induction, as well as cytotoxic CD8⁺ anti-tumor T cell responses. Persistent TLR signaling may also be required to bypass regulatory T cell-induced tolerance (Yang *et al.*, 2004). Previous studies have demonstrated that other TLR-stimulating agents, such as CpG oligodeoxynucleotide (TLR9 agonist), enhance DC responses in the SLNs of cancer patients (Molenkamp *et al.*, 2007).

There have been few clinical studies to systematically evaluate neoadjuvant immunomodulators in primary melanoma patients undergoing surgical excision. Here we describe a pilot study of a two-week topical course of imiquimod cream or placebo applied to the primary melanoma site prior to surgical excision of tumor and SLN biopsy. Cellular immunological parameters in the skin and lymph nodes were evaluated following treatment. We hypothesized that treatment of primary cutaneous melanoma with imiquimod prior to surgery would lead to a program of inflammation at the tumor site and SLN that might enhance systemic anti-melanoma immunity. Because enhanced DC responses might lead to increased tumor antigen presentation and naïve T cell induction, we included in the study

measurements of melanoma antigen-specific T cell responses in the peripheral blood before and after therapy.

RESULTS

Patient selection and treatment

Fourteen patients with primary melanoma tumors measuring >1.0 mm Breslow thickness were enrolled in the study. Patients were randomly assigned to pre-operative topical administration of either 5% imiquimod cream or vehicle (placebo) cream to their tumor areas, every day for two weeks prior to surgical removal of tumor and sentinel lymph nodes. The final day of treatment was the day before surgery (day -1). Blood samples were obtained from each patient before and after treatment (day -14 and day 0). Tumor sites were examined and photographed on these days for comparison. One patient from each group did not complete the SLN resection for clinical reasons unrelated to this study, and these patients were not included in the SLN analysis.

No severe local or systemic adverse reactions were observed in any of the patients after two weeks of treatment. Signs of local inflammation, including erythema and edema, were expected to occur in some patients in the imiquimod-treated group. Four out of the six analyzable imiquimod-treated patients had clinical evidence of a pharmacologic response, i.e., obvious signs of local inflammation, including erythema, crusting, or scaling in the area of treatment. Two imiquimod-treated patients had no clinical evidence of a pharmacologic response, and displayed no visible differences in the skin pre- and post-treatment. The patient with the most overt, marked inflammatory response (Patient 2) had an obviously enlarged SLN (greater than 1 cm). However, despite having obvious visible tumor prior to treatment on day -14 (Figure 1), melanoma cells could not be detected in the excised tumor area or SLN on day 0. In the placebo-treated group, only one patient developed mild erythema, while five others displayed no clinical differences between pre- and post-treatment. On day 0, tumors and SLNs were surgically removed from all patients.

Local cutaneous effects of TLR7 activation

Based on prior reports, we hypothesized that topically applied imiquimod would lead to localized skin inflammation. After applying cream topically for two weeks, we evaluated patients' primary tumor sites for the infiltration of immune cells following imiquimod or placebo treatment. Paraffin-embedded serial sections were stained with antibodies to identify lymphocytes and monocyte/macrophage/dendritic lineage cells, and assessed by immunohistochemistry (IHC). Significantly higher levels of CD3+ T cells, both CD4+ and CD8+, were observed in the local skin regions of the primary tumor site following treatment with imiquimod, compared to placebo (Figure 2a). Subtype analysis of these cells revealed that most CD8+ cells were CD25- (separately submitted manuscript). During analysis of non-lymphocyte markers, conversely, we were unable to detect significant differences between imiquimod- and placebo-treated groups in levels of myeloid DCs (CD1a+ and CD11c+), macrophages (CD14+ and CD68+), antigen presenting cells (HLA-DR+, S100+), plasmacytoid DCs (CD123+), or Langerhans cells (Langerin+) (Figure 2b). Within the imiquimod-treated group, patients displaying the highest levels of most immune markers in

the skin by IHC corresponded with the clinically visible responders. However, the study was not powered to permit further statistical analysis based on this clinical response classification within the imiquimod group.

Immunological effects of TLR7 activation in sentinel lymph node

Fresh SLN sections were obtained prior to histopathological analysis, and single-cell suspensions were prepared for flow cytometric quantitation of immune cell numbers. Antibody staining of lymph node cells was performed using a similar array of biomarkers as in the skin, but also included CD209 and CD83 for a subset of patients. As in the skin, imiquimod treatment induced increased percentages of CD3+ lymphocytes compared with placebo. The percentage of CD4+ cells was significantly higher and the percentage of CD8+ cells trended higher in the imiquimod group as well (Figure 3a).

We used both IHC and flow cytometry to quantitate the levels of monocyte/macrophage/dendritic cell infiltration of the lymph nodes. Single stains with the antibodies used in Figure 2 revealed no significant differences between placebo-treated and imiquimod-treated groups, as shown by IHC (Figure 3b). A subset of patients was assessed for additional monocyte lineage surface markers by flow cytometry. We were unable to detect significant differences in CD123+, CD123+CD11c– (defining a plasmacytoid DC subset), and CD209+ populations between placebo- and imiquimod-treated groups (Figure 3c). Double staining with CD83 allowed assessment of the activation status of these populations. These measurements also failed to detect differences in the numbers of activated CD1a+, CD11c+, and CD209+ populations between the two groups of patients (Figure 3d).

Assessment of melanoma-specific peripheral T cells before and after imiquimod treatment

Lymphocytes were purified from PBMCs harvested from patients before and after imiquimod (or placebo) treatment, and potential tumor specificity was assessed in the subset of HLA-A*0201-positive patients using tetramer staining assays. We chose defined HLA-A*0201-binding epitopes derived from MART-1, tyrosinase, and gp100, as these represent commonly found T cell receptor specificities in melanoma patients (Comin-Anduix *et al.*, 2008). Following staining and flow cytometric analysis, CD8+ cells that stained positive with these tetramers were assessed. Slight increases in the percentage of tetramer+ cells were seen in some individuals following the two-week treatment period (Figure 4). However, in terms of overall number of responses observed, there were no significant differences between placebo- and imiquimod-treated groups for any of the three tumor-antigen-specificities analyzed.

DISCUSSION

Imiquimod has shown clinical efficacy in a number of different skin neoplasms, including superficial basal cell carcinoma and actinic keratoses, but its exact mechanism of action is largely undefined. Imiquimod has been widely used off-label in cases of lentigo maligna (LM) and cutaneous metastatic melanoma (Naylor *et al.*, 2003;Cotter *et al.*, 2008;Buettiker *et al.*, 2008;Powell *et al.*, 2009). Additionally, others and we have demonstrated the ability of imiquimod to enhance vaccine-associated protection against melanoma in mice (Ma *et*

in the clinical effect observed in the treatment of skin tumors here and in prior reports. These cells include myeloid DCs, T cells, B cells, and monocyte/macrophages. Although statistical significance was not reached due to the limited sample size, cells expressing the monocyte/macrophage marker CD68 were detected in higher numbers in imiquimod-treated tumor sites than in skin treated with placebo cream. Cytokine release may also lead to indirect effects on other cell subpopulations, reflecting the complex inter-relationships among immune cells during imiquimod treatment.

Signs of localized visible inflammation are strong predictors of therapeutic benefit in LM patients treated with imiquimod (Powell *et al.*, 2009). Among the imiquimod-treated patients in this study, varying degrees of clinical inflammation were evident following the two-week treatment course. Comparing post-treatment to pre-treatment, 4 out of 6 patients treated with imiquimod showed clinical inflammation—erythema, crusting, or scaling—while two of six had no obvious visible changes after 14 days of treatment. Thus, because 5% topical imiquimod was not always associated with obvious local changes, we characterized subsets within the treatment group as pharmacologic responders and non-responders based on visible local inflammation of the skin. It is possible that genetically distinct subsets of the population respond differently to immunomodulation by imiquimod. Single nucleotide polymorphisms (SNPs) have been described for TLR7 and TLR8, including alleles that are associated with disease outcomes for HCV (Schott *et al.*, 2008) and HIV infection (Oh *et al.*, 2008), suggesting that genetic variation might potentially contribute to varied clinical responses to TLR ligand stimulation. Whatever the cause of variability in TLR ligand responses, larger future studies could be designed to account for individual patients having varying degrees of pharmacologic responses to imiquimod.

Recent evidence has implicated CD8⁺/CD25[−]/granzymeB⁺/perforin⁺ T cells as a population that is capable of responding immediately to immune stimulation (separately submitted manuscript). Activation and proliferation of T cells through the TCR normally leads to CD25 upregulation. The increased numbers of CD8⁺ T cells that we observed in treated skin and SLN sections of imiquimod-treated patients were found by co-staining to be CD25 negative (data in a separate manuscript under review). This observation suggests that these cells are likely infiltrating and proliferating in response to TLR7 stimulation in the absence of antigen.

In patient PBMCs, we were unable to detect any T cells that recognize epitopes from three common melanoma targets, MART-1, tyrosinase, and gp-100. Because imiquimod was applied to tumor sites before surgical excision, the tumor itself might serve as an antigen source for endogenous DCs that are activated by imiquimod. Any antigen-loaded DC could then traffic to the draining lymph nodes to activate tumor-specific T cells. The fact that no melanoma antigen-specific T cells could be detected in PBMCs from these melanoma patients does not rule out their existence, since the epitopes examined do not represent a complete array of potential targets that might be recognized by T cells. Additionally, any potentially generated antigen-specific T cells might be predicted to leave the circulation and home to the tumor, thus precluding their detection in the blood. Ultimately, larger studies with longer follow-up times are needed to determine the importance of CD8⁺/CD25[−] T

cells, or if imiquimod-induced infiltration of T cells into the skin and SLN leads to increased circulating melanoma antigen-specific T cells or clinical survival benefit.

Many clinicians and scientists hypothesize that immune-based therapies delivered before the SLNs are excised from patients with melanoma could result in improved systemic immunosurveillance for micrometastases. Because the risk of topical imiquimod use is exceedingly low, the results from this pilot study suggest a large-scale randomized, placebo controlled clinical trial may be warranted. The proposed trial would use imiquimod or other TLR agonists as topically-applied, pre-surgical neoadjuvants to determine if long-term, disease-free survival or overall survival is improved. Further characterization of the effector cells induced by imiquimod and the mechanisms involved in tumor clearance are also warranted.

MATERIALS AND METHODS

Study design, patients, and treatment schedule

This prospective pilot study was designed to determine the clinical variability of responses to topical imiquimod in patients with high risk primary melanoma, and was modeled after a previous sentinel lymph node analysis performed in melanoma patients (Vuylsteke *et al.*, 2004). Thus, although the study was not powered to detect differences in clinical outcomes, it was still designed as a randomized, double-blind, placebo-controlled study to model potential future applications. For this pilot, the target enrollment was n=6 in each group. Inclusion criteria were: 18 years of age and older, and diagnosis of primary melanoma with a pathological Breslow thickness greater than 1.0 millimeter. Exclusion criteria included: primary biopsy of the wide excisional type with depth-appropriate margins, location of the tumor on the head and neck, prior treatment with immunotherapy or chemotherapy, ongoing immunotherapy, prior diagnosis with autoimmune disorder, presence of co-morbid conditions precluding lymph node biopsy, evidence of any clinically evident metastases, and pregnancy and/or breastfeeding. All patients received the standard of care for high-risk melanoma including pre-surgical staging work-up, wide local excision of tumor, lymphoscintigraphy and SLN biopsy, and post-surgical care. Fourteen patients enrolled in the study after giving written, informed consents. Patients were randomized in a 1:1 ratio to receive imiquimod 5% cream (3M Pharmaceuticals, Saint Paul, MN and later Graceway Pharmaceuticals) or vehicle cream (3M Pharmaceuticals, Saint Paul, MN and later Graceway Pharmaceuticals). On day -14 before surgical excision, primary lesions were photographed and 100 mLs of blood were collected for pre-therapy immune monitoring studies and HLA typing. Starting on day -14, patients were instructed to apply the cream (250 mg) once daily over the affected area for 14 days. Patients were not advised to occlude the area. Patients were evaluated on day -7 and a second photograph of the tumor site was taken. On the day of surgery (day 0), a post-treatment photograph was taken and another 100 mLs of blood were obtained for post-therapy immunoassays. Patients then underwent wide excision of the tumor and SLN biopsy using standard surgical techniques, and samples were processed for IHC, flow cytometry, and/or immunoassays as described below. This study was approved by the Institutional Review Board at the Los Angeles Biomedical Research Institute and the University of California Los Angeles (UCLA), and was conducted under

Good Clinical Practices guidelines at the Harbor-UCLA Medical Center and the UCLA Medical Center, as well as adherence to the declaration of Helsinki Guidelines.

Immunohistochemistry of Paraffin-embedded Tumor

Sections of excised tumors were placed in 10% formalin and processed as typically performed by the Pathology department. Serial sections from the paraffin-embedded blocks were subsequently obtained and evaluated for infiltration of immune cells using standard IHC procedures. Antibodies against CD3 (BD Biosciences), CD4 (US Biological), CD8 (Ansell), CD14 (Novocastra), CD1a (US Biological), S100 (US Biological), Langerin (US Biological), CD68 (US Biological), CD83 (US Biological), CD86 (Abcam), CD11c (Abcam), CD123 (US Biological), and HLA-DR (US Biological) were used for staining. Image analysis of stained slides was performed by an observer blinded to the treatment assignment using the Image-Pro Plus software (Media Cybernetics, Silver Spring, MD). A compiled image of the region containing the tumor was taken for each slide (10×), and stained areas within the tumor were measured using the color segmentation function. For each interpretable slide, the observer measured percentages of positively stained area as a function of the total area of the epidermis or dermis containing the tumor.

Isolation of SLN cells

Sentinel lymph nodes were collected immediately after dissection and placed in sterile, ice-cold medium. Nodes were bisected and viable cells were collected by removing a thin, cross-sectional slice of the interior of the node in a sterile manner. Tissue was incubated in complete medium [IMDM (Invitrogen), 10% human AB Serum (Cellgro), 50 IU/ml penicillin-streptomycin (Invitrogen), and 0.05 mmol/2-mercaptoethanol (Invitrogen)] containing 0.01% DNase I (Sigma) and 0.14% collagenase A (Roche) for 45 minutes, and subsequently macerated between frosted glass slides to obtain a single cell suspension. Cells were then washed with complete medium, counted, and processed for flow cytometry or IHC.

Flow Cytometry of SLN Cells

Isolated SLN cells were resuspended in IMDM supplemented with 10% human AB serum to block FcγIII/IIIR (CD16/CD32). Cells were stained for the following markers obtained from BD Pharmingen (San Diego, CA): CD1a-FITC, CD3-FITC, CD4-PE, CD8-PE, CD11c-PECy5, CD14-FITC, CD83-PE, CD86-PECy5, CD123-PE, and CD209-FITC. Matched isotype monoclonal antibodies served as negative controls. Subsequently, cells were analyzed by flow cytometry (FACSCalibur, BD Biosciences, Mountain View, CA) at 100,000 events per measurement, and positive gates for each biomarker were defined.

Immunohistochemistry of SLN

Immunohistochemical analysis of immune cells in the SLN was performed as described above. IHC results are reported for each SLN as the percentage of the total nodal area positively stained for the specified marker. All slides were evaluated without knowledge of the SLN tumor status or treatment group.

Blood Collection and cryopreservation

Patients underwent two peripheral blood collections of 100 mL whole blood: once prior to treatment initiation on study day -14, and once following treatment, on day 0. Blood samples from day -14 were sent to UCLA Genetics Laboratory for HLA-A*0201 typing. Peripheral blood mononuclear cells (PBMC) were obtained by Ficoll-Hypaque (GE Healthcare) centrifugation of whole blood. PBMCs were cryopreserved at a concentration of $1 \times 10^7/\text{mL}$ in RPMI (Invitrogen) supplemented with 20% (v/v) heat-inactivated human AB serum (Cellgro) and 10% DMSO (Sigma) at -80°C , to allow for large batch processing on a single day.

Peptides and Tetramer Analysis

Tetramer analysis was performed on HLA-A*0201 positive patients, using the following HLA-A*0201-binding peptide epitopes: MART1_{26–35} (ELAGIGILTV), tyrosinase_{368–376} (YMDGTMSQV) and gp100_{209–217} (ITDQVPFSV), representing three immunodominant tumor antigens, as well as negative control [(AFP)_{325–332} (GLSPNLNRFL)] and positive control [(CMV)pp65_{495–503} (NLVPMVATV)] epitopes. All tetramers were purchased from Beckman Coulter Inc., San Diego, CA, as peptide preloaded reagents, and the assay was performed as previously described (Comin-Anduix *et al.*, 2006). Briefly, each patients' PBMCs were thawed simultaneously and treated with DNase for one hour at 37°C . Then, 1×10^6 cells were stained at room temperature for 30 minutes with each MHC tetramer, plus CD8-FITC (Caltag) and a CD4/CD13/CD19 antibody cocktail (Caltag) for gating. Cells were subsequently washed and analyzed immediately using a FACScan flow cytometer (Becton Dickinson). Lymphocytes were gated based on forward and side scatter, and those positive for CD4/CD13/CD19 were gated out. The percentages of CD8⁺ cells that stained with tetramer before and after treatment were measured and compared using a standardized gating algorithm. Results were analyzed based on the criteria previously defined (Comin-Anduix *et al.*, 2006).

Statistical Analysis

The stained area percentages and the flow cytometric data in the primary tumor and SLN studies were presumed to have normal distributions based on previous measurements. The mean and difference in the percentage of area (IHC) or cell number (flow cytometry) stained in the melanoma and lymph node tissue samples for imiquimod-treated versus placebo groups were compared using an unpaired two-tailed t-test. Pre- and post- treatment values of tetramer staining were analyzed using the Wilcoxon signed-rank test. P-values of <0.05 were considered to be significant, and multiple comparison adjustments were not applied given the number and nature of the cell markers being analyzed. Changes in cell counts were summarized in 6 imiquimod-treated and 6 placebo patients with means and standard deviations, and with the group difference 95% confidence interval for the estimated treatment effect.

ACKNOWLEDGMENTS

N.C. was supported by a grant from the Melanoma Research Foundation, NIH/NCI R01 CA127565 and NIH/NCI K22 CA127135, and a research grant from 3M Pharmaceuticals and later Graceway Pharmaceuticals.

Abbreviations used

APC	antigen presenting cell
DC	dendritic cell
IHC	immunohistochemistry
LM	lentigo maligna
MM	metastatic melanoma
pDC	plasmacytoid dendritic cell
SLN	sentinel lymph node
TLR	Toll-like receptor

REFERENCES

1. Barnetson RS, Satchell A, Zhuang L, et al. Imiquimod induced regression of clinically diagnosed superficial basal cell carcinoma is associated with early infiltration by CD4 T cells and dendritic cells. *Clin Exp Dermatol*. 2004; 29:639–643. [PubMed: 15550144]
2. Buettiker UV, Yawalkar NY, Braathen LR, et al. Imiquimod treatment of lentigo maligna: an open-label study of 34 primary lesions in 32 patients. *Arch Dermatol*. 2008; 144:943–945. [PubMed: 18645150]
3. Comin-Anduix B, Gualberto A, Glaspy JA, et al. Definition of an immunologic response using the major histocompatibility complex tetramer and enzyme-linked immunospot assays. *Clin Cancer Res*. 2006; 12:107–116. [PubMed: 16397031]
4. Comin-Anduix B, Lee Y, Jalil J, et al. Detailed analysis of immunologic effects of the cytotoxic T lymphocyte-associated antigen 4-blocking monoclonal antibody tremelimumab in peripheral blood of patients with melanoma. *J Transl Med*. 2008; 6:22. [PubMed: 18452610]
5. Cotter MA, McKenna JK, Bowen GM. Treatment of lentigo maligna with imiquimod before staged excision. *Dermatol Surg*. 2008; 34:147–151. [PubMed: 18093206]
6. Craft N, Bruhn KW, Nguyen BD, et al. The TLR7 agonist imiquimod enhances the anti-melanoma effects of a recombinant *Listeria monocytogenes* vaccine. *J Immunol*. 2005; 175:1983–1990. [PubMed: 16034143]
7. DeGiorgi V, Salvini C, Chiarugi A, et al. In vivo characterization of the inflammatory infiltrate and apoptotic status in imiquimod-treated basal cell carcinoma. *Int J Dermatol*. 2009; 48:312–321. [PubMed: 19261026]
8. Erickson C, Miller SJ. Treatment options in melanoma in situ: topical and radiation therapy, excision and Mohs surgery. *Int J Dermatol*. 2010; 49:482–491. [PubMed: 20534080]
9. Gaspari A, Tying SK, Rosen T. Beyond a decade of 5% imiquimod topical therapy. *J Drugs Dermatol*. 2009; 8:467–474. [PubMed: 19537370]
10. Gibson SJ, Lindh JM, Riter TR, et al. Plasmacytoid dendritic cells produce cytokines and mature in response to the TLR7 agonists, imiquimod and resiquimod. *Cell Immunol*. 2002; 218:74–86. [PubMed: 12470615]
11. Green DS, Dalglish AG, Belonwu N, et al. Topical imiquimod and intralesional interleukin-2 increase activated lymphocytes and restore the Th1/Th2 balance in patients with metastatic melanoma. *Br J Dermatol*. 2008; 159:606–614. [PubMed: 18616776]
12. Hemmi H, Kaisho T, Takeuchi O, et al. Small anti-viral compounds activate immune cells via the TLR7 MyD88-dependent signaling pathway. *Nat Immunol*. 2002; 3:196–200. [PubMed: 11812998]
13. Ito T, Amakawa R, Kaisho T, et al. Interferon-alpha and interleukin-12 are induced differentially by Toll-like receptor 7 ligands in human blood dendritic cell subsets. *J Exp Med*. 2002; 195:1507–1512. [PubMed: 12045249]

14. Lee JH, Torisu-Itakara H, Cochran AJ, et al. Quantitative analysis of melanoma-induced cytokine-mediated immunosuppression in melanoma sentinel nodes. *Clin Cancer Res*. 2005; 11:107–112. [PubMed: 15671534]
15. Ma F, Zhang J, Zhang J, et al. The TLR7 agonists imiquimod and gardiquimod improve DC-based immunotherapy for melanoma in mice. *Cell Mol Immunol*. 2010; 7:381–388. [PubMed: 20543857]
16. Molenkamp BG, van Leeuwen PA, Meijer S, et al. Intradermal CpG-B activates both plasmacytoid and myeloid dendritic cells in the sentinel lymph node of melanoma patients. *Clin Cancer Res*. 2007; 13:2961–2969. [PubMed: 17504997]
17. Naylor MF, Crowson N, Kuwahara R, et al. Treatment of lentigo maligna with topical imiquimod. *Br J Dermatol*. 2003; 149(Suppl 66):66–70. [PubMed: 14616356]
18. Oh DY, Taube S, Hamouda O, et al. A functional toll-like receptor 8 variant is associated with HIV disease restriction. *J Infect Dis*. 2008; 198:701–709. [PubMed: 18605904]
19. Ooi T, Barnetson RS, Zhuang L, et al. Imiquimod-induced regression of actinic keratosis is associated with infiltration by T lymphocytes and dendritic cells: a randomized controlled trial. *Br J Dermatol*. 2006; 154:72–78. [PubMed: 16403097]
20. Pinzon-Charry A, Maxwell T, Lopez JA. Dendritic cell dysfunction in cancer: a mechanism for immunosuppression. *Immunol Cell Biol*. 2005; 83:451–461. [PubMed: 16174093]
21. Powell AM, Robson AM, Russell-Jones R, et al. Imiquimod and lentigo maligna: a search for prognostic features in a clinicopathological study with long-term follow-up. *Br J Dermatol*. 2009; 160:994–998. [PubMed: 19222462]
22. Prins RM, Craft N, Bruhn KW, et al. The TLR-7 agonist, imiquimod, enhances dendritic cell survival and promotes tumor antigen-specific T cell priming: relation to central nervous system antitumor immunity. *J Immunol*. 2006; 176:157–164. [PubMed: 16365406]
23. Rajpar SF, Marsden JR. Imiquimod in the treatment of lentigo maligna. *Br J Dermatol*. 2006; 155:653–656. [PubMed: 16965411]
24. Schott E, Witt H, Neumann K, et al. Association of TLR7 single nucleotide polymorphisms with chronic HCV-infection and response to interferon- α -based therapy. *J Viral Hepat*. 2008; 15:71–78. [PubMed: 18088248]
25. Shu S, Cochran AJ, Huang RR, et al. Immune responses in the draining lymph nodes against cancer: implications for immunotherapy. *Cancer Metastasis Rev*. 2006; 25:233–242. [PubMed: 16770535]
26. Stanley MA. Imiquimod and the imidazoquinolones: mechanism of action and therapeutic potential. *Clin Exp Dermatol*. 2002; 27:571–577. [PubMed: 12464152]
27. Takeda K, Akira S. TLR signaling pathways. *Semin Immunol*. 2004; 16:3–9. [PubMed: 14751757]
28. Torres A, Storey L, Anders M, et al. Immune-mediated changes in actinic keratosis following topical treatment with imiquimod 5% cream. *J Transl Med*. 2007; 5:7. [PubMed: 17257431]
29. Urošević M, Dummer R, Conrad C, et al. Disease-independent skin recruitment and activation of plasmacytoid dendritic cells following imiquimod treatment. *J Natl Cancer Inst*. 2005; 97:1143–1153. [PubMed: 16077073]
30. Vuylsteke RJ, Molenkamp BG, Gietema HA, et al. Local administration of granulocyte/macrophage colony-stimulating factor increases the number and activation state of dendritic cells in the sentinel lymph node of early-stage melanoma. *Cancer Res*. 2004; 64:8456–8460. [PubMed: 15548718]
31. Yang Y, Huang CT, Huang X, et al. Persistent Toll-like receptor signals are required for reversal of regulatory T cell-mediated CD8 tolerance. *Nat Immunol*. 2004; 5:508–515. [PubMed: 15064759]



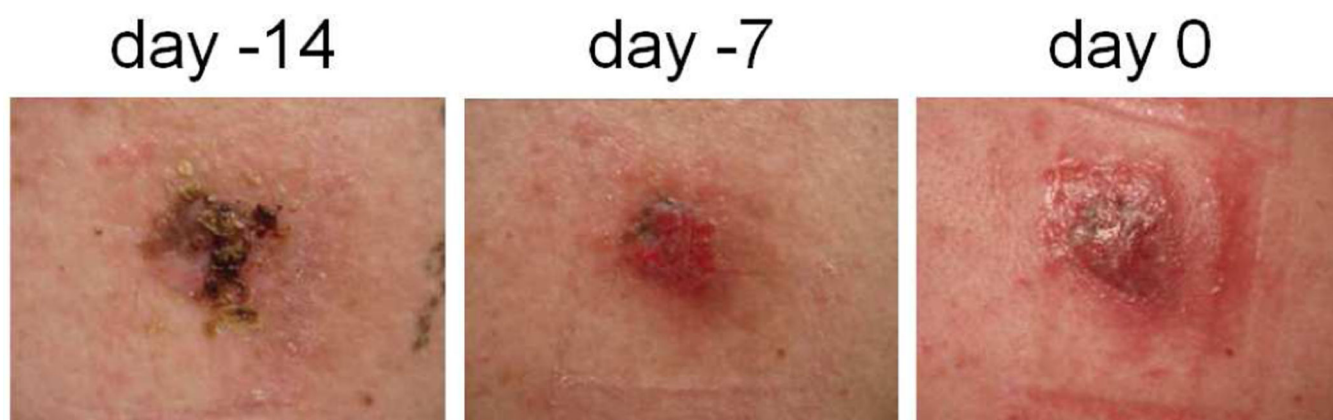

Figure 1. Melanoma site of "responder", pre- and post-treatment with imiquimod
Patient applied topical imiquimod to tumor site starting on day -14, and ending on day -1, before surgery on day 0.

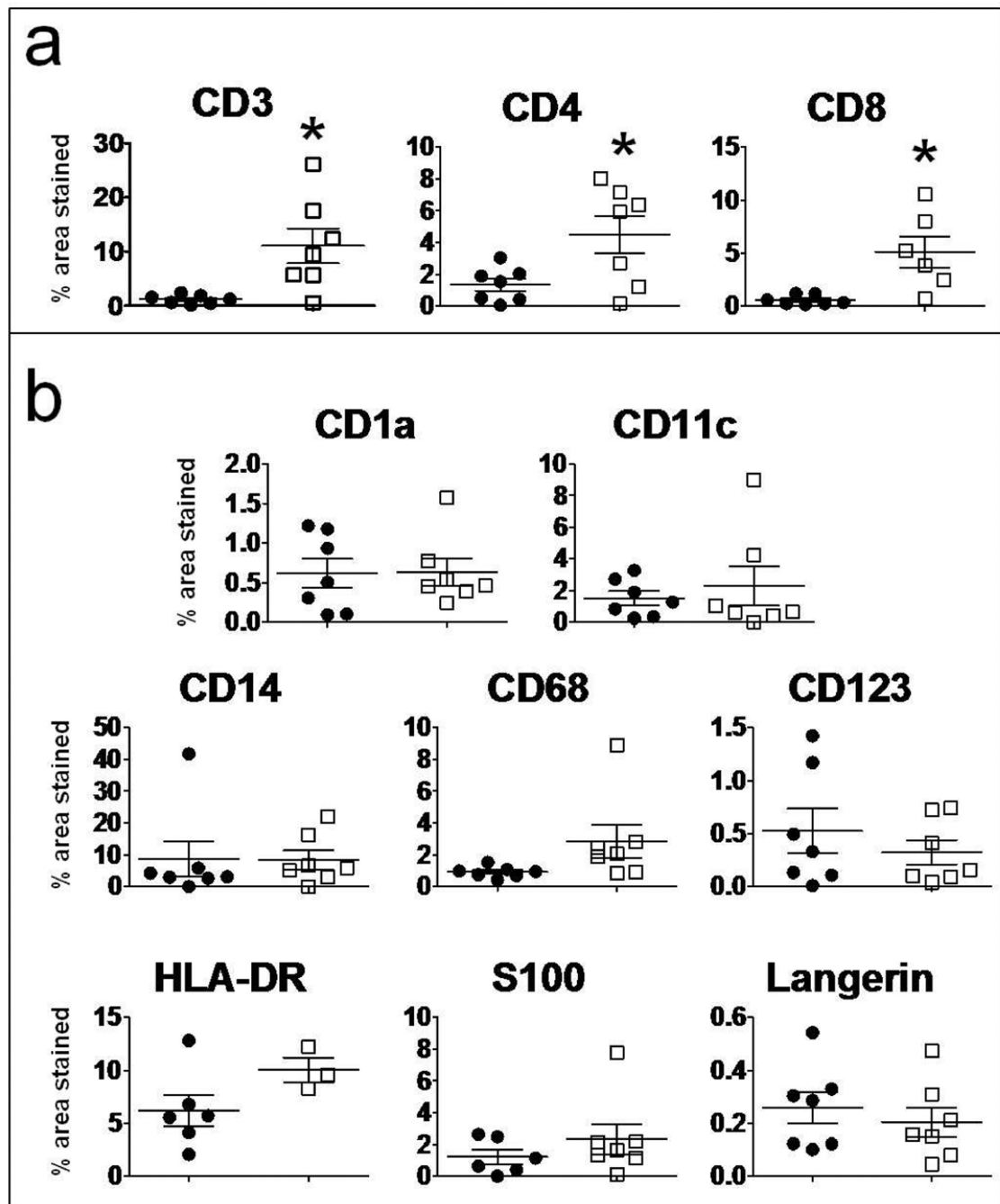

Figure 2. Immune biomarkers in local tumor sites

Skin sections from placebo-treated (closed circles) and imiquimod-treated (open squares) patients were assessed by IHC. Percent areas staining positive for lymphocyte markers (a) and monocyte/macrophage/dendritic cell lineage markers (b) were quantitated using Image Pro software. Means \pm SEM are shown, N=7 for all groups except CD8-imiquimod (6), HLA-DR-placebo (6), and HLA-DR-imiquimod (3). P values for CD3=0.01, CD4=0.03, CD8=0.01.

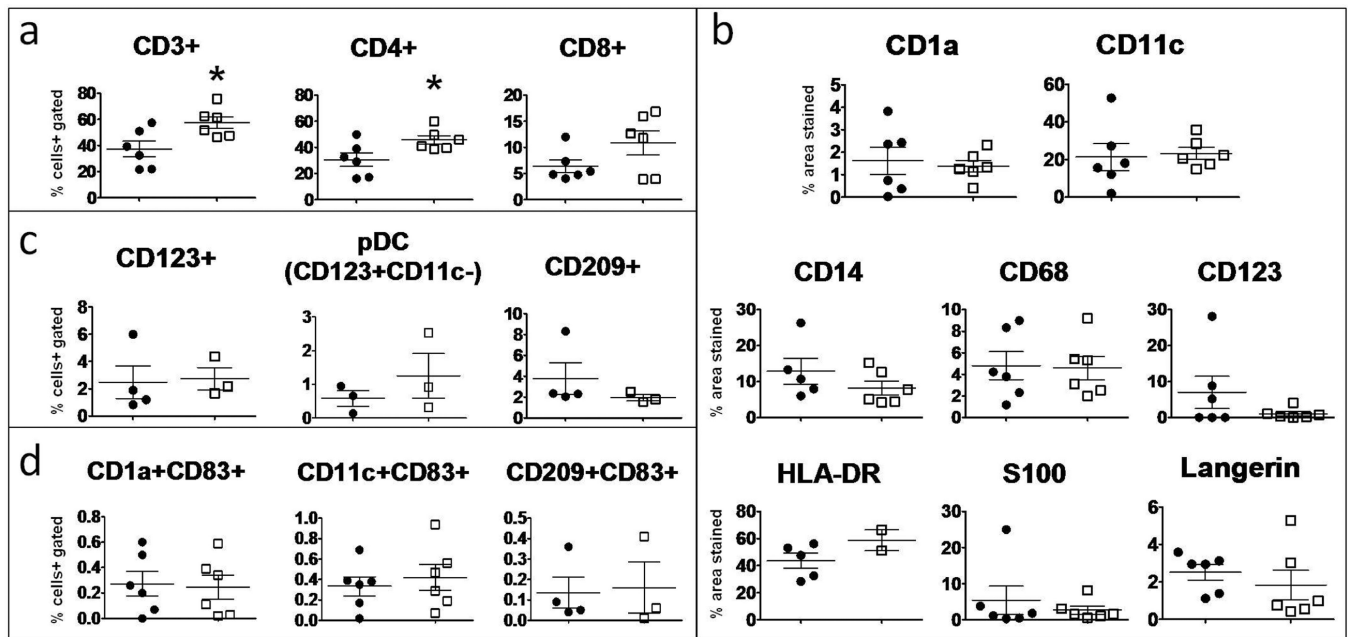

Figure 3. Immune biomarkers in primary sentinel lymph nodes, by flow cytometry or IHC

Lymph node sections and single cell suspensions from placebo-treated (closed circles) and imiquimod-treated (open squares) patients were assessed by IHC and flow cytometry, respectively. Lymphocytes were quantitated by flow cytometry (a), monocyte/macrophage/DC lineage cells were quantitated by IHC (b) or flow cytometry (c), and activation markers on monocyte/DC cells were quantitated by flow cytometry (d). Means \pm SEM are shown, N=6 for all groups except in: (b) CD14-placebo (5), HLA-DR-placebo (5), and HLA-DR-imiquimod (2); (c) all subgroups were 4 or 3; (d) CD209/CD83 was 4 and 3. P values in (a) for CD3=0.02, CD4=0.04, CD8=0.12.

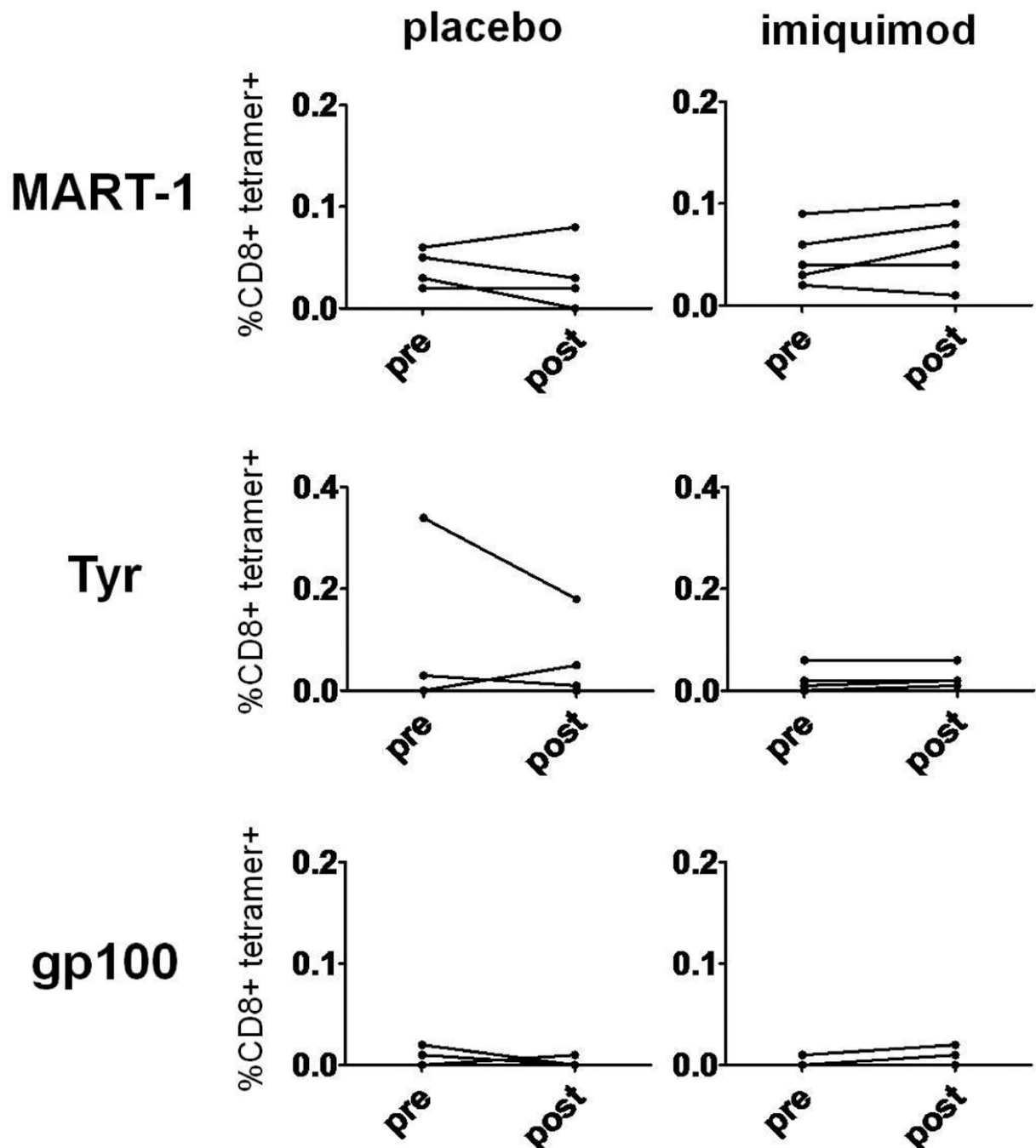

Figure 4. Tetramer staining of PBMC CD8+ lymphocytes following imiquimod or placebo treatment

Lymphocyte-enriched PBMC fractions from HLA-A*0201-positive patients (4 placebo-treated, 5 imiquimod-treated) were assessed for recognition of HLA-A*0201-binding melanoma epitopes derived from MART-1, tyrosinase, or gp100, by tetramer staining. Differences between pre- and post-treatment were assessed per individual, and placebo- and imiquimod-treated group differences compared using the Wilcoxon signed-rank test.