## **UC Riverside**

# **UC Riverside Previously Published Works**

#### **Title**

Acute Pancreatitis in a Patient Taking Semaglutide

#### **Permalink**

https://escholarship.org/uc/item/8np2416w

#### **Journal**

Cureus, 15(8)

#### **ISSN**

2168-8184

#### **Authors**

Patel, Femina Gan, Arnold Chang, Karen et al.

#### **Publication Date**

2023-08-19

#### DOI

10.7759/cureus.43773

### **Copyright Information**

This work is made available under the terms of a Creative Commons Attribution License, available at https://creativecommons.org/licenses/by/4.0/

Peer reviewed

DOI: 10.7759/cureus.43773

# Acute Pancreatitis in a Patient Taking Semaglutide

Femina Patel $^{1}$ , Arnold Gan $^{2}$ , Karen Chang $^{3}$ , Kenneth J. Vega $^{4}$ 

1. Internal Medicine, University of California Riverside, Riverside, USA 2. Internal Medicine, University of Southern California, Los Angeles, USA 3. Gastroenterology and Hepatology, University of California Riverside School of Medicine, San Bernardino, USA 4. Gastroenterology and Hepatology, Augusta University Medical College of Georgia, Augusta, USA

Corresponding author: Femina Patel, dr.feminap@gmail.com

# Published 08/19/2023 © Copyright 2023

**Review began** 08/03/2023 **Review ended** 08/14/2023

Patel et al. This is an open access article distributed under the terms of the Creative Commons Attribution License CC-BY 4.0., which permits unrestricted use, distribution and reproduction in any medium, provided the original author and source are credited.

#### **Abstract**

The Semaglutide and Cardiovascular Outcomes in Patients with Type 2 Diabetes (SUSTAIN-6) trial showed that semaglutide, a glucagon-like peptide-1 receptor agonist (GLP-1 RA), is effective in managing type 2 diabetes by stimulating insulin secretion and promoting weight loss. Though recent evidence suggests no increased risk of acute pancreatitis (AP) with subcutaneous semaglutide use, some studies report an increase in pancreatic inflammation with GLP-1 RAs. We present a case of AP in a patient recently started on subcutaneous semaglutide for type 2 diabetes. As GLP-1 RA use increases, clinicians should be aware of their potential to cause acute pancreatitis.

Categories: Family/General Practice, Internal Medicine, Gastroenterology

Keywords: post-cholecystectomy, abdominal pain, glucagon-like peptide-1 receptor agonist, semaglutide, acute pancreatitis

#### Introduction

In the United States, the total cost of treating chronic diseases such as type 2 diabetes, hypertension, dyslipidemia, stroke, and coronary heart disease associated with obesity is approximately \$1.72 trillion in a single year [1]. Glucagon-like peptide-1 receptor agonists (GLP-1 RAs) are antidiabetic medications that have successfully improved glycemic control in adults with type 2 diabetes mellitus (T2DM), facilitated weight loss, and reduced blood pressure [2-4]. Semaglutide, sold under the brand name Ozempic and Wegovy, is a popular GLP-1 RA that is administered subcutaneously once weekly. In June 2021, after being FDA-approved for weight reduction among patients with a body mass index of 27 or more with weight-related comorbidities, it is now more frequently prescribed by clinicians [4]. In addition, trials have shown semaglutide to be efficacious in reducing the rate of nonfatal myocardial infarction (MI), nonfatal cerebrovascular events, and cardiovascular death in T2DM patients [2].

Medication-induced acute pancreatitis (AP) is an adverse effect commonly associated with certain diuretics, anticonvulsants, and immunosuppressants. There have been cases of AP reported secondary to GLP-1RA use [5-10], but recent studies suggest there is no increased risk of AP with subcutaneous semaglutide use compared with non-users [11-13]. As semaglutide is the cornerstone in T2DM and weight management, careful risk/benefit consideration of drug continuation in patients with active or increased risk of AP should be performed. Here we present a case of AP in a diabetic patient who recently started on subcutaneous semaglutide for glycemic control.

#### **Case Presentation**

The patient is a 61-year-old female with a medical history significant for T2DM, hypertension, depression, and obesity (BMI 48.87). Long-standing outpatient medications consisted of metformin 500 mg twice daily, zolpidem 50 mg daily, lisinopril 10 mg daily, and atorvastatin 10 mg daily all by mouth as well as semaglutide 0.5 mg once weekly two months prior.

She presented to the emergency department with complaints of sudden onset abdominal pain that developed the previous day. Pain was described as severe and located in the right upper quadrant with radiation to her back. The patient denied any alcohol use, tobacco use, recreational drug use, or recent abdominal injury. Past surgical history was significant for cholecystectomy five years ago. All vitals were within normal limits, except for an elevated blood pressure of 178/80 mmHg. Complete blood count (CBC) and complete metabolic panel (CMP) were unremarkable, aside from elevated liver enzymes, aspartate aminotransferase (AST) 324 IU/L (normal range: 10-40 IU/L); alanine aminotransferase (ALT) 140 IU/L (normal range: 7-56 IU/L) and elevated lipase level (4,986; normal range: 10-140 U/L). Hepatitis serology was negative. Hemoglobin A1C was measured to be 5.9%. Computed tomography of the abdomen and pelvis with intravenous contrast revealed no acute abnormality (Figure 1).

#### **Cureus**

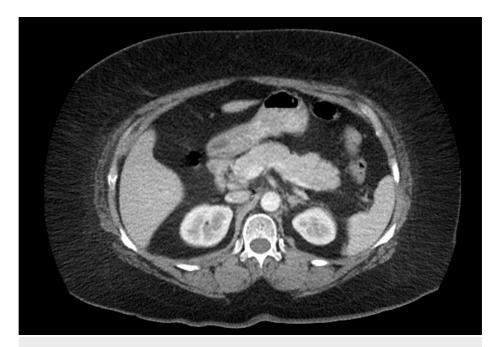

FIGURE 1: Computed tomography (CT) scan of the abdomen and pelvis with contrast showed no pancreatic pathology.

Due to characteristic abdominal pain and elevated lipase, she was diagnosed with acute pancreatitis. Magnetic resonance cholangiopancreatography (MRCP) was performed on hospital day 2 which did not show stones or any other findings suggestive of biliary tree pathology (Figure 2).

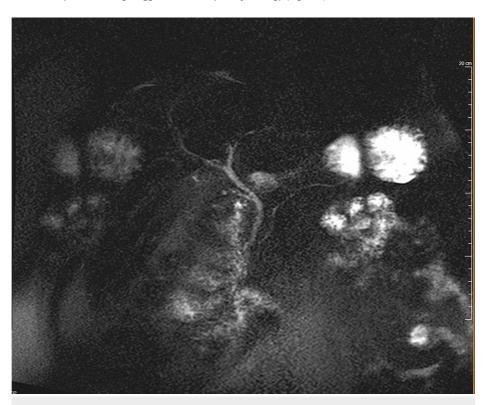

FIGURE 2: Magnetic resonance cholangiopancreatography (MRCP) showing a normal caliber common bile duct, pancreatic duct, and a remnant cystic duct status post cholecystectomy.

The following day, the patient tolerated a solid diet and was discharged with the recommendation to not

#### **Cureus**

restart semaglutide. At her follow-up visit three months later, she remains without recurrence of abdominal pain.

#### **Discussion**

Subcutaneous semaglutide, a GLP-1 RA, is becoming more favored for glycemic control use among T2DM patients due to its additional weight loss properties, reduced risk of hypoglycemia, and once-weekly administration. These antidiabetic agents exert their therapeutic effects by potentiating glucose-dependent insulin secretion while simultaneously reducing glucagon release from pancreas [14], decreasing blood glucose levels. The direct stimulation of glucagon-like peptide 1 receptors located on pancreatic exocrine duct cells and pancreatic islet beta cells is hypothesized to cause acute or chronic pancreatitis by promoting hyperplasia, leading to increased pancreatic weight and exocrine duct occlusion [15-16].

There have been numerous reports linking GLP-1 RAs to the development of AP, chronic pancreatitis (CP), and pancreatic adenocarcinoma [5-10]. The Semaglutide and Cardiovascular Outcomes in Patients with Type 2 Diabetes (SUSTAIN-6) trial illustrated subcutaneous semaglutide was associated with AP at similar rates to placebo controls [2]. However, other studies have shown conflicting results [17]. Because AP associated with GLP-1 RAs might present atypically, the true prevalence may be higher due to underreporting. In addition, given the nature of observational studies, data could have been confounded since diabetic patients with indication for GLP-1 RA therapy often have concomitant risk factors for acute pancreatitis, such as obesity, longer diabetes duration, and being on other medications that independently increase pancreatitis risk.

Our patient had a medical history significant for obesity and well-controlled T2DM, known risk factors for acute pancreatitis. Patients diagnosed with diabetes mellitus have a 74% increased risk of AP, whereas association with CP was found to be unclear [18]. This patient, who started weekly semaglutide 0.5 mg two months prior, did not report the typical history associated with AP, such as recent ethanol use, abdominal trauma, steroid use, viral infection, or autoimmune disease. Furthermore, laboratory workup was negative for hypercalcemia, hypertriglyceridemia, or leukocytosis. Imaging studies were also negative for biliary pathology. The combination of recent semaglutide use, lack of classic history findings of AP, remarkably elevated lipase levels, and negative imaging findings points towards subcutaneous semaglutide as the most likely perpetrator of this patient's AP.

Although the SUSTAIN-6 trial illustrates that diabetic patients taking subcutaneous semaglutide are not at increased risk of developing acute pancreatitis, clinicians may need to consider discontinuation of this GLP-1 receptor agonist in patients who present with AP while taking this class of medication, particularly if they have other risk factors for acute pancreatitis.

#### **Conclusions**

Clinicians should be suspicious of medication-associated AP in patients recently started on subcutaneous semaglutide, a GLP-1 RA, who present with AP along with unremarkable workup. Treatment of this condition consists of prompt discontinuation of subcutaneous semaglutide and initiation of therapeutic interventions for AP based on severity. Additionally, subcutaneous semaglutide should be cautiously prescribed in diabetic populations with increased risk factors for AP.

#### **Additional Information**

#### **Disclosures**

**Human subjects:** Consent was obtained or waived by all participants in this study. **Conflicts of interest:** In compliance with the ICMJE uniform disclosure form, all authors declare the following: **Payment/services info:** All authors have declared that no financial support was received from any organization for the submitted work. **Financial relationships:** All authors have declared that they have no financial relationships at present or within the previous three years with any organizations that might have an interest in the submitted work. **Other relationships:** All authors have declared that there are no other relationships or activities that could appear to have influenced the submitted work.

#### References

- 1. Waters H, Graf M: America's Obesity Crisis: The Health and Economic Costs of Excess Weight . Milken Institute, Santa Monica; 2018.
- Marso SP, Bain SC, Consoli A, et al.: Semaglutide and cardiovascular outcomes in patients with type 2 diabetes. N Engl J Med. 2016, 375:1834-44. 10.1056/NEJMoa1607141
- Li J, He K, Ge J, Li C, Jing Z: Efficacy and safety of the glucagon-like peptide-1 receptor agonist oral semaglutide in patients with type 2 diabetes mellitus: a systematic review and meta-analysis. Diabetes Res Clin Pract. 2021, 172:108656. 10.1016/j.diabres.2021.108656
- Trujillo JM, Nuffer W, Smith BA: GLP-1 receptor agonists: an updated review of head-to-head clinical studies. Ther Adv Endocrinol Metab. 2021, 12:2042018821997320. 10.1177/2042018821997320
- $5. \quad \text{Alves C, Batel-Marques F, Macedo AF: A meta-analysis of serious adverse events reported with exenatide} \\$

#### Cureus

- and liraglutide: acute pancreatitis and cancer. Diabetes Res Clin Pract. 2012, 98:271-84. 10.1016/j.diabres.2012.09.008
- Elashoff M, Matveyenko AV, Gier B, Elashoff R, Butler PC: Pancreatitis, pancreatic, and thyroid cancer with glucagon-like peptide-1-based therapies. Gastroenterology. 2011, 141:150-6. 10.1053/j.gastro.2011.02.018
- Singh S, Chang HY, Richards TM, Weiner JP, Clark JM, Segal JB: Glucagonlike peptide 1-based therapies and risk of hospitalization for acute pancreatitis in type 2 diabetes mellitus: a population-based matched casecontrol study. JAMA Intern Med. 2013, 173:534-9. 10.1001/jamainternmed.2013.2720
- 8. Giorda CB, Nada E, Tartaglino B, Marafetti L, Gnavi R: A systematic review of acute pancreatitis as an adverse event of type 2 diabetes drugs: from hard facts to a balanced position. Diabetes Obes Metab. 2014, 16:1041-7. 10.1111/dom.12297
- Shetty R, Basheer FT, Poojari PG, Thunga G, Chandran VP, Acharya LD: Adverse drug reactions of GLP-1 agonists: a systematic review of case reports. Diabetes Metab Syndr. 2022, 16:102427. 10.1016/j.dsx.2022.102427
- Liu L, Chen J, Wang L, Chen C, Chen L: Association between different GLP-1 receptor agonists and gastrointestinal adverse reactions: a real-world disproportionality study based on FDA adverse event reporting system database. Front Endocrinol (Lausanne). 2022, 13:1043789. 10.3389/fendo.2022.1043789
- Giorda CB, Sacerdote C, Nada E, Marafetti L, Baldi I, Gnavi R: Incretin-based therapies and acute pancreatitis risk: a systematic review and meta-analysis of observational studies. Endocrine. 2015, 48:461-71. 10.1007/s12020-014-0386-8
- Storgaard H, Cold F, Gluud LL, Vilsbøll T, Knop FK: Glucagon-like peptide-1 receptor agonists and risk of acute pancreatitis in patients with type 2 diabetes. Diabetes Obes Metab. 2017, 19:906-8.
   10.1111/dom.12885
- 13. Cao C, Yang S, Zhou Z: GLP-1 receptor agonists and pancreatic safety concerns in type 2 diabetic patients: data from cardiovascular outcome trials. Endocrine. 2020, 68:518-25. 10.1007/s12020-020-02223-6
- Drucker DJ: Mechanisms of action and therapeutic application of glucagon-like peptide-1. Cell Metab. 2018, 27:740-56. 10.1016/j.cmet.2018.03.001
- 15. Knapen LM, de Jong RG, Driessen JH, et al.: Use of incretin agents and risk of acute and chronic pancreatitis: a population-based cohort study. Diabetes Obes Metab. 2017, 19:401-11. 10.1111/dom.12833
- Thomsen RW, Pedersen L, Møller N, Kahlert J, Beck-Nielsen H, Sørensen HT: Incretin-based therapy and risk of acute pancreatitis: a nationwide population-based case-control study. Diabetes Care. 2015, 38:1089-98. 10.2337/dc13-2983
- Faillie JL, Babai S, Crépin S, et al.: Pancreatitis associated with the use of GLP-1 analogs and DPP-4 inhibitors: a case/non-case study from the French Pharmacovigilance Database. Acta Diabetol. 2014, 51:491-7. 10.1007/s00592-013-0544-0
- 18. Aune D, Mahamat-Saleh Y, Norat T, Riboli E: Diabetes mellitus and the risk of pancreatitis: a systematic review and meta-analysis of cohort studies. Pancreatology. 2020, 20:602-7. 10.1016/j.pan.2020.03.019