# UC Davis UC Davis Previously Published Works

## Title

Nasopulmonary mites (Acari: Halarachnidae) as potential vectors of bacterial pathogens, including Streptococcus phocae, in marine mammals

## Permalink

https://escholarship.org/uc/item/9cc896pb

Journal PLOS ONE, 17(6)

**ISSN** 1932-6203

# Authors

Pesapane, Risa Chaves, Andrea Foley, Janet <u>et al.</u>

## **Publication Date**

2022

# DOI

10.1371/journal.pone.0270009

# **Copyright Information**

This work is made available under the terms of a Creative Commons Attribution License, available at <u>https://creativecommons.org/licenses/by/4.0/</u>

Peer reviewed



# GOPEN ACCESS

**Citation:** Pesapane R, Chaves A, Foley J, Javeed N, Barnum S, Greenwald K, et al. (2022) Nasopulmonary mites (Acari: Halarachnidae) as potential vectors of bacterial pathogens, including *Streptococcus phocae*, in marine mammals. PLoS ONE 17(6): e0270009. https://doi.org/10.1371/ journal.pone.0270009

Editor: Shawky M. Aboelhadid, Beni Suef University Faculty of Veterinary Medicine, EGYPT

Received: January 4, 2022

Accepted: June 1, 2022

Published: June 16, 2022

**Copyright:** © 2022 Pesapane et al. This is an open access article distributed under the terms of the Creative Commons Attribution License, which permits unrestricted use, distribution, and reproduction in any medium, provided the original author and source are credited.

**Data Availability Statement:** All relevant data are within the paper and its <u>Supporting Information</u> files.

**Funding:** RP and JF received funding from the Sea Otter Foundation and Trust (https://

seaotterfoundationtrust.org/) for this work. The funders had no role in study design, data collection and analysis, decision to publish, or preparation of the manuscript. RESEARCH ARTICLE

Nasopulmonary mites (Acari: Halarachnidae) as potential vectors of bacterial pathogens, including *Streptococcus phocae*, in marine mammals

Risa Pesapane<sup>1,2\*</sup>, Andrea Chaves<sup>3</sup>, Janet Foley<sup>3</sup>, Nadia Javeed<sup>3</sup>, Samantha Barnum<sup>3</sup>, Katherine Greenwald<sup>4</sup>, Erin Dodd<sup>4</sup>, Christine Fontaine<sup>5</sup>, Padraig Duignan<sup>5</sup>, Michael Murray<sup>6</sup>, Melissa Miller<sup>4</sup>

1 Department of Veterinary Preventive Medicine, College of Veterinary Medicine, The Ohio State University, Columbus, Ohio, United States of America, 2 School of Environment and Natural Resources, College of Food, Agricultural, and Environmental Science, The Ohio State University, Columbus, Ohio, United States of America, 3 Department of Medicine and Epidemiology, School of Veterinary Medicine, University of California Davis, Davis, California, United States of America, 4 California Department of Fish and Wildlife, Marine Wildlife Veterinary Care and Research Center, Santa Cruz, California, United States of America, 5 The Marine Mammal Center, Sausalito, California, United States of America, 6 Monterey Bay Aquarium, Monterey, California, United States of America

\* pesapane.1@osu.edu

# Abstract

Nasopulmonary mites (NPMs) of the family Halarachnidae are obligate endoparasites that colonize the respiratory tracts of mammals. NPMs damage surface epithelium resulting in mucosal irritation, respiratory illness, and secondary infection, yet the role of NPMs in facilitating pathogen invasion or dissemination between hosts remains unclear. Using 16S rRNA massively parallel amplicon sequencing of six hypervariable regions (or "16S profiling"), we characterized the bacterial community of NPMs from 4 southern sea otters (*Enhydra lutris nereis*). This data was paired with detection of a priority pathogen, *Streptococcus phocae*, from NPMs infesting 16 southern sea otters and 9 California sea lions (*Zalophus california-nus*) using nested conventional polymerase chain reaction (nPCR). The bacteriome of assessed NPMs was dominated by Mycoplasmataceae and Vibrionaceae, but at least 16 organisms with pathogenic potential were detected as well. Importantly, S. *phocae* was detected in 37% of NPM by nPCR and was also detected by 16S profiling. Detection of multiple organisms with pathogenic potential in or on NPMs suggests they may act as mechanical vectors of bacterial infection for marine mammals.

## Introduction

Nasopulmonary mites (NPMs) of the family Halarachnidae are obligate endoparasites that colonize the respiratory tract of mammals. Two genera with five extant species infest marine mammals: *Orthohalarachne* which primarily infests eared seals (Otariidae) and walrus **Competing interests:** The authors have declared that no competing interests exist.

(Odobenidae), and *Halarachne* which infests earless seals (Phocidae) and sea otters (*Enhydra lutris*) [1–5]. NPMs are viviparous [6,7] so their life cycle only consists of larvae, protonymphs, deutonymphs, and adults [2,6]. The protonymph and deutonymph stages are of such short duration that they are non-feeding and essentially inactive [6]. Adults are similarly non-motile because their well-developed tarsal claws anchor them in place [6]. In contrast, the larval stage is highly motile and hardy outside of the host [2,6] making them largely responsible for host-to-host transmission [6]. Transmission is presumed to occur via direct exchange of larval mites during close contact [6,8], but the persistence of larval mites in saline suggests environmental transmission is also plausible [2,6].

Although sometimes regarded as benign [9], NPMs can cause substantial respiratory pathology in a variety of marine mammal hosts [10–13]. Recent studies by our team concluded that nasopulmonary acariasis is an underappreciated contributor to southern sea otter (*E. lutris nereis*) morbidity and mortality, with up to one quarter of fresh dead otters necropsied between 2012 and 2017 harboring NPM [2,13,14]. In a complementary study of sympatric pinnipeds, the prevalence of NPM infestation ranged from 8.8% to 74.1% among pinniped populations [15]. The piercing mouthparts of NPMs damage surface epithelium while consuming bodily fluids [9] resulting in mucosal irritation, respiratory illness, and secondary infection [1,10–13,16]. Despite increasing reports of respiratory infection associated with mite infestation [12,13,16], the role of NPMs in facilitating or disseminating pathogens is unknown.

*Streptococcus phocae* and related beta-hemolytic Streptococcci are opportunistic bacterial pathogens of emerging importance in southern sea otters and other marine species that can invade their hosts through damaged skin or mucosa [17,18]. Infection with *S. phocae* is associated with pneumonia, abscessation, septicemia, neoplasia, and pyometra, and may facilitate co-infection by other opportunistic bacteria [17,19–21]. Opportunistic infections are significant contributors to southern sea otter mortality [14] and *S. phocae* prevalence was reportedly 40.5% within a study of minimally decomposed sea otters necropsied between 2004 and 2010 [18].

Important questions are whether NPMs promote invasion of *S. phocae* and other potential bacterial pathogens by damaging the integumentary barrier and if NPMs serve as vectors for transmission of *S. phocae* and other bacterial pathogens as they migrate between upper and lower portions of the respiratory tract and invade new hosts. The goals of this study were to (1) assess whether NPM harbor pathogens of veterinary concern and (2) determine the prevalence of *S. phocae* among NPM infesting southern sea otters and California sea lions. To explore whether there was evidence of host pathology associated with the pathogens detected in NPM, we present relevant postmortem results from in-depth necropsies conducted as part of a longitudinal study of sea otter mortality [14].

## Materials and methods

#### Mite collection

At necropsy each sea otter was classified according to the stranding date, stranding location, sex, age class; pup (<6 months), immature (6 months to <1 year), subadult (1–3 years), adult (4–10 years), and aged adult (>10 year), and nutritional condition (emaciated, poor, fair, good, excellent) [22,23]. NPMs were collected from 16 necropsied southern sea otters and 9 California sea lions from 2007 through 2017 using necropsy methods and criteria described in detail elsewhere [2,14,24]. Briefly, NPMs were gently scooped into cryovials when observed during gross necropsy of fresh or moderately decomposed carcasses. Standardized southern sea otter necropsy protocols included gross examination of the nares, rostral nasal cavity, naso-pharynx, oropharynx, soft palate, larynx, trachea, major bronchi, and lungs, and microscopic

examination of formalin-fixed tissues from the soft palate, tonsils, oropharynx, and lungs. Additional samples were collected for histopathology if indicated by the presence of moderate to severe gross pathology during necropsy. Although it is beyond the scope of the current study to list the full range of tissue samples that are routinely collected for microscopic examination as part of detailed southern sea otter necropsy, that information has been previously reported [22].

The level of sampling for each case was affected by the extent of postmortem decomposition and other factors, often with reduced sampling for more autolyzed and/or scavenged carcasses, previously frozen animals, or otters infected with the zoonotic fungal pathogen *Coccidioides immitis*. As a result, not all necropsies were comprehensive and therefore neither was NPM collection. Aerobic and/or anaerobic bacterial culture from the nares, nasopharynx, oropharynx, trachea, bronchi, lungs, and other tissues was performed as needed to determine the cause of death, assess infection severity and trace pathogen invasion from wounds or other sources within the body. Bacterial isolation and characterization were performed at the University of California Veterinary Medical Teaching Hospital as previously described [25].

Case selection for bacterial culture was moderated by the presence/absence and relative severity of pathology at gross necropsy and other factors such as the extent of postmortem decomposition, and presence of peri- or postmortem artifact that could interfere with results of bacterial culture or provide spurious results (e.g., perimortem regurgitation, seawater aspiration, or perimortem administration of broad-spectrum antibiotics as part of clinical care). Also considered was the day of necropsy; because bacterial swabs were shipped to a microbiology laboratory bacterial culture and identification, fewer cultures were performed for animals where more than 48 hours of delay were anticipated between sample collection and inoculation onto bacterial culture media. For live-stranded sea otters with NPM infestations, rhinoscopy was performed during hospitalization only when deemed necessary as part of clinical care. Live-stranded otters were only included in this study if ultimately, they died and were submitted for necropsy.

Because NPM were collected opportunistically from marine mammals that died of natural causes or were euthanized by a veterinarian for clinical reasons, this study was verbally exempt from review by the Institutional Animal Care and Use Committee at the University of California Davis. NPM samples were either immediately preserved in 70% ethanol or stored at  $-20^{\circ}$ C prior to placement in 70% ethanol. Individual mites were removed from storage vials, manually separated from any residual host tissue, rinsed with 70% ethanol, and then stored in 70% ethanol. Mites were examined using light microscopy on a stereo zoom microscope (Laxco, Mill Creek, WA) to identify stage- and species-specific anatomic features based on published morphological criteria [3,5,8,26,27]. Microscopic examination of tissue sections from formalin-fixed sea otter tissues was performed on an Olympus BX41 compound microscope and microscopic lesions were photographed using an Olympus DP73 digital camera (Olympus, San Jose, CA).

#### **DNA extraction**

Individual larval or adult NPMs were placed in sterile microcentrifuge tubes and incubated briefly at 56°C until all residual ethanol had evaporated. Sterile needles were used to pierce each NPM to aid in buffer penetration during tissue lysis. DNA extraction was performed on single mites using the QIAamp DNA Micro Kit (Qiagen, Valencia, CA) under the protocol for tissue and eluted with 40µL Buffer AE. As described below, DNA from NPMs was either subjected to nested conventional PCR detection of *S. phocae* or 16S profiling, but not both.

### **Conventional PCR**

Nested conventional polymerase chain reaction (nPCR) of the 16S ribosomal RNA (16S rRNA) gene was amplified using GoTaq Green Master Mix (2X, Promega, Madison, WI) with primers and cycling conditions as previously described [28]. PCR products were visualized on a 1.5% agarose gel stained with Gel Red (Biotium, Hayward, CA). A synthesized gBlock Gene Fragment (Integrated DNA Technologies, San Diego, CA) containing a 927 bp sequence of the 16S rRNA gene of *S. phocae* from GenBank accession AF235052 was used as a positive control. Molecular biology grade nuclease-free water served as a no-template control. Samples with a band of 900 bp were considered positive. The specificity of the primer set used in this investigation (PX1, PX2) for *S. phocae* as opposed to other beta-hemolytic Streptococcci was previously evaluated using five reference strains of *S. phocae* as positive controls, and multiple strains of each of the species *S. pyogenes*, *S. agalactiae*, *S. equi subsp. equi*, *S. equi subsp. zooepidemicus*, *S. dysgalactiae subsp. equisimilis* (serogroup G), *S. dysgalactiae subsp. dysgalactiae* (serogroup L), *S. canis*, *S. uberis*, *S. parauberis*, *S. porcinus*, *S. suis*, *S. iniae*, *S. difficilis*, and Lactococcus garvieae as negative controls [29].

## 16S profiling by 16S rRNA massively parallel amplicon sequencing

Among the 16 sea otters sampled in this study, 4 underwent detailed necropsy (Table 1) as part of a longitudinal study on sea otter mortality [14]. All cases had chronic moderate to severe nasopulmonary acariasis where larval and adult NPM were collected simultaneously, enabling comparison of the NPM bacterial community across life stages. As part of routine necropsy, subsamples of all major tissues were also collected for histopathology as previously described [22]. In some cases, additional diagnostic tests were performed, including bacterial culture, assessment of postmortem tissue or body fluids for the biotoxins domoic acid and microcystin, and screening of postmortem serum for antibodies to the apicomplexan protozoa *Toxoplasma gondii* and *Sarcocystis neurona*, as previously described [14]. Following completion of histopathology and diagnostic testing, the primary and any contributing cause(s) of death were determined for all 4 sea otters as described [14]. The relative significance of nasopulmonary acariasis relative to all other necropsy findings was noted for each case (Table 1).

Genomic DNA of 69 NPM collected from these 4 necropsied southern sea otters was normalized to a concentration of 9-12ng/µL and stored at -20C prior to amplification and sequencing for bacteriome characterization. DNA from up to 11 larvae or adult mites (Table 2) were pooled for each otter and given a unique barcode label. DNA from larvae and adults was barcoded separately, for a total of 8 pools, to enable characterization of bacterial community composition in relation to mite life stage. Sequences homologous to bacterial 16S rRNA were assembled into contigs. Library preparation was done using the Ion 165™ metagenomics kit (A26216, ThermoFisher Scientific, Waltham, MA) following manufacturer's instructions. Briefly, amplicons were made from six 16S rRNA hypervariable regions (V2, V3, V4, V67, V8, V9), then adapters and bar-codes were added. The library concentration was determined by Bioanalyzer (5067-4626, Agilent Technologies, Santa Clara, CA). Barcoded DNA from larval and adult mites from each sea otter was pooled for emulsion PCR at concentrations of 100nM each, allowing for a single sequencing workflow. Clonally amplified DNA was templated into Ion Sphere<sup>™</sup> Particles (ISPs) using the Ion Personal Genome Machine (PGM)<sup>™</sup> Hi-Q<sup>™</sup> View OT2 Kit (A30044, ThermoFisher) on the Ion OneTouch<sup>™</sup> 2 instrument, following manufacturer's instructions. ISPs were enriched on the Ion OneTouch<sup>™</sup> ES following manufacturer's instructions. Sequencing was carried out on the Ion PGM<sup>™</sup> using the Ion PGM<sup>™</sup> Hi-Q<sup>™</sup> View Sequencing kit with the Ion 314<sup>™</sup> Chip v2 following manufacturer's instructions. Briefly, the PGM<sup>™</sup> went through initialization to achieve correct pH in the

Sea otter number	4349-04	7395-15	5229-08	7139-14	
Age	Aged adult	Aged adult	Aged adult	Adult	
Sex	Female	Male	Female	Female	
Perimortem clinical history	Euthanized at admission, no antibiotic therapy	Euthanized at admission, no antibiotic therapy	Found fresh dead, no antibiotic therapy	Died within 24 h, one dose of intramuscular penicillin G total	
Bacterial culture at necropsy	None	None	Transmitter pocket & pericardial fluid (Aerobic)	Right retropharyngeal & inguinal lymph nodes (Aerobic/anaerobic)	
Culture results	N/A	N/A	Transmitter: Small #s Vibrio sp., pericardial fluid: No growth	Lymph nodes: Small #s <i>Vibrio</i> sp.& <i>E.</i> <i>coli</i> (no anaerobes)	
Primary COD	Cardiomyopathy	Cardiomyopathy	Mating trauma	Possible microcystin intoxication	
Primary sequelae	Heart failure	Heart failure	Bacterial pneumonia, septicemia	Coagulopathy & possible hepatic encephalopathy	
Secondary COD	Systemic sarcocystosis and/or toxoplasmosis	Severe dental disease	End lactation syndrome	Cardiomyopathy	
Secondary sequelae	None	None	None	Heart failure	
Tertiary COD	End lactation syndrome	Emaciation	Cerebral larva migrans	End lactation syndrome	
Tertiary sequelae	None	None	None	None	
Quaternary COD	Nasopulmonary acariasis	Nasopulmonary acariasis	Domoic acid intoxication	Nasopulmonary acariasis	
Quaternary sequelae	Regional lymphadenitis and bacterial spread	Regional lymphadenitis and bacterial spread	None	Regional lymphadenitis and bacterial spread	
Quinary COD	Cerebrum: Possible oligodendroglioma	Gastric ulcers/erosions and melena	Nasopulmonary acariasis	Domoic acid intoxication	
Quinary sequelae	None	None	Regional lymphadenitis and bacterial spread	None	
Comments	Both retropharyngeal & axillary LNs reactive on histopathology. The axillary LN contains small clumps of bacterial cocci.	Retropharyngeal LN reactive. Axillary LN not examined microscopically.	Retropharyngeal LN reactive.	Both retropharyngeal & axillary LNs reactive. Right retropharyngeal LN culture-positive for <i>Vibrio</i> spp. and <i>E.</i> <i>coli.</i>	

# Table 1. Perimortem clinical data and results of necropsy and histopathology for 4 radio-tagged southern sea otters (*Enhydra lutris nereis*) with nasopulmonary mite infestations that stranded from 2014 through 2016.

COD = cause of death, LN = lymph node.

https://doi.org/10.1371/journal.pone.0270009.t001

different wash solutions and deoxyribonucleotide triphosphates (dNTP's). The Ion 314<sup>™</sup> Chip v2 was loaded with the ISP's and the run started according to the manufacturer's directions. Generated sequences were analyzed using the Ion 16S<sup>™</sup> metagenomics analyses module within the Ion Reporter<sup>™</sup> software that enables a rapid and semi-quantitative assessment of bacterial samples.

Taxonomical assignments of Operational Taxonomic Units (OTUs) were determined by consensus from all six hypervariable 16S rRNA regions. Multiple taxonomic assignments (slash calls) were reduced to the next highest taxonomic level and condensed into a single OTU (e.g., all *Vibrio* "slash calls" became *Vibrio* sp. and were synonymized with all other genus-only *Vibrio* calls). Descriptive statistics and measures of alpha diversity were calculated using the package phyloseq in R software for statistical computing [30].

The frequency of occurrence for each bacterial taxon was calculated as the number of pools in which the taxon was present divided by the total number of pools.

Sea otter number	Number of mites (juvenile/adult)	Number of mapped reads (juvenile/adult)	Number of OTUs <sup>a</sup> (juvenile/adult)	Month and year of stranding	Stranding location within Monterey Bay, California
4349-04	20 (10/10)	31,954 (14,057 / 17,897)	17 (9/17)	May 2015	Moss Landing
7395-15	17 (6/11)	41,029 (18,590 / 22,439)	29 (23/24)	March 2015	Moss Landing
5229-08	20 (10/10)	27,121 (12,568 / 14,553)	89 (78/60)	May 2015	Monterey Harbor
7139–14	12 (2/10)	167,647 (22,128 / 145,519)	203 (87/202)	May 2014	Monterey Harbor
Total	69 (28/41)		205 (197/303)		

Table 2. Number of nasopulmonary mites, mapped reads, and operational taxonomic units (OTUs) of bacteria generated by 16S rRNA massively parallel amplicon sequencing of mites infesting four southern sea otters (*Enhydra lutris nereis*) necropsied during 2014 and 2015 in California.

<sup>a</sup> Parentheses may include duplicate OTUs found in both pools.

https://doi.org/10.1371/journal.pone.0270009.t002

Differences in count data of mapped reads and OTUs among juvenile and adult pools were assessed using a t-test; and among sea otters using ANOVA. All statistical analyses were performed in R software for statistical computing, with p-values <0.05 considered significant.

#### Results

#### Mite identification

A total of 250 NPMs from 25 marine mammals were examined in this study. The 204 NPMs obtained from 16 southern sea otters were identified as *H. halichoeri*, whereas the 46 NPMs from 9 California sea lions were all *O. attenuata* (Table 3).

#### Streptococcus phocae detection using nPCR

A total of 181 NPMs from 25 marine mammals (Table 3) were subjected to nPCR for *S. phocae*. Of these, 58/135 NPMs (43%) from 14/16 otters (87.5%) and 9/46 NPM (19.6%) from 6/9 sea lions (66.7%) were PCR-positive for *S. phocae* (Table 3). The overall prevalence of *S. phocae* detection across all 181 NPM was 37%.

### Bacteriome description based on 16S profiling

The number of readable sequences from the 8 pools of NPM ranged from 12,568 to 145,519. A total of 267,751 mapped reads (Table 2) were initially assigned to 544 bacterial taxa. Raw Ion Reporter<sup>™</sup> results are provided in <u>S1 File</u>. After accounting for ambiguous or duplicate assignments, 205 unique bacterial taxa remained (Table 2). A full list of unique bacterial taxa can be

Table 3. Detection of <i>Streptococcus phocae</i> bacteria via conventional PCR in nasopulmonary mites collected during marine mammal necropsy in California from
2007 through 2017.

Host species	Total hosts	% hosts with PCR-positive mites (95% CI)	Mite species	Range of mites per host	Total mites	% PCR-positive mites (95% CI)
Enhydra lutris nereis	16	87.5% (60.4–97.8%)	Halarachne halichoeri	1–29	135	43% (34.6–51.8%)
Zalophus californianus	9	66.7% (30.9–91%)	Orthohalarachne attenuata	3-11	46	19.6% (9.8–34.4%)
Total	25	80% (58.7–92.4%)			181	37% (30.1–44.5%)

https://doi.org/10.1371/journal.pone.0270009.t003

OTU name	Type species	% of mapped reads
Mycoplasmataceae	Mycoplasma spp.	19.0%
Mycoplasmataceae		15.1%
Vibrionaceae	Vibrio spp.	14.5%
Staphylococcaceae	Staphylococcus schleiferi	7.7%
Pasteurellaceae	Pasteurella multocida	7.2%
Mycoplasmataceae	Mycoplasma phocidae	6.9%
Vibrionaceae		3.8%
Vibrionaceae	Photobacterium damselae	2.4%
Propionibacteriaceae	Propionibacterium acnes	2.3%
Vibrionaceae	Vibrio cyclitrophicus	2.0%

Table 4. Ten most abundant operational taxonomic units (OTUs) of bacteria detected by 16S rRNA massively parallel amplicon sequencing in pools of nasopulmonary mites infesting 4 southern sea otters (*Enhydra lutris nereis*) necropsied during 2014 and 2015 in California.

Many bacteria in NPMs could not be identified beyond the genus or family level.

https://doi.org/10.1371/journal.pone.0270009.t004

found in <u>S2 File</u>. The 10 most abundant taxa were primarily organisms from the families Mycoplasmataceae (especially *Mycoplasma phocidae*), and Vibrionaceae (especially *Vibrio cyclitrophicus* and *Photobacterium damselae*), but also included *Staphylococcus schleiferi*, *Pasteurella multocida*, and *Propionibacterium acnes* (Table 4). Together, these 10 taxa represented 80.7% of all mapped reads. Organisms from the family Mycoplasmataceae occurred most frequently and accounted for 41% of all mapped reads. Organisms from Vibrionaceae accounted for 22.7% of all mapped reads. Other taxa found in at least 5 of the 8 pools included Pasteurellaceae, Vibrionaceae, Staphylococcaceae, Flavobacteriaceae, Burkholderiaceae, Fusobacteriaceae, Moraxellaceae, and Propionibacteriaceae (Table 5). In contrast, 98 taxa representing 58 different families were unique to NPMs from a single otter identified as SO7139-14.

Table 5. Most frequent operational taxonomic units (OTUs) of bacteria detected by 16S rRNA massively parallel amplicon sequencing across 8 pools of nasopulmonary mites infesting 4 southern sea otters (*Enhydra lutris nereis*) necropsied during 2014 and 2015 in California.

OTU name	Frequency of occurrence
Mycoplasmataceae	100%
Mycoplasma spp.	100%
Mycoplasma phocidae	87.5%
Pasteurella multocida	87.5%
Vibrionaceae	75%
Staphylococcus schleiferi	75%
Flavobacteriaceae	62.5%
Burkholderia spp.	62.5%
Fusobacterium spp.	62.5%
Moraxella spp.	62.5%
Pasteurella spp.	62.5%
Propionibacterium acnes	62.5%
Psychrobacter aestuarii	62.5%
Psychrobacter spp.	62.5%

Frequency of occurrence was calculated as the number of pools in which the taxon was present, divided by the total number of pools and expressed as a percentage.

https://doi.org/10.1371/journal.pone.0270009.t005

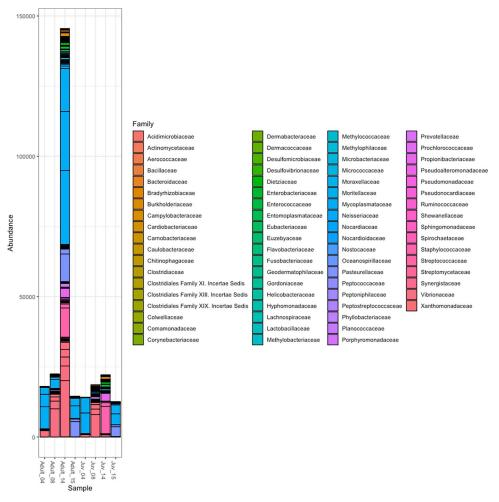

Fig 1. Plot of operational taxonomic units (OTUs) of bacteria from 8 pools of nasopulmonary mites infesting 4 southern sea otters (*Enhydra lutris nereis*) by taxonomic family.

https://doi.org/10.1371/journal.pone.0270009.g001

There were consistently more mapped reads from pools of adult NPMs than juvenile NPMs, though this trend was not statistically significant (P = 0.338). Similarly, although the pool of adult NPMs from otter SO7139-14 had considerably more bacterial taxa than any other pool (Fig 1), neither mapped reads nor OTU count differed significantly by NPM life stage (P = 0.596) or by otter (P = 0.419).

A total of 16 organisms with known or suspected pathogenic potential were identified among the 205 unique OTUs (Table 6), many of which impact the respiratory system of marine mammals and some that can infect humans. Notably, *S. phocae* was detected in both the juvenile and adult pools of NPM from otter SO7139-14.

#### Sea otter pathology

Findings from gross necropsy and histopathology for the 4 sea otters where NPM were collected for bacteriome assessment are summarized in <u>Table 1</u>. In all cases, chronic NPM infestation was considered a contributing cause of death. The regional (draining) lymph nodes were enlarged and chronically inflamed, and bacterial spread to a regional lymph node was confirmed microscopically in one case (<u>Table 1</u>). All three female sea otters in the sample also had

Phylum	OTU	Hosts	Isolation location	Associated pathology	Reference
Actinobacteria	Arcanobacterium phocae	Sea otters, seals, sea lions, elephant seals, dolphins	Respiratory system, systemic	Pneumonia, septicemia, inflammation, abscess, <b>fatal</b> lesions in sea otters	[31,32]
Bacteroidetes	Ornithobacterium rhinotracheale	Poultry, wild birds	Respiratory system	Airsacculitis, pneumonia	[33,34]
Firmicutes	Clostridium perfringens	Sea otters, marine invertebrates	Digestive system	Necrotizing enteritis, fatal lesions in sea otters	[ <u>14,25,35</u> ]
	Helcococcus ovis	Livestock, horses	Respiratory system, circulatory system	Pneumonia, inflammation	[36-39]
	Staphylococcus schleiferi	Sea otters, seals, penguins, dogs, humans, wild birds	Systemic	Inflammation, abscess, <b>fatal</b> lesions in sea otters	[14,40]
	Streptococcus dysgalactiae	Whales, fish, livestock, humans	Systemic	Septicemia, necrotic ulcers, inflammation, abscess	[ <u>41,42]</u>
	Streptococcus phocae	Sea otters, Steller sea lions and other pinnipeds, salmonids, mink,	Respiratory system, systemic	Pneumonia, septicemia, neoplasia, pyometra, <b>fatal lesions in sea</b> otters	[ <u>14,18,43</u> – <u>49</u> ]
Fusobacteria	Fusobacterium mortiferum	Humans	Respiratory system, digestive system	Abscess, septicemia	[50,51]
	Fusobacterium necrophorum	Sea otters, livestock, antelope, marsupials, humans	Respiratory system	Necrobacillosis, pneumonia, <b>fatal</b> lesions in sea otters	[14,50-57]
Proteobacteria	Helicobacter sp.	Sea otters, seals, sea lions, fur seals, dolphins, wild birds	Digestive system	Ulcers	[58-63]
	<i>Campylobacter</i> sp.	Sea otters, seals, elephant seals	Digestive system	Inflammation, <b>fatal lesions in sea</b> otters	[14,25,64,65]
	Mannheimia varigena	Cattle, sheep, swine, leeches, coral	Respiratory system, digestive system	Inflammation	[ <u>66–68]</u>
	Pasteurella multocida	Sea otters, seals, sea lions, walrus, livestock, dogs, cats, poultry and wild birds, rabbits, chimpanzees, komodo dragons	Respiratory system	Pneumonia, septicemia, inflammation, <b>fatal lesions in sea</b> otters	[ <u>14,40,69</u> – <u>73</u> ]
	Photobacterium damselae	Crustaceans, mollusks, cetaceans, humans, sharks, seafood	Systemic	Bacteremia, septicemia, necrotizing fasciitis	[74,75]
	Vibrio parahaemolyticus	Sea otters, dolphins, shrimp, fish, humans	Systemic, digestive system	Cholera, <b>fatal lesions in sea otters</b>	[ <u>14,25,76</u> – <u>81</u> ]
Tenericutes	Mycoplasma phocidae	Seals	Respiratory system, systemic	Inflammation, ulcers	[82-85]

# Table 6. Operational taxonomic units (OTUs) of bacteria with suspected or confirmed pathogenic potential detected in nasopulmonary mites from southern sea otters (*Enhydra lutris nereis*) necropsied in California during 2014 and 2015.

https://doi.org/10.1371/journal.pone.0270009.t006

mating-associated facial trauma, including nose wounds that could contribute to observed respiratory and lymph node pathology and bacterial spread.

In all cases, larval mites were most numerous in the rostral nasal cavity at gross necropsy, while adults were common in the nasopharynx, oropharynx, larynx, and trachea, where they remained attached to the mucosa. In some cases, abundant mucopurulent and sparsely hemorrhagic fluid surrounded the attached adult mites in the nasopharynx (Fig 2A); similar fluid was sometimes present in the nasal cavity, trachea, and bronchi. The nasopharyngeal mucosa was diffusely red and mildly edematous. Attached adults sometimes formed a continuous mass of mites covering the ventral and lateral nasopharyngeal mucosa (Fig 2A and 2B), with additional mites in the trachea and bronchi. The regional lymph nodes, especially the retropharyngeal and axillary lymph nodes, were often moderately to markedly enlarged, solid on palpation, and tan or tan-red-mottled. Sea otters with chronic, severe mite infestations often had one or more small (2–4 mm diameter), well-circumscribed, flat or mildly depressed white spots scattered throughout the pulmonary pleura.

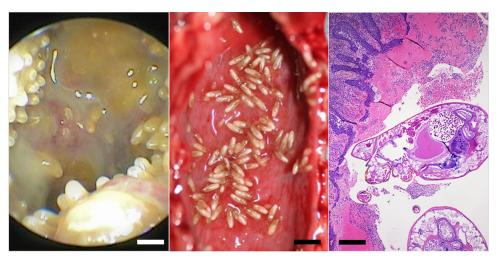

**Fig 2. Examples of pathology associated with nasopulmonary mite infestations in southern sea otters (***Enhydralutris nereis***<b>).** (A) Example rhinoscopic view of the nasopharynx from a live southern sea otter infested with nasopulmonary mites, showing abundant mucopurulent and variably hemorrhagic fluid surrounding adult nasopulmonary mites covering the ventral and lateral nasopharyngeal mucosa (Bar = 0.75 mm); (B) Diffusely inflamed, congested and mildly edematous nasopharyngeal mucosa in a necropsied sea otter with severe nasopulmonary mite infestation (Bar = 4 mm); (C) Example microscopic view of adult nasopulmonary mites attached to an inflamed, edematous and hemorrhagic nasopharyngeal mucosa (Hematoxylin and eosin stain, Bar = 250 µm).

https://doi.org/10.1371/journal.pone.0270009.g002

On histopathology the nasopharyngeal mucosa was often diffusely inflamed, congested and mildly edematous (Fig 2C). The inflammatory infiltrate was composed of neutrophils, plasma cells, lymphocytes, macrophages, and sparse eosinophils, often accompanied by patchy submucosal hemorrhage. Transmigrating neutrophils were common in the mucosa, and numerous neutrophils were admixed with proteinaceous fluid and hemorrhage in the nasopharyngeal lumen. The dorsal soft palate in sea otters is lined by a thin layer of pseudostratified columnar epithelium, sometimes with small patches of ciliated pseudostratified columnar epithelium, depending on the sample location. Where adult mites were densely packed along the dorsal soft palate, the pseudostratified columnar epithelium exhibited an irregular, shaggy appearance with sparse surface erosion and patchy squamous metaplasia. The regional lymph nodes, especially the retropharyngeal and axillary lymph nodes exhibited chronic lymphadenitis, characterized by mild to moderate numbers of neutrophils, plasma cells, lymphocytes and macrophages within the capsule, trabeculae, lymphatics and subcapsular and medullary sinuses (Fig 3A). The lymph node capsule was often mildly thickened and fibrotic. This chronic inflammation was associated with moderate diffuse paracortical lymphoid hyperplasia (Fig 3A). The tonsils were often enlarged and inflamed, with moderate lymphoid hyperplasia.

Bacterial culture was performed at necropsy for one of the four sea otters (Table 1); in this case the retropharyngeal lymph node was culture-positive for *Vibrio* spp. and *E. coli*. The axillary lymph node of another otter contained small clumps of bacterial cocci arranged in chains (putative streptococci) on histopathology (Fig 3B).

## Discussion

NPM are common respiratory parasites of marine mammals that cause pulmonary irritation and impairment [10–13]. Although NPM often co-occur with bacterial infection [12,13,16], their role in the transmission of bacteria had not been explored. In this study, NPM were collected from both southern sea otters and California sea lions during necropsy to determine

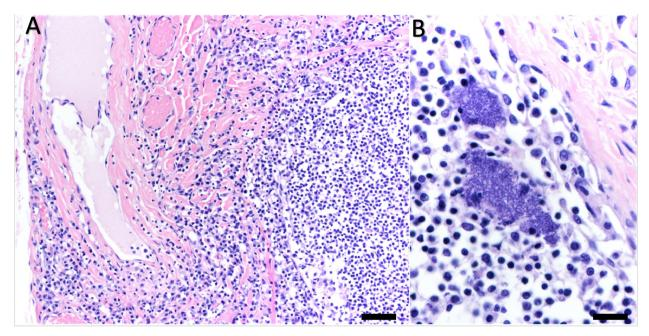

Fig 3. Microscopic views of perinasal draining lymph nodes from southern sea otters (*Enhydra lutris nereis*) with nasopulmonary mite infestations. (A) Chronically inflamed retropharyngeal lymph node with lymphatic dilation (top left) and marked expansion of the lymph node capsule by a mixed inflammatory infiltrate (left). (B) Inflamed axillary lymph node containing two dense clusters of bacterial cocci (putative streptococci) in the superficial cortex. Both sections hematoxylin and eosin stain, Bar =  $100 \mu m$  (A) and  $40 \mu m$  (B).

https://doi.org/10.1371/journal.pone.0270009.g003

whether they harbored bacterial organisms with known pathogenic potential in marine mammals. PCR was used to directly detect *S. phocae* in NPM from both sea otters and sea lions as a specific pathogen of interest whereas 16S profiling was used to investigate the broader bacteriome of pools of larval or adult NPM from a subset of sea otters. This subset of otters was chosen because sufficient numbers of both NPM life stages were collected simultaneously, allowing for comparison of bacterial community between life stages.

More than one third of NPMs sampled were positive for *S. phocae* using nPCR, and most marine mammal hosts harbored mites that were *S. phocae* positive. The primers used in the current study were previously demonstrated as effective at distinguishing *S. phocae* from other closely related beta-hemolytic Streptococci [29]. For one otter, *S. phocae* was successfully detected in *H. halichoeri* using both 16S profiling and nPCR.

Beta-hemolytic streptococci, including *S. phocae* are some of the most common opportunistic bacterial pathogens of southern sea otters and other marine mammals [14]. These bacteria commonly colonize damaged skin, often resulting in abscessation, bacteremia, or sepsis [18] and have been associated with fatal lesions in otters [35]. Breaks in host integument due to trauma and other causes was significantly associated with risk of infection in an epidemiologic study of *S. phocae* in sea otters [18]. Internal lesions were assessed cumulatively as perforations in the mucosa of the gastrointestinal, respiratory, or urogenital tract. However, specific associations with NPM infestation were not assessed, and NPMs were reported during gross necropsy or in archival photos in only four *S. phocae*-positive otters as part of that prior study [18]. An insufficient number of individuals with NPM-associated lesions were included in the prior study to conclude whether mucosal damage from NPMs facilitates infection with *S. phocae*. Interestingly, *S. phocae* and other beta-hemolytic streptococci are commonly isolated from the nares and nasopharynx at necropsy, including nose wounds of adult female sea otters that develop as a result of copulatory activity (M. Miller, unpub. data). In addition, for one of the four sampled sea otters in the current study (an adult female with a nose wound and severe NPM infestation), a regional lymph node contained small clumps of bacterial cocci arranged in chains (putative streptococci) on histopathology (Fig 3B). Additional studies are needed to clarify the relationship between NPM infestation and the potential for spread of *S. phocae* and other beta-hemolytic Streptococci within and between sea otters and other marine mammals.

The bacteriome of the *H. halichoeri* sampled in this study was dominated by organisms from the family Mycoplasmataceae, a family consisting of Mycoplasma and Ureaplasma genera. These small, pleomorphic bacteria lack a cell wall [86] and have exceptionally short genomes [87]. Many Mycoplasmataceae are pathogenic in humans and animals, including M. phocicerebrale which is associated with zoonotic skin infections (i.e. seal finger) [82]. Mycoplasma species, especially M. phocidae, have been reported in harbor seals and grey seals [83,84] and are commonly associated with infected wounds of the respiratory tract [83–85,88]. Mycoplasma phocidae has also been found on the teeth of pinnipeds and in bite wounds [84] suggesting it is an opportunist capable of causing severe infection through breaks in host integument. NPMs are found in these same pinniped species; mechanical transfer of Mycoplasma species by mites may be a route for bacterial spread between pinniped hosts, and mites may facilitate tissue infection through damage to the mucosa secondary during feeding. A majority of the Mycoplasmataceae in NPMs could not be identified beyond the genus or family level, though this is not unusual since there is a great diversity of undescribed *Mycoplasma* species, including many that are associated with respiratory disease [84,89]. Mycoplasma strains have previously been isolated from the oropharynx of southern sea otters at necropsy including a purportedly novel Mycoplasma species, for which the name Mycoplasma enhydrae sp. nov. has been proposed [90]. Given that 19% of mapped reads in the current study were Mycoplasma spp., it is highly possible that Mycoplasma enhydrae sp. nov. was present in NPM.

The second most prolific bacterial group identified in *H. halichoeri* were from the family Vibrionaceae. There have been several revisions to taxonomy within Vibrionaceae; the family currently consists of two genera, Vibrio and Photobacterium, which are motile, gram-negative bacteria that generally require seawater for growth [91]. These bacteria are commonly associated with marine and estuarine environments and are capable of infecting a wide variety of aquatic organisms [91]. Although some Vibrionaceae in NPMs could not be identified beyond the family or genus level, the species V. cyclitrophicus and P. damselae were abundant. A prior study of bacterial isolates in southern sea otters identified P. damselae in lung tissue [74]. Certain subspecies of P. damselae can cause wound infections in marine animals and hemorrhagic septicemia or severe necrotizing fasciitis in humans [75]; however, subspecies identification of P. damselae from NPMs was not possible for the current study. The fecal pathogen V. parahaemolyticus was also detected in NPMs but was not abundant. This pathogen can cause severe gastroenteritis in humans [76], and is increasingly reported among sick or stranded marine mammals [77], including sea otters [25]. A sea otter with Vibrio spp.-positive NPM in the current study (SO7139-14) was also culture-positive for Vibrio spp. in a regional lymph node (Table 1). Fatal lesions associated with Vibrio spp., including V. parahaemolyticus, have been documented in southern sea otters [14].

Numerous organisms with pathogenic potential were detected in *H. halichoeri*, including several associated with disease in sea otters and pinnipeds (Table 6). Most of these organisms are considered opportunistic pathogens that rely on breaks in host integument or mucosa, in some cases causing severe systemic disease or death. In a recent long-term study of sea otter mortality and morbidity, bacterial invasion was a primary or contributing cause of death for 12% of southern sea otters and overall 68% of otters had bacterial infection as a cause of death or sequela [14]. Seven of the pathogens detected in NPM were found to be associated with fatal lesions in that study: *S. phocae*, *P. multocida*, *Campylobacter* spp., *V. parahaemolyticus*,

*Fusobacterium necrophorum*, and *Clostridium perfringens* [14]. Some of the organisms detected in NPM also represent biological pollution of microbes from land to sea via coastal runoff [35]. Additionally, to our knowledge this is the first report of *F. mortiferum*, *Helcococcus ovis*, and *Ornithobacterium rhinotracheale* in the marine environment.

Numerous bacteria harbored by *H. halichoeri* have also been identified in other mites. Staphylococcus species have been reported in the red poultry mite (Dermanyssus gallinae), the mold or cheese mite (Tyrophagus putrescentiae), and the chigger Leptotrombidium imphalum [92-95]. Though there were several Staphyloccocus species found in H. halichoeri, the most common was S. schleiferi which is most often associated with humans and dogs but has also been reported in pinnipeds as well as numerous other animals [40]. This bacterium is thought to be primarily commensal, but some subspecies are opportunistic pathogens of humans and dogs. In sea otters, S. schleiferi has been associated with fatal lesions [14]. Pasturella multocida represented almost 7% of all mapped reads in NPM and has also been found in red poultry mites. Pasturella multocida is an economically important pathogen that causes fowl cholera in birds and pneumonia or hemorrhagic septicemia in a diversity of mammalian hosts [96] including fatal lesions in sea otters [14]. This bacterium often invades the lower respiratory tract and can spread systemically [97]. Propionibacterium acnes, a human skin commensal that can cause acne as well as other infections [98], is another abundant bacterium in NPMs that has also been detected in L. imphalum. The presence of P. acnes may represent a human contaminant in NPM or a transient, yet relevant, passenger. Interestingly, no Rickettsiales were detected in NPMs despite this bacterial order being commonly associated with terrestrial Acari [92,93,95,99,100].

Interpretations of the composition of microbial communities can vary based on the method of amplicon generation and the choice of bioinformatic pipeline used for analysis [101,102]. Characterization of dominant microbiota in the house dust mite (*Dermatophagoides farina*) microbiome varied among studies employing different approaches to amplicon generation and within a study that compared results across three different bioinformatic pipelines [101]. The 16S profiling approach used in this NPM study has been demonstrated as a superior method of characterizing microbiomes, particularly when higher sensitivity for finer resolution is desired [102]. Our findings, based on a limited sample set, suggest that approximately 80% of the NPM bacteriome is comprised of just 10 OTUs (Table 4). Similarly low bacteriome diversity has been reported in red poultry mites [92], house dust mites [101,103], and the chigger *L. imphalum* [95].

There are other possible alternative explanations for the microbiota detected in NPMs in this study that are external to NPMs. As endoparasites, NPMs are anchored into host integument so it is possible that the bacterial community reported here represents surface contamination by host microbiota. Care was taken to separate host tissue from NPMs and they were rinsed with ethanol prior to DNA extraction. Ethanol was chosen over a mild sodium hypochlorite (bleach) solution commonly used in preparing ticks for microbiome analysis [104] due to concerns that such a caustic product would damage the soft-bodied halarachnid mite specimens. However, future NPM studies should explore whether repeated washings with phosphate buffered saline [92,95,105] or DNA Away [106] are superior approaches for surface decontamination. Regardless of whether some of the bacterial taxa reported here are from the mite surface, neither the value of these bacteria, nor their association with mites, should immediately be dismissed. The mammalian skin microbiome is important to mammalian immune defense [107,108] so the surface bacteria of parasites may also play an important role in pathogen transmission and spread [109].

A primary challenge for identifying parasites as potential disease vectors is untangling parasite and host microbial communities because parasites imbibe portions of the host's microbiome during feeding or are surface contaminated when anchored in host tissues. In populations of red poultry mites, Hubert et al. [92] compared microbial communities among eggs, larvae, and engorged nymphs/adults and found *Bartonella* spp. in all life stages. These results suggest that red poultry mites are not only getting *Bartonella* bacteria from the host during feeding, but that potentially maternal (transovarial) transmission is occurring, and the parasite-pathogen relationship may continue through life stages (transstadial transmission). Comparing the bacterial communities of different mite life stages provides more information about the relationships between parasite and associated opportunistic pathogens and clarifies the potential role of parasites in disease transmission.

No significant differences in mapped reads nor OTU count were detected by NPM life stage or by otter, though our sample sizes were low for resolution at this level. Other mite bacteriome studies have detected differences in bacterial community composition between life stages. In a study of red poultry mites, Hubert et al. [92] found that counts of OTUs and bacterial diversity were 2X higher in eggs and larvae compared with adults and nymphs. Sample site also significantly influenced bacterial community composition, which the authors attributed to variations in site-specific farming practices. In a study of red poultry mites, Lima-Barbero et al. [110] reported significant differences in the composition of alphaproteobacterial microbiota by life stage and feeding status. The species composition of bacterial communities of L. *imphalum* also differed by life stage [95]. The biology of these mite species differs substantially from that of NPMs. Red poultry mites are hematophagous ectoparasites, but only nymphs and adults blood feed. Similarly, L. imphalum only blood feeds during the larval stage. Because not all life stages are parasitic, the microbiome of some life stages may be decoupled from that of the host. As obligate endoparasites, NPM consume host lymph during juvenile and adult life stages, making it difficult to distinguish between mite-specific bacteria (e.g., endosymbionts) and bacteria associated with the meal, host, or environment. Additionally, although some mites can be reared in laboratory colonies to investigate possible endosymbiotic microbes and evaluate or manipulate changes in microbial community composition [94,95,101,111], methods for in vitro propagation of NPMs have not yet been developed.

Although the bacterial community of *H. halichoeri* was largely consistent across all pools, one sample of adult mites from otter SO 7139–14 had markedly higher diversity. In contrast, the bacteriome of the pool of juvenile mites from this same otter more closely resembled that of mites from other otters. It is unclear why the bacteriome of the adult mite pool would differ from the juvenile mite pool from the same host, but it may be related to mite ontogeny. Since adults are sessile, it is possible the mite bacteriome more closely resembles the host bacteriome after longer periods of infestation.

Otter SO7139-14 stranded in poor condition and was hospitalized but died within a day of stranding. During necropsy, mild infestations of both juvenile and adult mites were noted in the oropharynx and nasopharynx; these mites were sampled for evaluation in this study. *Streptococcus phocae* was detected in mites from otter SO7139-14 on both nPCR and 16S profiling, along with several other species of *Streptococcus, Vibrio, Mycoplasma*, and every organism with pathogenic potential listed in Table 6. Lymph node cultures did not detect any aerobic bacteria, which would include *S. phocae*, but did detect very low levels of *Vibrio* spp. and *Escherichia coli*. No bacterial cocci were observed on histopathology. Notably, antibiotics were administered as part of perimortem therapy (Table 1), which could impact the results of bacterial culture and histopathology. Microcystin intoxication was suspected but was not confirmed. *Streptococcus phocae* infection was not detected on culture for any other otters in this study where mites were positive, but very limited bacterial culture was performed. Although several other *S. phocae*-positive otters were infested with NPM, no mites were available from these cases for genomic (or nPCR) testing. It is possible that chronic NPM infestation

contributed to the bacterial pneumonia and septicemia for sea otter SO5229-08, along with concurrent severe mating trauma (Table 1). Culture was not performed on the six California sea lions harboring *S. phocae*-positive NPM from this study, however three had a diagnosis of pneumonia in their perimortem medical notes.

NPM larvae are highly motile and hardy outside of the host [2,6] making them potential vectors for bacterial transmission between hosts [6]. Several mite species have been identified as biological or mechanical vectors of bacterial pathogens. Examples of biological vectors (where bacteria multiply within the mite host), are the mouse mite (*Liponyssoides sanguineus*) which transmits *Rickettsia akari* causing human rickettsialpox [112], and larval mites (chiggers) of the genus Leptotrombidium, which transmit Orientia tsutsugamushi, causing scrub typhus [95]. Although some other mite species are closely associated with bacterial infections, it is unclear whether they merely create opportunity (i.e. causing physical breaks in host tissues or inhibiting host immune responses) [107,113], mechanically contaminate the site, or serve as hosts for bacterial propagation. Examples include human hair follicle mites (Demodex folliculorum and D. brevis) which are associated with opportunistic infections of Staphylococcus aureus and Streptococcus pyogenes [114,115], sarcoptic mange mites (Sarcoptes scabiei) which cause dysbiosis of the mammalian skin microbiome and facilitates secondary bacterial infections, particularly Staphylococcus spp. [107,116], and red poultry mites (Dermanyssus gallinae) which are implicated in transmission of several bacterial and viral pathogens [93,117] including transstadial and transovarial transmission of Salmonella enteritidis [118]. Sea otters with chronic severe NPM infestation often have mucopurulent and variably bloody fluid surrounding the adult mites in the nasopharynx (Fig 2A), and this fluid can extend into the trachea and bronchi. On histopathology this fluid often contains numerous bacterial cocci and rods. In addition, the mucosal epithelium of heavily parasitized regions is roughened and irregular, with numerous tiny foci of mucosal erosion or ulceration. Collectively our data suggest that NPM may be able to transport opportunistic bacterial pathogens from host to host. In addition, through their feeding activity, these mites provide portals of bacterial entry and spread via direct mucosal damage, mite movement throughout the respiratory tract, and elicitation of mucopurulent fluid containing mites and opportunistic bacterial pathogens that can spread into the lower respiratory tract.

Even if NPMs are not biological vectors of bacterial pathogens, the detection of multiple organisms with confirmed pathogenic potential in or on NPMs appears to confirm their role as potential mechanical vectors. If larvae become contaminated with an opportunistic pathogen in one host, then spread to another host where they open tissue and contaminate the wound, this process could pose significant host health risks. Notably, many mite species demonstrate relatively low host specificity. *Halarachne halichoeri* infestations have been reported in eight marine host species [15,119,120] and *Orthohalarachne attenuata* in fourteen marine host species [15,119], suggesting broad exchange of halarachnid mites among proximate marine mammal populations [2,13,120]. As a result, NPM could mechanically or biologically vector bacteria and other pathogens within and between mammalian host species. NPM infestation could also modify the microhabitat of the upper respiratory tract to favor opportunistic bacterial pathogens.

This study represents several new contributions to the current body of mite microbiome literature. To date most mite microbiome studies have focused on ectoparasitic mites of domestic animals in terrestrial environments. Our study represents the first investigation of the microbial community of mites parasitizing wildlife hosts, of an endoparasitic mite parasitizing any host taxa, and of an acarine in the marine environment adding to a broader understanding of parasite microbiota across contexts. Our results confirm that NPM harbor *S. phocae* and other bacterial pathogens of marine mammals. Given that NPMs are globally distributed and relatively abundant across marine mammal populations [12,16,119,120], including imperiled species like the southern sea otter and the Guadalupe fur seal (*Arctocephalus philippii town-sendi*) [2,15], the potential for transmission of opportunistic bacterial pathogens is concerning. This potential for pathogen spread between animals should be considered for animal translocation programs, and co-housing of animals in rehabilitation facilities, zoos, aquaria, and oil spill response settings. Because the highly mobile larvae can survive for prolonged periods outside of the host [2,6] and the mites are both directly pathogenic and may spread bacteria between animals, aggressive facility decontamination and periodic animal treatment with acaracides is advised.

Collectively our findings contribute to an improved understanding of the host-parasite microbial community which can inform veterinary treatment, captive animal care, and animal conservation and translocation efforts. Prior captive care is a risk factor for NPM infestation in wild sea otter populations [13], and NPM parasitism can be very high in captivity without regular acaricidal treatment [1,4,121], and NPM are found in marine mammals worldwide [15,119,120]. As a result, our work has important implications for preventing pathogen transmission during captive care, oil spill response, and animal reintroduction efforts globally. Additional studies are needed to investigate the potential environmental and ecological interconnections between *H. halichoeri* mites, wild sea otters, sympatric harbor seals (another common host for *H. halichoeri*), and the various bacteria encompassed in this study. Because sea otters are a federally listed threatened species that is struggling to achieve population recovery, and animal translocation is being considered as a potential tool to facilitate recovery, this work is strongly merited. Future studies should continue to investigate NPM-host-pathogen relationships to better understand the role these mites play in bacterial infection and the significance of different bacterium in NPM for mite biology.

## Supporting information

S1 File. Raw Ion Reporter<sup>™</sup> results generated by 16S rRNA massively parallel amplicon sequencing of nasopulmonary mites infesting four southern sea otters (*Enhydra lutris nereis*) necropsied during 2014 and 2015 in California. (XLSX)

S2 File. Summary of all operational taxonomic units (OTU) of bacteria generated by 16S rRNA massively parallel amplicon sequencing of nasopulmonary mites infesting four southern sea otters (*Enhydra lutris nereis*) necropsied during 2014 and 2015 in California. (PDF)

### Acknowledgments

For their technical assistance, we thank Emir Hodzic of the Real-Time PCR Research and Diagnostics Core Facility at the University of California Davis; Tenaya Norris and Shelbi Stoudt of The Marine Mammal Center, and Francesca Batac and Angelina Reed of the California Department of Fish and Wildlife.

## **Author Contributions**

Conceptualization: Risa Pesapane, Janet Foley, Melissa Miller.

Data curation: Andrea Chaves, Samantha Barnum.

Formal analysis: Risa Pesapane.

Funding acquisition: Risa Pesapane, Melissa Miller.

**Investigation:** Risa Pesapane, Andrea Chaves, Nadia Javeed, Samantha Barnum, Katherine Greenwald, Erin Dodd, Christine Fontaine, Padraig Duignan, Michael Murray, Melissa Miller.

Methodology: Risa Pesapane, Andrea Chaves, Samantha Barnum, Melissa Miller.

Project administration: Risa Pesapane, Janet Foley.

Resources: Janet Foley.

Supervision: Risa Pesapane, Janet Foley, Padraig Duignan, Melissa Miller.

Visualization: Michael Murray.

Writing – original draft: Risa Pesapane, Andrea Chaves.

Writing – review & editing: Risa Pesapane, Janet Foley, Samantha Barnum, Katherine Greenwald, Christine Fontaine, Padraig Duignan, Melissa Miller.

#### References

- Kenyon K, Yunker C, Newell I. Nasal mites (Halarachnidae) in the sea otter. The Journal of Parasitology. 1965; 51: 960. PMID: <u>5848829</u>
- Pesapane R, Dodd E, Javeed N, Miller M, Foley J. Molecular characterization and prevalence of *Halar-achne halichoeri* in threatened southern sea otters (*Enhydra lutris nereis*). International Journal for Parasitology: Parasites and Wildlife. 2018; 7: 386–390. https://doi.org/10.1016/j.ijppaw.2018.09.009 PMID: 30370218
- 3. Furman D, Dailey M. The genus Halarachne (Acari: Halarachnidae), with the description of a new species from the Hawaiian Monk Seal. Journal of Medical Entomology. 1980; 17: 352–359.
- 4. Fravel V, Procter D. Successful diagnosis and treatment of *Orthohalarachne attenuata* nasal mites utilising voluntary rhinoscopy in three Pacific walrus (*Odobenus rosmarus divergens*). Veterinary Record Case Reports. 2016; 4: e000258.
- 5. Domrow R. *Halarachne miroungae* Ferris redescribed (Acarina: Laelaptidae). Pacific Insects. 1962; 4: 859–863.
- Furman DP, Smith AW. In vitro development of two species of *Orthohalarachne* (Acarina: Halarachnidae) and adaptations of the life cycle for endoparasitism in mammals. Journal of Medical Entomology. 1973; 10: 415–416. https://doi.org/10.1093/jmedent/10.4.415 PMID: 4744046
- Allman GJ. No. IV. Description of a new genus and species of tracheary Arachnidians. X-Biological Contributions, Annals and Magazine of Natural History. 1847; 20: 47–52.
- Oudemans AC. Halarachne Stud ion. Archiv fur Naturgeschichte Abt A, Original-Arbeiten. 1926; 91: 48–108.
- Mullen GR, OConnor BM. Mites (Acari). 3rd ed. Medical and Veterinary Entomology. 3rd ed. Academic Press; 2019. pp. 533–602.
- Dunlap J, Piper R, Keyes M. Lesions associated with Orthohalarachne attenuata (Halarachnidae) in the northern fur seal (Callorhinus ursinus). Journal of Wildlife Diseases. 1976; 12: 42–44. https://doi. org/10.7589/0090-3558-12.1.42 PMID: 1255911
- Baker J. Causes of mortality and morbidity in wild juvenile and adult grey seals (*Halichoerus grypus*). British Veterinary Journal. 1987; 143: 203–220. https://doi.org/10.1016/0007-1935(87)90083-2 PMID: 3594192
- 12. Alonso-Farré J, D'Silva J, Gestal C. Naso-pharyngeal mites *Halarachne halichoeri* (Allman, 1847) in grey seals stranded on the NW Spanish Atlantic Coast. Veterinary Parasitology. 2012; 183: 317–322. https://doi.org/10.1016/j.vetpar.2011.08.002 PMID: 21871735
- Shockling Dent CE, Miller MA, Batac F, Dodd E, Smith W, Pesapane R, et al. Pathology and epidemiology of nasopulmonary acariasis (*Halarachne* sp.) in southern sea otters (*Enhydra lutris nereis*). International Journal for Parasitology: Parasites and Wildlife. 2019. https://doi.org/10.1016/j.ijppaw.2019. 03.009 PMID: 31011527
- Miller MA, Moriarty ME, Henkel L, Tinker MT, Burgess TL, Batac FI, et al. Predators, disease, and environmental change in the nearshore ecosystem: Mortality in southern sea otters (*Enhydra lutris* nereis) from 1998–2012. Front Mar Sci. 2020; 7: 582. https://doi.org/10.3389/fmars.2020.00582

- Pesapane R, Archibald W, Norris T, Fontaine C, Halaska B, Duignan P, et al. Nasopulmonary mites (Halarachnidae) of coastal Californian pinnipeds: Identity, prevalence, and molecular characterization. International Journal for Parasitology: Parasites and Wildlife. 2021; 16: 113–119. https://doi.org/10. 1016/j.ijppaw.2021.08.005 PMID: 34485053
- Seguel M, Gutiérrez J, Hernández C, Montalva F, Verdugo C. Respiratory Mites (*Orthohalarachne diminuata*) and β-hemolytic Streptococci-associated bronchopneumonia outbreak in South American fur seal pups (*Arctocephalus australis*). Journal of Wildlife Diseases. 2018; 2017–09–214.
- Imai D, Jang S, Miller M, Conrad PA. Characterization of beta-hemolytic streptococci isolated from southern sea otters (*Enhydra lutris nereis*) stranded along the California coast. Veterinary Microbiology. 2009; 136: 378–381. https://doi.org/10.1016/j.vetmic.2008.11.009 PMID: 19117701
- Bartlett G, Smith W, Dominik C, Batac F, Dodd E, Byrne BA, et al. Prevalence, pathology, and risk factors associated with *Streptococcus phocae* infection in southern sea otters (*Enhydra lutris nereis*), 2004–2010. Journal of Wildlife Diseases. 2016;52. https://doi.org/10.7589/2015-02-048 PMID: 26555115
- 19. Henton MM, Zapke O, Basson PA. *Streptococcus phocae* infections associated with starvation in Cape fur seals: 2.
- Johnson S, Lowenstine L, Gulland F, Jang S, Imai D, Almy F, et al. Aerobic bacterial flora of the vagina and prepuce of California sea lions (*Zalophus californianus*) and investigation of associations with urogenital carcinoma. Veterinary Microbiology. 2006; 114: 94–103. <u>https://doi.org/10.1016/j.vetmic.2005</u>. 11.045 PMID: 16326045
- Hueffer K, Lieske CL, McGilvary LM, Hare RF, Miller DL, O'Hara TM. Streptococcus phocae Isolated from a Spotted Seal (*Phoca largha*) with Pyometra in Alaska. Journal of Zoo and Wildlife Medicine. 2011; 42: 108–112. https://doi.org/10.1638/2010-0064.1 PMID: 22946378
- Kreuder C, Miller MA, Jessup DA, Lowenstine LJ, Harris MD, Ames JA, et al. Patterns of mortality in southern sea otters (*Enhydra lutris nereis*) from 1998–2001. Journal of Wildlife Diseases. 2003; 39: 495–509. https://doi.org/10.7589/0090-3558-39.3.495 PMID: 14567210
- Tinker MT, Hatfield BB, Harris MD, Ames JA. Dramatic increase in sea otter mortality from white sharks in California. Marine Mammal Science. 2016; 32: 309–326.
- Deming AC, Colegrove KM, Duignan PJ, Hall AJ, Wellehan JFX, Gulland FMD. Prevalence of Urogenital Carcinoma in Stranded California Sea Lions (*Zalophus californianus*) from 2005–15. Journal of Wildlife Diseases. 2018; 54: 581–586. https://doi.org/10.7589/2017-08-208 PMID: 29498901
- Miller MA, Byrne BA, Jang SS, Dodd EM, Dorfmeier E, Harris MD, et al. Enteric bacterial pathogen detection in southern sea otters (*Enhydra lutris nereis*) is associated with coastal urbanization and freshwater runoff. Veterinary Research. 2010;41. <u>https://doi.org/10.1051/vetres/2009049</u> PMID: 19720009
- Domrow R. Notes on Halarachnine larval morphology and a new species of *Pneumonyssus* Banks (Acari: Dermanyssidae). Australian Journal of Entomology. 1974; 13: 17–26. <u>https://doi.org/10.1111/j.</u> 1440-6055.1974.tb02286.x
- Furman DP. Observations on the Ontogeny of Halarachnid Mites (Acarina: Halarachnidae). The Journal of Parasitology. 1977; 63: 748–755. https://doi.org/10.2307/3279587 PMID: 886413
- Avendaño-Herrera R. Simultaneous evaluation of four PCR primer sets for the diagnosis of *Strepto-coccus phocae* infection. Dis Aquat Org. 2008; 82: 217–222. https://doi.org/10.3354/dao01994 PMID: 19244973
- Hassan AA, Vossen A, Lämmler C, Siebert U, Fernández-Garayzábal JF. PCR amplification of species specific sequences of 16S rDNA and 16S–23S rDNA intergenic spacer region for identification of *Streptococcus phocae*. Microbiological Research. 2008; 163: 132–135. <u>https://doi.org/10.1016/j.micres.2006.01.017</u> PMID: 16793248
- McMurdie PJ, Holmes S. phyloseq: An R package for reproducible interactive analysis and graphics of microbiome census data. Watson M, editor. PLoS ONE. 2013; 8: e61217. https://doi.org/10.1371/ journal.pone.0061217 PMID: 23630581
- Johnson SP, Jang S, Gulland FMD, Miller M a, Casper DR, Lawrence J, et al. Characterization and clinical manifestations of *Arcanobacterium phocae* infections in marine mammals stranded along the central California coast. Journal of wildlife diseases. 2003; 39: 136–144. <u>https://doi.org/10.7589/0090-3558-39.1.136</u> PMID: 12685077
- 32. Ramos CP, Foster G, Collins MD. Phylogenetic analysis of the genus Actinomyces based on 16S rRNA gene sequences: Description of Arcanobacterium phocae sp. nov., Arcanobacterium bernardiae comb. nov., and Arcanobacterium pyogenes comb. nov. International Journal of Systematic Bacteriology. 1997; 47: 46–53. https://doi.org/10.1099/00207713-47-1-46 PMID: 8995800
- van Empel PCM, Hafez HM. Ornithobacterium rhinotracheale: A review. Avian Pathology. 1999; 28: 217–227. https://doi.org/10.1080/03079459994704 PMID: 26915377

- Vandamme P, Segers P, Vancanneyt M, Van Hove K, Mutters R, Hommez J, et al. Ornithobacterium rhinotracheale gen. nov., sp. nov., isolated from the avian respiratory tract. International Journal of Systematic and Evolutionary Microbiology. 1994; 44: 24–37. <u>https://doi.org/10.1099/00207713-44-1-</u> 24 PMID: 8123560
- 35. Miller WA, Miller MA, Gardner IA, Atwill ER, Byrne BA, Jang S, et al. Salmonella spp., Vibrio spp., Clostridium perfringens, and Plesiomonas shigelloides in marine and freshwater invertebrates from coastal California ecosystems. Microbial Ecology. 2006; 52: 198–206. <u>https://doi.org/10.1007/s00248-006-9080-6 PMID: 16897302</u>
- Kutzer P, Schulze C, Engelhardt A, Wieler LH, Nordhoff M. *Helcococcus ovis*, an emerging pathogen in bovine valvular endocarditis. Journal of clinical microbiology. 2008; 46: 3291–3295. <u>https://doi.org/ 10.1128/JCM.00867-08 PMID: 18716228</u>
- Rothschild CM, Oaks JL, Schaupp JK, Rurangirwa FR, Sellon DC, Hines MT. *Helcococcus ovis* isolated from a pulmonary abscess in a horse. Journal of clinical microbiology. 2004; 42: 2224–2226. https://doi.org/10.1128/JCM.42.5.2224-2226.2004 PMID: 15131196
- Zhang Y, Cui J, Parkinson A, Hayes J, Ott K, Byrum B. Isolation of *Helcococcus ovis* from sheep with pleuritis and bronchopneumonia. Journal of veterinary diagnostic investigation. 2009; 21: 164–166. https://doi.org/10.1177/104063870902100130 PMID: 19139523
- 39. Garcí A, Benitez J, Risco D, Martínez R, García W, Cuesta J, et al. Diagnosis of *Helcococcus ovis* in goats. Albéitar. 2014; 22–23.
- Foster G, Robb A, Paterson GK. Isolation and genome sequencing of *Staphylococcus schleiferi* subspecies *coagulans* from Antarctic and North Sea seals. Access Microbiology. 2020;2. <u>https://doi.org/ 10.1099/acmi.0.000162</u> PMID: 33195976
- 41. Abdelsalam M, Asheg A, Eissa AE. *Streptococcus dysgalactiae*: An emerging pathogen of fishes and mammals. International Journal of Veterinary Science and Medicine. 2013; 1: 1–6.
- Bianchi MV, Ehlers LP, Vargas TP, Lopes BC, Taunde PA, De Cecco BS, et al. Omphalitis, urachocystitis and septicemia by *Streptococcus dysgalactiae* in a southern right whale calf Eubalaena australis, Brazil. Diseases of aquatic organisms. 2018; 131: 227–232. https://doi.org/10.3354/dao03293 PMID: 30459294
- Skaar I, Gaustad P, Tønjum T, Holm B, Stenwig H. Streptococcus phocae sp. nov., a new species isolated from clinical specimens from seals. International Journal of Systematic and Evolutionary Microbiology. 1994; 44: 646–650. https://doi.org/10.1099/00207713-44-4-646 PMID: 7981096
- Henton M, Zapke O, Basson P. Streptococcus phocae infections associated with starvation in Cape fur seals: case report. Journal of the South African Veterinary Association. 1999; 70: 98–99. <u>https:// doi.org/10.4102/jsava.v70i2.763</u> PMID: 10855831
- 45. Vossen A, Abdulmawjood A, Lammler C, Weiss R, Siebert U. Identification and molecular characterization of beta-hemolytic streptococci isolated from harbor seals (*Phoca vitulina*) and grey seals (*Halichoerus grypus*) of the German North and Baltic Seas. Journal of clinical microbiology. 2004; 42: 469–473. https://doi.org/10.1128/JCM.42.1.469-473.2004 PMID: 14715808
- 46. Taurisano ND, Butler BP, Stone D, Hariharan H, Fields PJ, Ferguson HW, et al. Streptococcus phocae in marine mammals of northeastern Pacific and Arctic Canada: a retrospective analysis of 85 postmortem investigations. Journal of wildlife diseases. 2018; 54: 101–111. https://doi.org/10.7589/2016-09-208 PMID: 28982020
- Romalde JL, Ravelo C, Valdés I, Magariños B, de la Fuente E, San Martín C, et al. Streptococcus phocae, an emerging pathogen for salmonid culture. Veterinary microbiology. 2008; 130: 198–207. https://doi.org/10.1016/j.vetmic.2007.12.021 PMID: 18280675
- Nikolaisen NK, Lindegaard M, Lyhs U, Strube ML, Hansen MS, Struve T, et al. First finding of *Strepto-coccus phocae* infections in mink (*Neovison vison*). Research in Veterinary Science. 2021; 139: 145–151. https://doi.org/10.1016/j.rvsc.2021.07.015 PMID: 34311216
- Lee K, Kim J-Y, Jung SC, Lee H-S, Her M, Chae C. First isolation of *Streptococcus halichoeri* and *Streptococcus phocae* from a Steller sea lion (*Eumetopias jubatus*) in South Korea. Journal of wildlife diseases. 2016; 52: 183–185. https://doi.org/10.7589/2015-05-112 PMID: 26555114
- Nagaraja TG, Narayanan SK, Stewart GC, Chengappa MM. Fusobacterium necrophorum infections in animals: Pathogenesis and pathogenic mechanisms. Anaerobe. 2005; 11: 239–246. <u>https://doi.org/ 10.1016/j.anaerobe.2005.01.007 PMID: 16701574</u>
- Bourgault A-M, Lamothe F, Dolcé P, Saint-Jean L, Saint-Antoine P. Fusobacterium bacteremia: clinical experience with 40 cases. Clinical infectious diseases. 1997; S181–S183. https://doi.org/10.1086/ 516181 PMID: 9310671
- Langworth BF. Fusobacterium necrophorum: its characteristics and role as an animal pathogen. Bacteriological reviews. 1977; 41: 373–390. https://doi.org/10.1128/br.41.2.373-390.1977 PMID: 329831

- 53. Otter A. Fusobacterium necrophorum abortion in a cow. Veterinary Record. 1996; 139: 318–319. https://doi.org/10.1136/vr.139.13.318 PMID: 8893490
- 54. Tadepalli S, Narayanan S, Stewart G, Chengappa M, Nagaraja T. Fusobacterium necrophorum: A ruminal bacterium that invades liver to cause abscesses in cattle. Anaerobe. 2009; 15: 36–43. <u>https://doi.org/10.1016/j.anaerobe.2008.05.005</u> PMID: 18595747
- 55. Bennett G, Hickford J, Zhou H, Laporte J, Gibbs J. Detection of *Fusobacterium necrophorum* and *Dichelobacter nodosus* in lame cattle on dairy farms in New Zealand. Research in veterinary science. 2009; 87: 413–415. https://doi.org/10.1016/j.rvsc.2009.04.001 PMID: 19409584
- 56. Clifton R, Giebel K, Liu NL, Purdy KJ, Green LE. Sites of persistence of *Fusobacterium necrophorum* and *Dichelobacter nodosus*: a paradigm shift in understanding the epidemiology of footrot in sheep. Scientific reports. 2019; 9: 1–11.
- 57. Hayakawa K, Nagashima M, Kanehisa E, Watanabe R, Kunimatsu J, Ohta K, et al. Real-time PCR investigation of the prevalence of *Fusobacterium necrophorum* in patients with pharyngitis in Japan. Journal of Infection and Chemotherapy. 2018; 24: 969–974. <u>https://doi.org/10.1016/j.jiac.2018.09.008</u> PMID: 30316745
- Shen Z, Batac F, Mannion A, Miller M, Bakthavatchalu V, Ho C, et al. Novel urease-negative *Helico-bacter* sp. '*H. enhydrae* sp. nov.' isolated from inflamed gastric tissue of southern sea otters. Dis Aquat Org. 2017; 123: 1–11. https://doi.org/10.3354/dao03082 PMID: 28177288
- 59. Goldman C, Loureiro J, Matteo M, Catalano M, Gonzalez AB, Heredia SR, et al. *Helicobacter* spp. from gastric biopsies of stranded South American fur seals (*Arctocephalus australis*). Research in veterinary science. 2009; 86: 18–21. https://doi.org/10.1016/j.rvsc.2008.04.001 PMID: 18504051
- Batac FI, Miller MA, Moriarty ME, Shen Z, Fox JG, Ottemann KM. *Helicobacter* spp. in necropsied southern sea otters (*Enhydra lutris nereis*) is associated with gastric ulcers and sensitive to multiple antibiotics. Frontiers in Marine Science. 2020; 7: 413.
- Oxley AP, McKay DB. Comparison of *Helicobacter* spp. genetic sequences in wild and captive seals, and gulls. Diseases of aquatic organisms. 2005; 65: 99–105. <u>https://doi.org/10.3354/dao065099</u> PMID: 16060262
- Oxley AP, McKay DB. Fecal shedding of *Helicobacter* spp. by co-housed Australian sea lions (*Neophoca cinerea*) and Australian fur seals (*Arctocephalus pusillus doriferus*). Veterinary microbiology. 2004; 101: 235–243. https://doi.org/10.1016/j.vetmic.2004.03.022 PMID: 15261996
- Oxley AP, Argo JA, McKay DB. *Helicobacter* spp. from captive bottlenose dolphins (*Tursiops* spp.) and polar bears (*Ursus maritimus*). The Veterinary Journal. 2005; 170: 377–380. <u>https://doi.org/10.1016/j.tvjl.2004.08.016</u> PMID: 16266854
- Baily JL, Méric G, Bayliss S, Foster G, Moss SE, Watson E, et al. Evidence of land-sea transfer of the zoonotic pathogen *Campylobacter* to a wildlife marine sentinel species. Molecular Ecology. 2015; 24: 208–221. https://doi.org/10.1111/mec.13001 PMID: 25401947
- Stoddard RA, Gulland FM, Atwill ER, Lawrence J, Jang S, Conrad PA. Salmonella and Campylobacter spp. in northern elephant seals, California. Emerging infectious diseases. 2005; 11: 1967. <u>https://doi.org/10.3201/eid1112.050752</u> PMID: 16485493
- Catry B, Opsomer G, Decostere A, Feyen B, de Kruif A, Haesebrouck F. Fatal meningitis in a calf caused by *Mannheimia varigena*. Research in Veterinary Science. 2004; 77: 187–188. https://doi.org/ 10.1016/j.rvsc.2004.04.002 PMID: 15276768
- Komatsu T, Inaba N, Watando E, Sugie K, Kimura K, Katsuda K, et al. Pyelonephritis caused by *Mannheimia varigena* in a Holstein calf. J Vet Med Sci. 2019; 81: 1113–1116. https://doi.org/10.1292/jvms. 19-0211 PMID: 31257235
- Rohwer F, Seguritan V, Azam F, Knowlton N. Diversity and distribution of coral-associated bacteria. Marine Ecology Progress Series. 2002; 243: 1–10.
- Wilson BA, Ho M. Pasteurella multocida: from zoonosis to cellular microbiology. Clin Microbiol Rev. 2013; 26: 631–655. https://doi.org/10.1128/CMR.00024-13 PMID: 23824375
- Massacci FR, Magistrali CF, Cucco L, Curcio L, Bano L, Mangili P, et al. Characterization of *Pasteur-ella multocida* involved in rabbit infections. Veterinary microbiology. 2018; 213: 66–72. <u>https://doi.org/10.1016/j.vetmic.2017.11.023</u> PMID: 29292006
- Verma S, Sharma M, Katoch S, Verma L, Kumar S, Dogra V, et al. Profiling of virulence associated genes of *Pasteurella multocida* isolated from cattle. Veterinary Research Communications. 2013; 37: 83–89. https://doi.org/10.1007/s11259-012-9539-5 PMID: 23007877
- Bodenstein B, Beckmen K, Sheffield G, Kuletz K, Van Hemert C, Berlowski B, et al. Avian cholera causes marine bird mortality in the Bering Sea of Alaska. Journal of Wildlife Diseases. 2015; 51: 934– 937. https://doi.org/10.7589/2014-12-273 PMID: 26251989

- Dunn JL, Buck JD, Robeck TR. Bacterial diseases of cetaceans and pinnipeds. CRC handbook of marine mammal medicine. 2001. pp. 309–335.
- 74. Brownstein D, Miller MA, Oates SC, Byrne BA, Jang S, Murray MJ, et al. Antibacterial susceptibility of bacterial isolates from sea otters (*Enhydra lutris*). Journal of Wildlife Diseases. 2011; 47: 278–292. https://doi.org/10.7589/0090-3558-47.2.278
- 75. Rivas AJ, Lemos ML, Osorio CR. *Photobacterium damselae* subsp. *damselae*, a bacterium pathogenic for marine animals and humans. Front Microbiol. 2013;4. <u>https://doi.org/10.3389/fmicb.2013</u>. 00004
- Wang R, Zhong Y, Gu X, Yuan J, Saeed AF, Wang S. The pathogenesis, detection, and prevention of Vibrio parahaemolyticus. Front Microbiol. 2015;6. https://doi.org/10.3389/fmicb.2015.00006
- 77. Goertz CEC, Walton R, Rouse N, Belovarac J, Burek-Huntington K, Gill V, et al. Vibrio parahaemolyticus, a climate change indicator in Alaska marine mammals. In: Mueter FJ, Dickson DMS, Huntington HP, Irvine JR, Logerwell EA, MacLean SA, et al., editors. Responses of Arctic Marine Ecosystems to Climate Change. Alaska Sea Grant, University of Alaska Fairbanks; 2013. <u>https://doi.org/10.4027/ramecc.2013.03</u>
- 78. Di Renzo L, Di Francesco G, Profico C, Di Francesco CE, Ferri N, Averaimo D, et al. Vibrio parahaemolyticus-and V. alginolyticus-associated meningo-encephalitis in a bottlenose dolphin (*Tursiops truncatus*) from the Adriatic coast of Italy. Research in veterinary science. 2017; 115: 363–365. <u>https://doi.org/10.1016/j.rvsc.2017.06.023</u> PMID: 28709108
- **79.** Karunasagar I, Karunasagar I. Ecology, virulence factors and global spread of *Vibrio parahaemolyticus*. Asian Fisheries Society. 2018; 31: 15–28.
- Higgins R. Bacteria and fungi of marine mammals: a review. The Canadian Veterinary Journal. 2000; 41: 105. PMID: <u>10723596</u>
- Burek KA, Gulland FM, O'Hara TM. Effects of climate change on Arctic marine mammal health. Ecological Applications. 2008; 18: S126–S134. https://doi.org/10.1890/06-0553.1 PMID: 18494366
- Madoff S, Ruoff K, Baker AS. Isolation of a *Mycoplasma* species from a case of seal finger. Abstract of the Annual Meeting of the American Society for Microbiology. Dallas Texas; 1991. pp. 5–9.
- Ruhnke HL, Madoff S. Mycoplasma phocidae sp. nov., Isolated from Harbor Seals (Phoca vitulina L.). International Journal of Systematic Bacteriology. 1992; 42: 211–214. <u>https://doi.org/10.1099/00207713-42-2-211</u> PMID: 1581181
- Ayling RD, Bashiruddin S, Davison NJ, Foster G, Dagleish MP, Nicholas RAJ. The occurrence of Mycoplasma phocicerebrale, Mycoplasma phocidae, and Mycoplasma phocirhinis in grey and common seals (Halichoerus grypus and Phoca vitulina) in the United Kingdom. Journal of Wildlife Diseases. 2011; 47: 471–475. https://doi.org/10.7589/0090-3558-47.2.471 PMID: 21441202
- **85.** Giebel J, Meier J, Binder A, Flossdorf J, Poveda JB, Schmidt R, et al. *Mycoplasma phocarhinis* sp. nov. and *Mycoplasma phocacerebrale* sp. nov., two new species from harbor seals (*Phoca vitulina* L.). International Journal of Systematic Bacteriology. 1991; 41: 39–44. <u>https://doi.org/10.1099/00207713-41-1-39</u> PMID: 1995034
- Brown DR, May M, Bradbury J, Johansson K-E, Neimark H. Mycoplasmataceae. Bergey's Manual of Systematics of Archaea and Bacteria. John Wiley & Sons, Inc; 2015. pp. 1–2.
- Tatarinova TV, Lysnyansky I, Nikolsky YV, Bolshoy A. The mysterious orphans of Mycoplasmataceae. Biol Direct. 2016; 11: 2. https://doi.org/10.1186/s13062-015-0104-3 PMID: 26747447
- Nicholas R, Ayling R, McAuliffe L. *Mycoplasma* diseases of ruminants. Respiratory diseases of small ruminants. Wallingford, UK: CAB International; 2008. pp. 169–198.
- Foster G, McAuliffe L, Dagleish MP, Barley J, Howie F, Nicholas RAJ, et al. Mycoplasma Species Isolated from Harbor Porpoises (*Phocoena phocoena*) and a Sowerby's Beaked Whale (*Mesoplodon bidens*) Stranded in Scottish Waters. Journal of Wildlife Diseases. 2011; 47: 206–211. <u>https://doi.org/10.7589/0090-3558-47.1.206 PMID: 21270010</u>
- Volokhov DV, Batac F, Gao Y, Miller M, Chizhikov VE. *Mycoplasma enhydrae* sp. nov. isolated from southern sea otters (*Enhydra lutris nereis*). International Journal of Systematic and Evolutionary Microbiology. 2019; 69: 363–370. https://doi.org/10.1099/ijsem.0.003144 PMID: 30543510
- 91. Farmer JJ III, Janda MJ. Vibrionaceae. Bergey's Manual of Systematics of Archaea and Bacteria. Wiley; 2005. https://doi.org/10.1002/9781118960608
- Hubert J, Erban T, Kopecky J, Sopko B, Nesvorna M, Lichovnikova M, et al. Comparison of Microbiomes between Red Poultry Mite Populations (*Dermanyssus gallinae*): Predominance of Bartonellalike Bacteria. Microbial Ecology. 2017; 1–14. <u>https://doi.org/10.1007/s00248-017-0993-z</u> PMID: 28534089
- 93. Valiente Moro C, Thioulouse J, Chauve C, Normand P, Zenner L. Bacterial taxa associated with the hematophagous mite *Dermanyssus gallinae* detected by 16S rRNA PCR amplification and TTGE

fingerprinting. Research in Microbiology. 2009; 160: 63–70. https://doi.org/10.1016/j.resmic.2008.10. 006 PMID: 19027065

- 94. Nesvorna M, Bittner V, Hubert J. The mite *Tyrophagus putrescentiae* hosts population-specific microbiomes that respond weakly to starvation. Microb Ecol. 2019; 77: 488–501. <u>https://doi.org/10.1007/</u> s00248-018-1224-y PMID: 29967922
- 95. Ponnusamy L, Willcox AC, Roe RM, Davidson SA, Linsuwanon P, Schuster AL, et al. Bacterial microbiome of the chigger mite *Leptotrombidium imphalum* varies by life stage and infection with the scrub typhus pathogen *Orientia tsutsugamushi*. Perotti MA, editor. PLoS ONE. 2018; 13: e0208327. https:// doi.org/10.1371/journal.pone.0208327 PMID: 30521561
- 96. Wilkie IW, Harper M, Boyce JD, Adler B. Pasteurella multocida: Diseases and pathogenesis. In: Aktories K, Orth JHC, Adler B, editors. Pasteurella multocida: Molecular Biology, Toxins and Infection. Berlin, Heidelberg: Springer Berlin Heidelberg; 2012. pp. 1–22. https://doi.org/10.1007/82\_2012\_216
- 97. Harper M, Boyce JD, Adler B. Pasteurella multocida pathogenesis: 125 years after Pasteur. FEMS Microbiology Letters. 2006; 265: 1–10. <u>https://doi.org/10.1111/j.1574-6968.2006.00442.x</u> PMID: 17107417
- Perry AL, Lambert PA. Propionibacterium acnes. Lett Appl Microbiol. 2006; 42: 185–188. https://doi. org/10.1111/j.1472-765X.2006.01866.x PMID: 16478502
- 99. Van Treuren W, Ponnusamy L, Brinkerhoff RJ, Gonzalez A, Parobek CM, Juliano JJ, et al. Variation in the microbiota of *Ixodes* ticks with regard to geography, species, and sex. Goodrich-Blair H, editor. Appl Environ Microbiol. 2015; 81: 6200–6209. <u>https://doi.org/10.1128/AEM.01562-15</u> PMID: 26150449
- Ponnusamy L, Gonzalez A, Van Treuren W, Weiss S, Parobek CM, Juliano JJ, et al. Diversity of Rickettsiales in the microbiome of the lone star tick, *Amblyomma americanum*. Appl Environ Microbiol. 2014; 80: 354–359. https://doi.org/10.1128/AEM.02987-13 PMID: 24162580
- 101. Kim JY, Yi M-H, Hwang Y, Lee JY, Lee I-Y, Yong D, et al. 16S rRNA profiling of the Dermatophagoides farinae core microbiome: Enterococcus and Bartonella. Clin Exp Allergy. 2018; 48: 607–610. https:// doi.org/10.1111/cea.13104 PMID: 29381238
- 102. Poretsky R, Rodriguez-R LM, Luo C, Tsementzi D, Konstantinidis KT. Strengths and limitations of 16S rRNA gene amplicon sequencing in revealing temporal microbial community dynamics. Rodriguez-Valera F, editor. PLoS ONE. 2014; 9: e93827. https://doi.org/10.1371/journal.pone.0093827 PMID: 24714158
- 103. Hubert J, Kopecky J, Sagova-Mareckova M, Nesvorna M, Zurek L, Erban T. Assessment of bacterial communities in thirteen species of laboratory-cultured domestic mites (Acari: Acaridida). J Econ Entomol. 2016; 109: 1887–1896. https://doi.org/10.1093/jee/tow089 PMID: 27122496
- 104. Thapa S, Zhang Y, Allen MS. Bacterial microbiomes of *Ixodes* scapularis ticks collected from Massachusetts and Texas, USA. BMC Microbiology. 2019; 19: 138. https://doi.org/10.1186/s12866-019-1514-7 PMID: 31234774
- 105. Hubert J, Erban T, Kamler M, Kopecky J, Nesvorna M, Hejdankova S, et al. Bacteria detected in the honeybee parasitic mite *Varroa destructor* collected from beehive winter debris. J Appl Microbiol. 2015; 119: 640–654. https://doi.org/10.1111/jam.12899 PMID: 26176631
- Hoffmann A, Fingerle V, Noll M. Analysis of tick surface decontamination methods. Microorganisms. 2020; 8: 987. https://doi.org/10.3390/microorganisms8070987 PMID: 32630152
- 107. Swe PM, Zakrzewski M, Kelly A, Krause L, Fischer K. Scabies mites alter the skin microbiome and promote growth of opportunistic pathogens in a porcine model. Ribeiro JMC, editor. PLoS Neglected Tropical Diseases. 2014; 8: e2897. https://doi.org/10.1371/journal.pntd.0002897 PMID: 24875186
- Byrd AL, Belkaid Y, Segre JA. The human skin microbiome. Nature Reviews Microbiology. 2018; 16: 143–155. https://doi.org/10.1038/nrmicro.2017.157 PMID: 29332945
- 109. Narasimhan S, Swei A, Abouneameh S, Pal U, Pedra JHF, Fikrig E. Grappling with the tick microbiome. Trends in Parasitology. 2021; 37: 722–733. <u>https://doi.org/10.1016/j.pt.2021.04.004</u> PMID: 33962878
- 110. Lima-Barbero JF, Díaz-Sanchez S, Sparagano O, Finn RD, de la Fuente J, Villar M. Metaproteomics characterization of the alphaproteobacteria microbiome in different developmental and feeding stages of the poultry red mite *Dermanyssus gallinae* (De Geer, 1778). Avian Pathology. 2019; 48: S52–S59. https://doi.org/10.1080/03079457.2019.1635679 PMID: 31267762
- 111. Wang C, Ma Y, Huang Y, Xu J, Cai J, Pan B. An efficient rearing system rapidly producing large quantities of poultry red mites, *Dermanyssus gallinae* (Acari: Dermanyssidae), under laboratory conditions. Veterinary Parasitology. 2018; 258: 38–45. <u>https://doi.org/10.1016/j.vetpar.2018.06.003</u> PMID: 30105976

- **112.** Paddock C. Rickettsialpox. 10th ed. Hunter's Tropical Medicine and Emerging Infectious Disease. 10th ed. Elsevier; 2020. pp. 594–598.
- 113. Sandionigi A, Vicario S, Prosdocimi EM, Galimberti A, Ferri E, Bruno A, et al. Towards a better understanding of *Apis mellifera* and *Varroa destructor* microbiomes: Introducing "phyloh" as a novel phylogenetic diversity analysis tool. Molecular Ecology Resources. 2015; 15: 697–710. <u>https://doi.org/10. 1111/1755-0998.12341</u> PMID: 25367306
- 114. Abu-Samra MT, Shuaib YA. A study on the nature of association between *Demodex* mites and bacteria involved in skin and Meibomian gland lesions of demodectic mange in cattle. Veterinary Medicine International. 2014; 2014: 1–9. https://doi.org/10.1155/2014/413719 PMID: 25177514
- 115. Clifford CW, Fulk GW. Association of diabetes, lash loss, and *Staphylococcus aureus* with infestation of eyelids by *Demodex folliculorum* (Acari: Demodicidae). Journal of Medical Entomology. 1990; 27: 467–470. https://doi.org/10.1093/jmedent/27.4.467 PMID: 2388222
- 116. DeCandia AL, Leverett KN, vonHoldt BM. Of microbes and mange: consistent changes in the skin microbiome of three canid species infected with *Sarcoptes scabiei* mites. Parasites Vectors. 2019; 12: 488. https://doi.org/10.1186/s13071-019-3724-0 PMID: 31619277
- 117. Sparagano OAE, George DR, Harrington DWJ, Giangaspero A. Significance and control of the poultry red mite, *Dermanyssus gallinae*. Annu Rev Entomol. 2014; 59: 447–466. https://doi.org/10.1146/ annurev-ento-011613-162101 PMID: 24397522
- 118. Valiente Moro C, Chauve C, Zenner L. Experimental infection of Salmonella enteritidis by the poultry red mite, Dermanyssus gallinae. Veterinary Parasitology. 2007; 146: 329–336. https://doi.org/10. 1016/j.vetpar.2007.02.024 PMID: 17382475
- 119. Rolbiecki L, Izdebska JN, Bidziński K, Jankowska-Jarek M. Nasopharyngeal mites Halarachne halichoeri (Allman, 1847) parasitizing the gray seal Halichoerus grypus (Fabricius, 1791) in the Baltic Sea with notes on other parasitic Halarachnidae associated with marine mammals. Oceanological and Hydrobiological Studies. 2018; 47: 398–404. https://doi.org/10.1515/ohs-2018-0037
- 120. Reckendorf A, Wohlsein P, Lakemeyer J, Stokholm I, von Vietinghoff V, Lehnert K. There and back again—The return of the nasal mite *Halarachne halichoeri* to seals in German waters. International Journal for Parasitology: Parasites and Wildlife. 2019; 9: 112–118. <u>https://doi.org/10.1016/j.ijppaw.</u> 2019.04.003 PMID: 31061792
- 121. Mcdermott AJ, Clauss T, Sakals S, Mejia-Fava J, Radlinsky MG. Modified-closed castration: A novel technique for sea otter (*Enhydra lutris nereis*) orchiectomies. Journal of Zoo and Wildlife Medicine. 2013; 44: 786–789. https://doi.org/10.1638/2013-0004R1.1 PMID: 24063115