UC Irvine Clinical Practice and Cases in Emergency Medicine

Title

Staghorn Calculus: A Stone out of Proportion to Pain

Permalink

https://escholarship.org/uc/item/9pr6f4rp

Journal

Clinical Practice and Cases in Emergency Medicine, 5(3)

Authors

Malone, John Gebner, Riley Weyand, Jonathan

Publication Date

2021

DOI 10.5811/cpcem.2021.4.50360

Copyright Information

Copyright 2021 by the author(s). This work is made available under the terms of a Creative Commons Attribution License, available at <u>https://creativecommons.org/licenses/by/4.0/</u>

Peer reviewed

Staghorn Calculus: A Stone out of Proportion to Pain

John Malone, DO*	
Riley Gebner, MD [†]	
Jonathan Weyand	, MD ⁺

*Madigan Army Medical Center, Department of Internal Medicine, Tacoma, Washington
*Madigan Army Medical Center, Department of Emergency Medicine, Tacoma, Washington

Section Editor: Scott Goldstein, MD

Submission history: Submitted March 7, 2021; Revision received April 29, 2021; Accepted April 27, 2021 Electronically published July 27, 2021 Full text available through open access at http://escholarship.org/uc/uciem_cpcem DOI: 10.5811/cpcem.2021.4.50360

Case Presentation: A 25-year-old woman presented to the emergency department with two weeks of crampy right-flank pain, and urinary urgency and frequency. She was found to have a staghorn calculus filling her entire right renal pelvis on computed tomography imaging.

Discussion: In contrast to ureteral calculi, staghorn calculi are more commonly observed in female patients and typically present with an indolent clinical course. A low threshold for imaging should be maintained, as prompt referral to urology for stone removal or treatment is necessary. Staghorn calculi have a high likelihood of leading to renal failure or urosepsis without treatment. [Clin Pract Cases Emerg Med. 2021;5(3):360–361.]

Key Words: Staghorn; infection stone; struvite; nephrolithiasis.

CASE PRESENTATION

A 25-year-old Hispanic female presented to the emergency department (ED) with two weeks of waxing and waning right-sided flank pain. She described the pain as a cramping discomfort that worsened over the two weeks and was only mildly relieved by acetaminophen. She also reported urinary frequency and urgency without dysuria or hematuria. Physical examination was notable for right upper quadrant and mild right costovertebral angle tenderness. Urinalysis showed nitrite negative, leukocyte esterase positive urine with 685 white blood cells per high power field, 53 red blood cells per high power field, and appreciable bacteria. A computed tomography (CT) from the ED revealed a right staghorn calculus with hydronephrosis along with left nephrolithiasis (Images 1, 2).

DISCUSSION

Staghorn calculi are the only type of renal stones more commonly observed in female patients as a result of their association with urinary tract infections.¹ Other patient characteristics associated with struvite stones include gross hematuria, lower urinary tract symptoms, fever on presentation, a past medical history of hypertension, and multiple stones on imaging.¹ In contrast to nephroliths in the ureters, staghorn calculi often have an insidious course with mild or no pain;

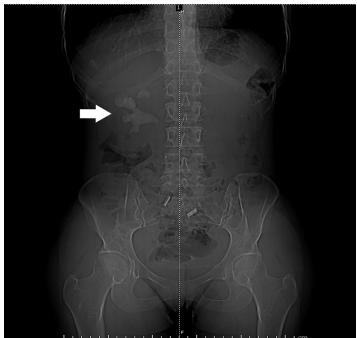

Image 1. Computed tomography scout image demonstrating large staghorn calculus (arrow).

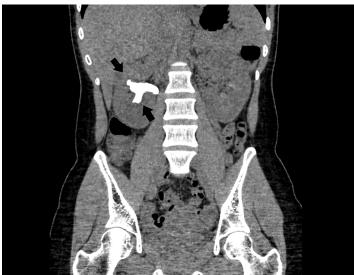

Image 2. Coronal computed tomography image showing calculus filling entirety of right renal pelvis (arrows).

therefore, we suggest a low threshold for imaging (computed tomography or ultrasound) to accelerate definitive treatment.² The goal of treatment is complete removal of the stone, as any remaining fragments may harbor bacteria that are difficult to sterilize with antibiotics.^{3,4} Without treatment, a staghorn calculus is likely to cause renal failure, urosepsis, or both.^{4,5} Early recognition and referral to urology is crucial to reduce the risk of morbidity and mortality in these patients.

The authors attest that their institution requires neither Institutional Review Board approval, nor patient consent for publication of this case report. Documentation on file.

REFERENCES

- Singh P, Enders FT, Vaughan LE, et al. Stone composition among first-time symptomatic kidney stone formers in the community. *Mayo Clin Proc* 2015;90(10):1356-65.
- Meng M, Chi T, Stoller ML. Struvite and staghorn calculi. 2021. Available at: https://emedicine.medscape.com/article/439127overview#a10. Accessed May 22, 2020.
- 3. Diri A and Diri B. Management of staghorn renal stones. *Ren Fail* 2018;40(1):357-62.
- Preminger GM, Assimos DG, Lingeman JE, et al. Chapter 1: AUA Guideline on Management of Staghorn Calculi: Diagnosis and Treatment Recommendations. *J Urol* 2005;173(6):1991-2000.

CPC-EM Capsule

What do we already know about this clinical entity? Struvite calculi are composed of magnesium ammonium phosphate (struvite) and calcium carbonateapatite and are caused by urinary tract pathogens.

What is the major impact of the image(s)? *This image depicts struvite calculi within the renal pelvis and calyces giving the characteristic "staghorn" formation for which these stones are also named.*

How might this improve emergency medicine practice?

As these stones are notably more insidious in presentation, earlier recognition and urgent referral will hopefully result in better outcomes for patients.

Address for Correspondence: Jonathan Weyand, MD, Madigan Army Medical Center, Department of Emergency Medicine, 9040 Jackson Avenue, Tacoma, WA 98431. Email: jonweyand11@yahoo.com.

Conflicts of Interest: By the *CPC-EM* article submission agreement, all authors are required to disclose all affiliations, funding sources and financial or management relationships that could be perceived as potential sources of bias. The authors disclosed none. The views expressed are those of the author(s) and do not reflect the official policy of the Department of the Army, the Department of Defense or the U.S. Government.

Copyright: © 2021 Malone et al. This is an open access article distributed in accordance with the terms of the Creative Commons Attribution (<u>CC BY 4.0</u>) License. See: <u>http://creativecommons.org/licenses/by/4.0/</u>

 Akman T, Binbay M, Kezer C, et al. Factors affecting kidney function and stone recurrence rate after percutaneous nephrolithotomy for staghorn calculi: outcomes of a long-term followup. *J Urol* 2012;187(5),1656–61.