

# UCLA

## UCLA Previously Published Works

### Title

Pancreatic cancer 'mismatch' in Lynch syndrome

### Permalink

<https://escholarship.org/uc/item/9xh3t513>

### Journal

BMJ Open Gastroenterology, 6(1)

### ISSN

2054-4774

### Authors

Hendifar, Andrew E  
Larson, Brent K  
Rojansky, Rebecca  
et al.

### Publication Date

2019-03-01

### DOI

10.1136/bmjgast-2019-000274

Peer reviewed

# Pancreatic cancer ‘mismatch’ in Lynch syndrome

Andrew E Hendifar,<sup>1</sup> Brent K Larson,<sup>2</sup> Rebecca Rojansky,<sup>2</sup> Michelle Guan,<sup>1</sup> Jun Gong,<sup>1</sup> Veronica Placencio,<sup>1</sup> Richard Tuli,<sup>3</sup> Megan Hitchins<sup>4</sup>

**To cite:** Hendifar AE, Larson BK, Rojansky R, *et al*. Pancreatic cancer ‘mismatch’ in Lynch syndrome. *BMJ Open Gastro* 2019;**6**:e000274. doi:10.1136/bmjgast-2019-000274

Received 24 January 2019  
Revised 19 February 2019  
Accepted 22 February 2019



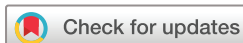

© Author(s) (or their employer(s)) 2019. Re-use permitted under CC BY-NC. No commercial re-use. See rights and permissions. Published by BMJ.

<sup>1</sup>Department of Gastrointestinal Malignancies, Samuel Oschin Comprehensive Cancer Institute, Cedars-Sinai Medical Center, Los Angeles, California, USA

<sup>2</sup>Department of Pathology, Stanford University, Stanford, California, USA

<sup>3</sup>Department of Radiation Oncology, Samuel Oschin Cancer Center, Cedars-Sinai Medical Center, Los Angeles, California, USA

<sup>4</sup>Cancer Genetics and Prevention Program, Department of Biomedical Sciences, Cedars-Sinai Medical Center, Los Angeles, California, USA

## Correspondence to

Dr Andrew E Hendifar;  
Andrew.Hendifar@cshs.org

## ABSTRACT

**Objective** Immune therapy with the PD1 inhibitor pembrolizumab has been approved to treat unresectable/metastatic solid tumours exhibiting mismatch repair (MMR) deficiency. Lynch syndrome (LS), caused by autosomal dominant germline mutations of a MMR gene, predisposes to the development of MMR-deficient cancers. We report a case of *MSH2*-LS with an MMR-intact pancreatic ductal adenocarcinoma (PDAC) ineligible for treatment with pembrolizumab.

**Design** Immunohistochemistry of MMR proteins was performed in each malignancy developed in a *MSH2*-LS patient to determine MMR status.

**Results** The patient carried a pathogenic *MSH2* germline mutation and had a history of LS-type cancers, including endometrial carcinoma, colorectal adenocarcinoma, urothelial carcinoma of the bladder and PDAC. Three malignancies (endometrial, colorectal, urothelial) lacked *MSH2* and *MSH6* expression, consistent with *MSH2*-associated tumorigenesis. However, *MSH2* and *MSH6* expression were intact in the PDAC, suggesting the sporadic occurrence of the pancreatic tumour unrelated to the germline *MSH2* mutation. These inconsistent MMR statuses among the tumours rendered the patient ineligible for the immunotherapy pembrolizumab.

**Conclusion** Testing for MMR protein expression is recommended for each tumour in patients with LS, especially pancreatic, as discordant results may have profound effects on treatment opportunities. To our knowledge, this is the first documented case of MMR-intact PDAC in a patient with *MSH2*-LS.

## INTRODUCTION

Tandem repeat sequences in the genome, termed microsatellites, accumulate alterations in length due to errors inherent in DNA replication. Generally, these alterations are corrected post-replication by the DNA mismatch repair (MMR) process. Defects in MMR produce a condition of genomic hypermutability, particularly affecting repeat regions and giving rise to the microsatellite instability-high (MSI-H) molecular phenotype.<sup>1</sup> MMR-deficient tumours are identifiable by traditional MSI testing of a designated panel of microsatellite loci by PCR or by immunohistochemistry (IHC) of the MMR

proteins to detect loss of expression. More recently, next-generation sequencing (NGS) coupled with bioinformatics approaches have been applied to simultaneously identify the hypermutator (high mutation rate) and MSI phenotypes as biomarkers of MMR deficiency.<sup>2</sup> In 2017, the PD1 inhibitor, pembrolizumab, was approved by the U.S. Food and Drug Administration for the treatment of MMR-deficient cancers, irrespective of site, given the high rates of response to immune therapy specifically among patients with a MMR-deficient cancer.<sup>3 4</sup> This is an encouraging development for patients with MMR-deficient pancreatic cancer, given the typically dismal prognosis. Testing for a biomarker of MMR deficiency has thus become crucial for identifying patients eligible for immune therapy.

Older studies reported high rates of MSI in pancreatic ductal adenocarcinomas (PDACs).<sup>5</sup> However, these studies were limited by small sample sizes and varying methodologies, hence the incidence of MSI in pancreatic cancer may have been overestimated.<sup>6</sup> More recently, the Cancer Genome Atlas study of PDAC found the rate of MSI to be just 0.5%, although the selection of cases for inclusion may have been biased.<sup>7</sup> In a large case series of PDAC in which NGS and bioinformatics algorithms were used to identify the hypermutated and MSI-H phenotypes, in addition to IHC of the MMR proteins, 7/833 (0.8%) cases were identified as MMR-deficient and germline testing of the MMR genes revealed all seven cases had Lynch syndrome (LS).<sup>8</sup>

LS is an autosomal dominant cancer predisposition condition caused by heterozygous germline mutations in one of four MMR genes (*MLH1*, *MSH2*, *MSH6* or *PMS2*) and is characterised by MSI in the tumours.<sup>9</sup> LS confers a high lifetime risk for the development of multiple cancer types, most frequently colorectal and endometrial cancers. Pancreatic ductal adenocarcinoma

has historically been included in the spectrum of LS-associated cancers.<sup>10</sup> There are two lines of evidence in support of this. First, the incidence of pancreatic cancer has been shown to be higher in patients with LS than in the general population. The cumulative risk of pancreatic cancer by age 70 years in patients with LS in the USA was estimated to be 3.7%, 8.6-fold higher than in the general population.<sup>11</sup> Similarly, in a recent prospective study of 3119 European patients with LS, the cumulative incidence of pancreatic cancer by age 75 years was 6.2%, 0.5%, 1.4% and 0%, respectively, for carriers of *MLH1*, *MSH2*, *MSH6* and *PMS2* germline mutations.<sup>12</sup> The second line of evidence is the demonstration of MMR deficiency in the tumour, consistent with a role for the germline MMR mutation in tumorigenesis. A few reports of pancreatic cancer in LS have shown concordant loss of MMR protein staining in the tumour tissue.<sup>2 6 8</sup> Thus, while it is clear that pancreatic cancer does occur in the context of LS, the incidence is rare.

### CASE HISTORY

Here, we report a patient with a history of LS-type cancers. The patient was first diagnosed with stage IC endometrial cancer at the age of 44 years and underwent a total abdominal hysterectomy and bilateral salpingo-oophorectomy, followed by radiation therapy and adjuvant chemotherapy. The patient developed a colorectal adenocarcinoma (rectosigmoid) aged 64 and underwent a low-anterior resection. Routine IHC screening of this tumour for MMR deficiency identified dual loss of *MSH2* and *MSH6* expression, suggesting a primary defect in *MSH2*. Germline testing at that time identified a pathogenic deletion of exons 4–6 in *MSH2*, which was predicted to result in truncation of the *MSH2* protein. When a urothelial carcinoma of the bladder was found at age 66, it was treated definitively with fulguration. In 2017, after presenting with abdominal pain, the patient aged 67 years was subsequently found to have a locally advanced pancreatic adenocarcinoma. CT of the abdomen showed extension into the retroperitoneum and involvement of the mesenteric vasculature, duodenum and mesenteric lymph nodes. Endoscopic ultrasound revealed severe stricture of the duodenum, and biopsy showed ductal adenocarcinoma. Unfortunately, the biopsy volume was inadequate for IHC testing of the MMR proteins or PCR-based MSI testing. After starting chemotherapy, the patient underwent another biopsy of the pancreatic cancer and IHC of all four MMR proteins was performed successfully. Surprisingly, the pancreatic cancer showed intact protein staining of all four MMR proteins, including *MSH2* and *MSH6* (figure 1). This finding suggested a sporadic occurrence of the tumour apparently unrelated to the germline *MSH2* mutation. Unfortunately, attempts to determine MSI status and mutational burden via NGS failed due to insufficient tumour material in the PDAC biopsy sample, hence we were unable to corroborate the IHC findings



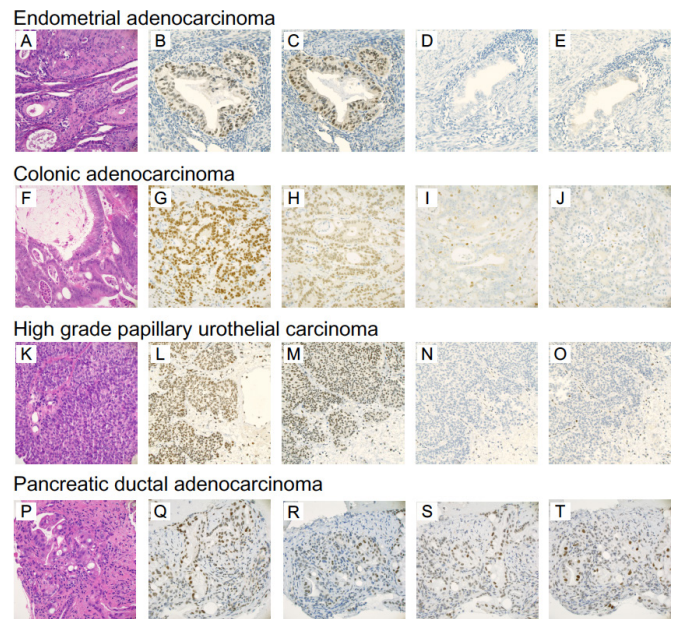

**Figure 1** Immunohistochemical staining of the mismatch repair proteins in the patient's tumours. (A–E) Endometrial adenocarcinoma: H&E staining (A), with intact *MLH1* (B) and *pms2* (C), and dual loss of *MSH2* (D) and *MSH6* (E) immunostaining in tumour cell nuclei. (F–J) Colonic adenocarcinoma: H&E staining (F), with intact *MLH1* (G) and *pms2* (H), and dual loss of *MSH2* (I) and *MSH6* (J) immunostaining in tumour cell nuclei. (K–O) High-grade papillary urothelial carcinoma: H&E staining (K), with intact *MLH1* (L) and *pms2* (M), and dual loss of *MSH2* (N) and *MSH6* (O) immunostaining in tumour cell nuclei. (P–T) Pancreatic ductal adenocarcinoma: H&E staining (P) with intact *MLH1* (Q), *pms2* (R), *MSH2* (S) and *MSH6* (T) immunostaining in tumour cell nuclei. All photomicrographs taken at  $\times 400$  magnification.

with other biomarkers of MMR status. Given the unexpected IHC result in the PDAC, we undertook retrospective IHC testing of the MMR proteins in each of the prior malignancies (endometrial carcinoma, colorectal adenocarcinoma and bladder carcinoma) from the patient. All three other tumours had dual loss of *MSH2* and *MSH6* staining, consistent with *MSH2*-LS-associated tumorigenesis in them.

An alternative hypothesis is that haploinsufficiency for *MSH2* may have contributed to tumorigenesis of the PDAC. In support of this, reduced expression of *MSH2* mRNA has been shown to significantly decrease MMR efficiency using in vitro assays,<sup>13</sup> to promote cell-cycle progression and decrease the rate of apoptosis in the proliferation of pituitary adenomas,<sup>14</sup> and to cause low-level MSI in patients with LS patients without a cancer diagnosis.<sup>15</sup>

Finally, we considered the possibility that intact IHC staining of the MMR proteins in the PDAC may have represented a false-negative IHC test result (lack of sensitivity to detect true MMR deficiency). Rare instances of intact IHC staining of a MMR protein have been observed in LS-associated tumours despite loss of function of both genetic alleles, if one of the pathogenic mutations was a

missense mutation.<sup>16</sup> This presumably allowed for antibody binding in the IHC test, even if the encoded protein was malfunctional.<sup>16</sup> However, we considered this unlikely in the PDAC of our patient, given IHC staining of MSH6 was also intact. MSH2 and MSH6 are binding partners in the functional MutS $\alpha$  heterodimer, and retention of the MSH6 protein is dependent on stable binding with functional MSH2. If MSH2 function was compromised, loss of staining of its dependent binding-partner MSH6 would be anticipated. Our finding raises the question of which biomarker is optimal for determining MMR status in rarer and extracolonic tumours. In this case scenario, given the PDAC arose in the context of known *MSH2*-LS, and only a limited biopsy sample was available, we considered expression status of MSH2 and its binding partner MSH6 by IHC would be the most informative for determining MMR status.

Irrespective of the mechanistic basis for tumour development, or which test may prove optimal for determining MMR status in limited biopsy samples, the finding of intact MMR protein expression in the PDAC at the time of clinical treatment decision-making deemed the patient ineligible for immune therapy with pembrolizumab. This is, to our knowledge, the first documented case of an MMR-intact pancreatic ductal adenocarcinoma in the setting of *MSH2*-LS, which is associated with high lifetime risks for the full spectrum of Lynch-type cancers. Interestingly, another study has described MMR-intact PDAC in two patients with *PMS2* germline mutations, although one of these patients also carried a germline mutation of *BRCA2*.<sup>8</sup> Germline *PMS2* mutations are associated with lower lifetime risks and later age of cancer onset than *MSH2* mutations, hence sporadic occurrences of cancer in *PMS2* mutation carriers may be less surprising. Based on our experience, we recommend that each tumour in patients with LS be tested for MMR protein expression, as discordant results may have profound effects on treatment opportunities.

**Contributors** AEH wrote the manuscript, performed literature searches, cared for the patient, obtained consent for images to be used herein and provided the case history. BKL and RR prepared the figures and analysed the histological images. MG contributed to parts of the manuscript and performed literature searches. JG, VP, RT and MH edited the manuscript prior to submission.

**Funding** The authors have not declared a specific grant for this research from any funding agency in the public, commercial or not-for-profit sectors.

**Competing interests** None declared.

**Patient consent** Not required.

**Ethics approval** Obtained from institution.

**Provenance and peer review** Not commissioned; externally peer reviewed.

**Open access** This is an open access article distributed in accordance with the Creative Commons Attribution Non Commercial (CC BY-NC 4.0) license, which permits others to distribute, remix, adapt, build upon this work non-commercially, and license their derivative works on different terms, provided the original work is properly cited, appropriate credit is given, any changes made indicated, and the use is non-commercial. See: <http://creativecommons.org/licenses/by-nc/4.0/>.

## REFERENCES

- Vilar E, Gruber SB. Microsatellite instability in colorectal cancer—the stable evidence. *Nat Rev Clin Oncol* 2010;7:153–62.
- Latham A, Srinivasan P, Kemel Y, et al. Microsatellite instability is associated with the presence of Lynch syndrome pan-cancer. *J Clin Oncol* 2019;37:286–95.
- Le DT, Uram JN, Wang H, et al. PD-1 blockade in tumors with mismatch-repair deficiency. *N Engl J Med* 2015;372:2509–20.
- FDA grants accelerated approval to pembrolizumab for first tissue/site agnostic indication, 2017. Available: <https://www.fda.gov/drugs/informationondrugs/approveddrugs/ucm560040.htm> [Accessed 8 Sep 2017].
- Brentnall TA, Chen R, Lee JG, et al. Microsatellite instability and K-ras mutations associated with pancreatic adenocarcinoma and pancreatitis. *Cancer Res* 1995;55:4264–7.
- Yamamoto H, Itoh F, Nakamura H, et al. Genetic and clinical features of human pancreatic ductal adenocarcinomas with widespread microsatellite instability. *Cancer Res* 2001;61:3139–44.
- Cancer Genome Atlas Research Network. Electronic address aadhe, Cancer Genome Atlas Research N. Integrated genomic characterization of pancreatic ductal adenocarcinoma. *Cancer Cell* 2017;32:185–203. e13.
- Hu ZI, Shia J, Stadler ZK, et al. Evaluating mismatch repair deficiency in pancreatic adenocarcinoma: challenges and recommendations. *Clin Cancer Res* 2018;24:1326–36.
- Lynch HT, Snyder CL, Shaw TG, et al. Milestones of Lynch syndrome: 1895–2015. *Nat Rev Cancer* 2015;15:181–94.
- Lynch HT, Brand RE, Deters CA, et al. Hereditary pancreatic cancer. *Pancreatol* 2001;1:466–71.
- Kastrinos F, Mukherjee B, Tayob N, et al. Risk of pancreatic cancer in families with Lynch syndrome. *JAMA* 2009;302:1790–5.
- Møller P, Seppälä TT, Bernstein I, et al. Cancer risk and survival in *path\_MMR* carriers by gene and gender up to 75 years of age: a report from the Prospective Lynch Syndrome Database. *Gut* 2018;67.
- Kansikas M, Kasela M, Kantelinen J, et al. Assessing how reduced expression levels of the mismatch repair genes MLH1, MSH2, and MSH6 affect repair efficiency. *Hum Mutat* 2014;35:1123–7.
- Uraki S, Ariyasu H, Doi A, et al. Reduced expression of mismatch repair genes MSH6/MSH2 directly promotes pituitary tumor growth via the ATR-Chk1 pathway. *J Clin Endocrinol Metab* 2018;103:1171–9.
- Müller A, Zielinski D, Friedrichs N, et al. Reduced mRNA expression in paraffin-embedded tissue identifies MLH1- and MSH2-deficient colorectal tumours and potential mutation carriers. *Virchows Arch* 2008;453:9–16.
- Haraldsdottir S, Rafnar T, Frankel WL, et al. Comprehensive population-wide analysis of Lynch syndrome in Iceland reveals founder mutations in MSH6 and pms2. *Nat Commun* 2017;8.